female genitalia



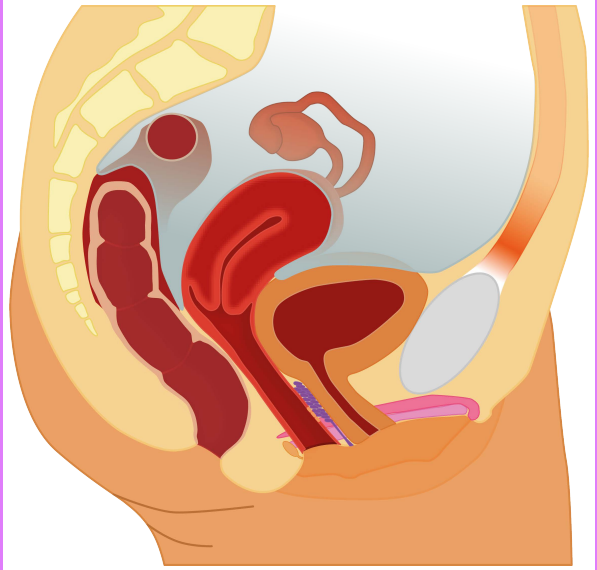

female genitalia



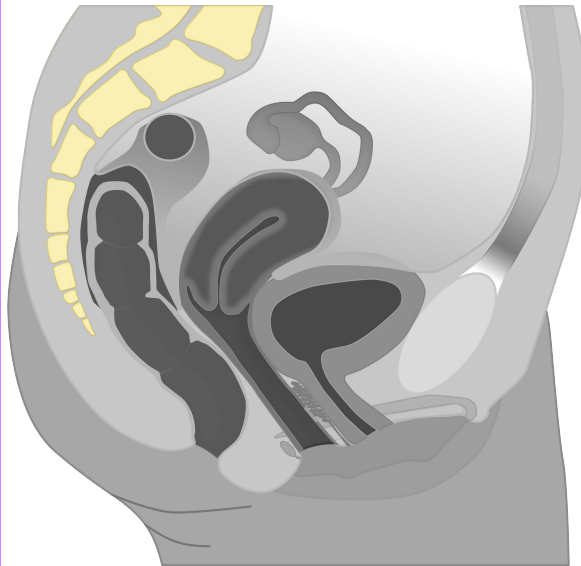

spine



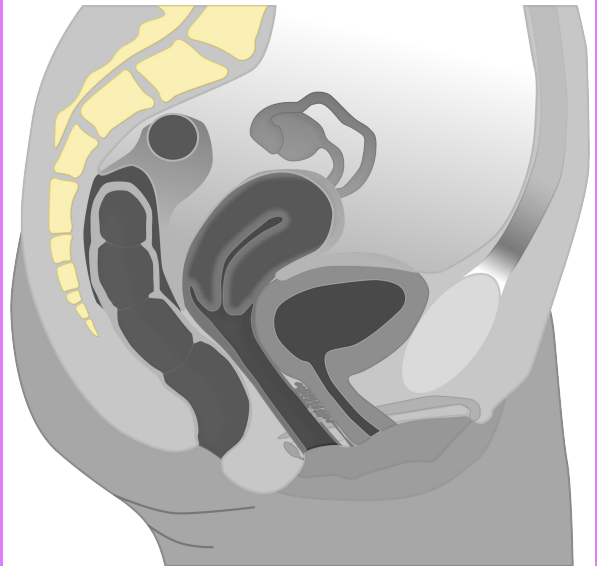

spine



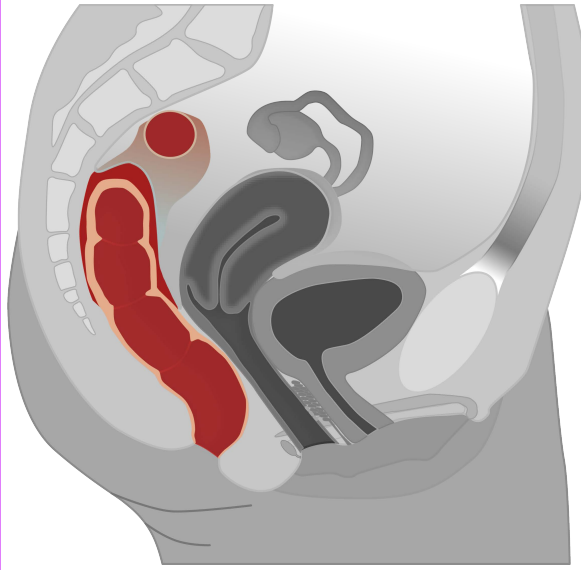

large intestine



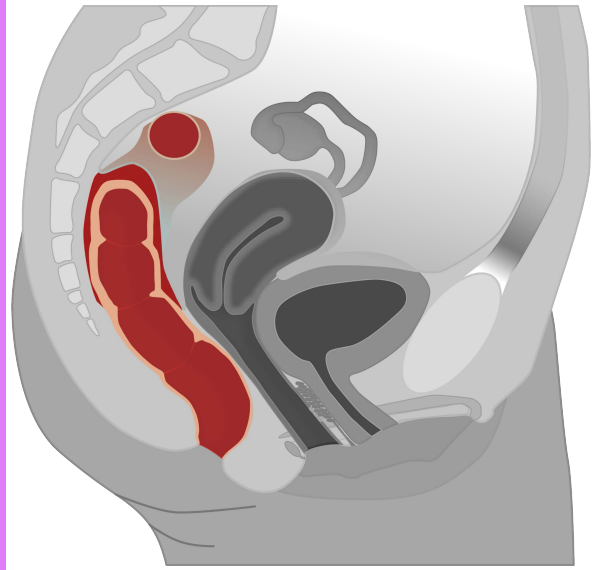

large intestine



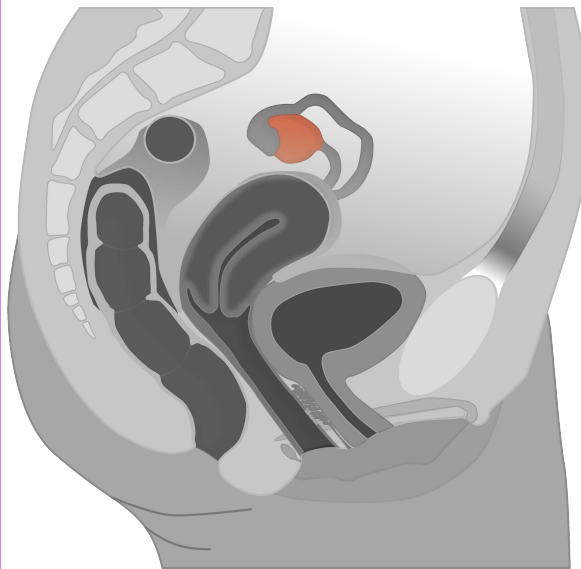

ovary



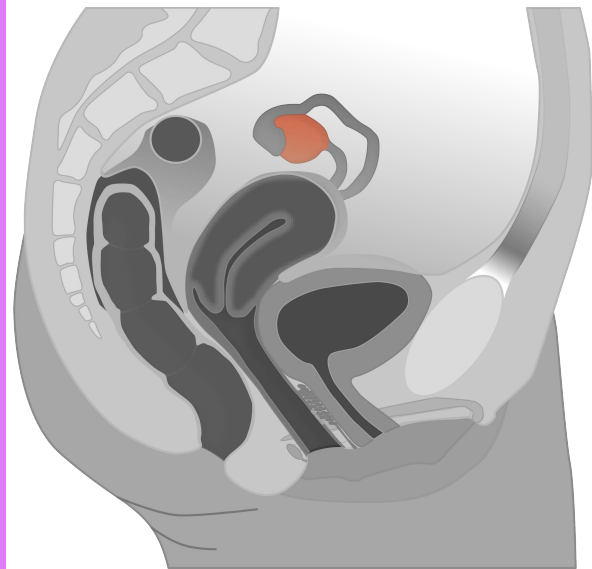

ovary



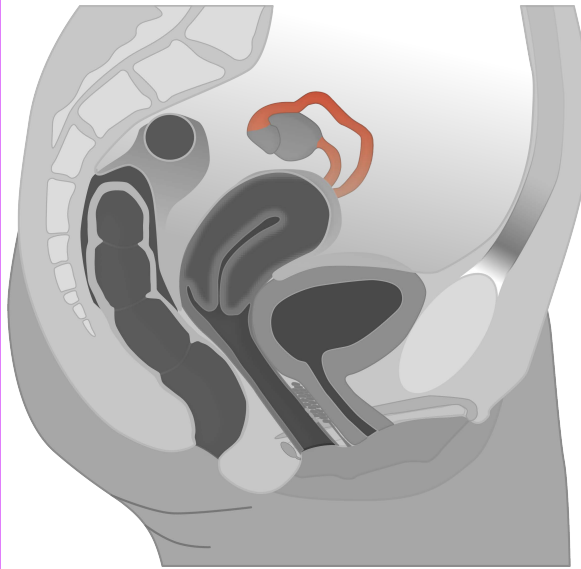

fallopian tube



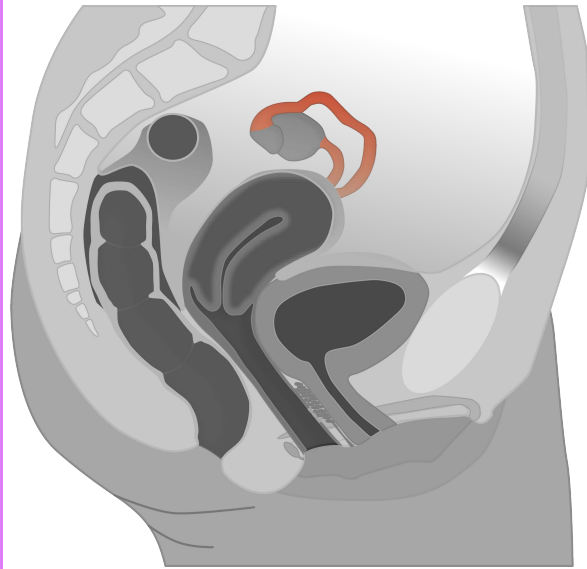

fallopian tube



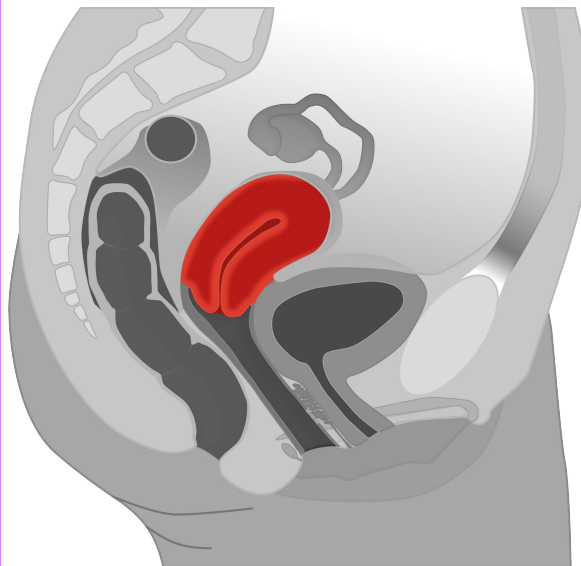

uterus



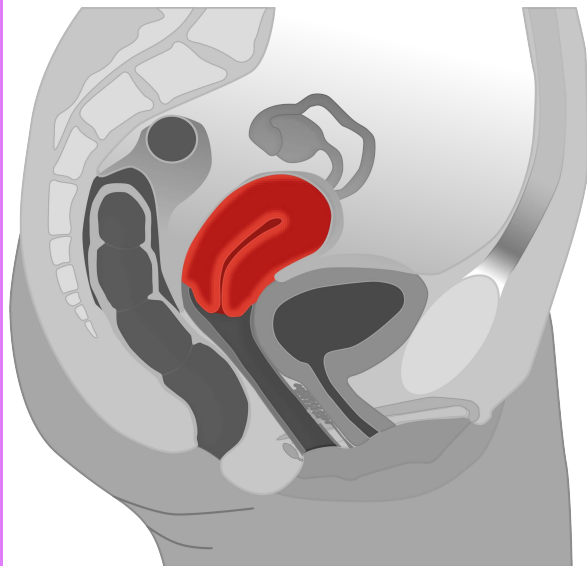

uterus



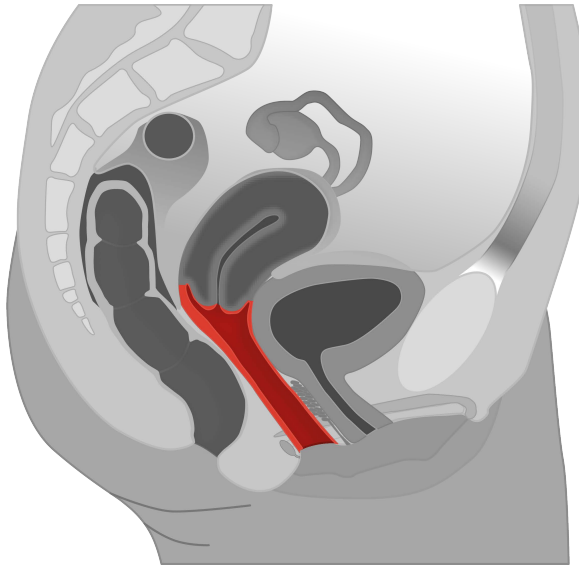

vagina



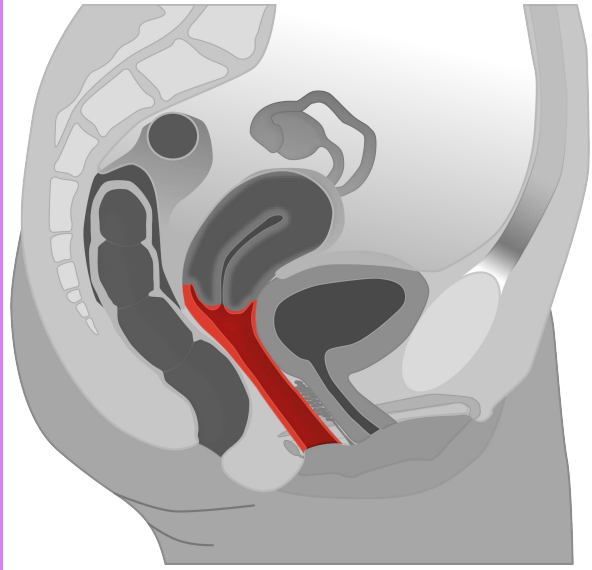

vagina



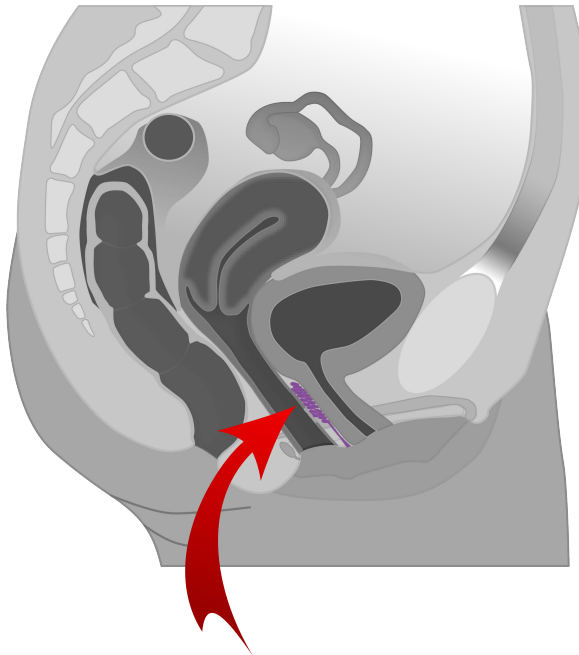

Skene glands



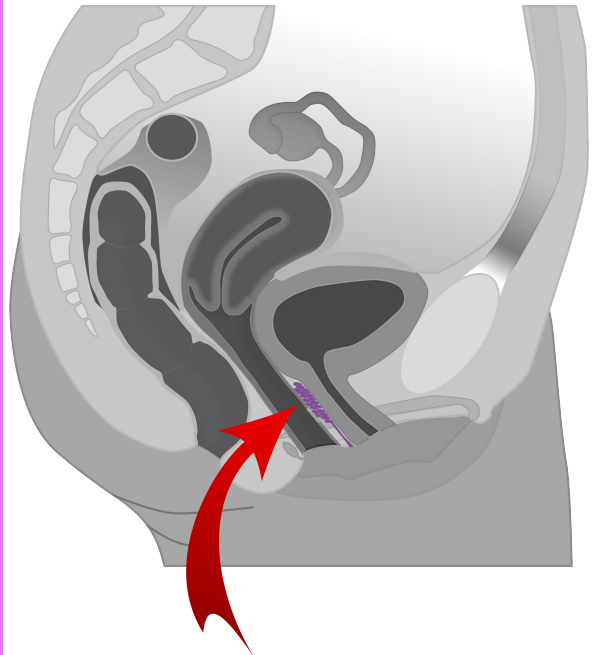

Skene glands



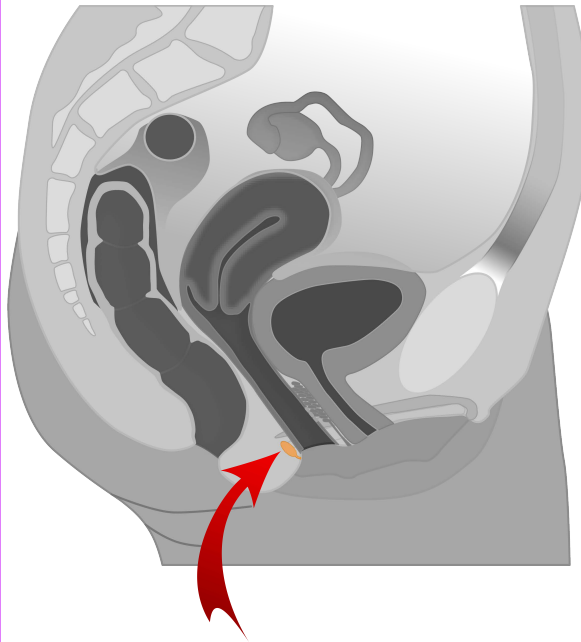

Bartholin's glands



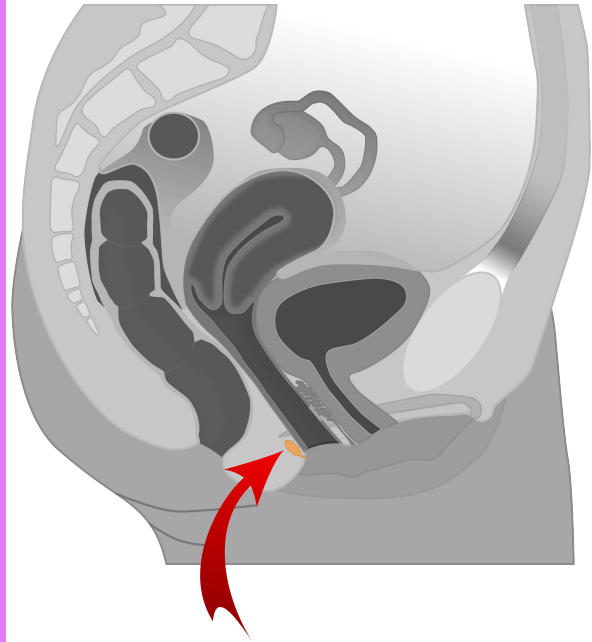

Bartholin's glands



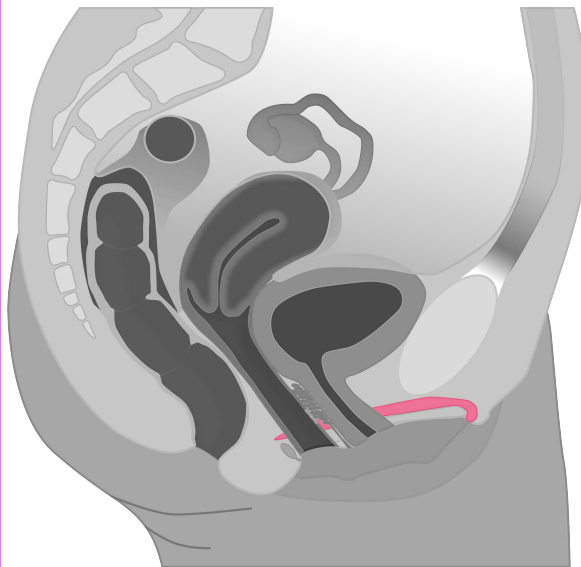

clitoris



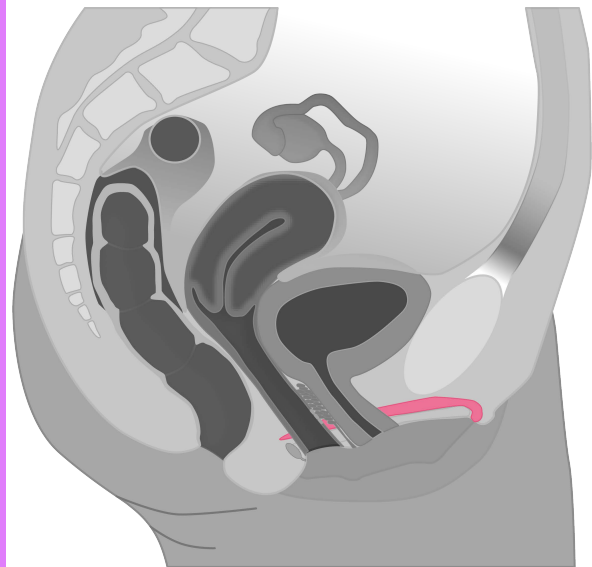

clitoris



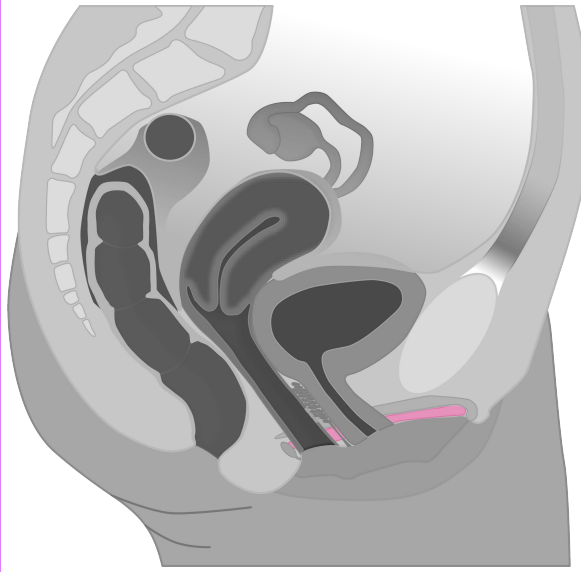

clitoral bulb



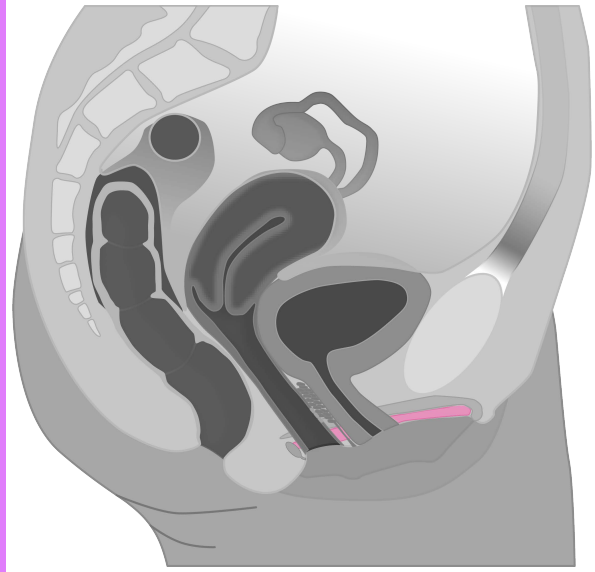

clitoral bulb



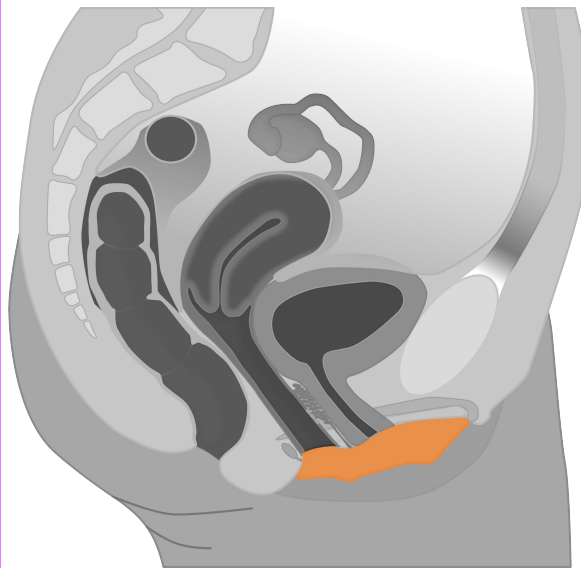

labia minora



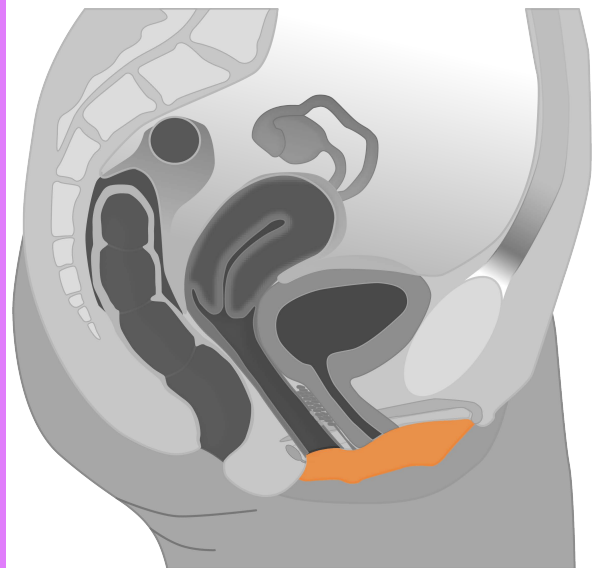

labia minora



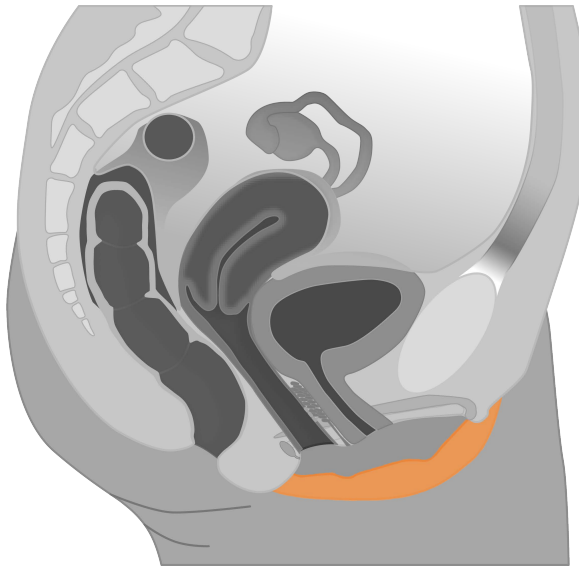

labia majora



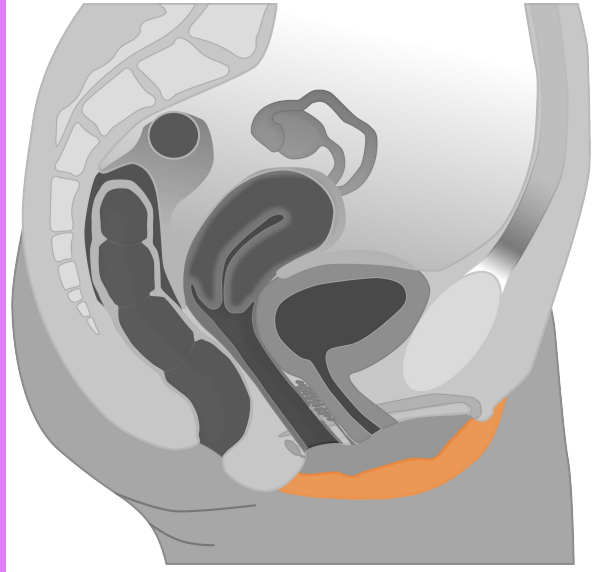

labia majora



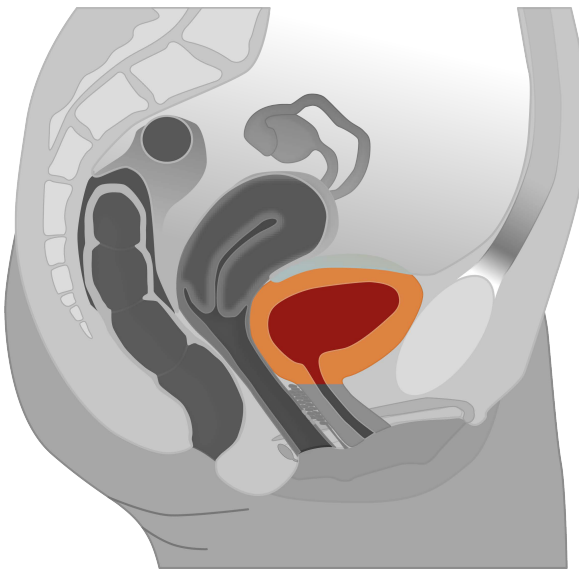

bladder



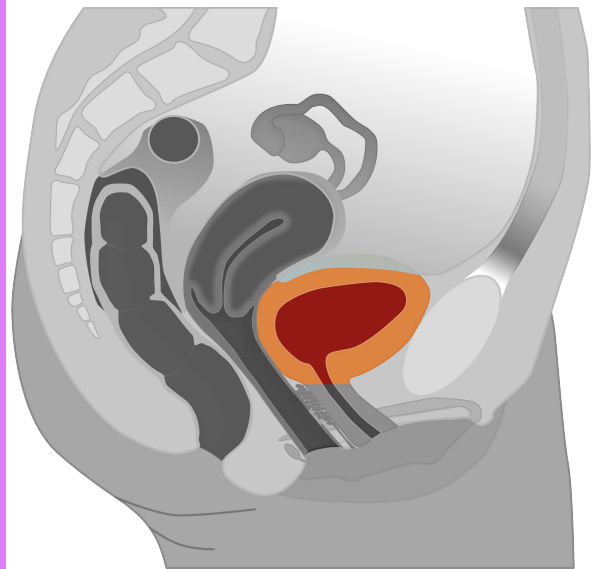

bladder



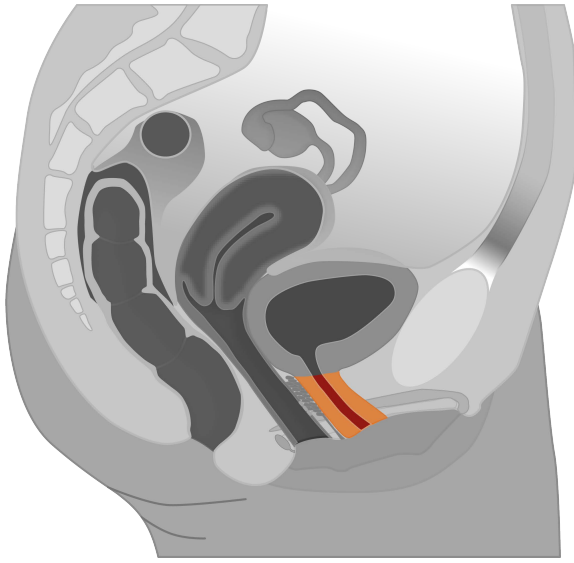

urethra



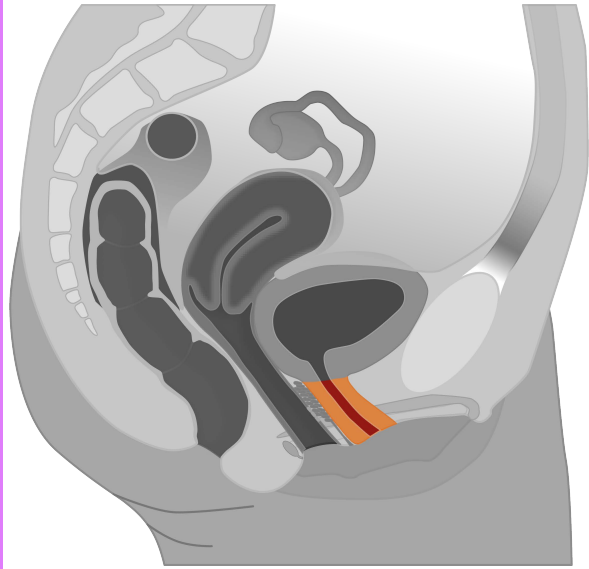

urethra



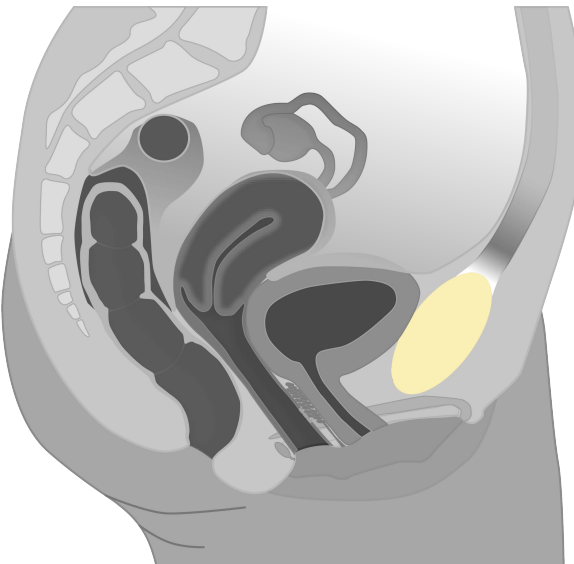

pubic bone



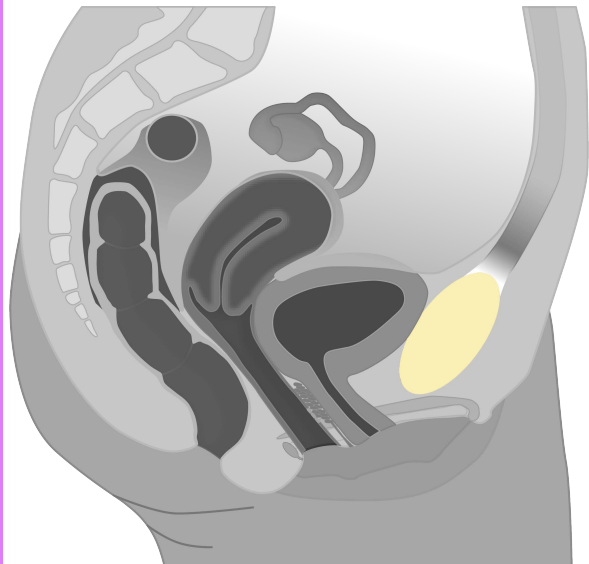

pubic bone



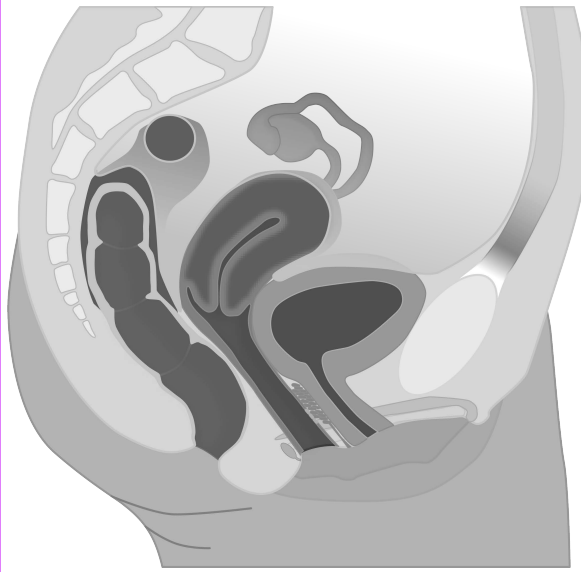

female genitals,
black/white



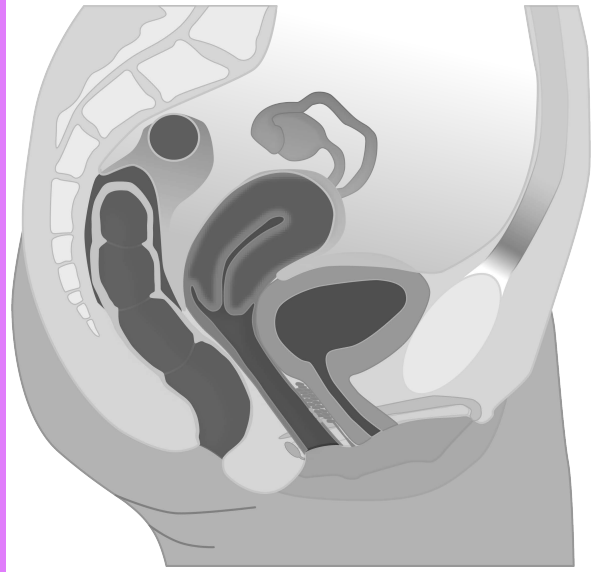

female genitals,
black/white

Quellen

[Tsaitgaist, Female anatomy with g-spot-nb](#), Bild gedreht, schwarz/weiß eingefärbt, farbige anatomische Teile darauf gelegt, [CC BY-SA 3.0](#)

[Arrow Red Up - Free vector graphic on Pixabay](#)