Harnsystem



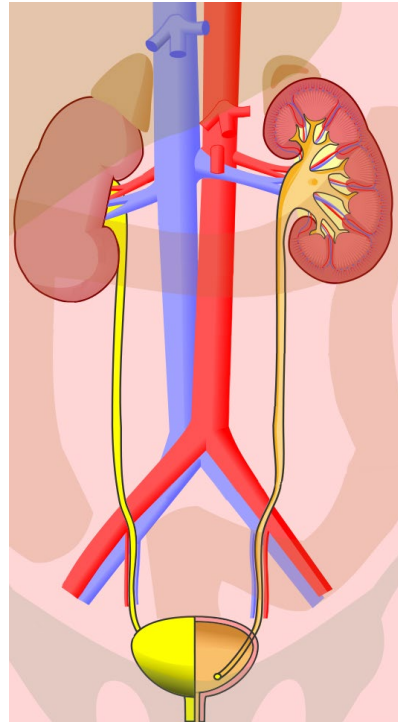

Harnsystem



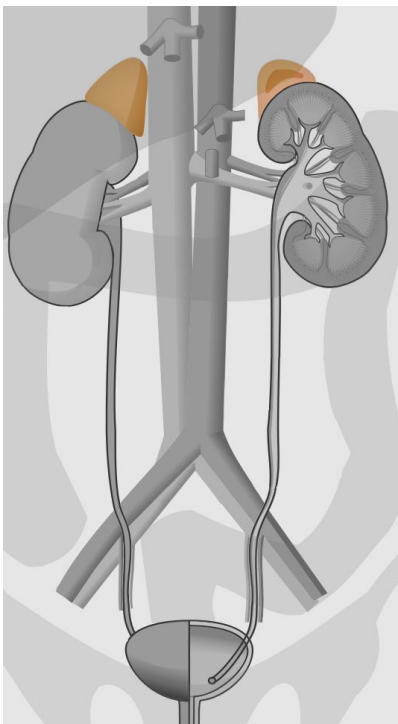

Nebennieren



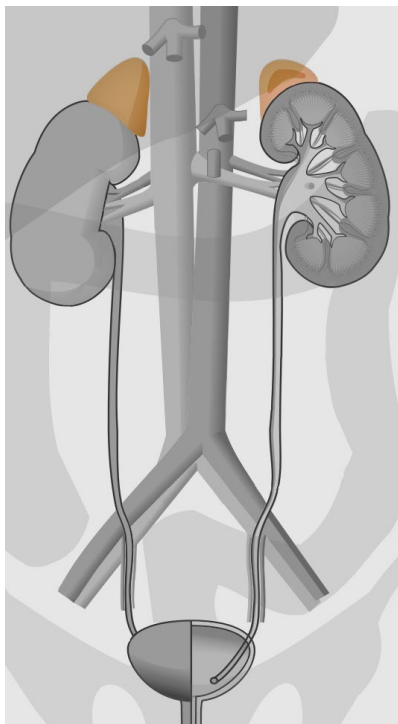

Nebennieren



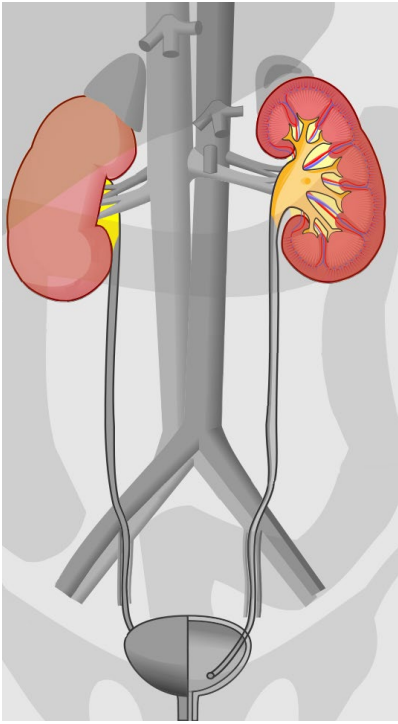

Nieren



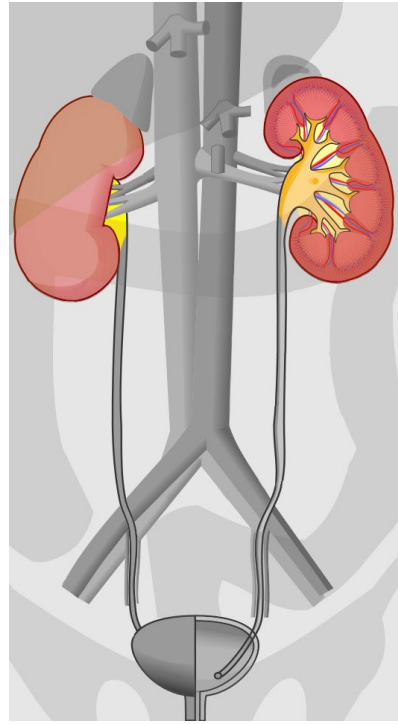

Nieren



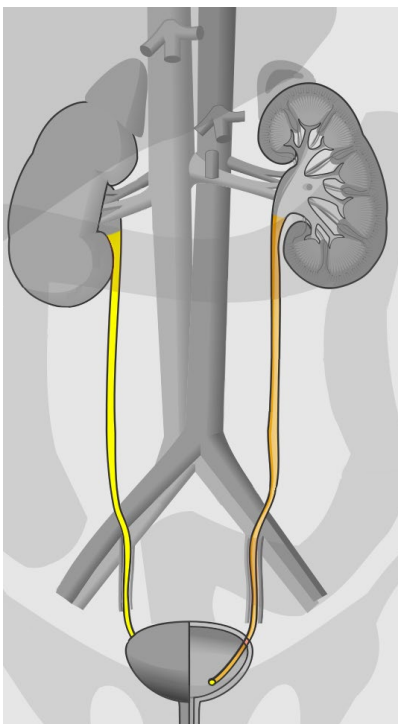

Harnleiter



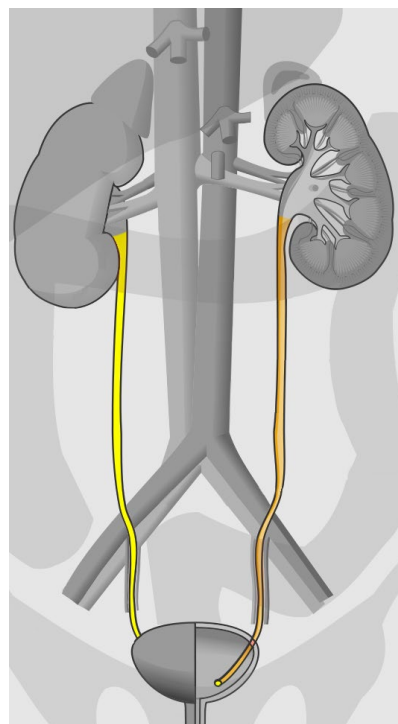

Harnleiter



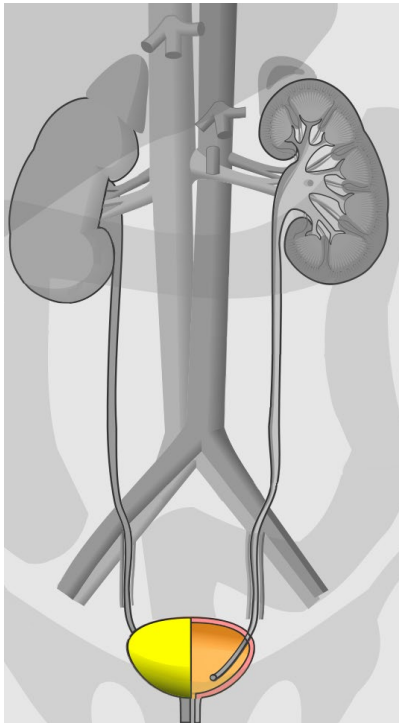

Harnblase



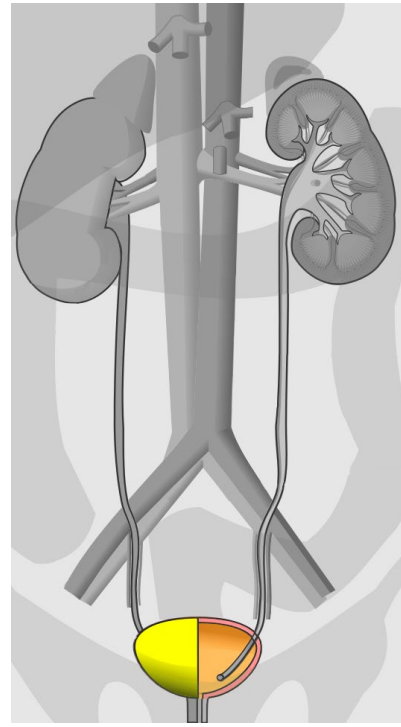

Harnblase



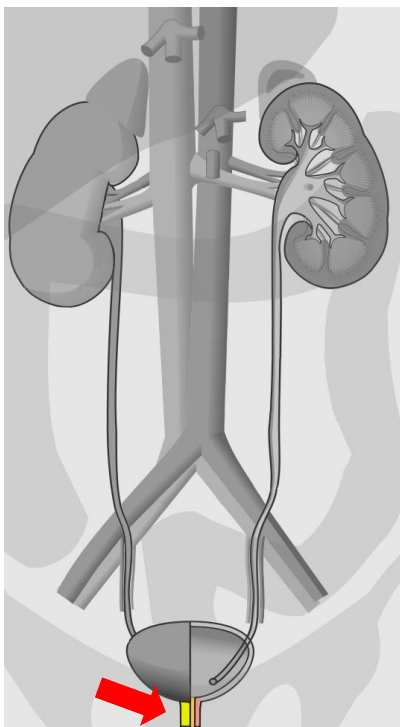

Harnröhre



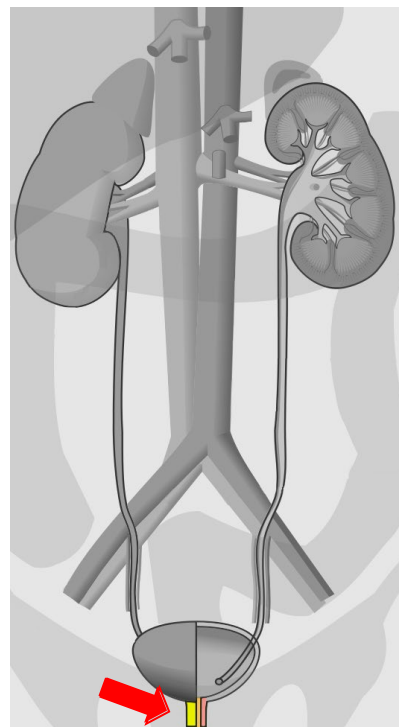

Harnröhre



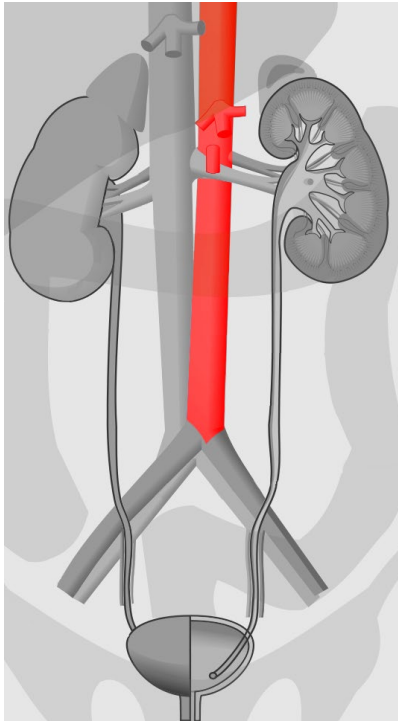

Bauchtaorta



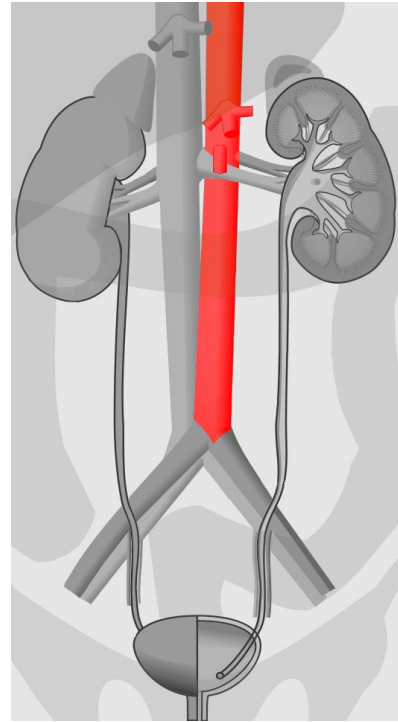

Bauchtaorta



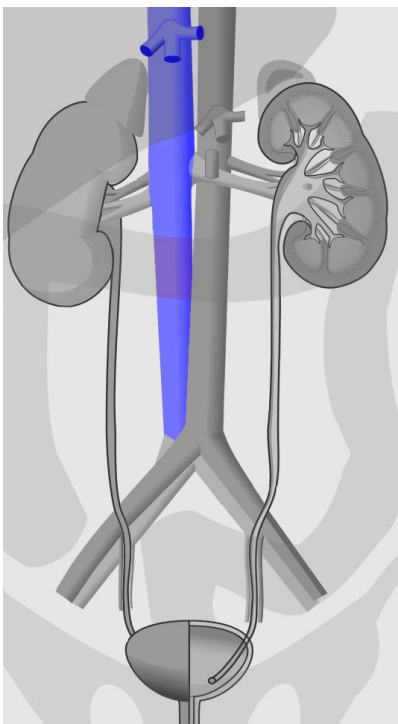

unter Hohlvene



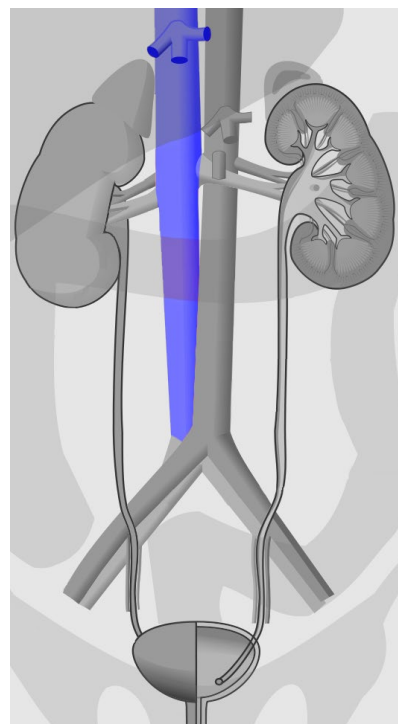

untere Hohlvene



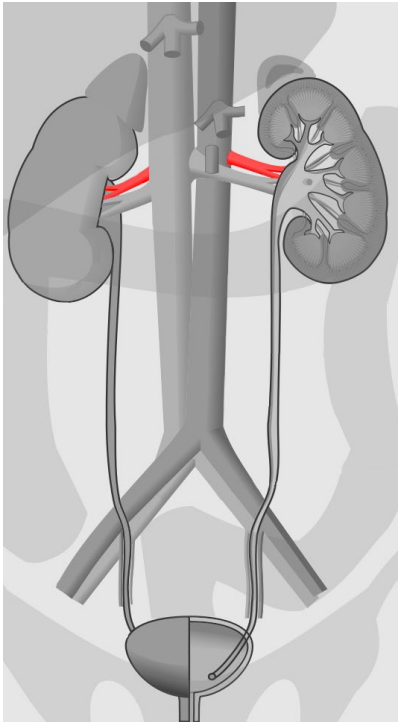

Nierenarterie



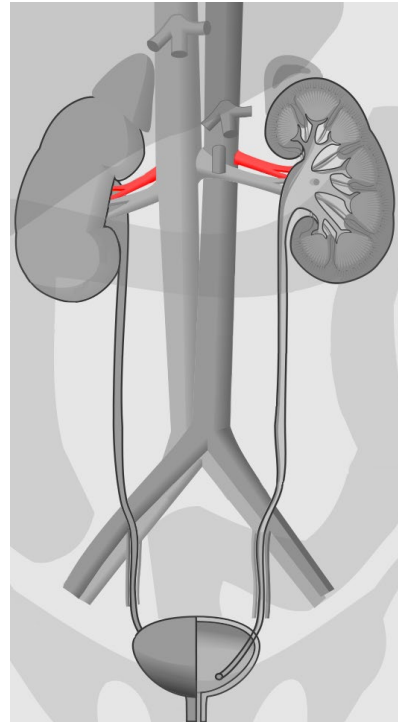

Nierenarterie



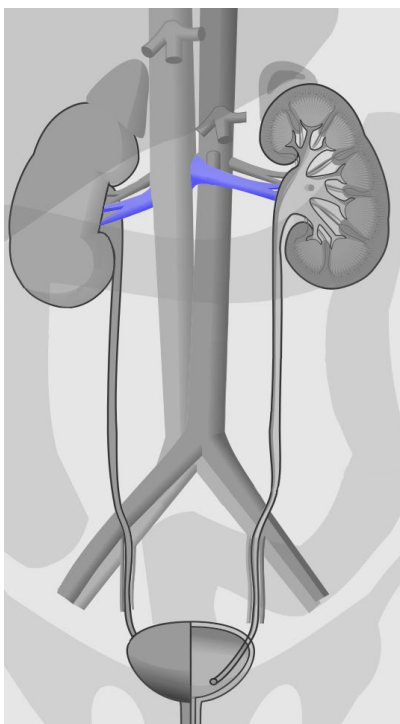

Nierenvene



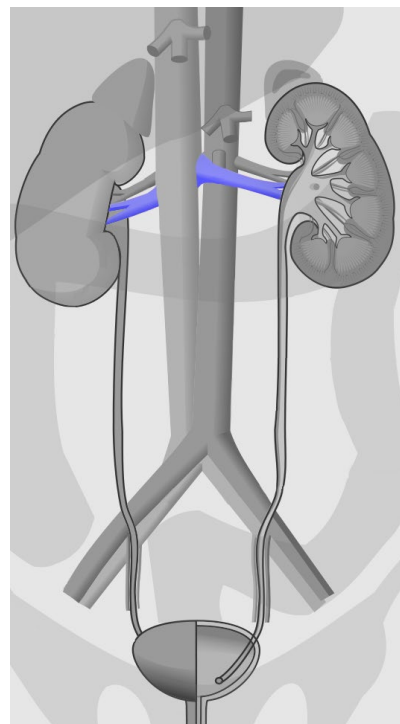

Nierenvene



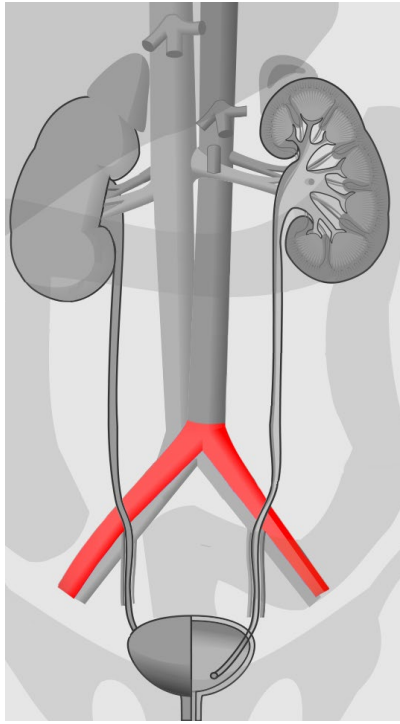

Darmbeinarterie



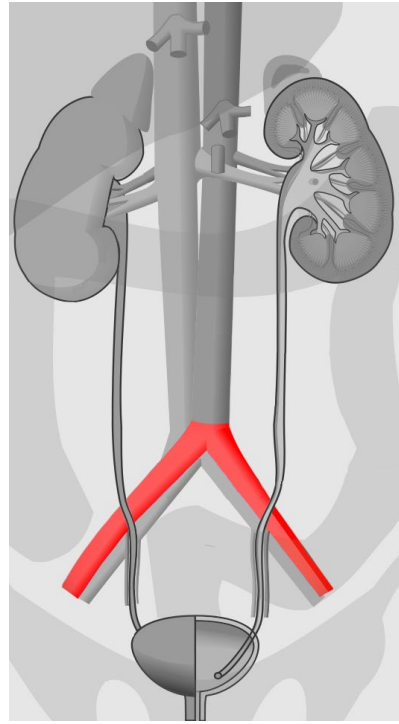

Darmbeinarterie



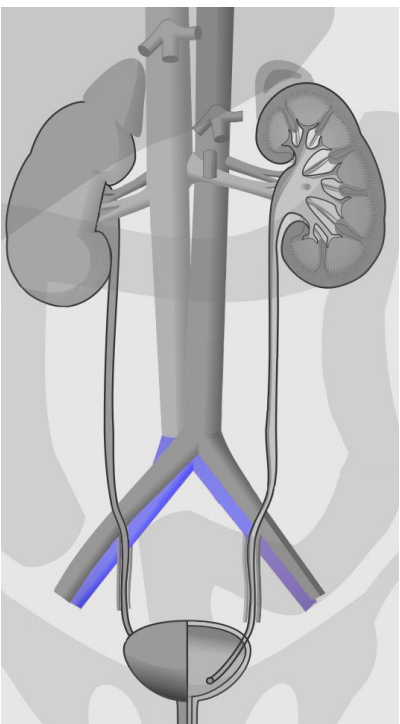

Darmbeinvene



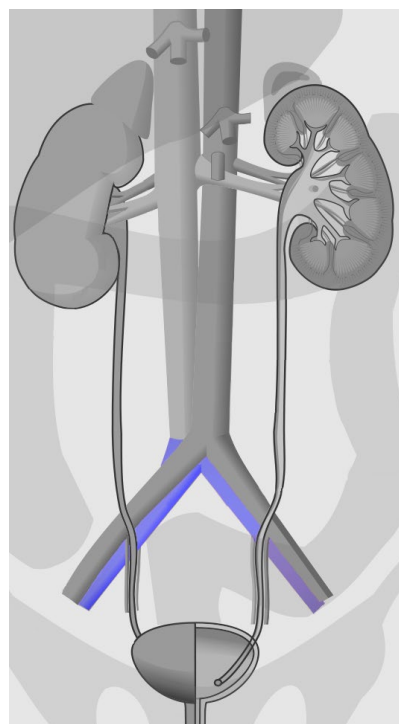

Darmbeinvene



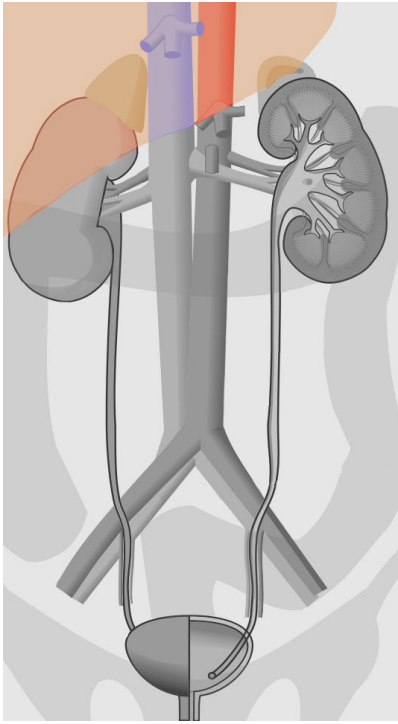

Leber



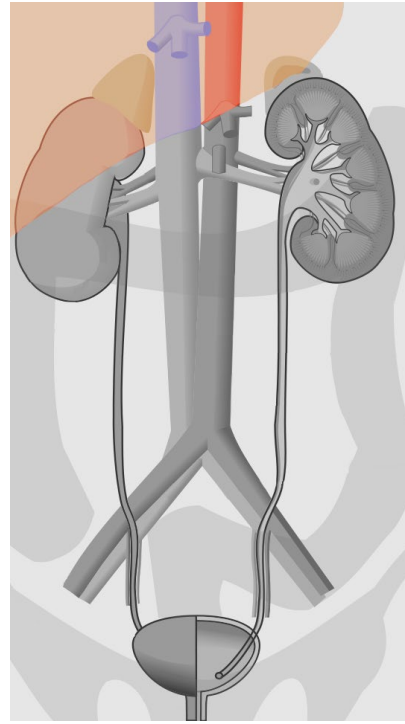

Leber



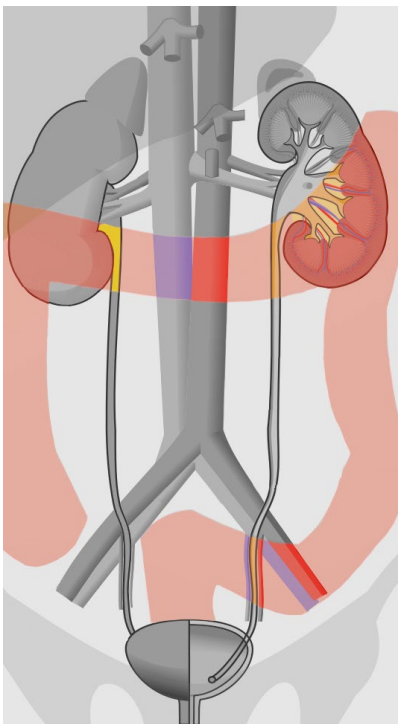

Dickdarm



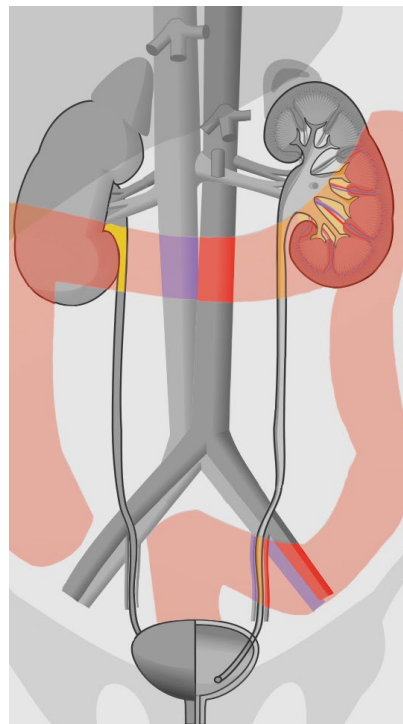

Dickdarm



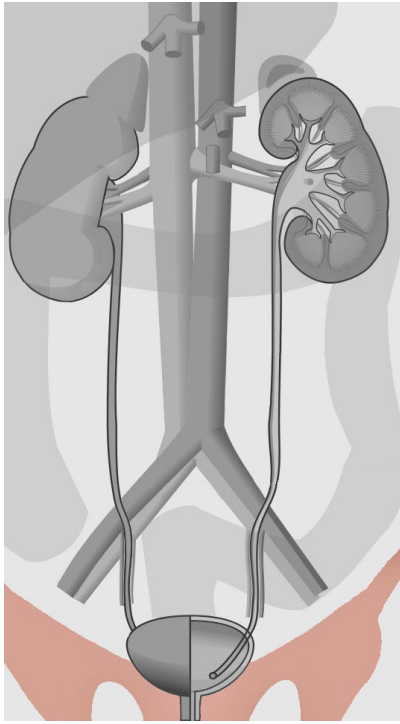

Becken



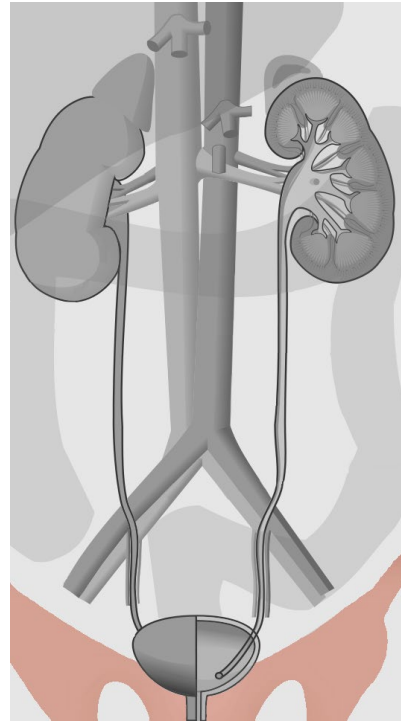

Becken



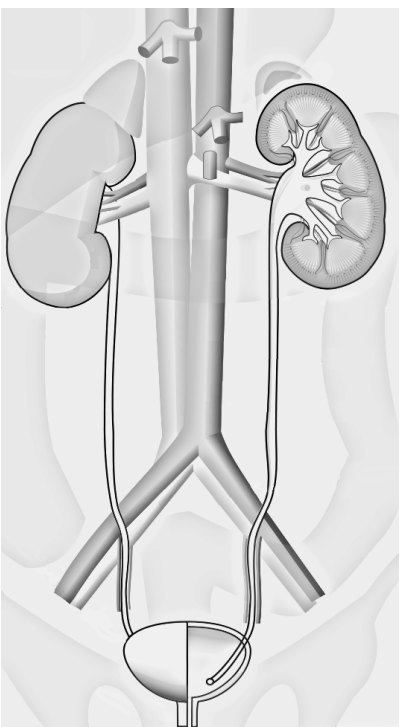

Harnsystem
schwarz/weiß



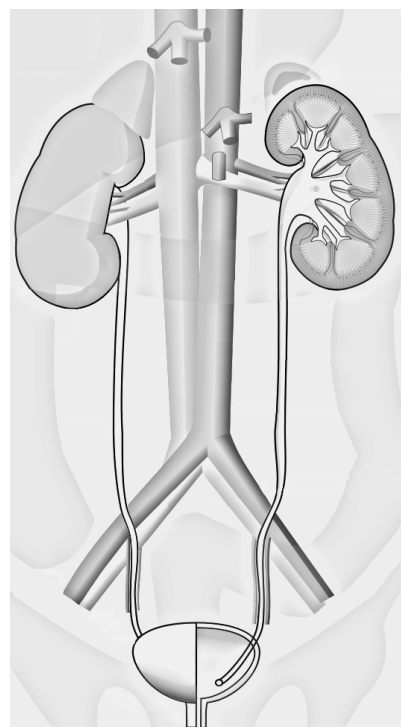

Harnsystem
schwarz/weiß

Quellen

[Andrewmeyerson, Urinary System Large Unlabeled](#), schwarz/weiß eingefärbt und einzelne anatomische Teile farbig draufgelegt, [CC BY-SA 3.0](#)