donna incinta



donna incinta



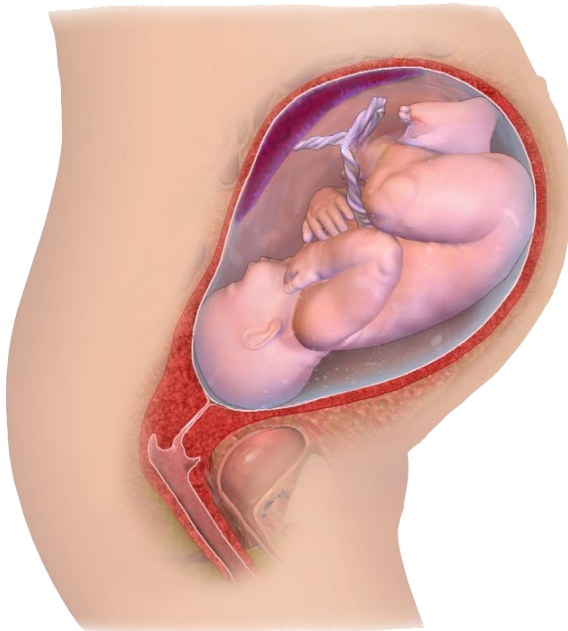

feto nell'utero



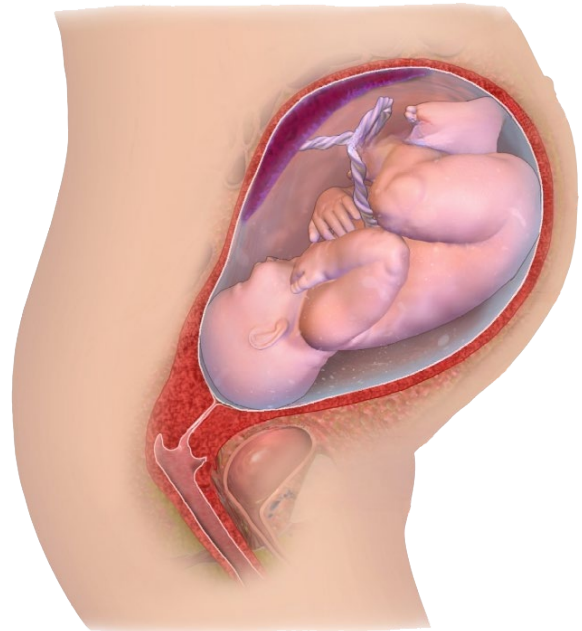

feto nell'utero



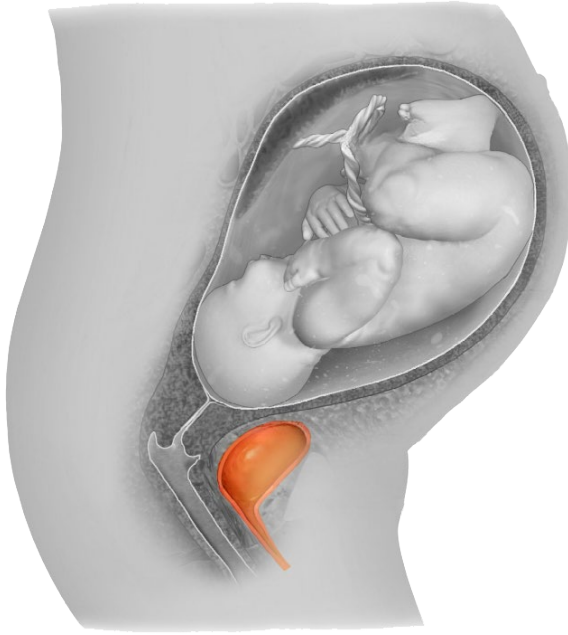

vescica e uretra



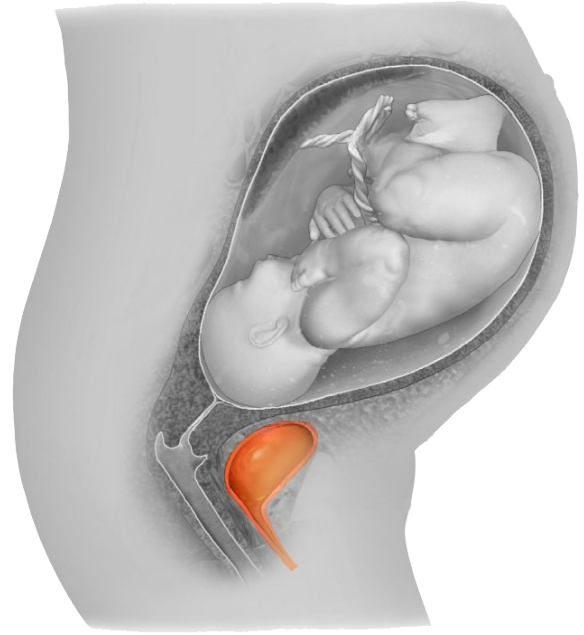

vescica e uretra



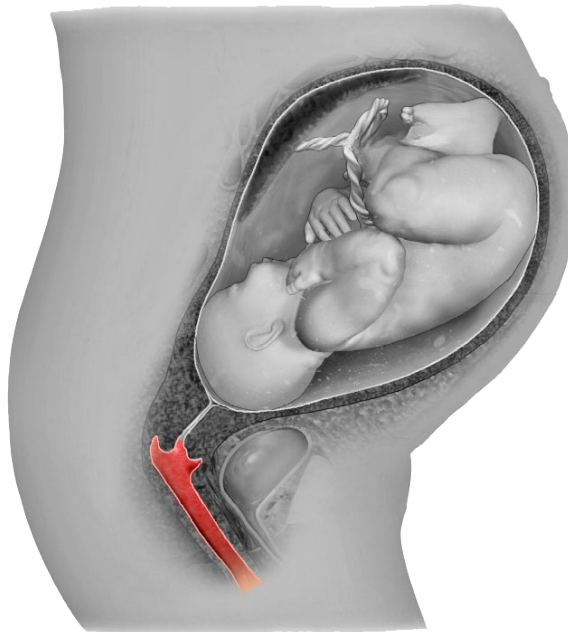

vagina



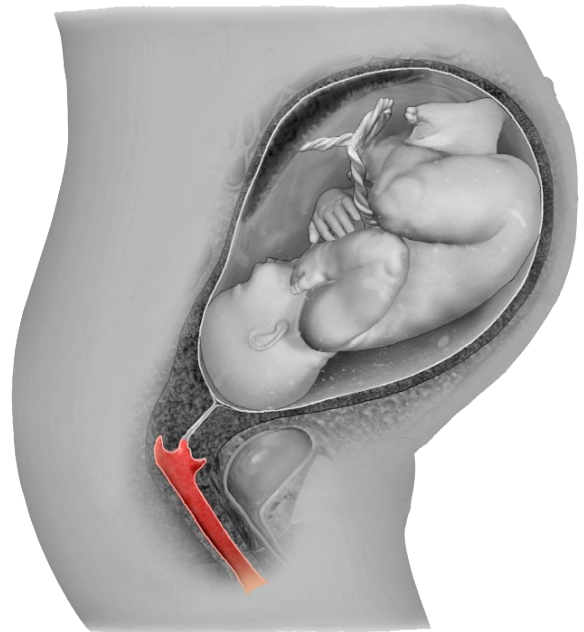

vagina



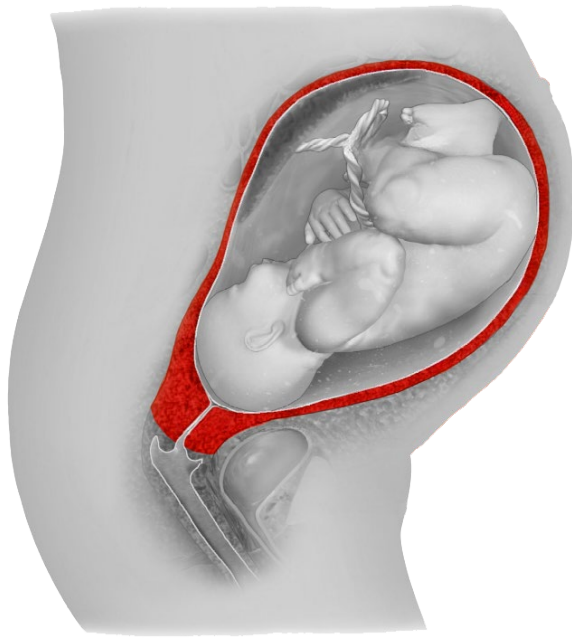

utero



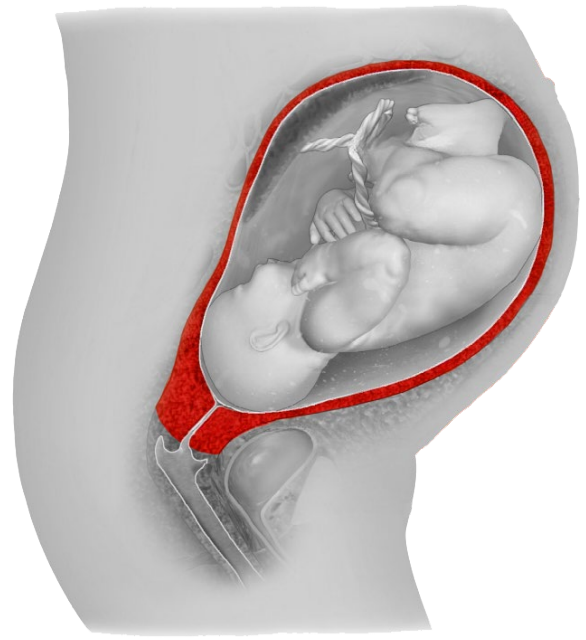

utero



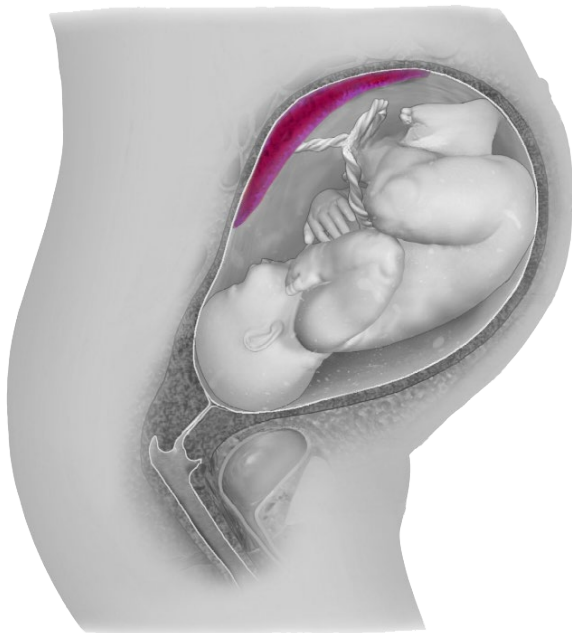

placenta



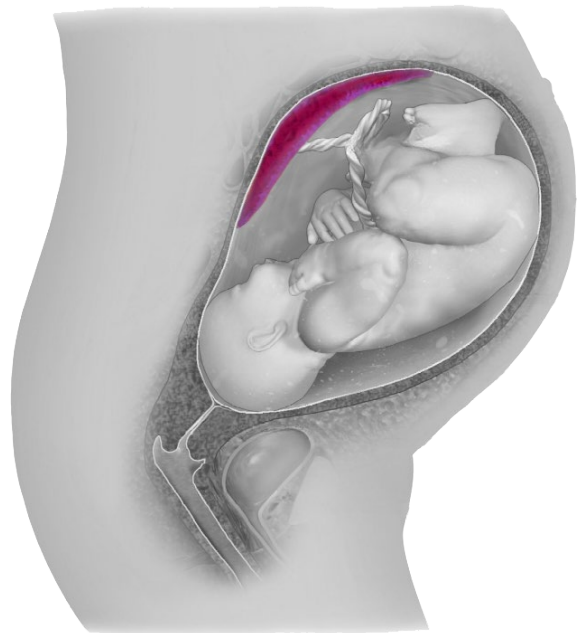

placenta



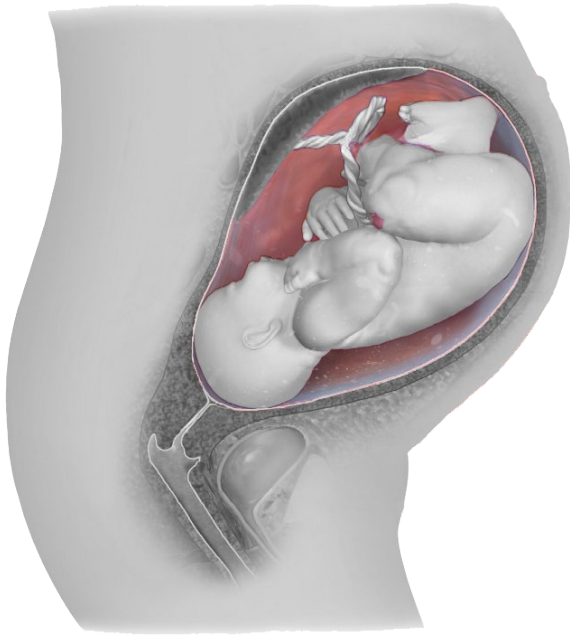

sacco amniotico con  
liquido amniotico



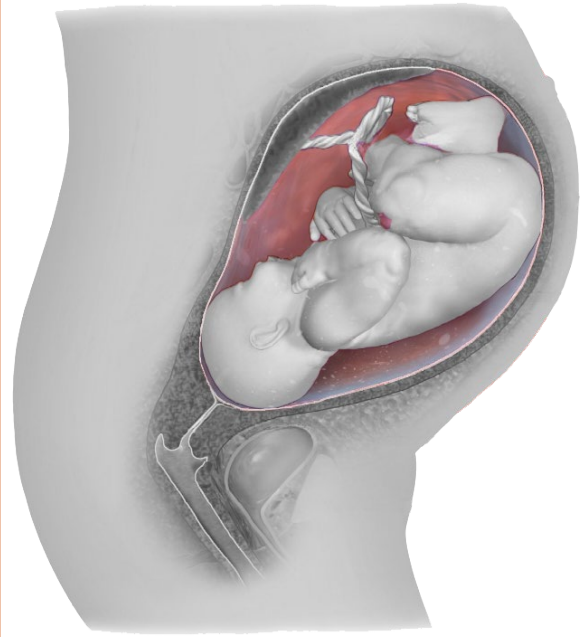

Sacco amniotico con  
liquido amniotico



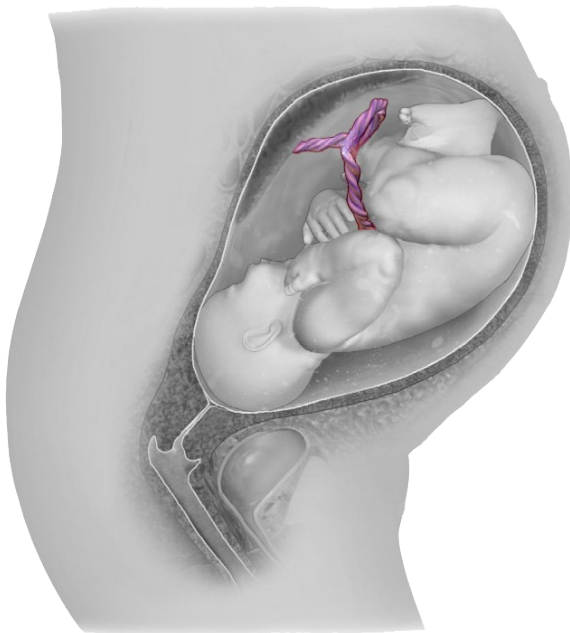

cordone ombelicale



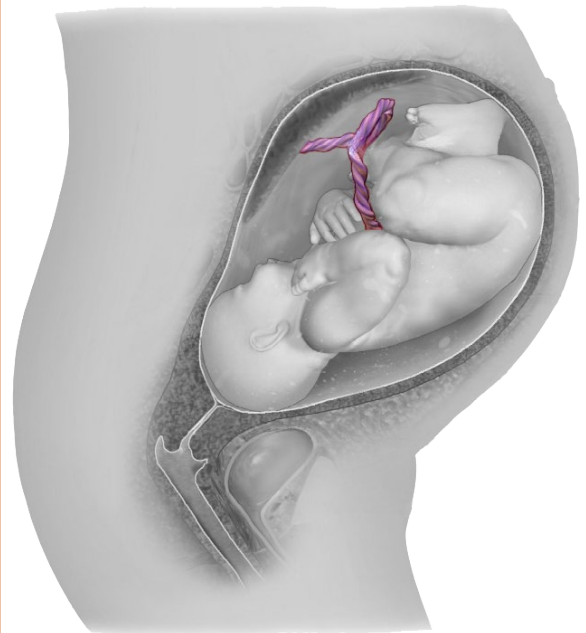

cordone ombelicale

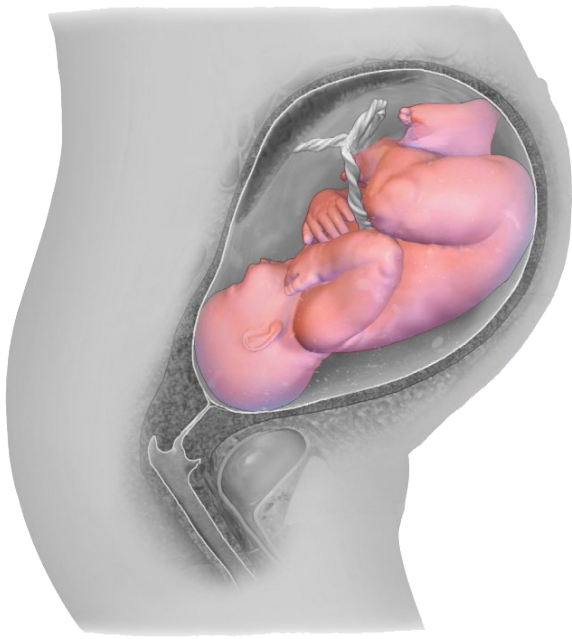

feto



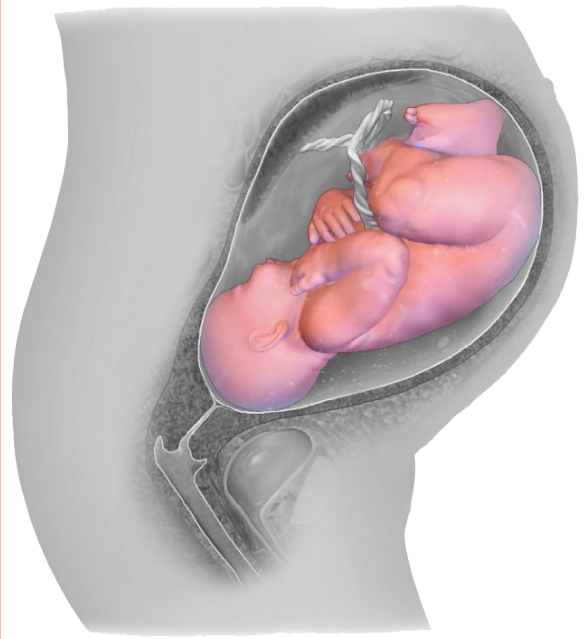

feto



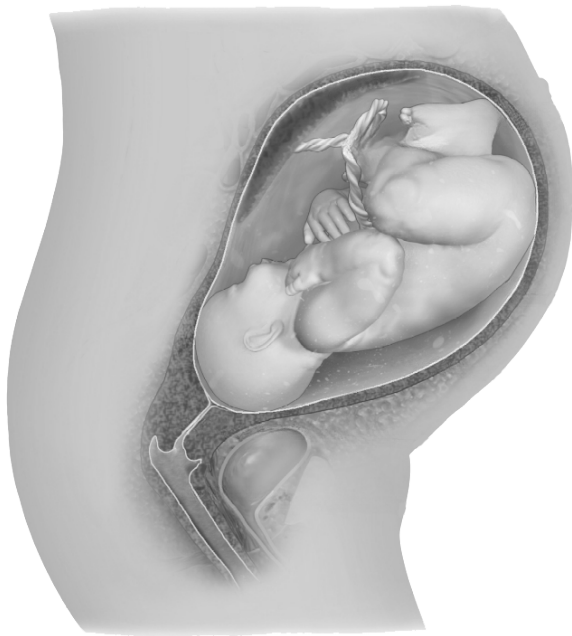

feto nell'utero  
(bianco/nero)



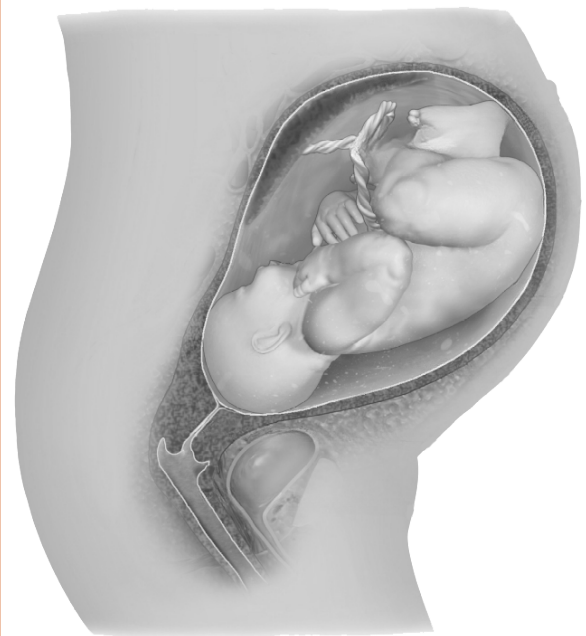

feto nell'utero  
(bianco/nero)



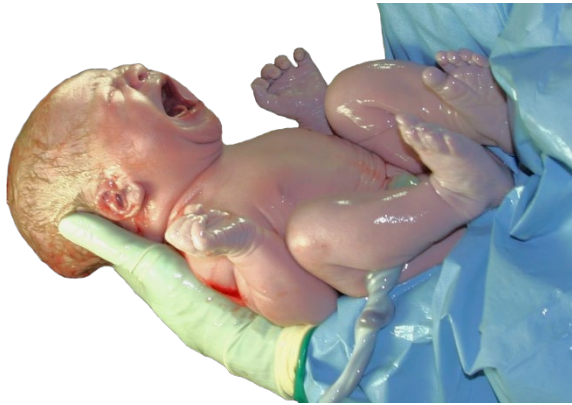

neonato



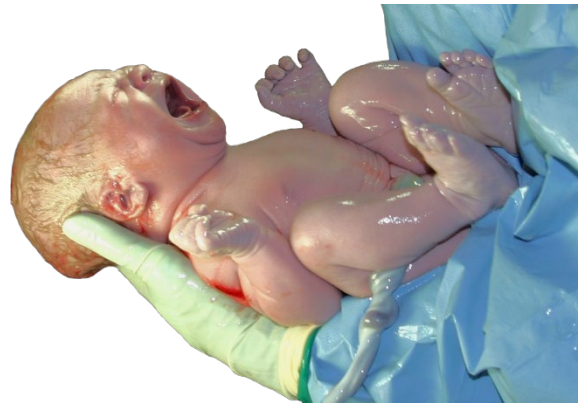

neonato



bambino un po'  
più grande



bambino un po'  
più grande

## Quellen

[A Pregnant Woman in Long Dress Standing on Green Grass Field · Free Stock Photo \(pexels.com\)](#)

[BruceBlas](#). When using this image in external sources it can be cited as: Blausen.com staff (2014).

"[Medical gallery of Blausen Medical 2014](#)". WikiJournal of Medicine 1

(2). DOI:[10.15347/wjm/2014.010](#). ISSN [2002-4436](#)., [Blausen 0747 Pregnancy](#), Bild gedreht, Beschriftung entfernt, schwarz/weiß eingefärbt, einzelne anatomische Teile farbig draufgelegt, [CC BY 3.0](#)

Ernest F, [HumanNewborn](#), Hintergrund teilweise entfernt, [CC BY-SA 3.0](#)

[Foto zum Thema baby in blauen unterteilen, die auf weißer oberfläche liegen – Kostenloses Bild zu Grau auf Unsplash](#)