das Herz



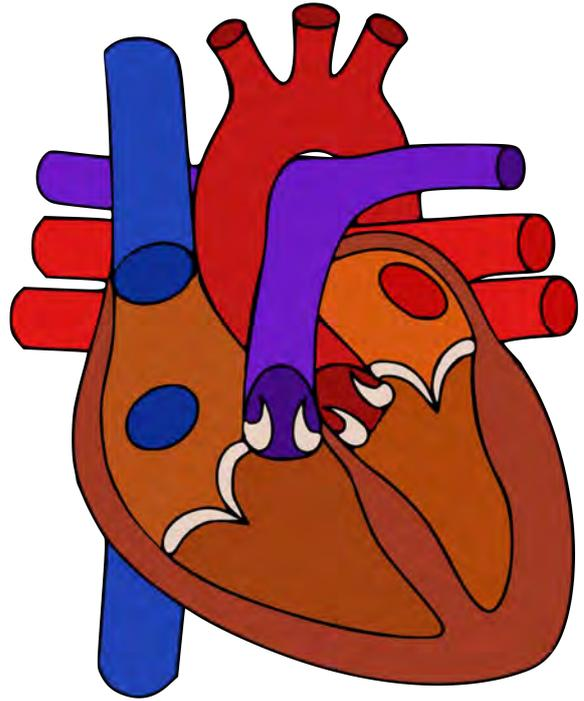

das Herz



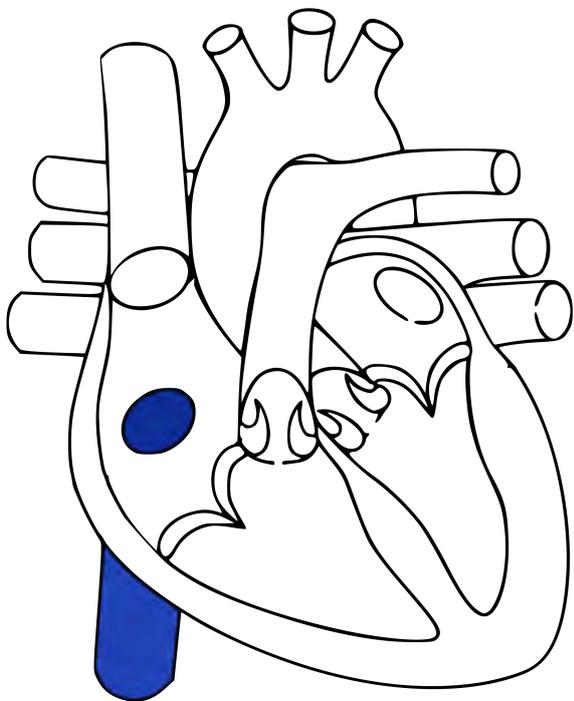

untere Hohlvene



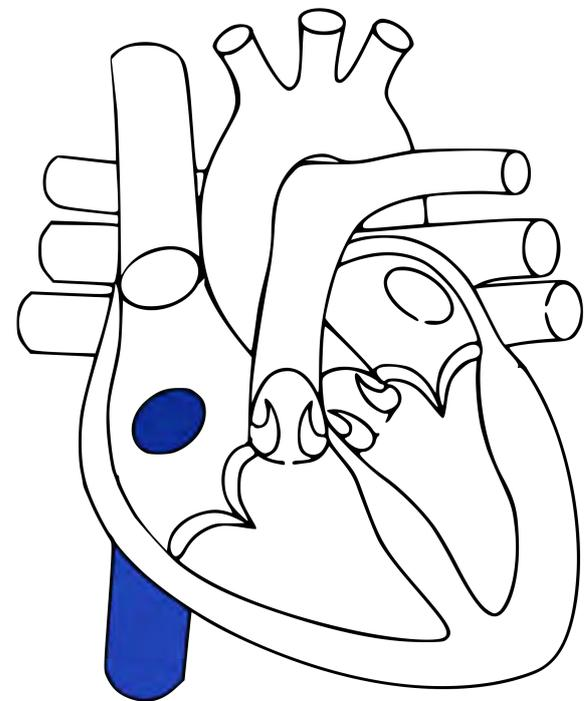

untere Hohlvene



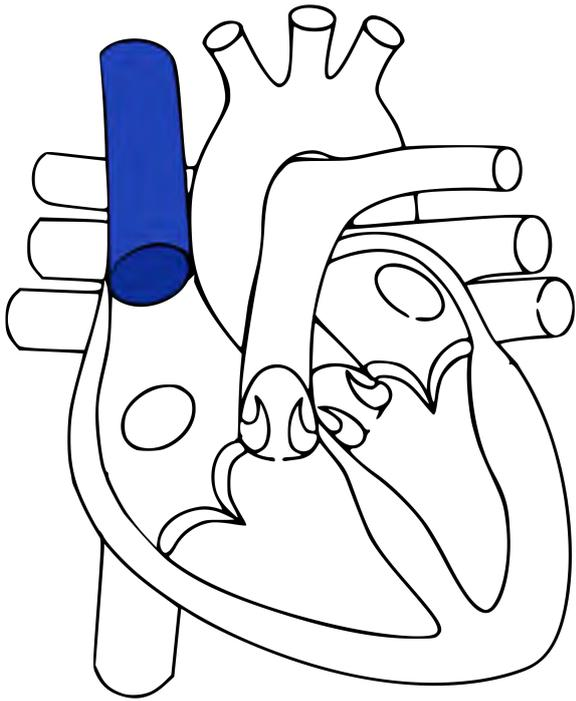

obere Hohlvene



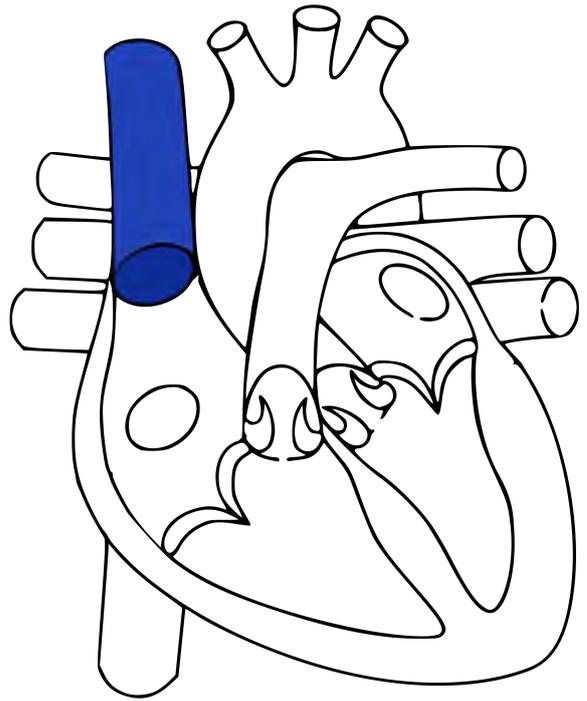

obere Hohlvene



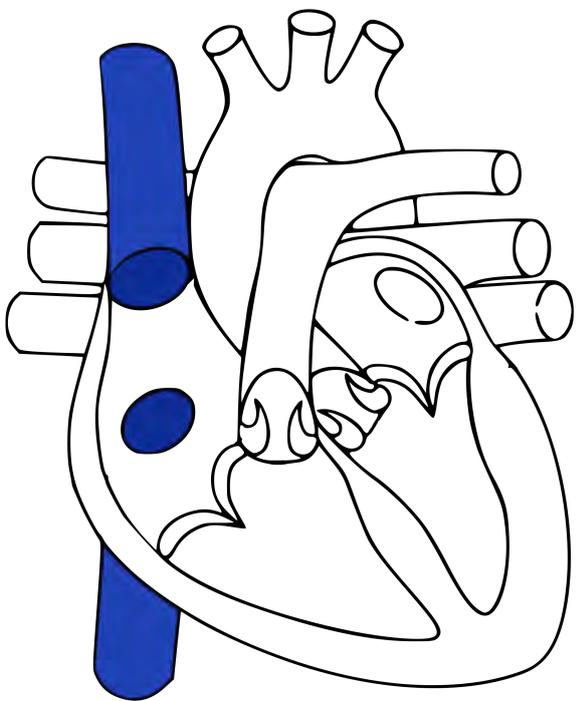

Hohlvenen



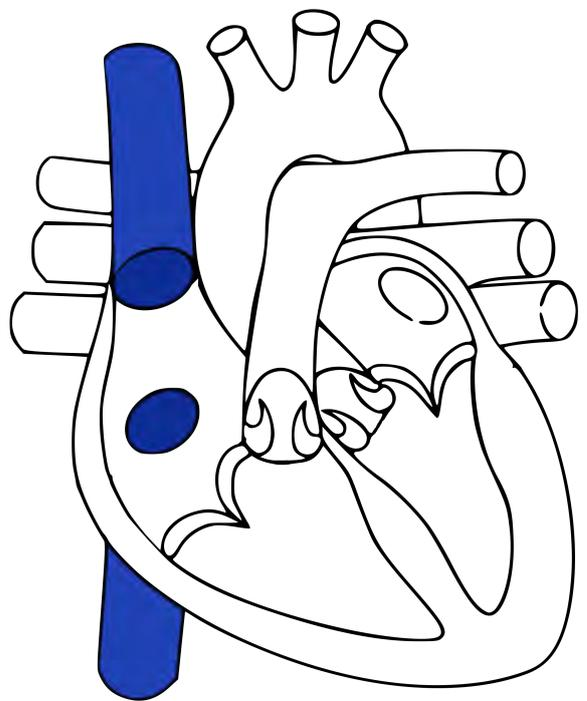

Hohlvenen



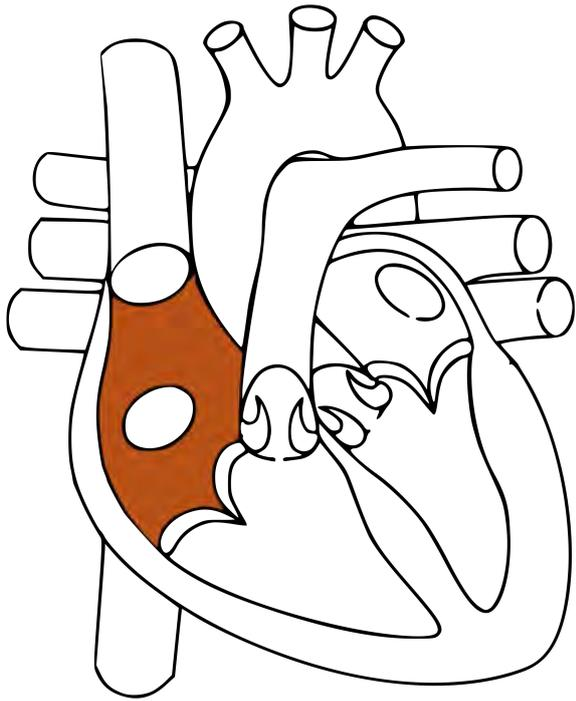

rechter Vorhof



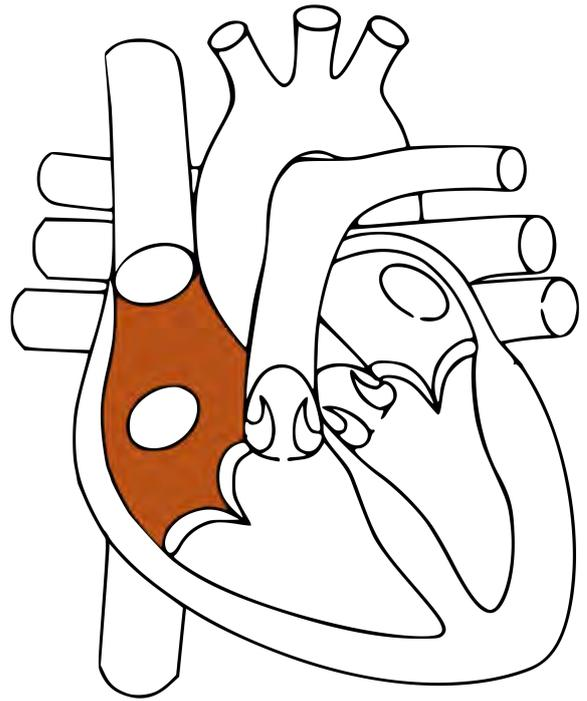

rechter Vorhof



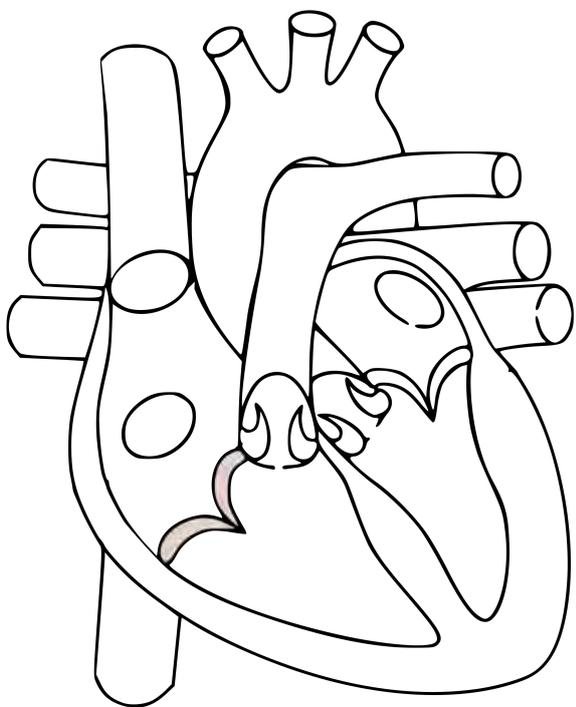

Trikuspidalklappe



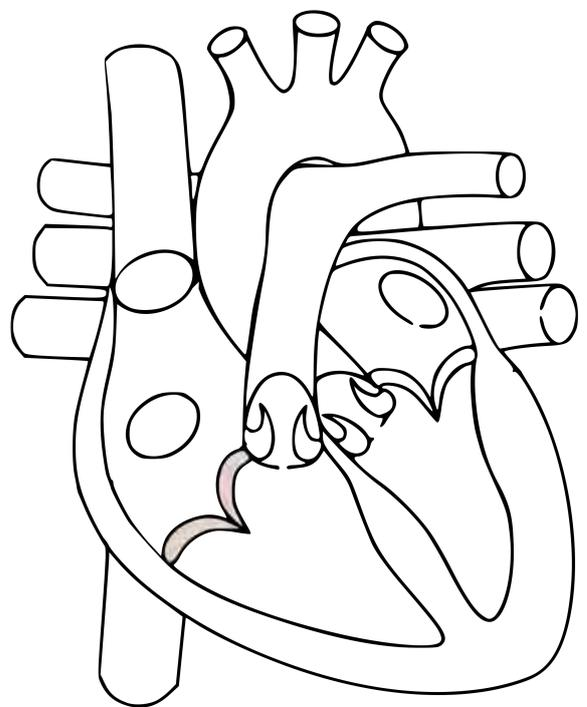

Trikuspidalklappe



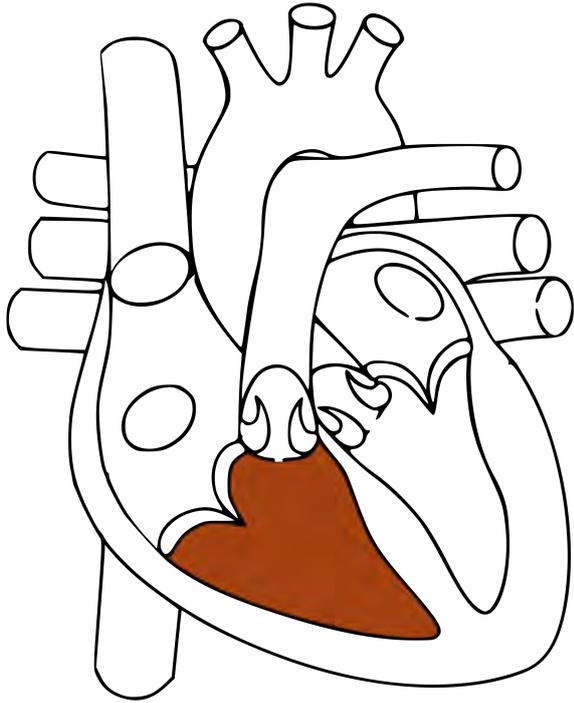

rechte Kammer



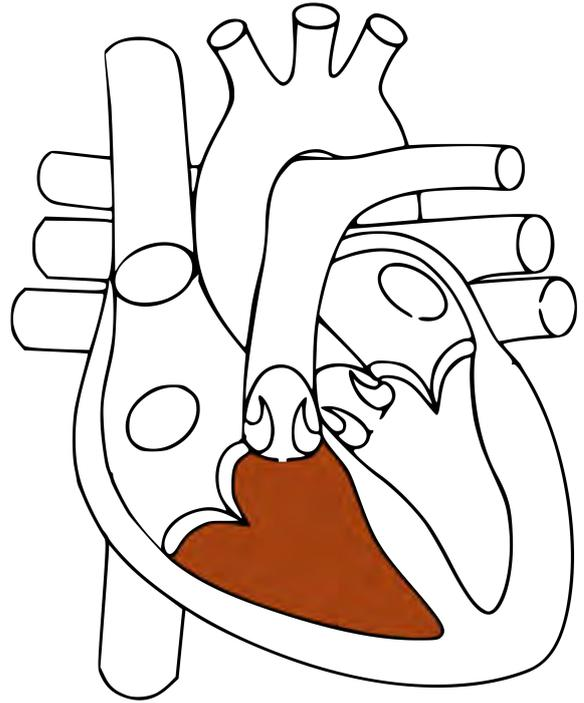

rechte Kammer



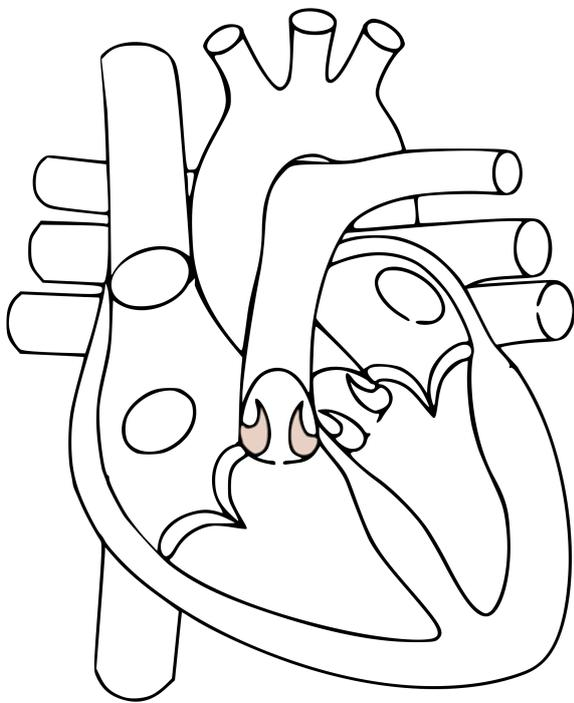

Pulmonalklappe



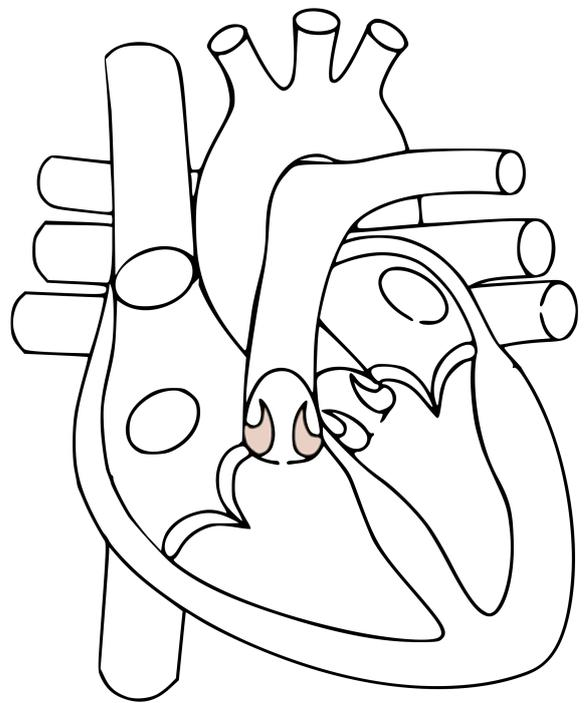

Pulmonalklappe



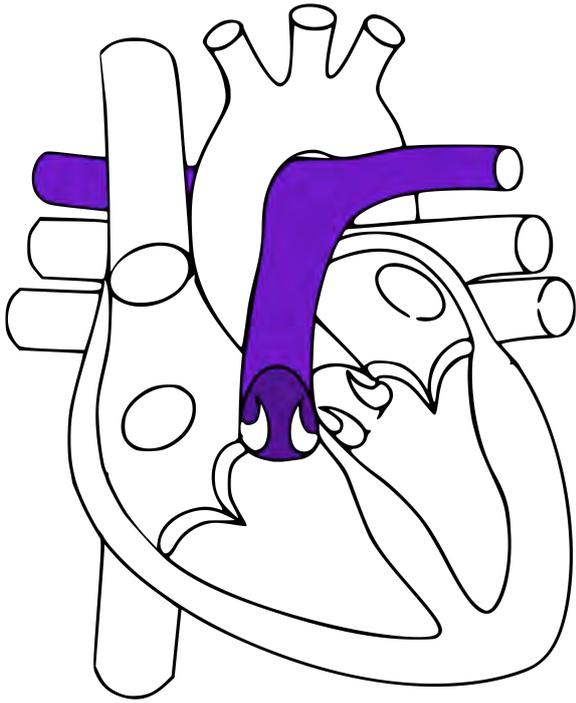

Lungenarterie



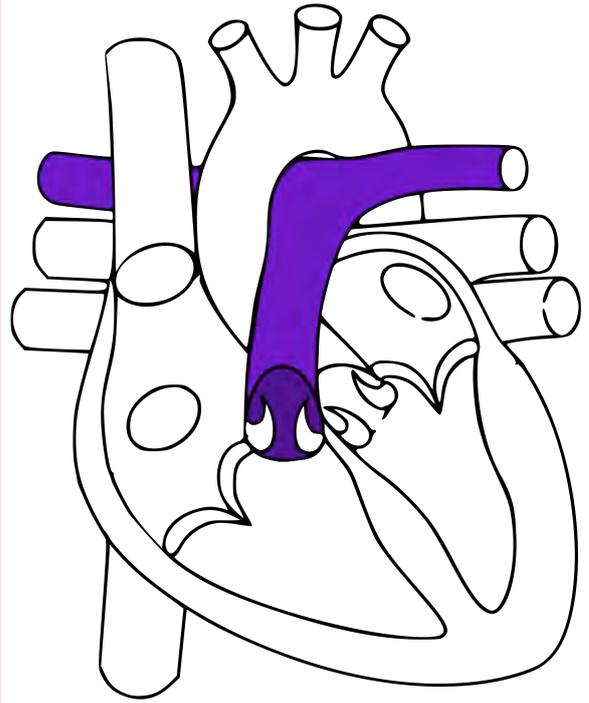

Lungenarterie



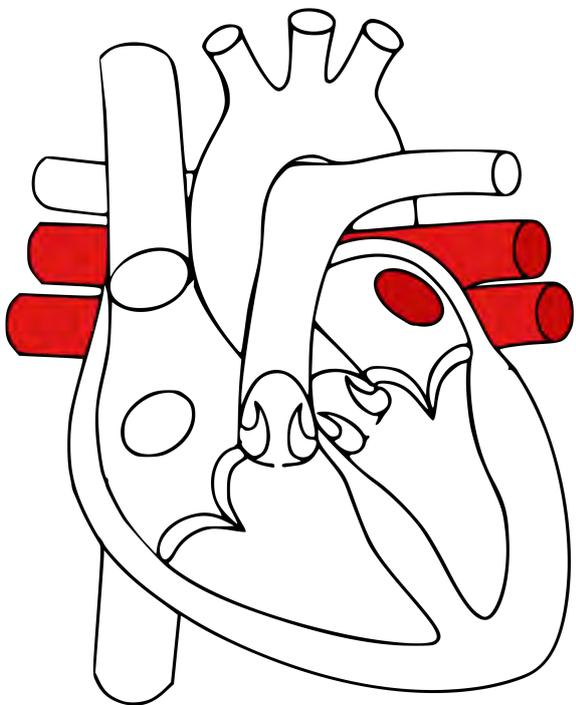

Lungenvene



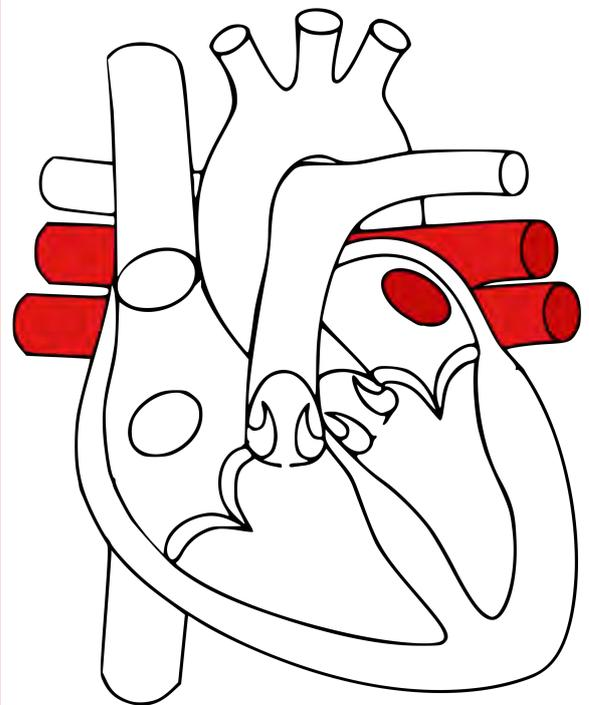

Lungenvene



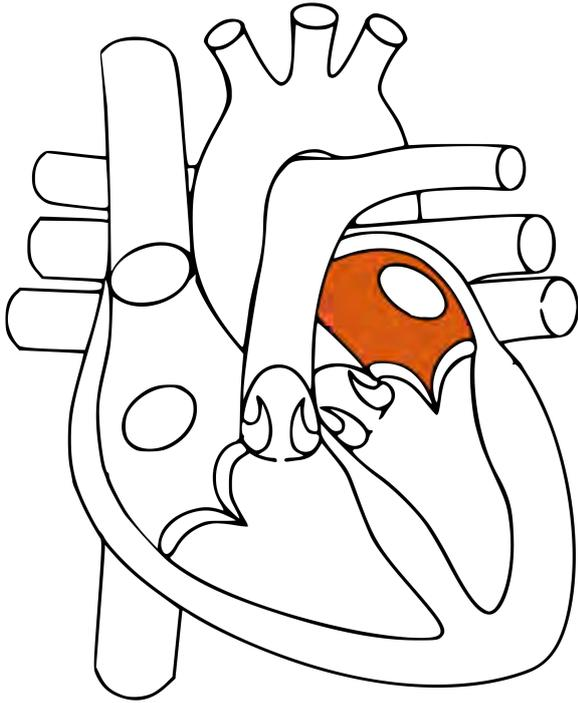

linker Vorhof



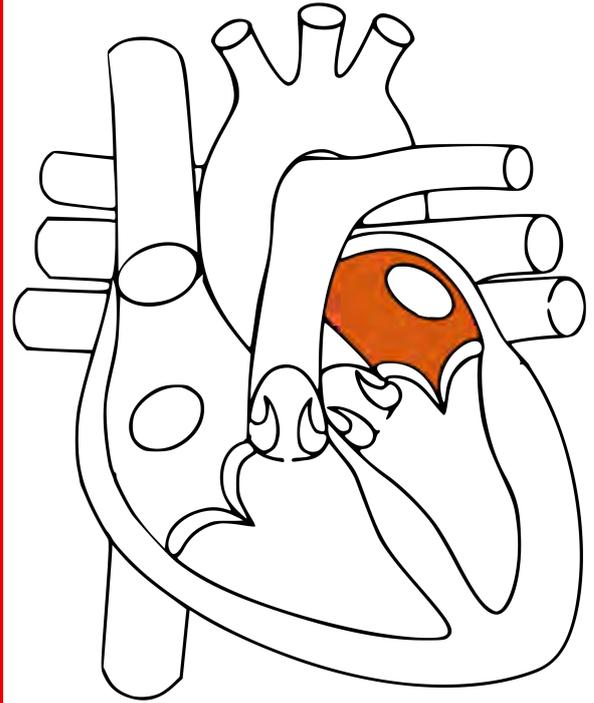

linker Vorhof



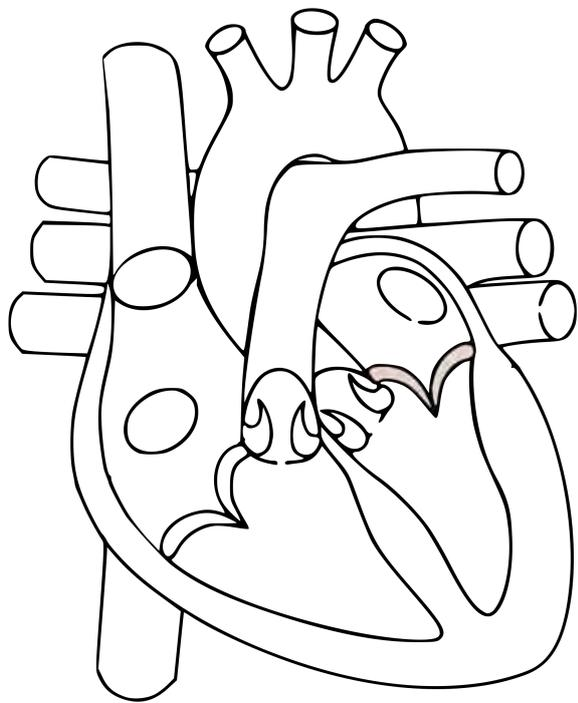

Mitralklappe



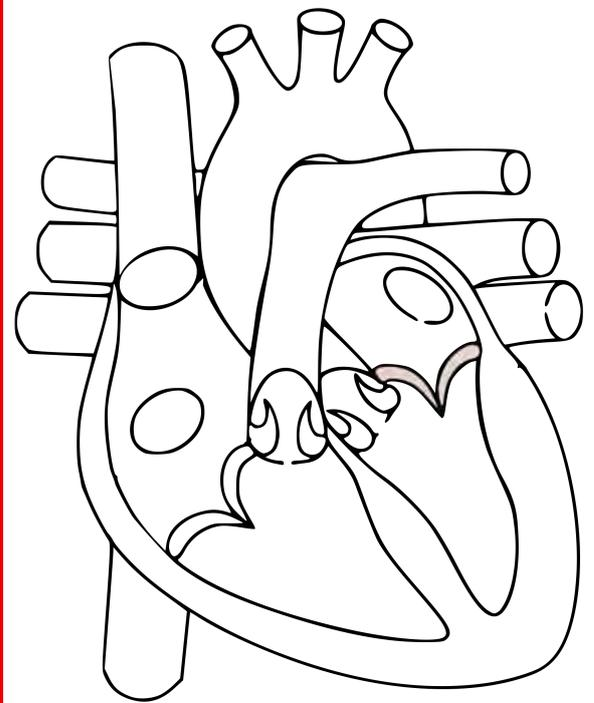

Mitralklappe



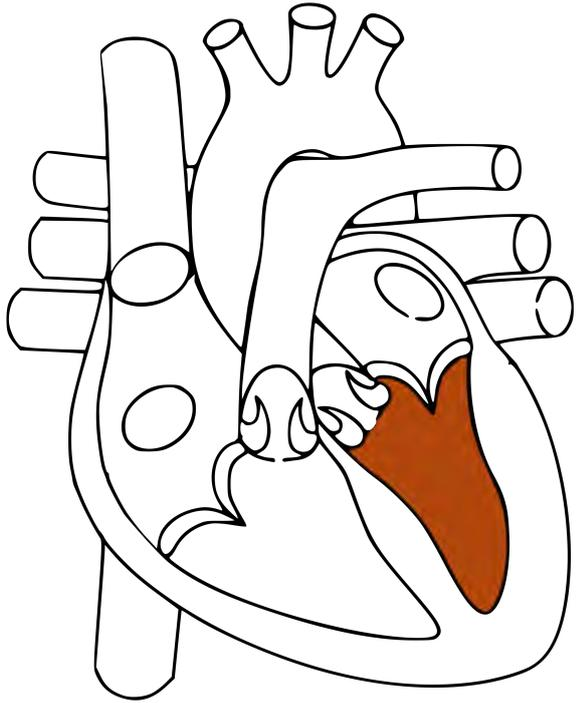

rechte Kammer



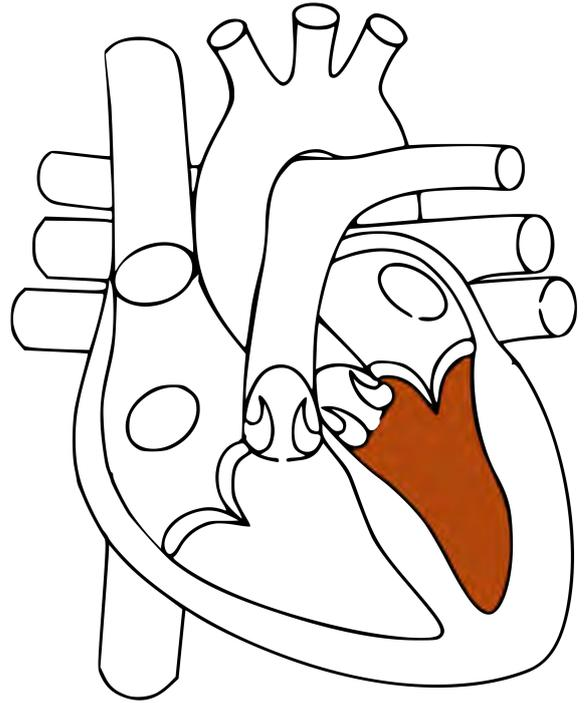

rechte Kammer



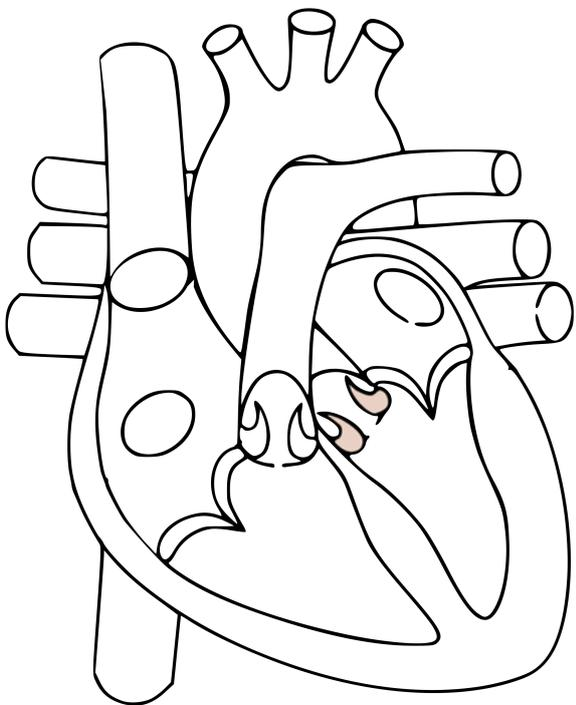

Aortenklappe



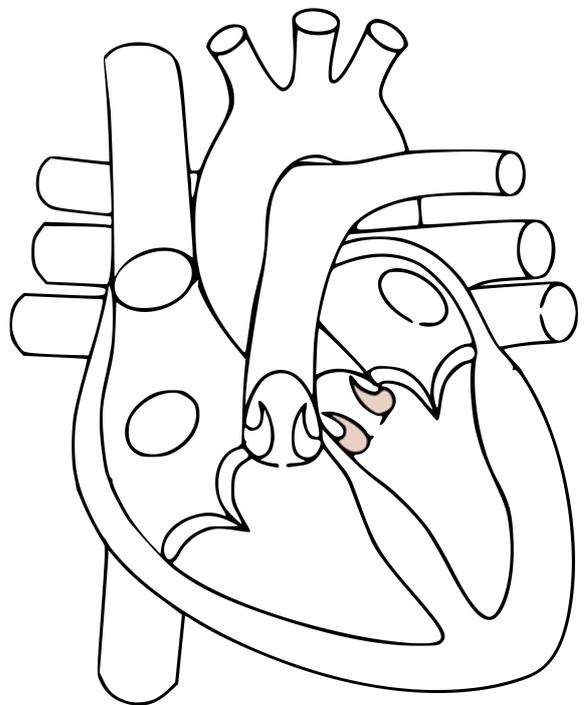

Aortenklappe



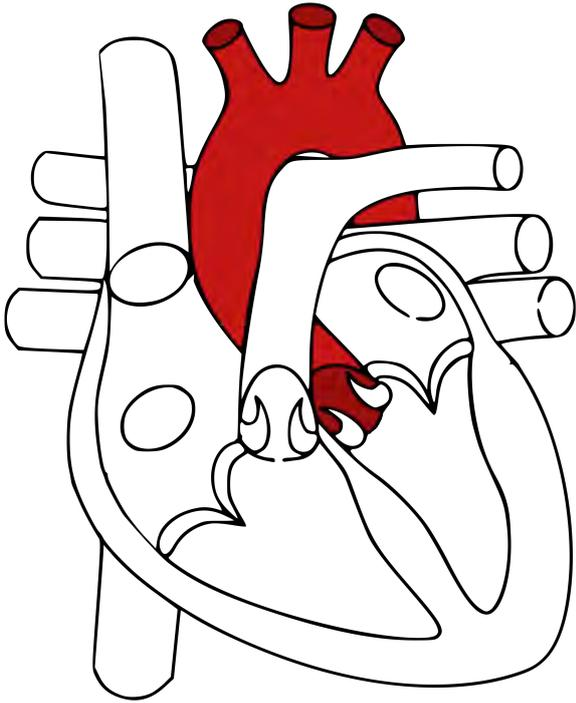

Aorta



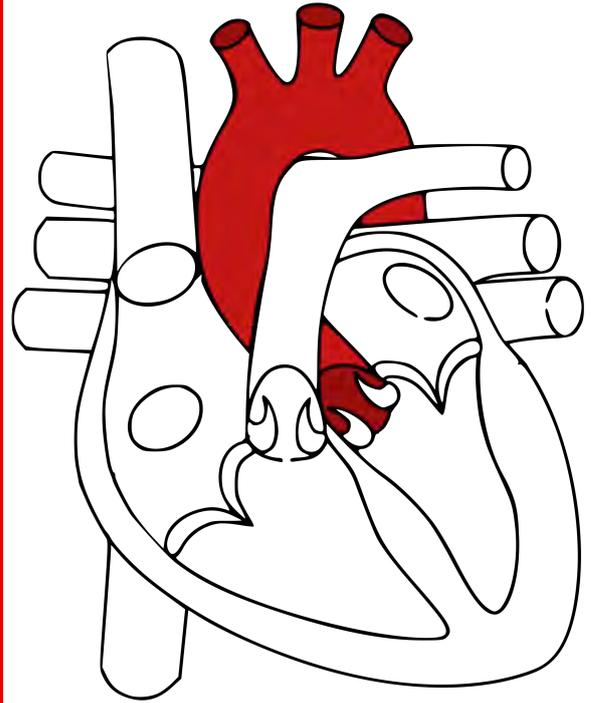

Aorta



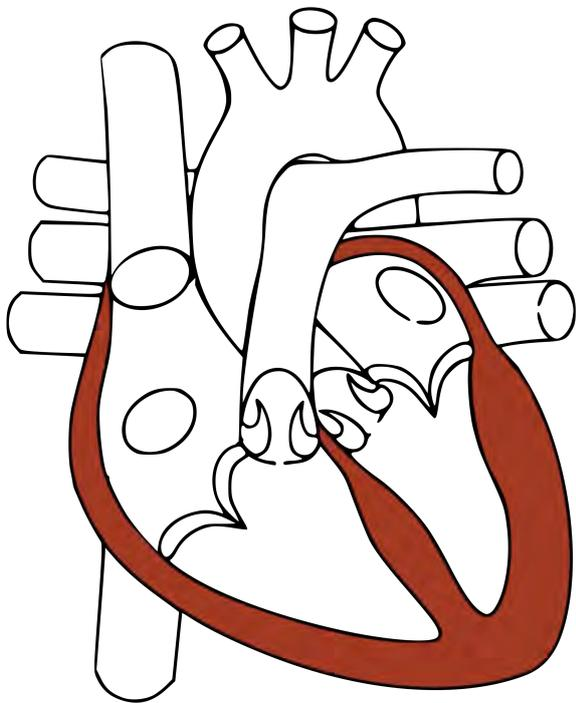

Herzmuskel



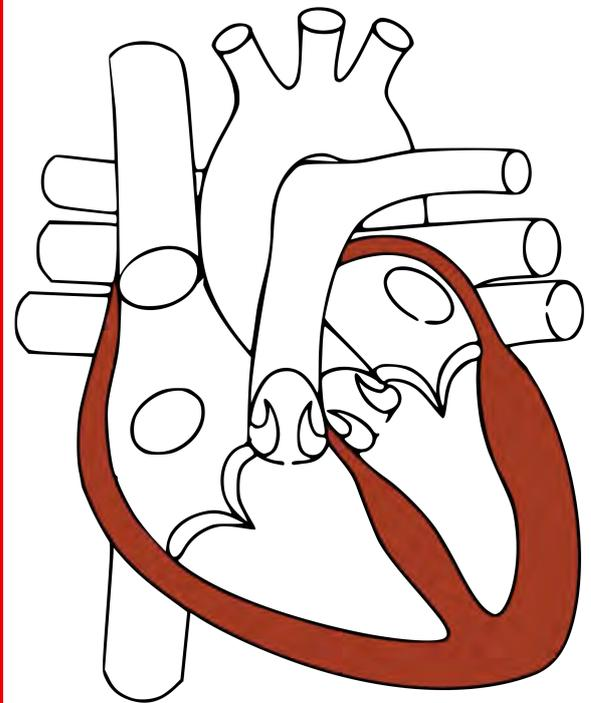

Herzmuskel