molar



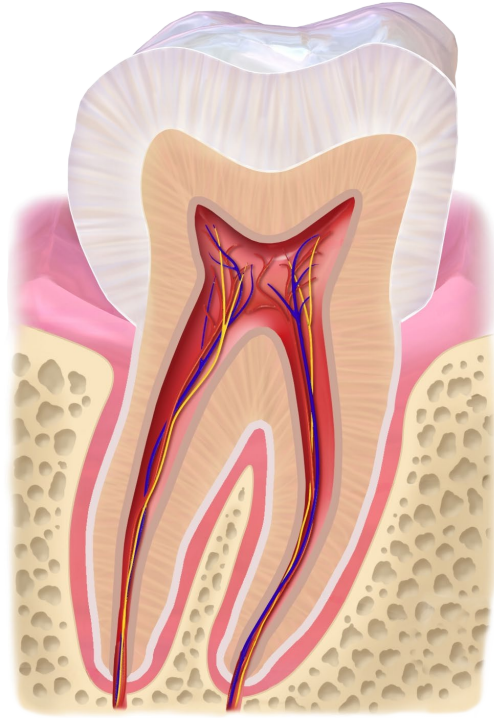

molar



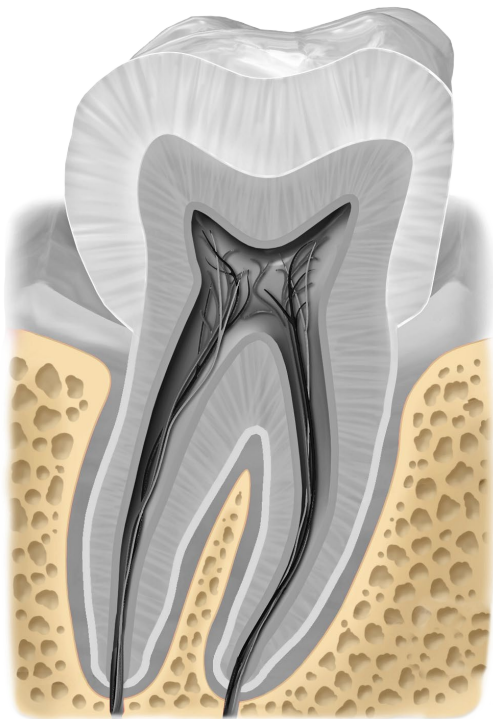

hueso



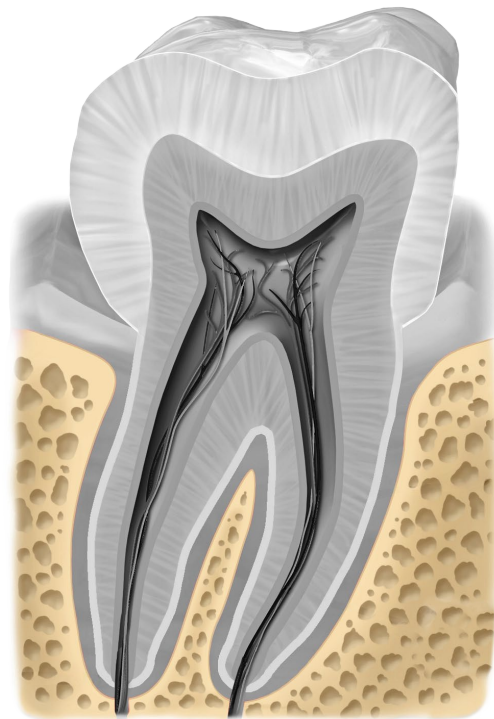

hueso



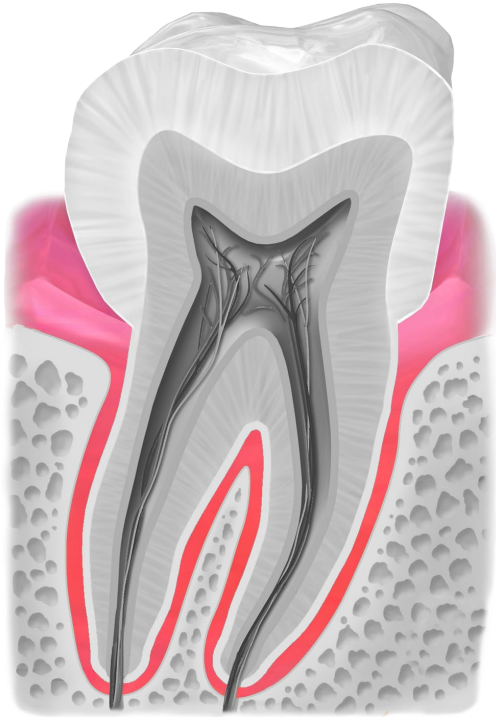

encías



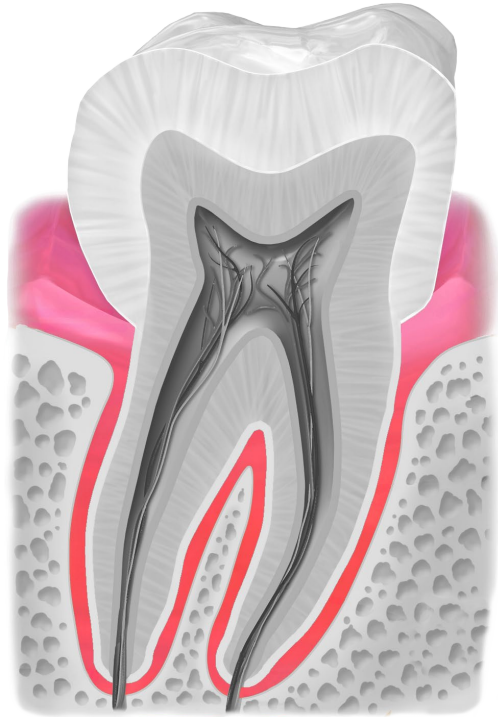

encías



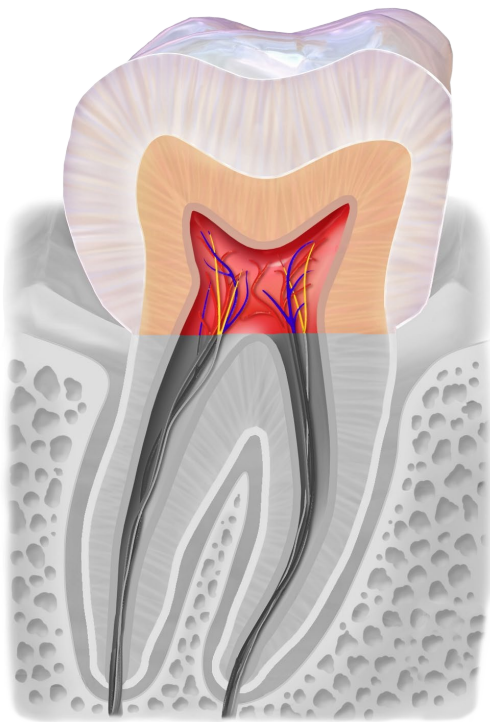

corona



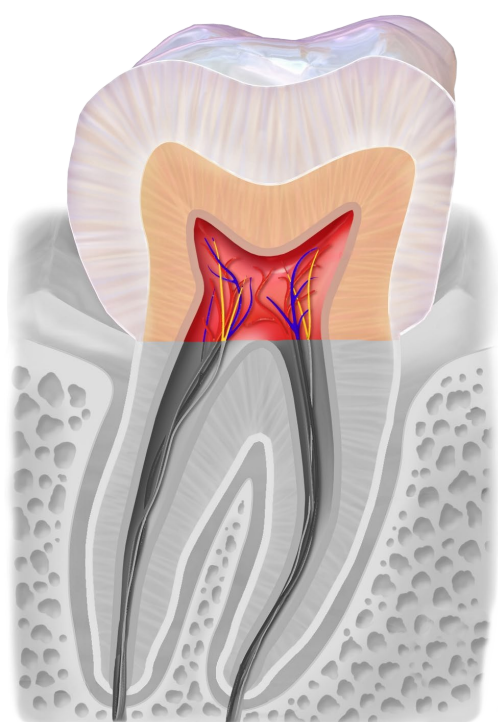

corona



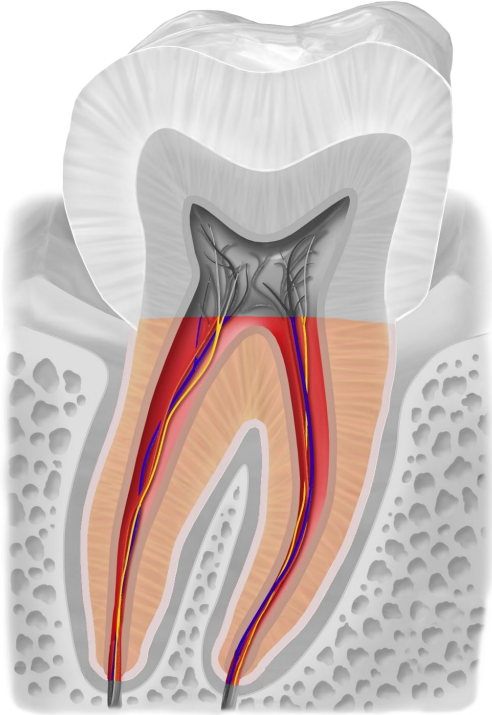

raíz



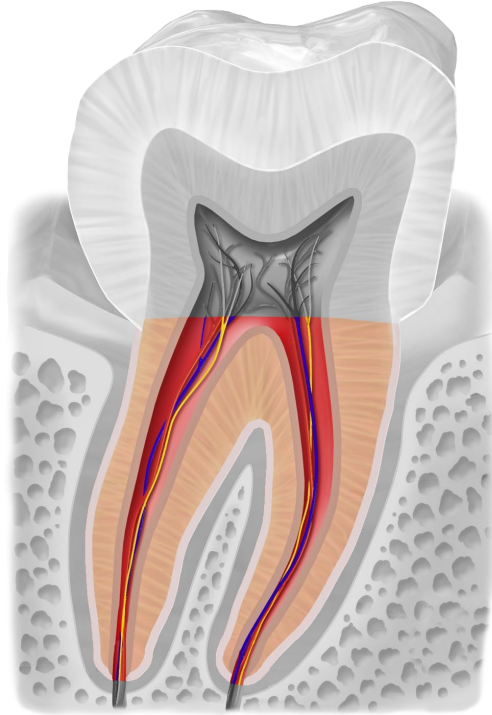

raíz



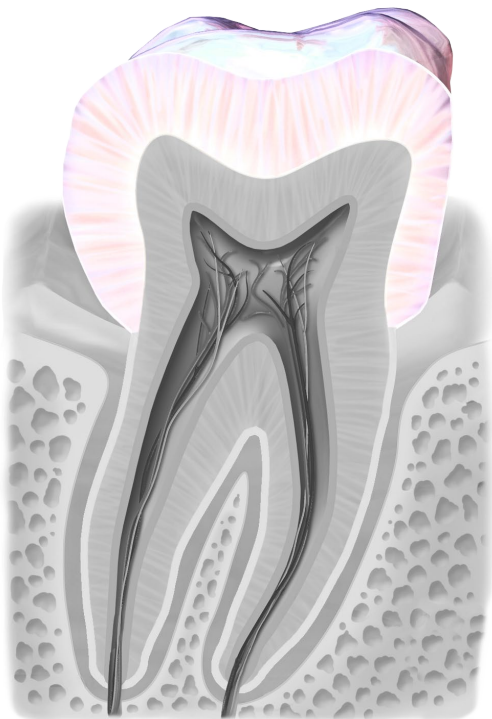

esmalte



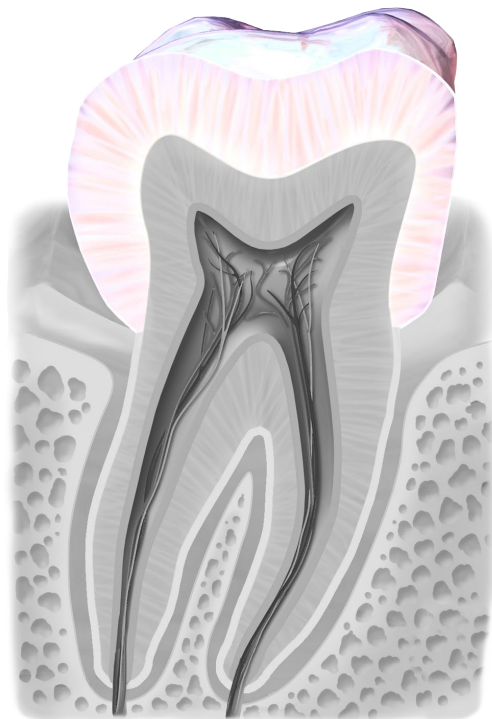

esmalte



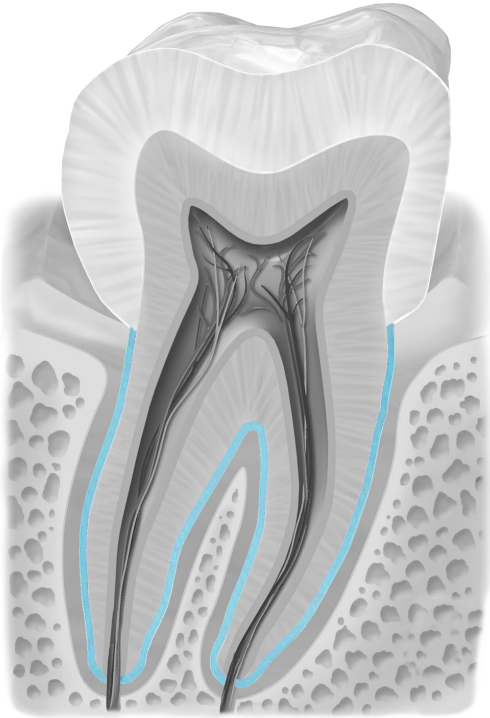

cemento



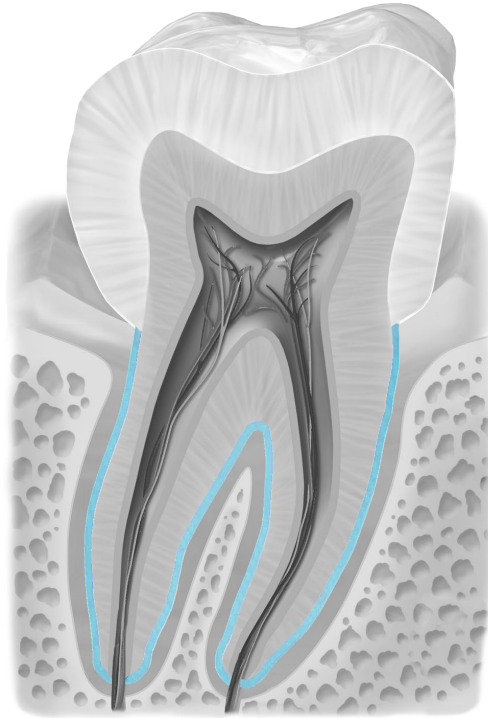

cemento



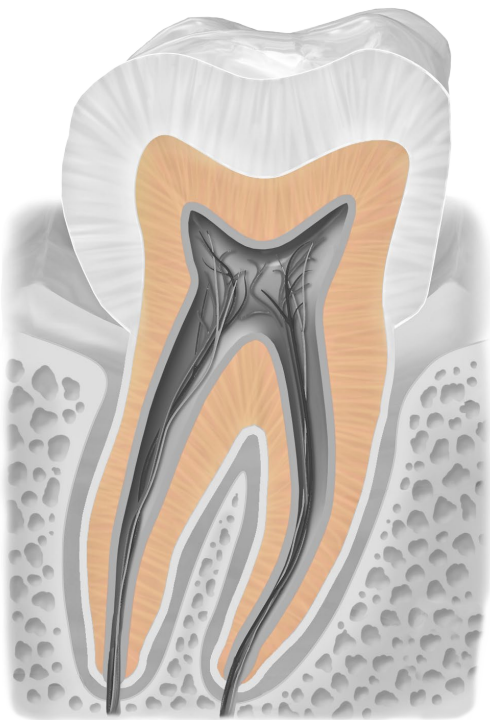

dentina



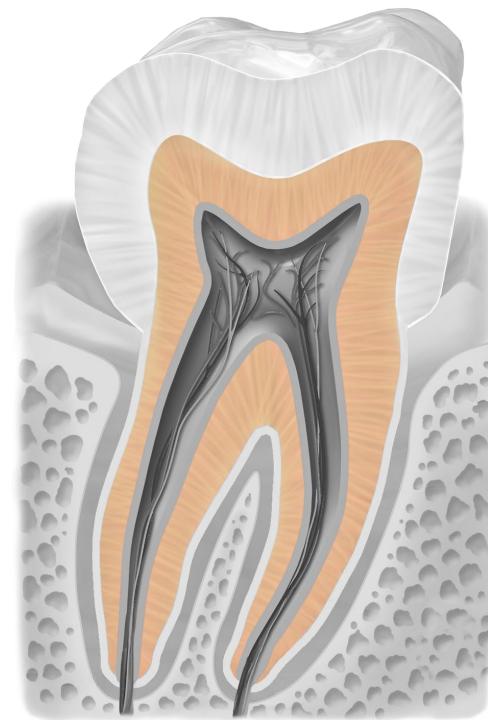

dentina



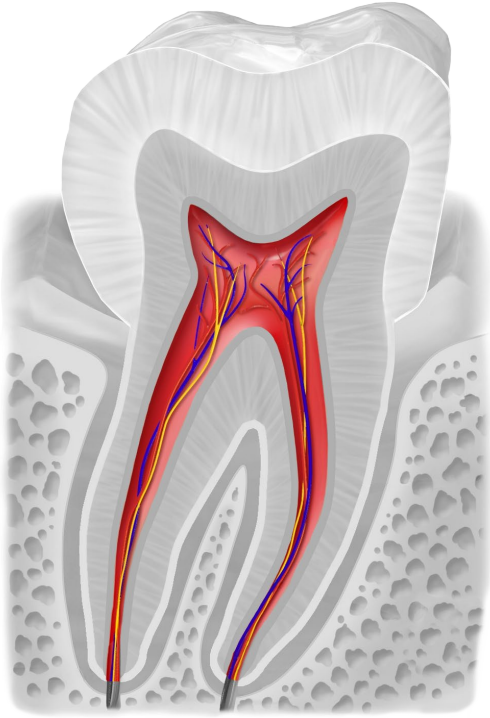

pulpa con vasos
sanguíneos y nervios



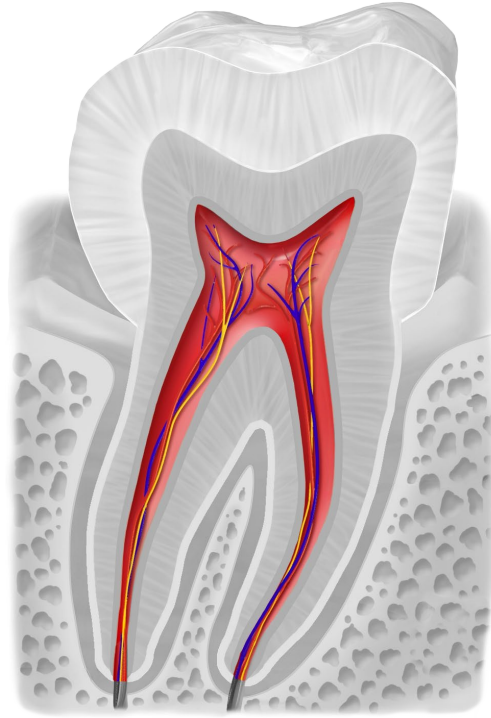

pulpa con vasos
sanguíneos y nervios



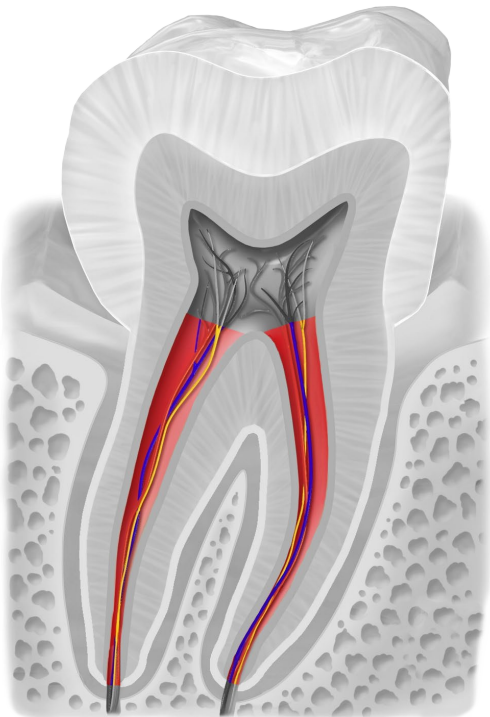

conducto radicular



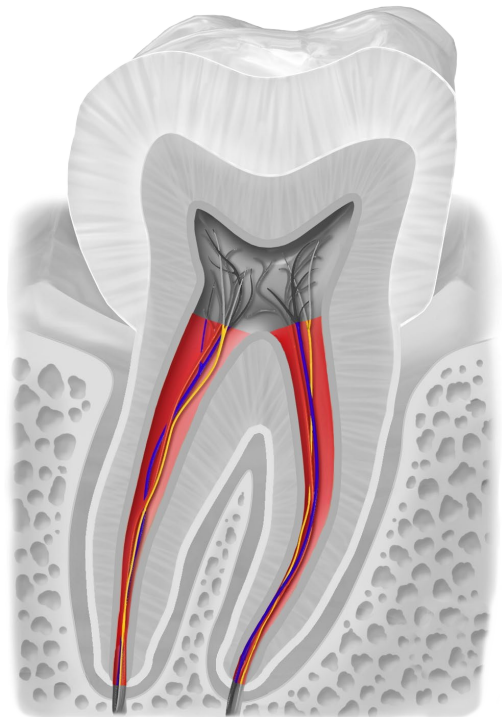

conducto radicular



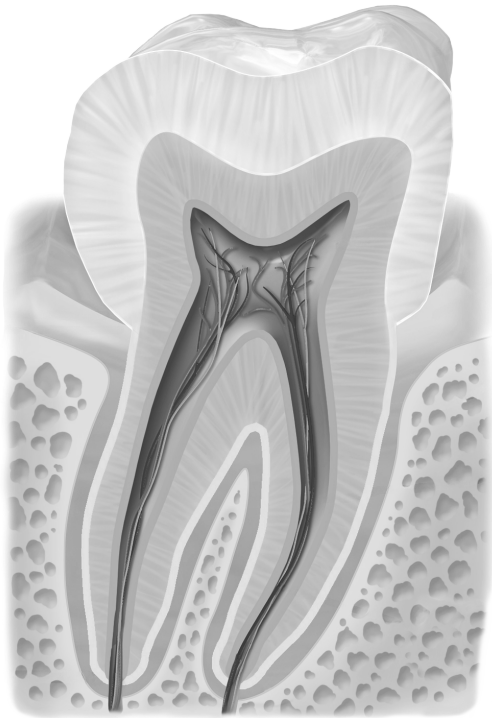

diente blanco/negro



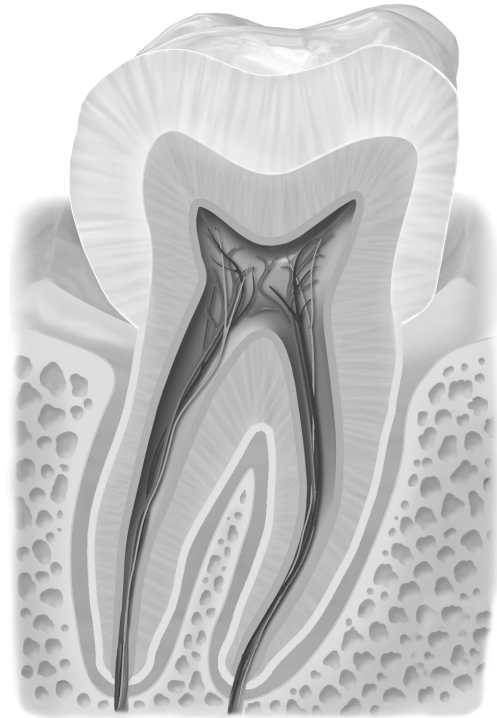

diente blanco/negro



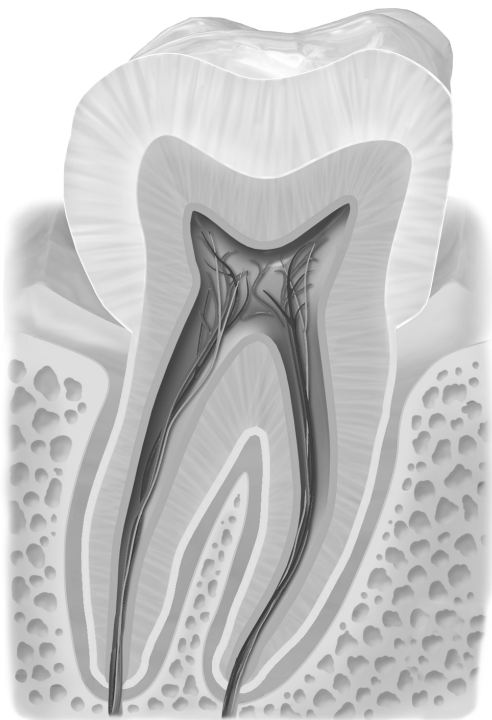

diente blanco/negro



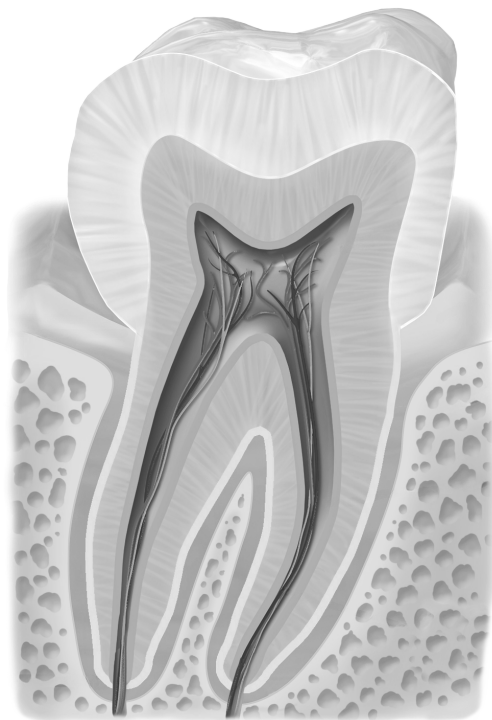

diente blanco/negro

Quellen

[BruceBlau](#). When using this image in external sources it can be cited as: Blausen.com staff (2014). "[Medical gallery of Blausen Medical 2014](#)". WikiJournal of Medicine 1 (2). [DOI:10.15347/wjm/2014.010](#). [ISSN 2002-4436](#)., [Blausen 0863 ToothAnatomy 02](#), Beschriftung entfernt, Zahn schwarz/weiß eingefärbt und einzelne anatomische Teile farbig draufgelegt, [CC BY 3.0](#)