pie humano



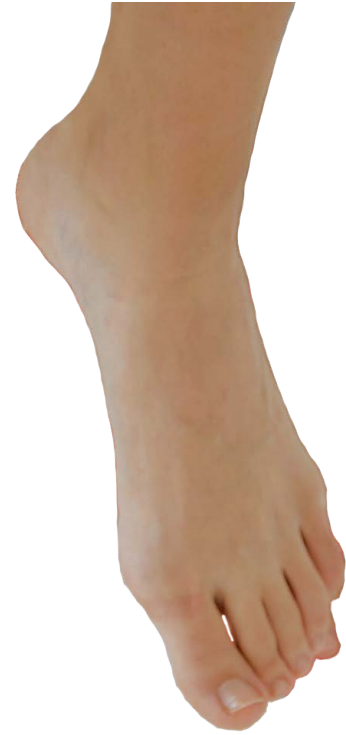

pie humano



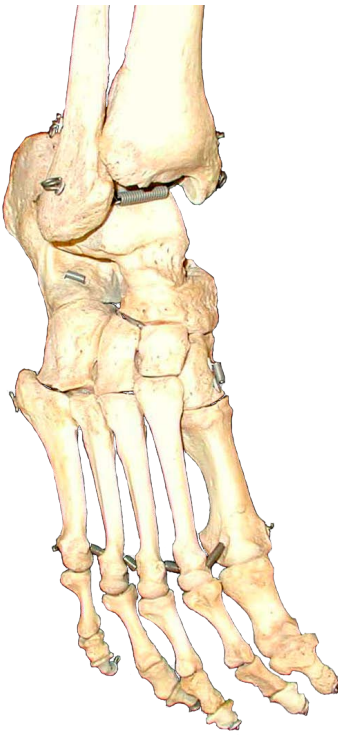

esqueleto del pie



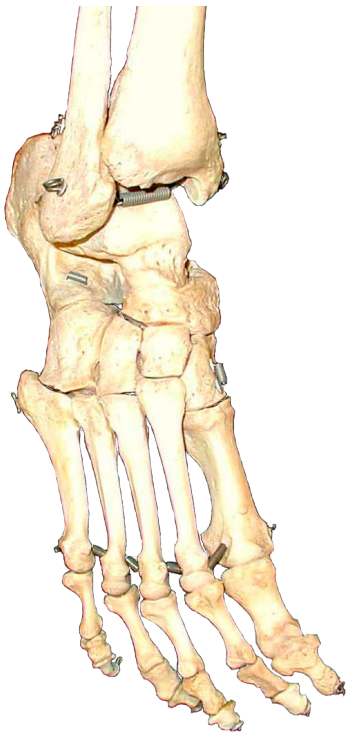

esqueleto del pie



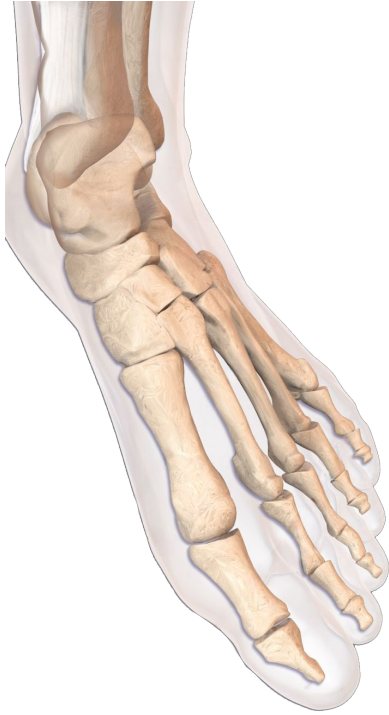

esquema huesos del pie



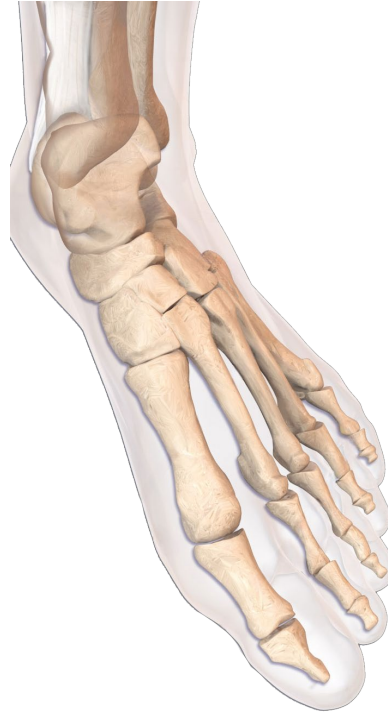

esquema huesos del pie



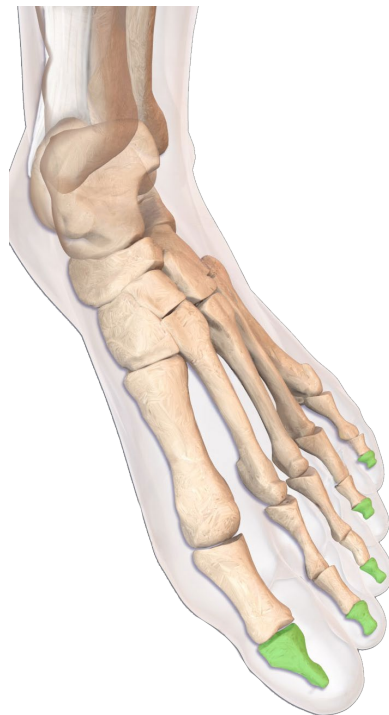

falanges distales



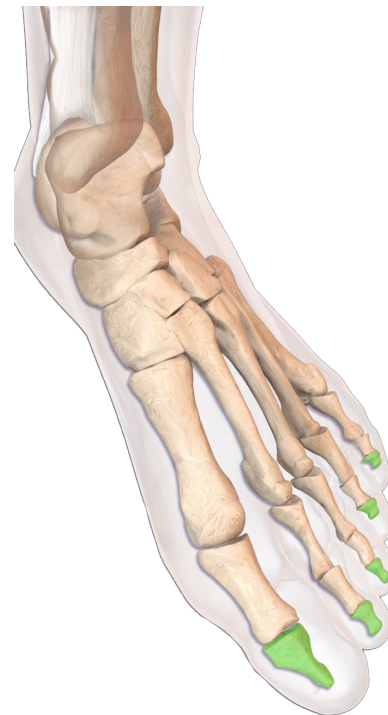

falanges distales



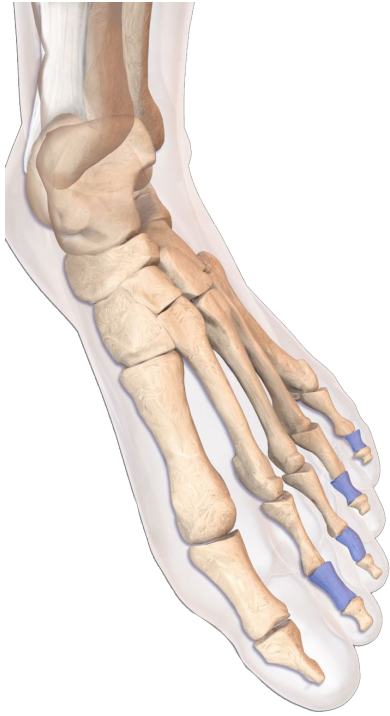

**falanges medias**



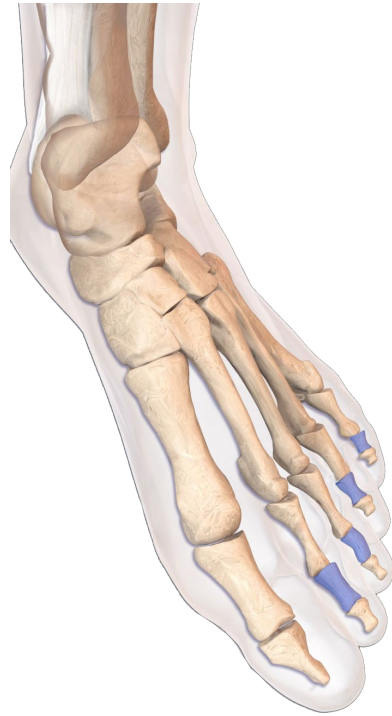

**falanges medias**



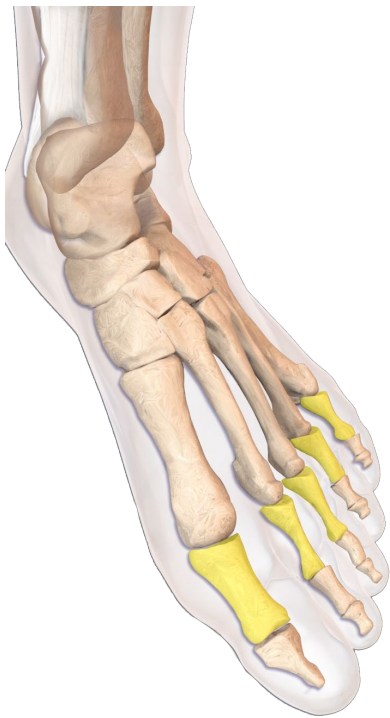

**falanges proximales**



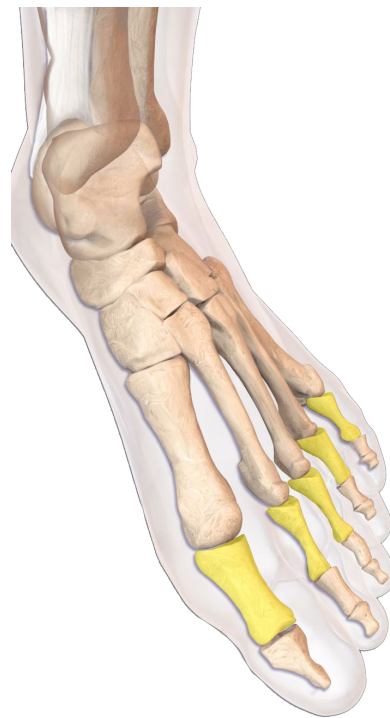

**falanges proximales**



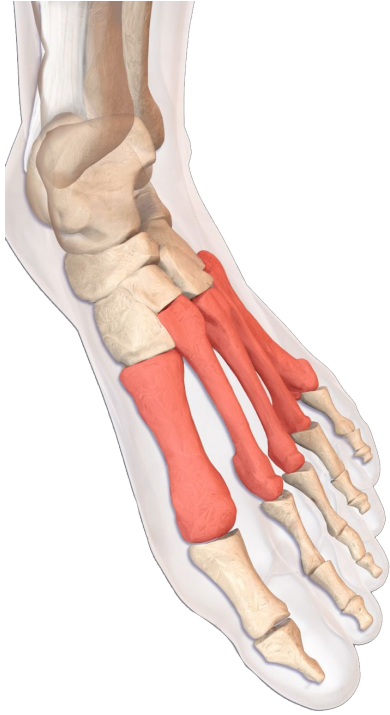

huesos del metatarso



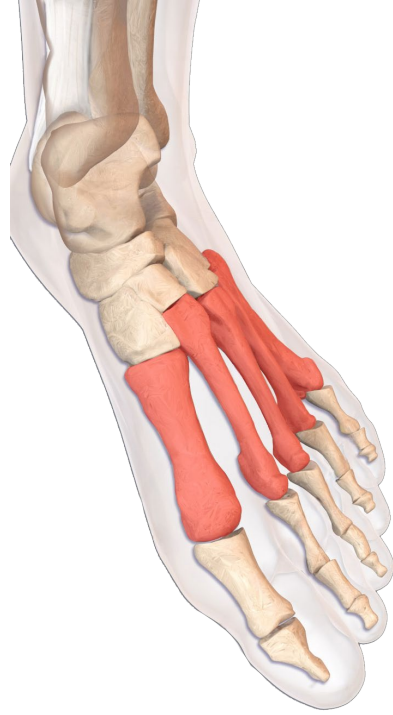

huesos del metatarso



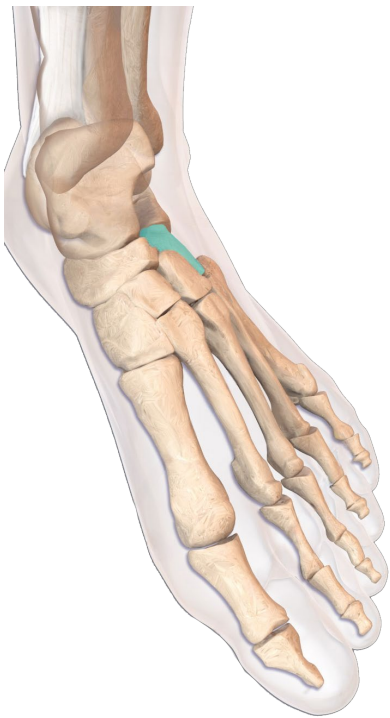

cuboides



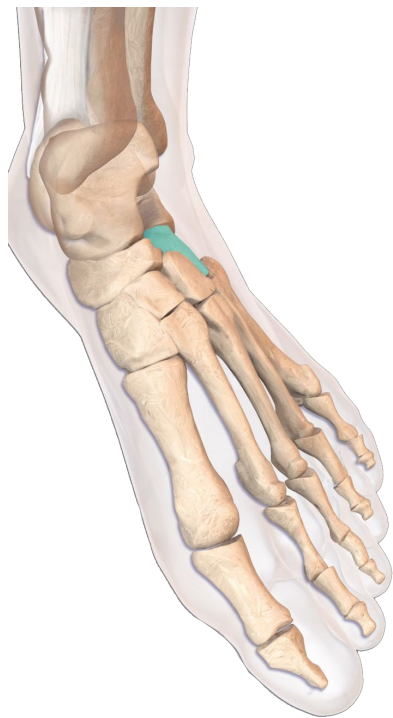

cuboides



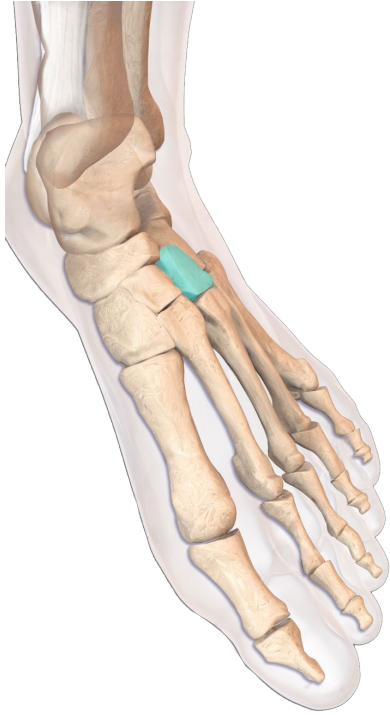

cuneiforme lateral



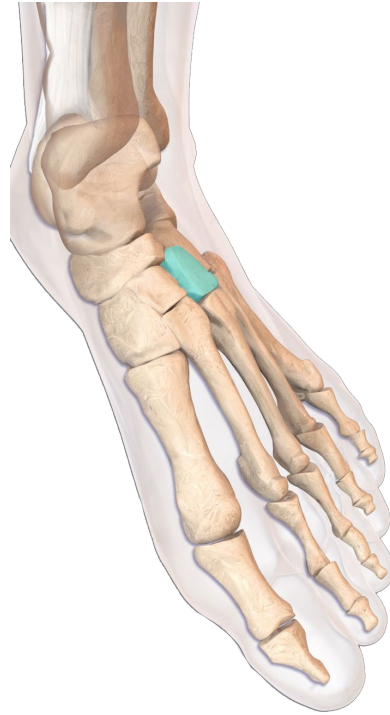

cuneiforme lateral



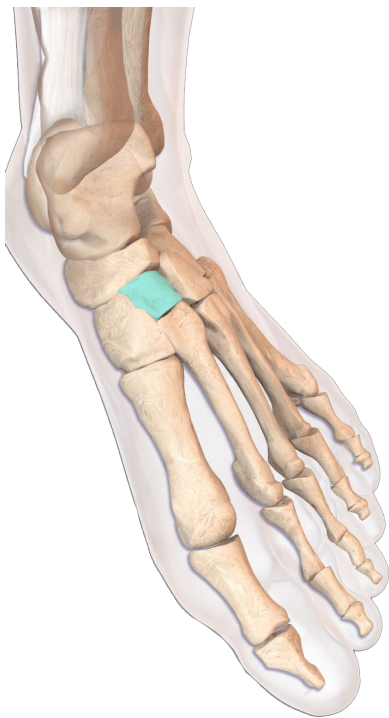

cuneiforme intermedio



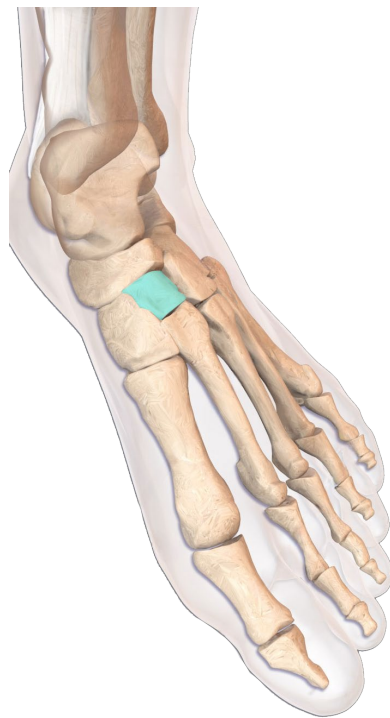

cuneiforme intermedio



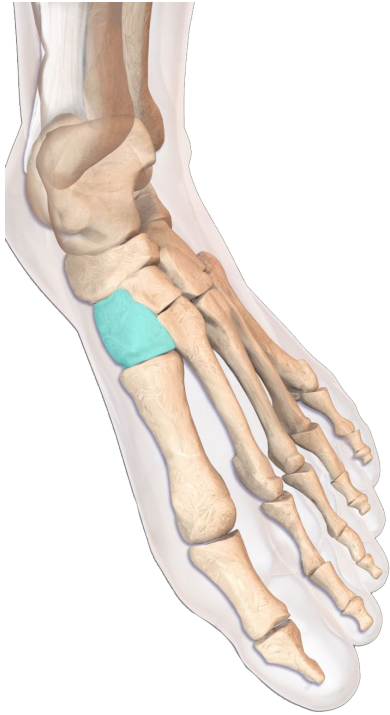

cuneiforme interno



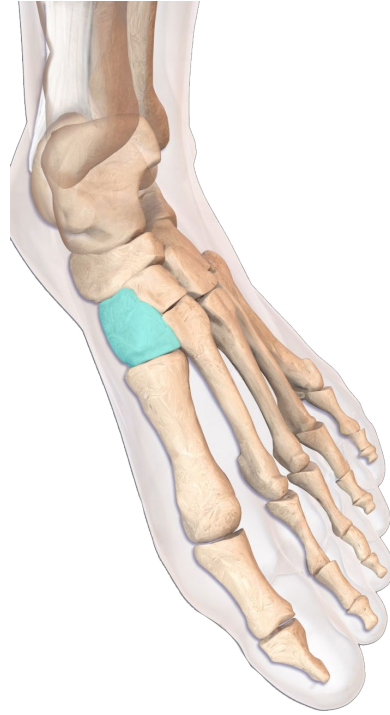

cuneiforme interno



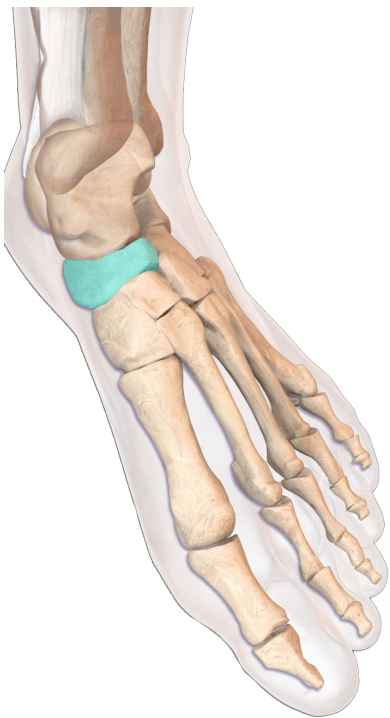

hueso escafoides



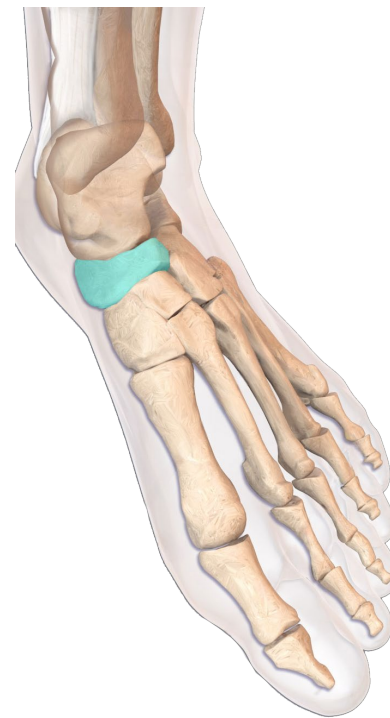

hueso escafoides



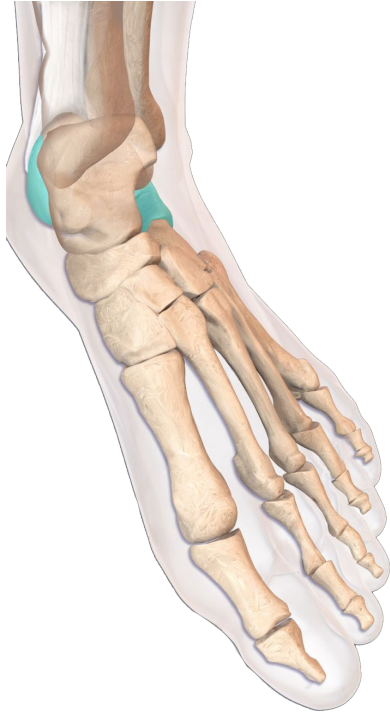

calcáneo



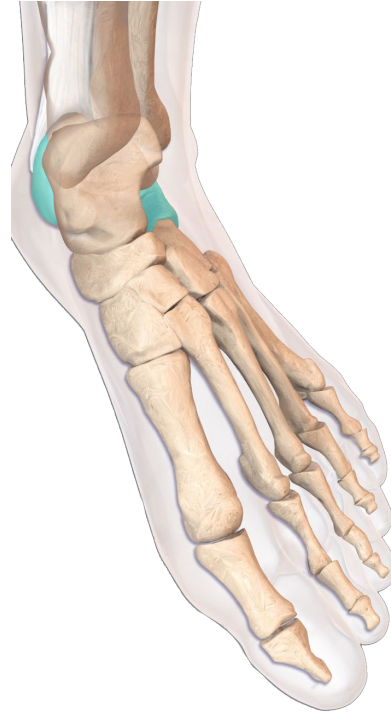

calcáneo



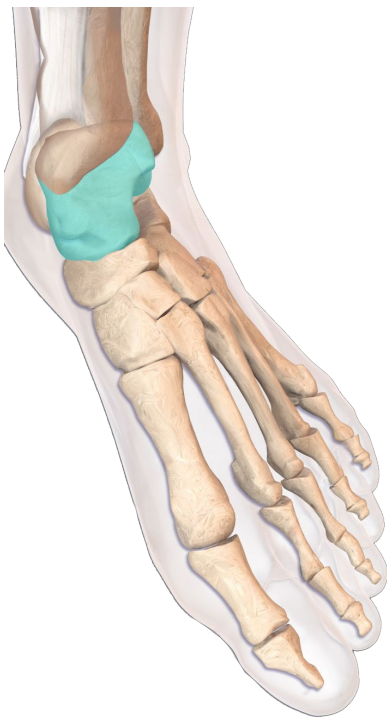

astrágalo



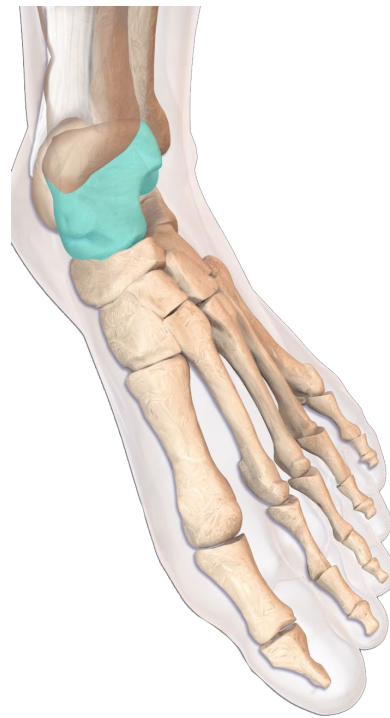

astrágalo

## Quellen

[Person in Blue Denim Jeans Wearing a Red Sandals · Free Stock Photo \(pexels.com\)](#)

User:Raul654, [Foot bones](#), Bild freigestellt und gedreht, [CC BY-SA 3.0](#)

[BruceBlaus](#). When using this image in external sources it can be cited as: Blausen.com staff (2014). "[Medical gallery of Blausen Medical 2014](#)". WikiJournal of Medicine 1 (2). [DOI:10.15347/wjm/2014.010](#). [ISSN 2002-4436](#)., [Blausen 0411 FootAnatomy](#), Bild freigestellt, umgedreht und einzelne anatomische Elemente angefärbt, [CC BY 3.0](#)