

mano humana



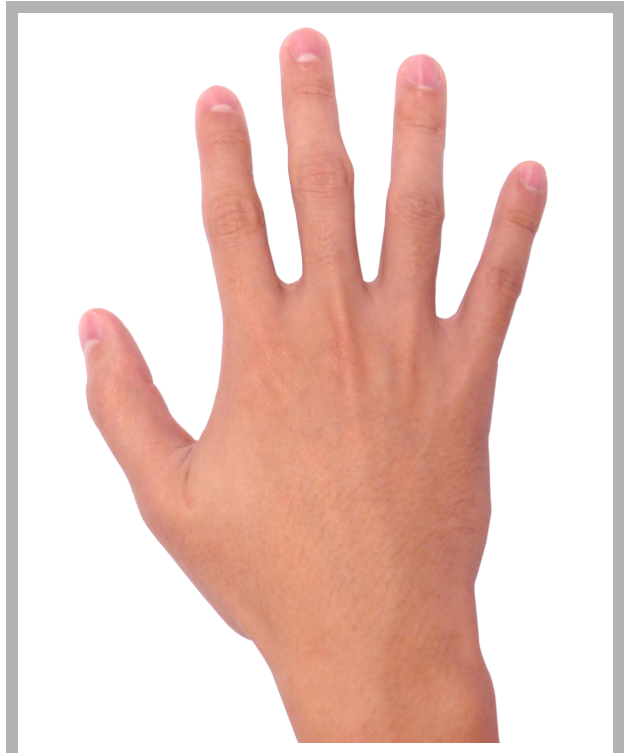

mano humana



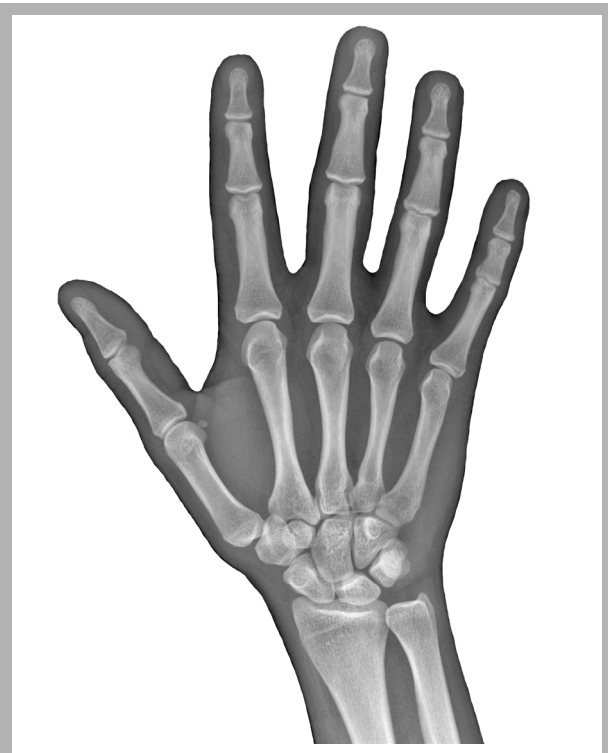

radiografía de la mano derecha



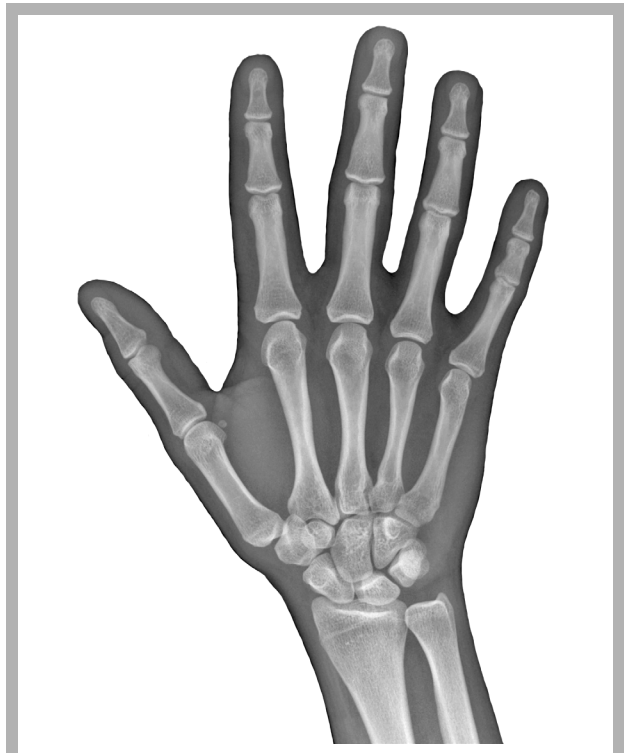

radiografía de la mano derecha



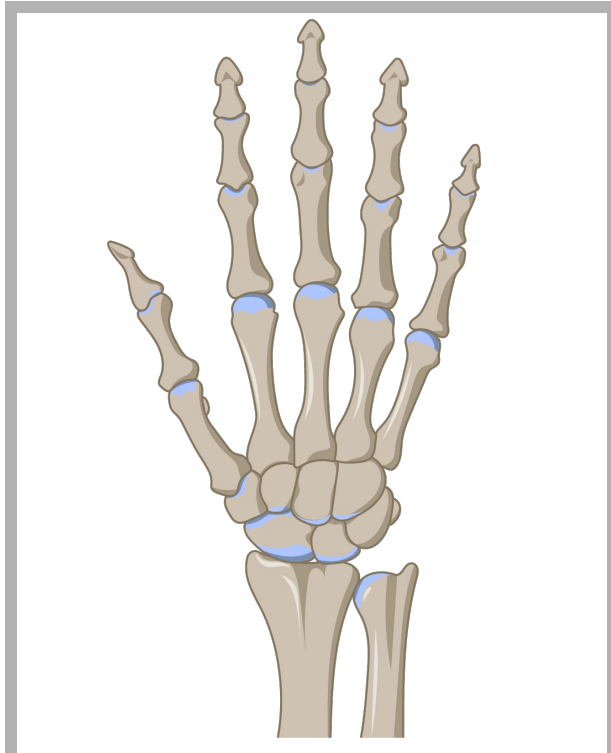

huesos de la mano



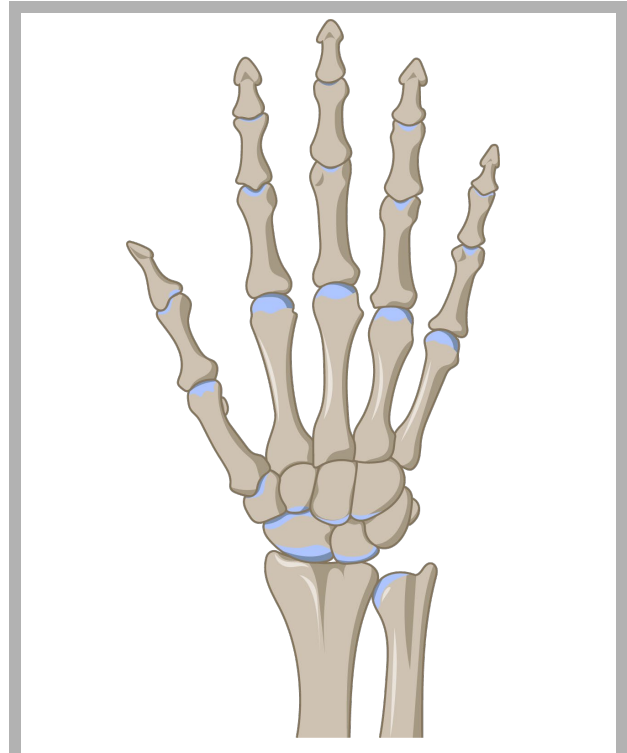

huesos de la mano



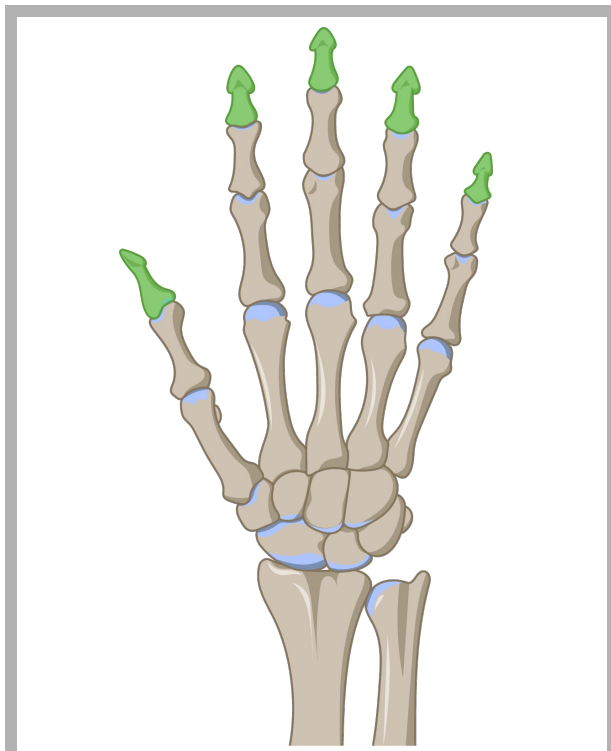

falanges distales



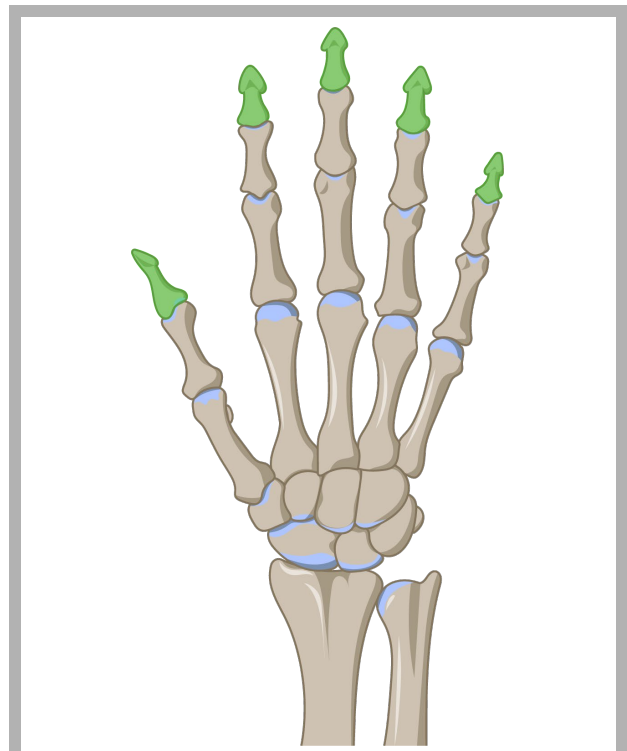

falanges distales



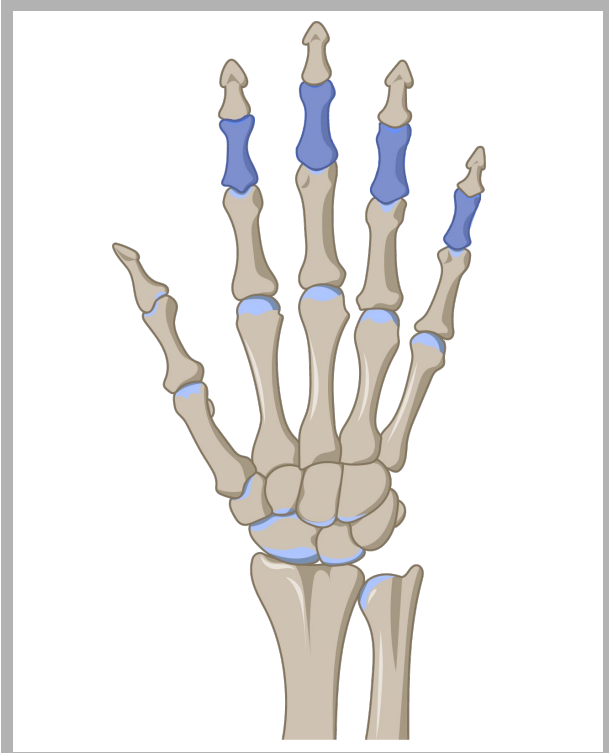

falanges medias



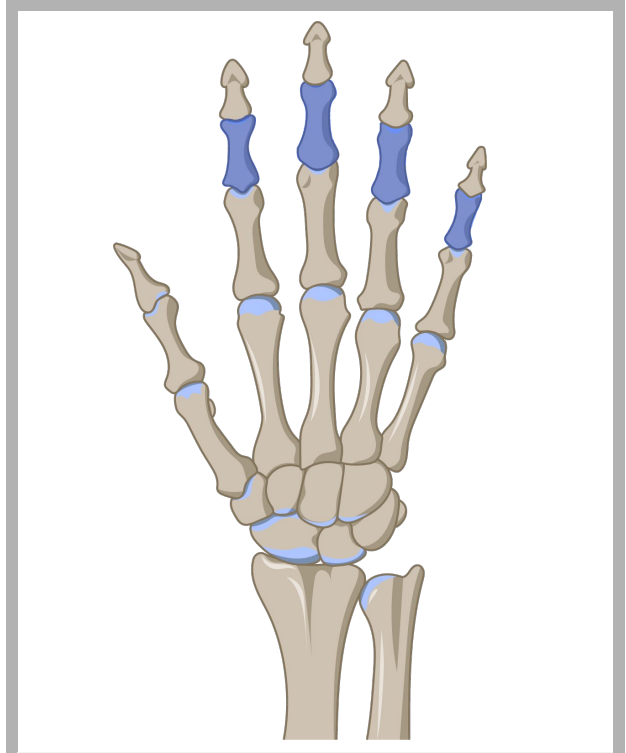

falanges medias



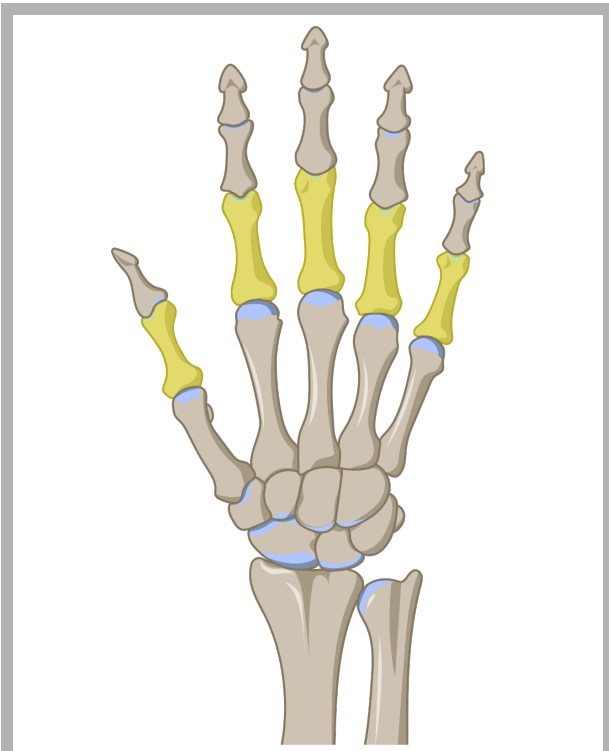

falanges proximales



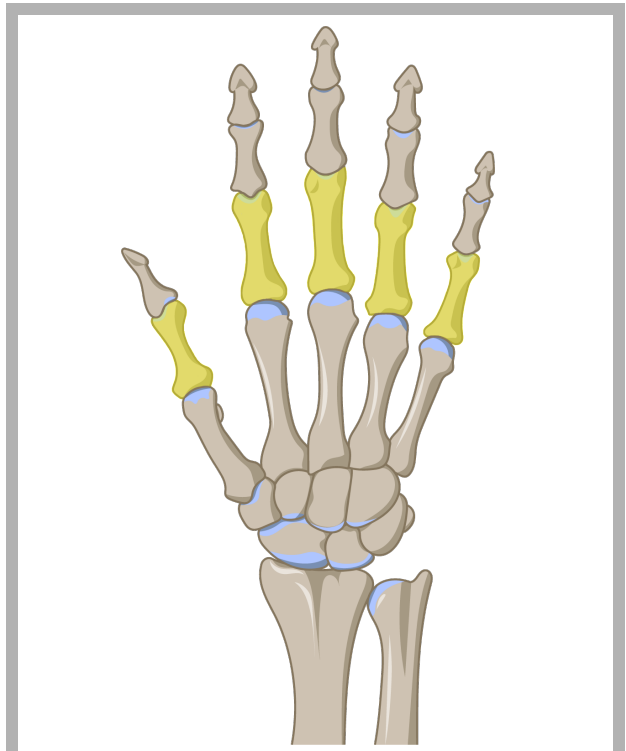

falanges proximales



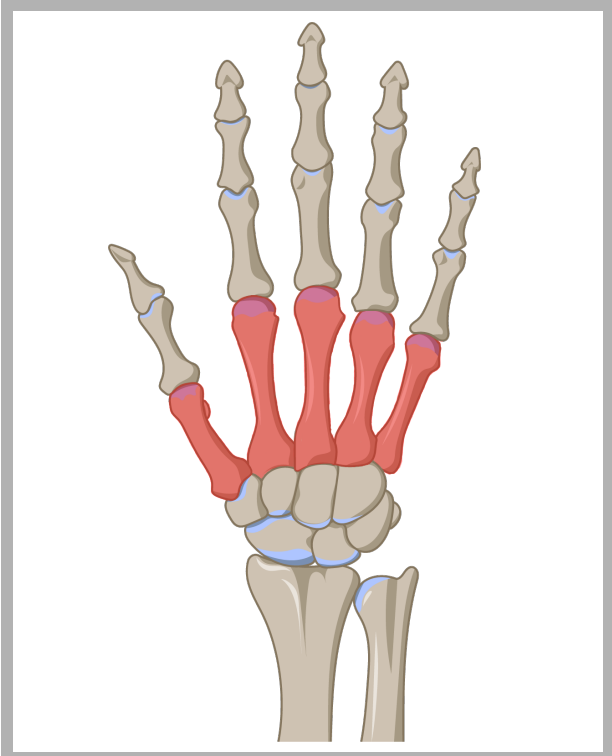

metacarpianos



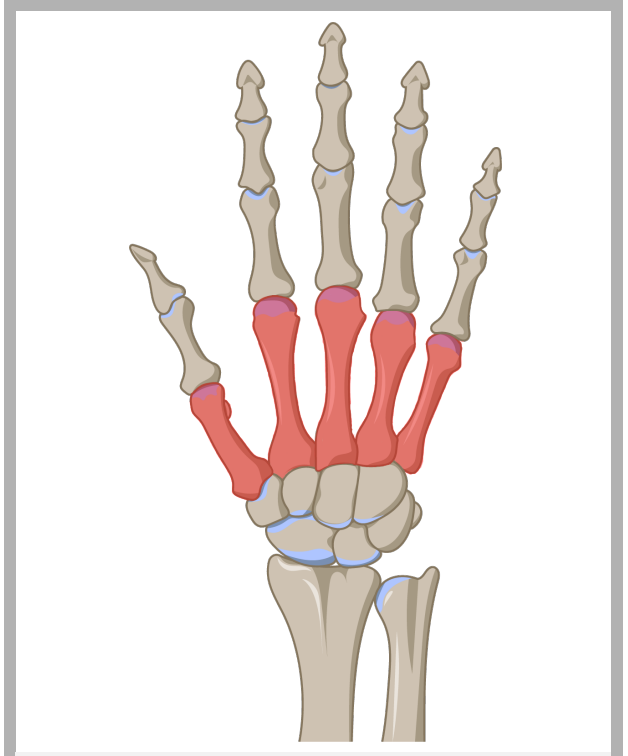

metacarpianos



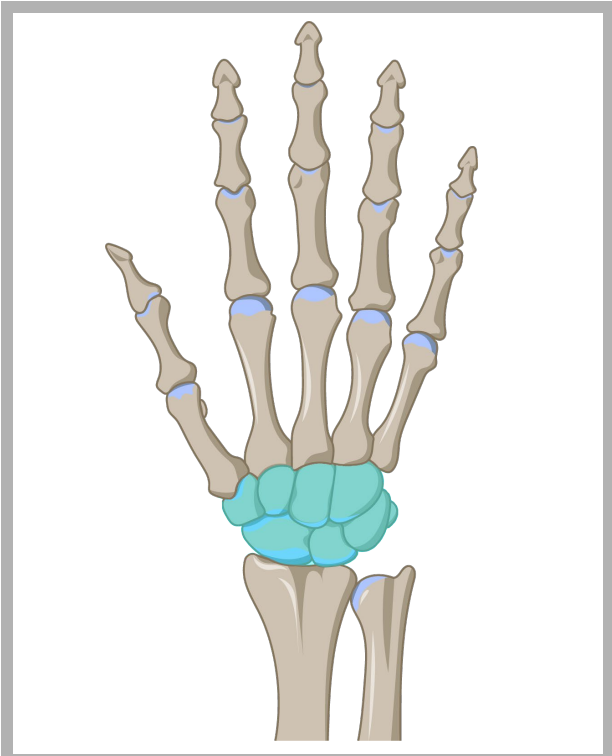

carpianos



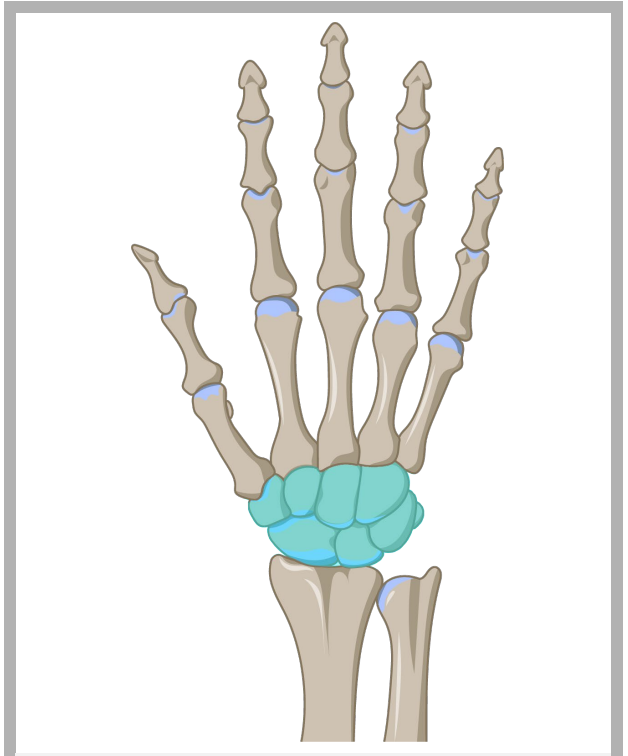

carpianos



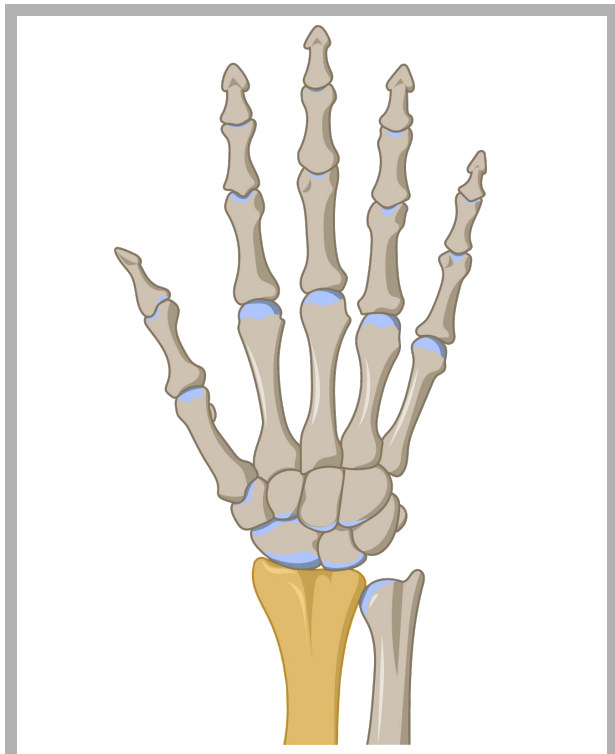

radio



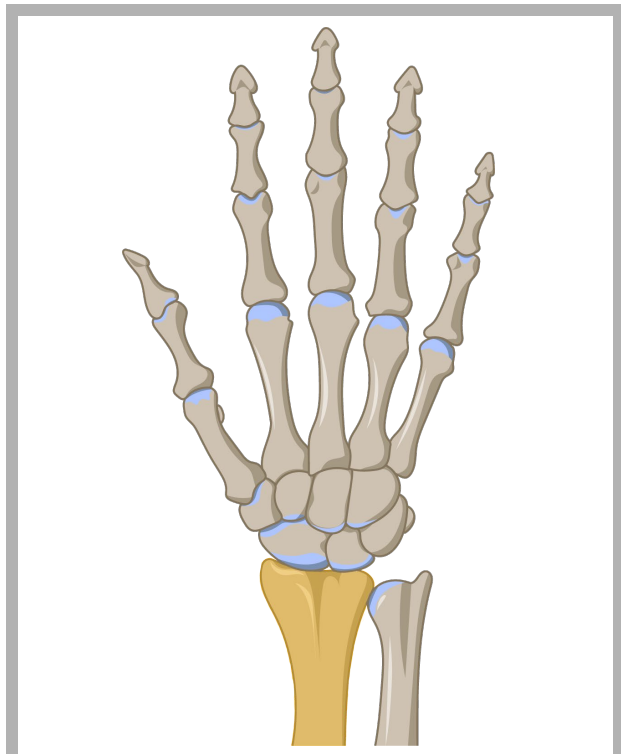

radio



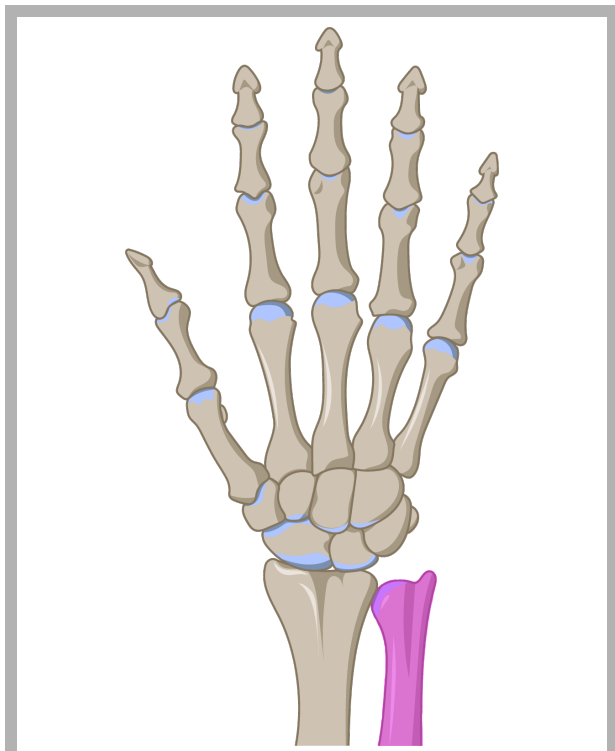

cúbito



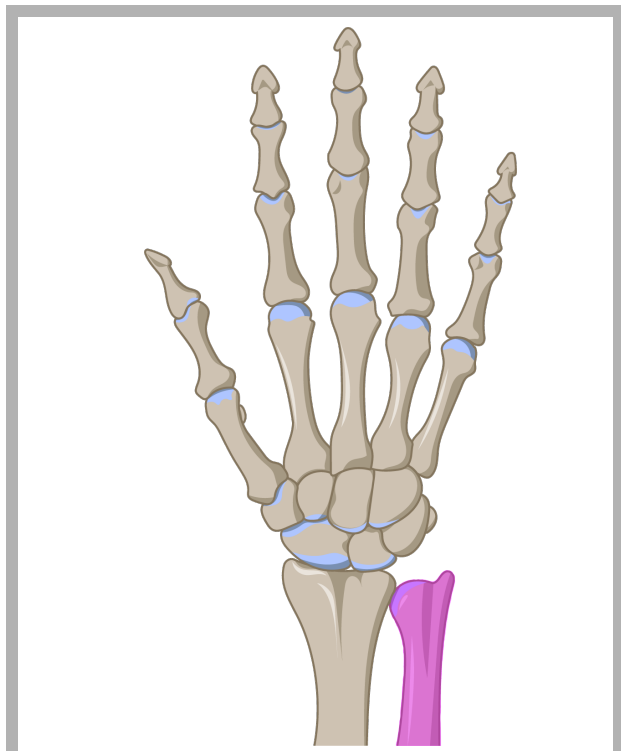

cúbito

Quellen

[Hand on flat surface Kostenloser Foto-Download | FreImages](#)

© Nevit Dilmen, [Medical X-Ray imaging EGA04 nevit](#), Hand freigestellt, [CC BY-SA 3.0](#)

DataBase Center for Life Science (DBCLS), [202110 Posterior view of bones of right hand](#), Einzelne anatomische Elemente farbig angemalt, [CC BY 4.0](#)