human foot



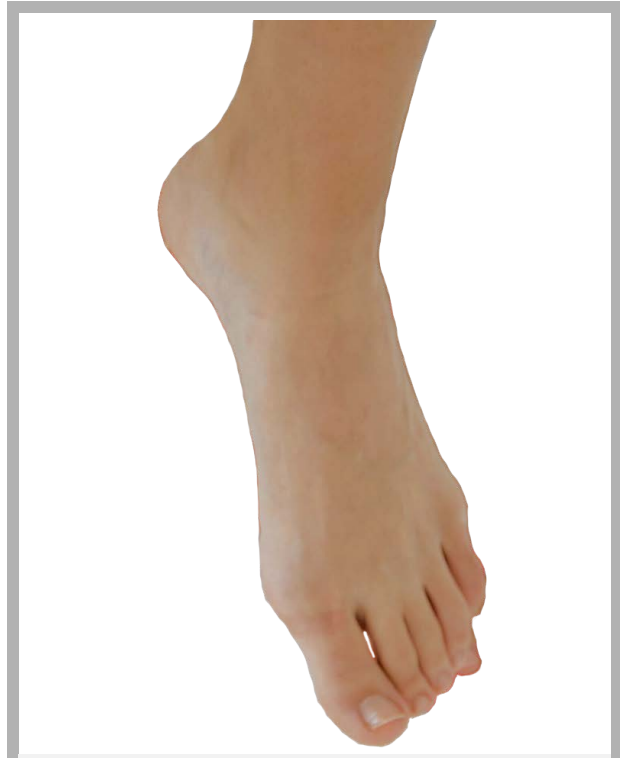

human foot



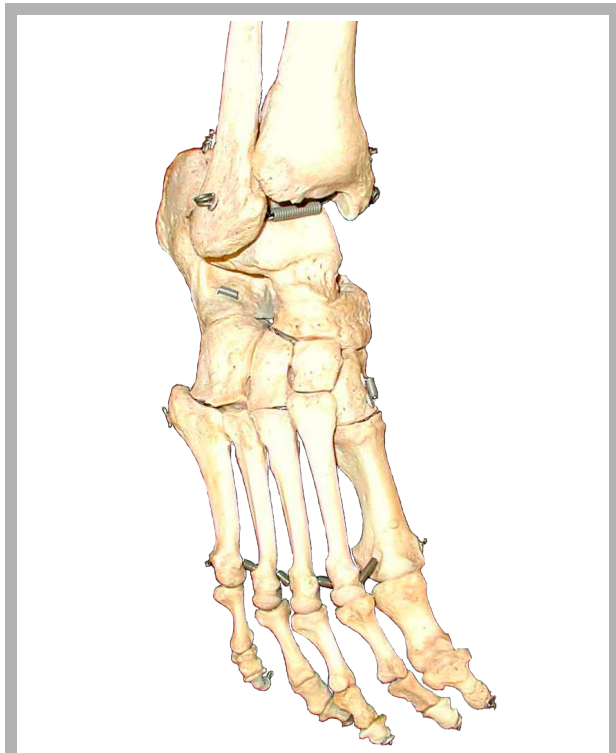

foot skeleton



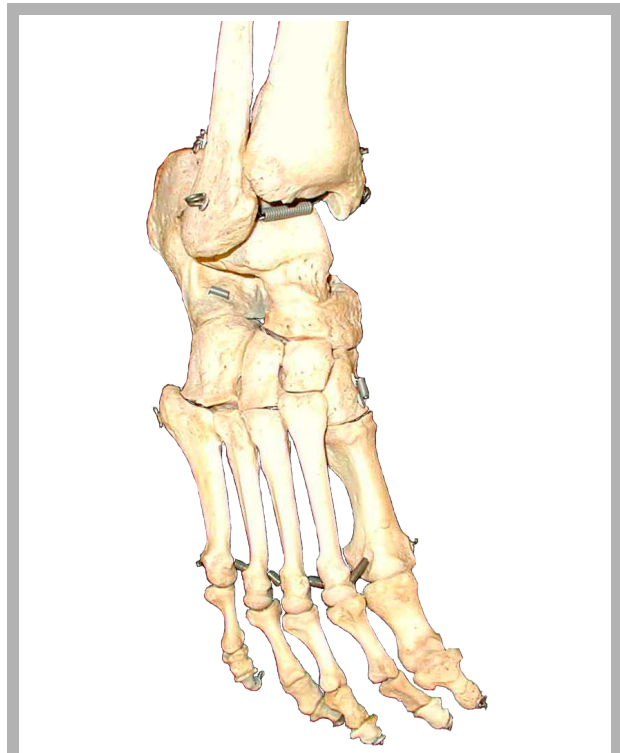

foot skeleton



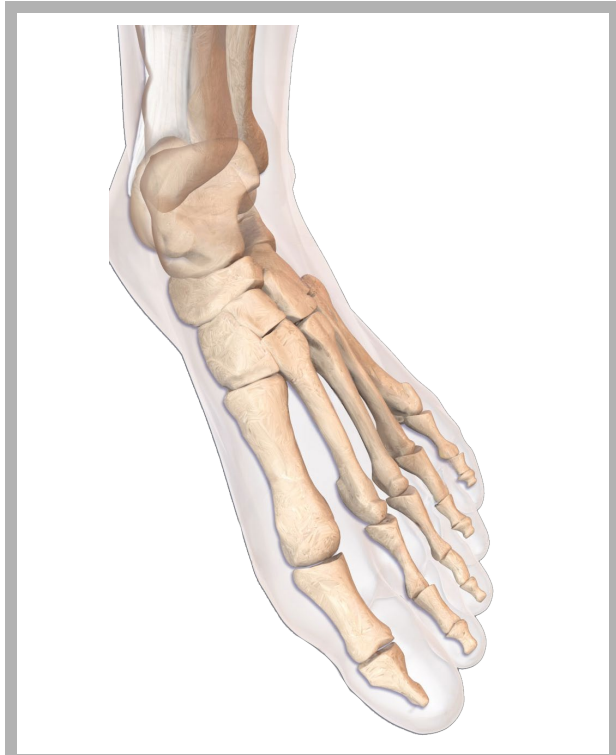

scheme foot bone



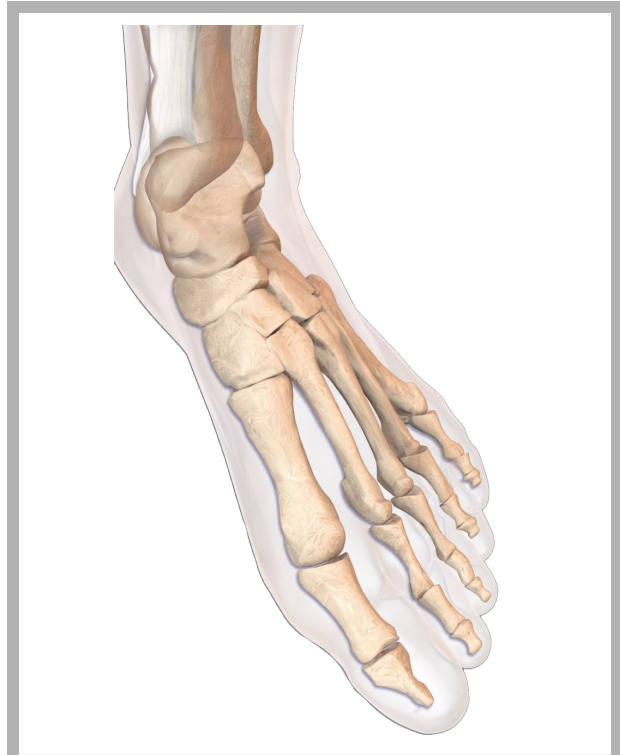

scheme foot bone



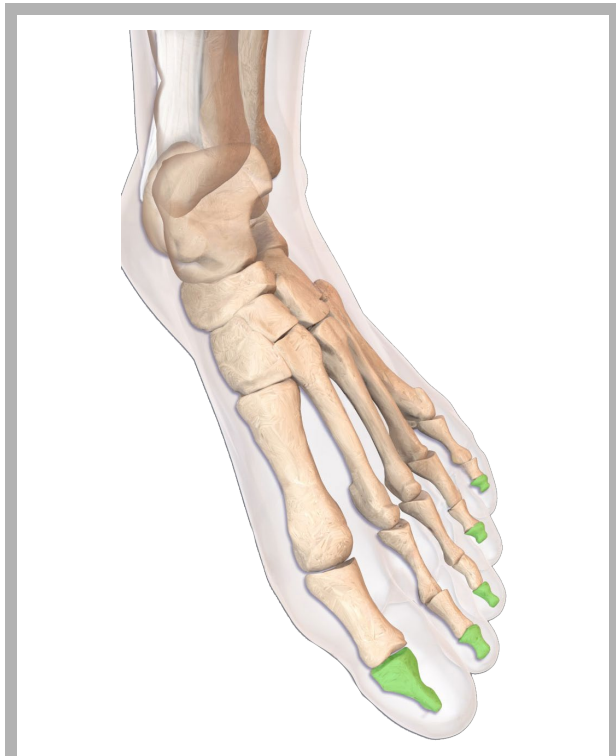

distal phalanges



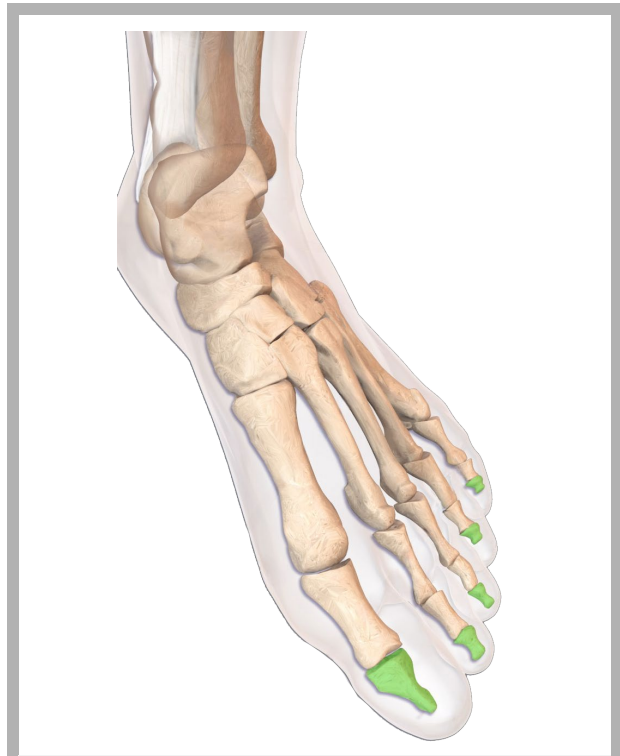

distal phalanges



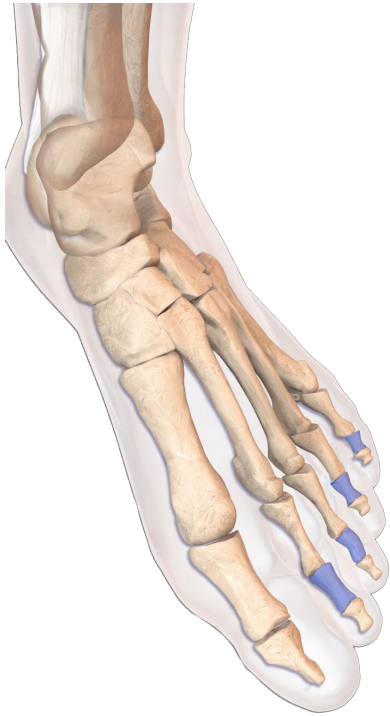

middle phalanges



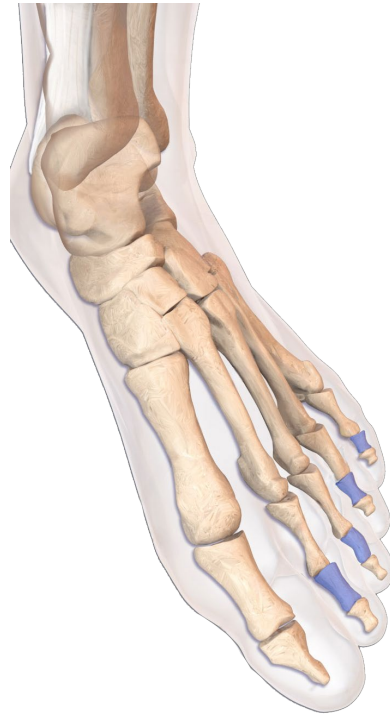

middle phalanges



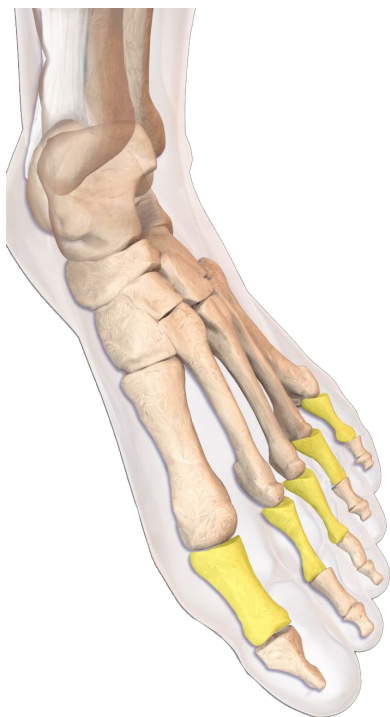

proximal phalanges



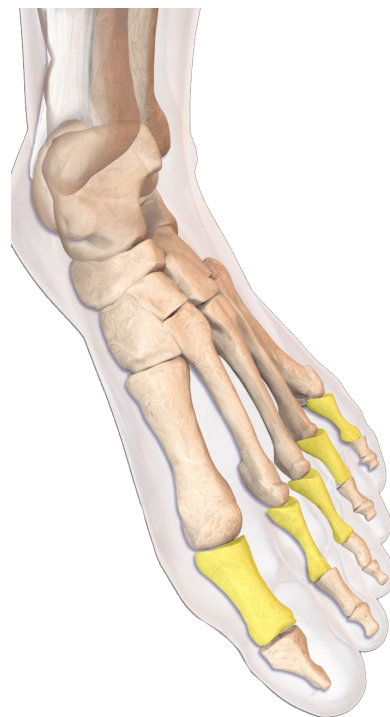

proximal phalanges



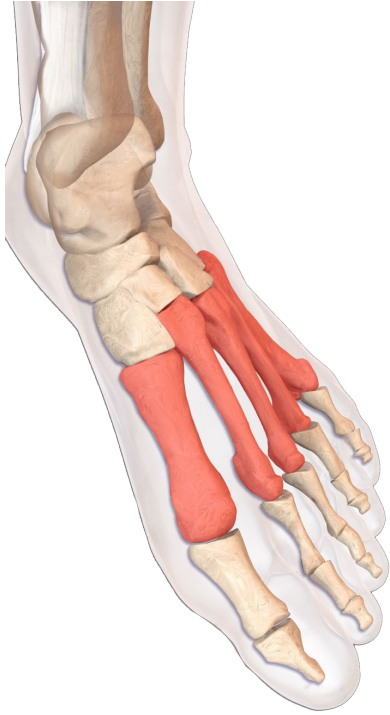

metatarsals



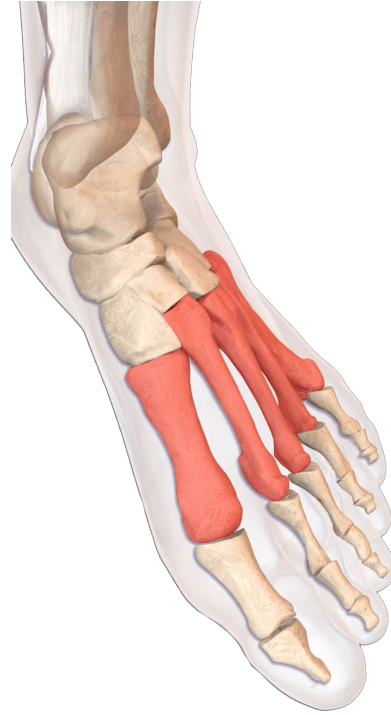

metatarsals



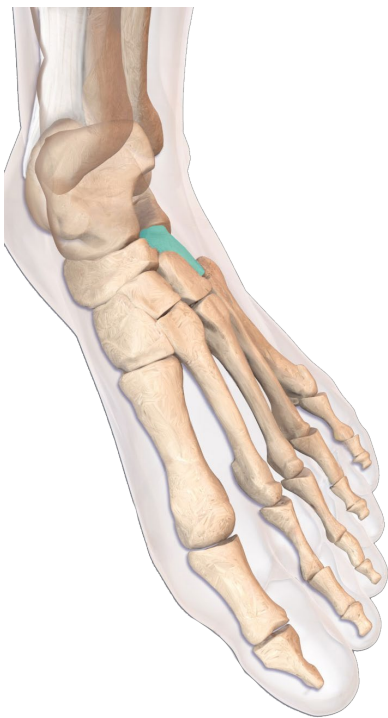

cuboid bone



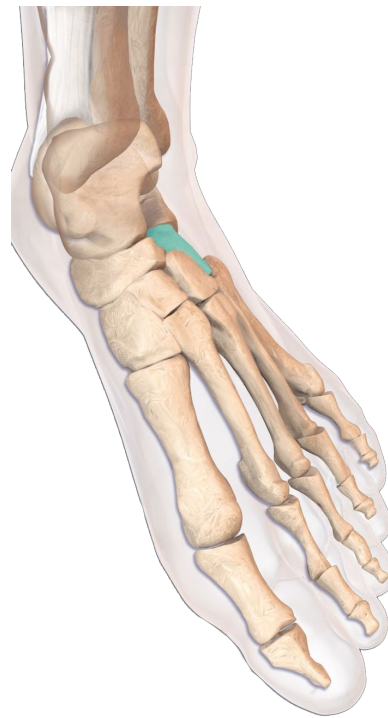

cuboid bone



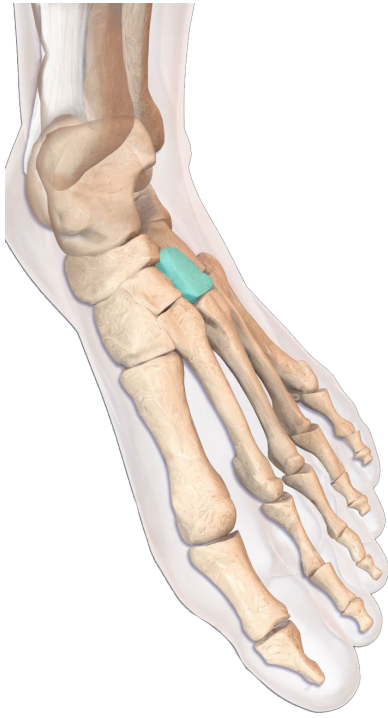

lateral cuneiform



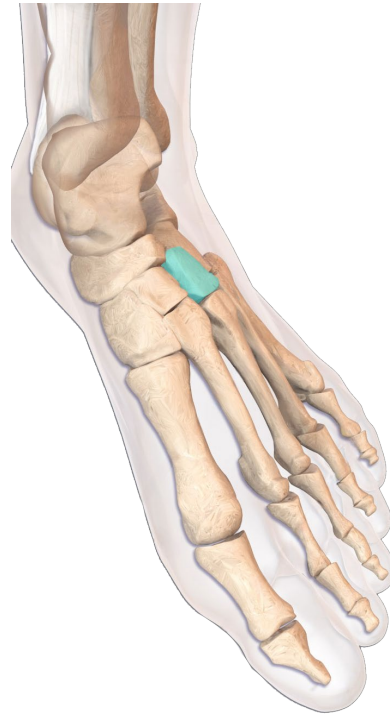

lateral cuneiform



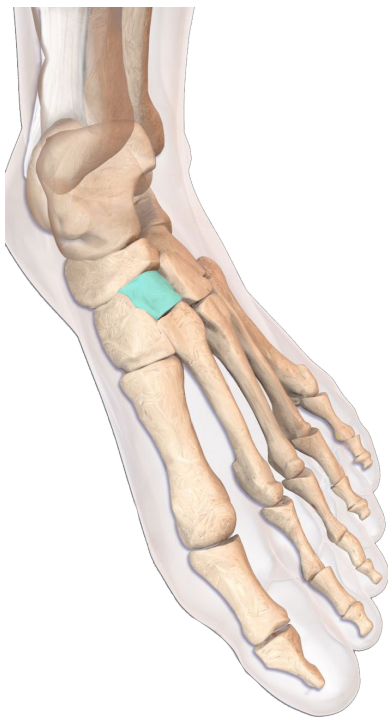

intermediate cuneiform



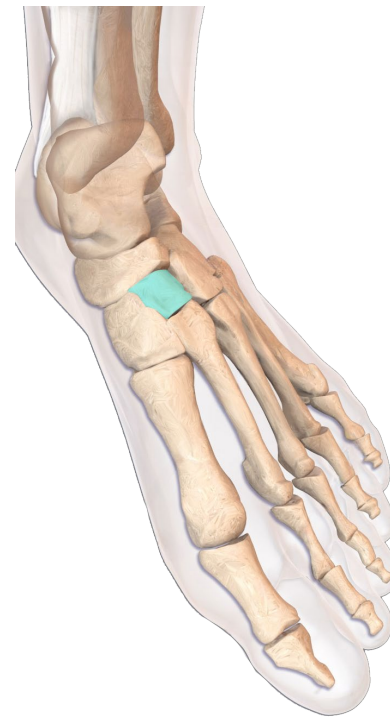

intermediate cuneiform



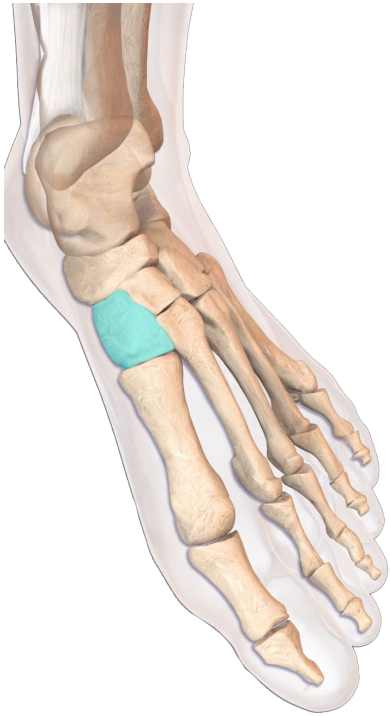

medial cuneiform



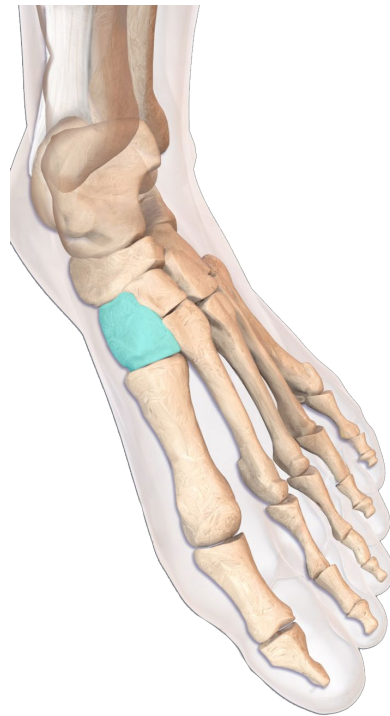

medial cuneiform



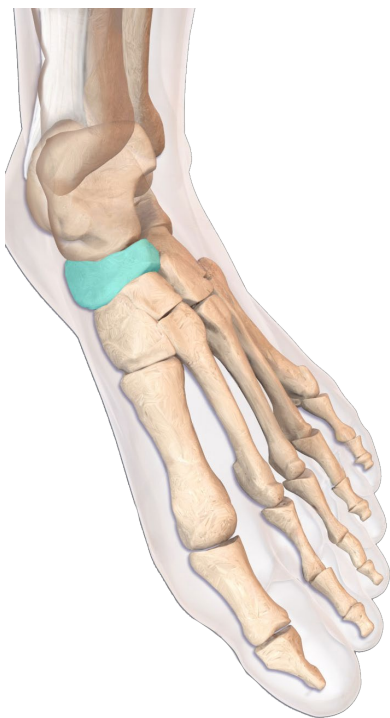

navicular bone



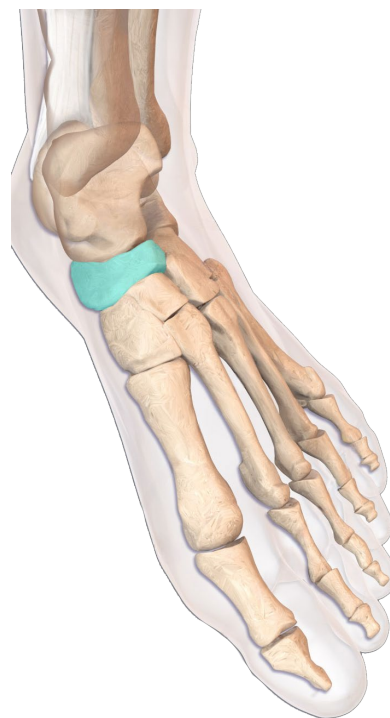

navicular bone



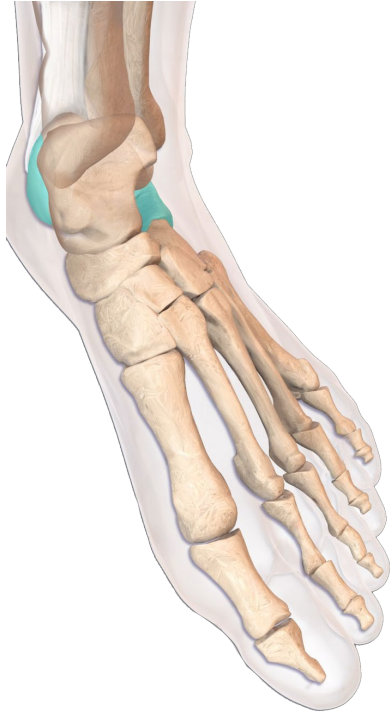

calcaneus



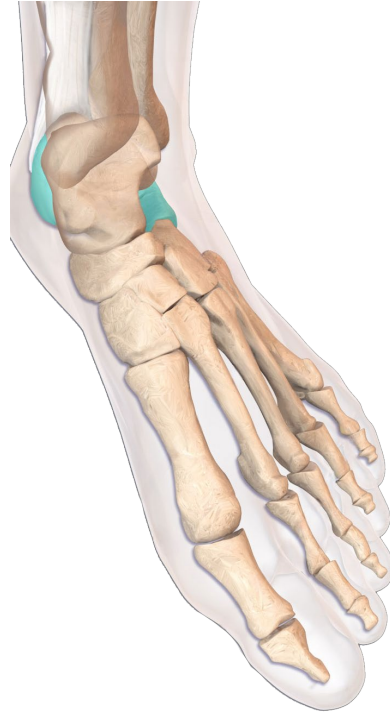

calcaneus



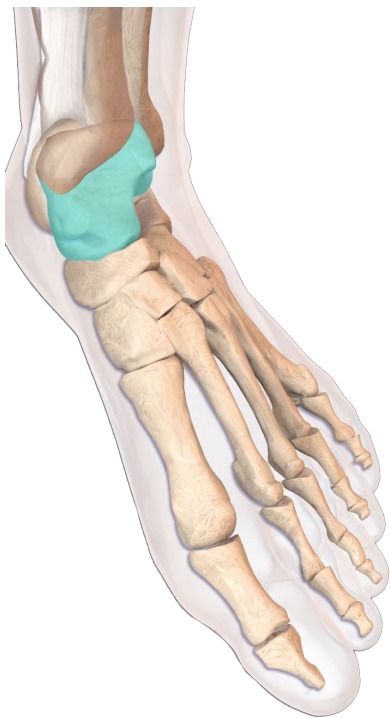

talus bone



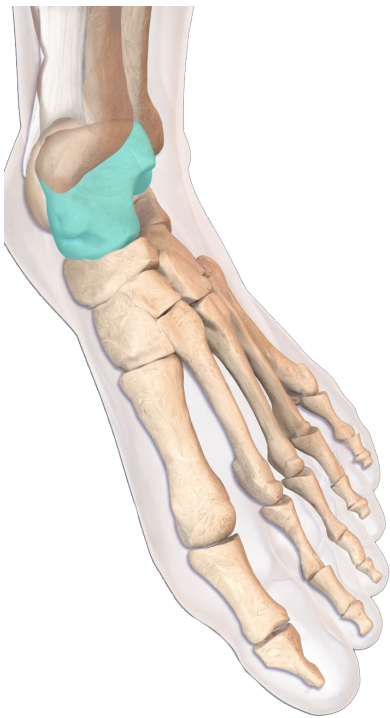

talus bone

Quellen

[Person in Blue Denim Jeans Wearing a Red Sandals · Free Stock Photo \(pexels.com\)](#)

User:Raul654, [Foot bones](#), Bild freigestellt und gedreht, [CC BY-SA 3.0](#)

[BruceBlaus](#). When using this image in external sources it can be cited as: Blausen.com staff (2014). "[Medical gallery of Blausen Medical 2014](#)". WikiJournal of Medicine 1 (2). [DOI:10.15347/wjm/2014.010](#). [ISSN 2002-4436](#)., [Blausen 0411 FootAnatomy](#), Bild freigestellt, umgedreht und einzelne anatomische Elemente angefärbt, [CC BY 3.0](#)