sistema urinario



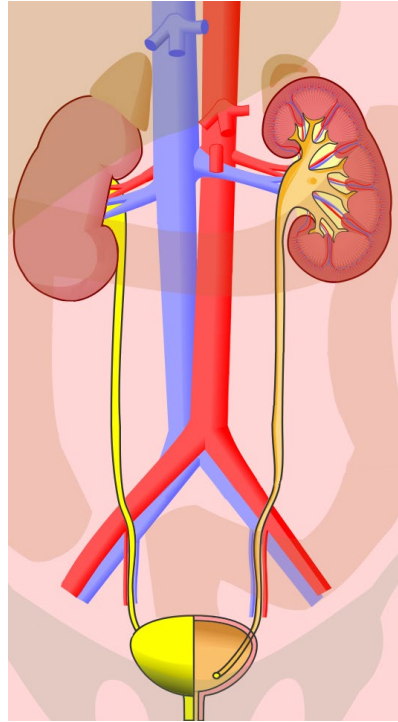

sistema urinario



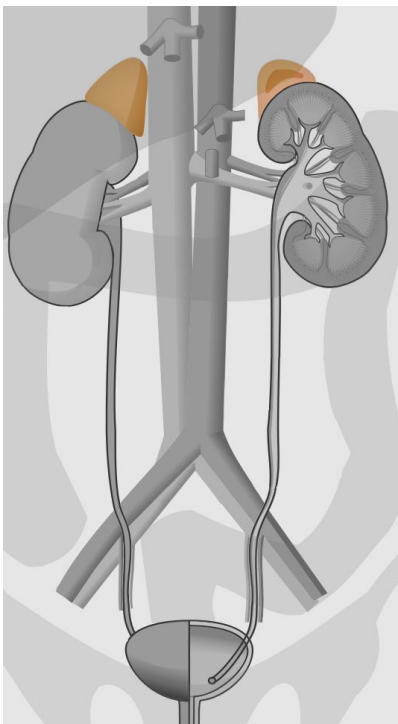

ghiandole surrenali



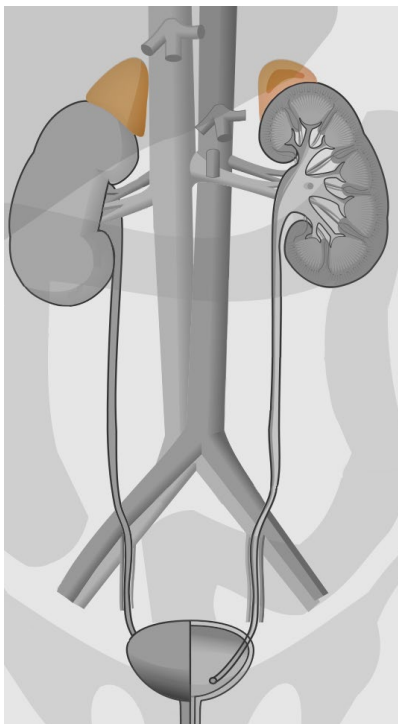

ghiandole surrenali



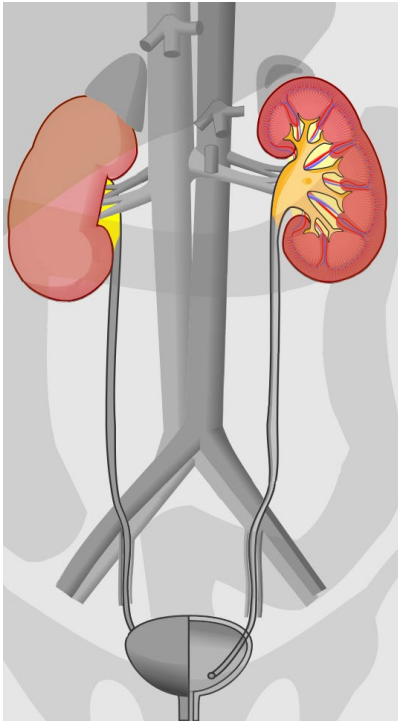

reni



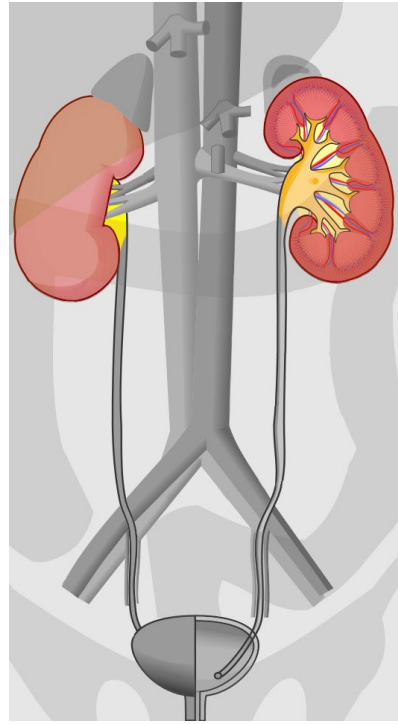

reni



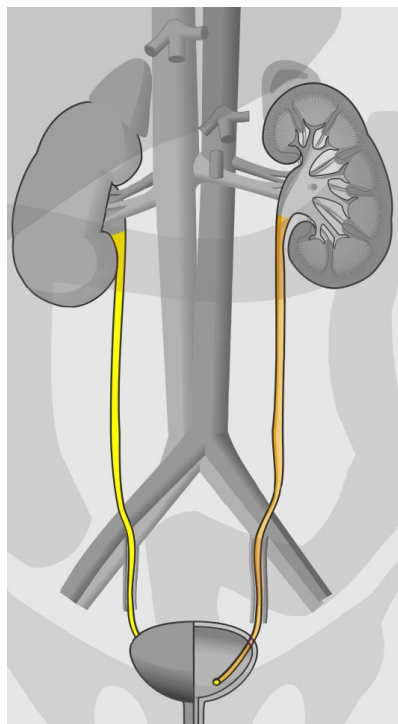

ureteri



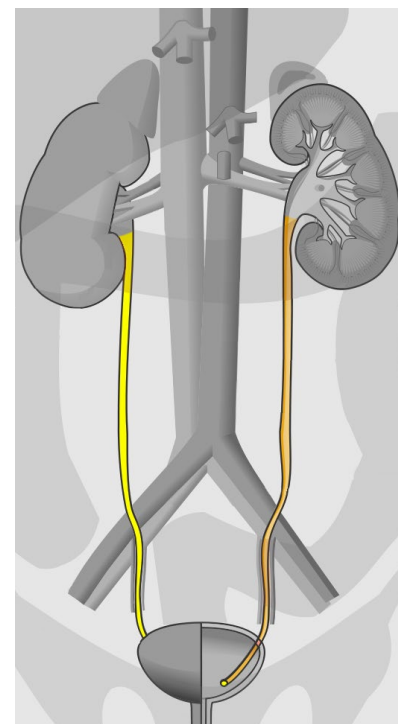

ureteri



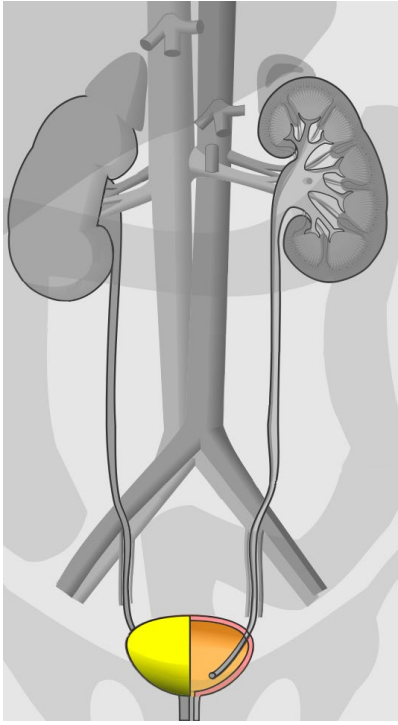

vescica urinaria



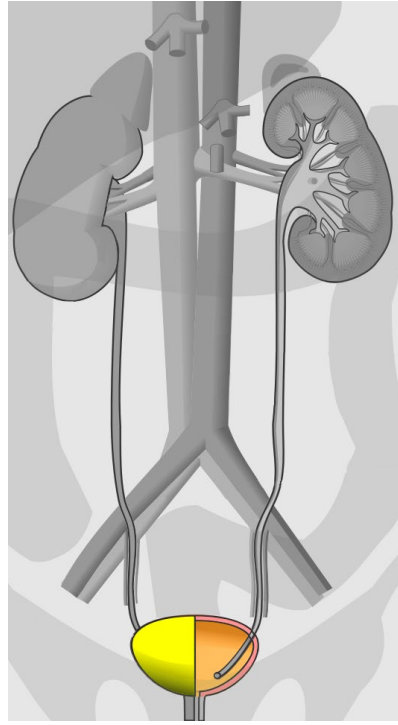

vescica urinaria



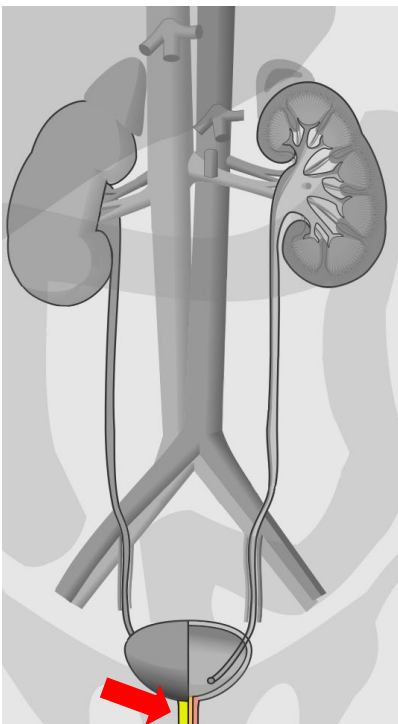

uretra



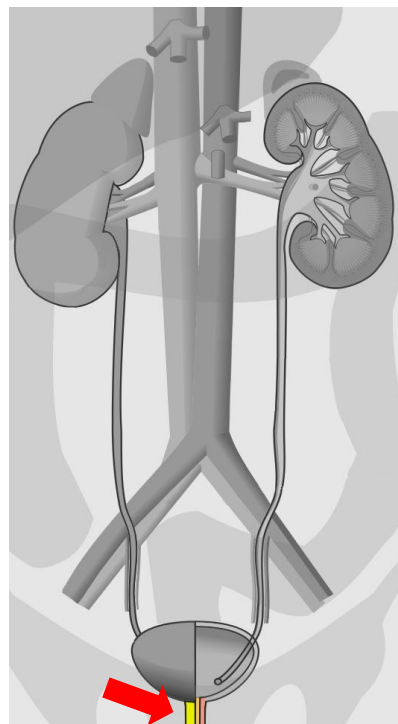

uretra



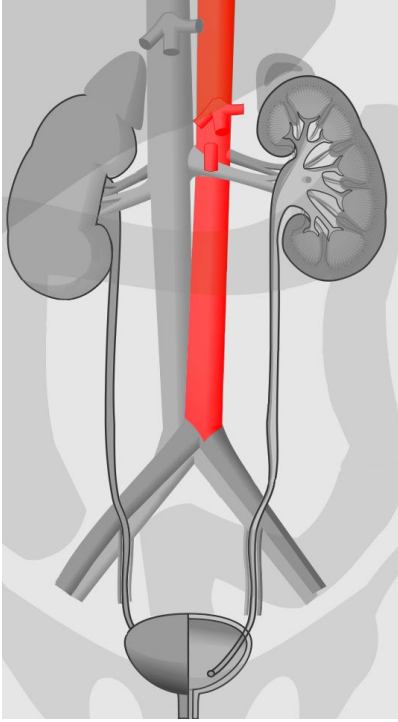

aorta addominale



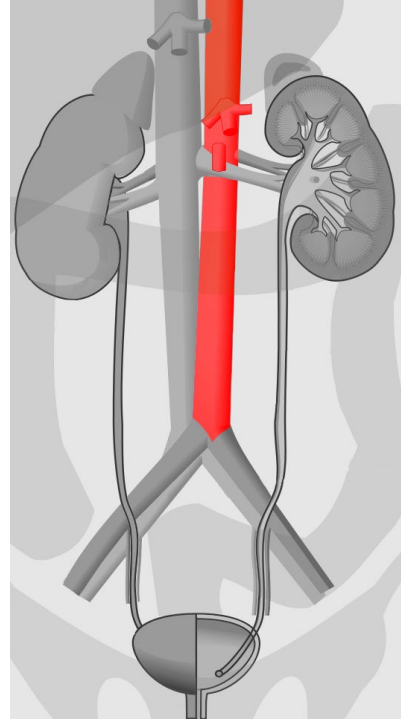

aorta addominale



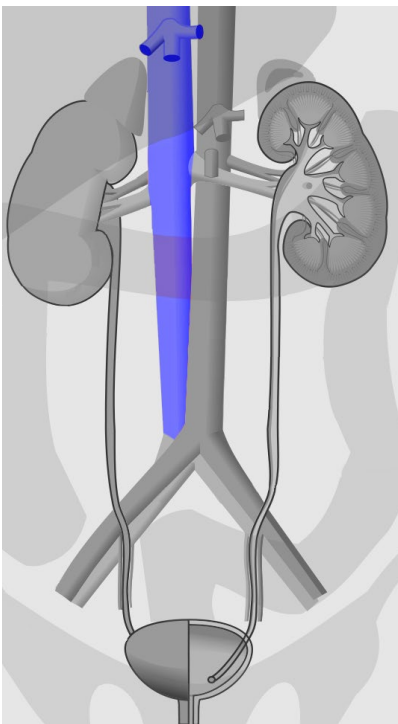

vena cava inferiore



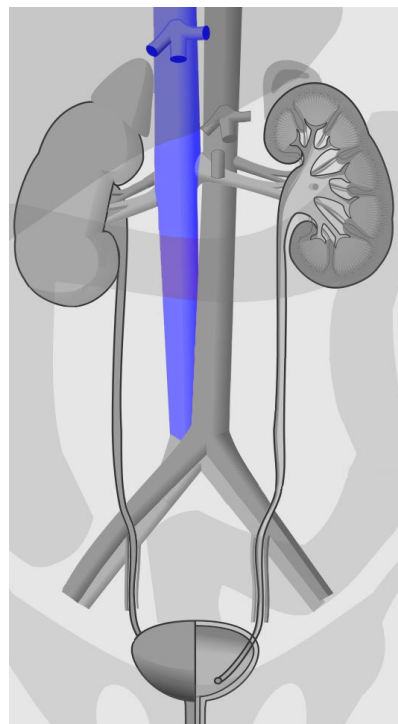

vena cava inferiore



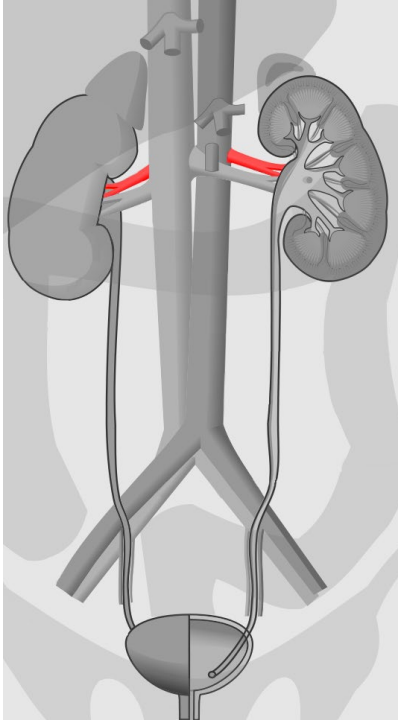

arterie renali



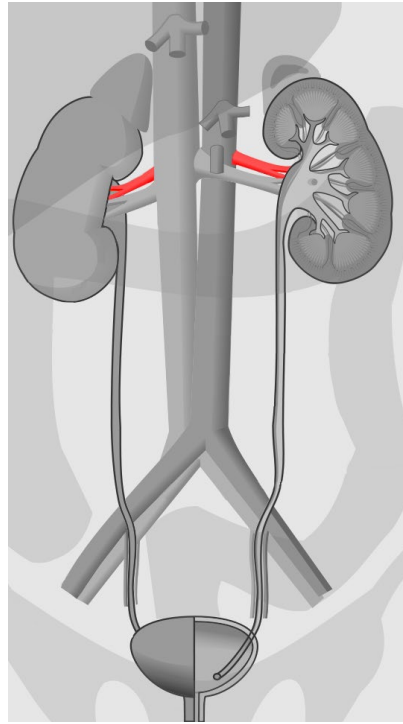

arterie renali



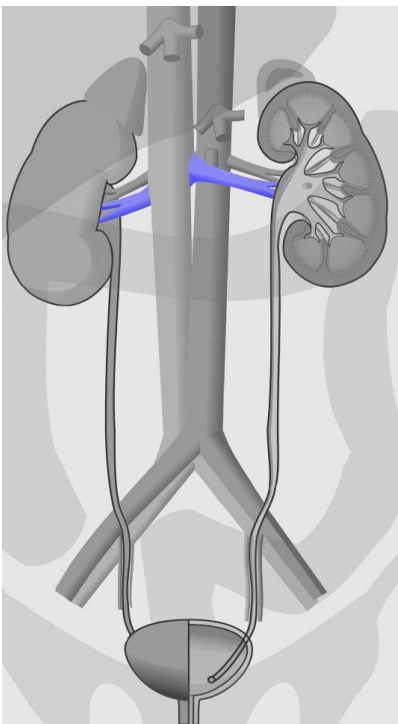

vene renali



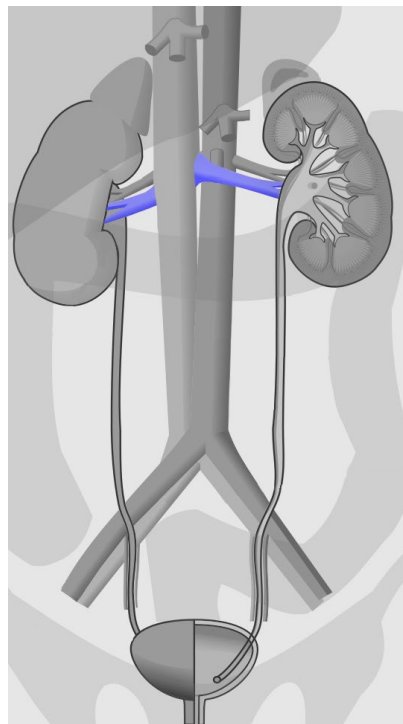

vene renali



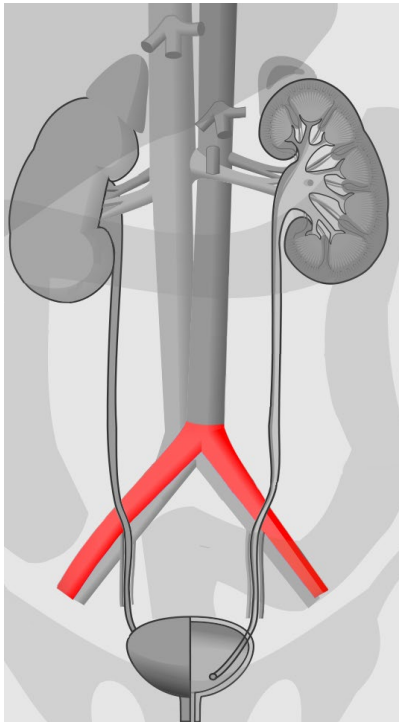

arterie iliache



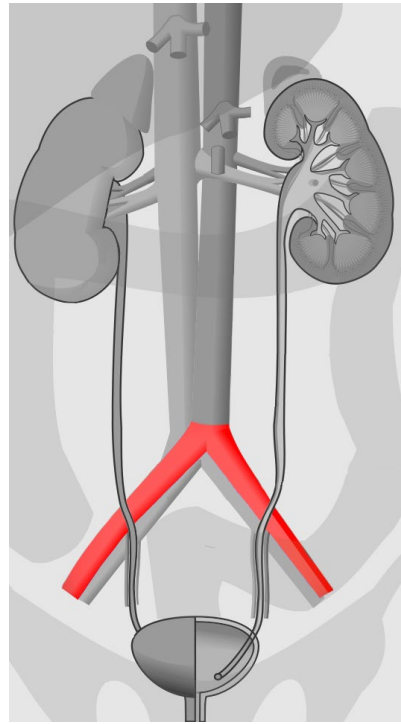

arterie iliache



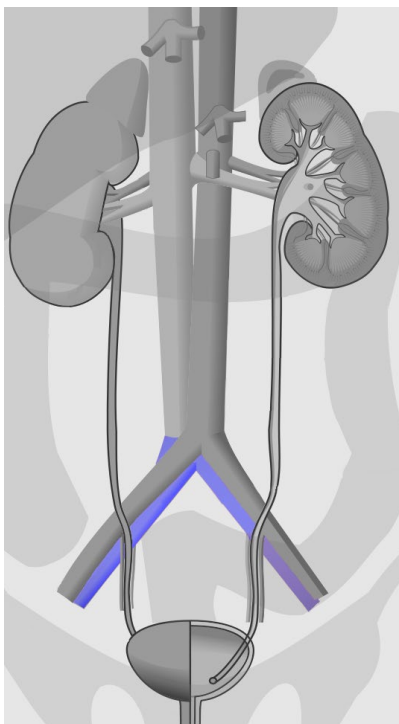

vene iliache



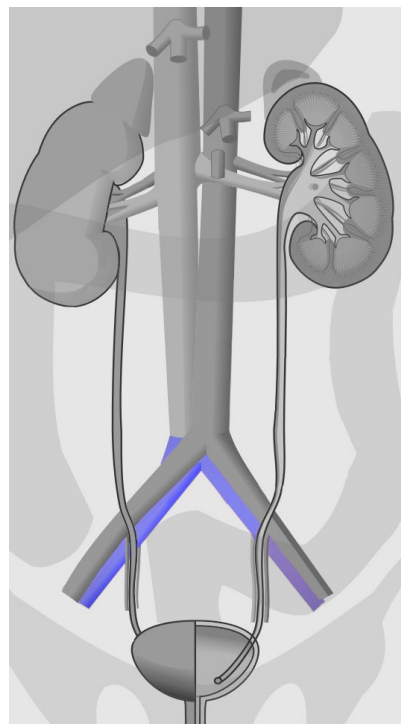

vene iliache



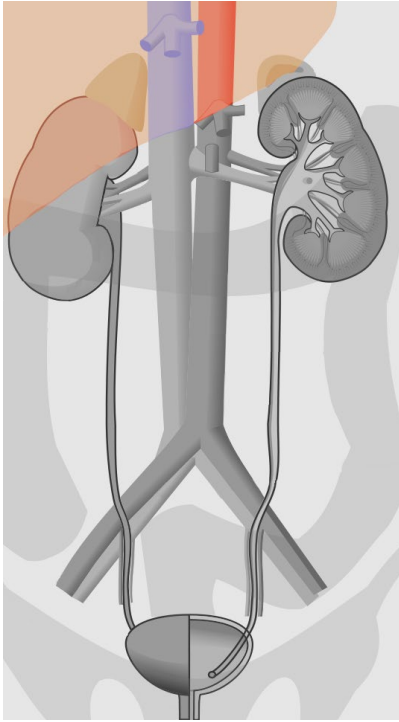

fegato



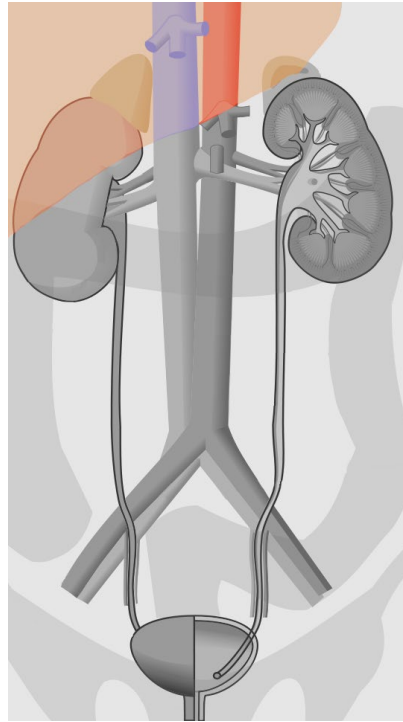

fegato



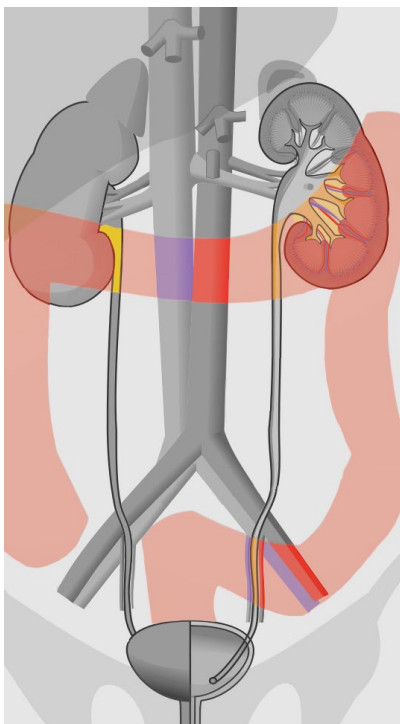

intestino crasso



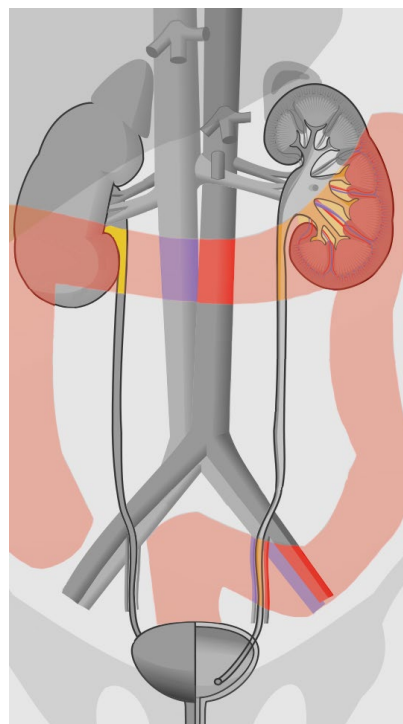

intestino crasso



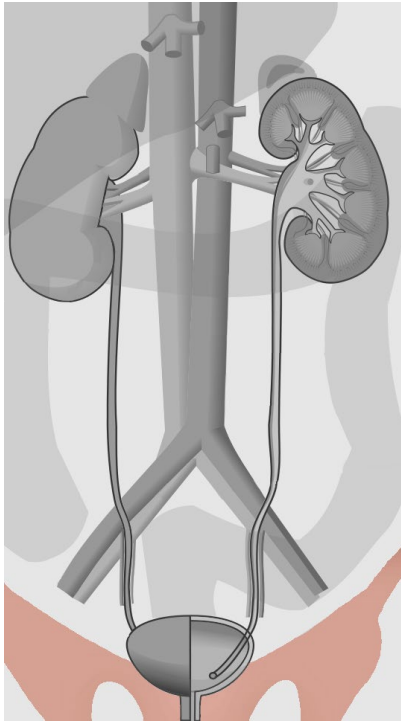

bacino



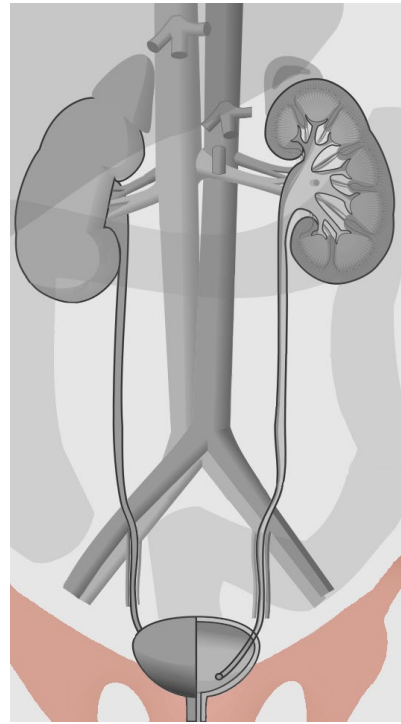

bacino



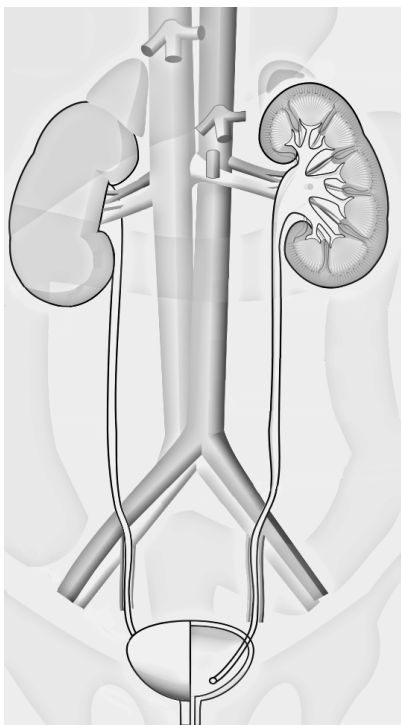

**sistema urinario
bianco/nero**



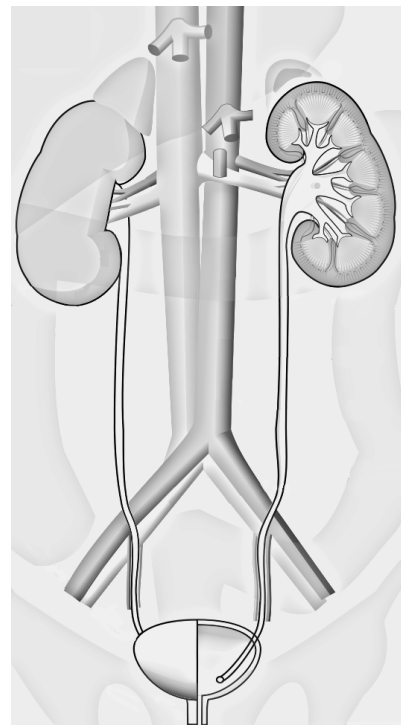

**Sistema urinario
bianco/nero**

Quellen

[Andrewmeyerson, Urinary System Large Unlabeled](#), schwarz/weiß eingefärbt und einzelne anatomische Teile farbig draufgelegt, [CC BY-SA 3.0](#)