digestive system



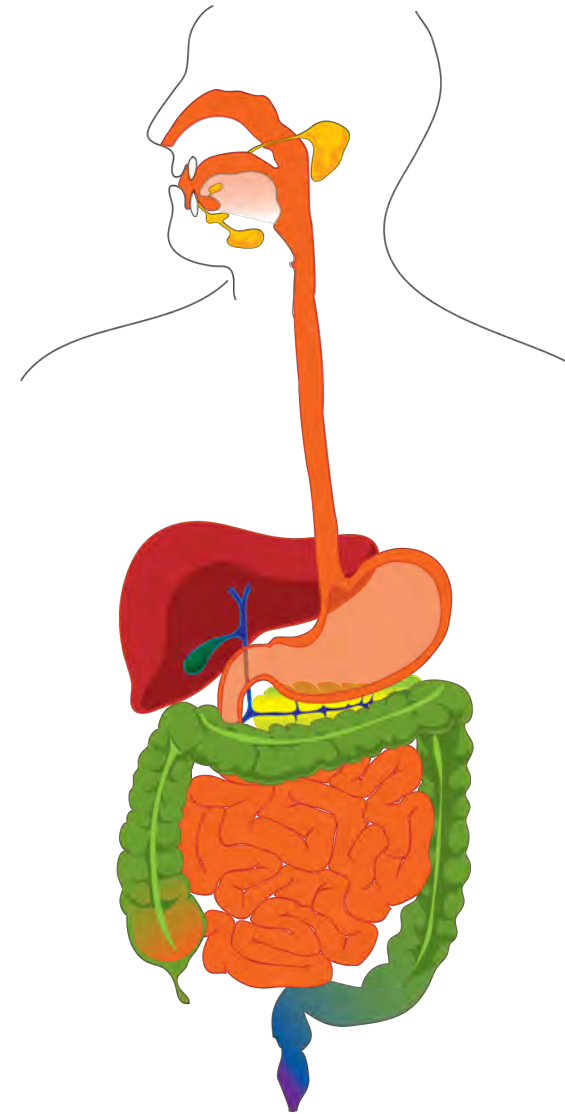

digestive system



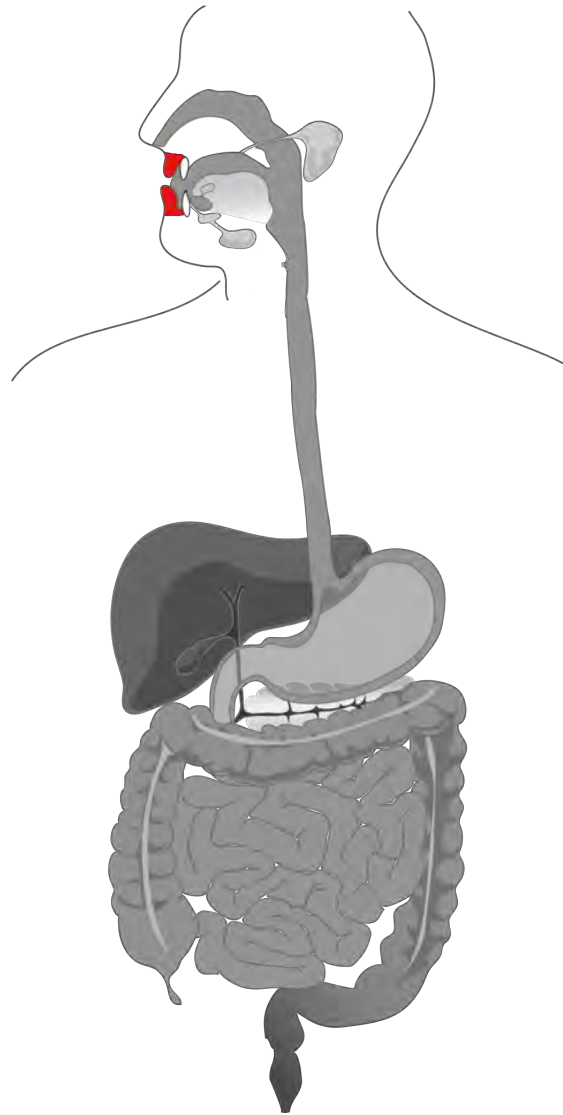

lips



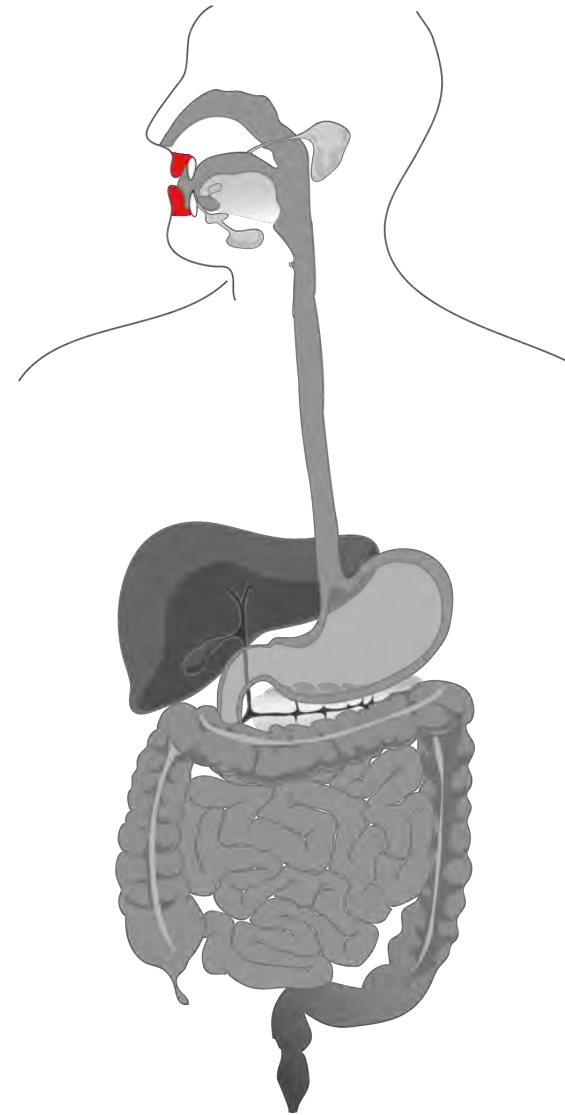

lips



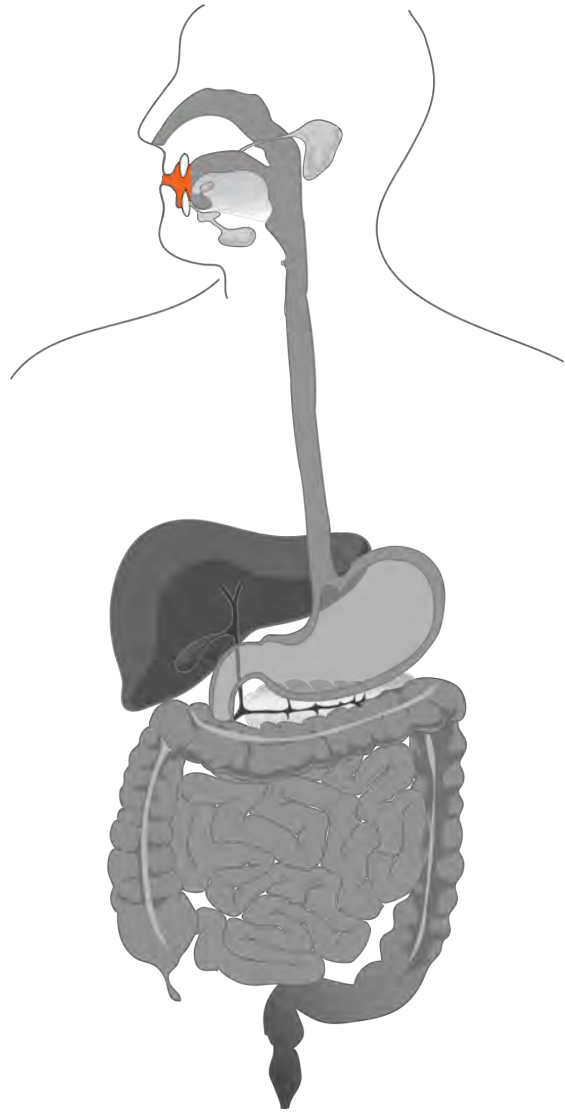

mouth and teeth



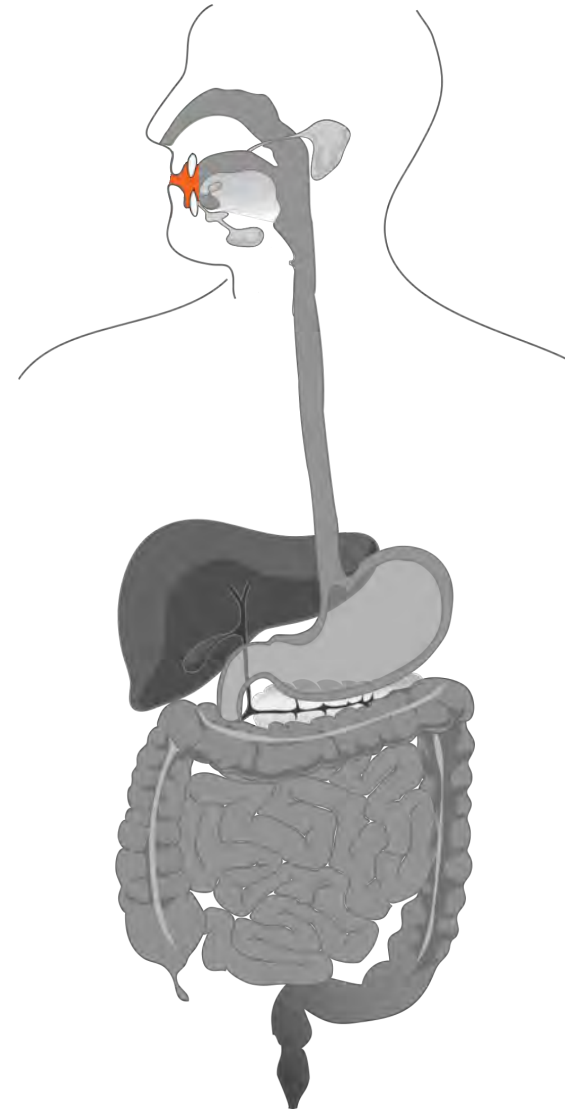

mouth and teeth



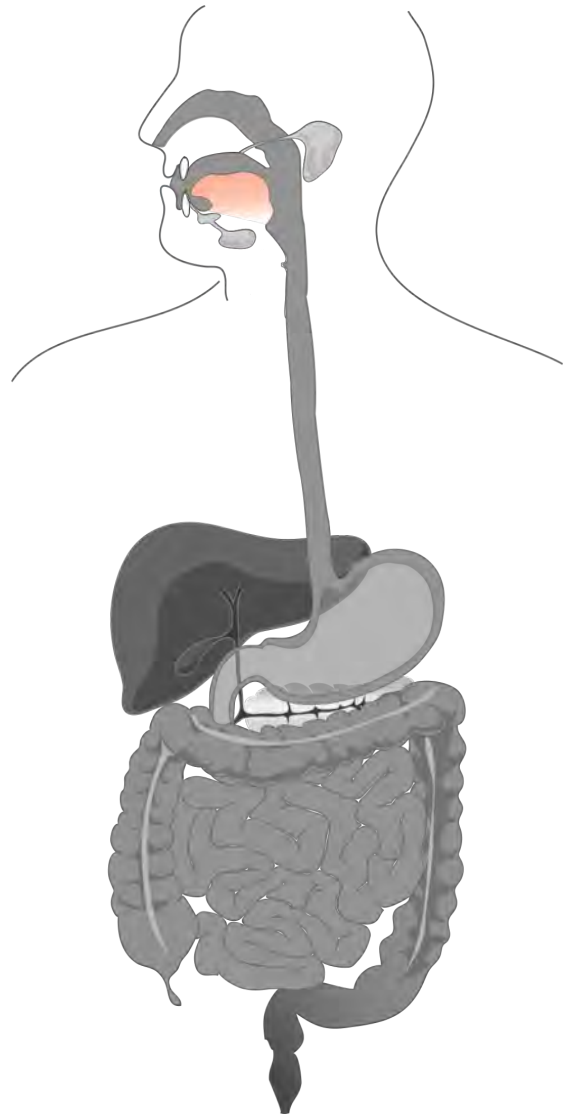

tongue



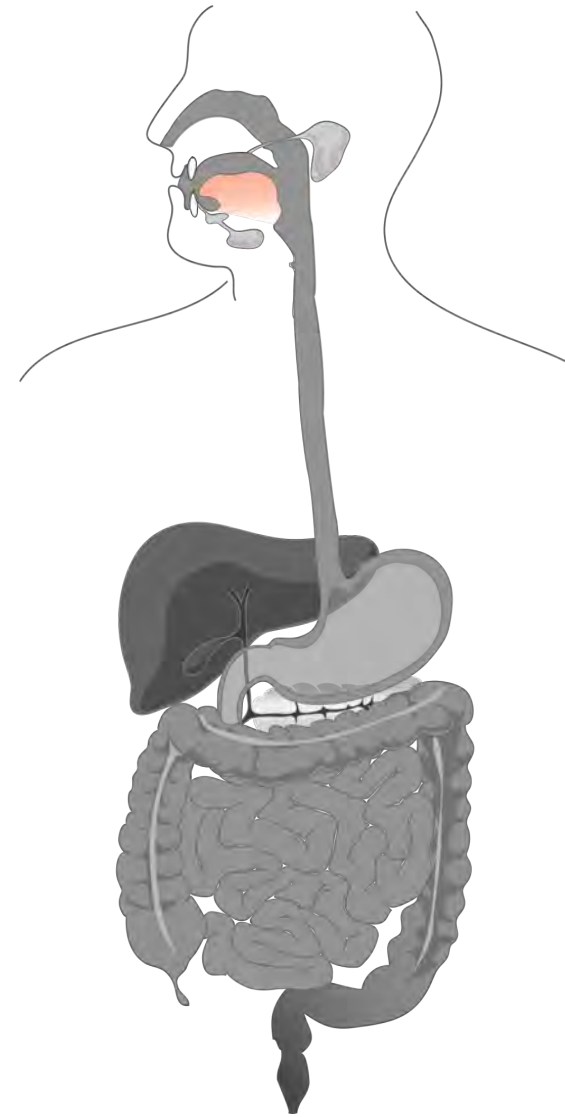

tongue



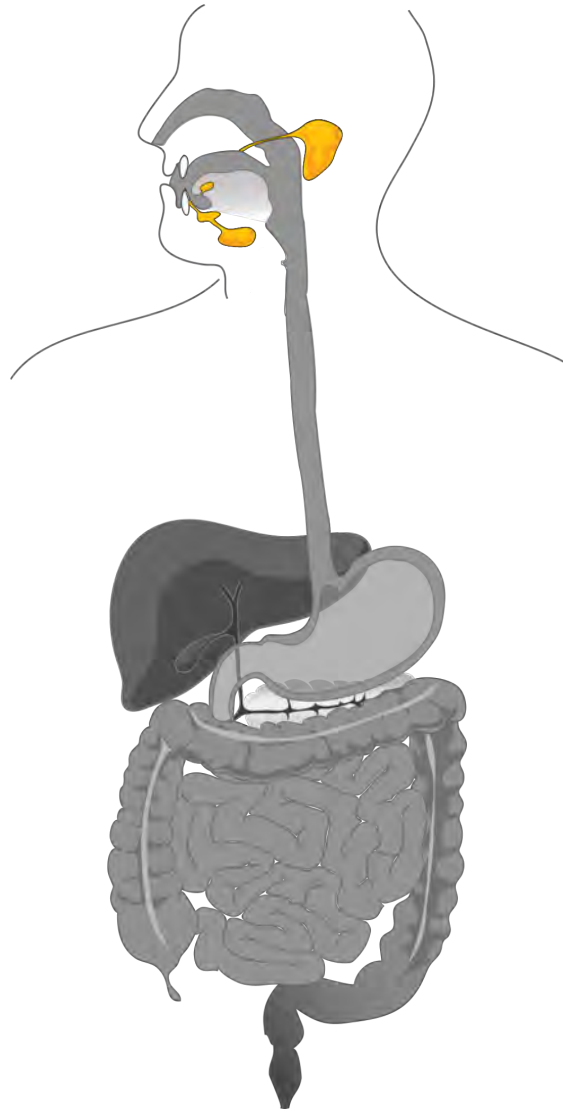

salivary glands



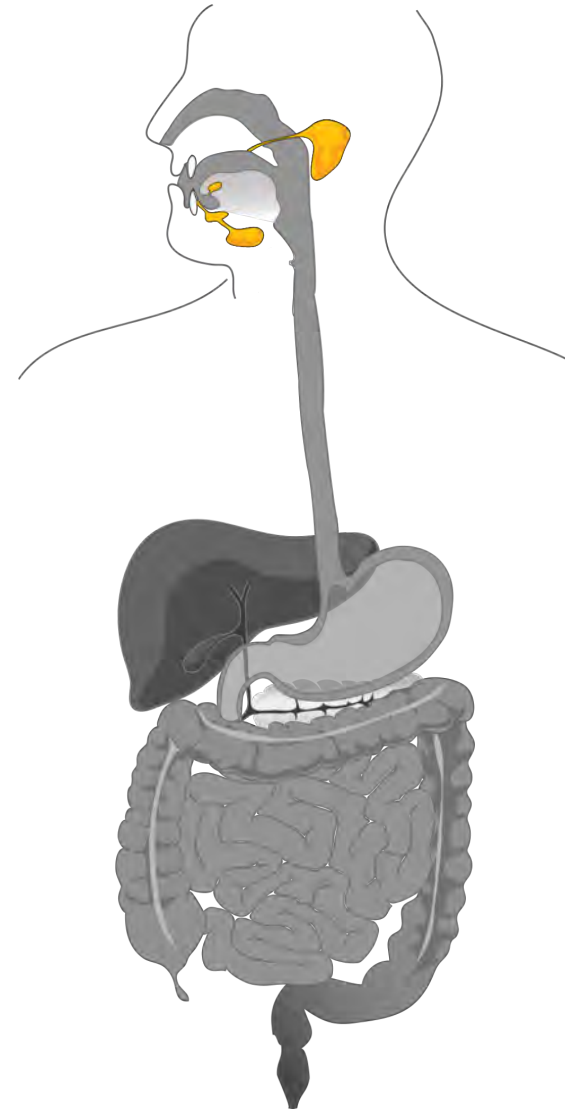

salivary glands



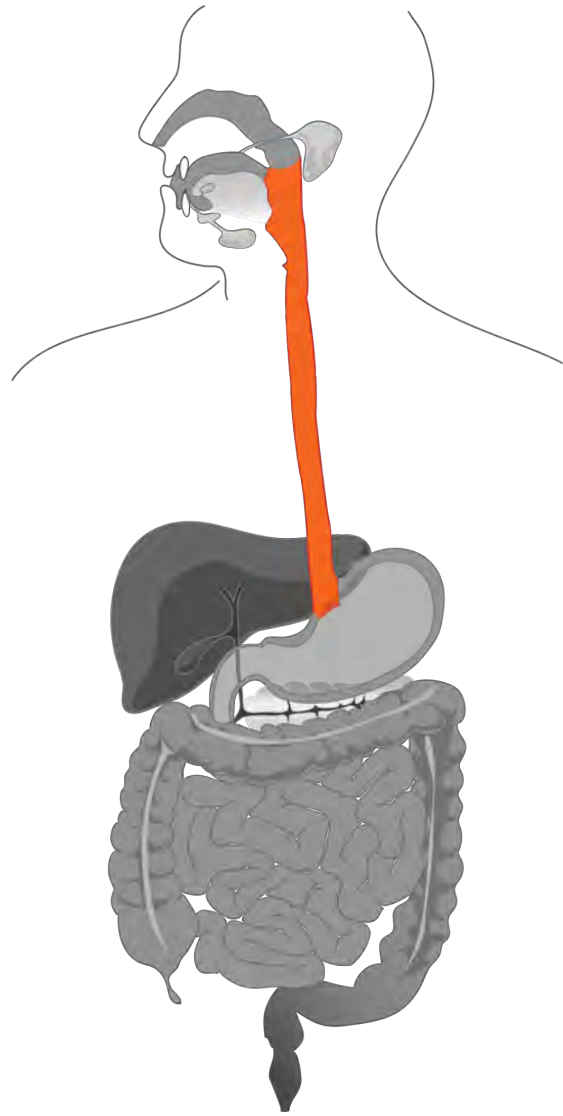

oesophagus



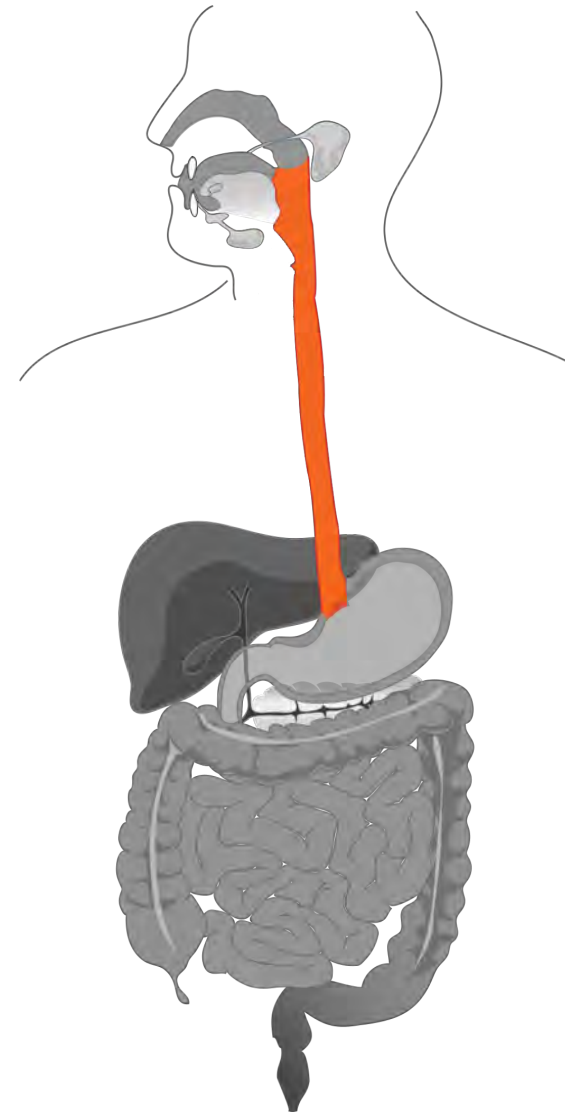

oesophagus



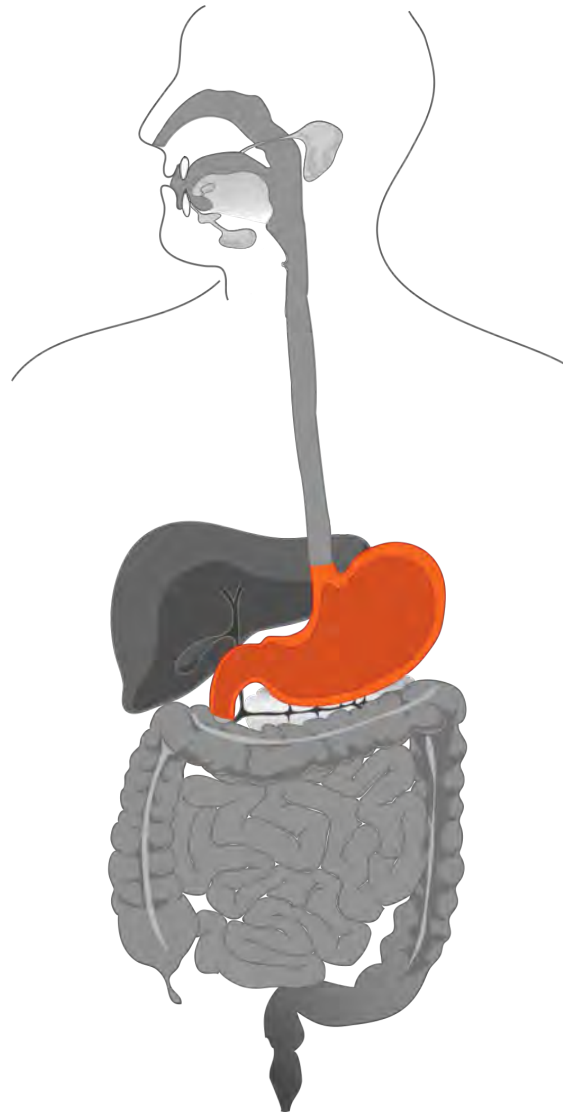

stomach



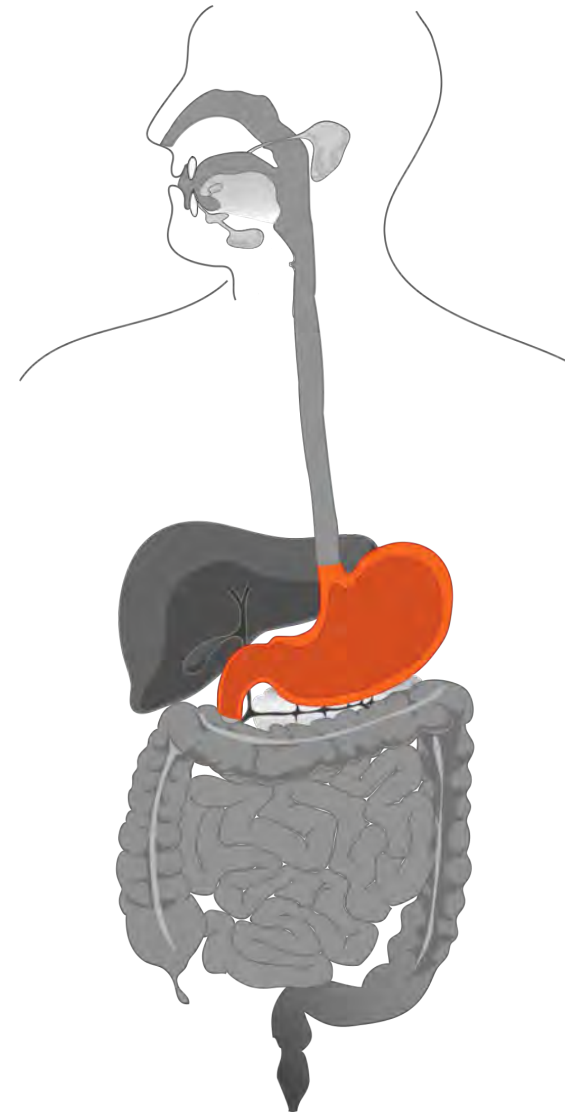

stomach



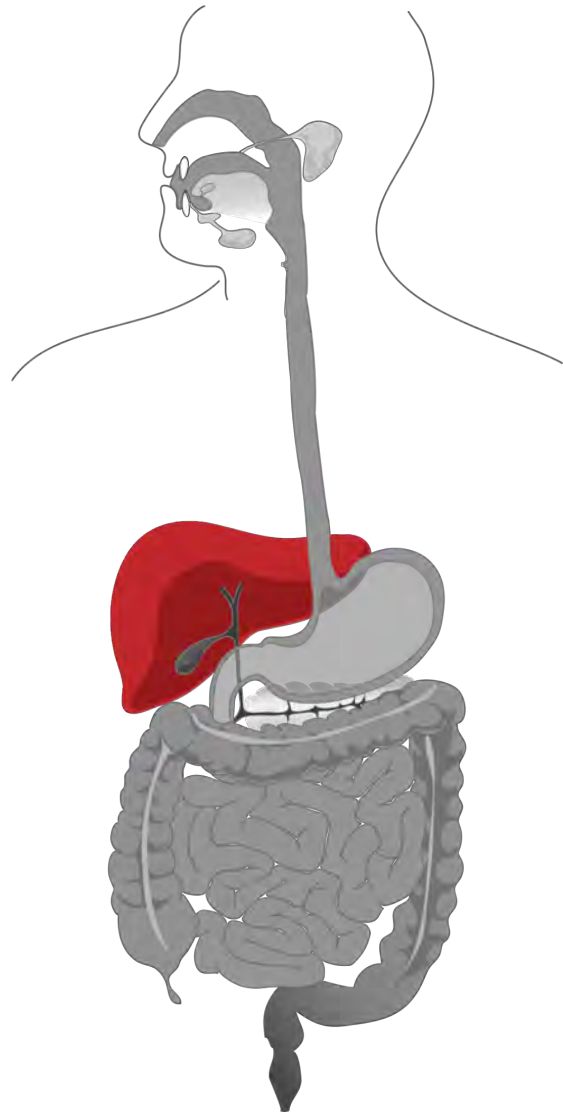

liver



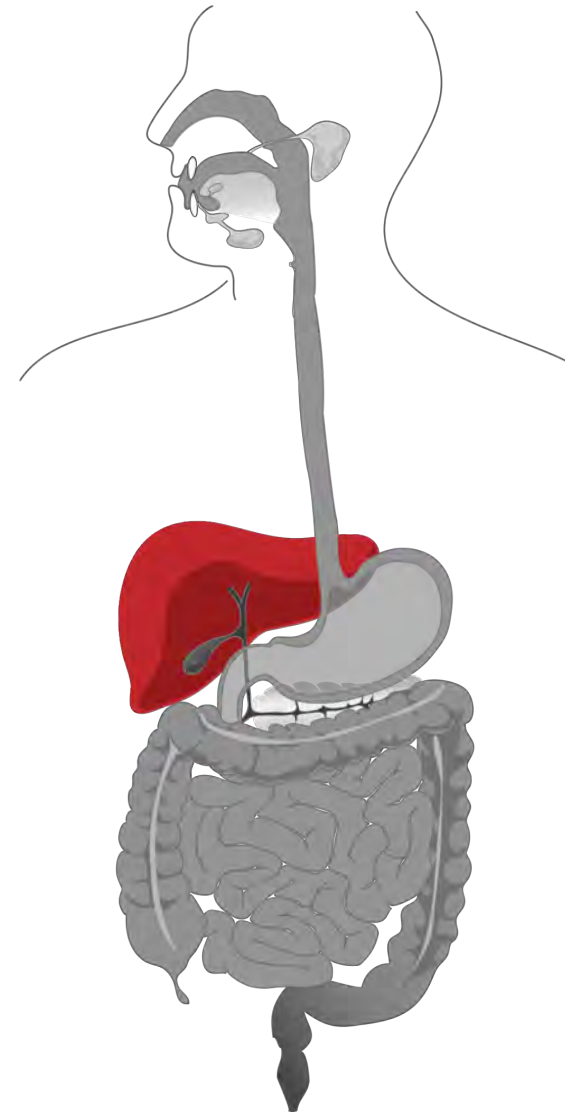

liver



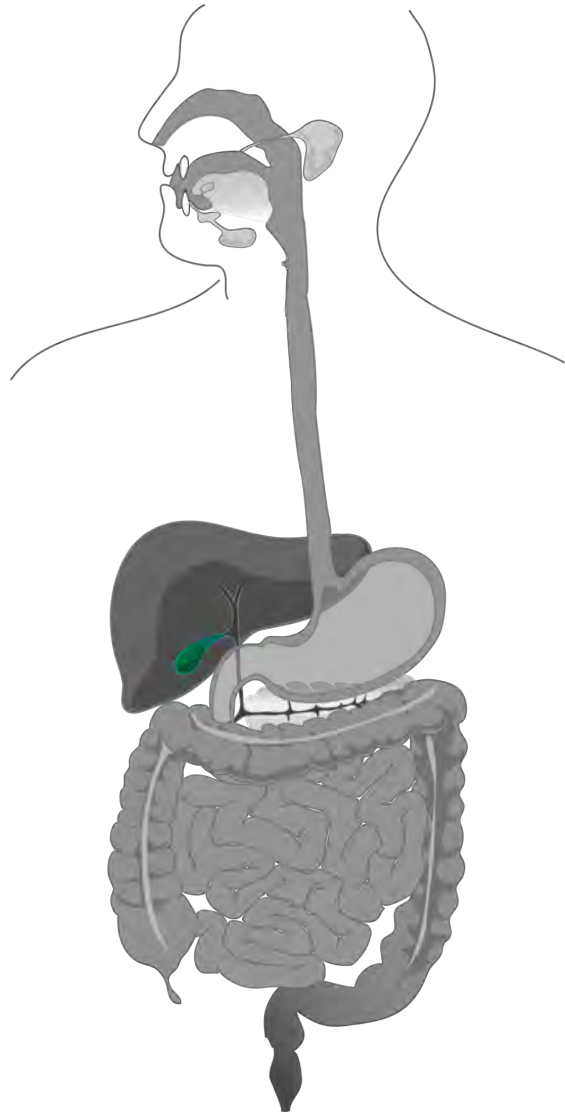

gall bladder



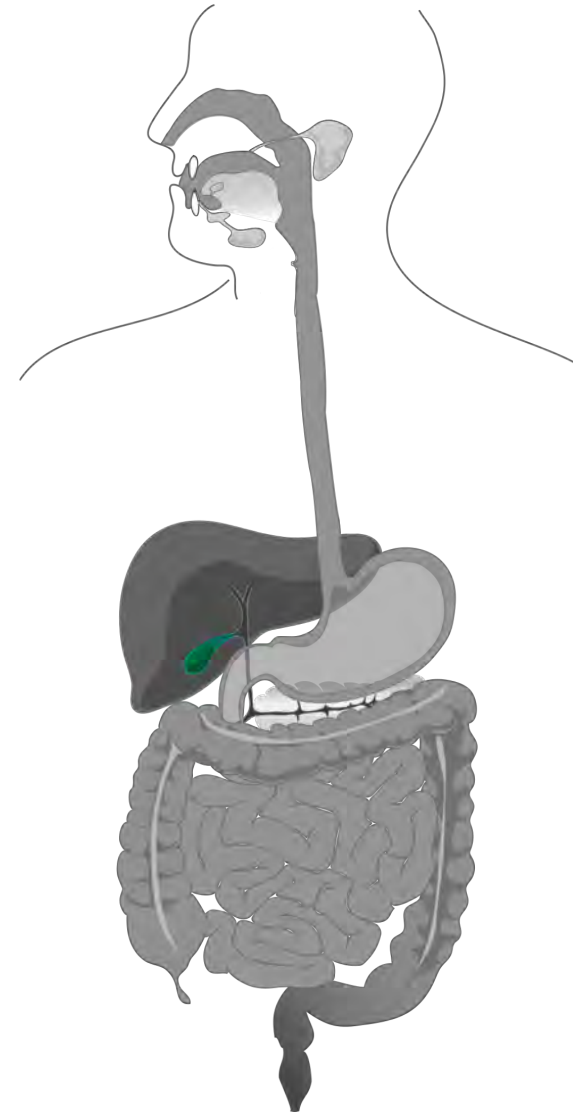

gall bladder



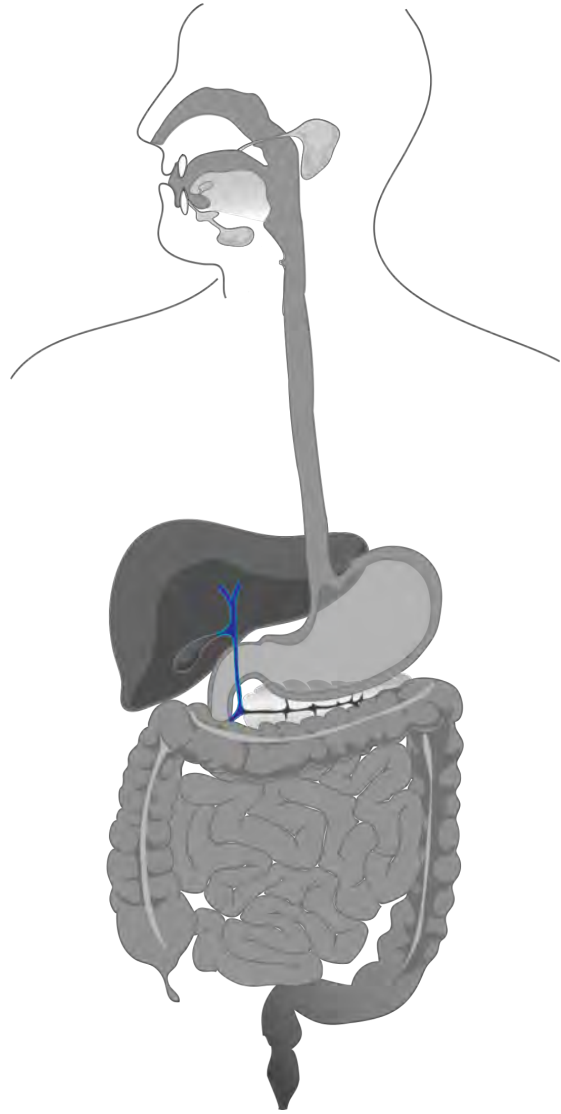

bile ducts



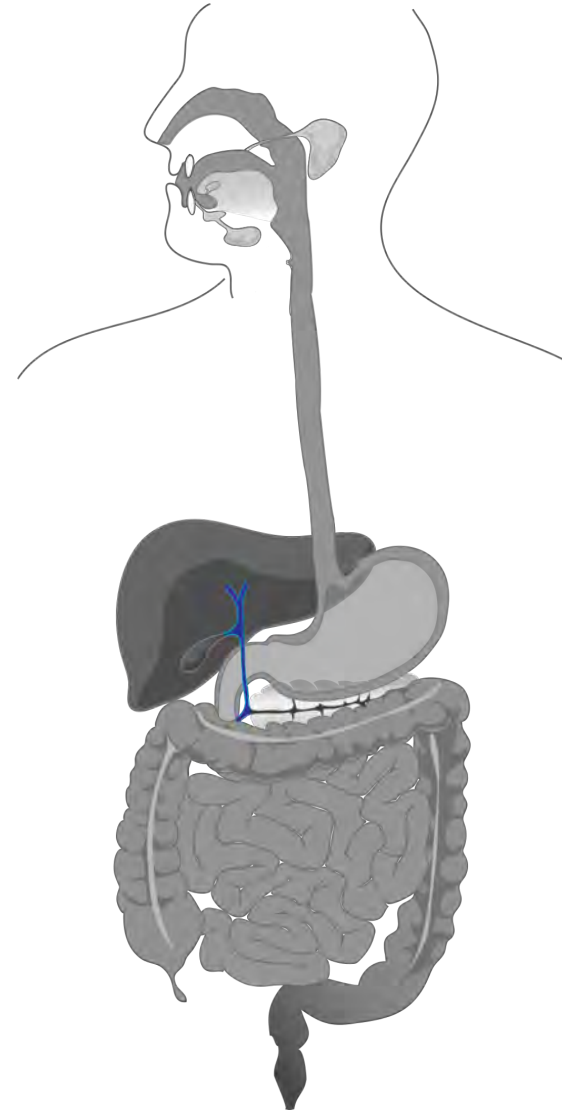

bile ducts



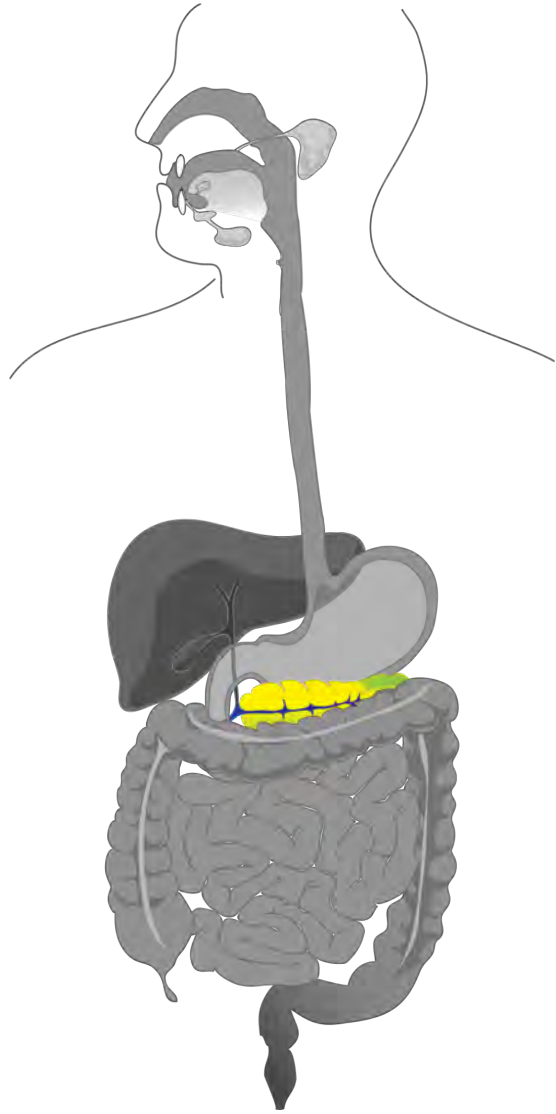

pancreas



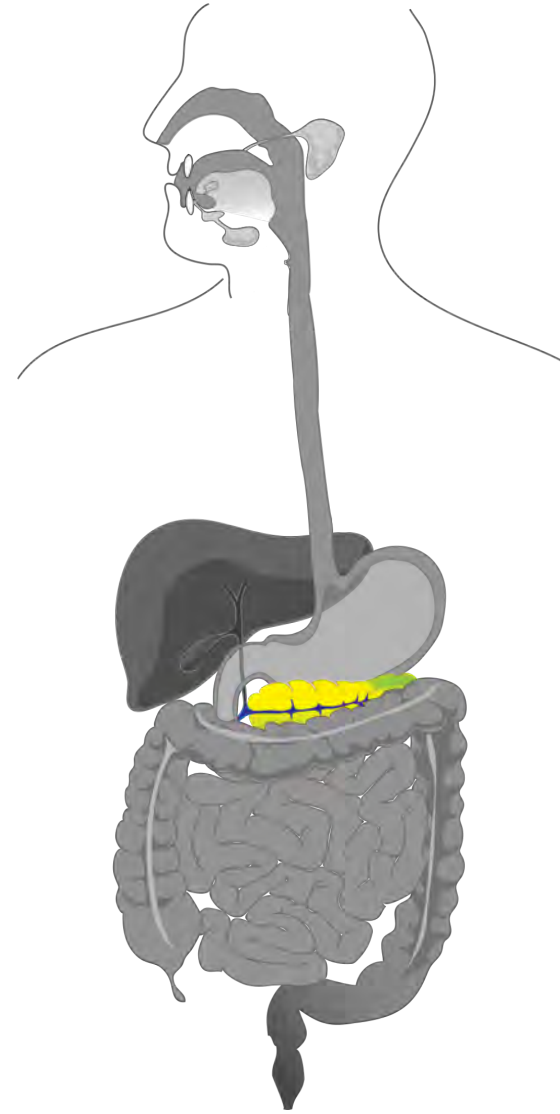

pancreas



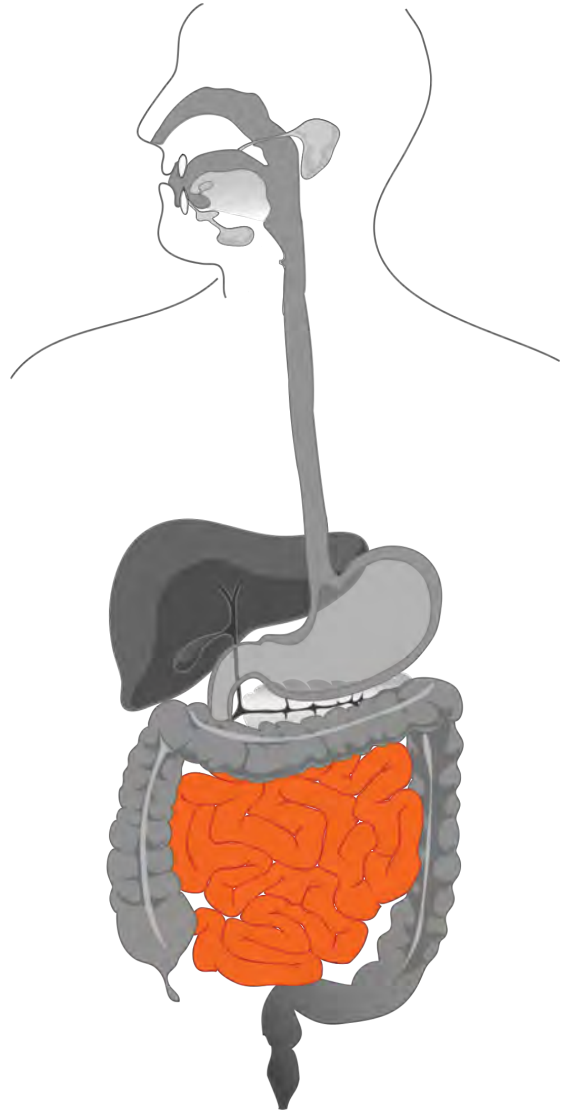

small intestine



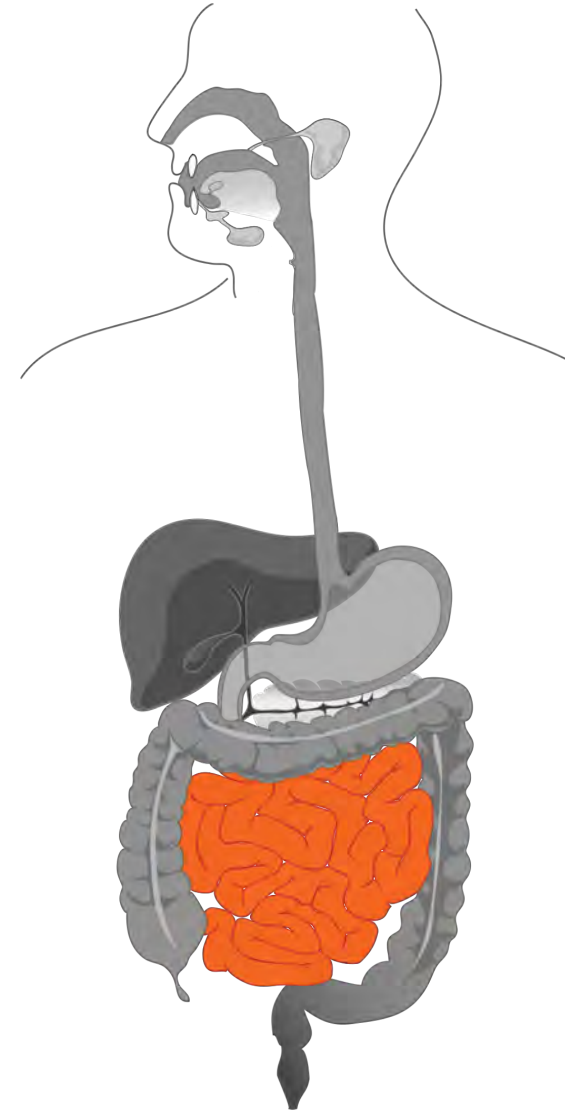

small intestine



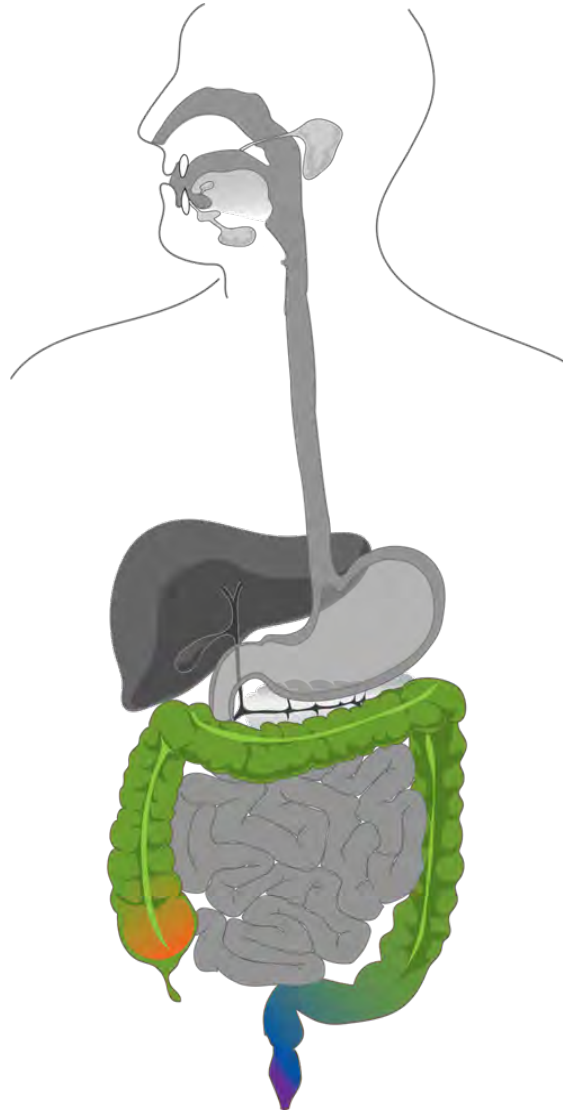

colon



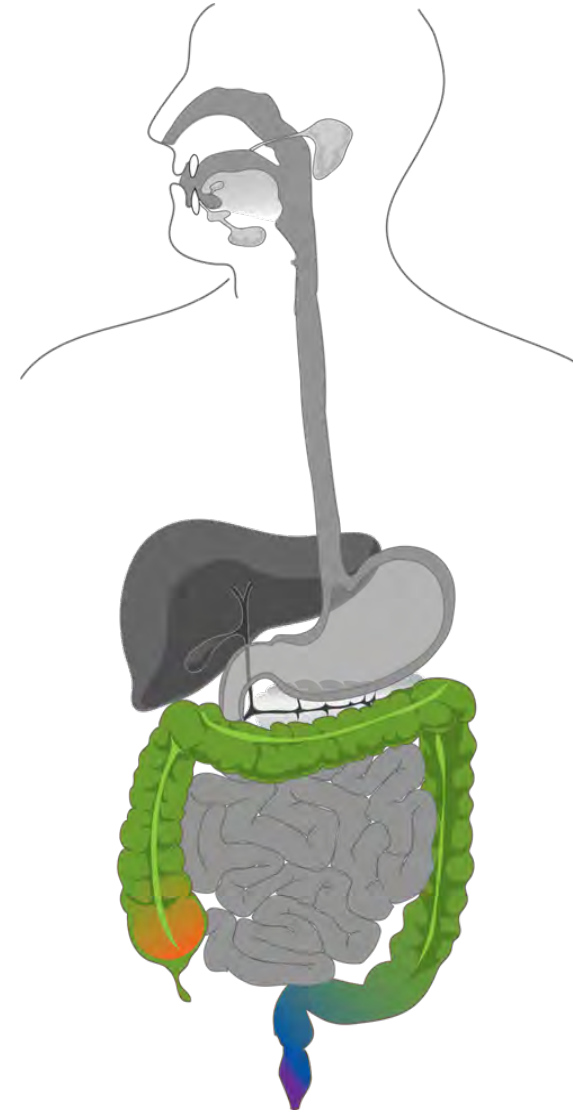

colon



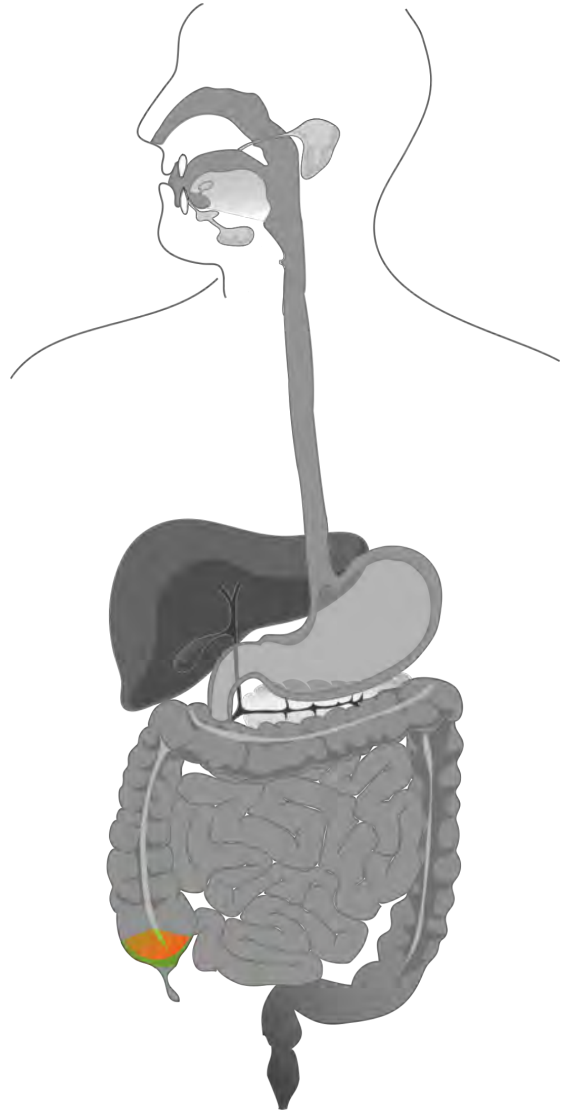

cecum



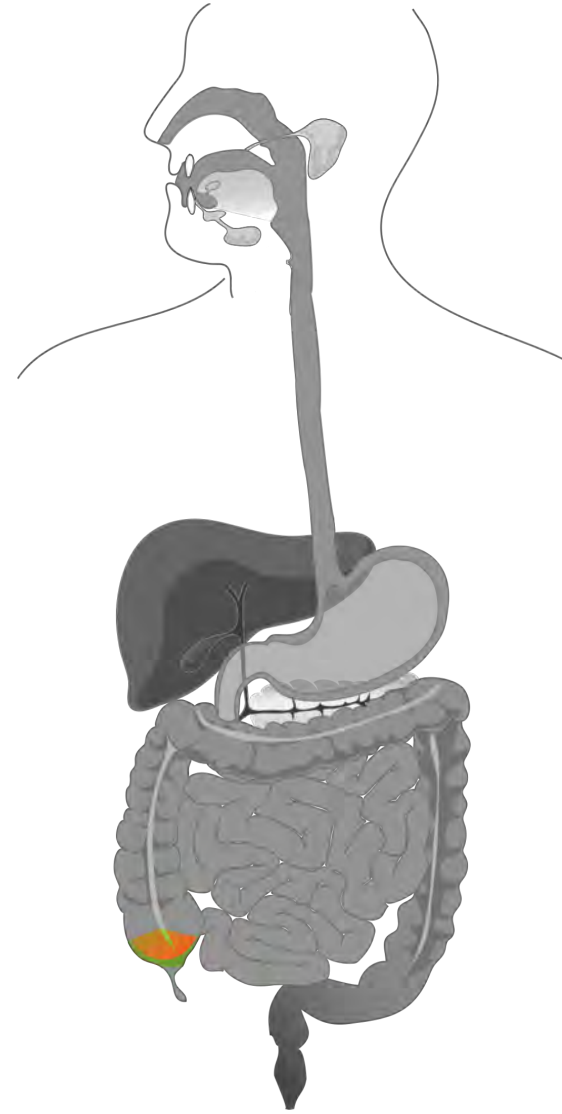

cecum



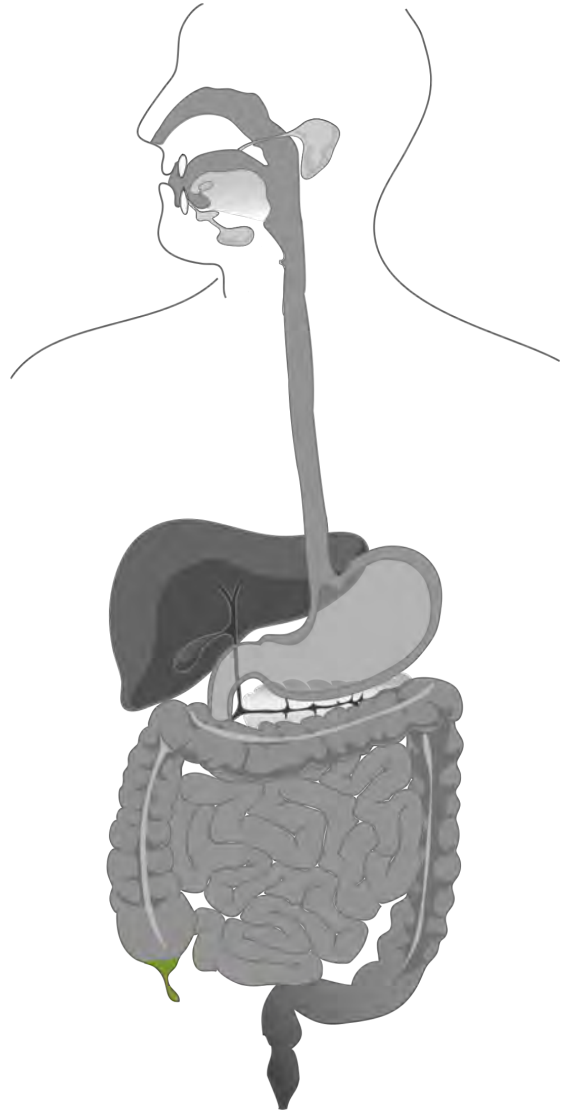

appendix



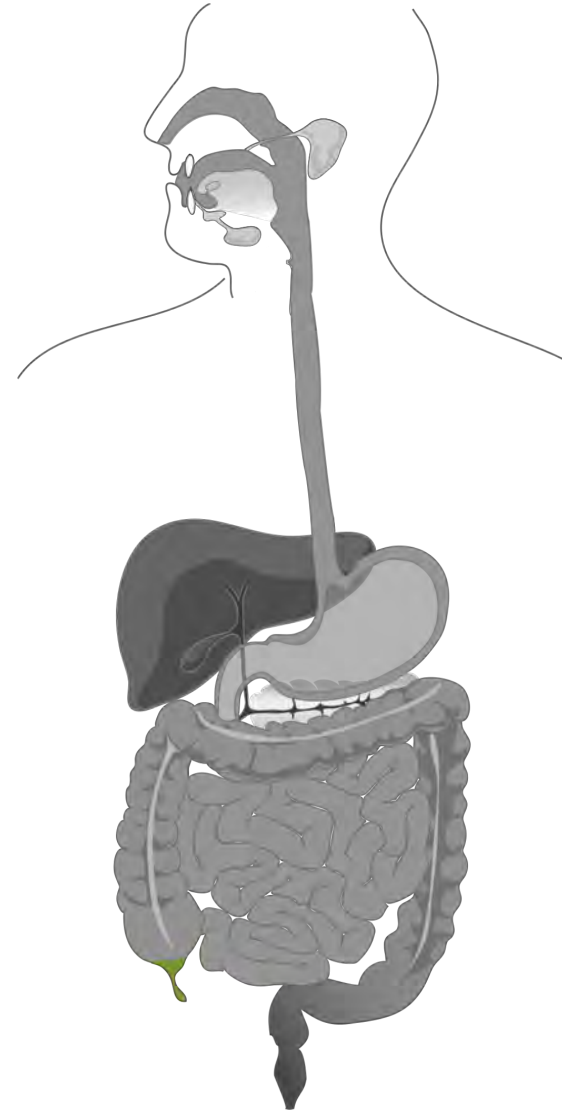

appendix



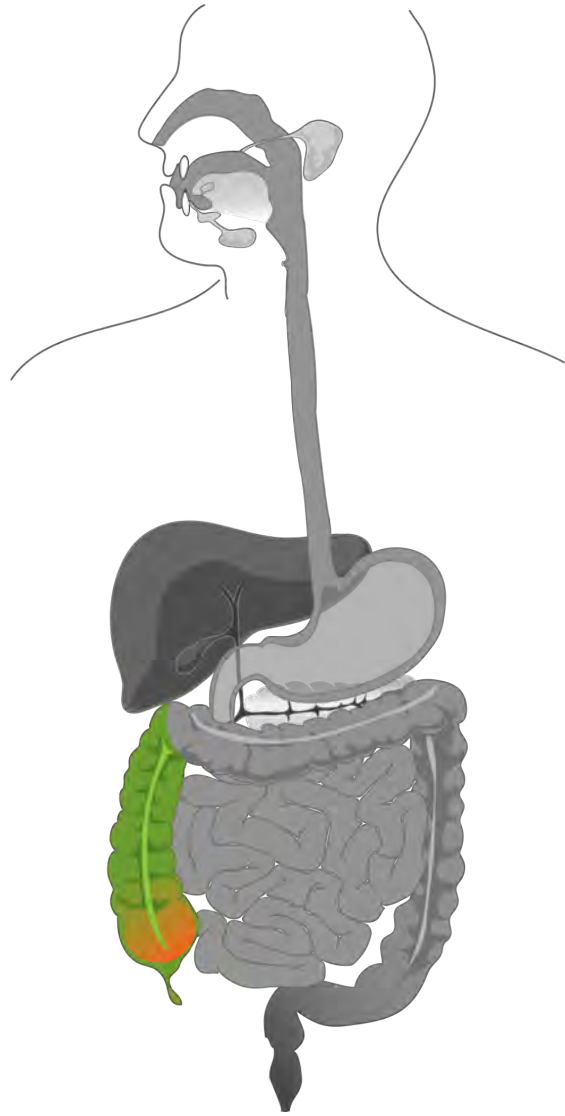

ascending colon



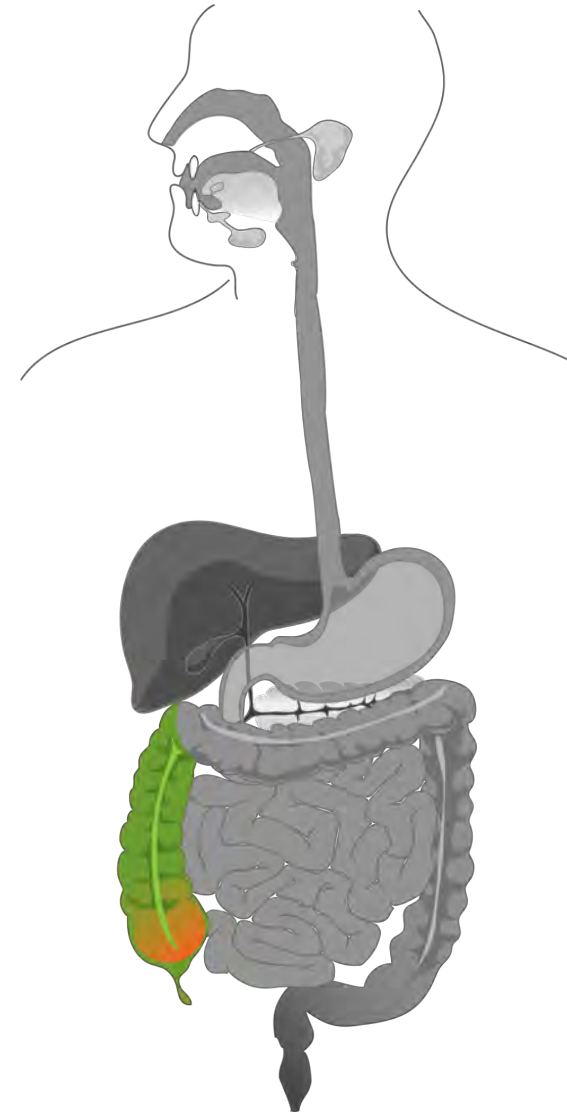

ascending colon



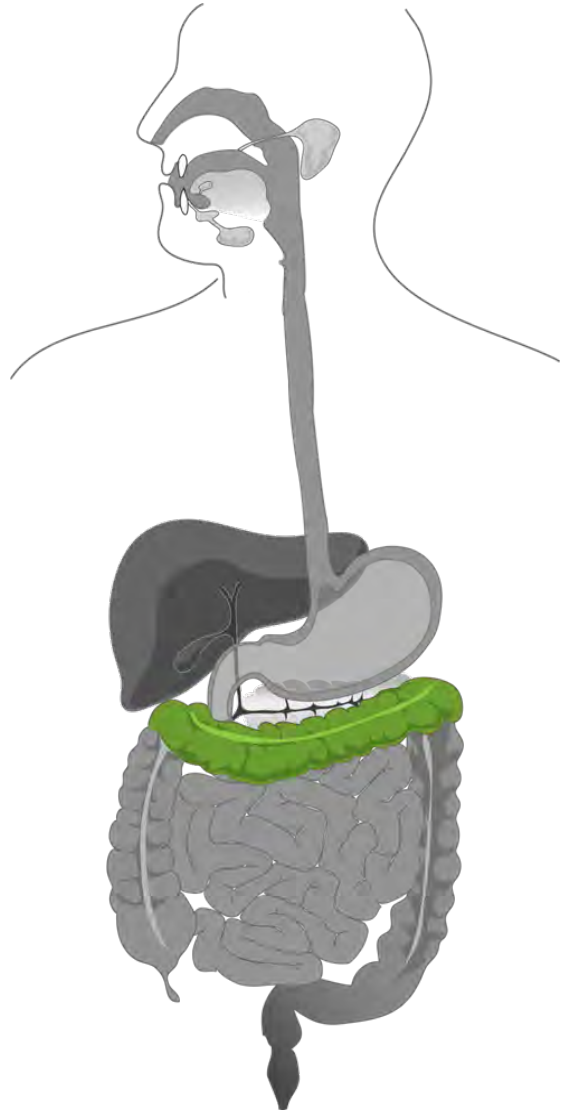

transverse colon



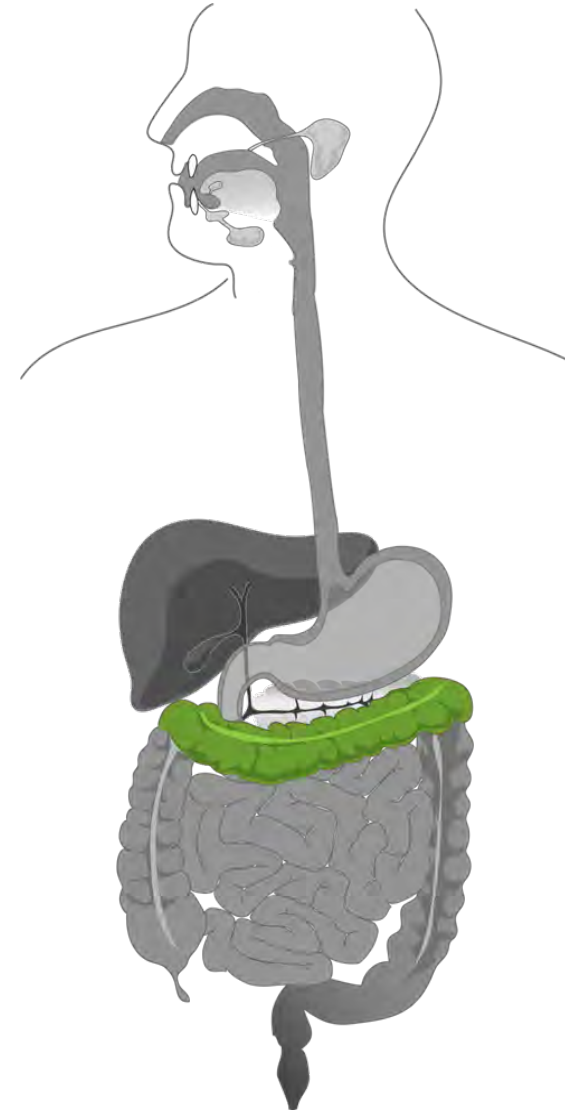

transverse colon



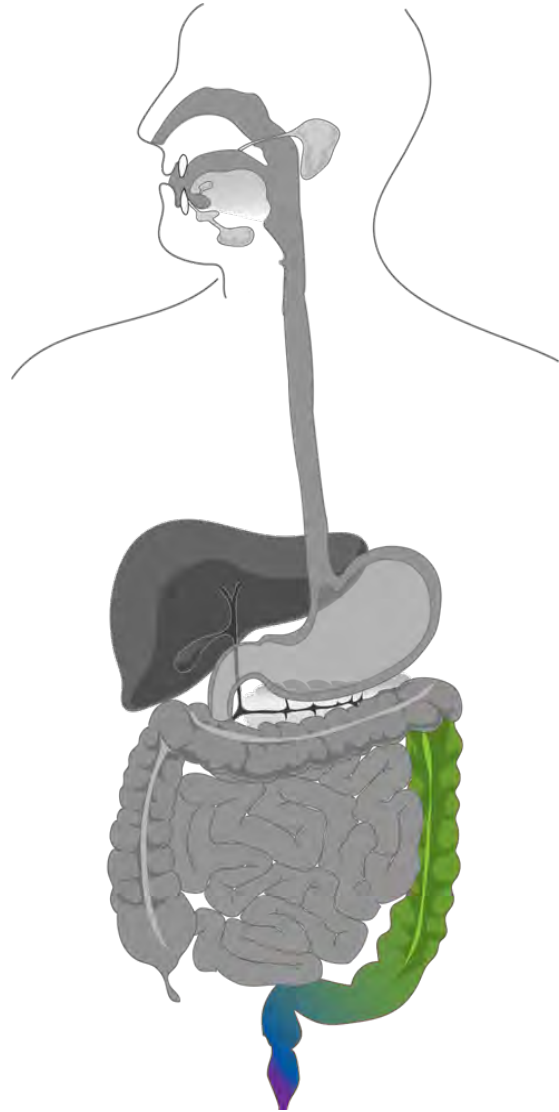

descending colon



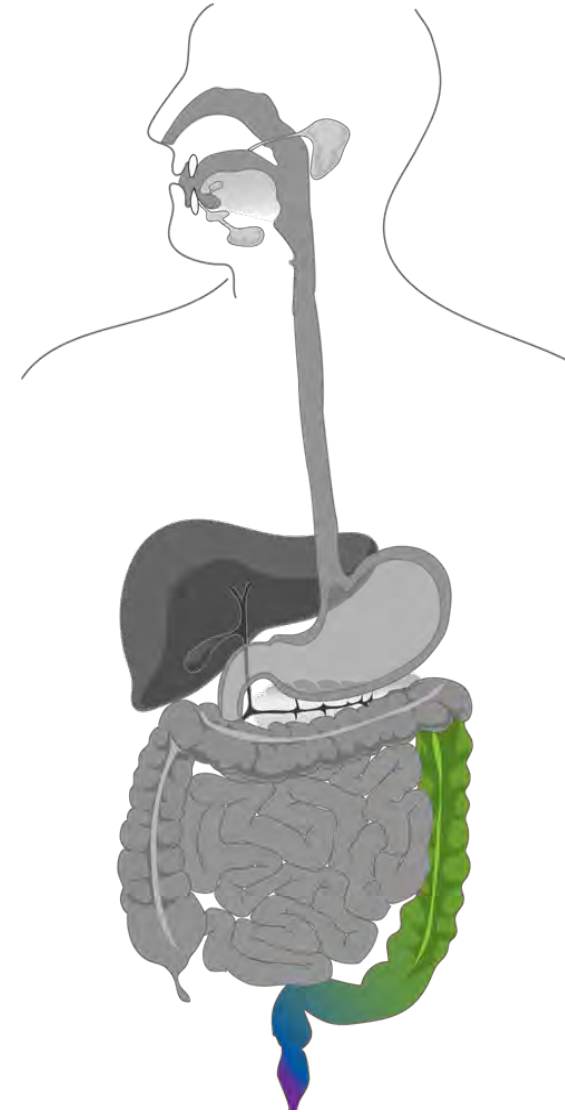

descending colon



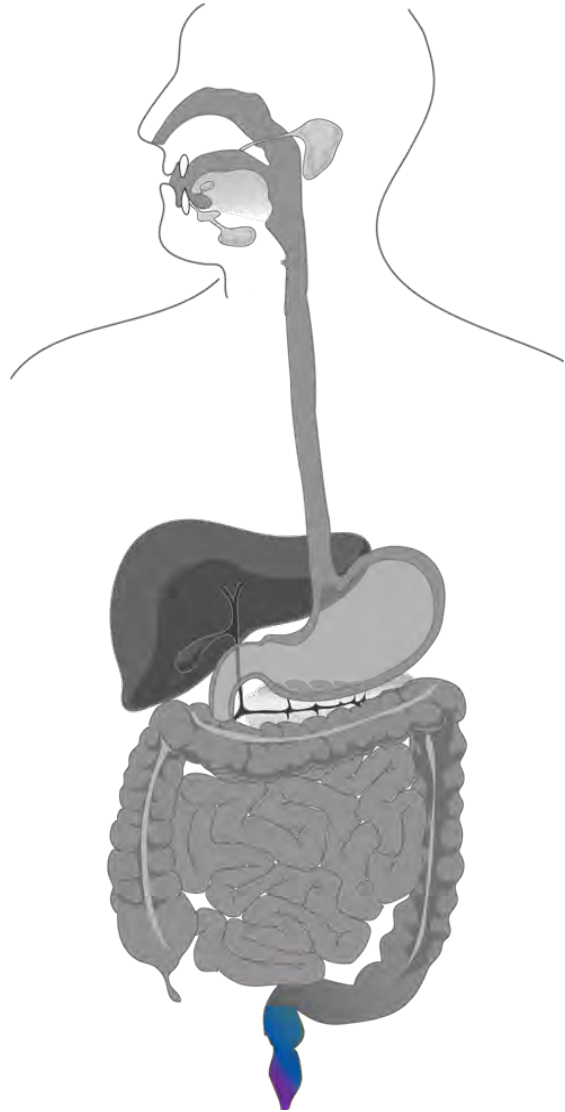

rectum



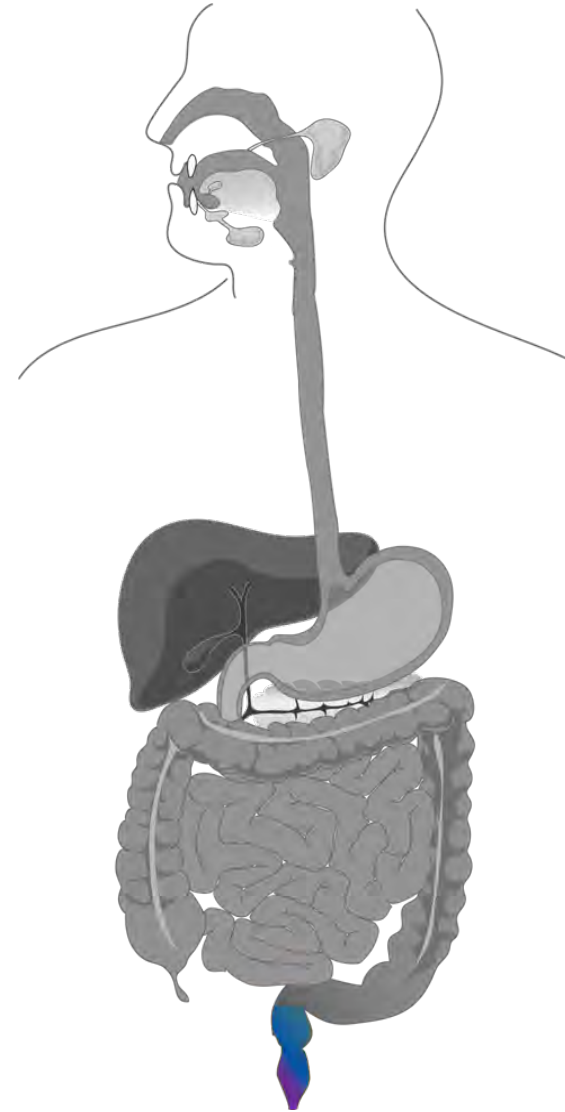

rectum



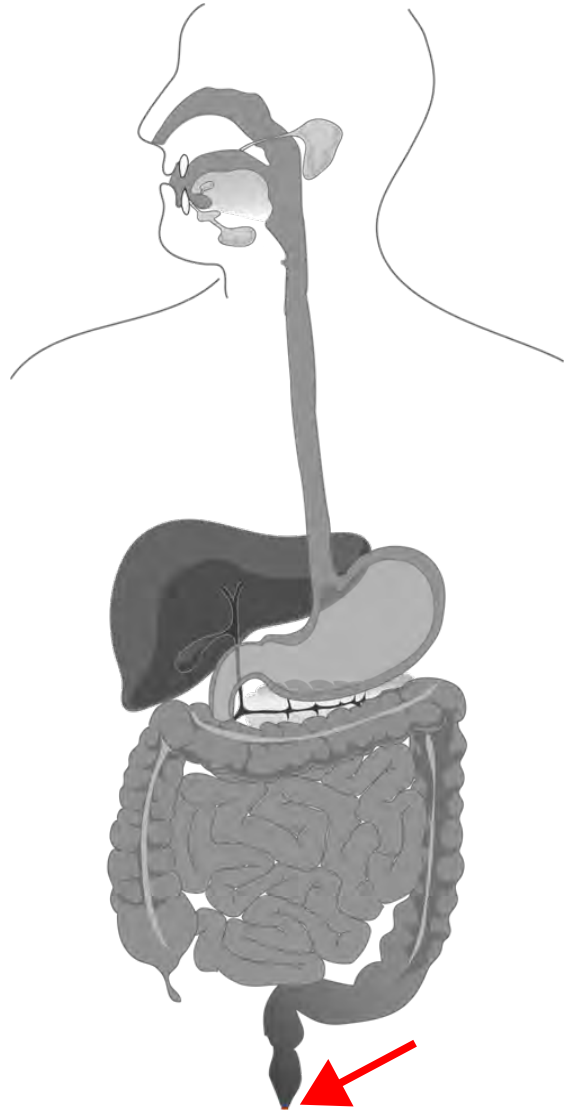

anus



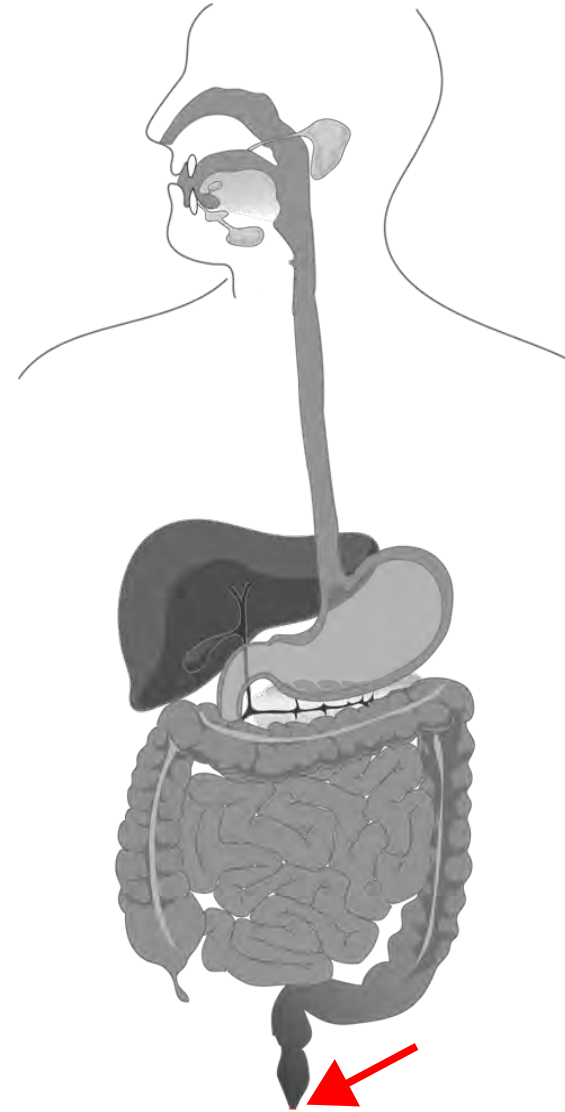

anus

picture: https://commons.wikimedia.org/wiki/Main_Page

edited with: <https://www.gimp.org/> and <https://inkscape.org/de/>

font: KG Primary Penmanship 2