cráneo humano



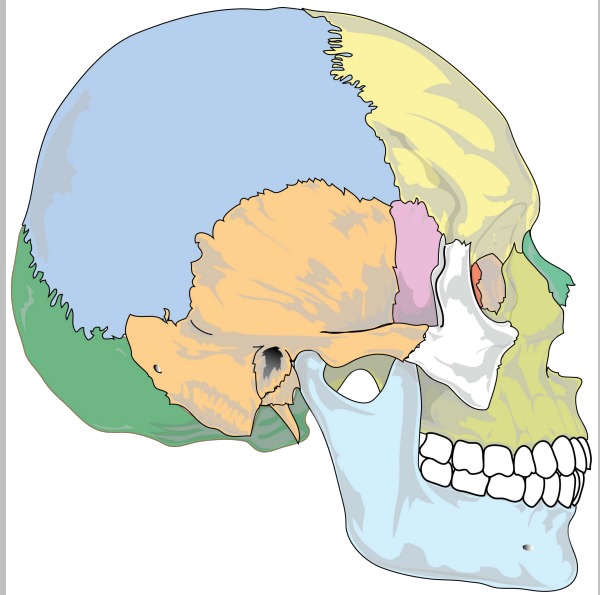

cráneo humano



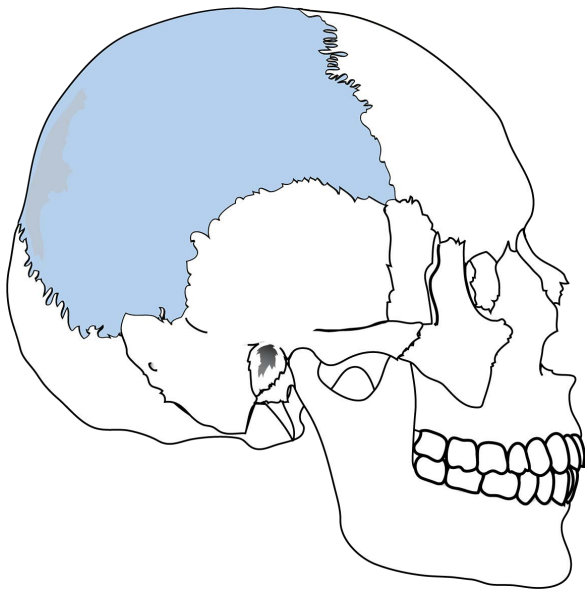

hueso parietal



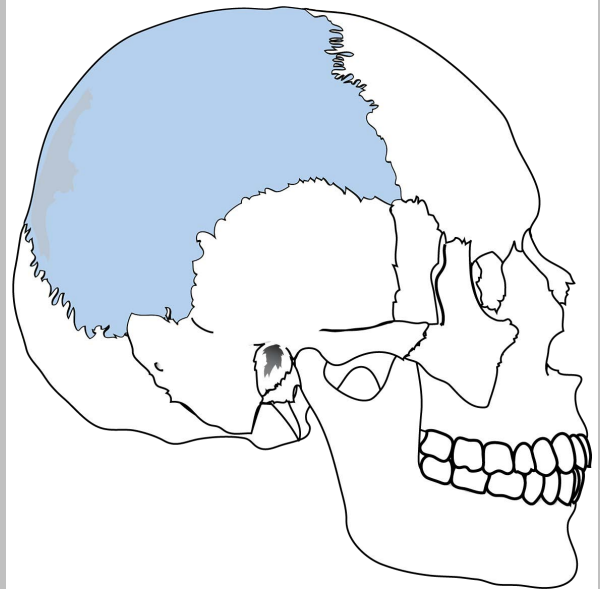

hueso parietal



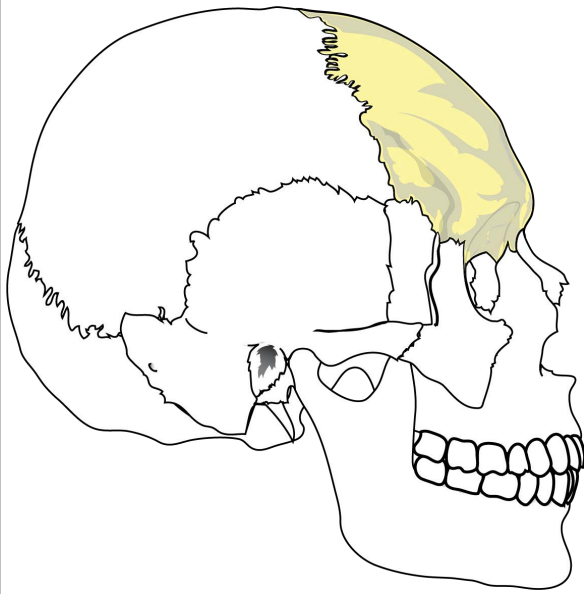

hueso frontal



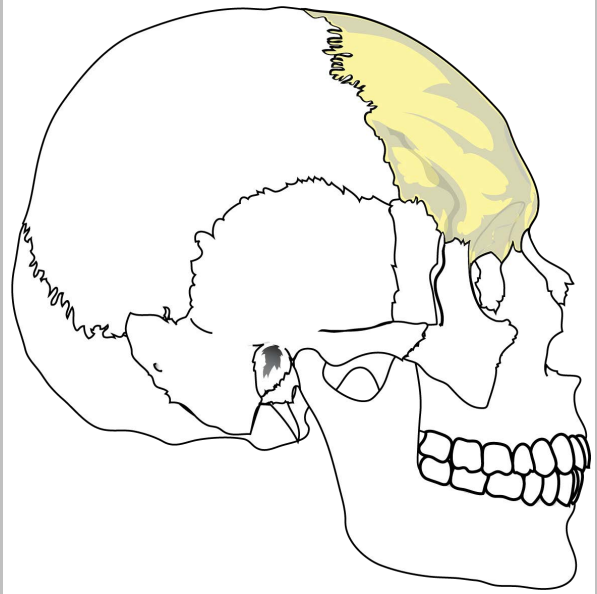

hueso frontal



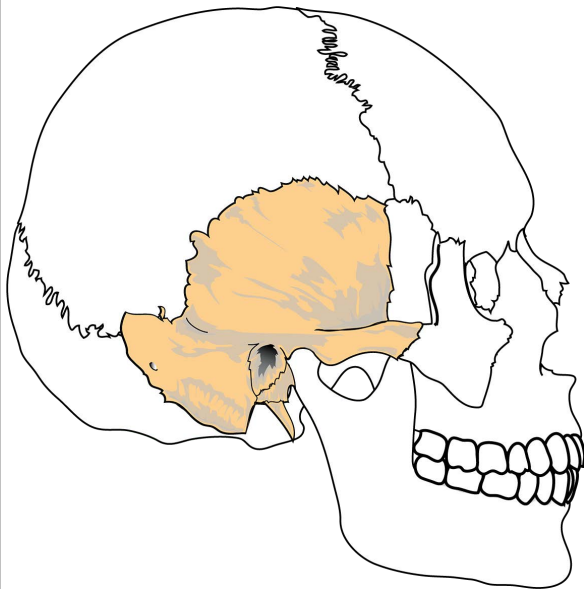

hueso temporal



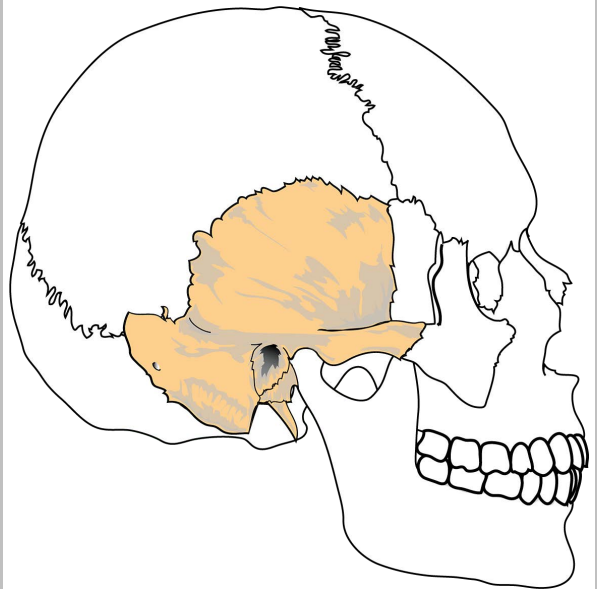

hueso temporal



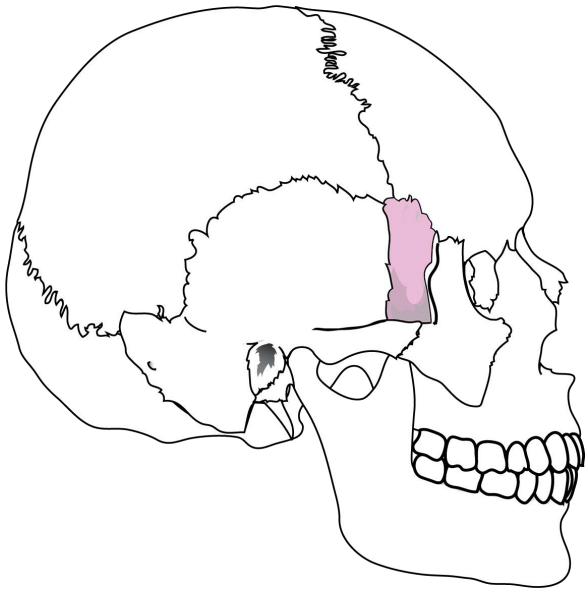

hueso esfenoide



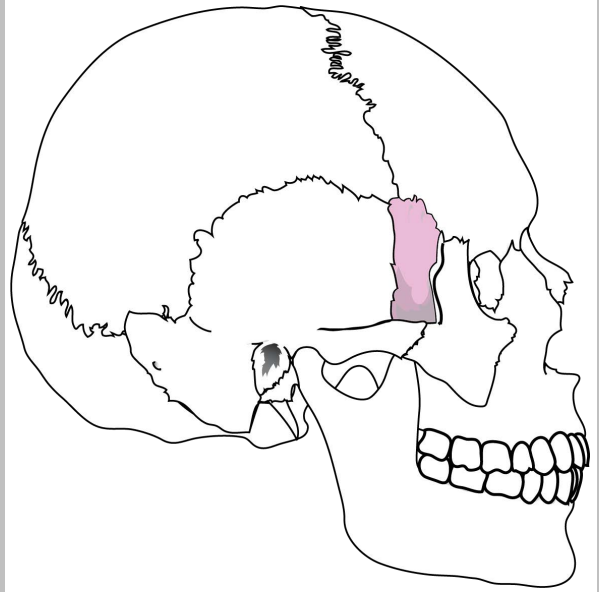

hueso esfenoide



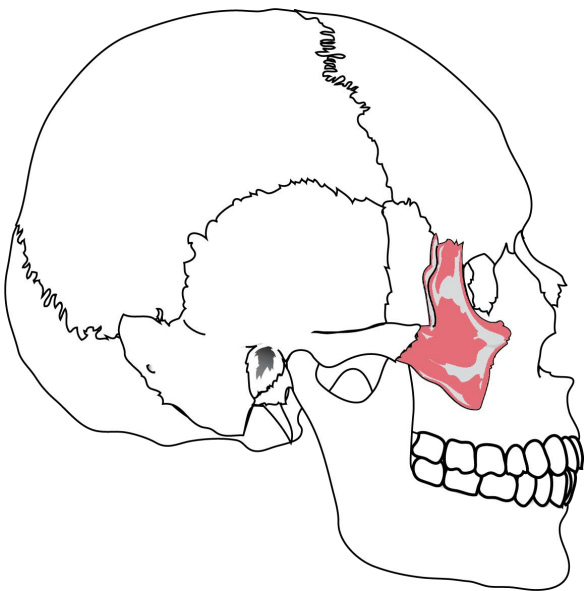

hueso cigomático



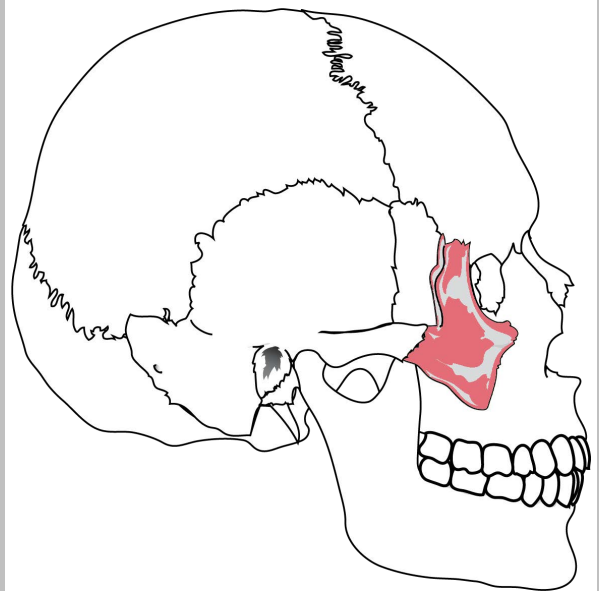

hueso cigomático



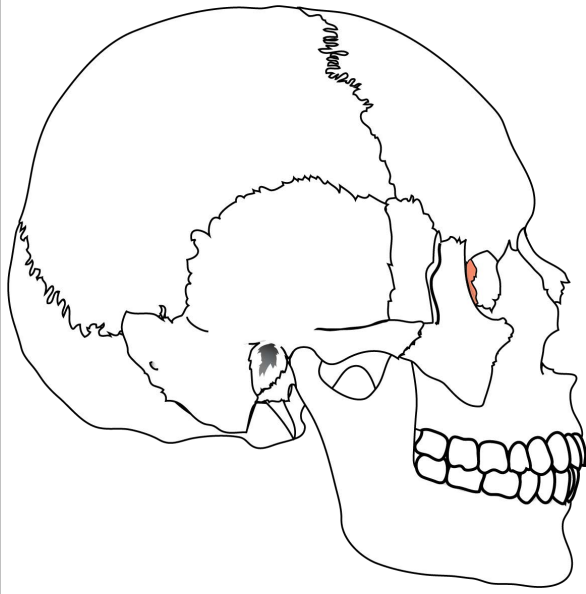

hueso etmoides



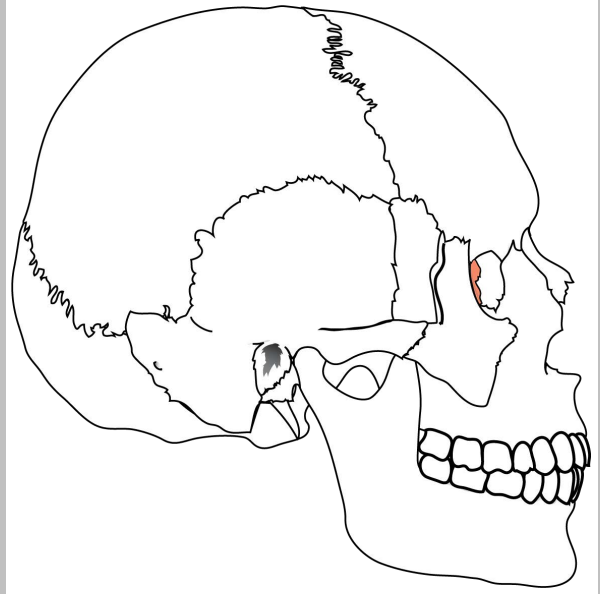

hueso etmoides



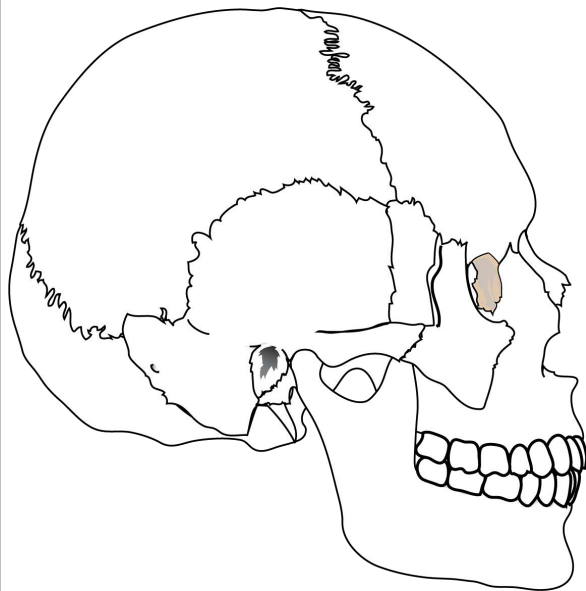

hueso lagrimal



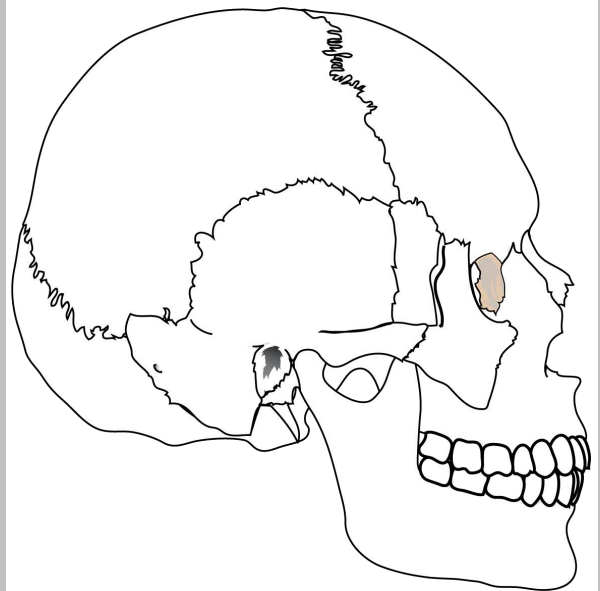

hueso lagrimal



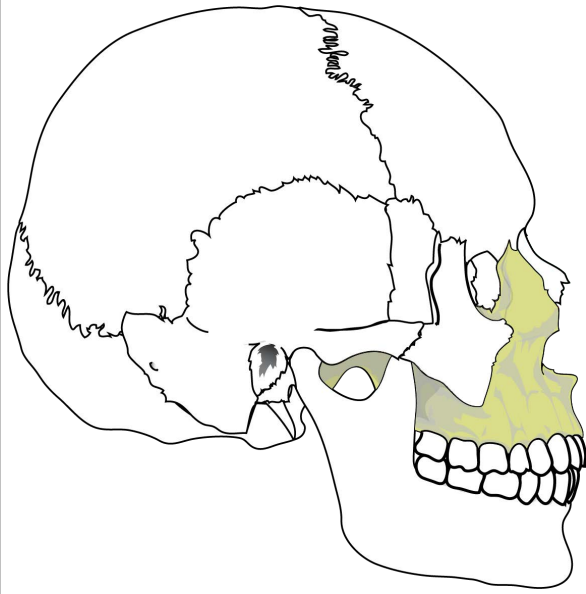

mandíbula superior



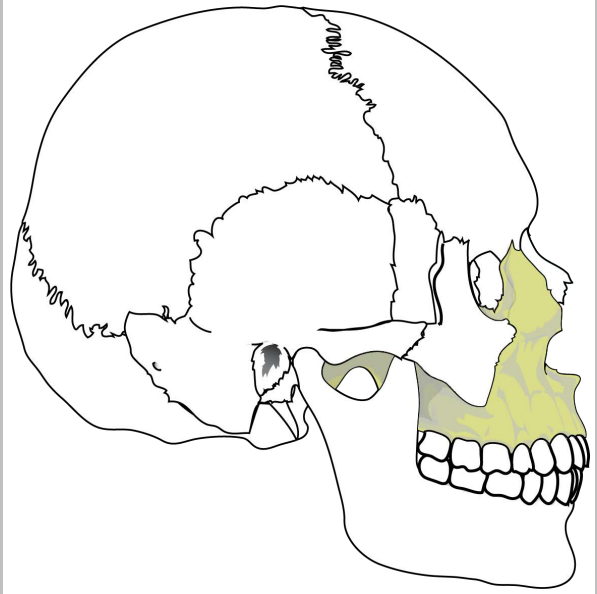

mandíbula superior



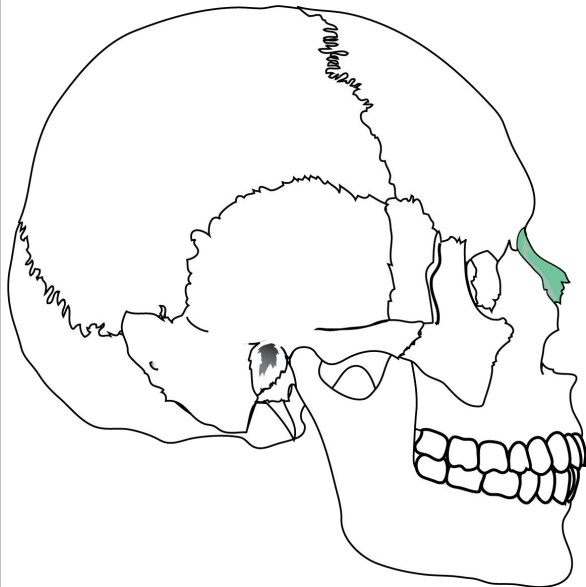

hueso nasal



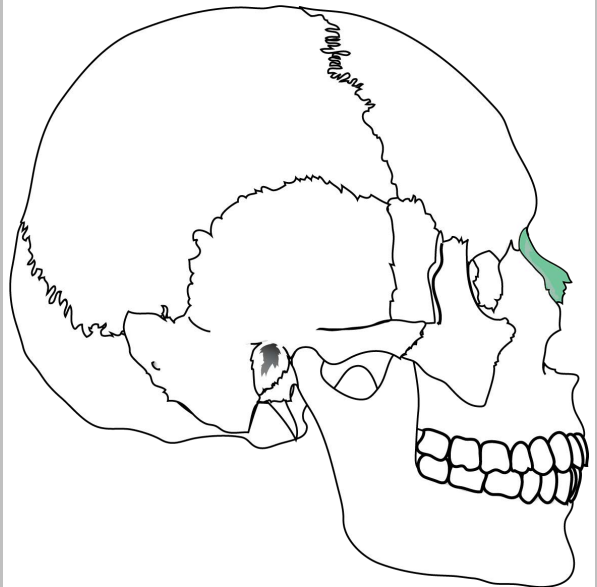

hueso nasal



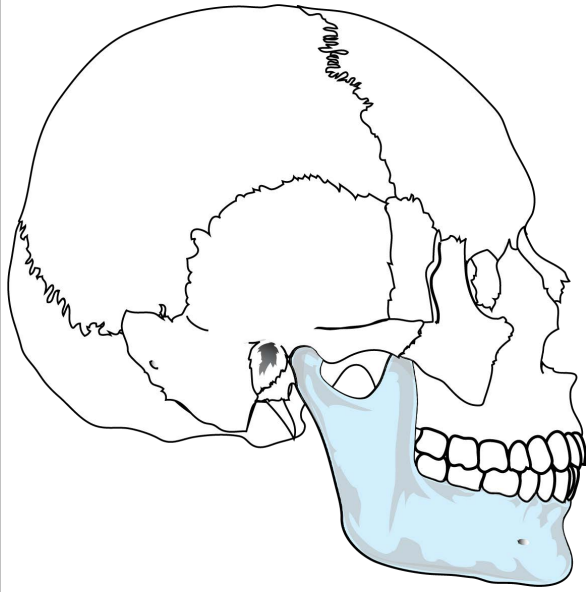

mandíbula inferior



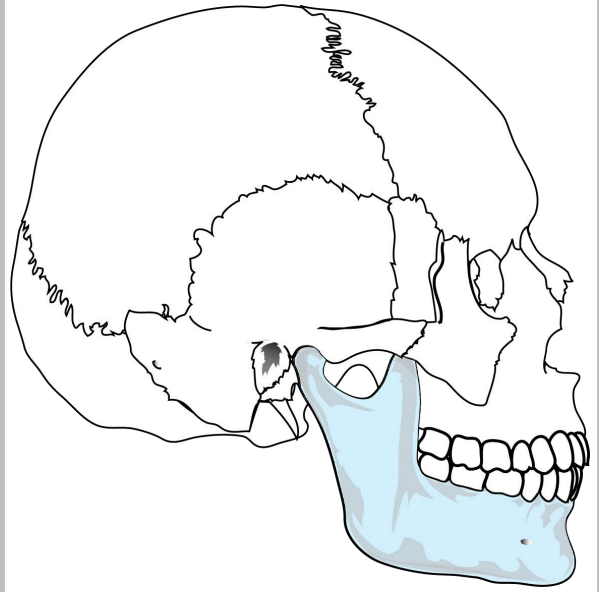

mandíbula inferior



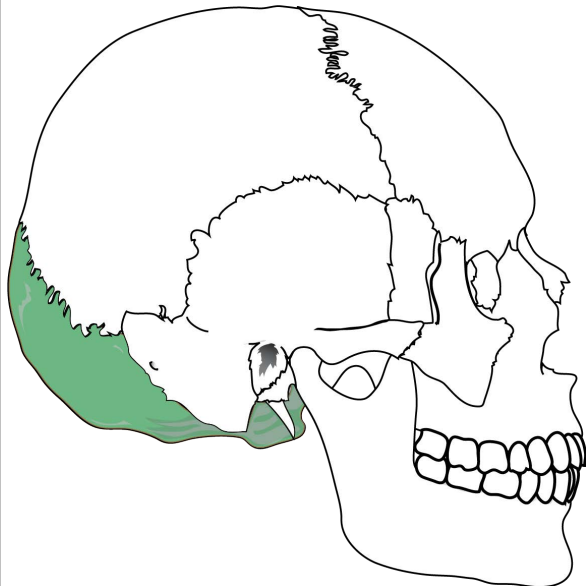

hueso occipital



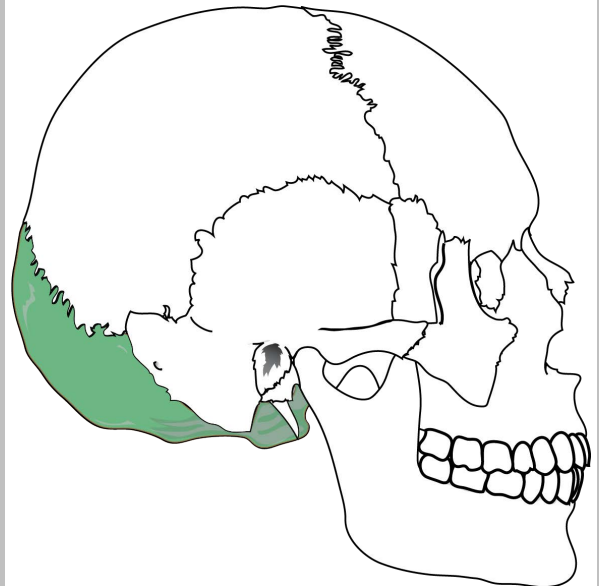

hueso occipital



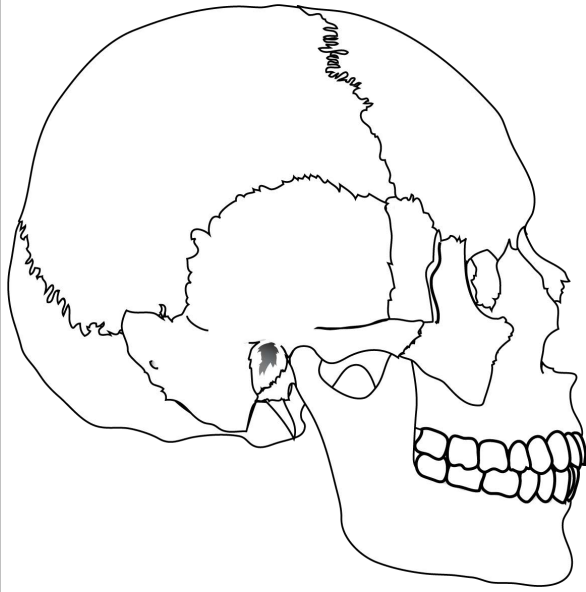

cráneo humano
blanco



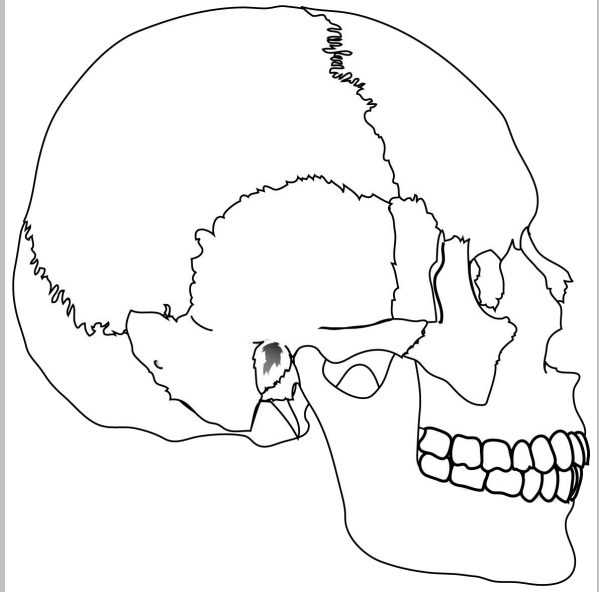

cráneo humano
blanco

Quellen

[File:Crâne nolables.svg - Wikimedia Commons](#)

[Crâne 2.svg](#): LadyofHats [Jcwf](#), [Crâne nolables](#), Farben entfernt, rote Linien entfernt, [CC0 1.0](#)

[Paola it](#), [Human skull nocolors](#), Schädel gedreht., [CC BY-SA 4.0](#)