scheletro umano



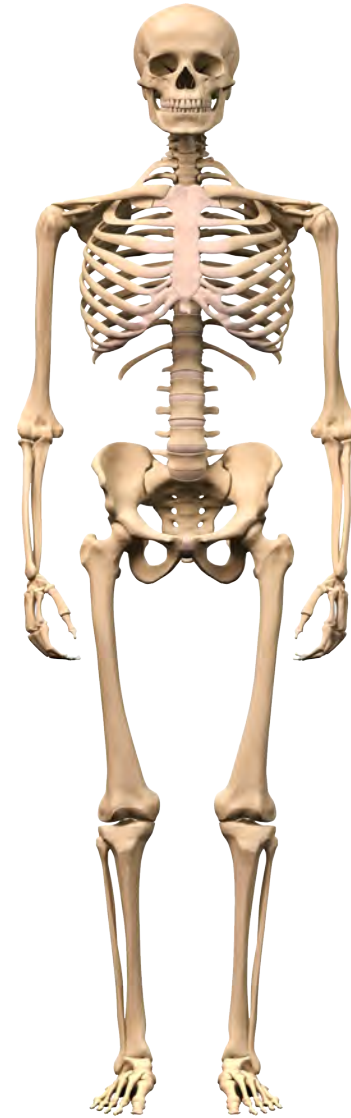

scheletro umano



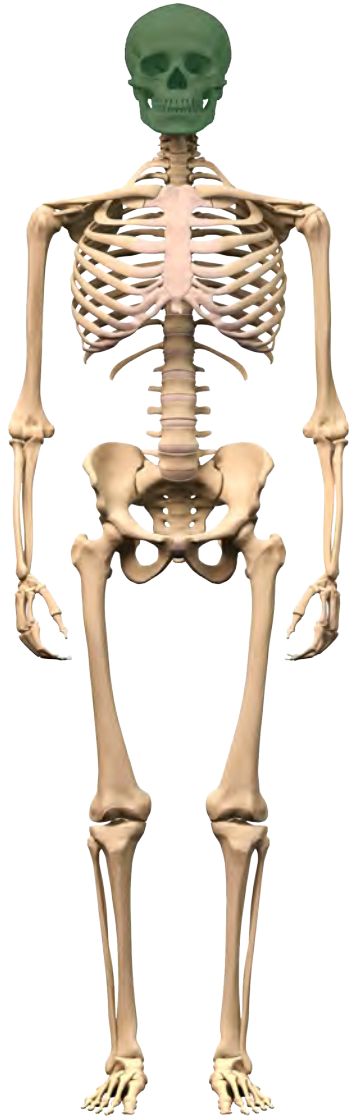

cranio



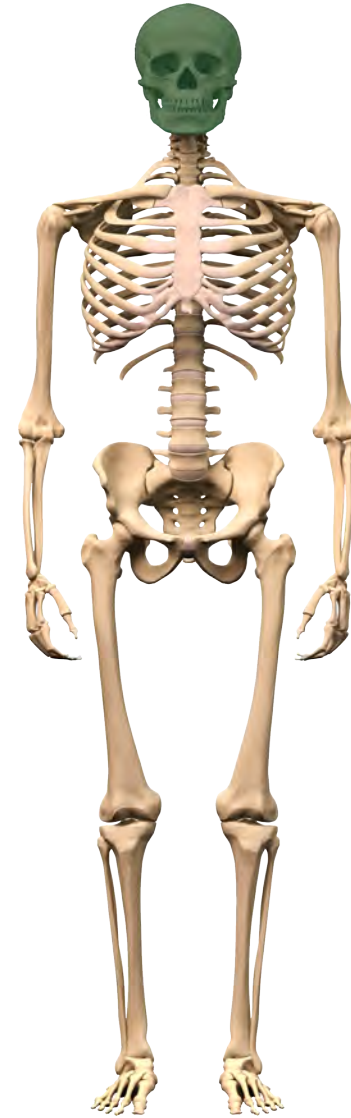

cranio



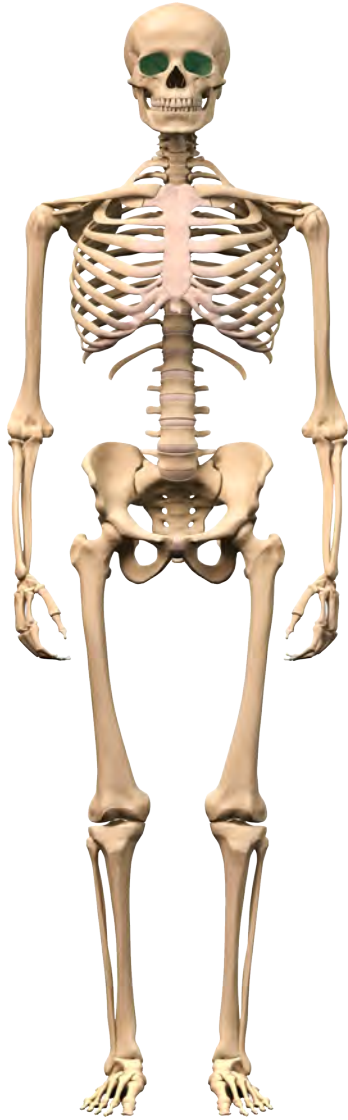

orbite oculari



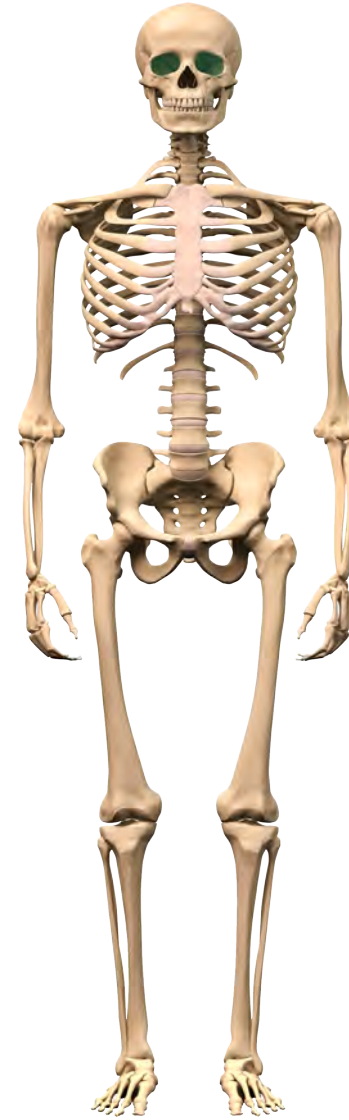

orbite oculari



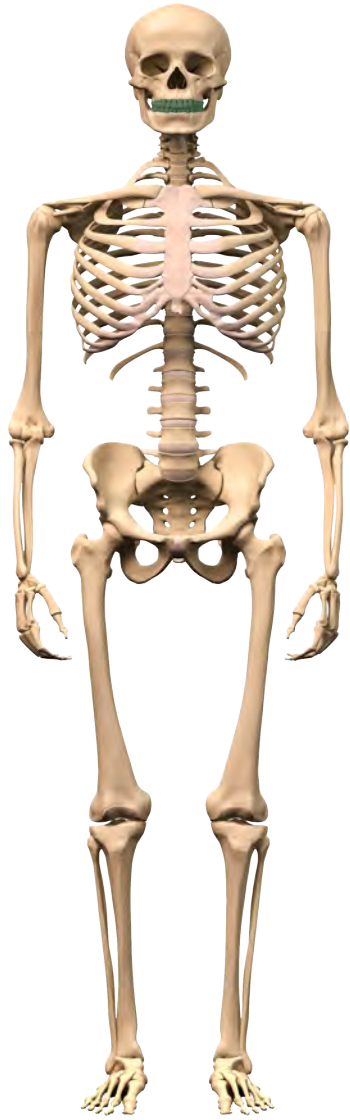

denti



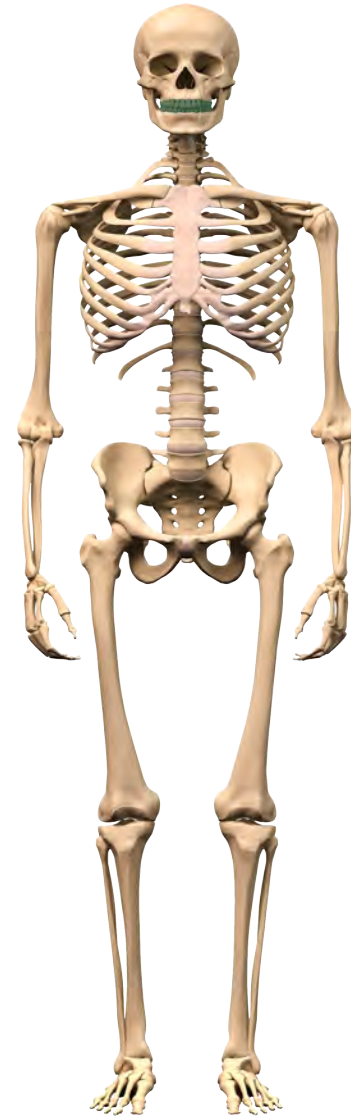

denti



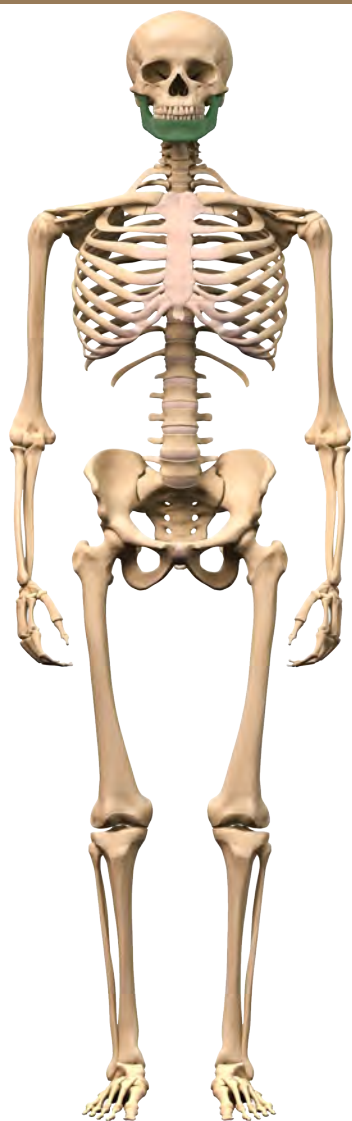

mascella inferiore



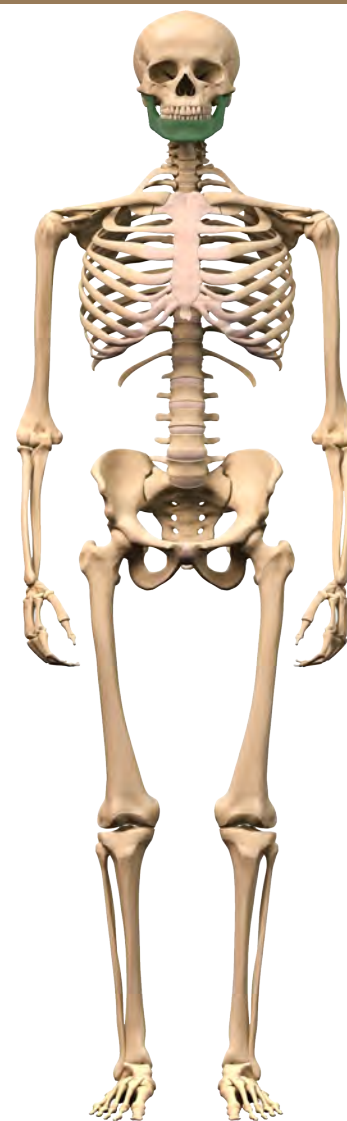

mascella inferiore



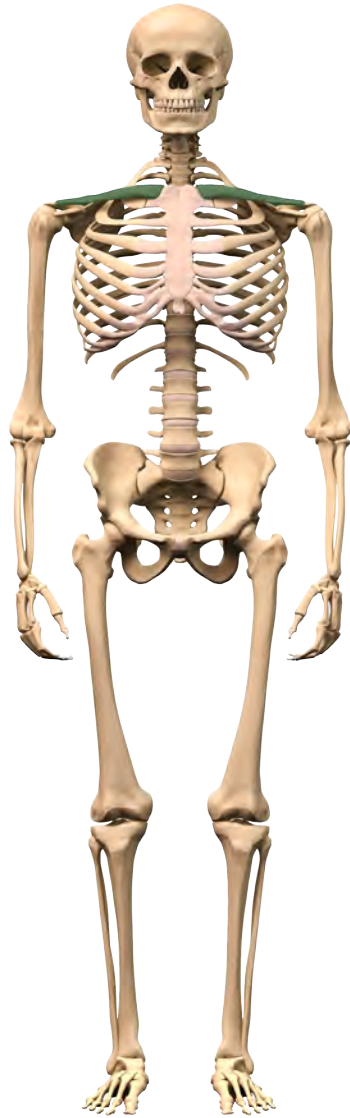

clavicola



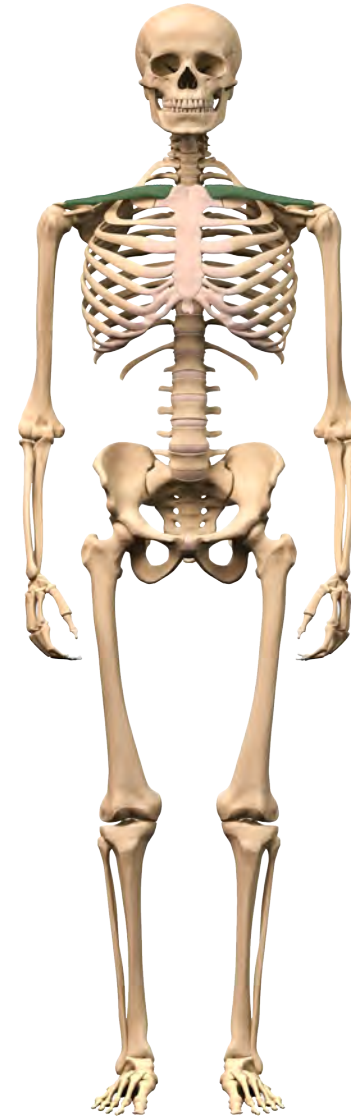

clavicola



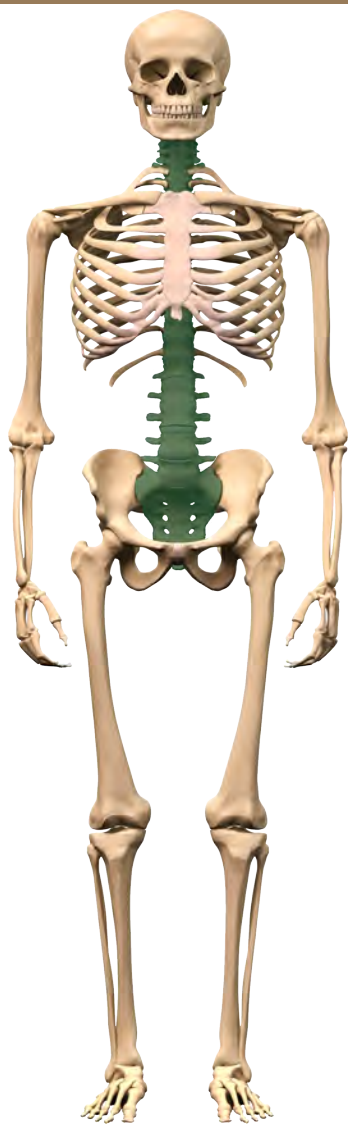

colonna vertebrale



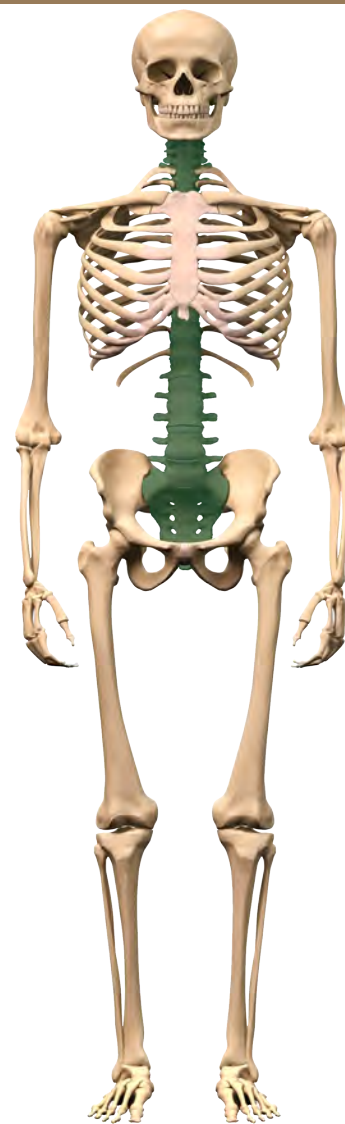

colonna vertebrale

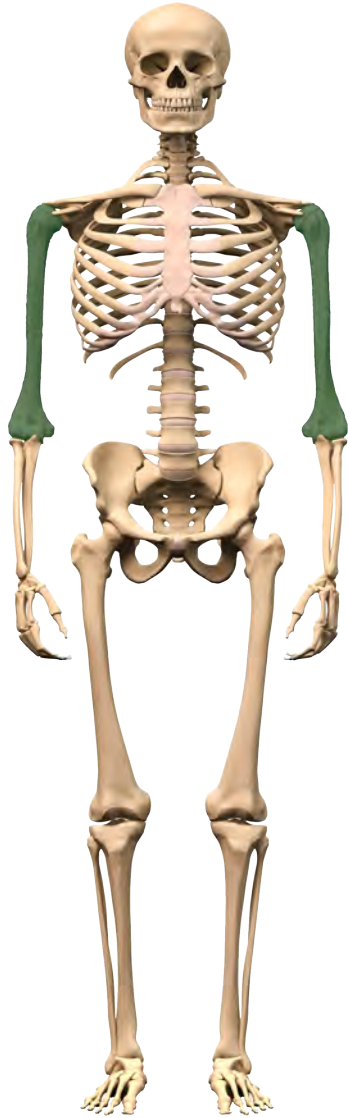

omero

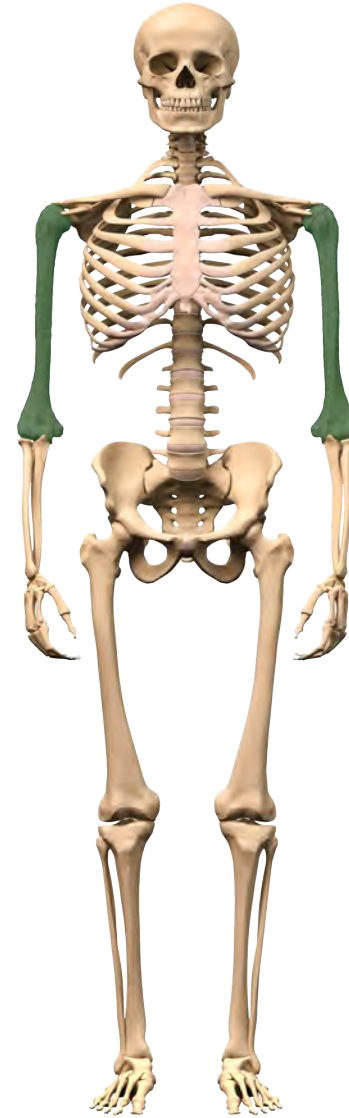

omero

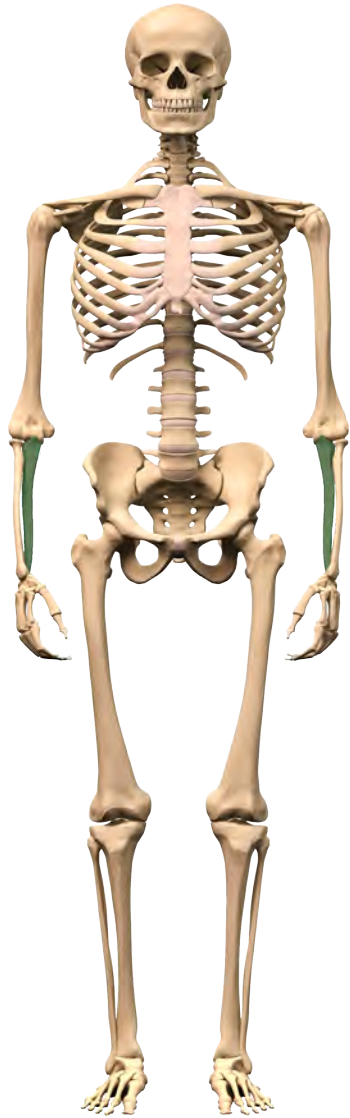

ulna



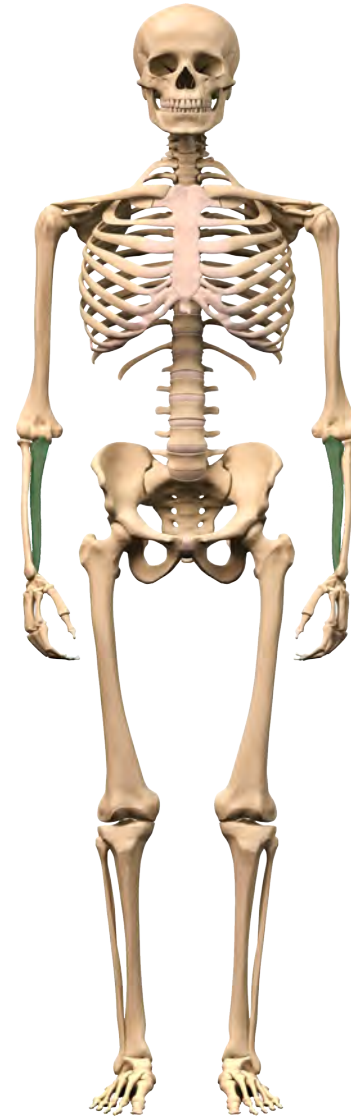

ulna



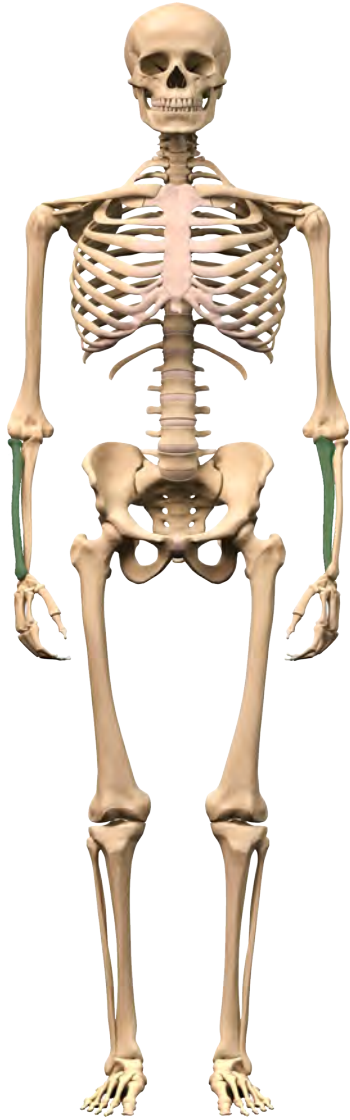

radio



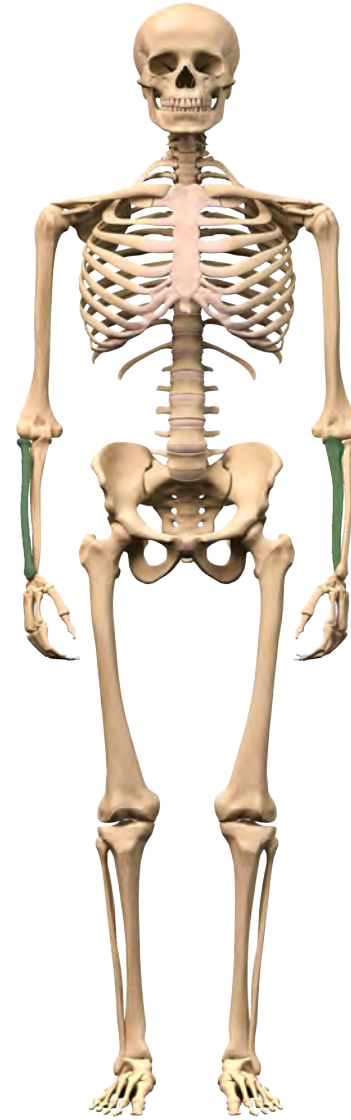

radio



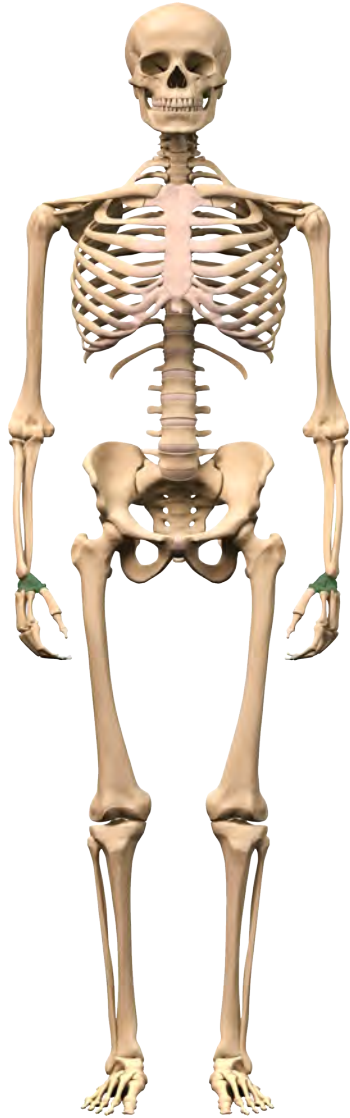

ossa carpali



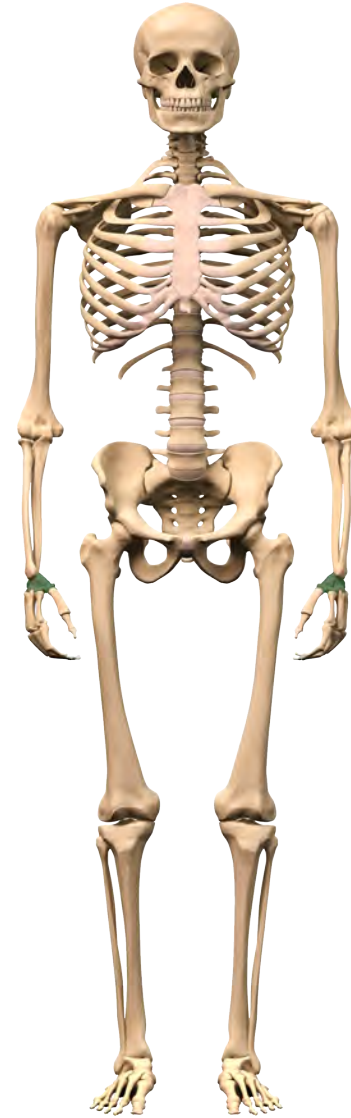

ossa carpali



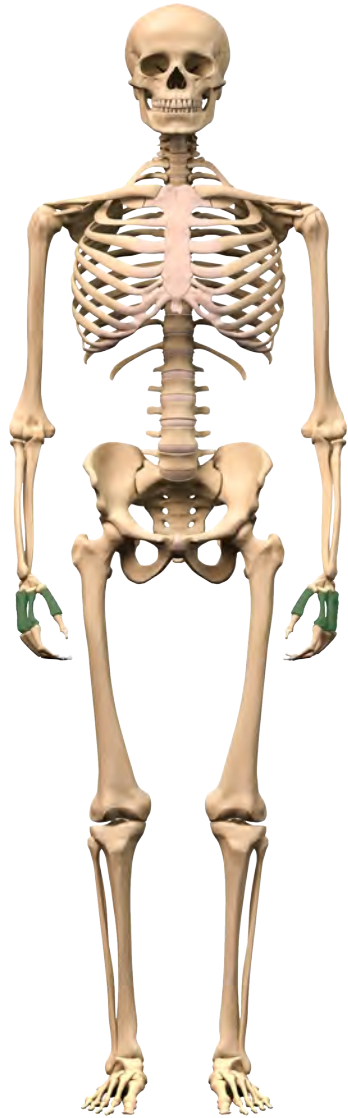

ossa metacarpali



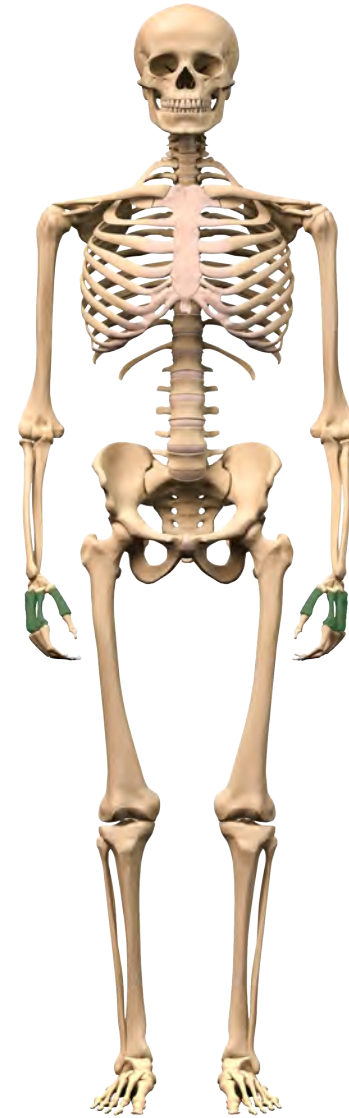

ossa metacarpali



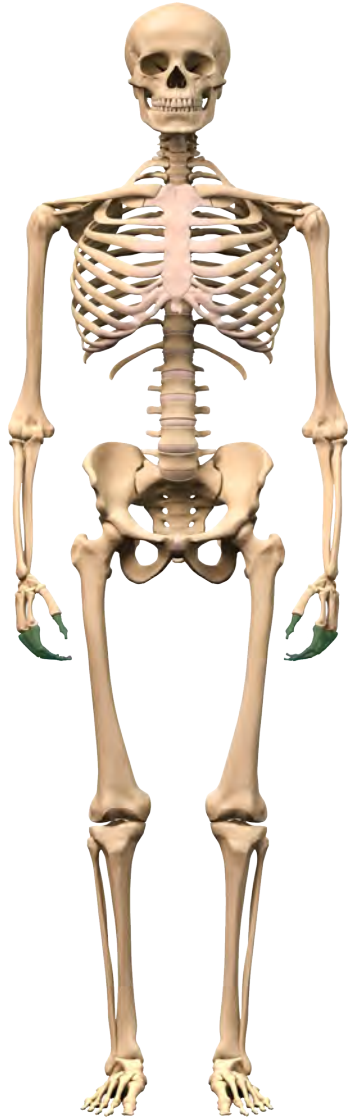

falangi



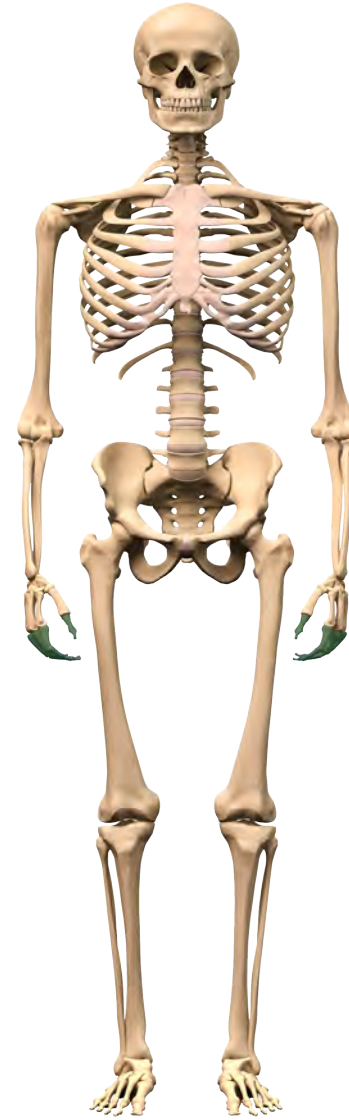

falangi



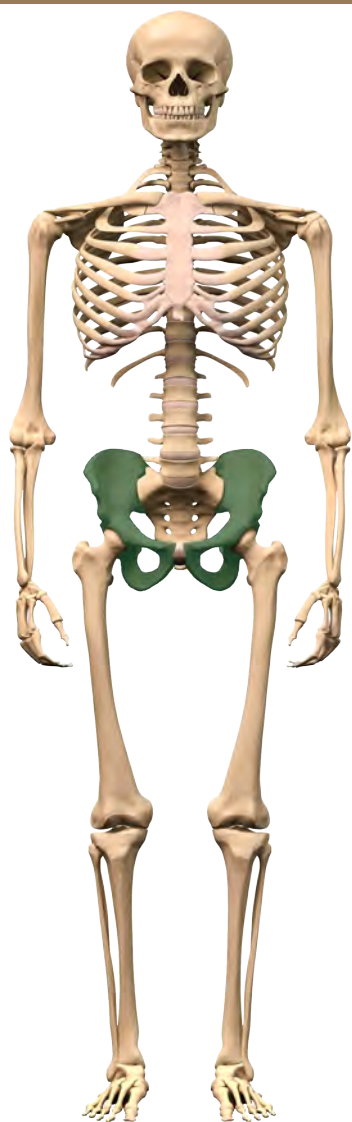

bacino



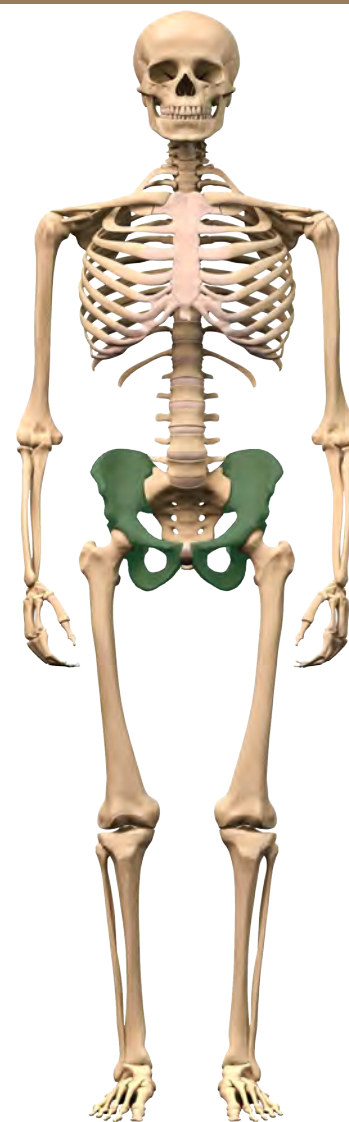

bacino



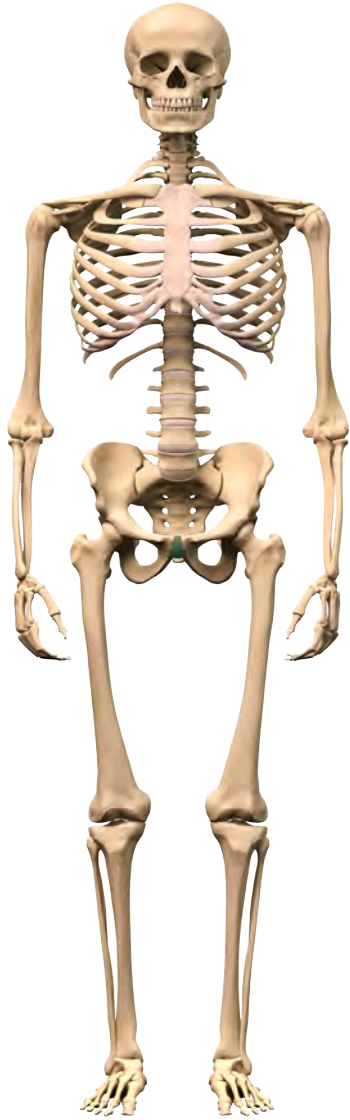

osso pubico



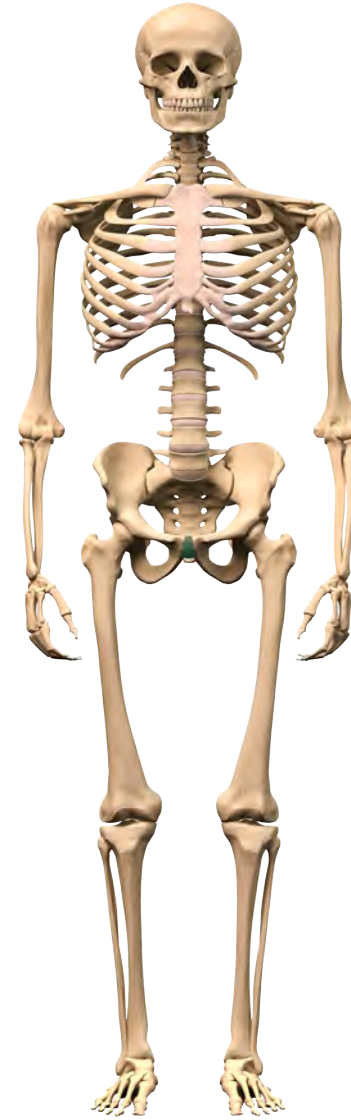

osso pubico

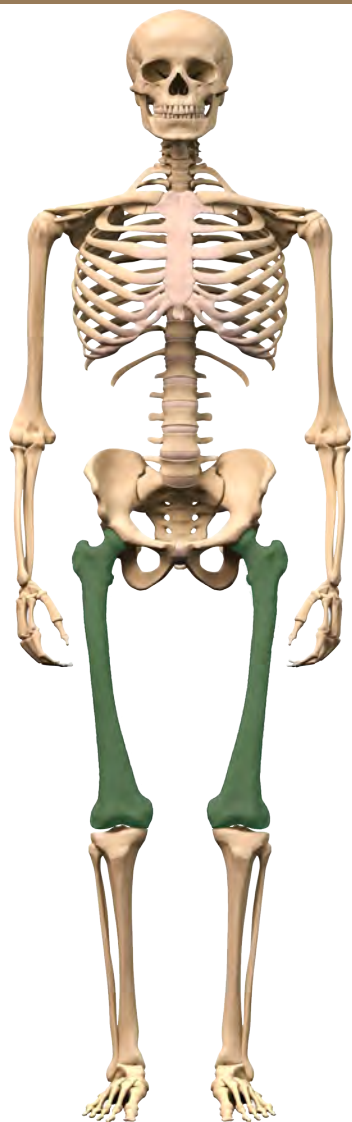

femore



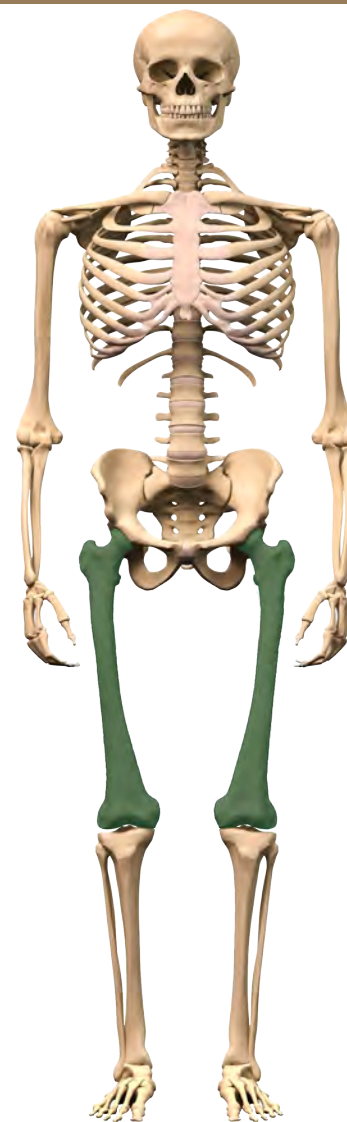

femore

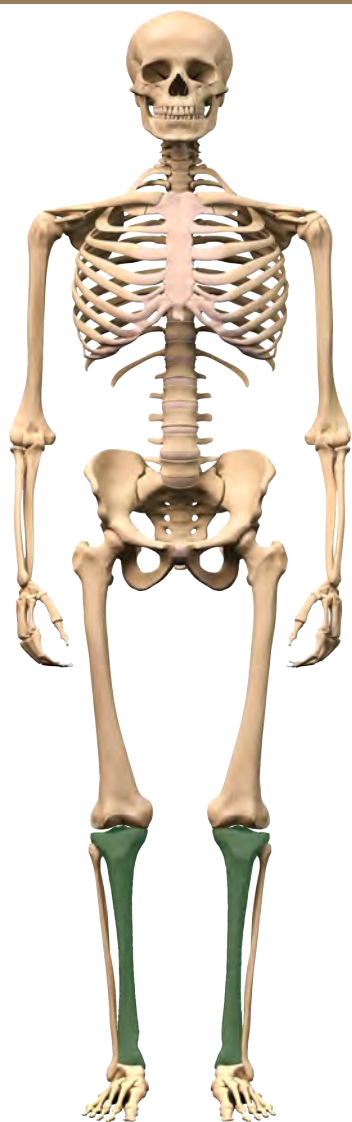

tibia



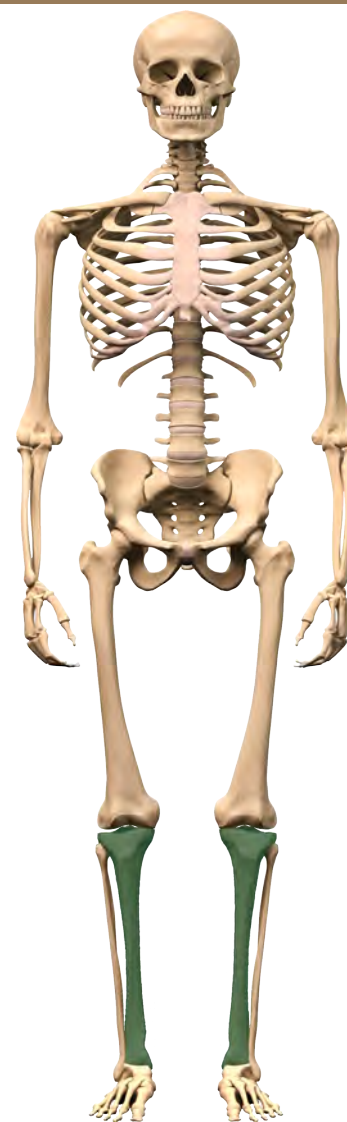

tibia



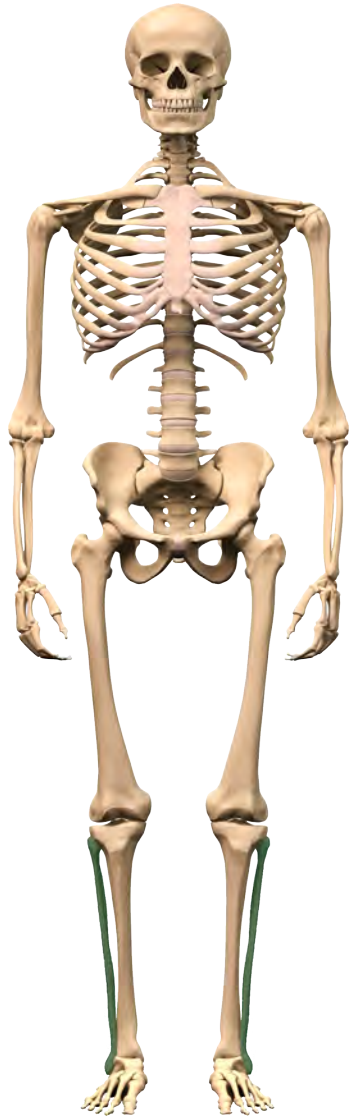

fibula



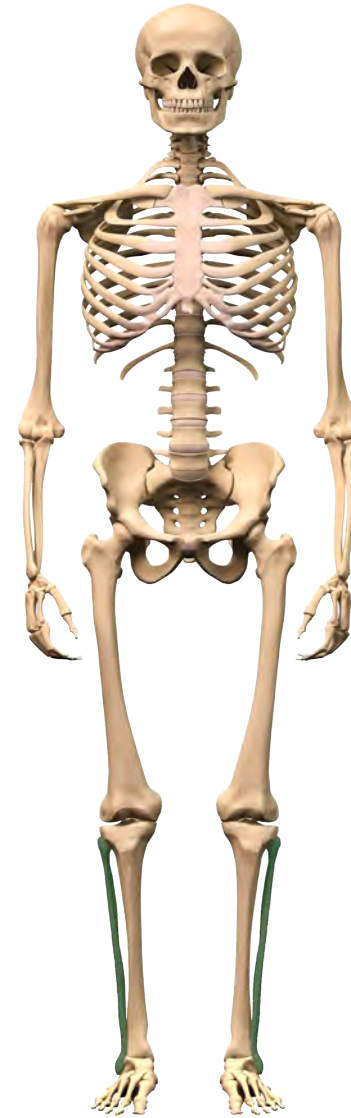

fibula



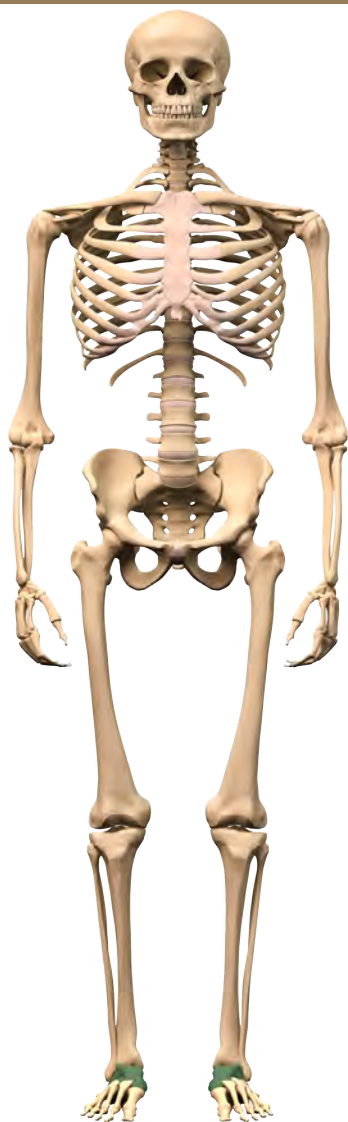

ossa del tarso



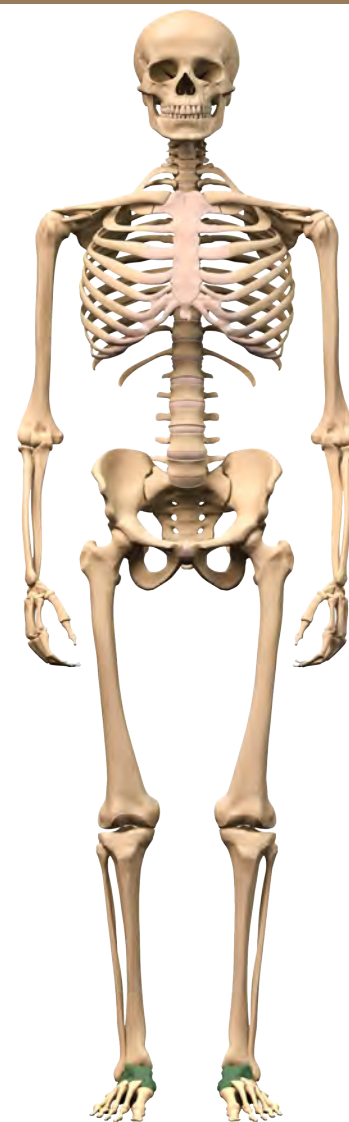

ossa del tarso



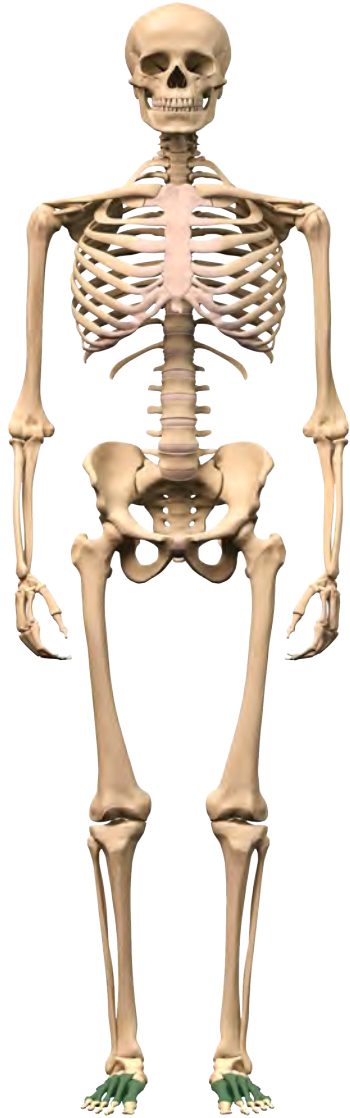

metatarsali



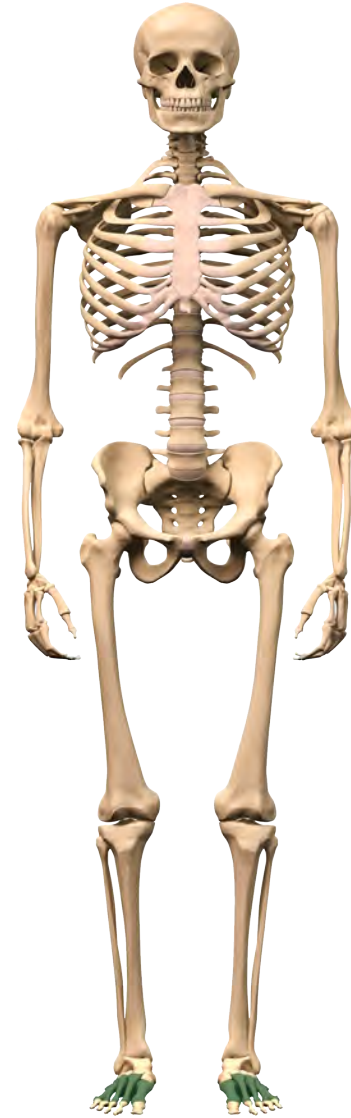

metatarsali



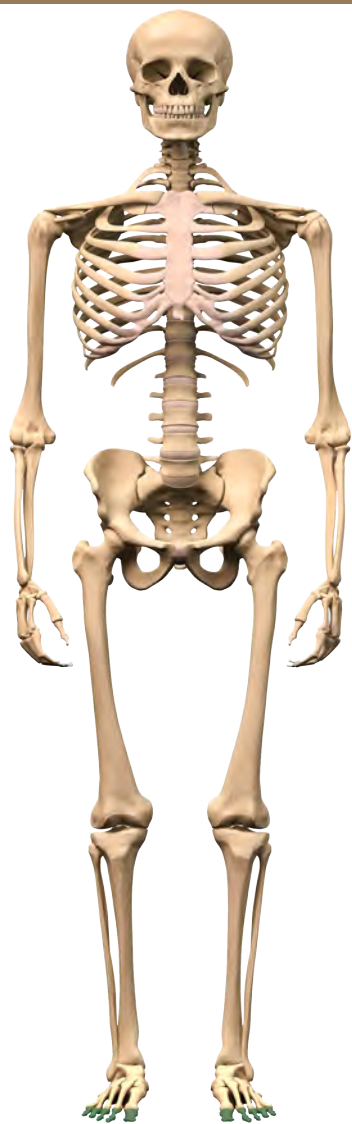

falangi



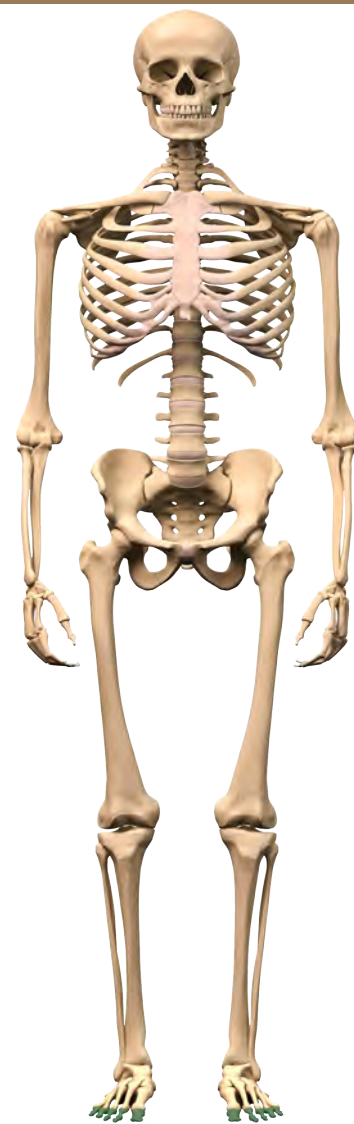

falangi