corazón



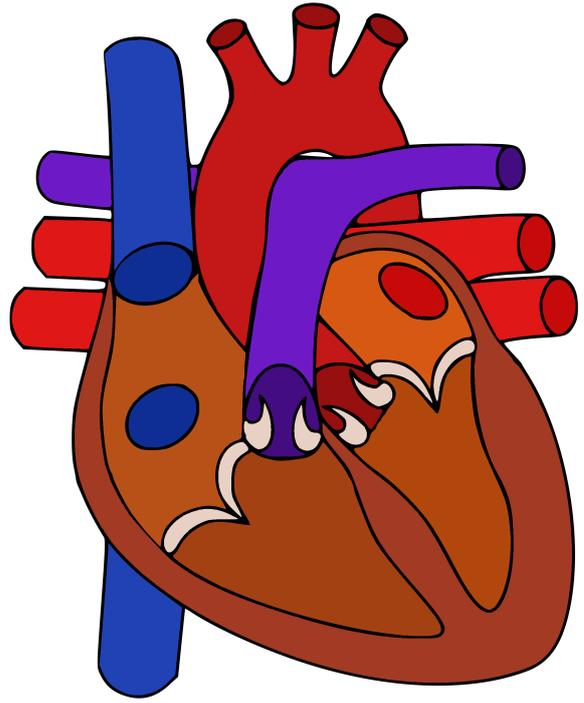

corazón



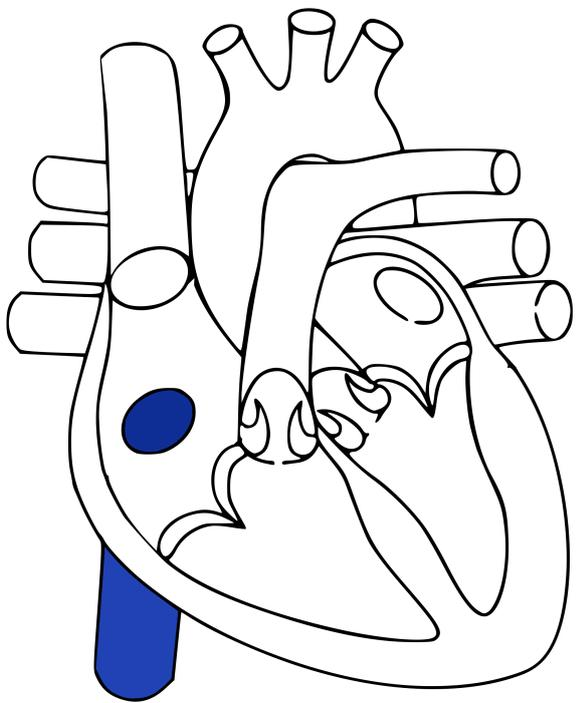

vena cava inferior



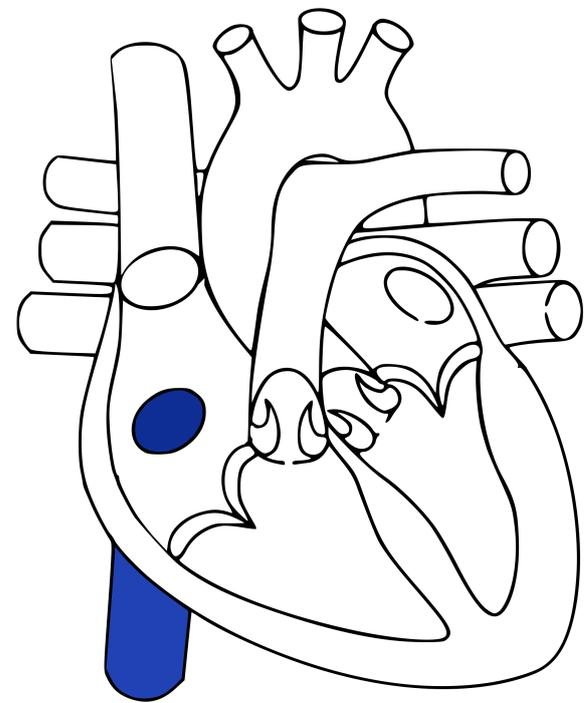

vena cava inferior



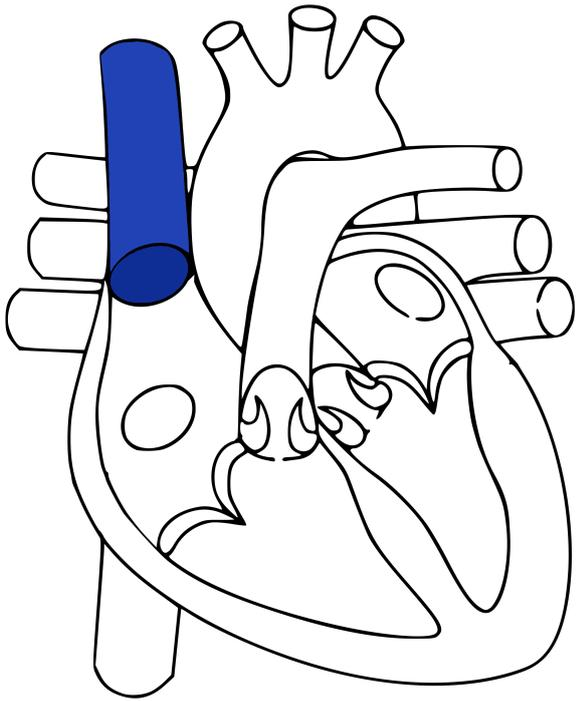

vena cava superior



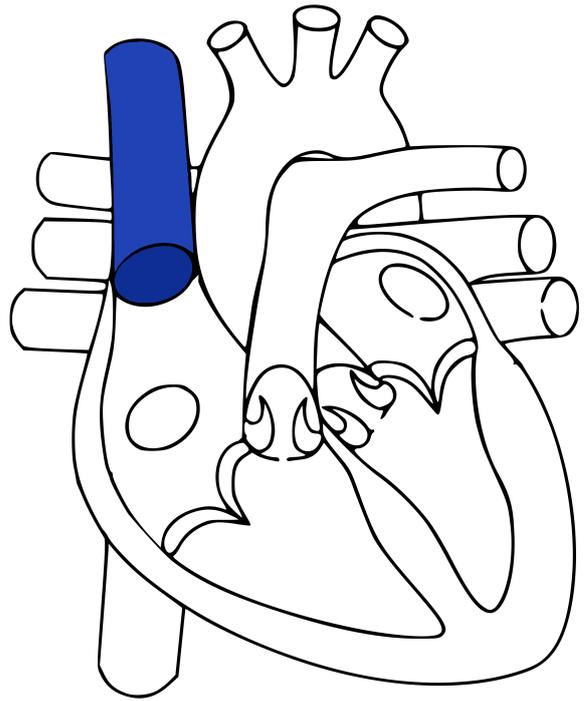

vena cava superior



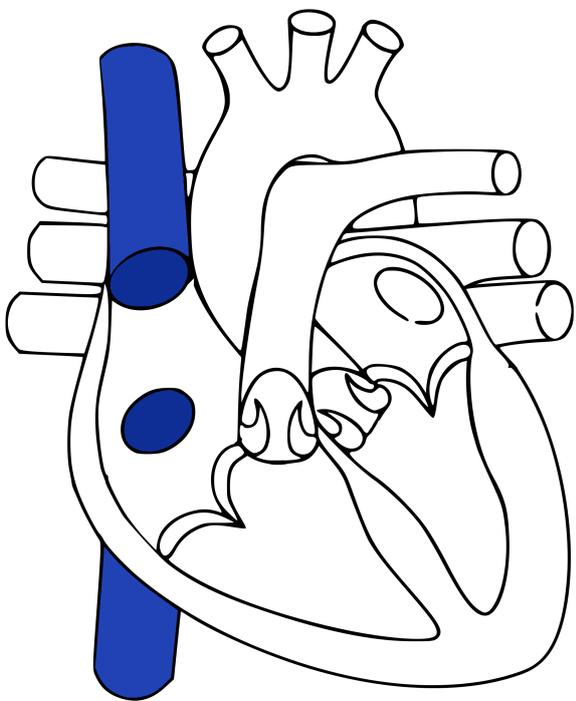

vena cava



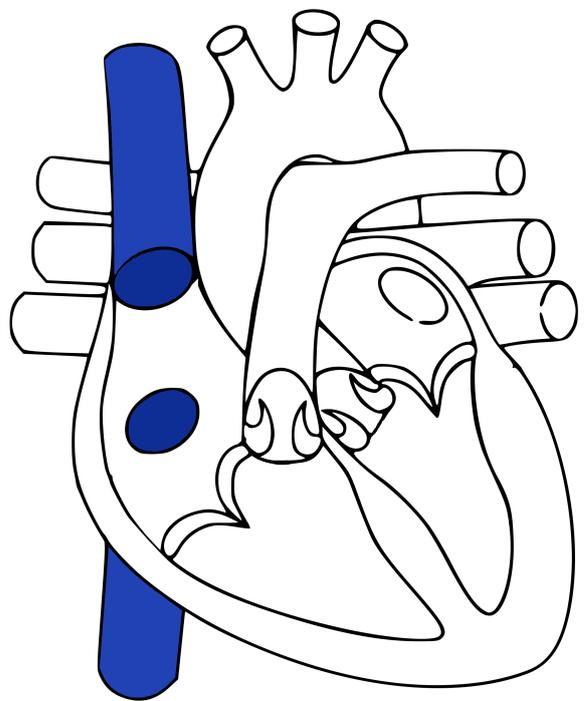

vena cava



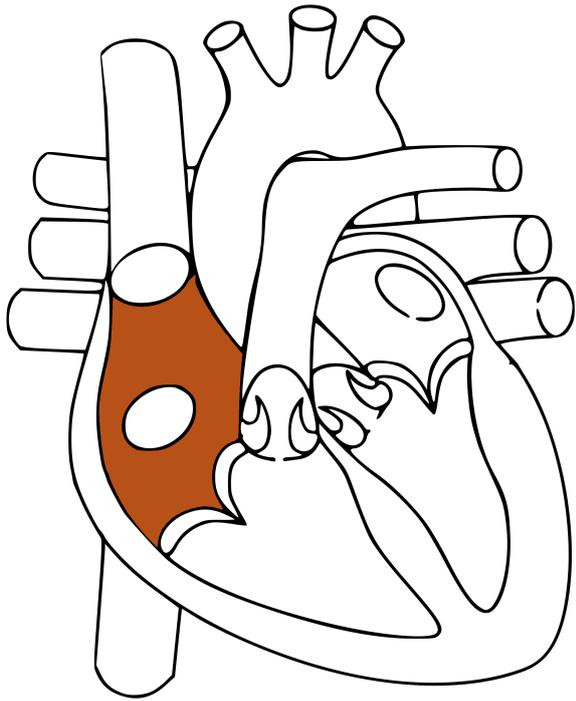

aurícula derecha



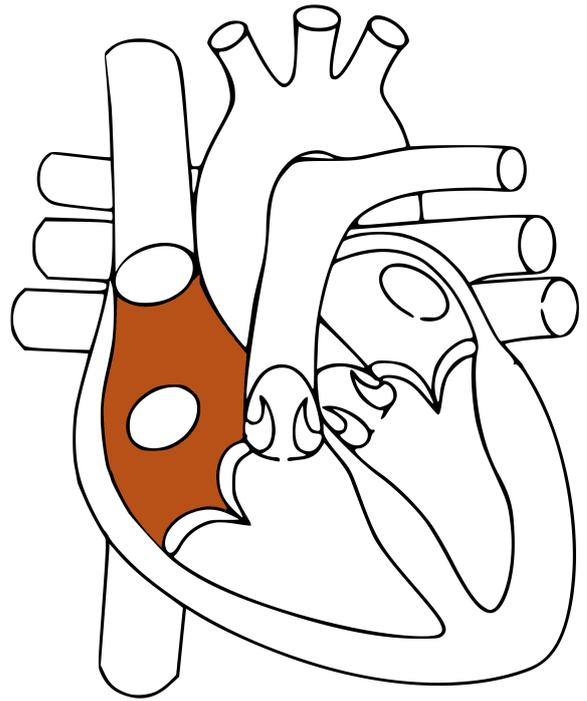

aurícula derecha



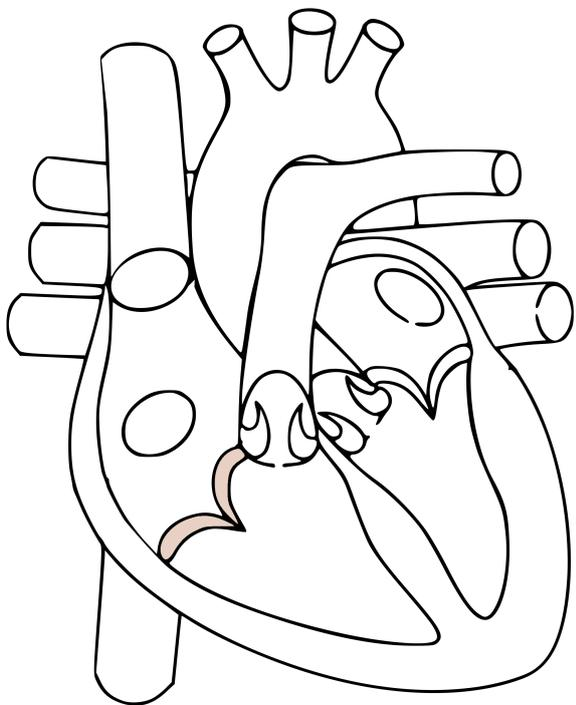

válvula tricúspide



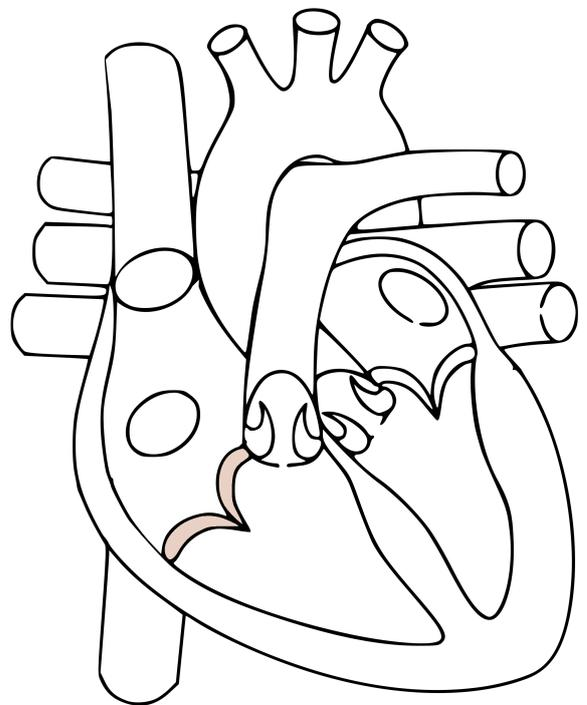

válvula tricúspide



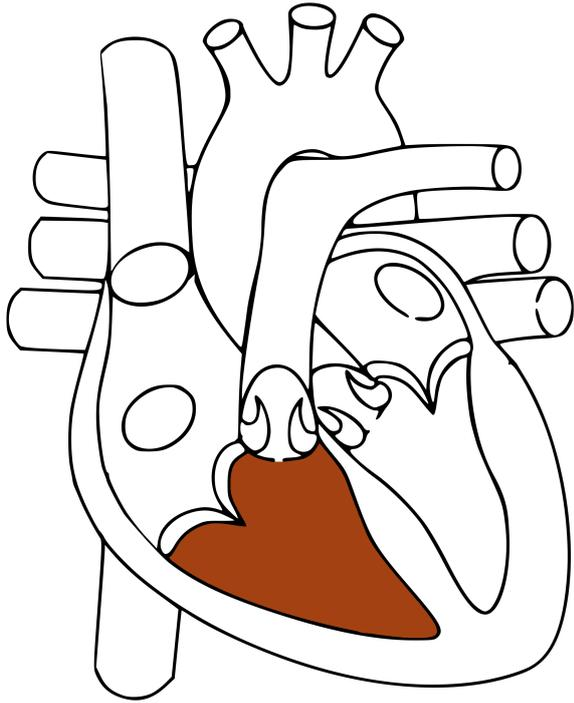

ventrículo derecho



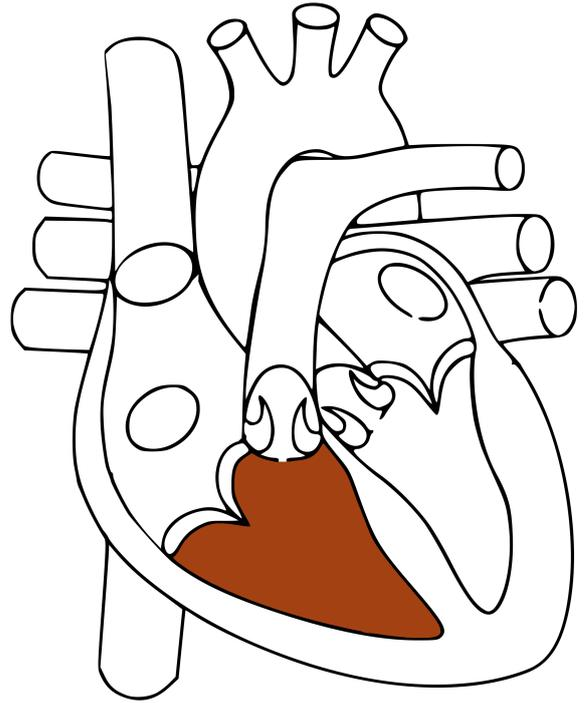

ventrículo derecho



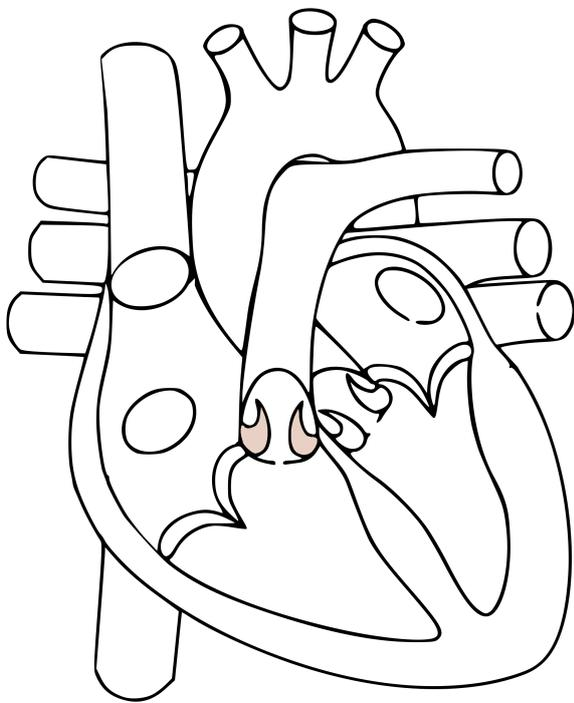

válvula pulmonar



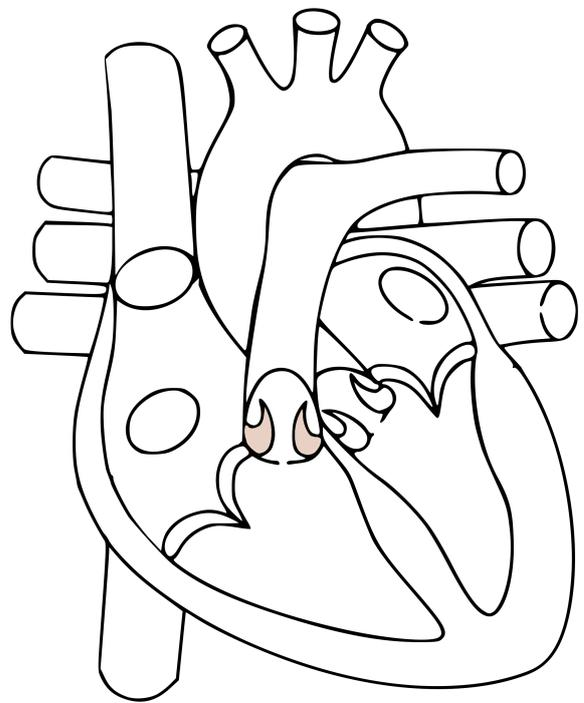

válvula pulmonar



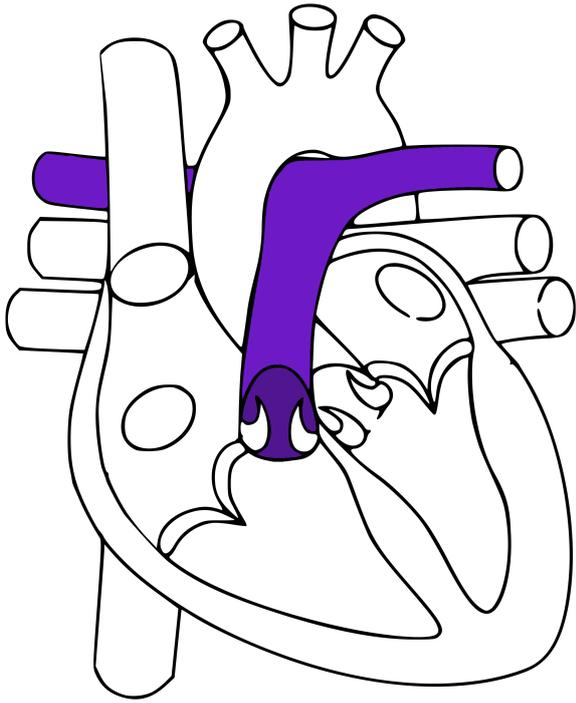

arteria pulmonar



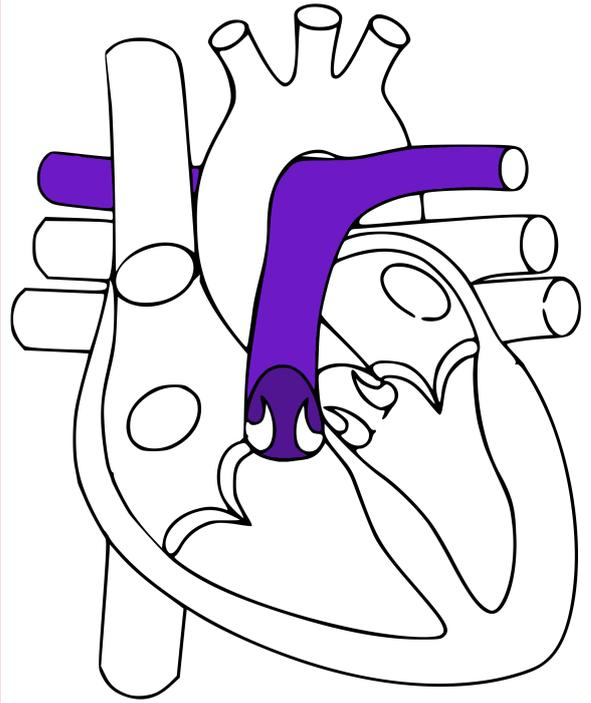

arteria pulmonar



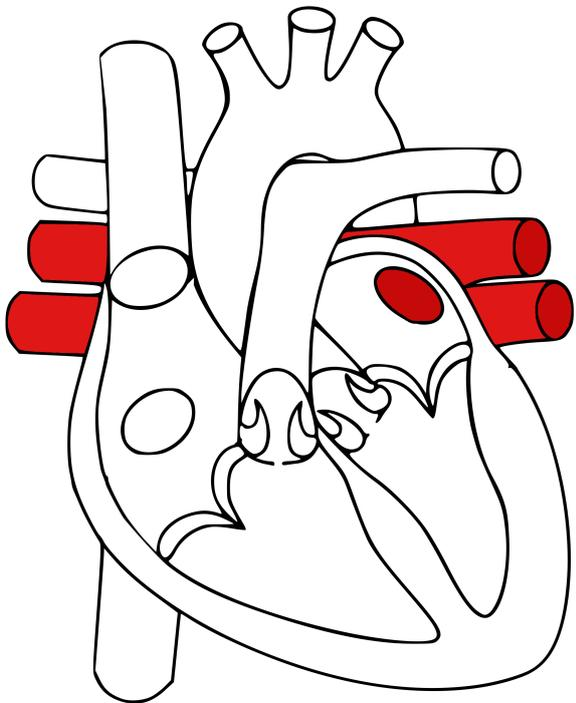

venas pulmonares



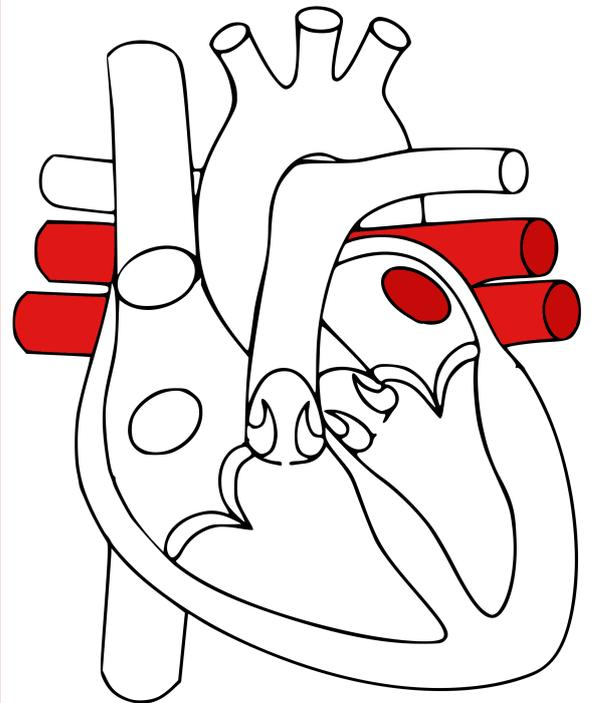

venas pulmonares



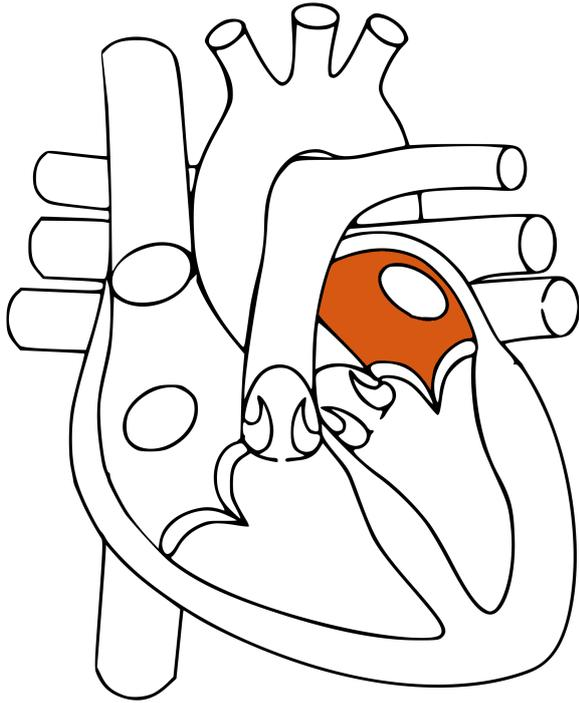

aurícula izquierda



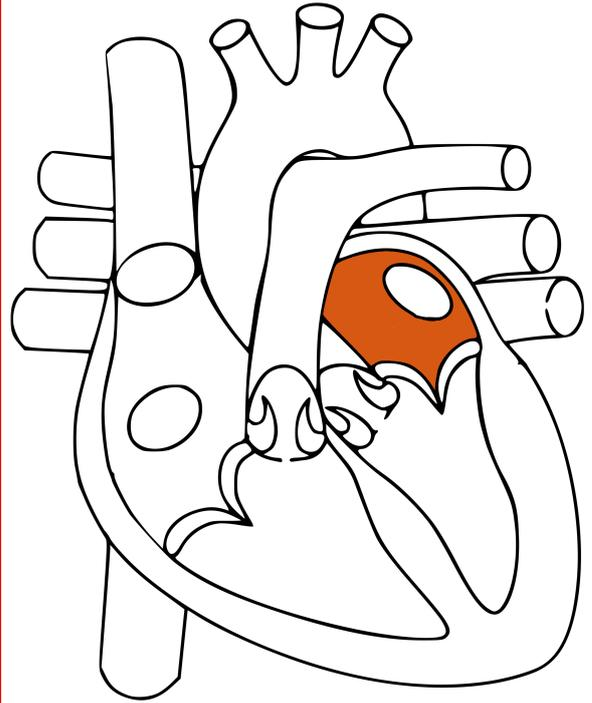

aurícula izquierda



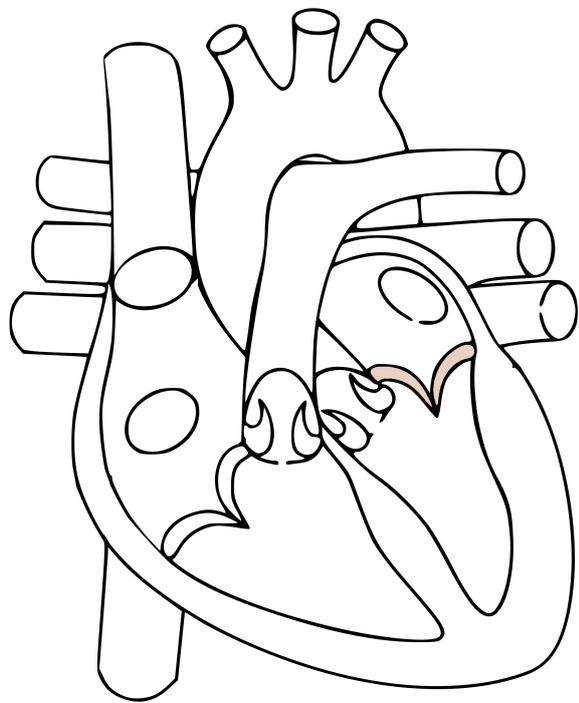

válvula mitral



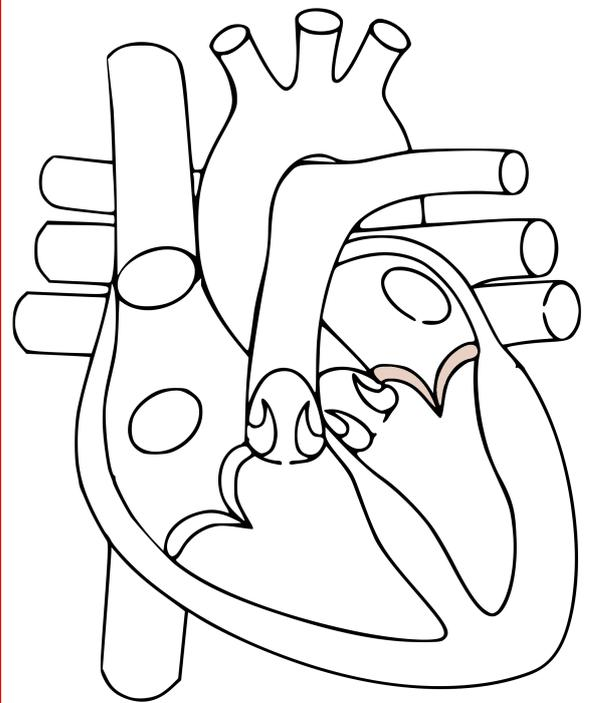

válvula mitral



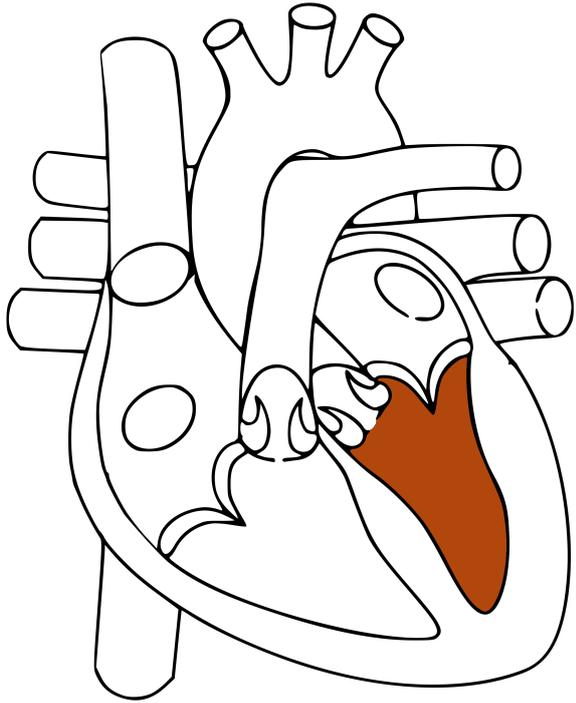

ventrículo derecho



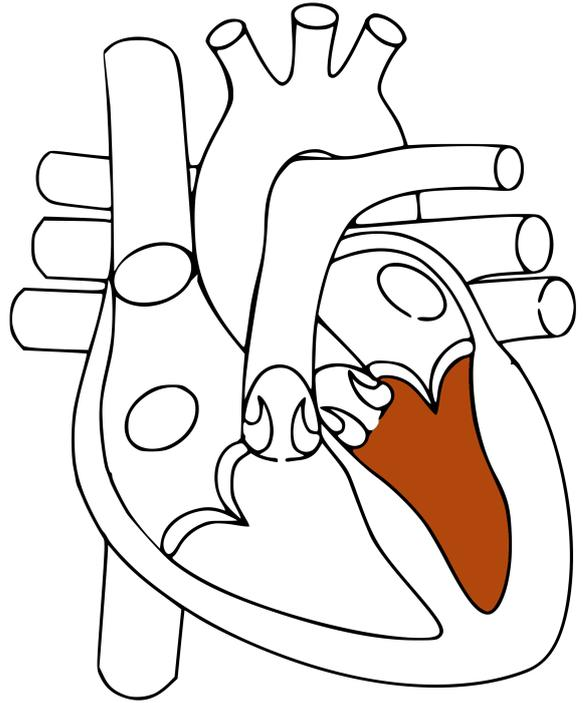

ventrículo derecho



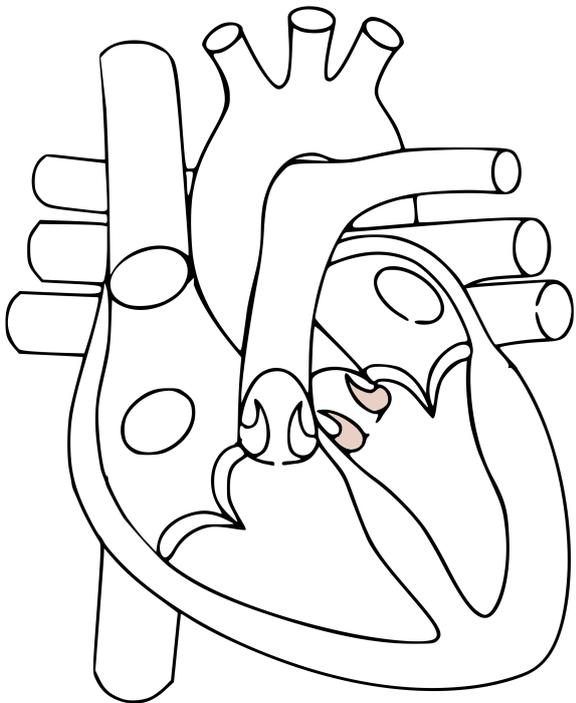

válvula aórtica



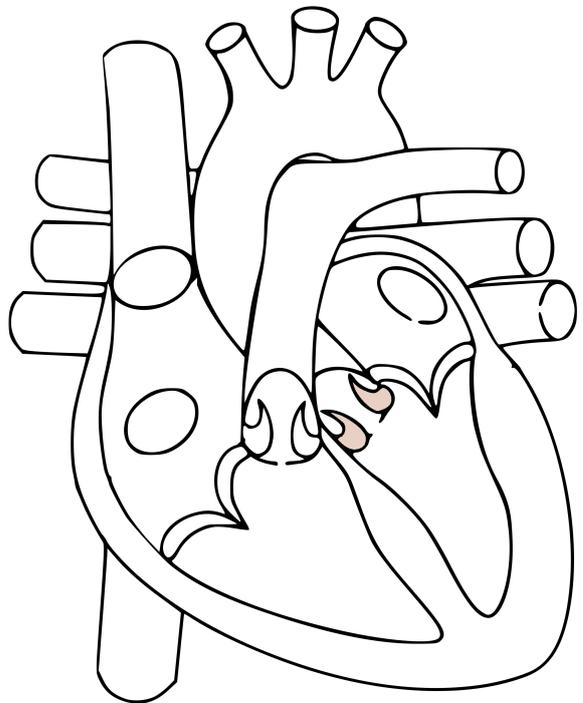

válvula aórtica



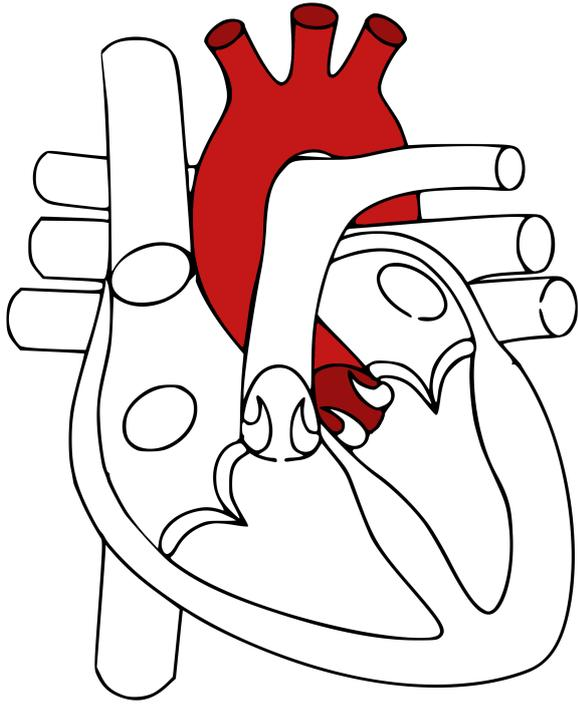

aorta



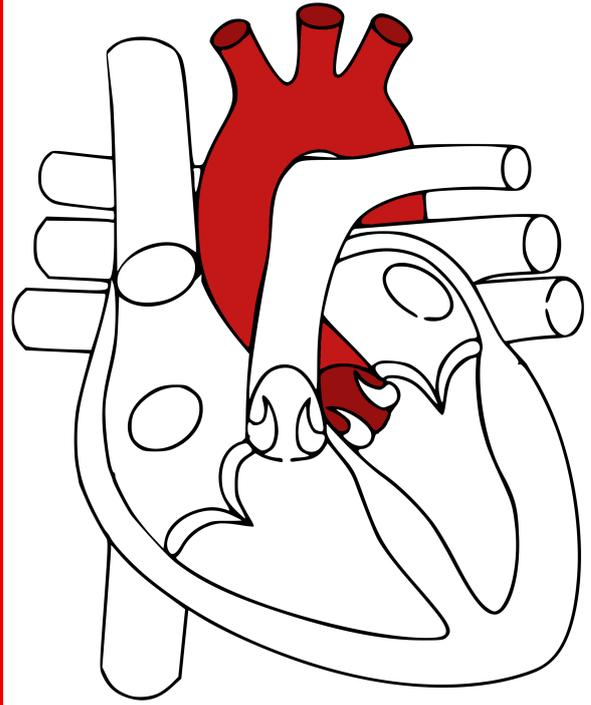

aorta



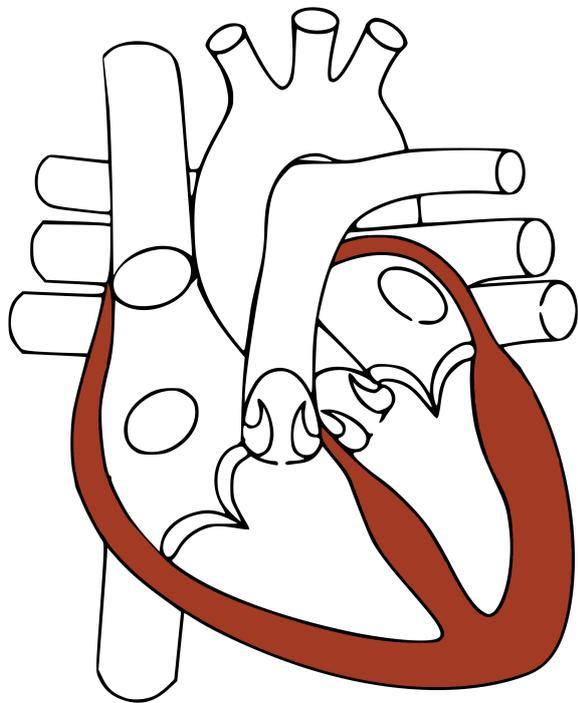

músculo del corazón



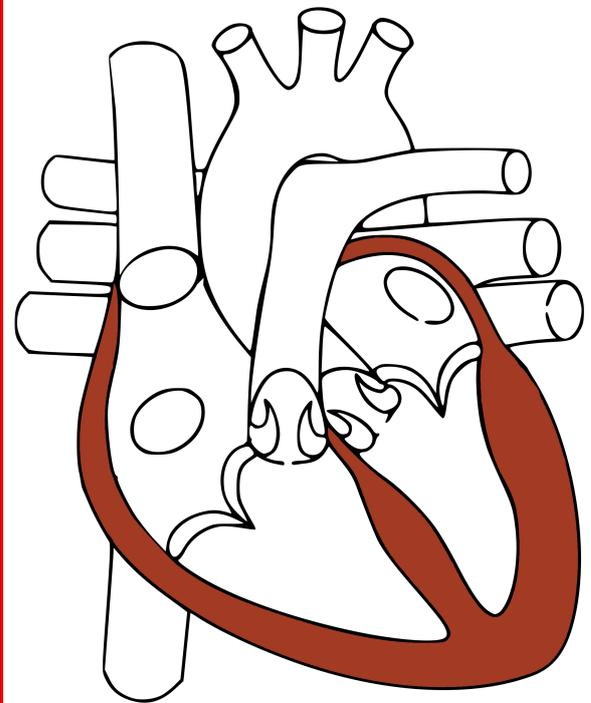

músculo del corazón

Quellen

Wapcaplet, [Heart normal](#), Bild entfärbt und einzelne anatomische Teile neu eingefärbt, [CC BY-SA 2.5](#)