esqueleto



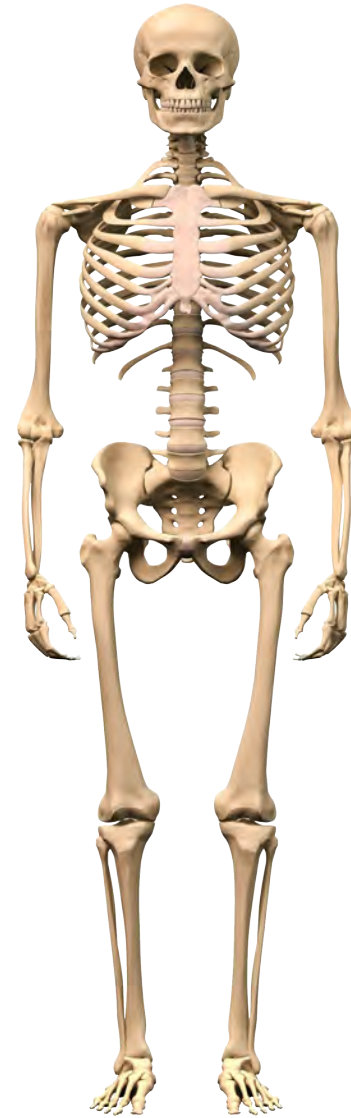

esqueleto



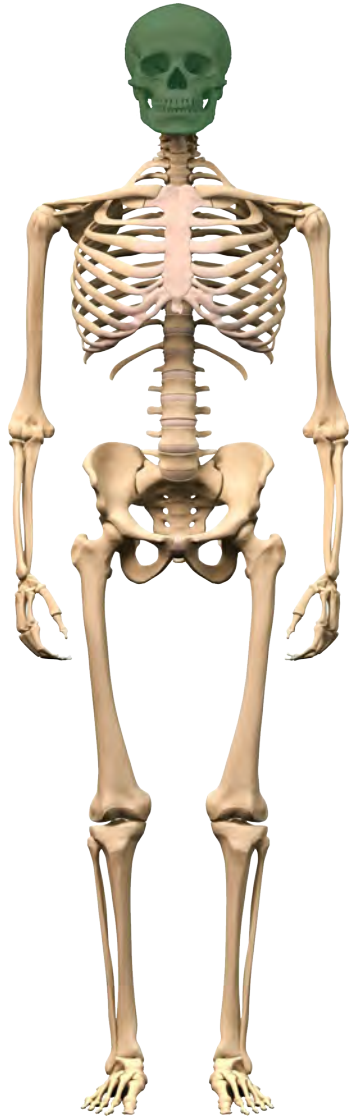

cráneo



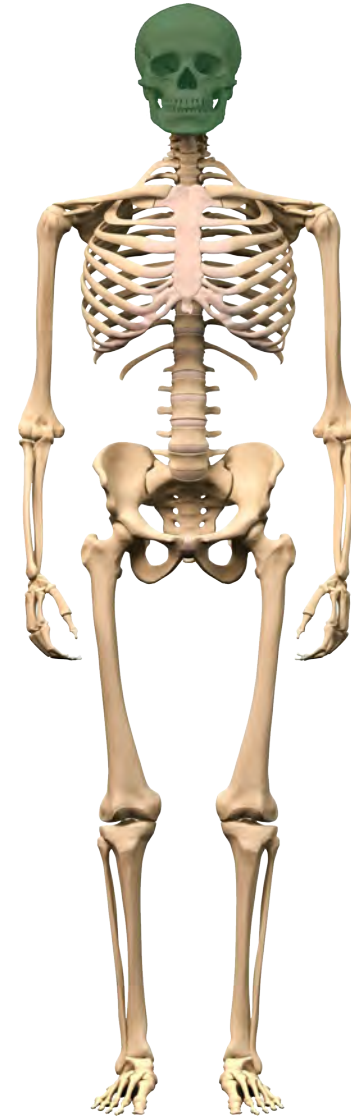

cráneo



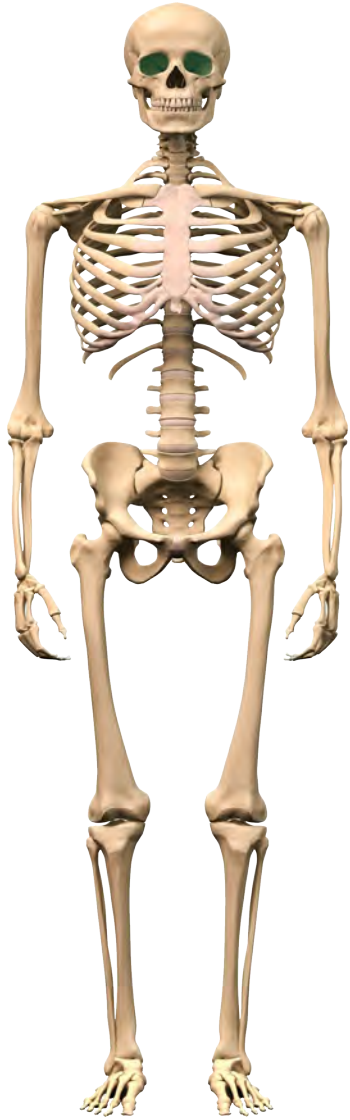

cavidad del ojo



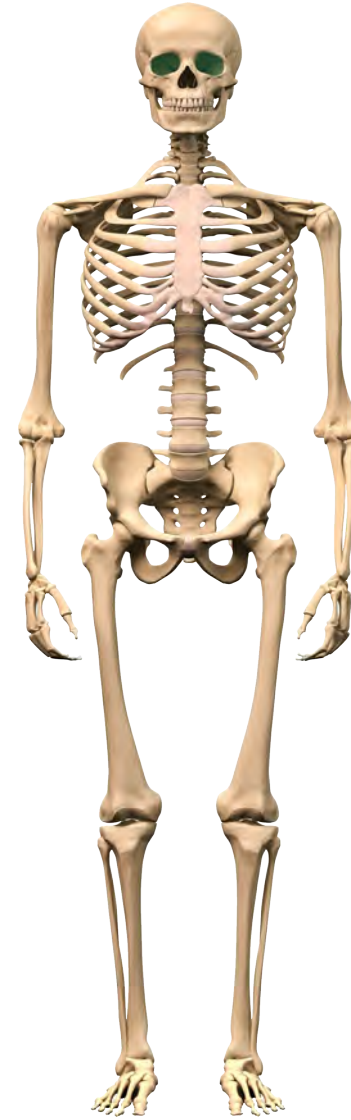

cavidad del ojo



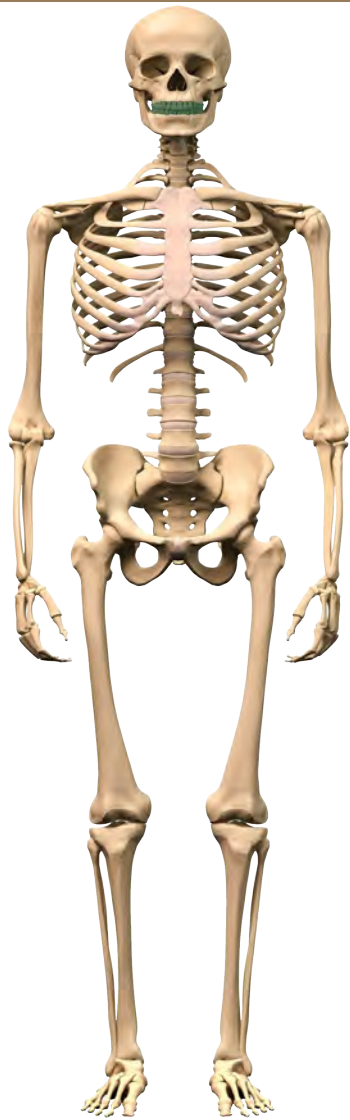

diente



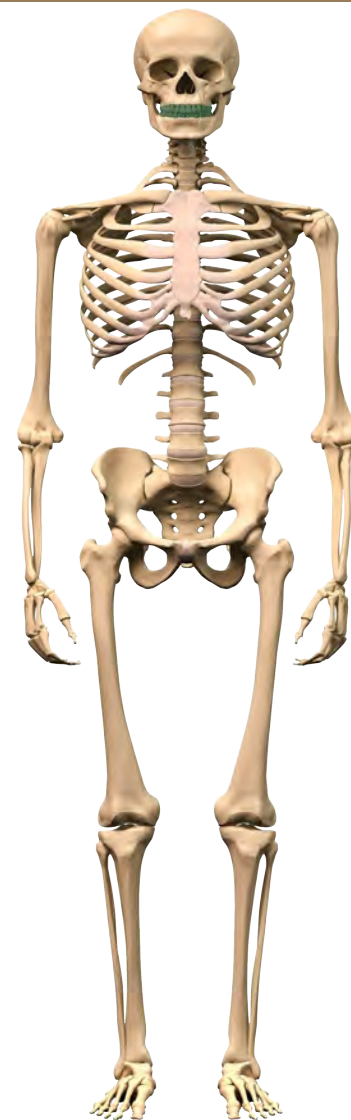

diente



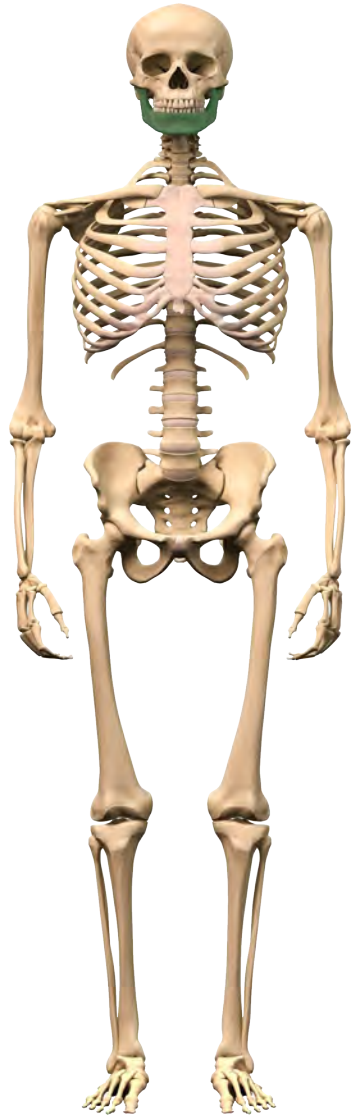

mandíbula inferior



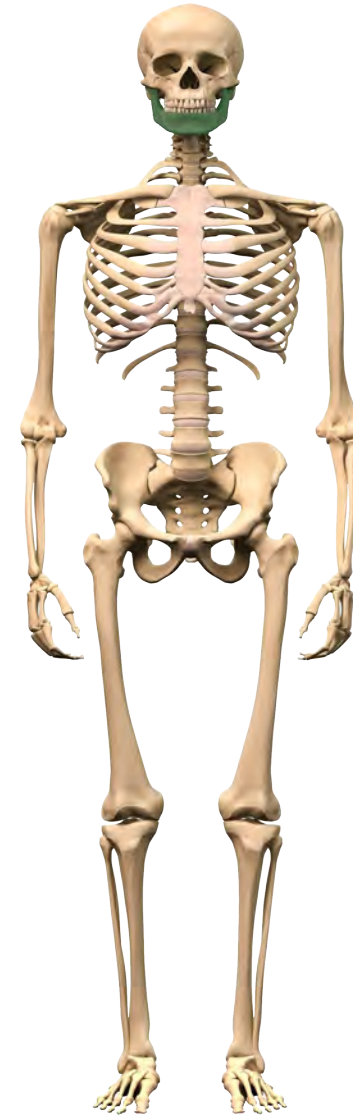

mandíbula inferior



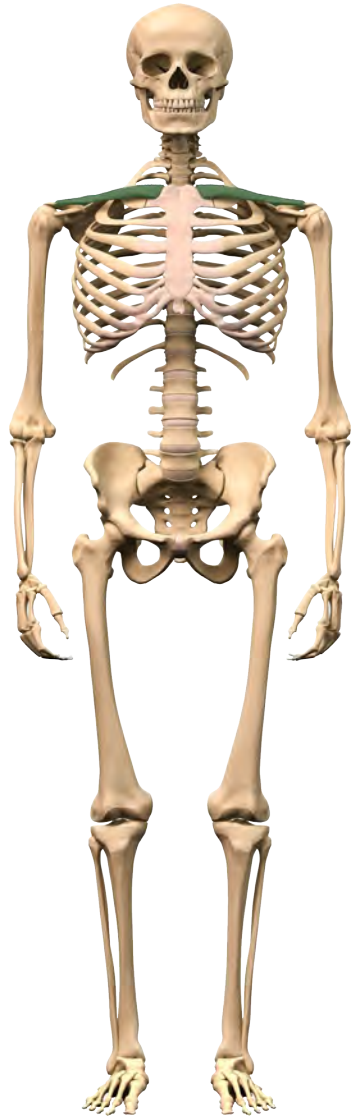

clavícula



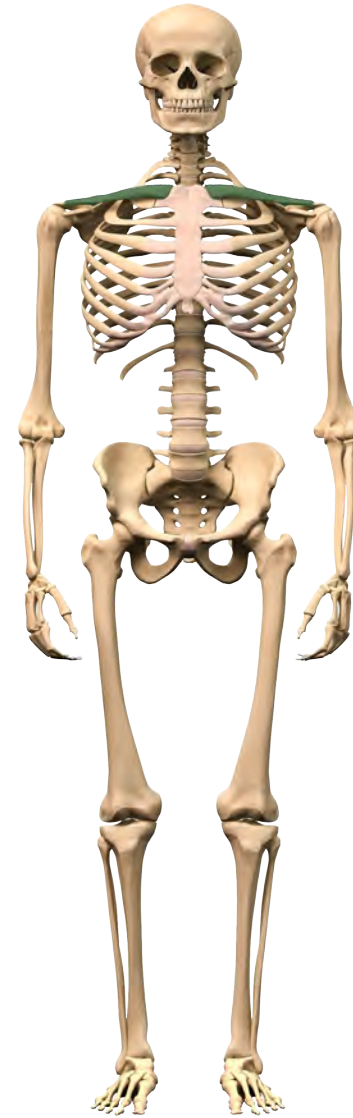

clavícula



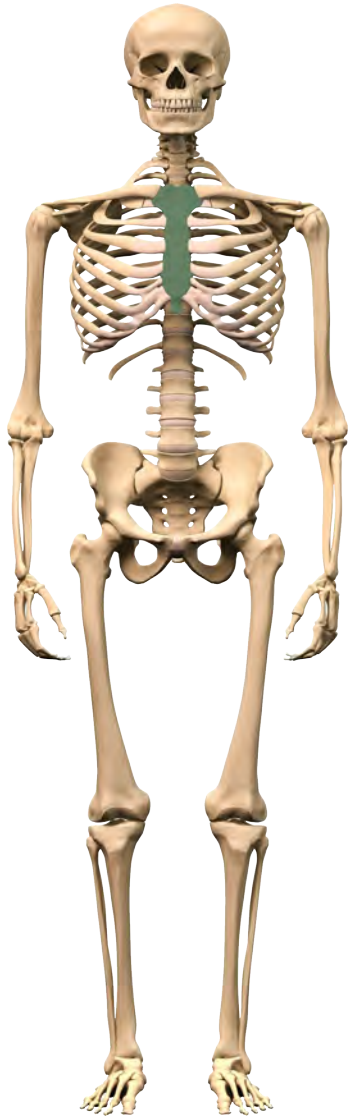

esternón



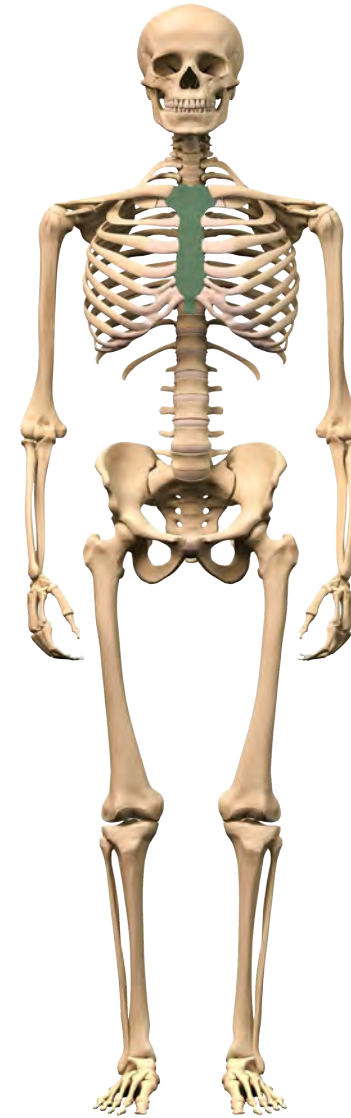

esternón

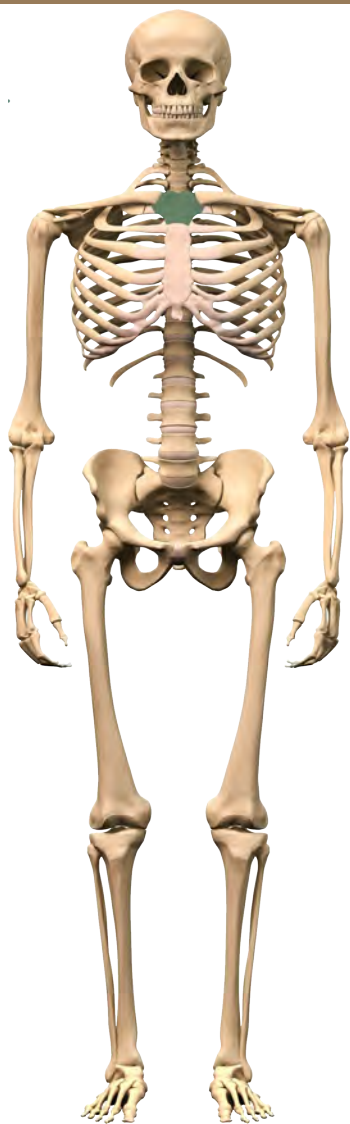

manubrio del esternón



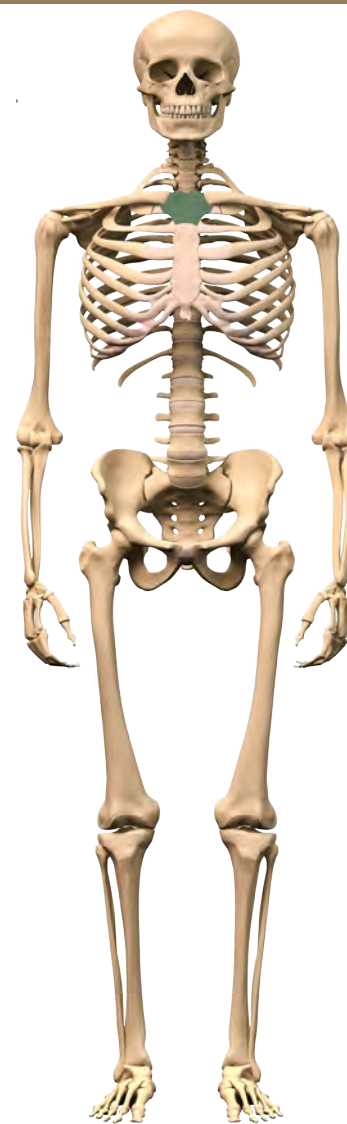

manubrio del esternón

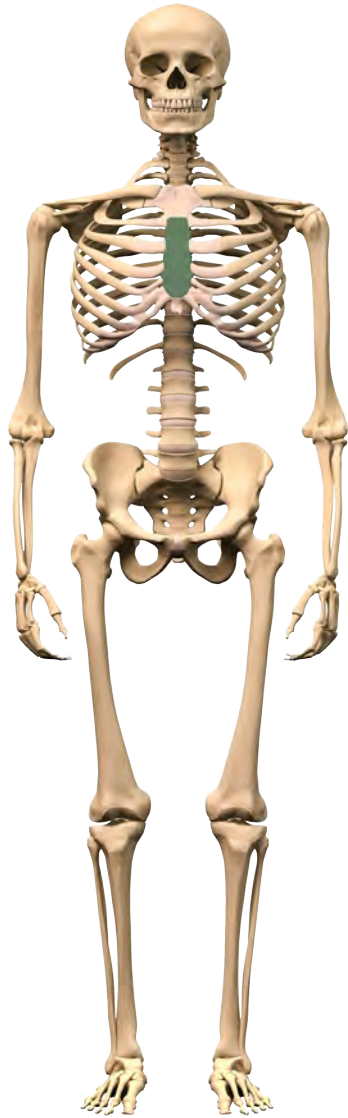

cuerpo del esternón



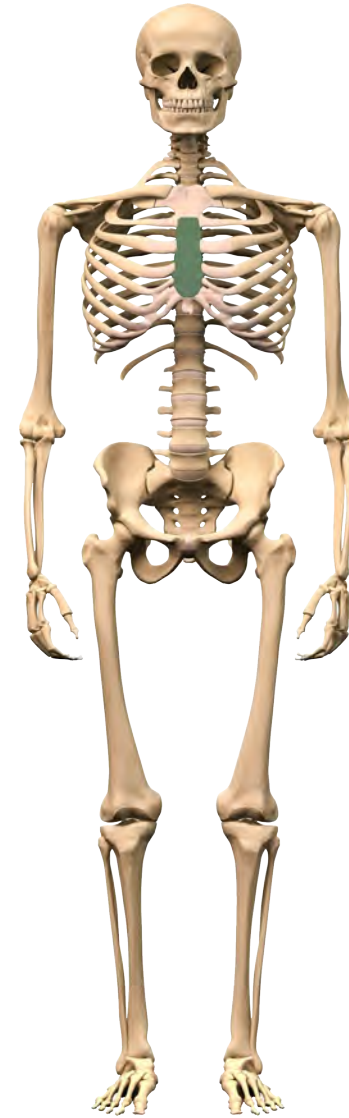

cuerpo del esternón



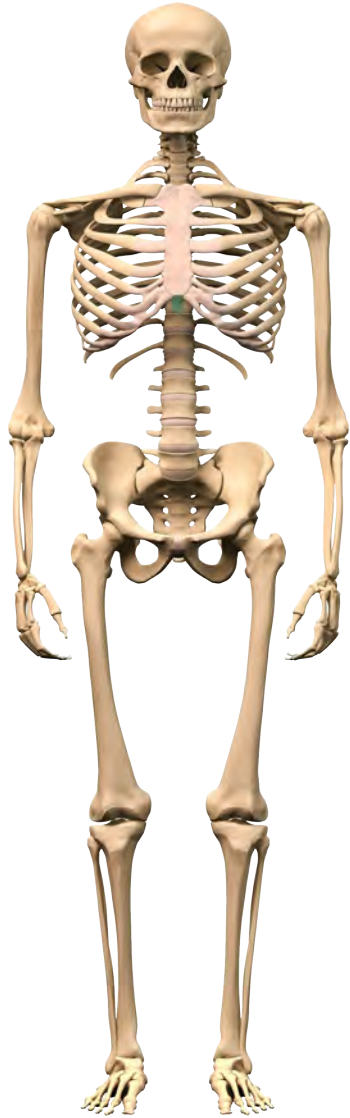

xifoide



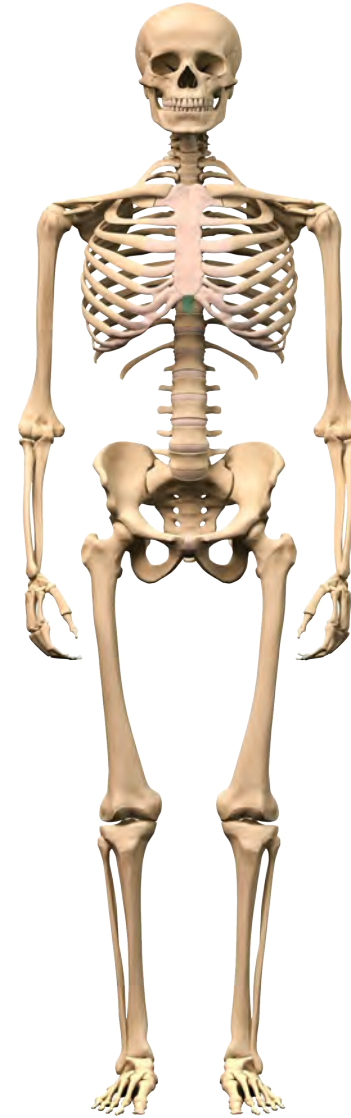

xifoide



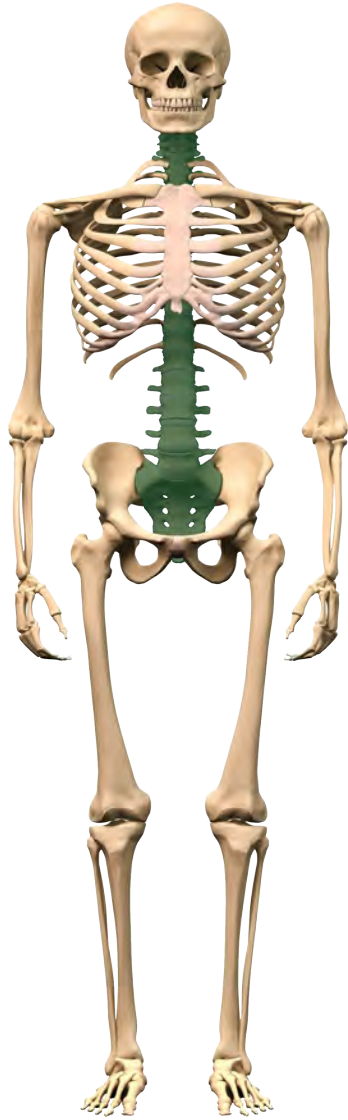

columna vertebral



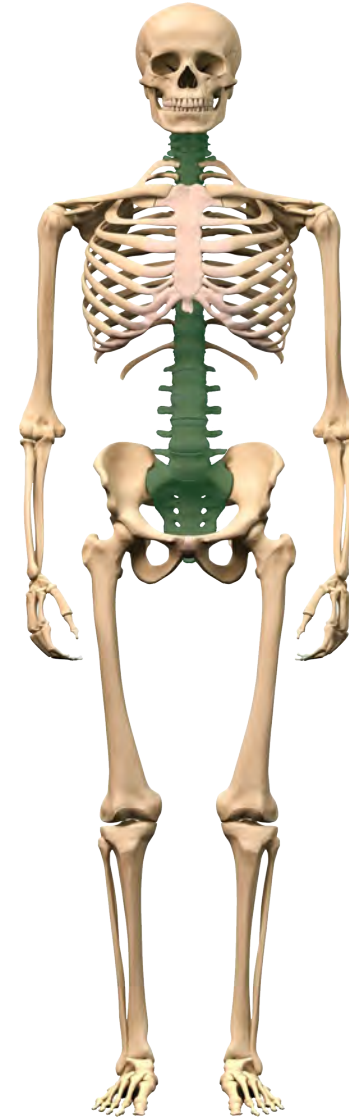

columna vertebral



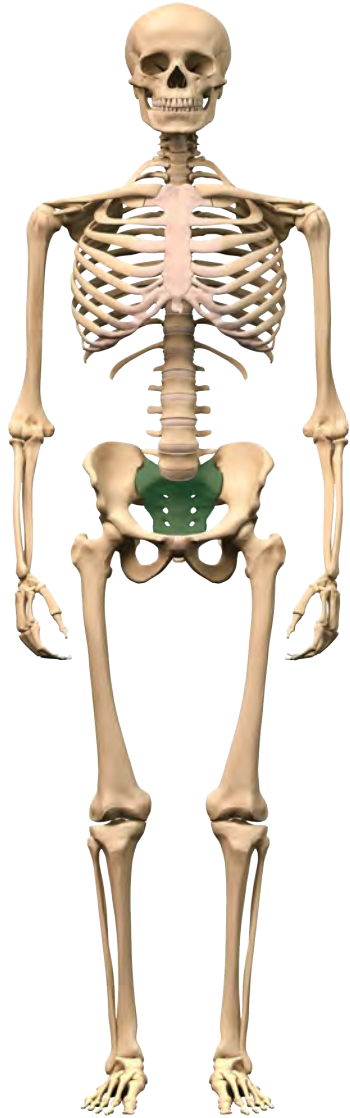

sacro



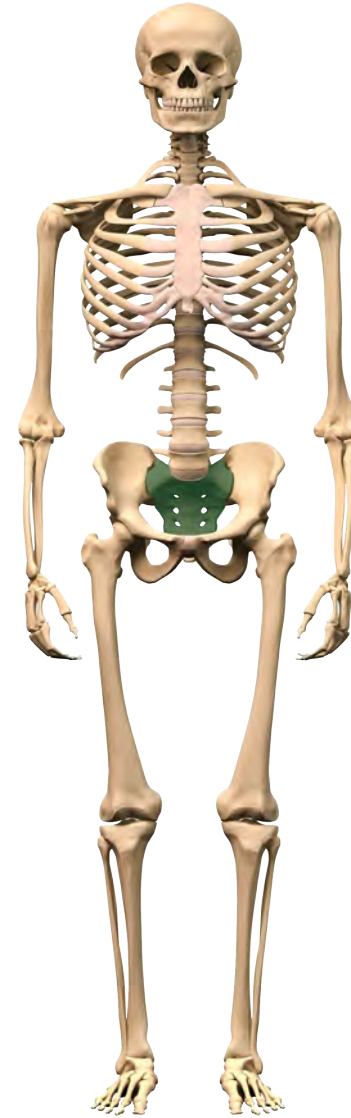

sacro



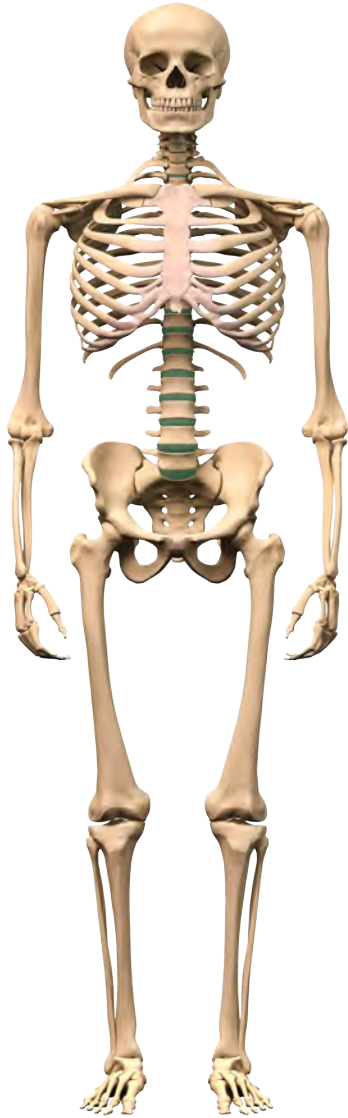

discos intervertebrales



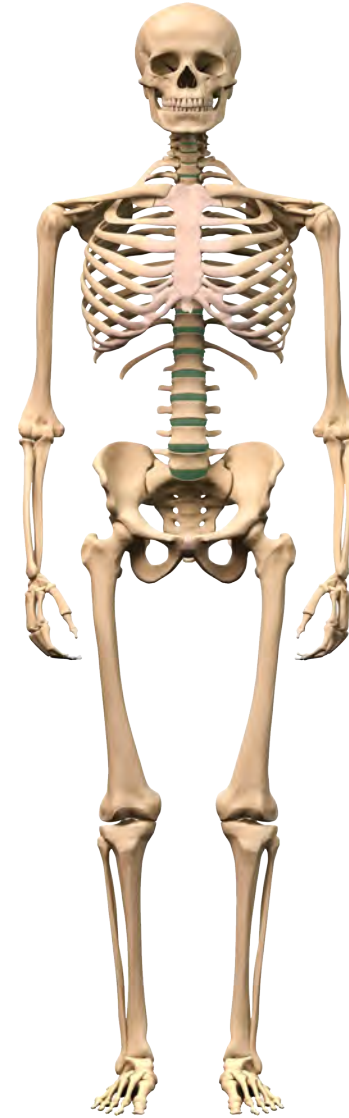

discos intervertebrales



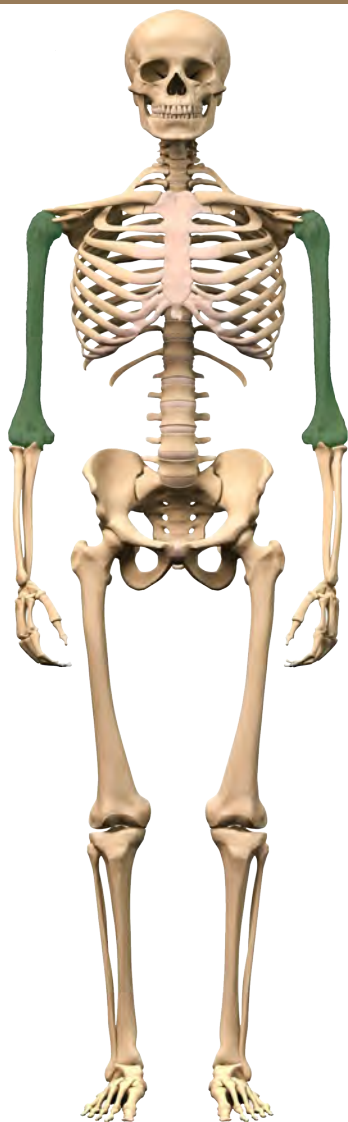

húmero



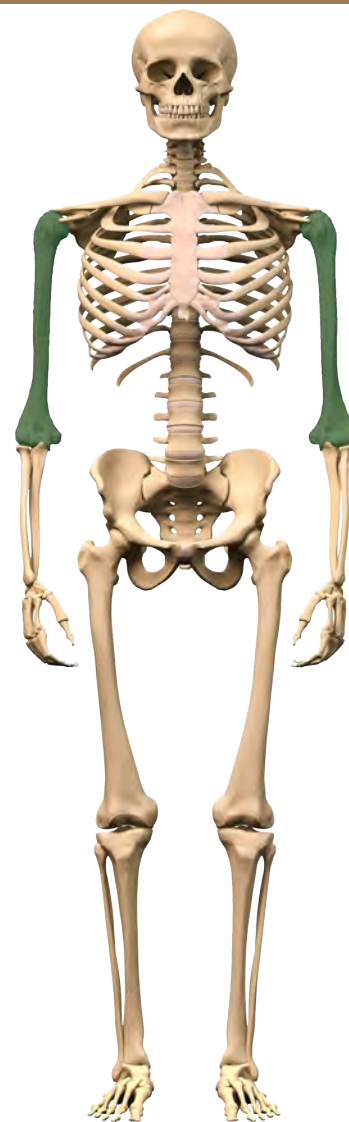

húmero



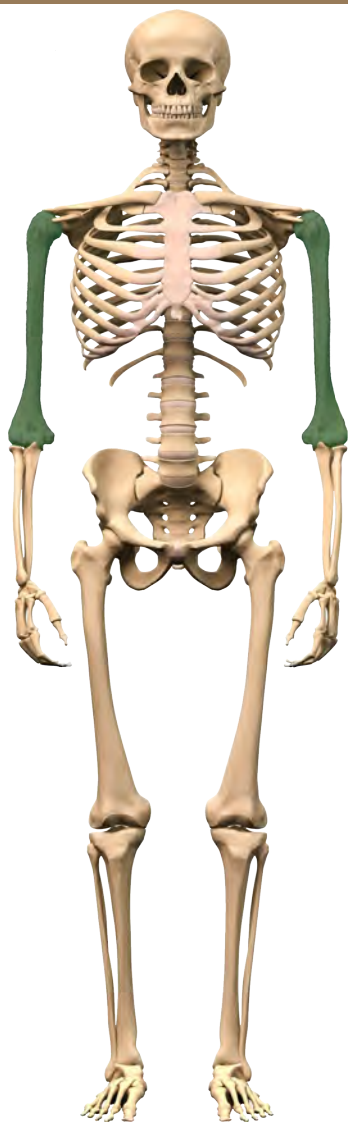

hueso superior del brazo



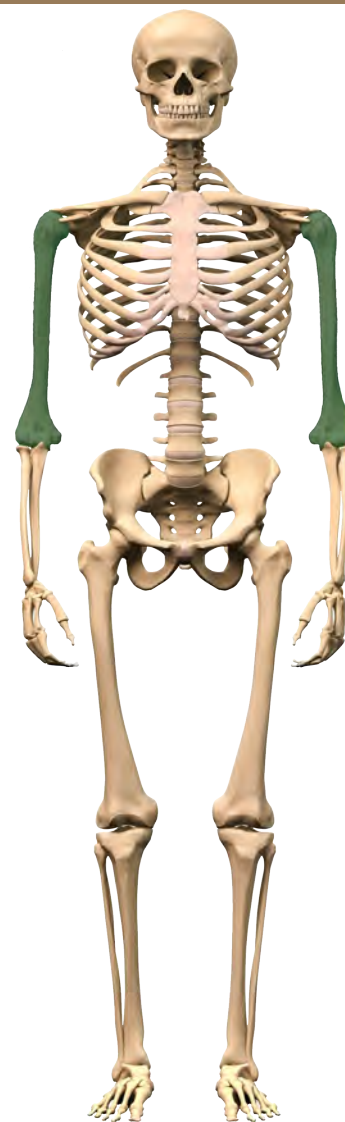

hueso superior del brazo

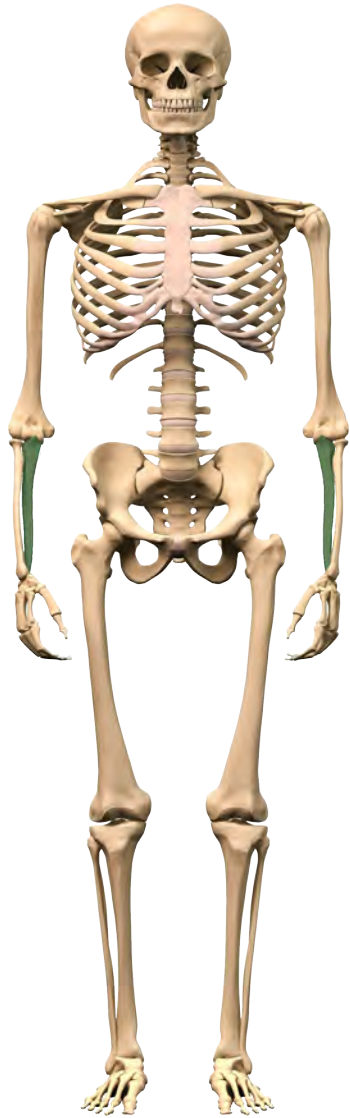

cúbito

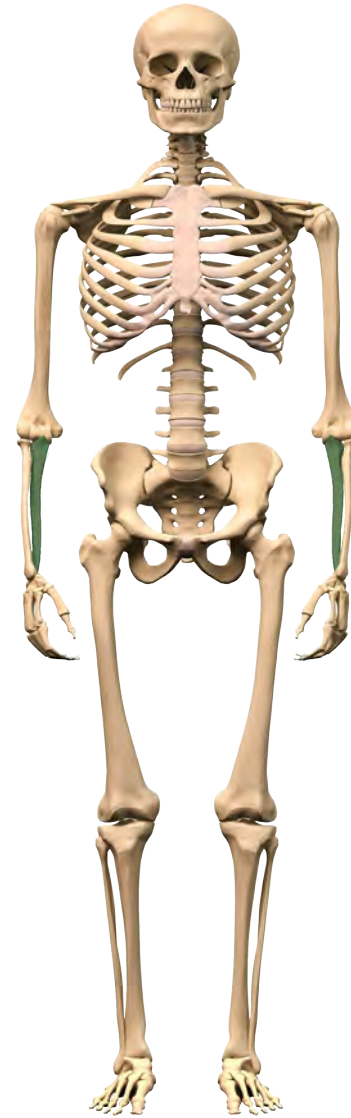

cúbito

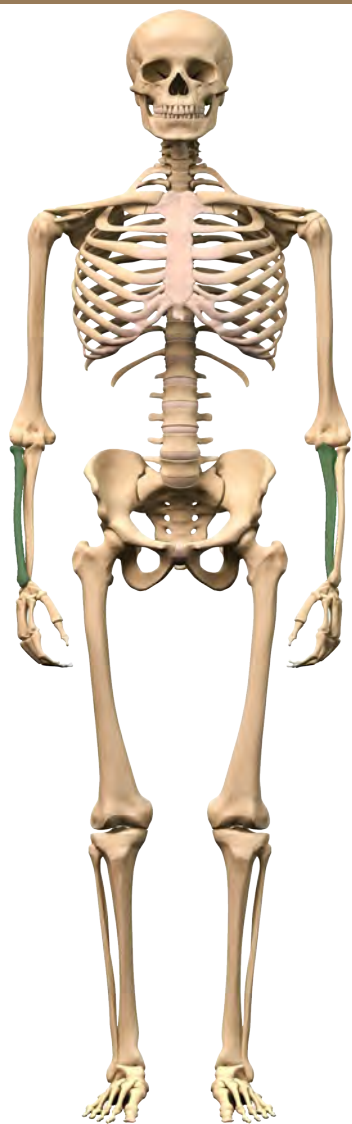

radio



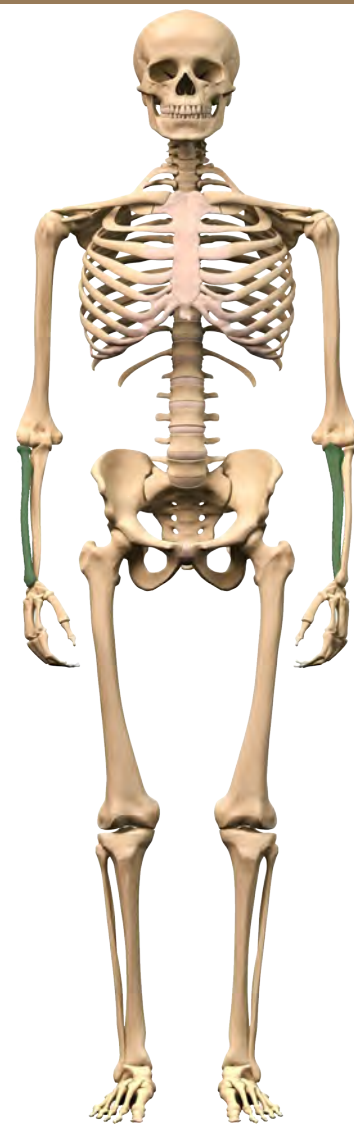

radio



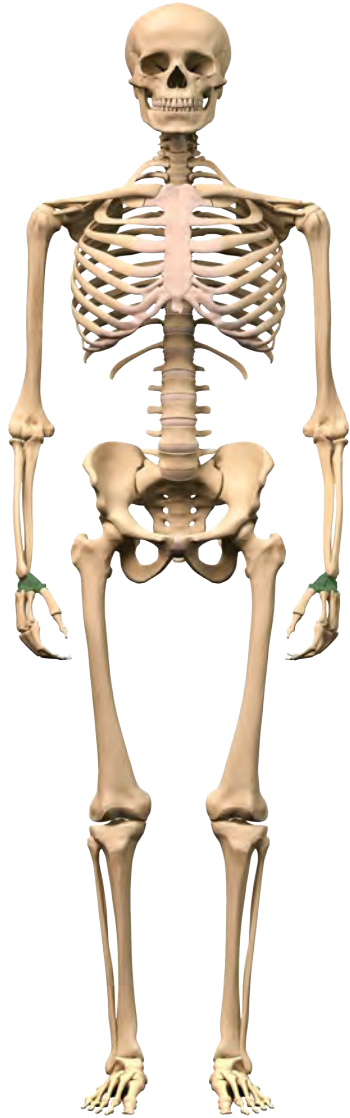

huesos del carpo



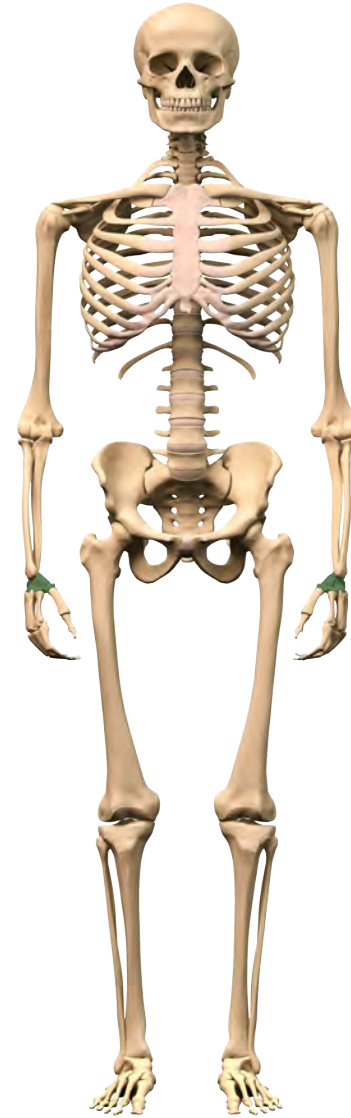

huesos del carpo



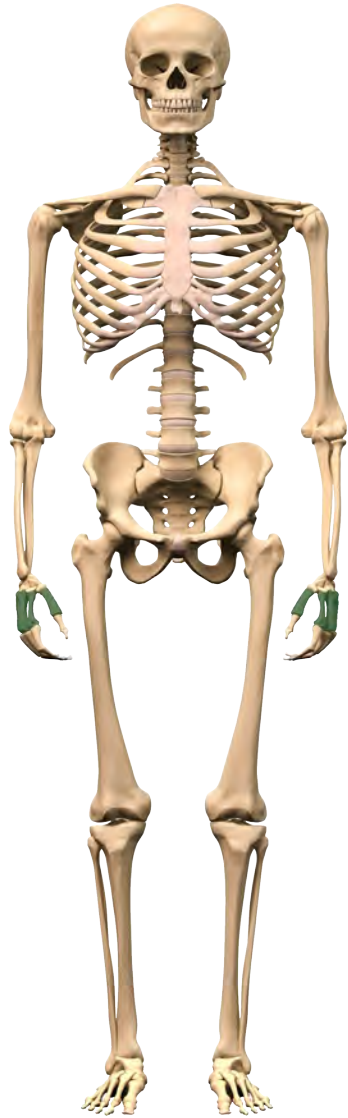

metacarpos



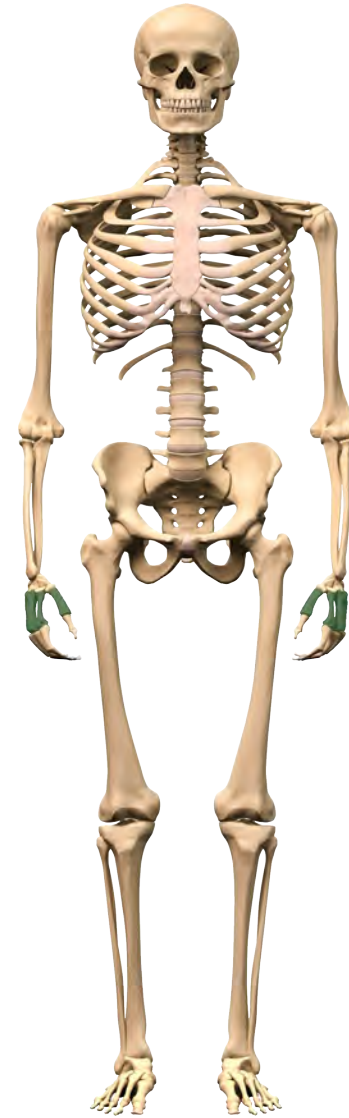

metacarpos



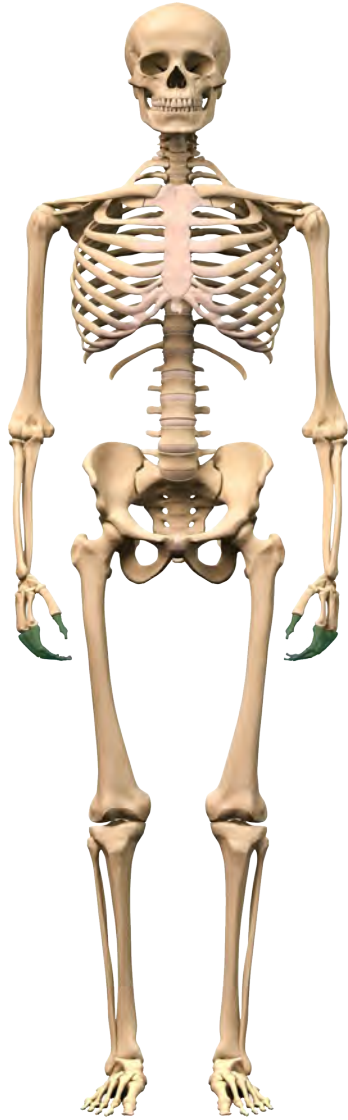

falanges



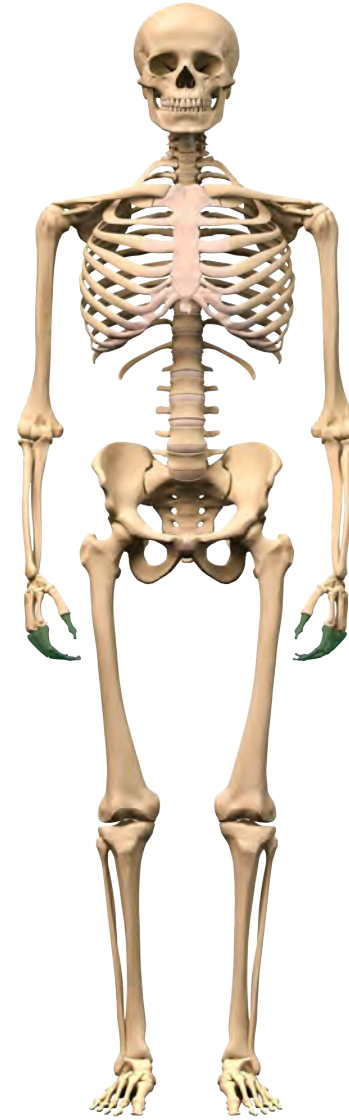

falanges



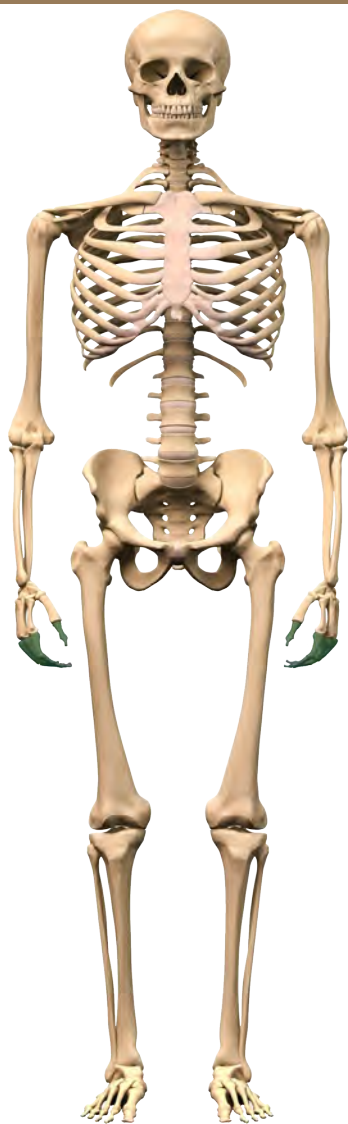

huesos de los dedos de las manos



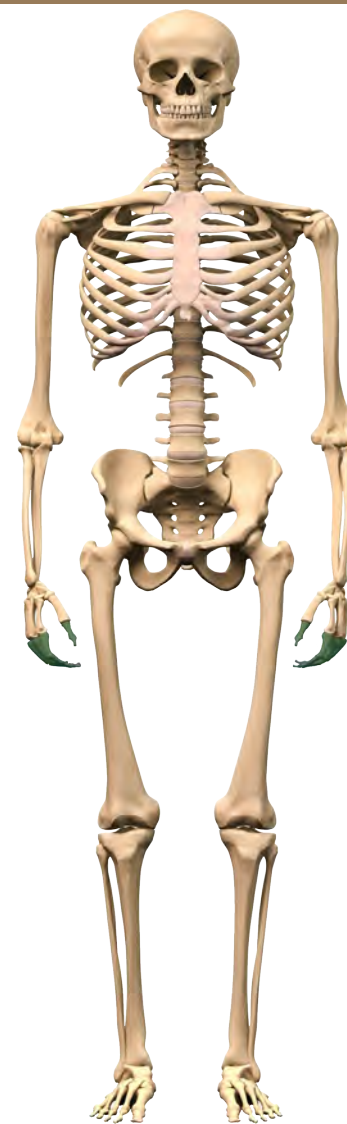

huesos de los dedos de las manos



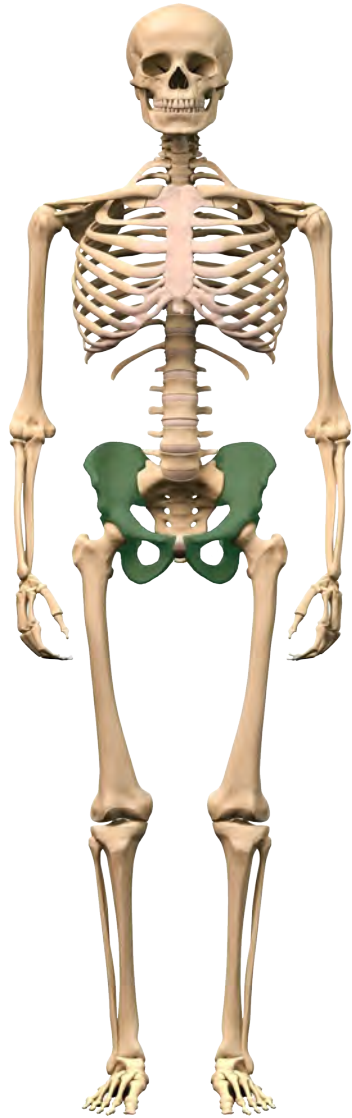

pelvis



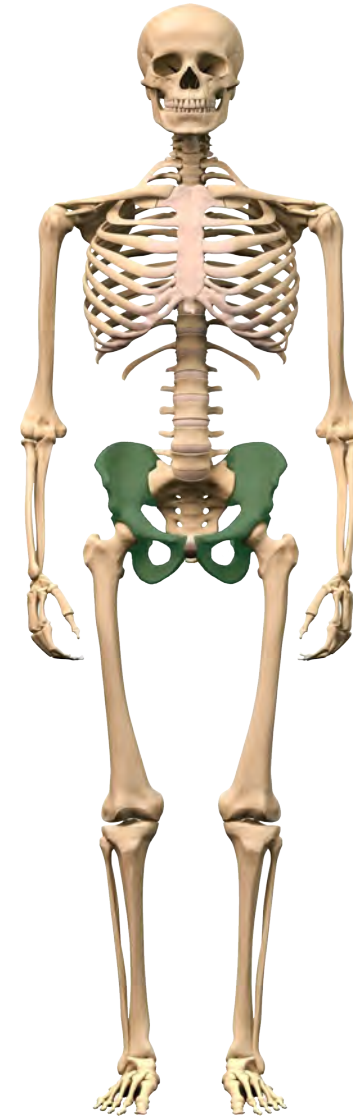

pelvis



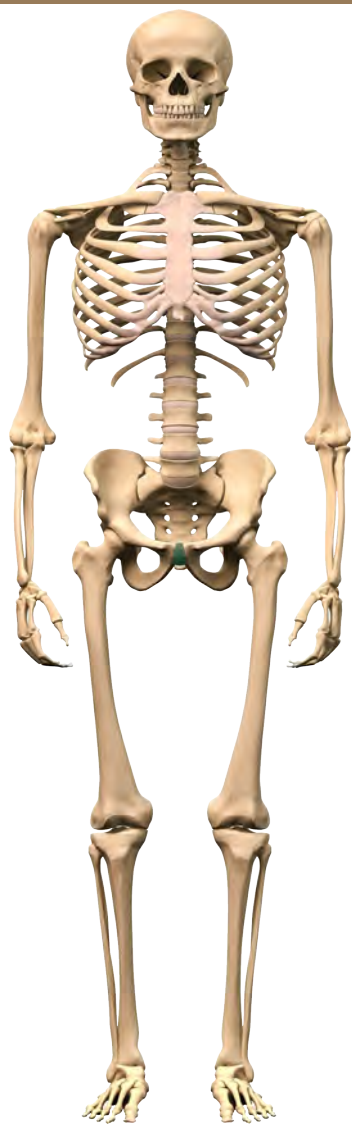

sínfisis púbica



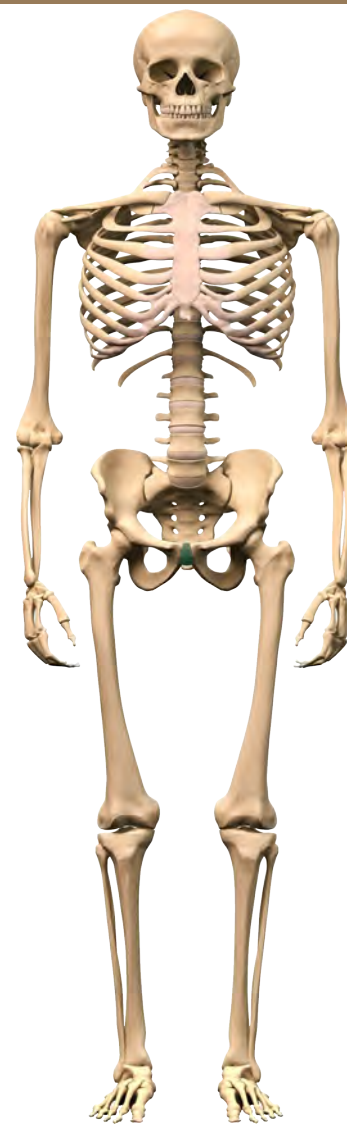

sínfisis púbica

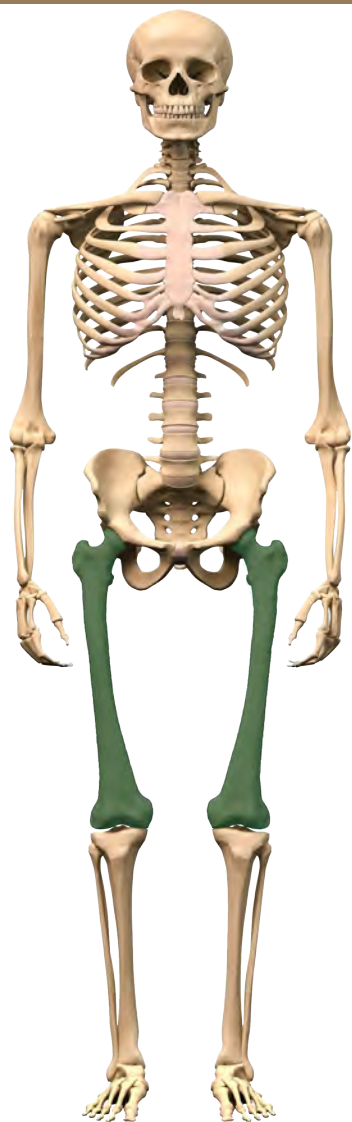

femur

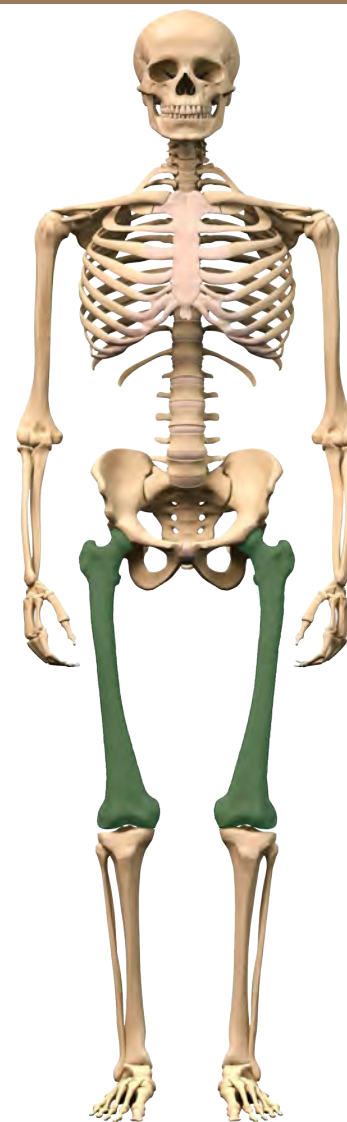

femur

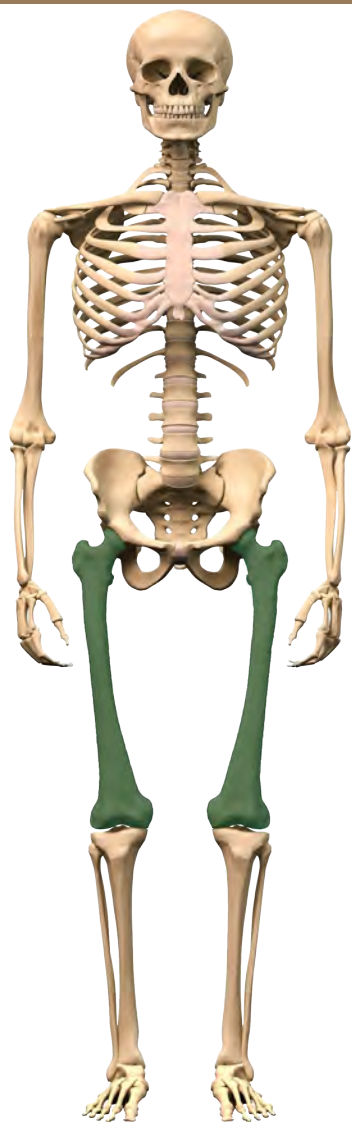

huesos del muslo



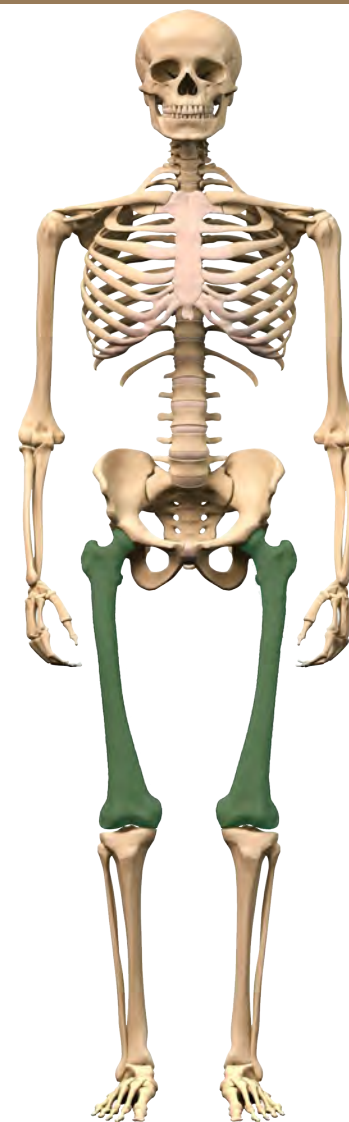

huesos del muslo



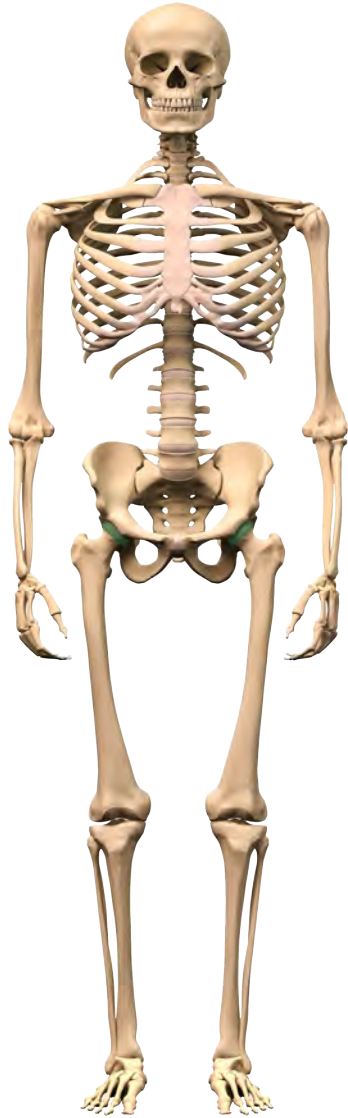

cabeza femoral



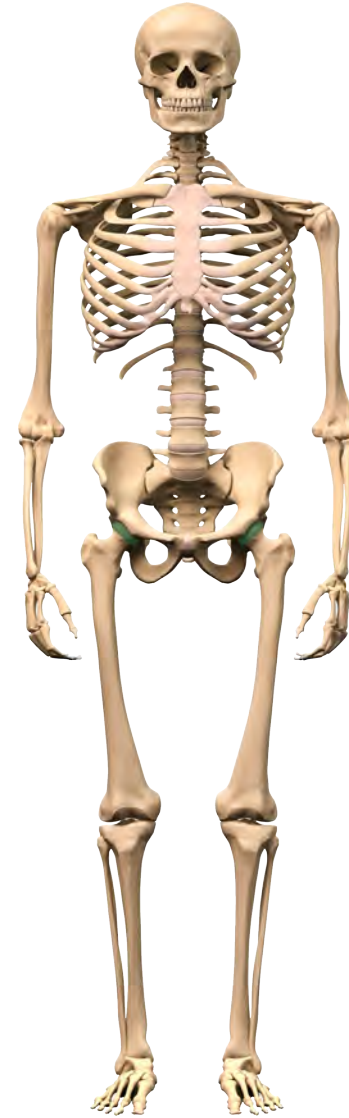

cabeza femoral



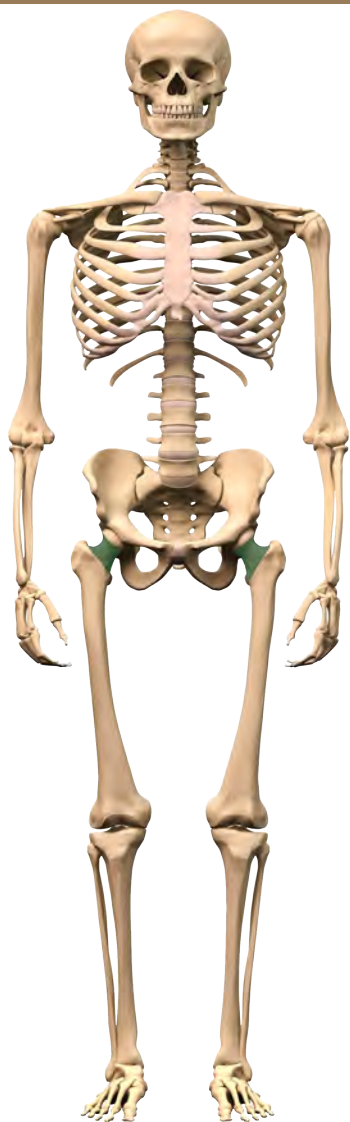

cuello femoral



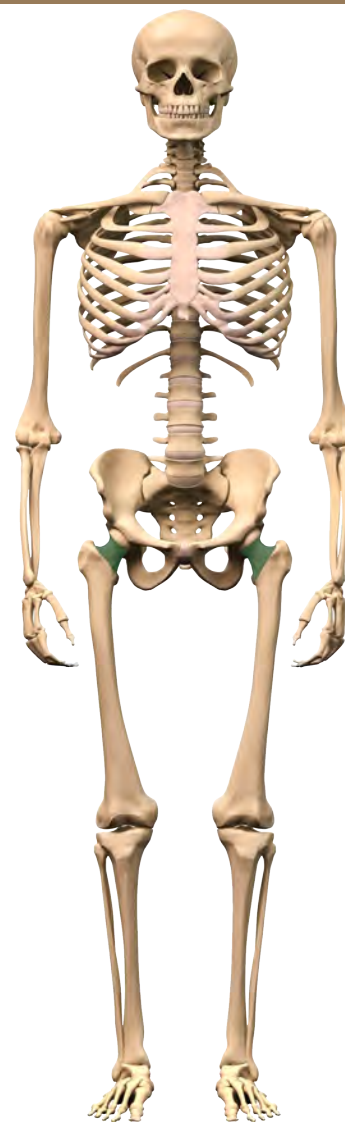

cuello femoral



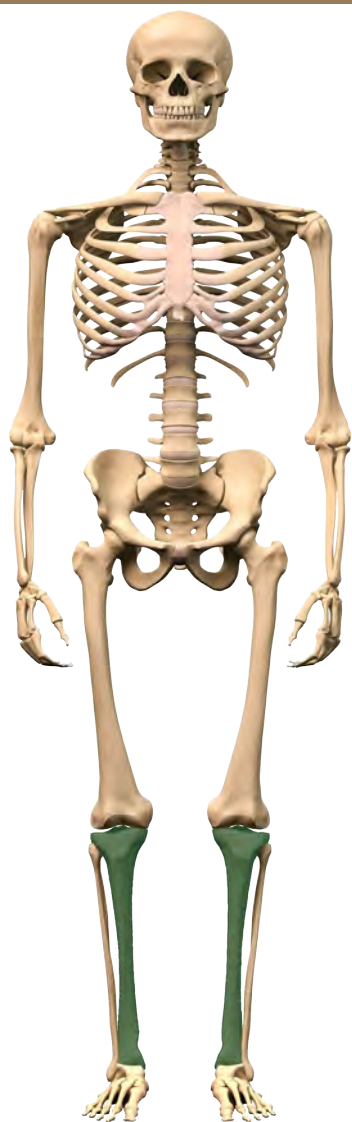

tibia o espinilla



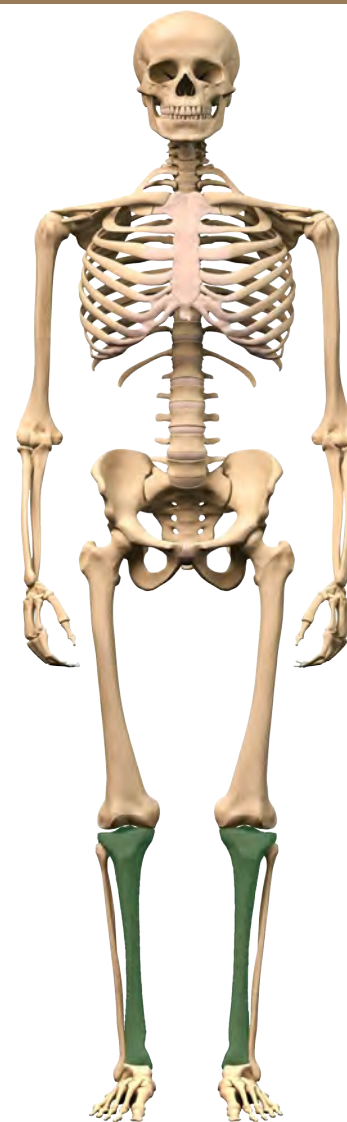

tibia o espinilla



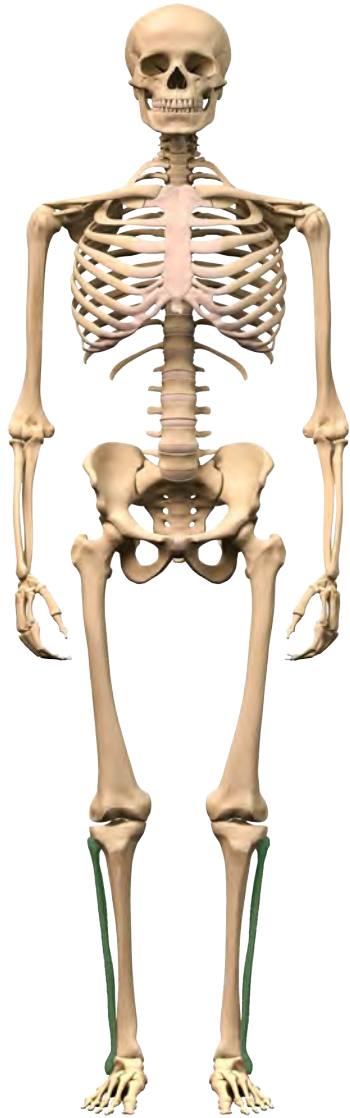

peroné o fibula



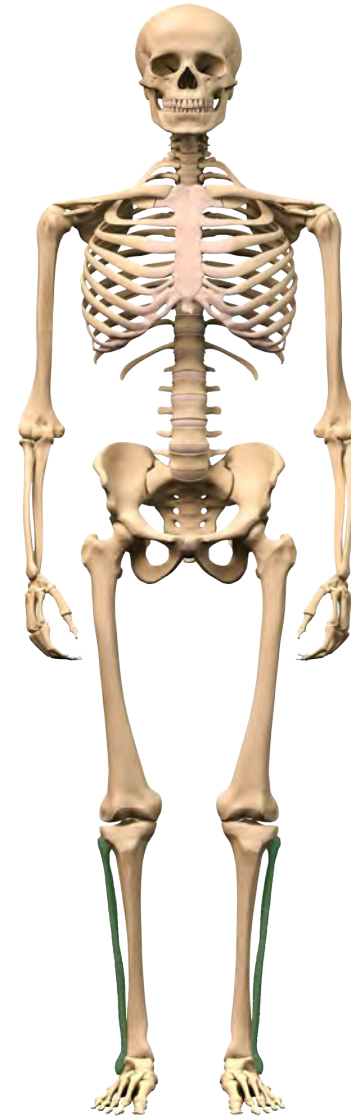

peroné o fibula



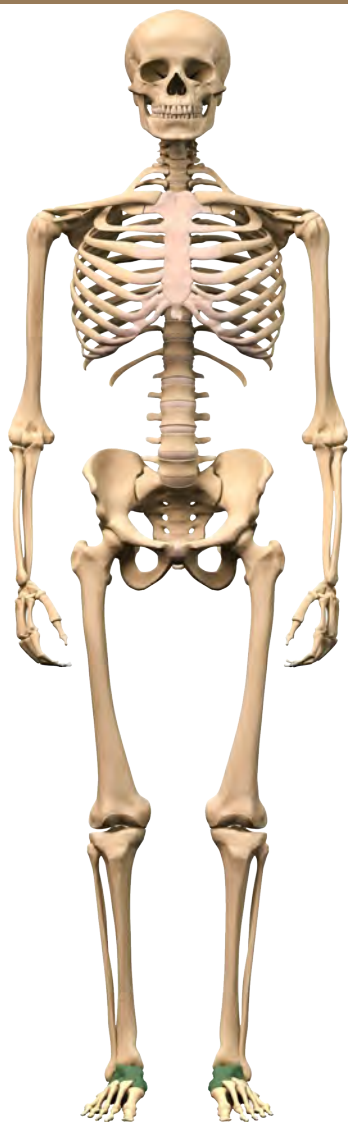

tarso o hueso del talon



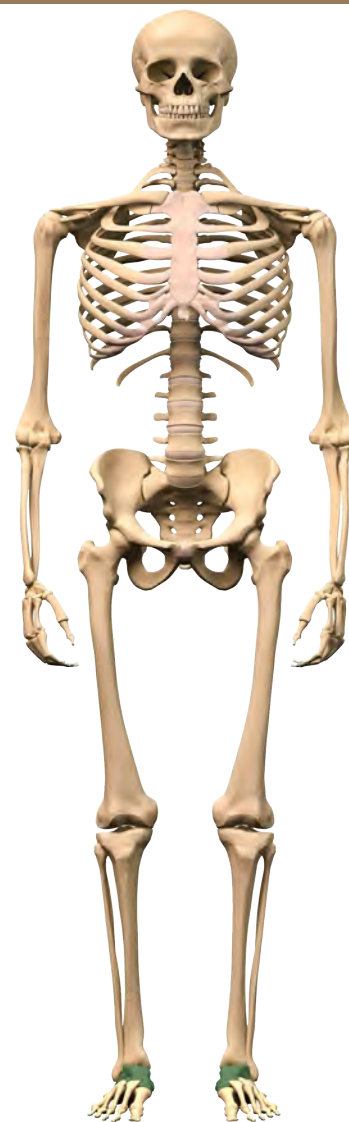

tarso o hueso del talon



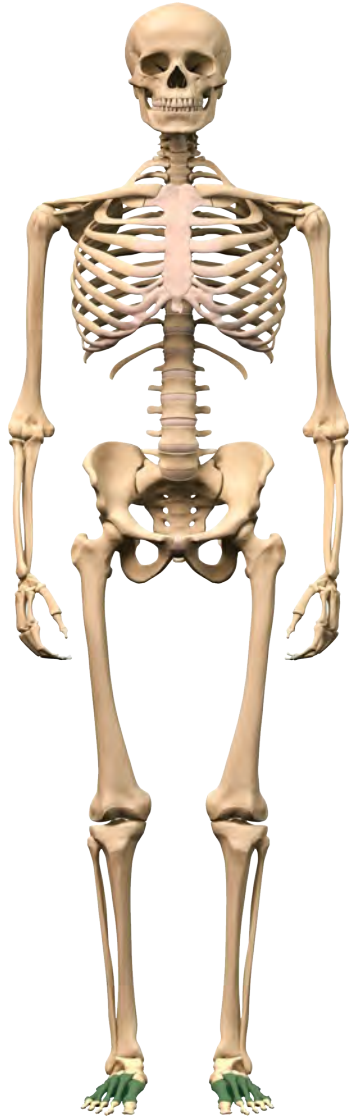

metatarsus



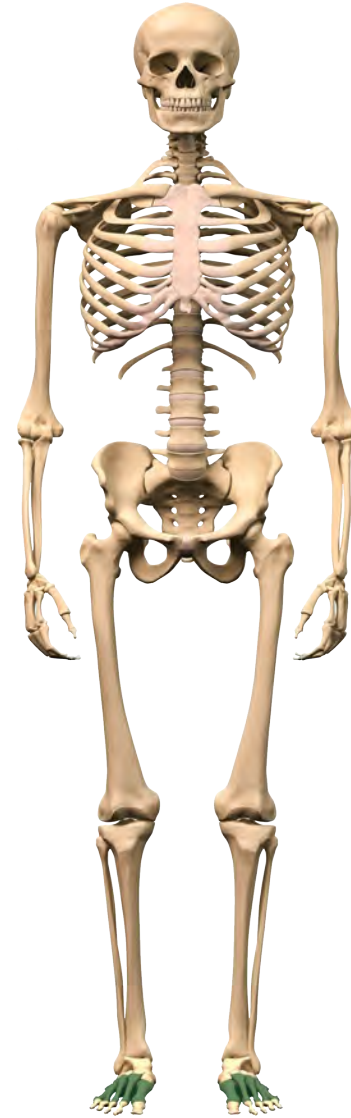

metatarsus

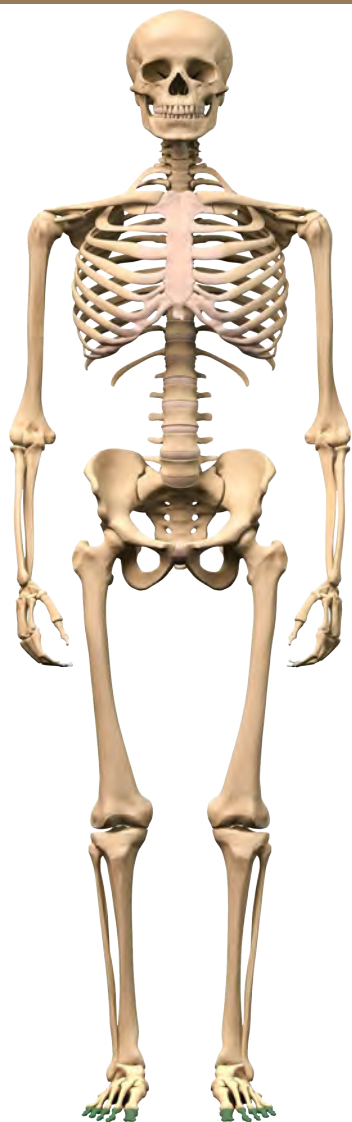

falanges



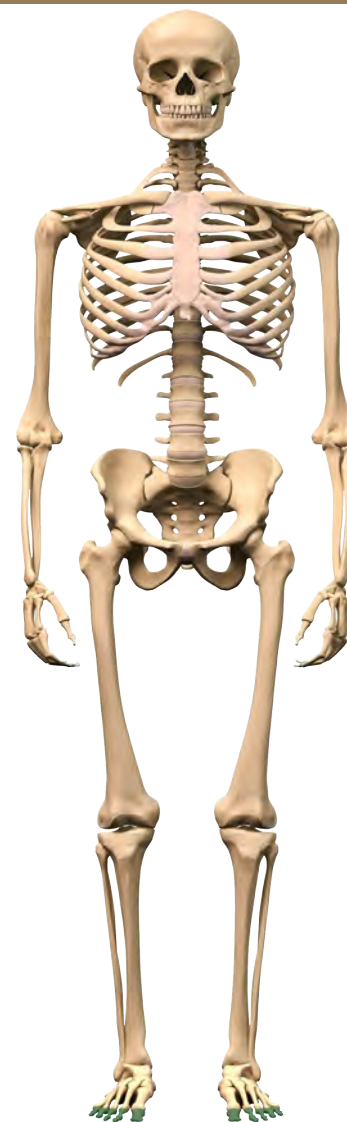

falanges





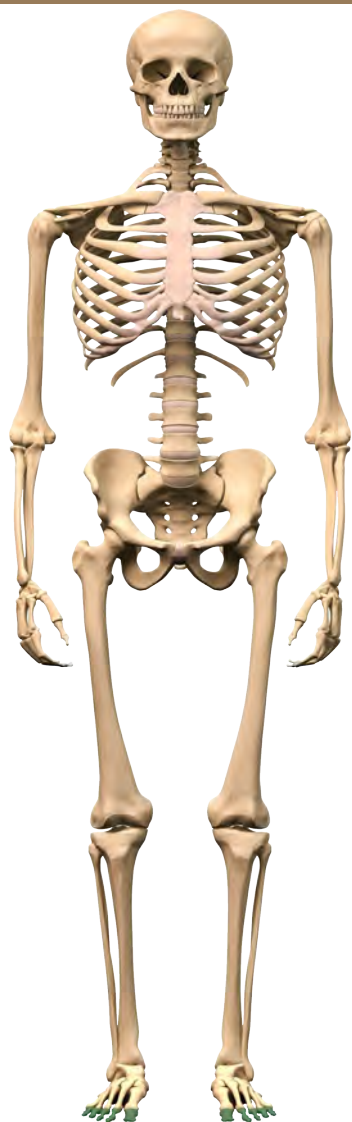

huesos del dedo del pie



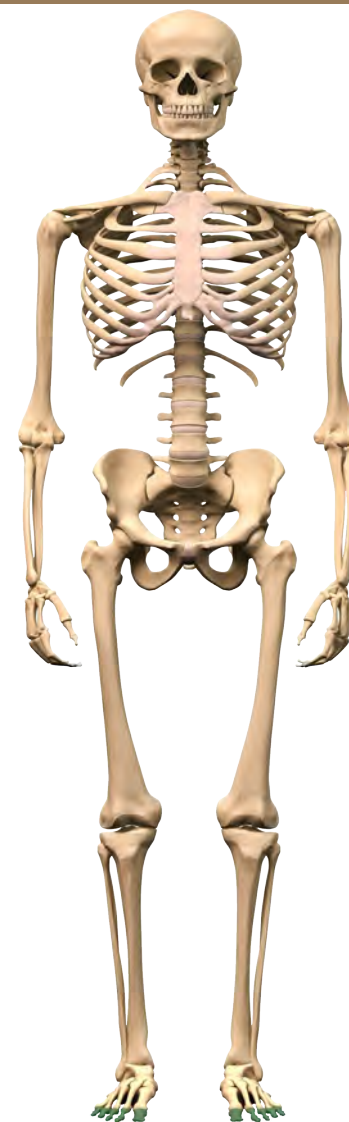

huesos del dedo del pie