genitali femminili



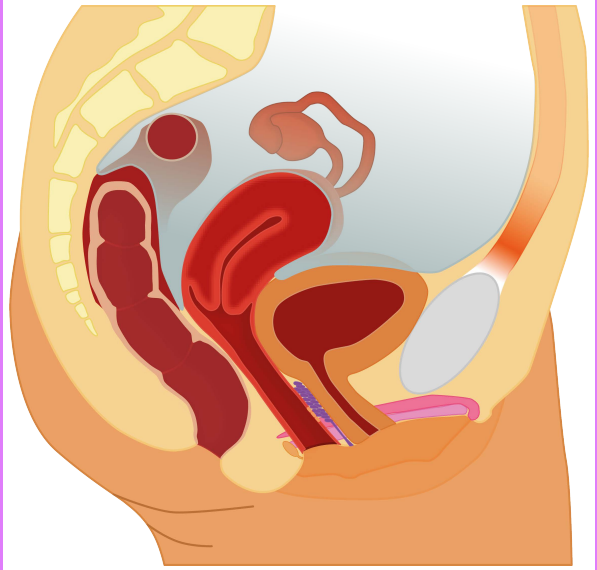

genitali femminili



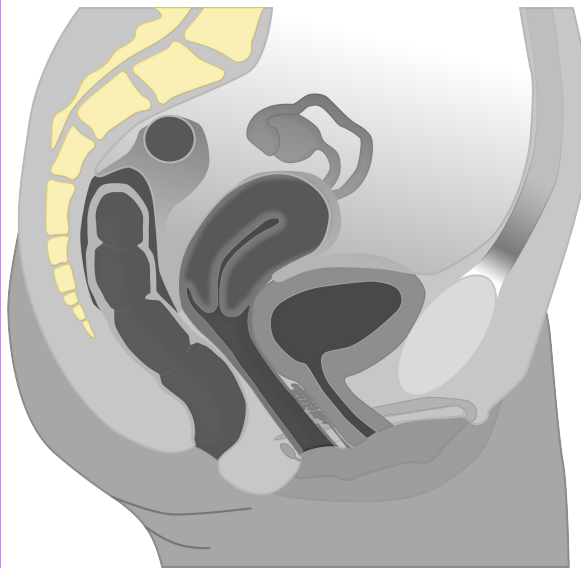

colonna vertebrale



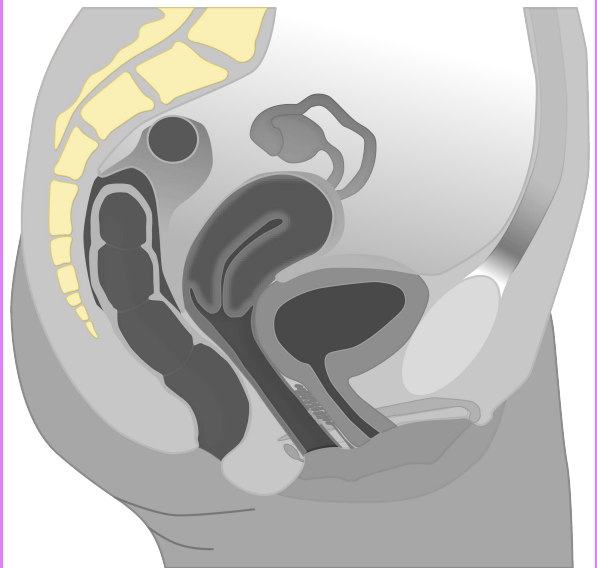

colonna vertebrale



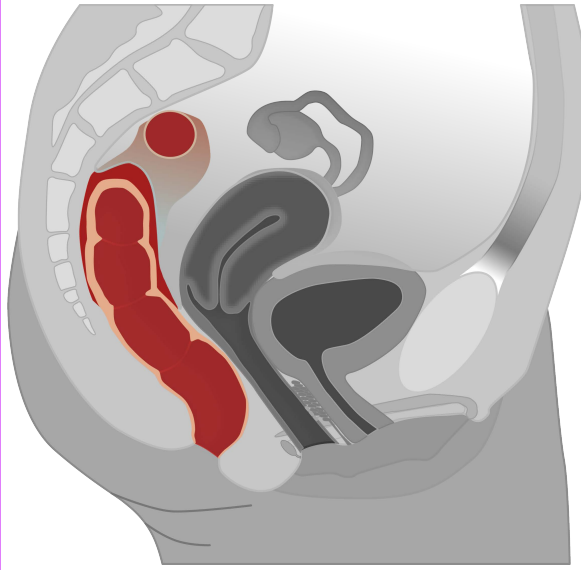

colon



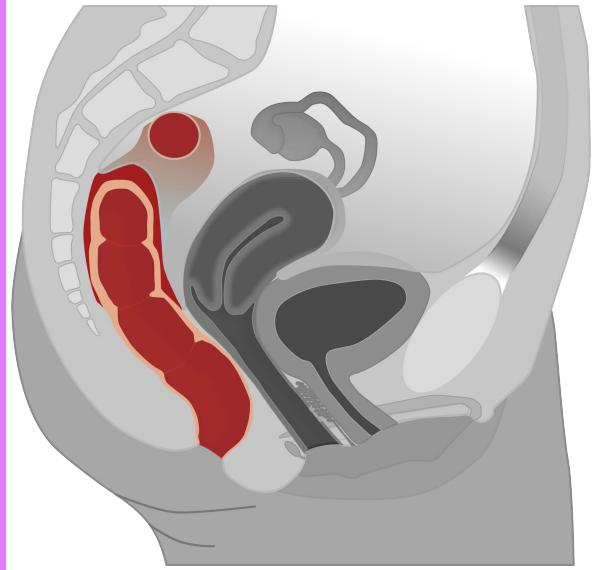

colon



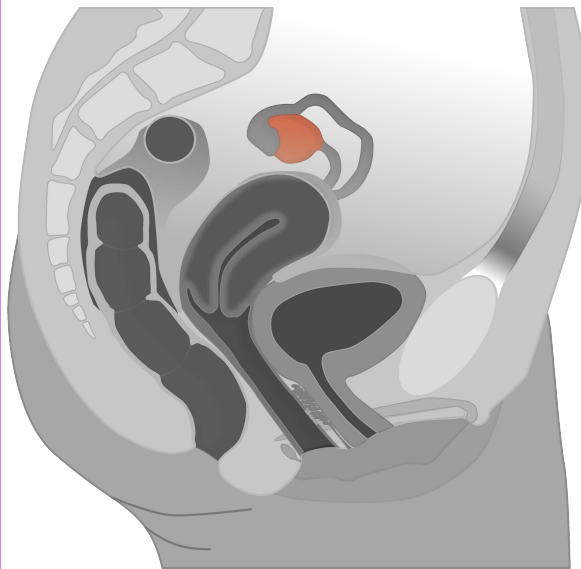

ovaio



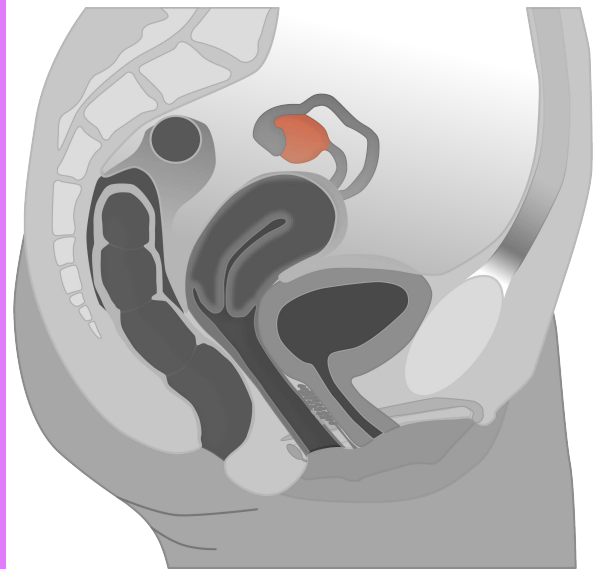

ovaio



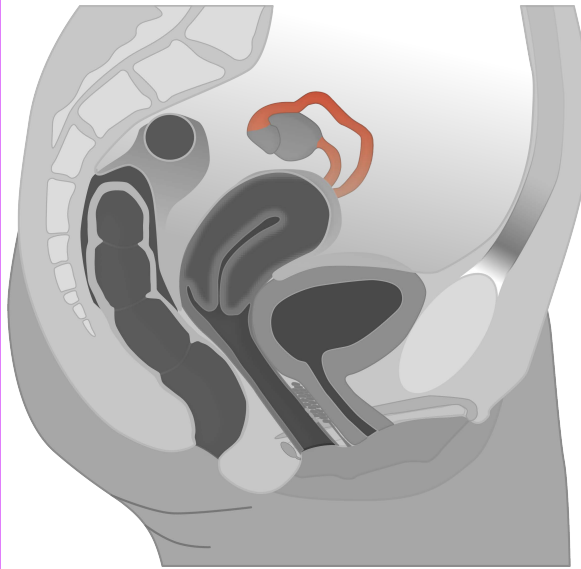

tube di Falloppio



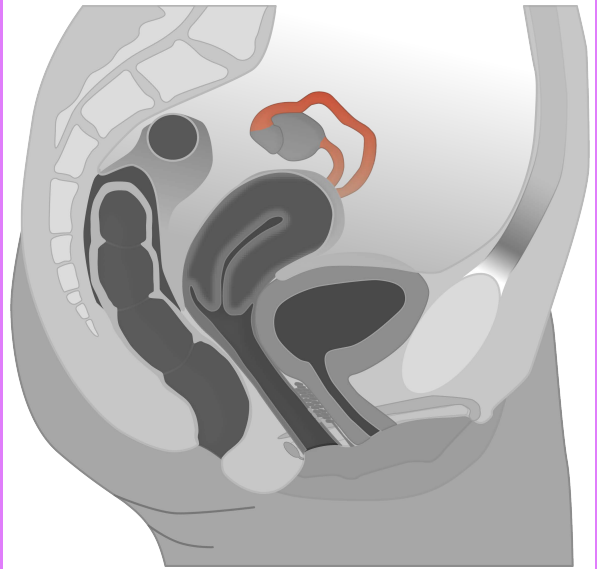

tube di Falloppio



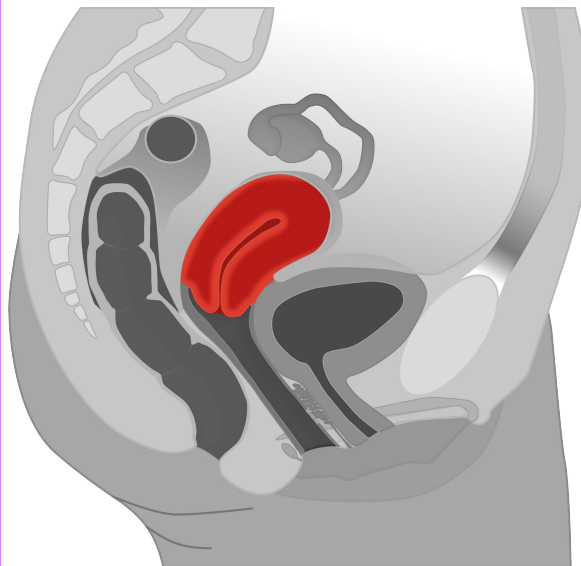

utero



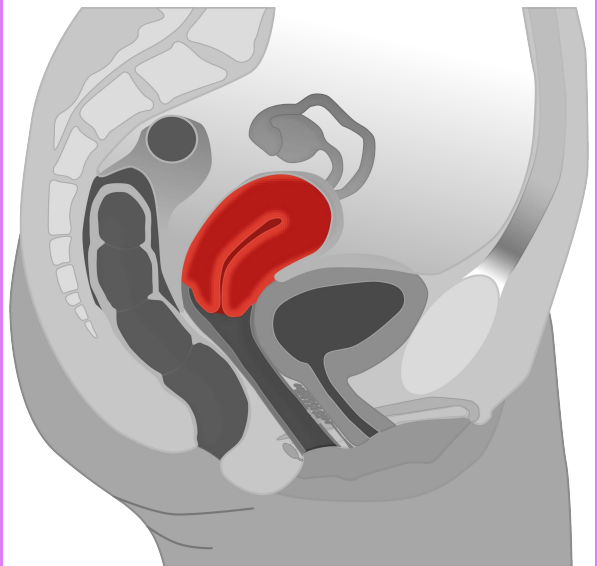

utero



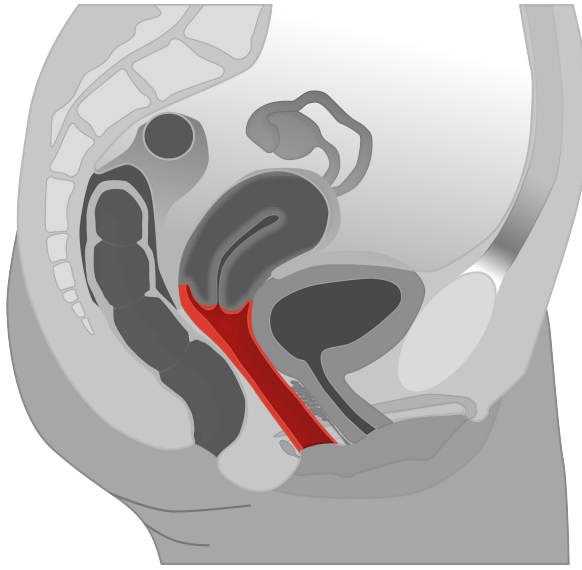

vagina



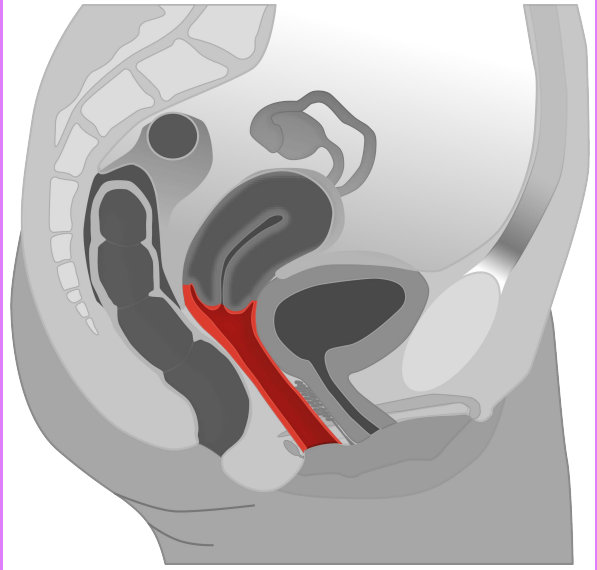

vagina



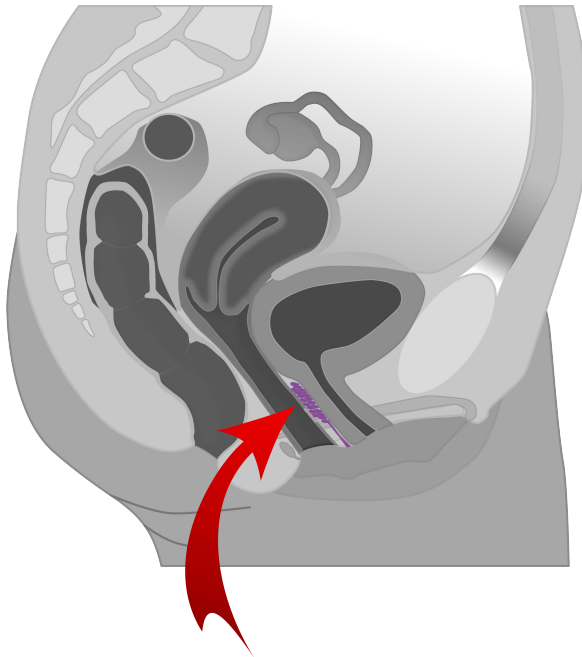

ghiandola di Skene



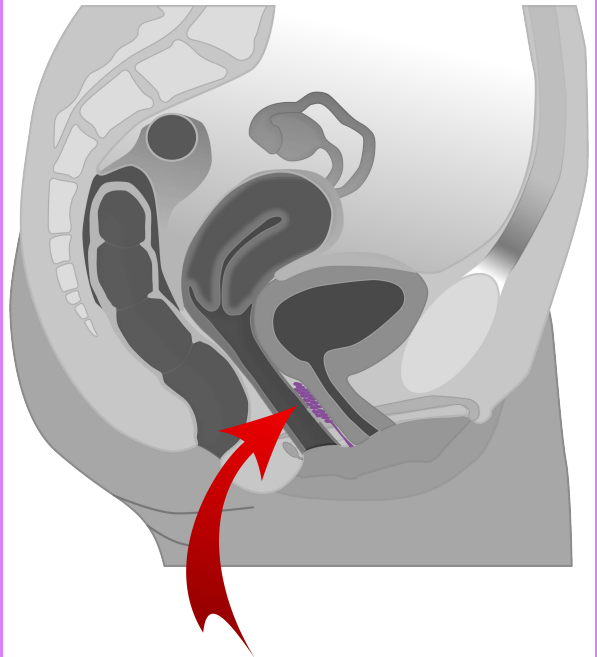

ghiandola di Skene



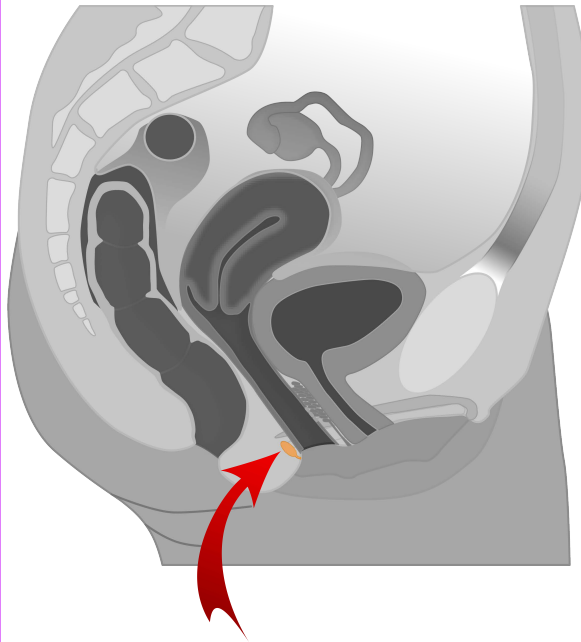

ghiandole di  
Bartolino



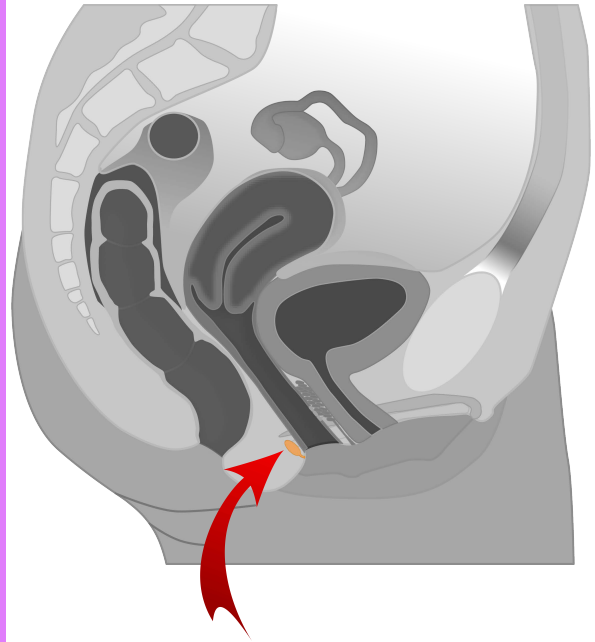

ghiandole di  
Bartolino



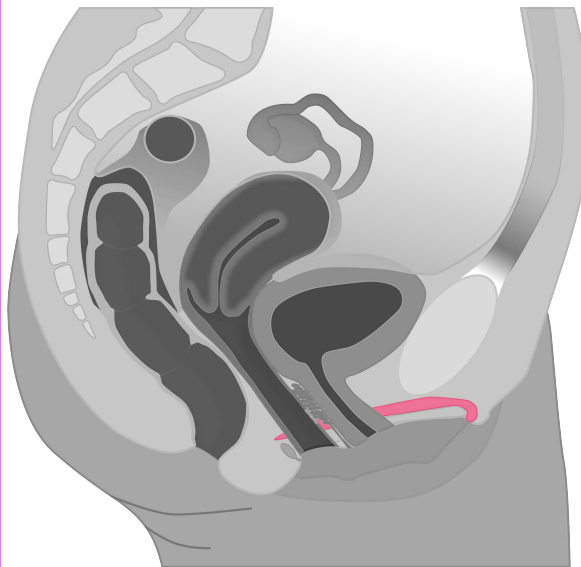

clitoride



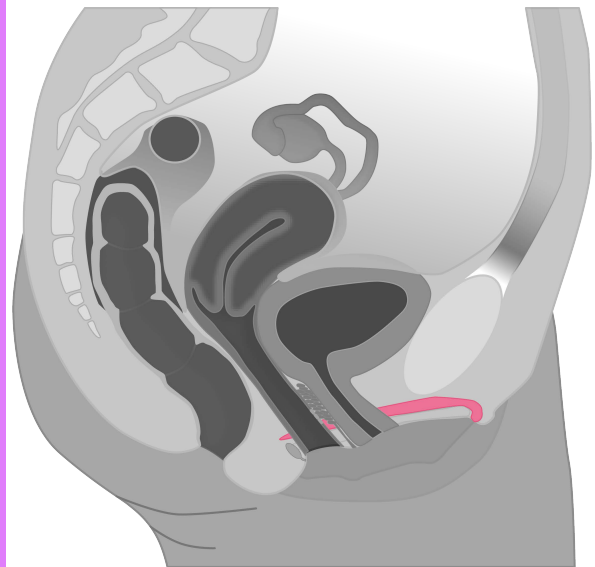

clitoride



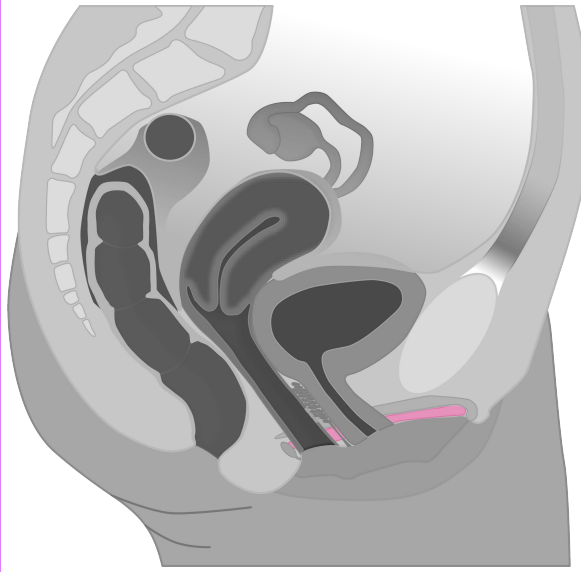

bulbi vestibolari



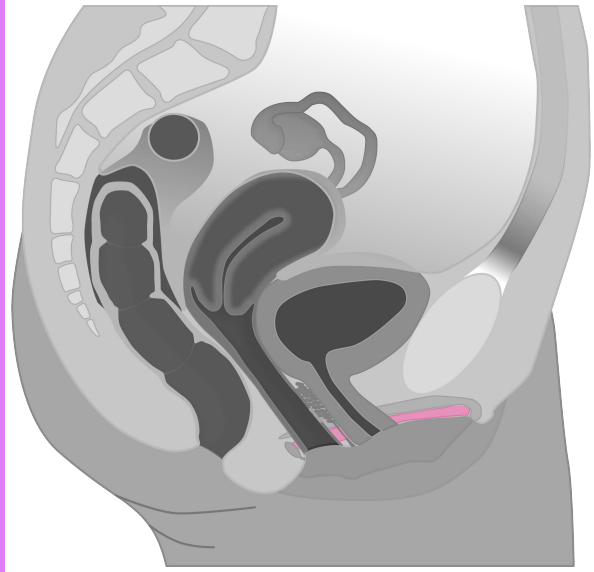

bulbi vestibolari



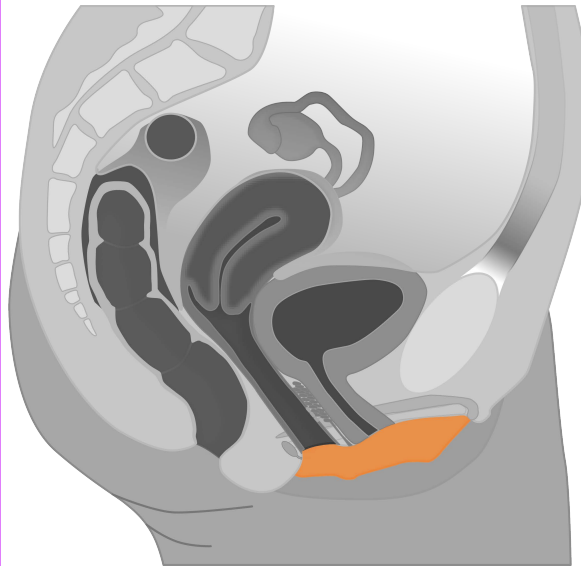

piccolo labbro



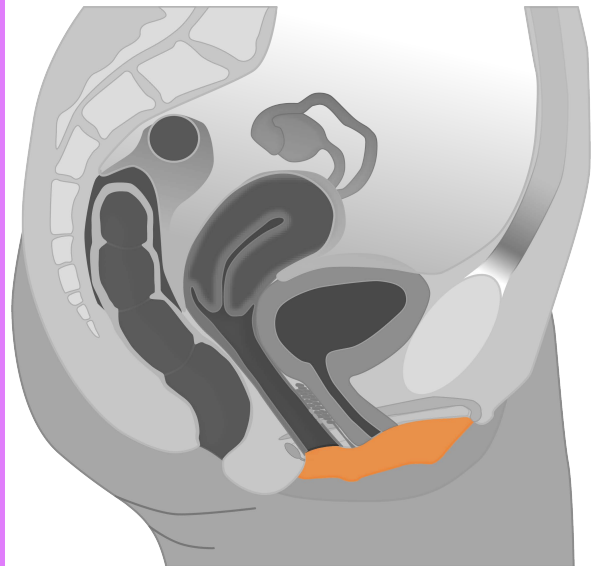

piccolo labbro



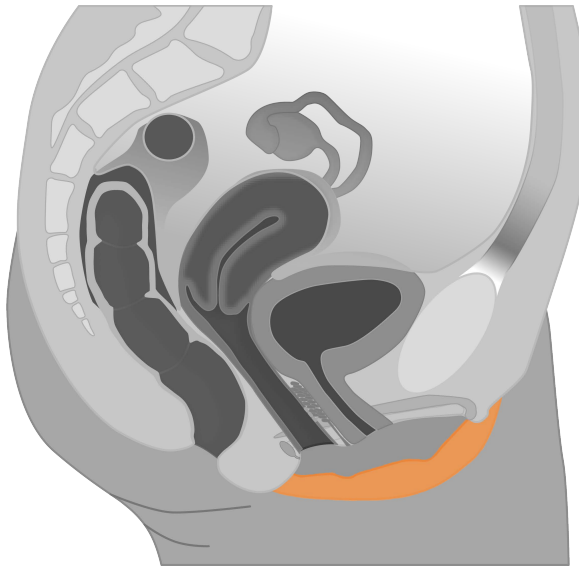

grande labbro



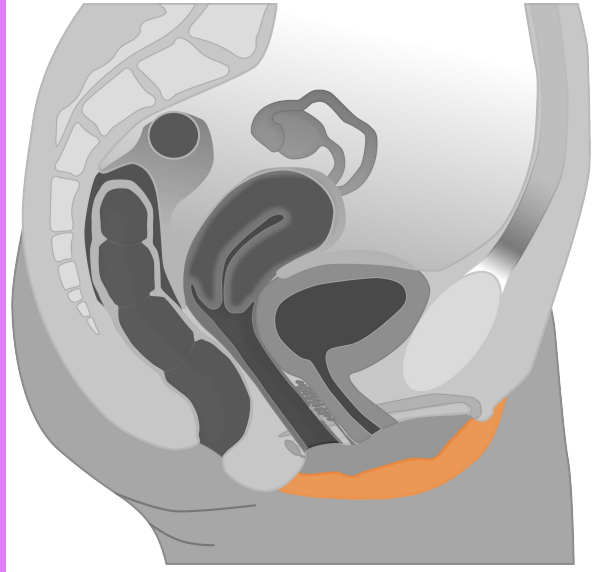

grande labbro



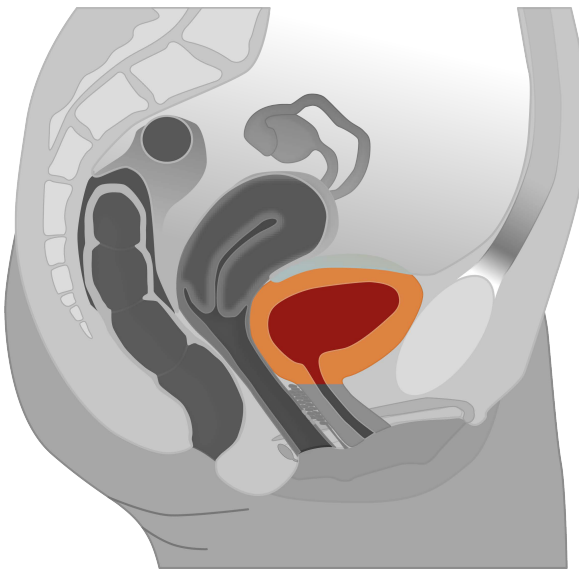

vescica urinaria



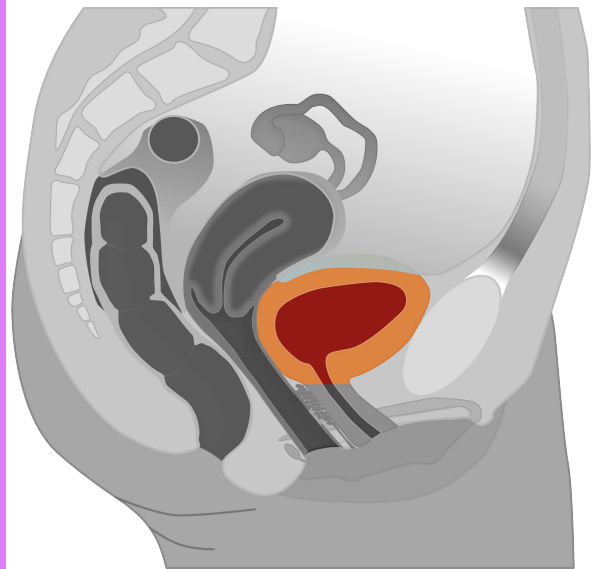

vescica urinaria



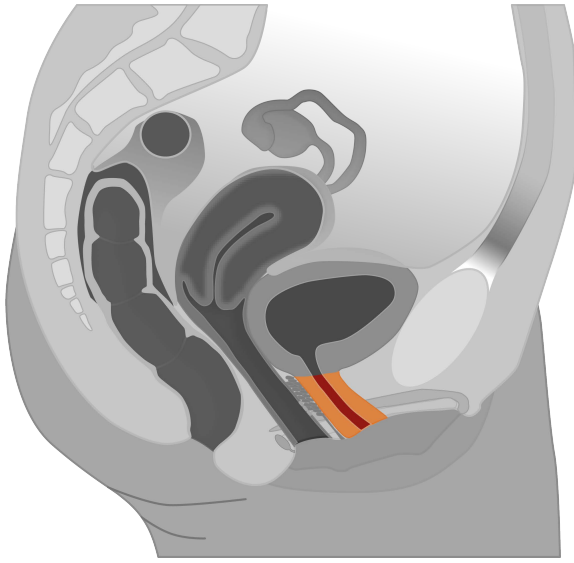

uretra



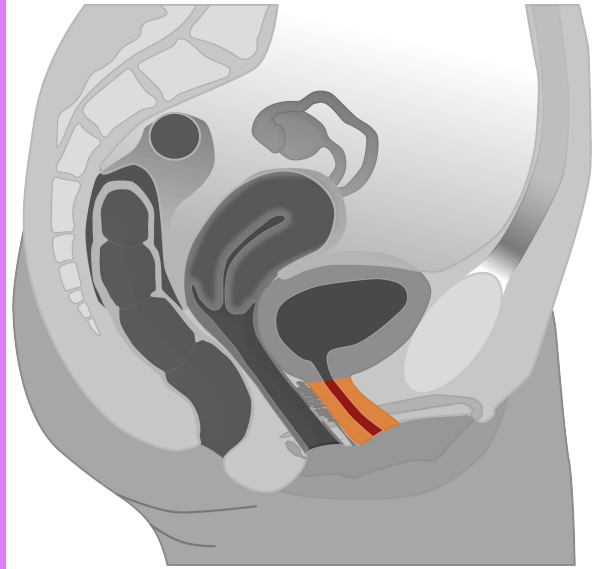

uretra

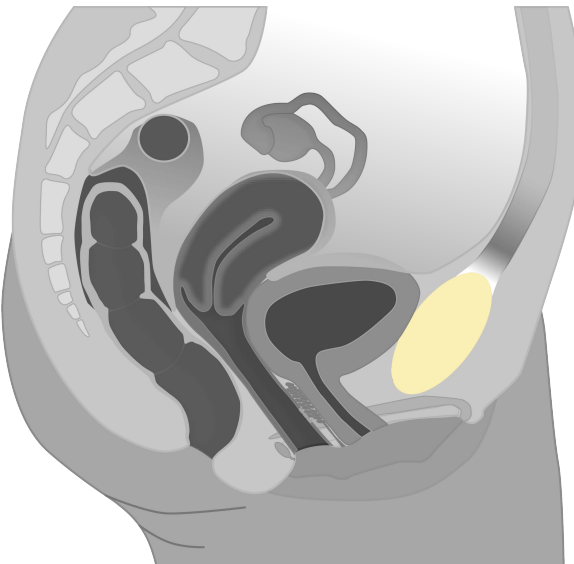

osso pubico

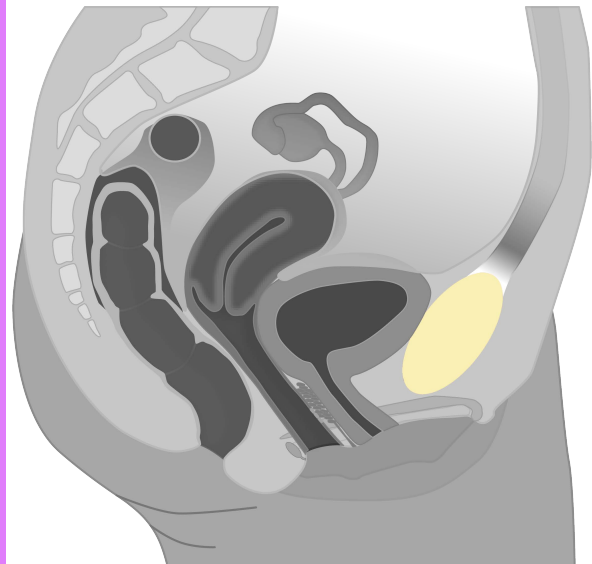

osso pubico





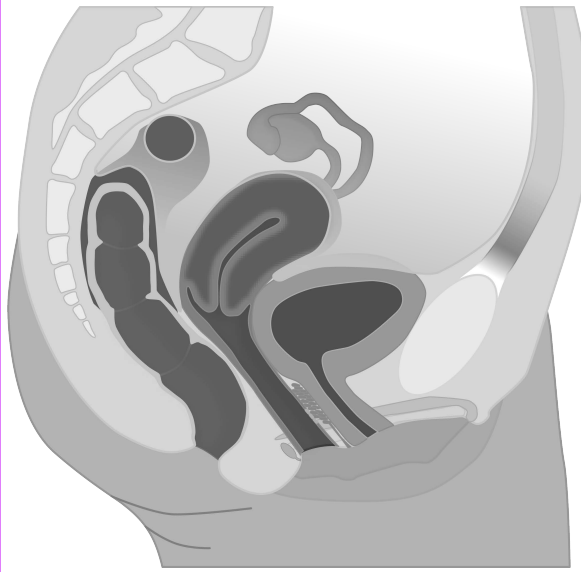

genitali femminili,  
bianco/nero



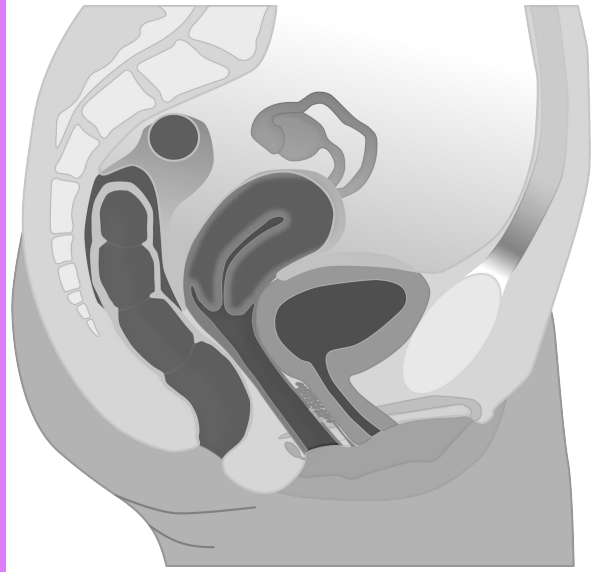

genitali femminili,  
bianco/nero

## Quellen

[Tsaitgaist, Female anatomy with g-spot-nb](#), Bild gedreht, schwarz/weiß eingefärbt, farbige anatomische Teile darauf gelegt, [CC BY-SA 3.0](#)

[Arrow Red Up - Free vector graphic on Pixabay](#)