piede umano



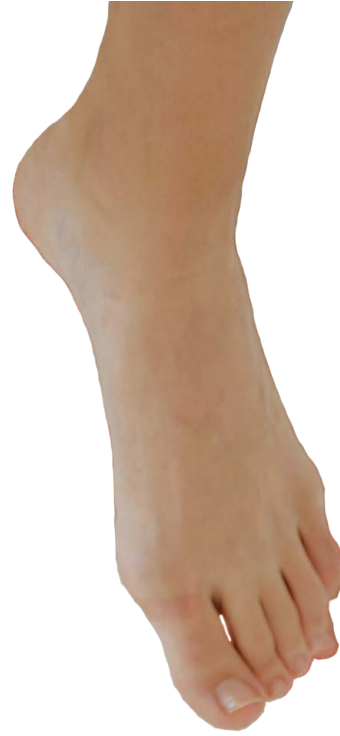

piede umano



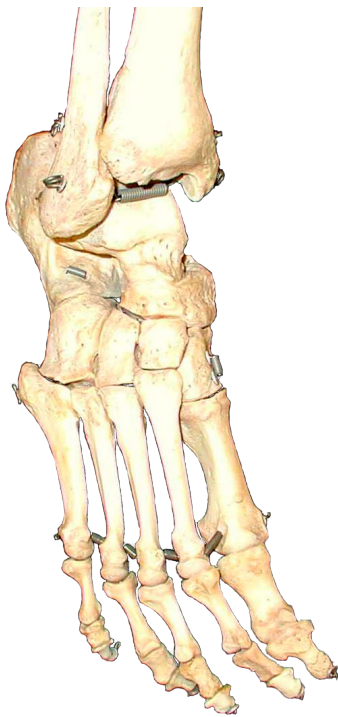

scheletro del piede



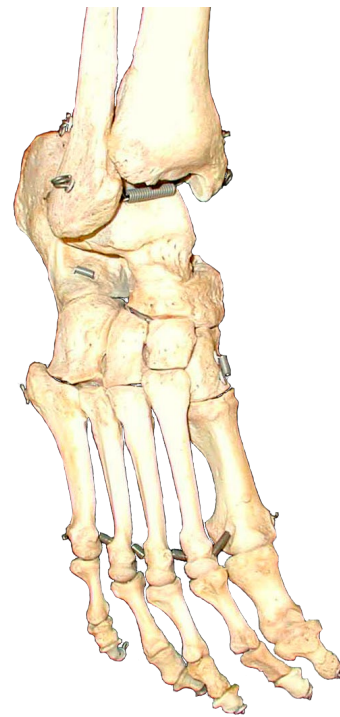

scheletro del piede



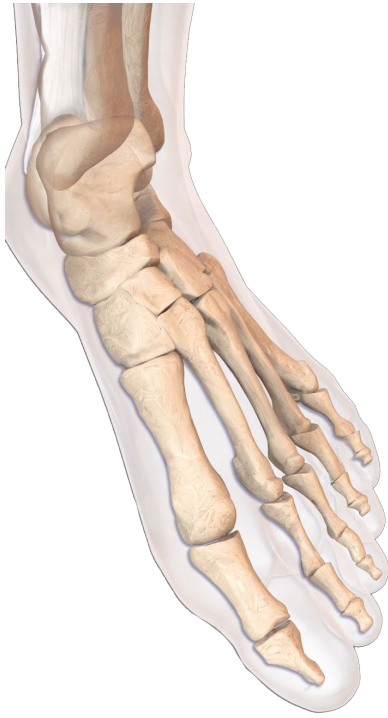

schema osseo del piede



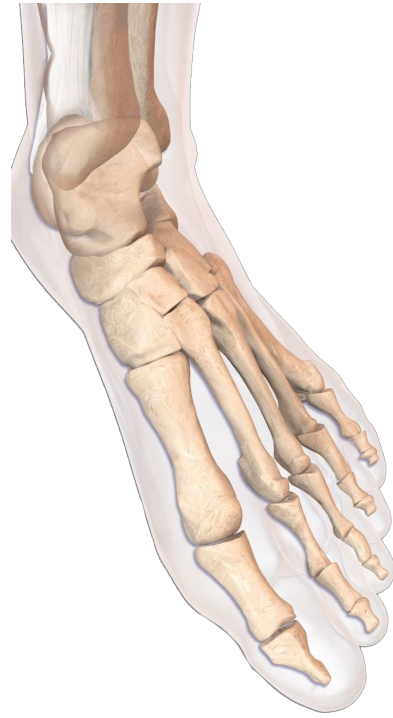

schema osseo del piede



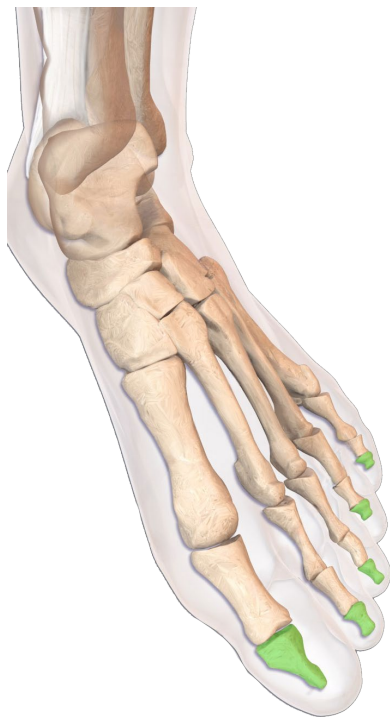

falangi distali



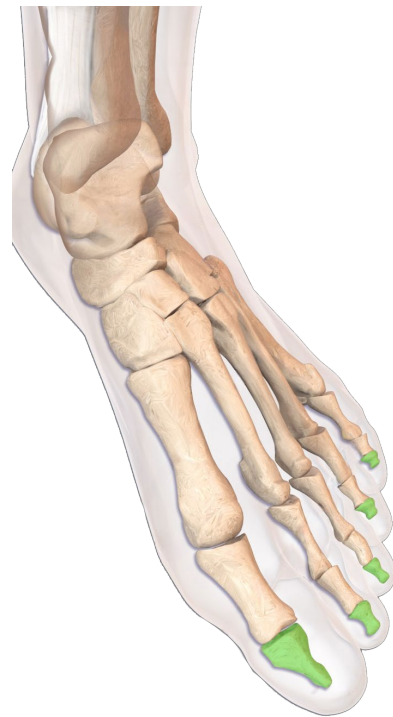

falangi distali



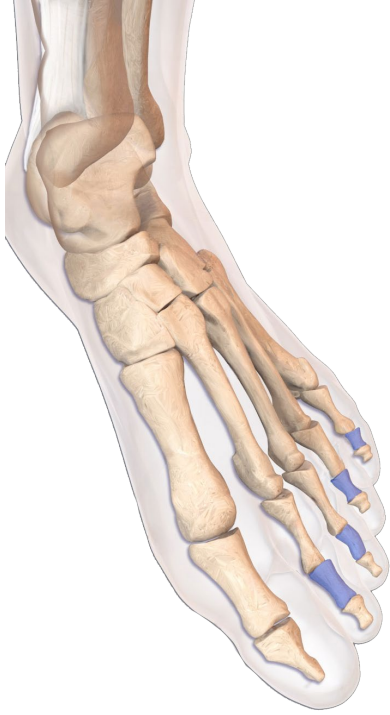

falangi intermedie



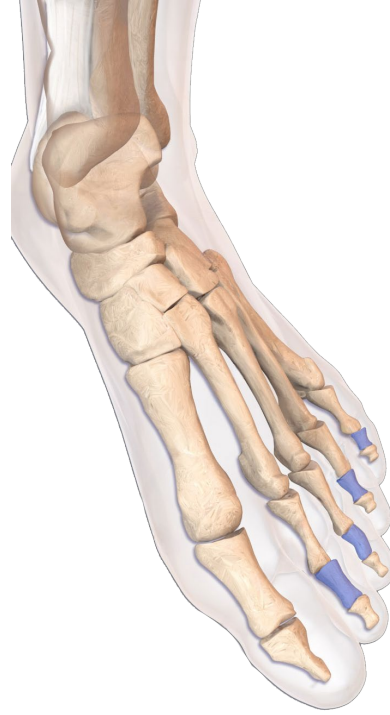

falangi intermedie



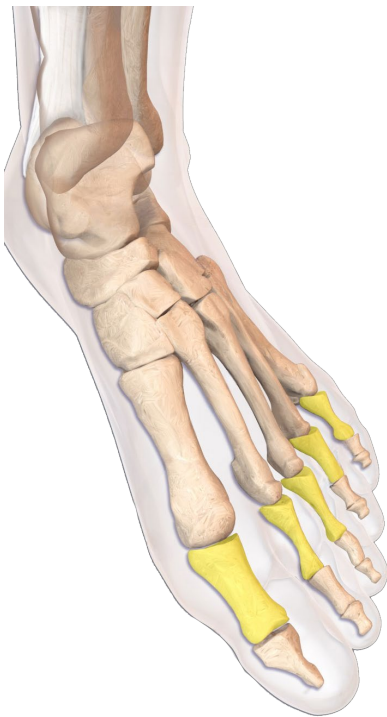

falangi prossimali



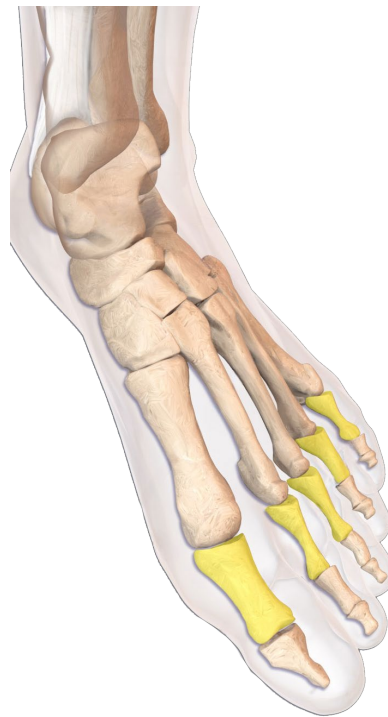

falangi prossimali



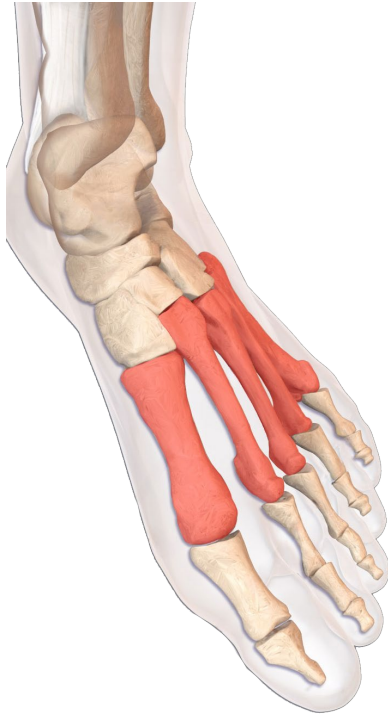

ossa metatarsali



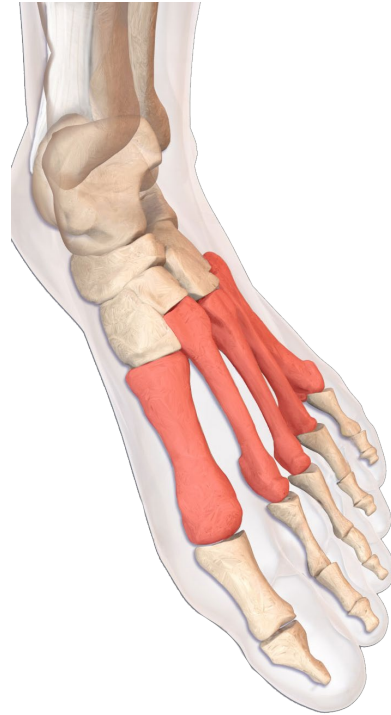

ossa metatarsali



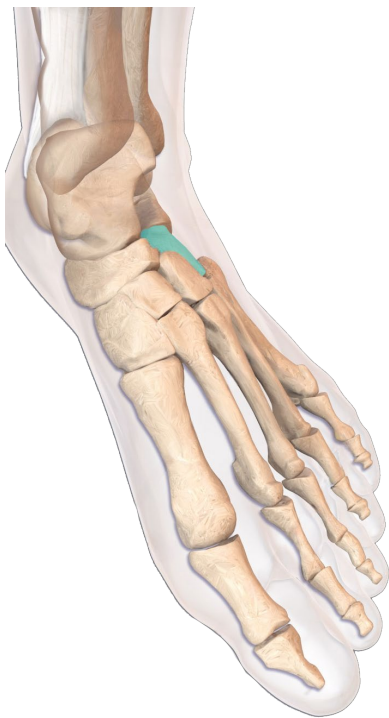

osso cuboide



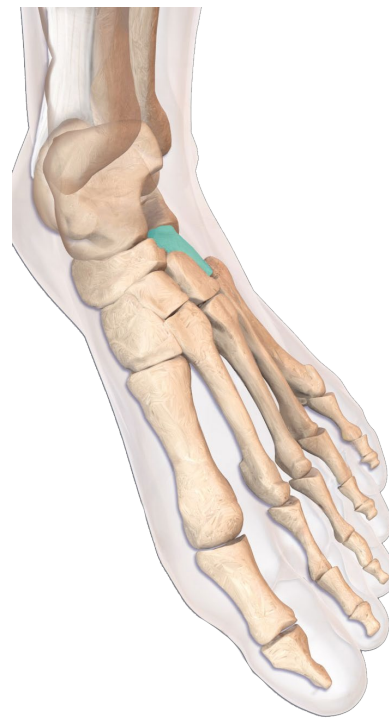

osso cuboide



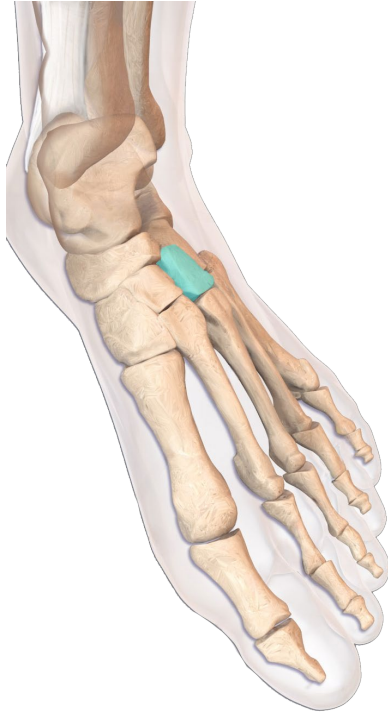

cuneiforme laterale



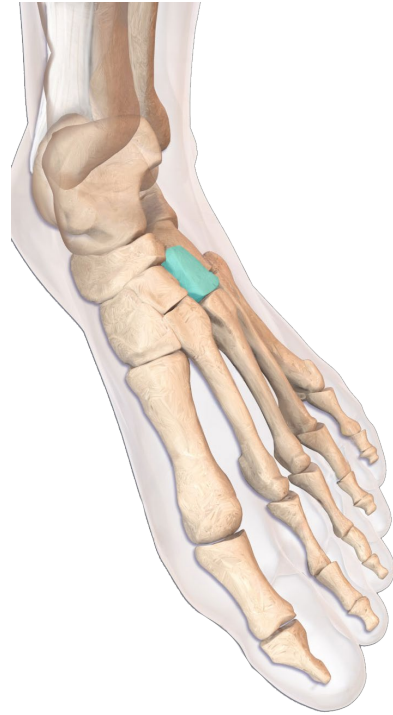

cuneiforme laterale



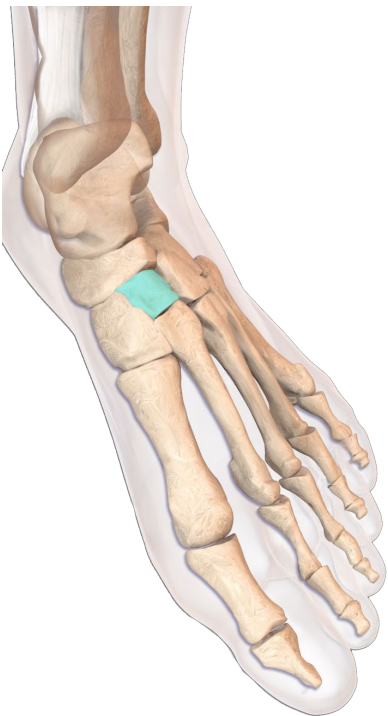

cuneiforme intermedio



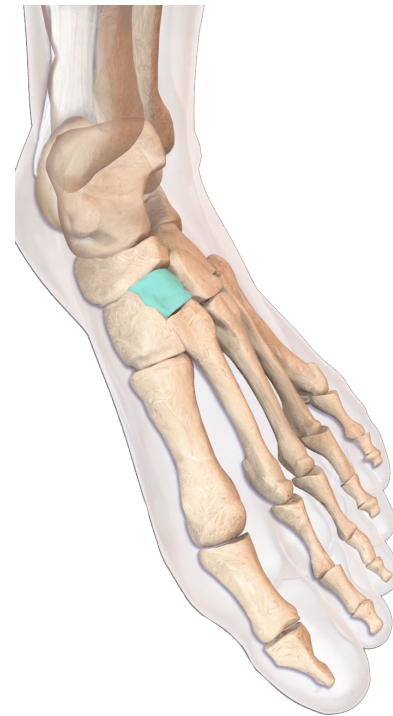

cuneiforme intermedio



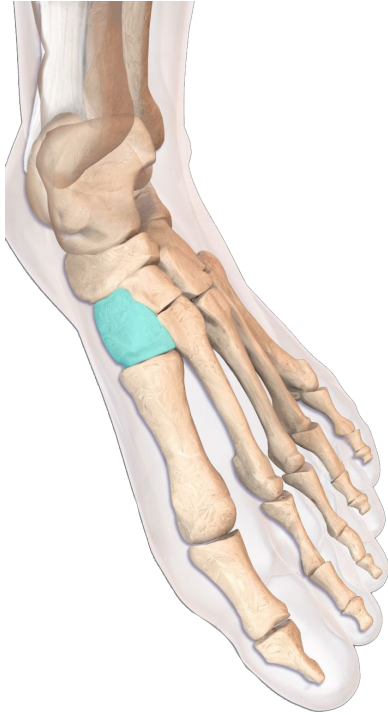

cuneiforme medio



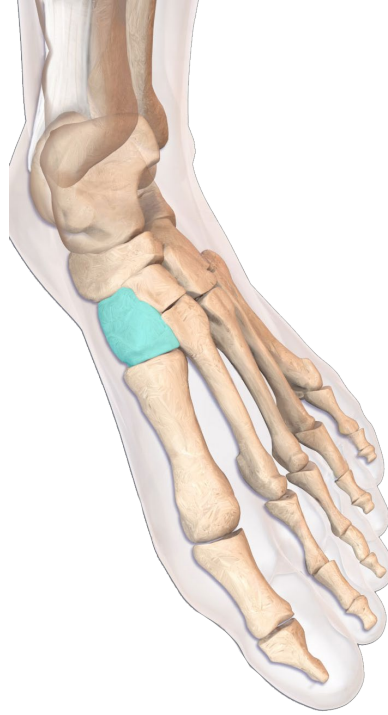

cuneiforme medio



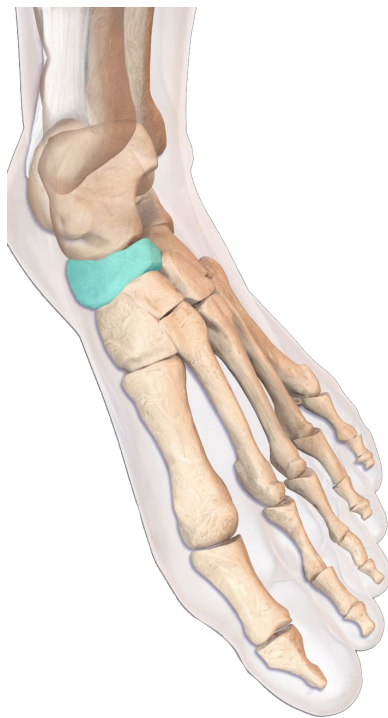

osso navicolare



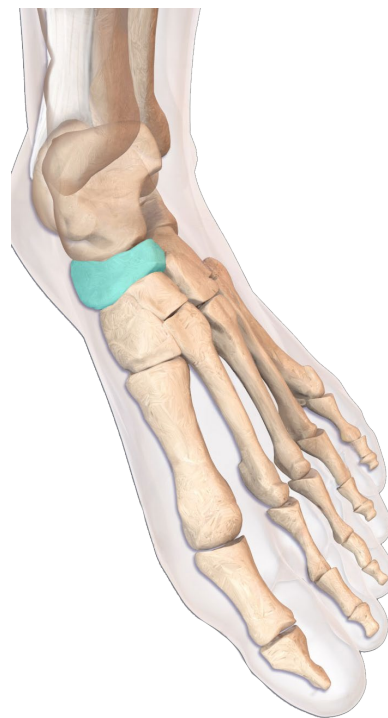

osso navicolare



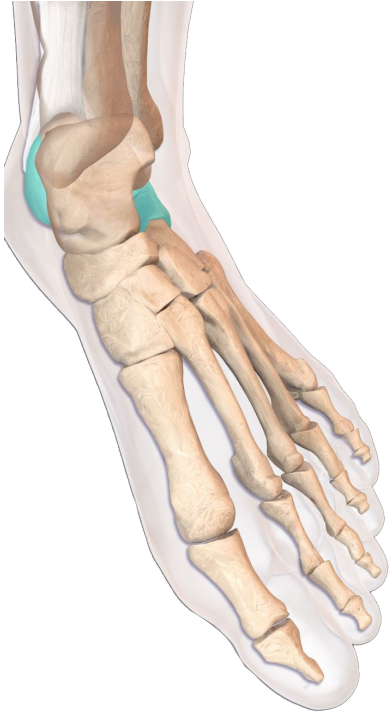

calcagno



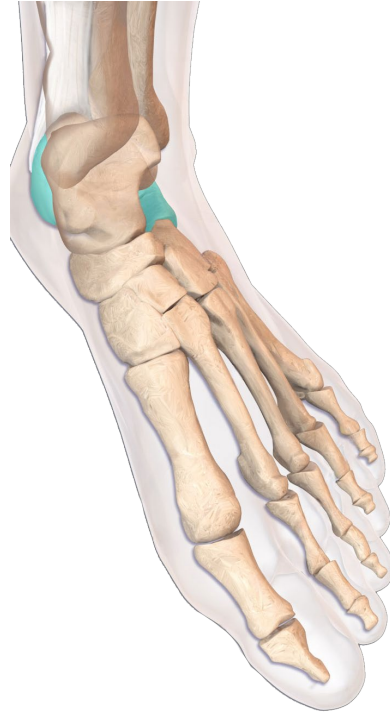

calcagno



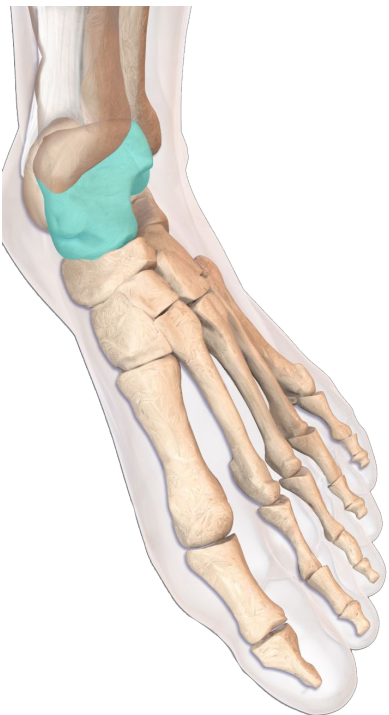

astragalo



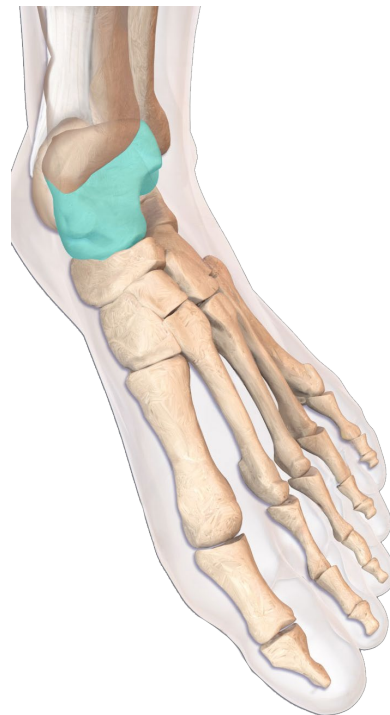

astragalo

Quellen

[Person in Blue Denim Jeans Wearing a Red Sandals · Free Stock Photo \(pexels.com\)](#)

User:Raul654, [Foot bones](#), Bild freigestellt und gedreht, [CC BY-SA 3.0](#)

[BruceBlaus](#). When using this image in external sources it can be cited as: Blausen.com staff (2014). "[Medical gallery of Blausen Medical 2014](#)". WikiJournal of Medicine 1 (2). [DOI:10.15347/wjm/2014.010](#). [ISSN 2002-4436](#)., [Blausen 0411 FootAnatomy](#), Bild freigestellt, umgedreht und einzelne anatomische Elemente angefärbt, [CC BY 3.0](#)