human heart



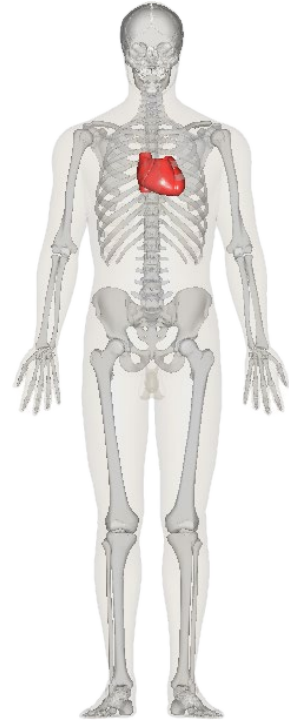

human heart



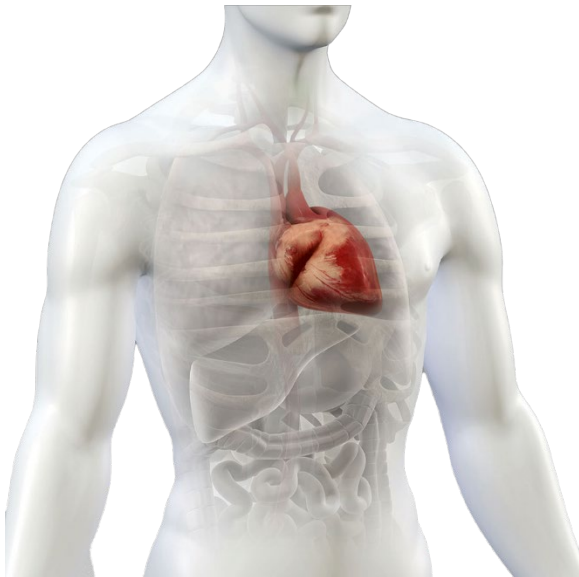

position of the heart



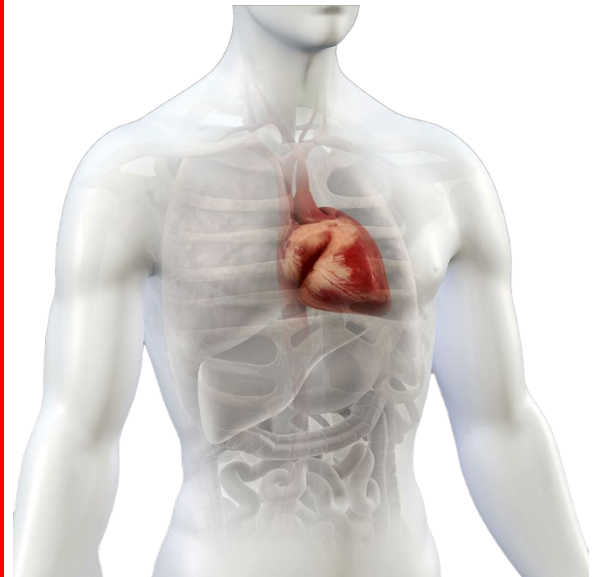

position of the heart



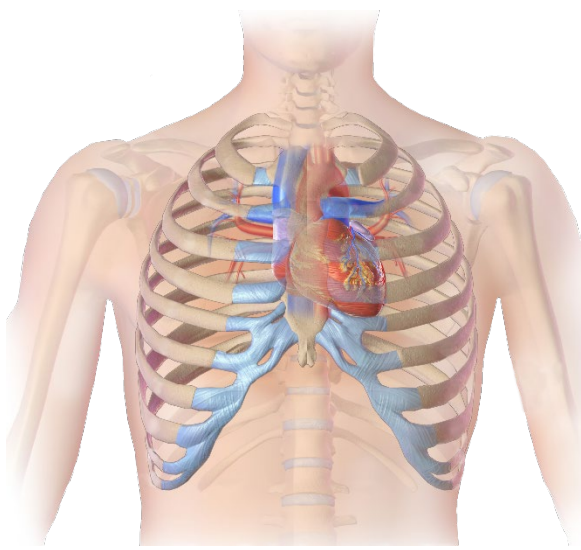

heart in the thorax



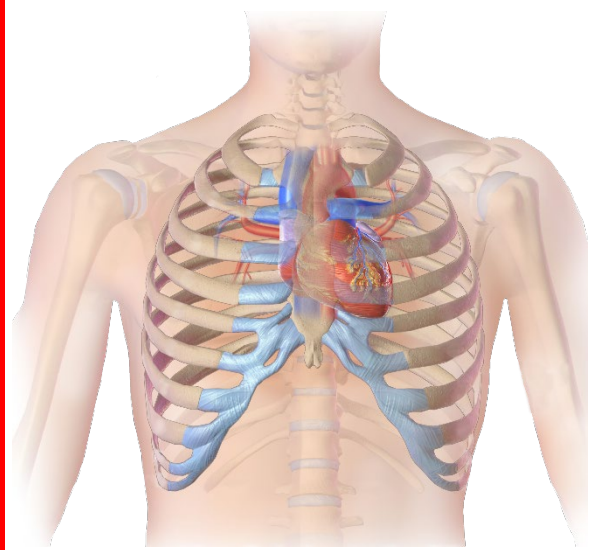

heart in the thorax



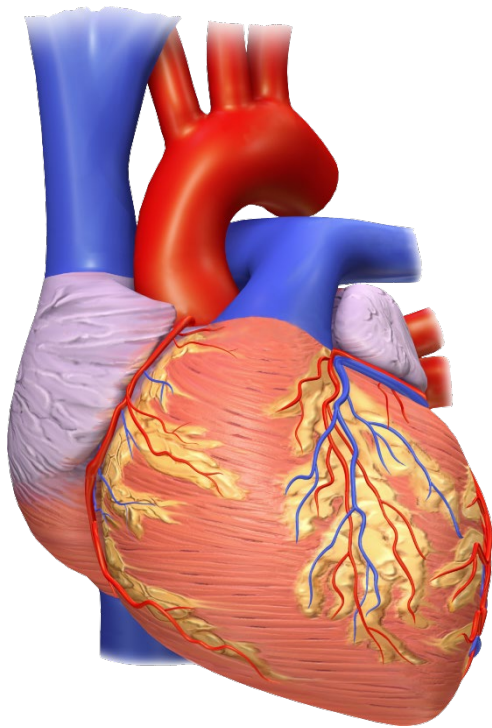

heart from outside



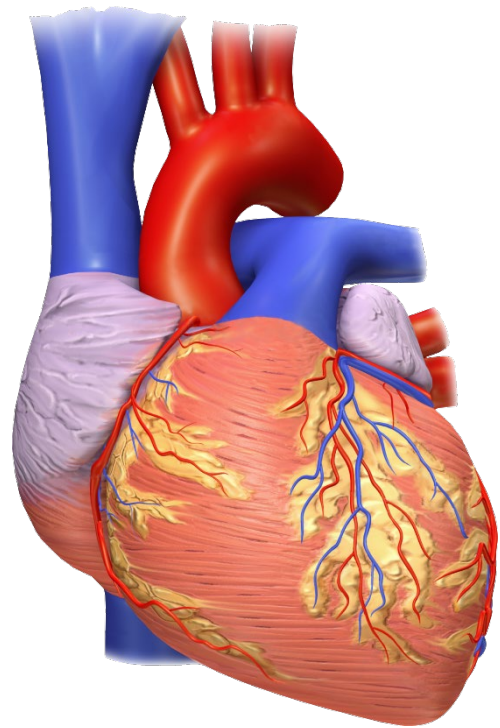

heart from outside



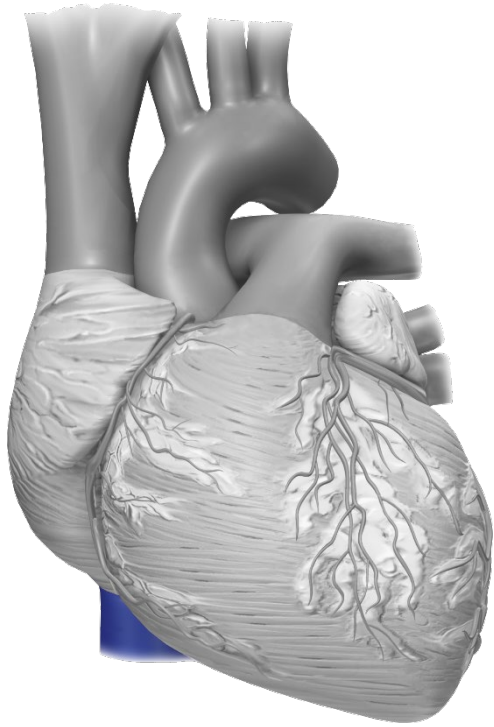

inferior vena cava



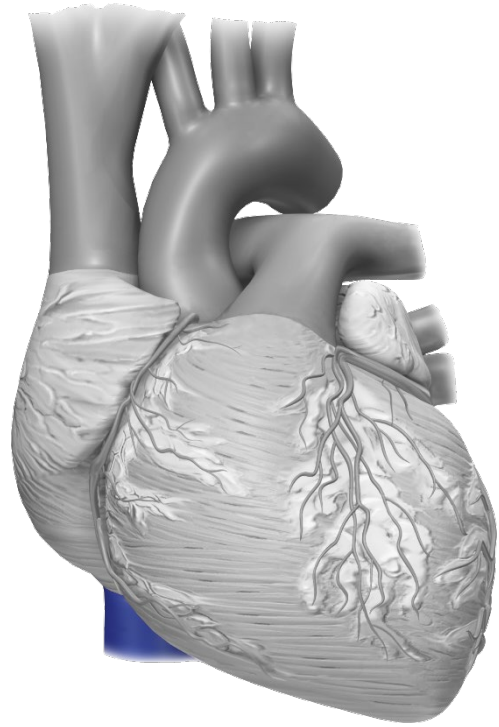

inferior vena cava



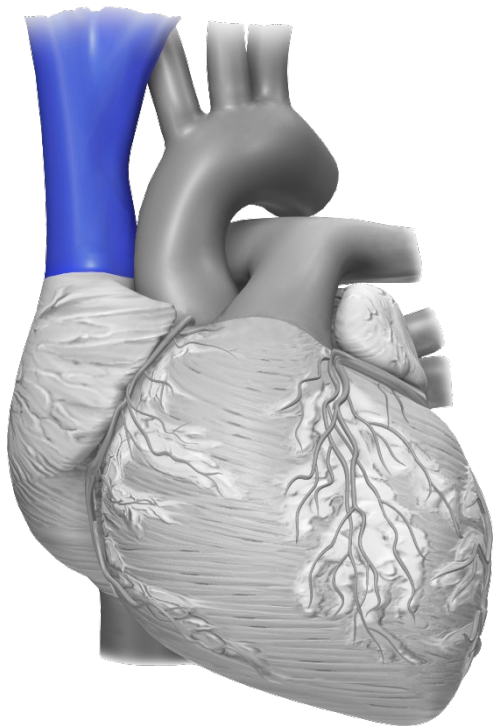

superior vena cava



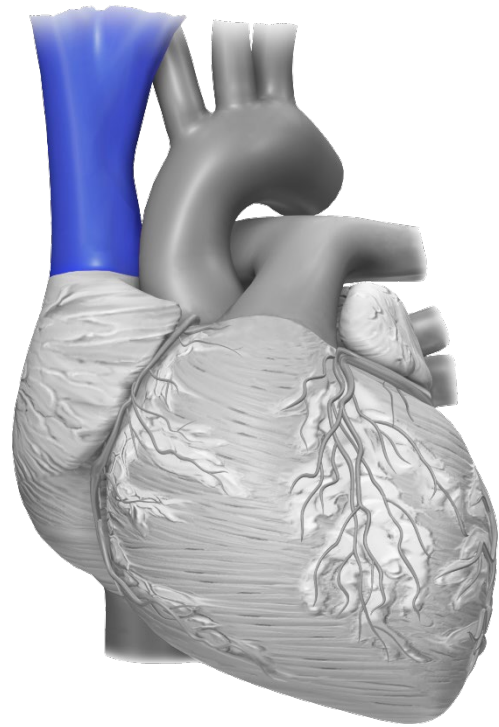

superior vena cava



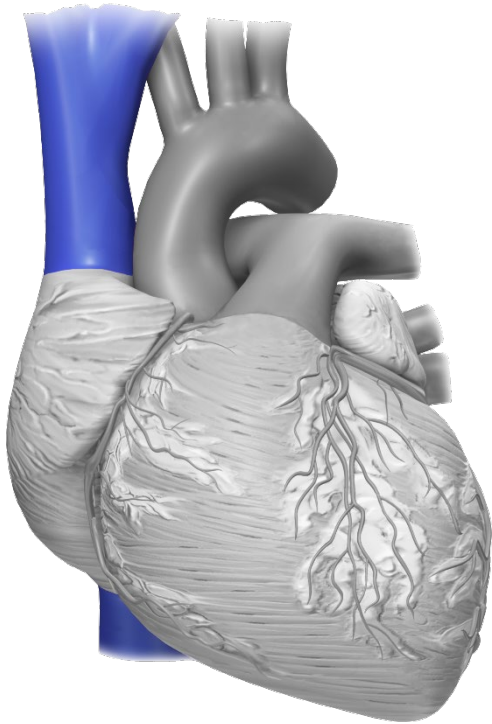

venae cavae



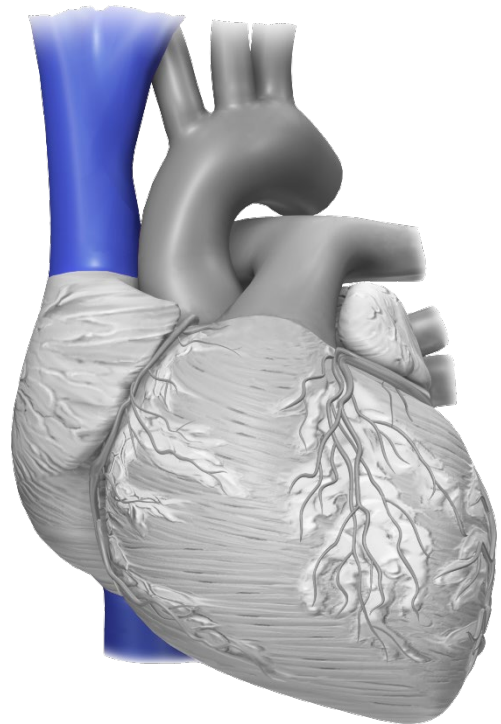

venae cavae



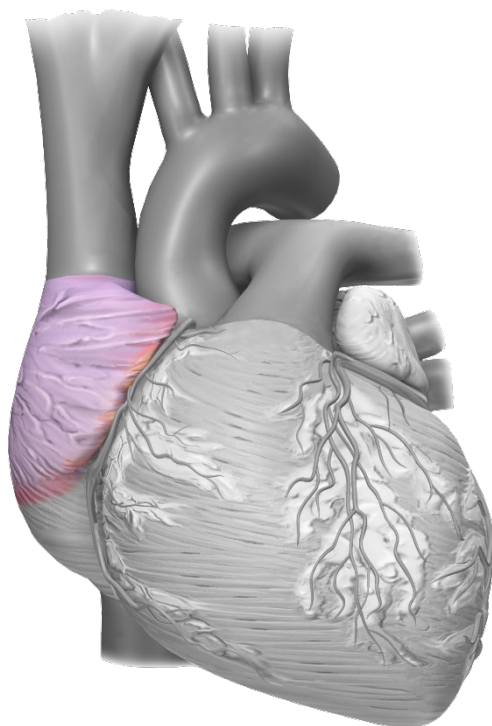

auricle of the right
atrium



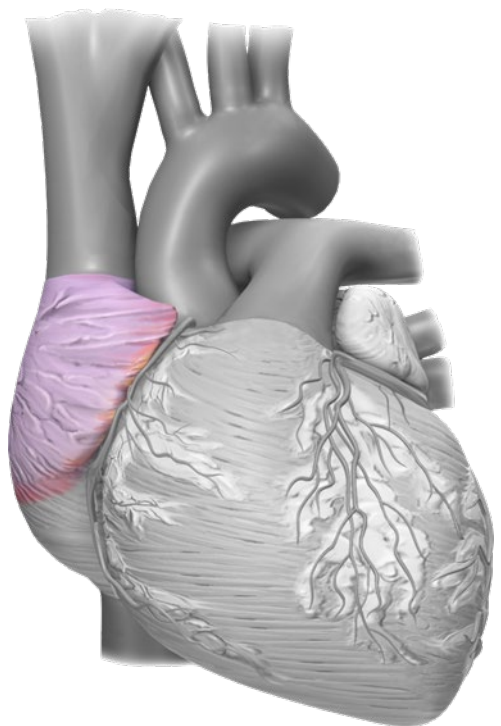

auricle of the right
atrium



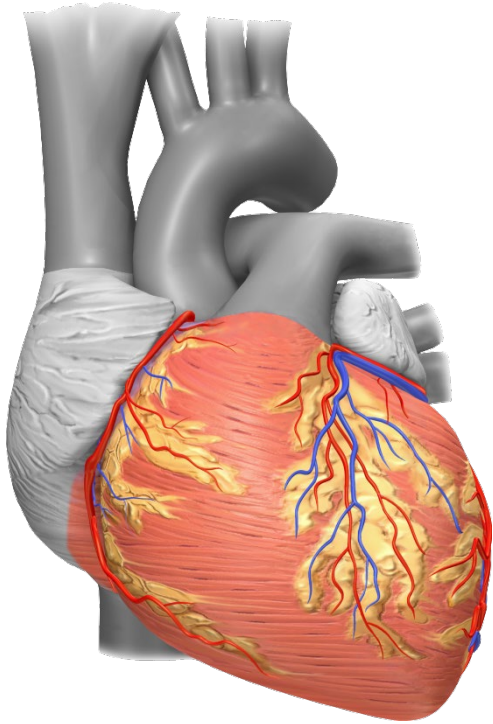

heart chambers



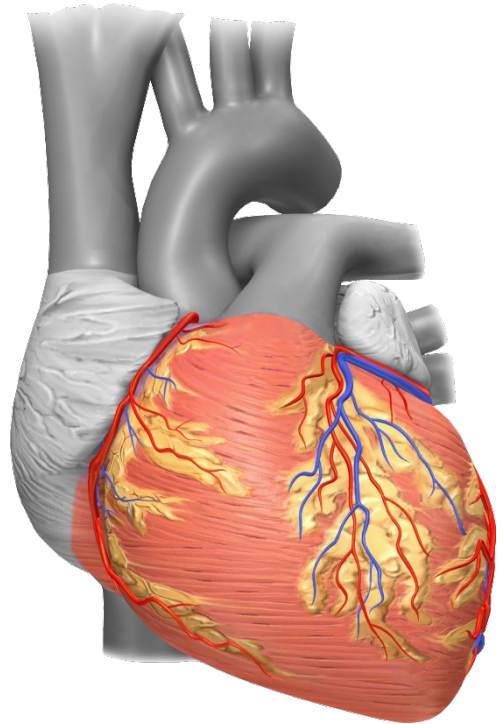

heart chambers



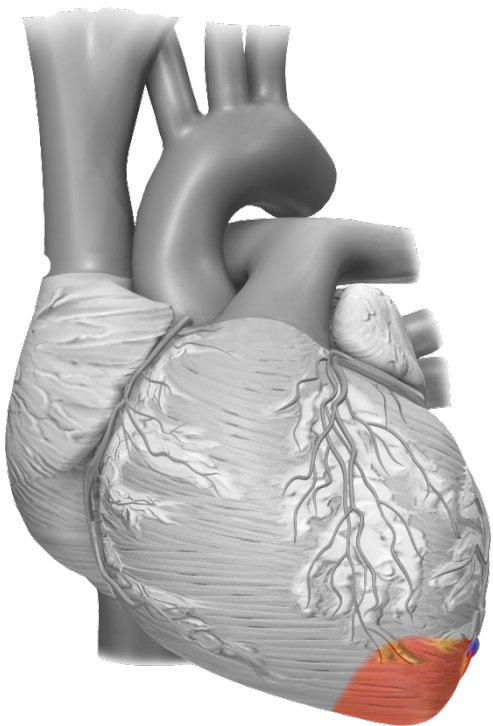

apex of heart



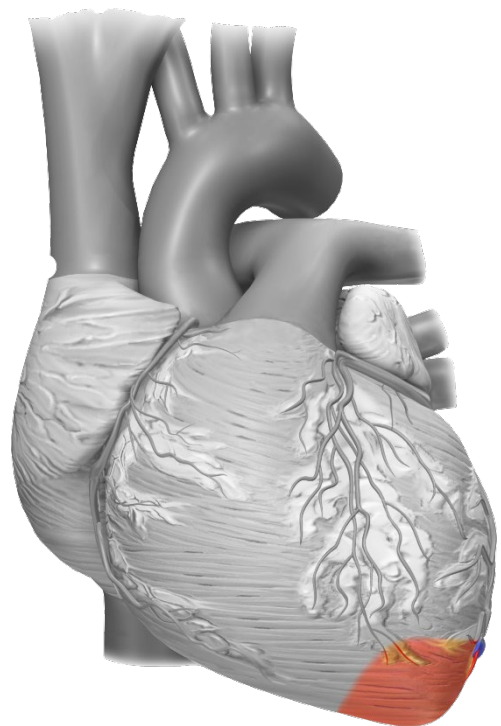

apex of heart



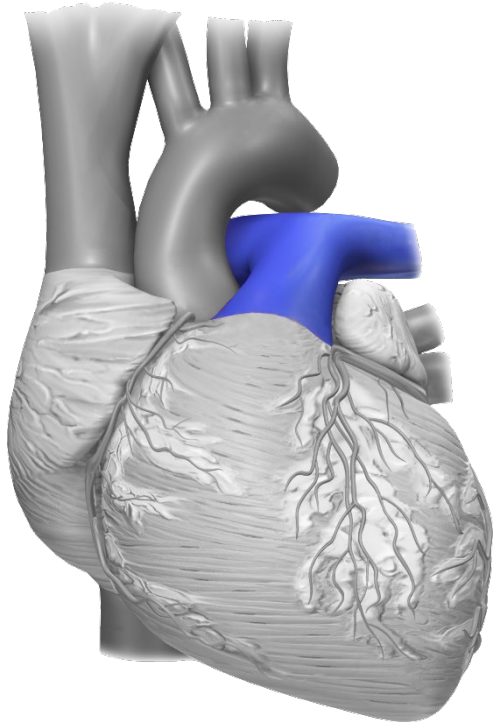

pulmonary artery



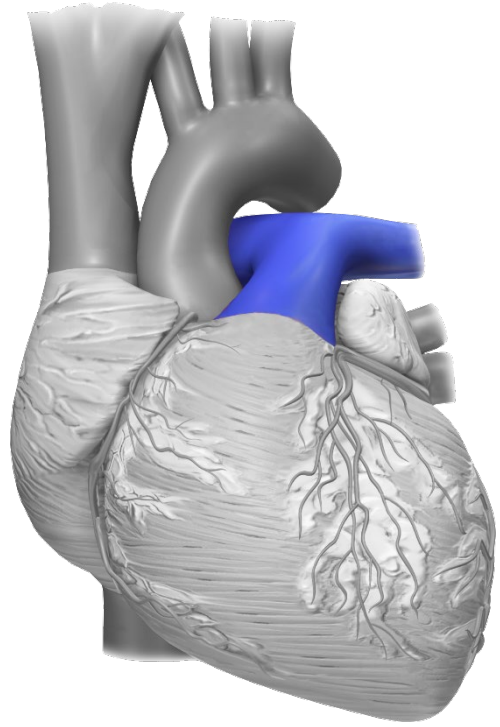

pulmonary artery



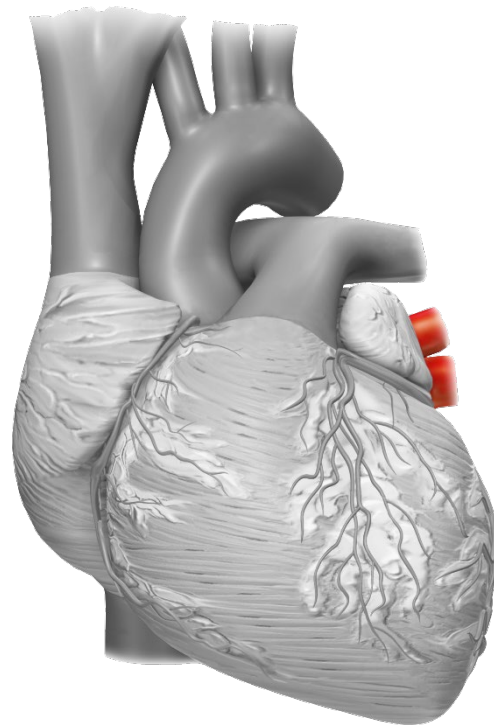

left pulmonary veins



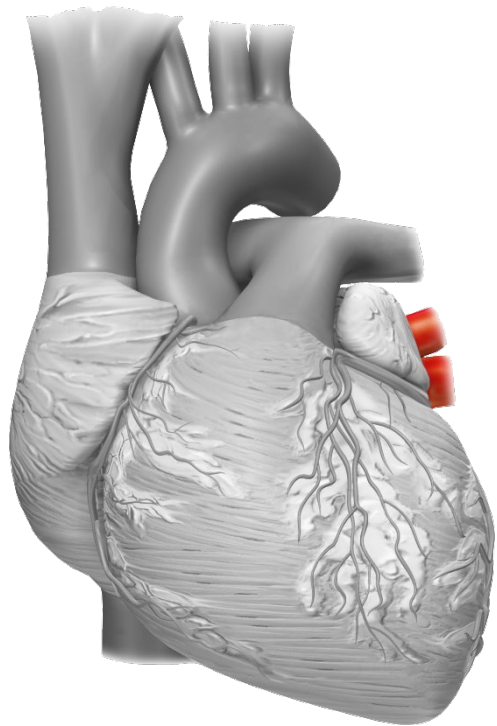

left pulmonary veins



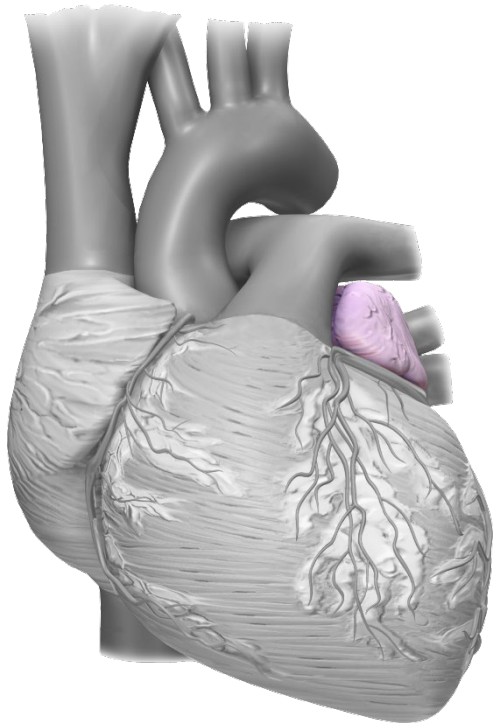

auricle of the left
atrium



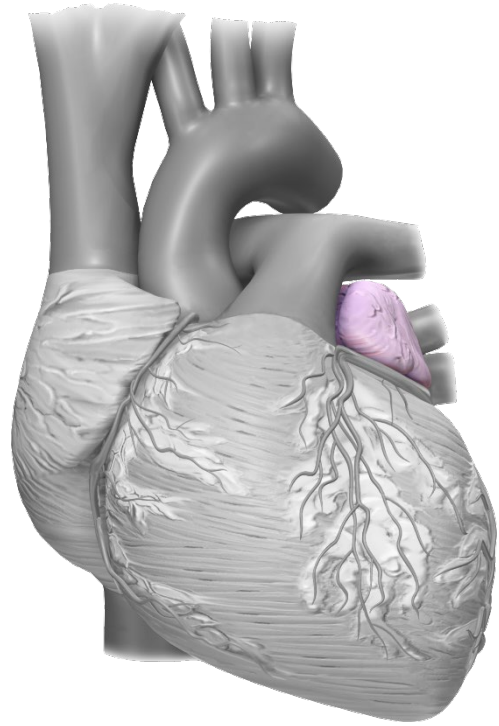

auricle of the left
atrium



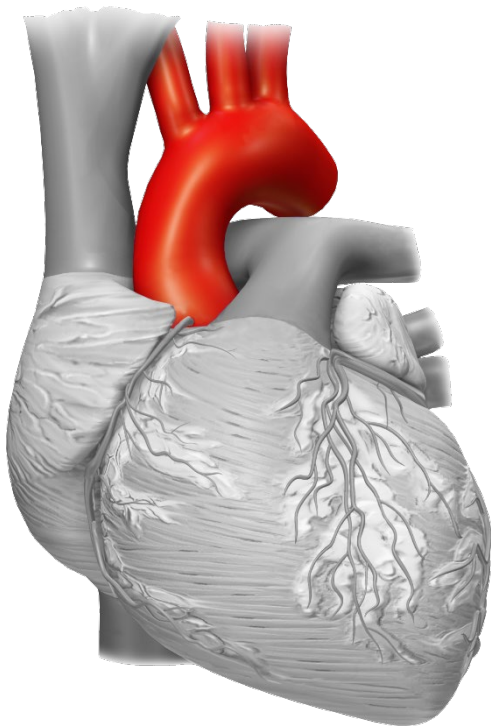

aorta



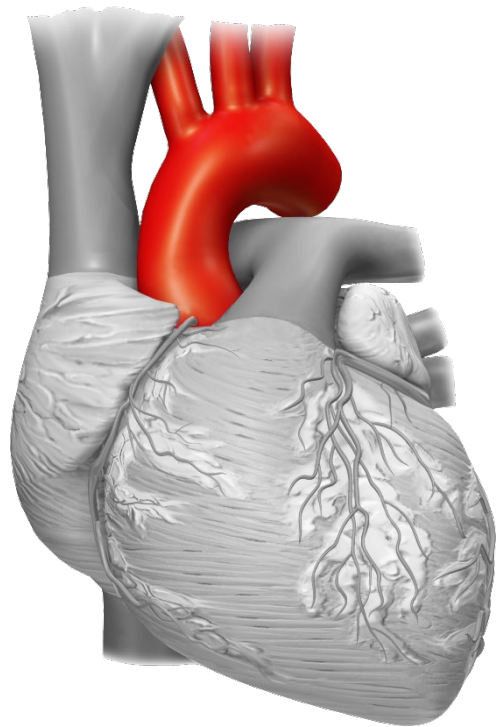

aorta



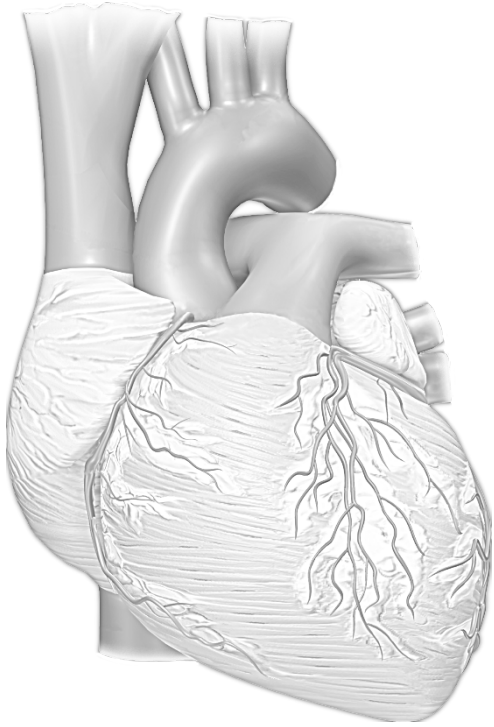

heart black/white



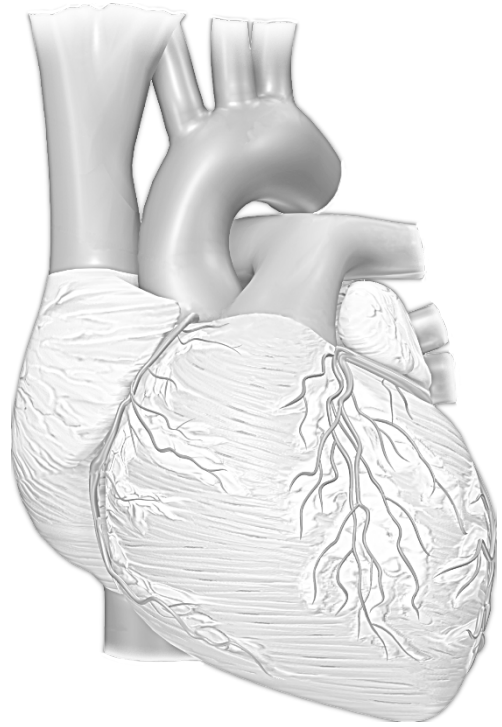

heart black/white



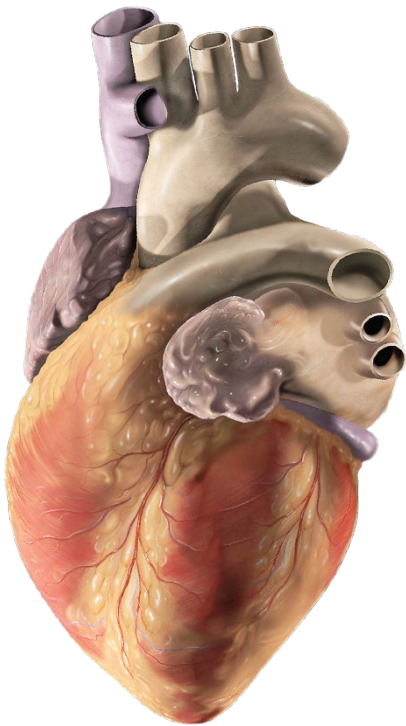

heart



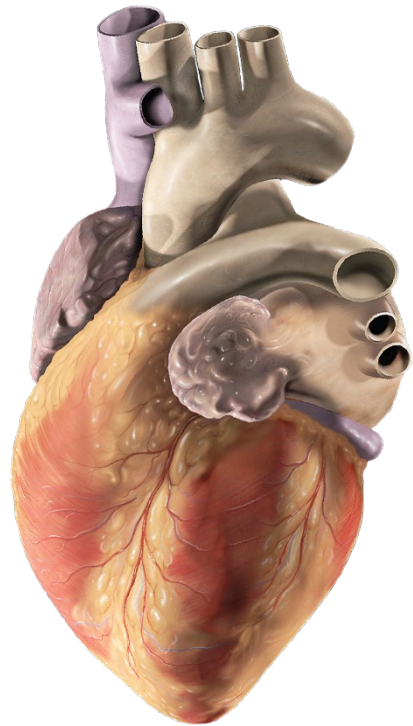

heart

Quellen

BodyParts3D/Anatomography, [Heart body far](#), Bild freigestellt, [CC BY-SA 1.0](#)

[GustavoHCL](#), [Heart's Ubication](#), Bild freigestellt, [CC BY-SA 3.0](#)

[BruceBlaus](#). When using this image in external sources it can be cited as: Blausen.com staff (2014). "[Medical gallery of Blausen Medical 2014](#)". WikiJournal of Medicine 1 (2). [DOI:10.15347/wjm/2014.010](#). [ISSN 2002-4436](#)., [Blausen 0467 HeartLocation](#), Beschriftung entfernt und Bild freigestellt, [CC BY 3.0](#)

[Blausen Medical Communications, Inc.](#), [Dcoetzee.](#), [Front view of a human heart * Vista frontal de un corazón humano](#), Bild freigestellt, [CC BY-SA 3.0](#)

[Blausen Medical Communications, Inc.](#), [Dcoetzee.](#), [Front view of a human heart * Vista frontal de un corazón humano](#), Bild freigestellt, schwarz/weiß eingefärbt, einzelne anatomische Teile farbig darauf gelegt, [CC BY-SA 3.0](#)

OpenStax Anatomy and Physiology OpenStax, [2000 Human Heart Photo](#), Bild freigestellt und gedreht, [CC BY 4.0](#)