skeleton



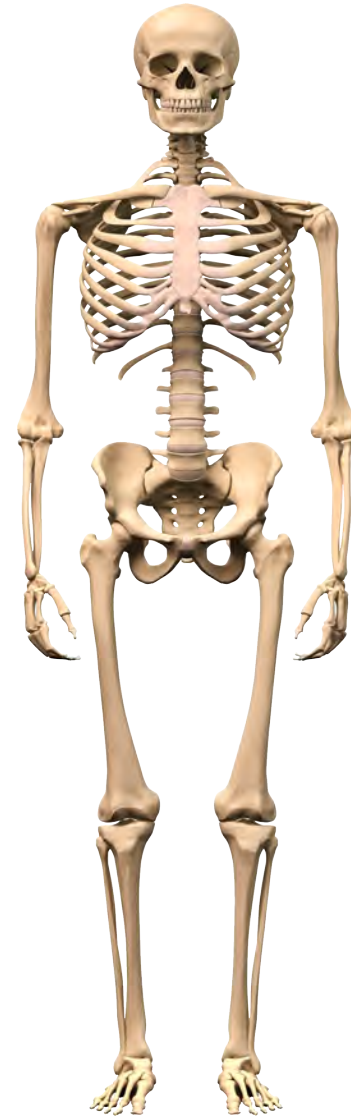

skeleton



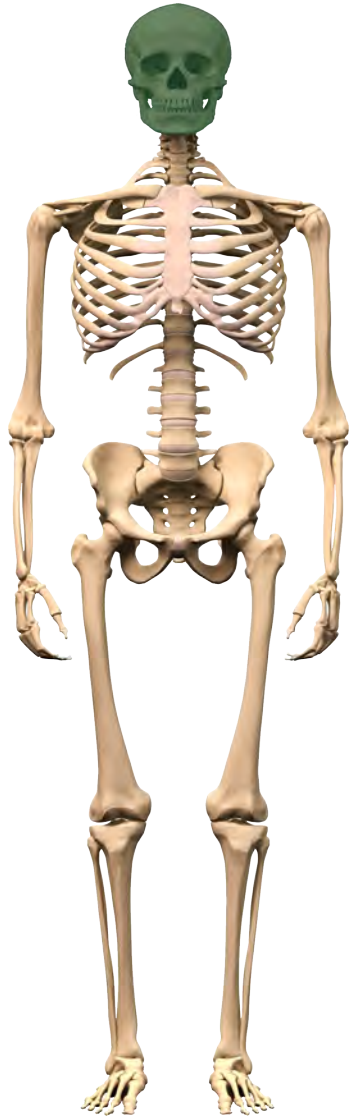

skull



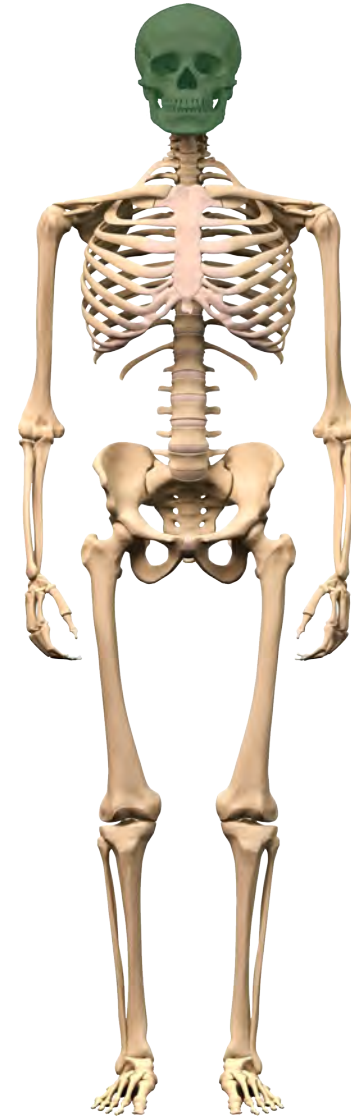

skull



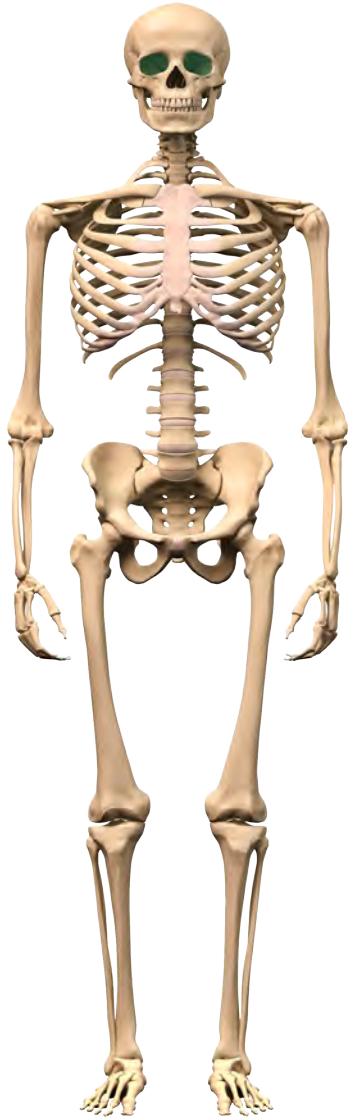

eye sockets



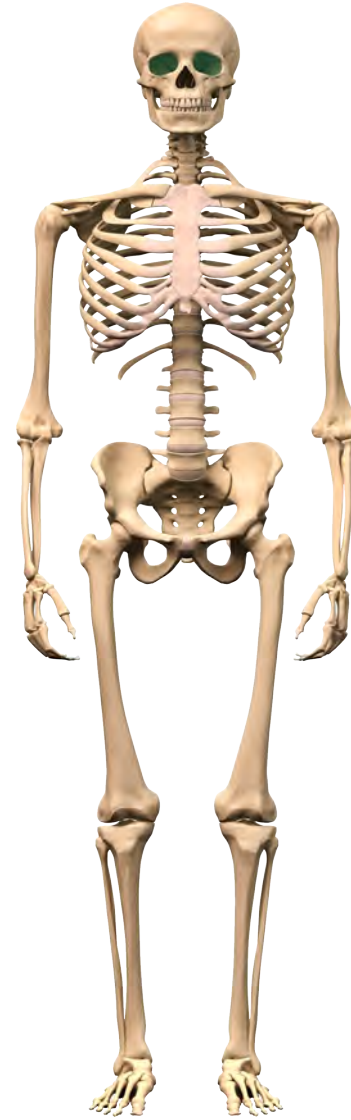

eye sockets



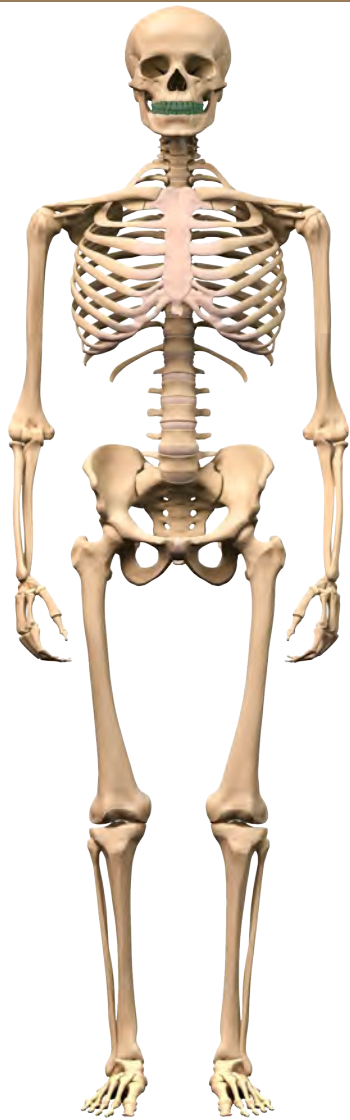

teeth



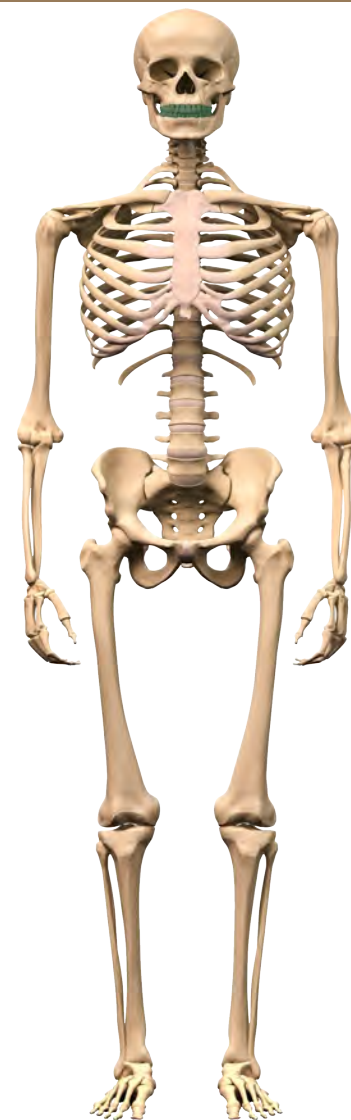

teeth



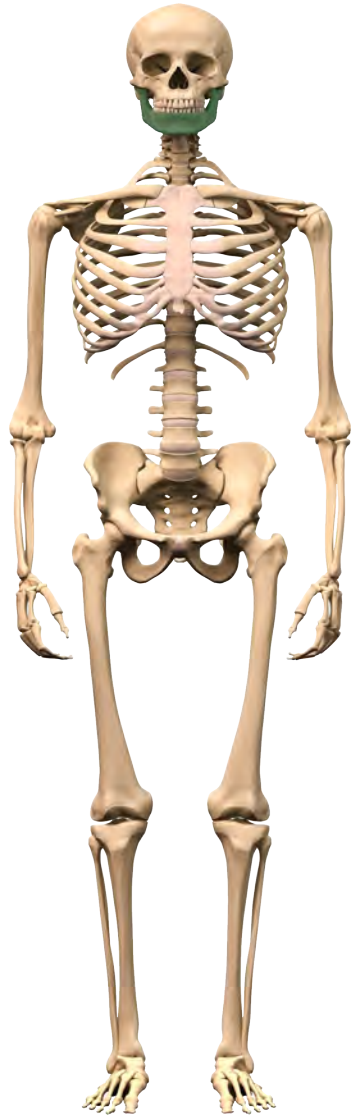

mandible



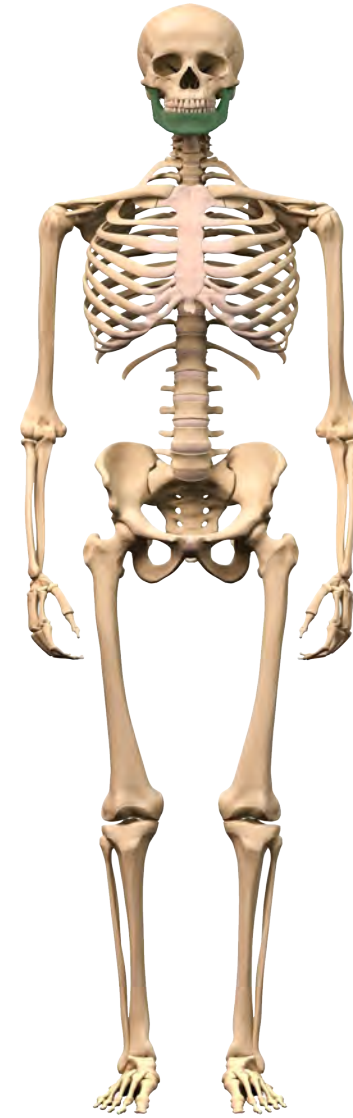

mandible



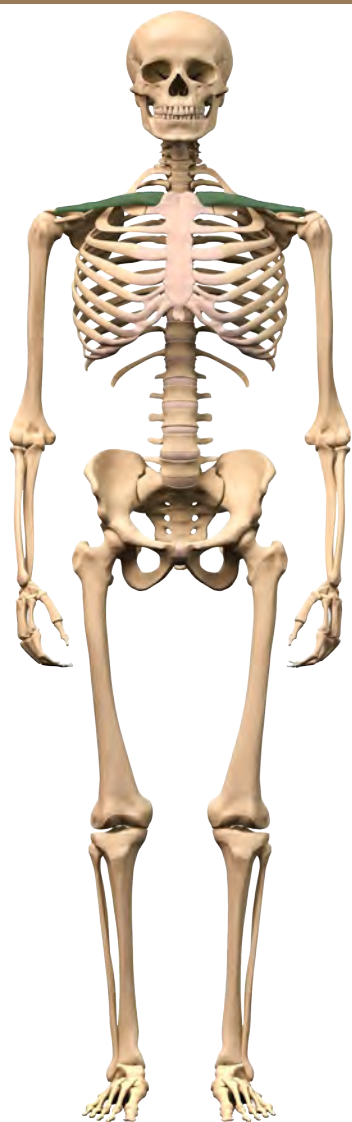

clavicle



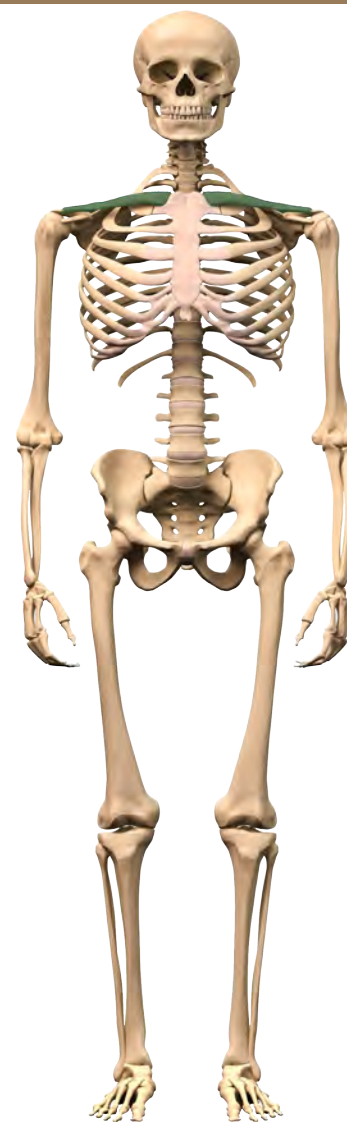

clavicle



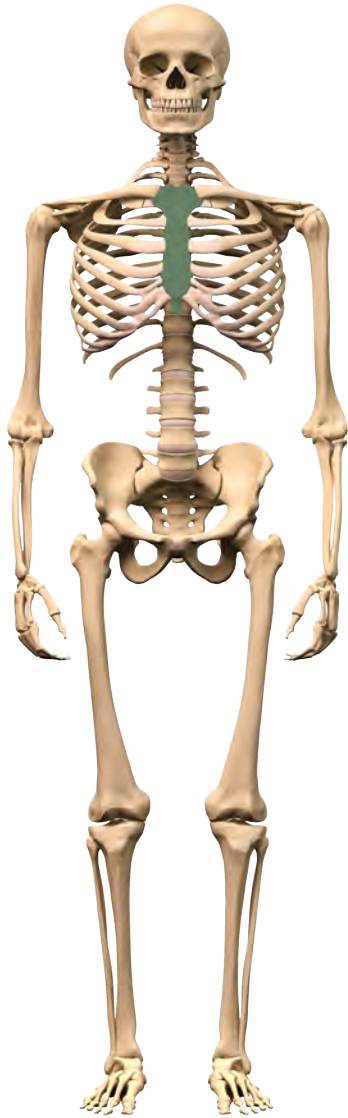

sternum



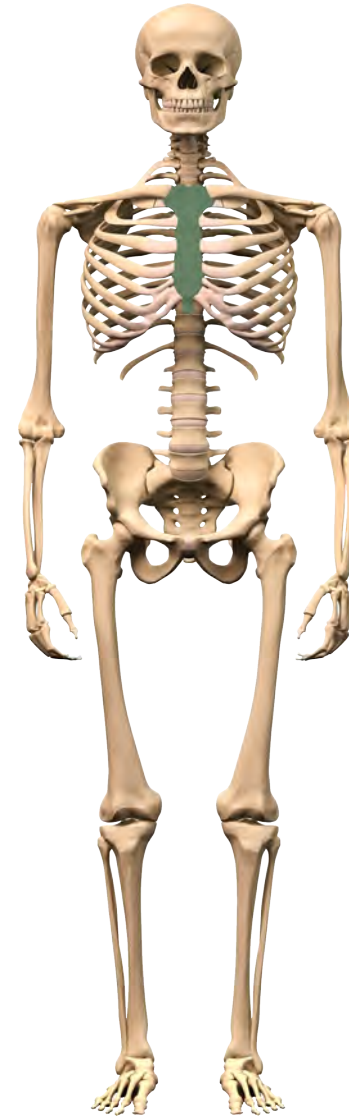

sternum

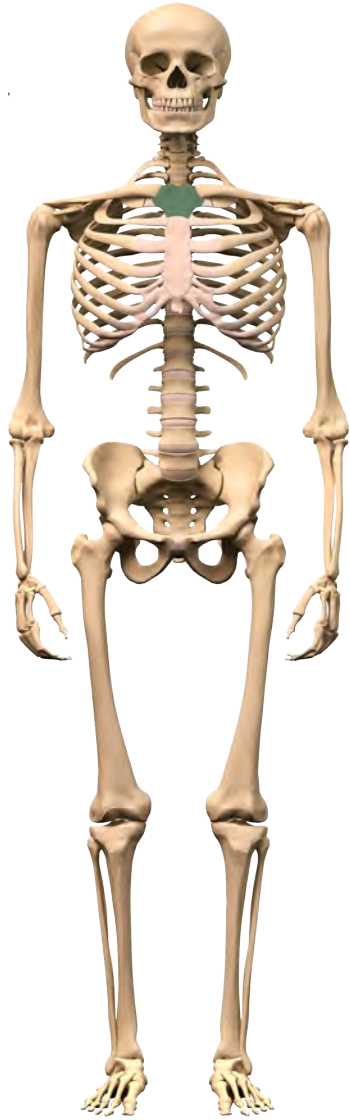

manubrium sterni



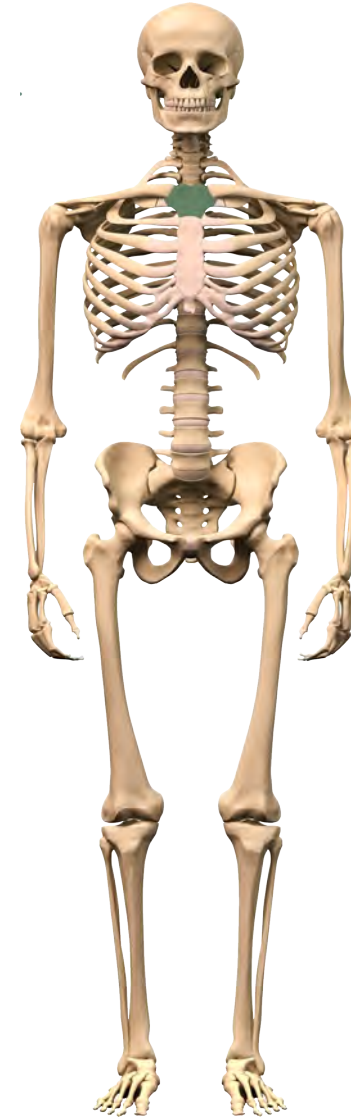

manubrium sterni

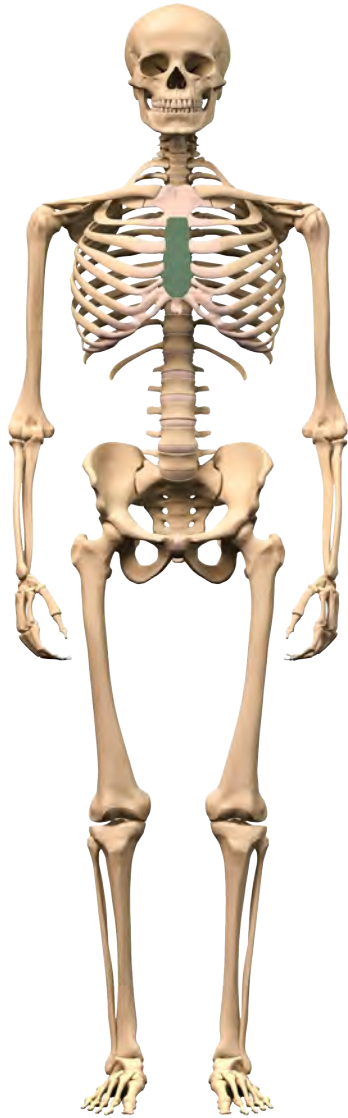

corpus sterni



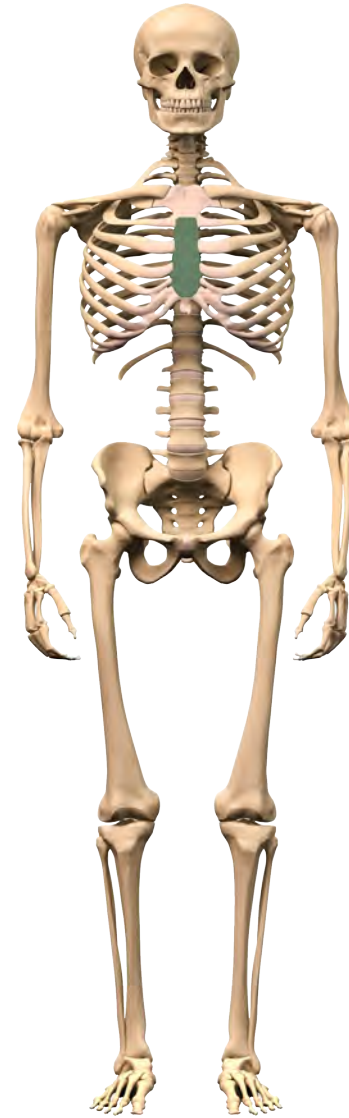

corpus sterni



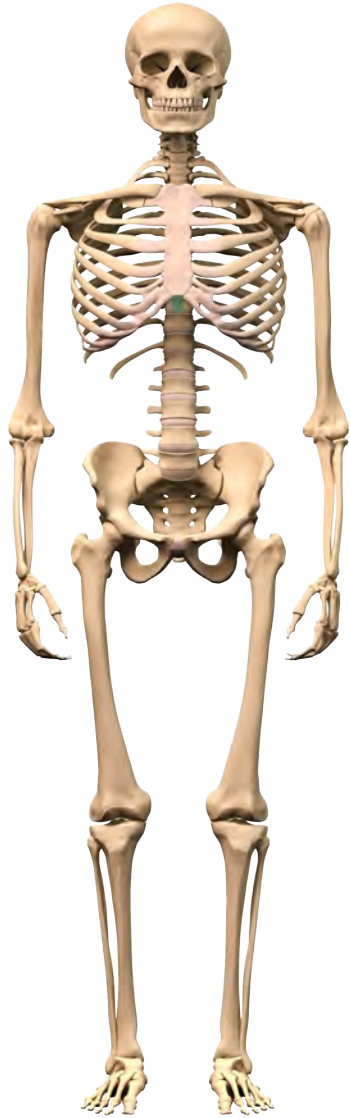

xiphoid process



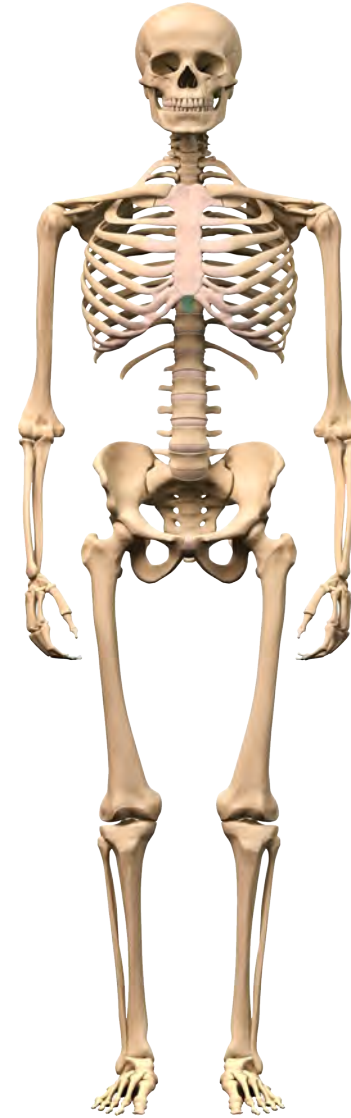

xiphoid process



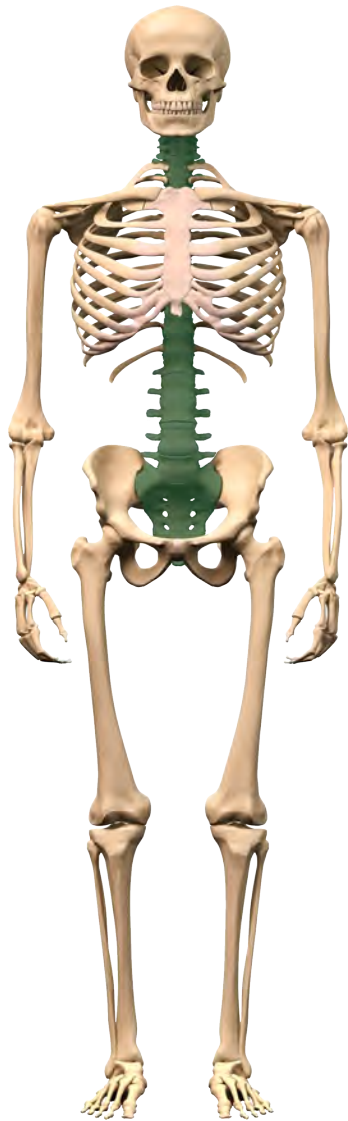

spine



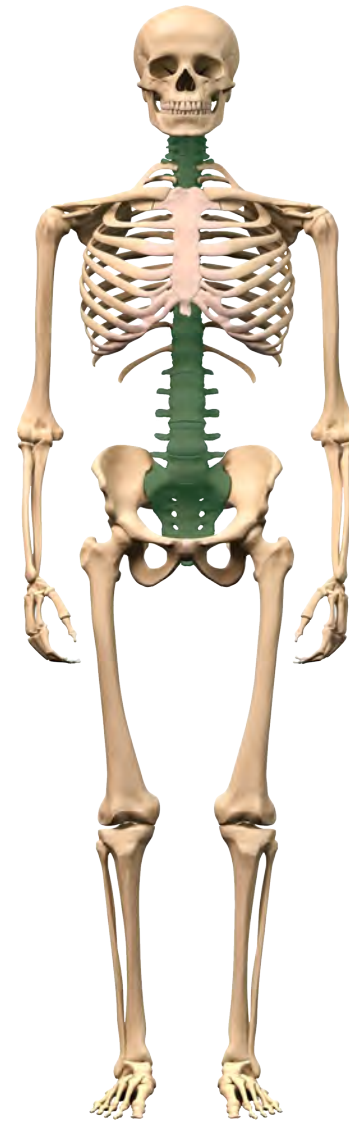

spine



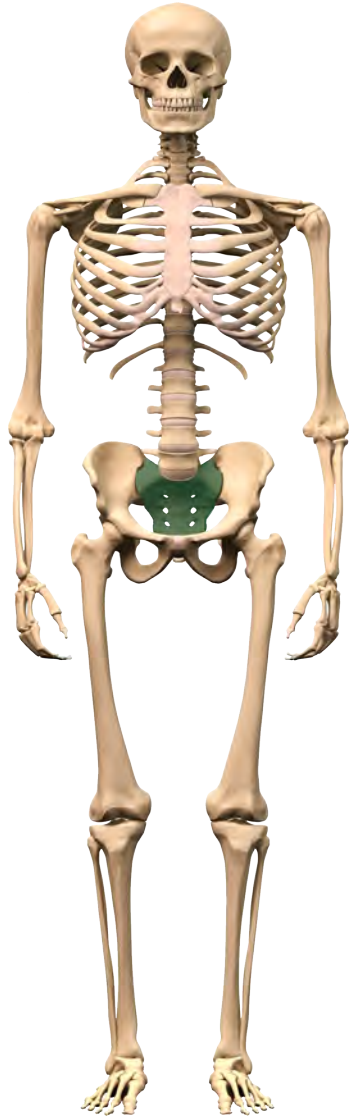

sacrum



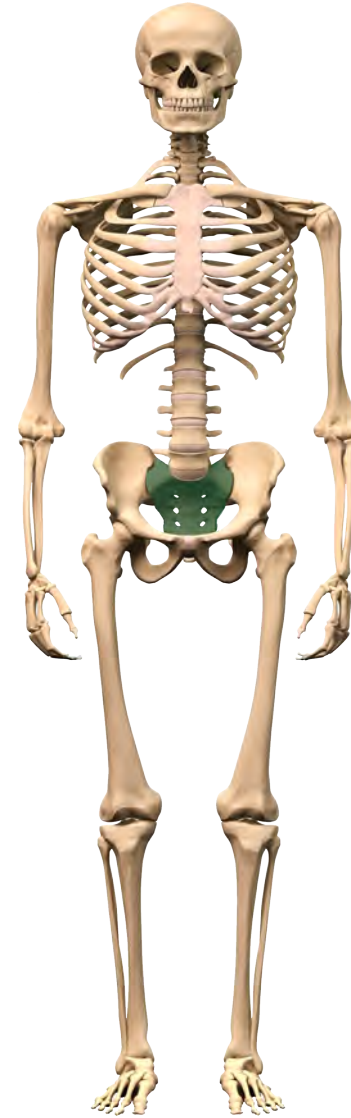

sacrum



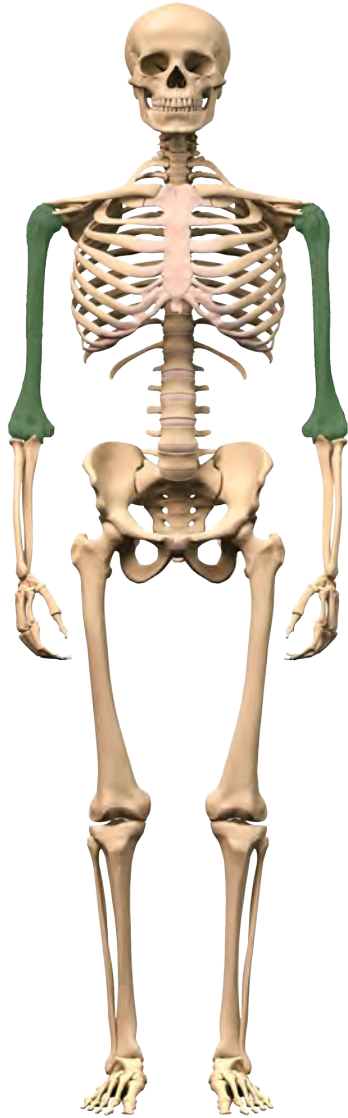

humerus



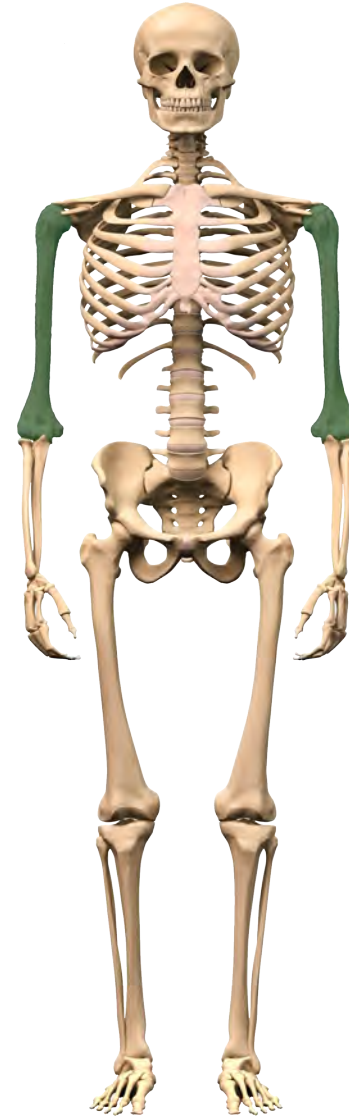

humerus



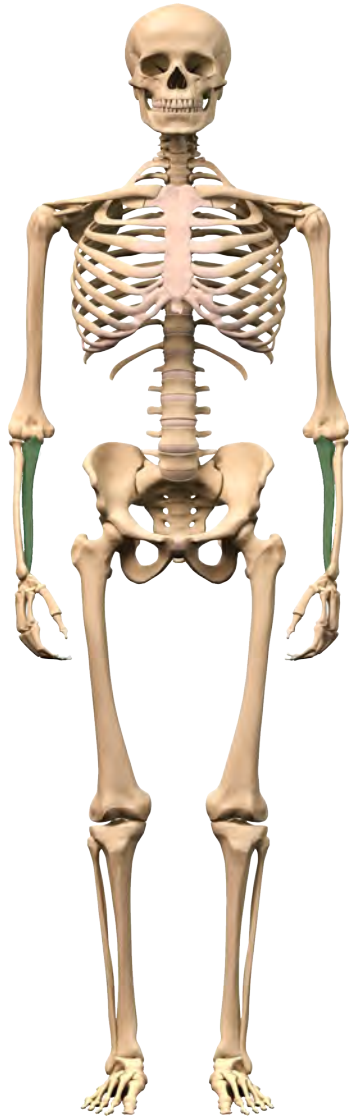

ulna



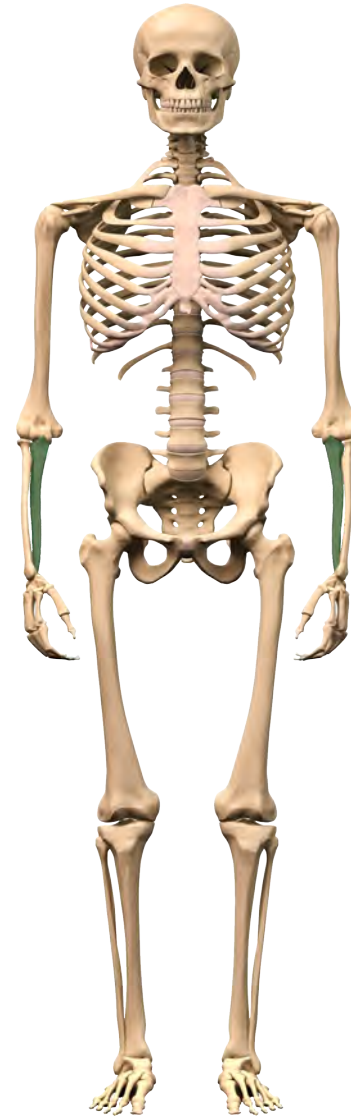

ulna



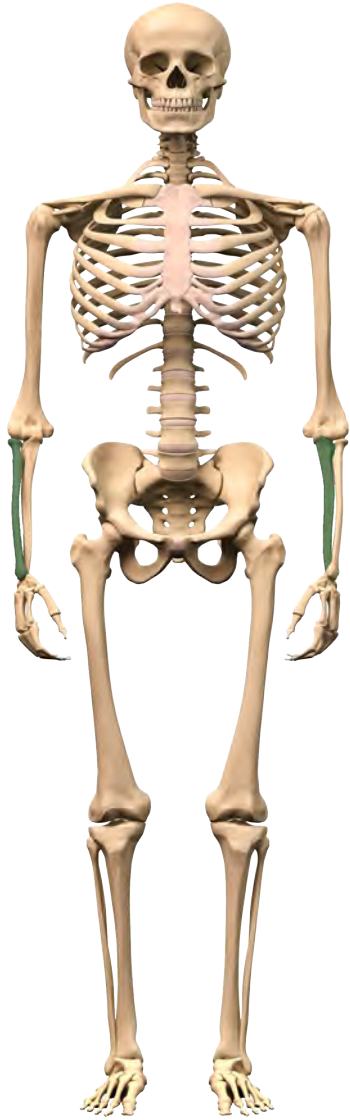

radius



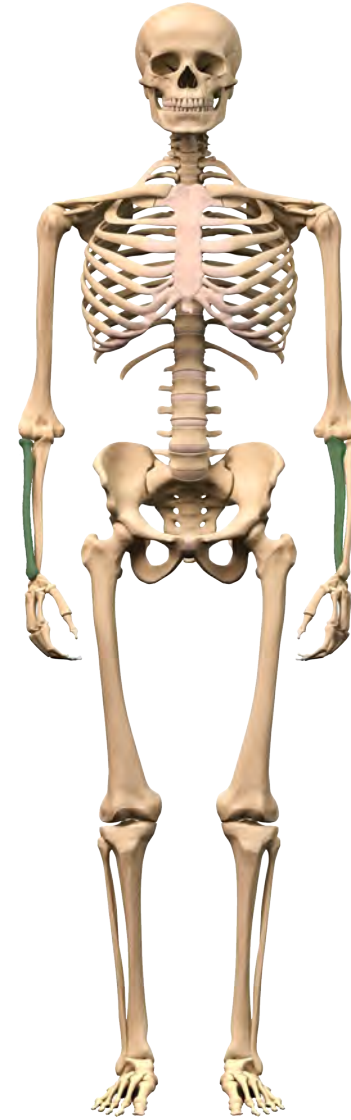

radius

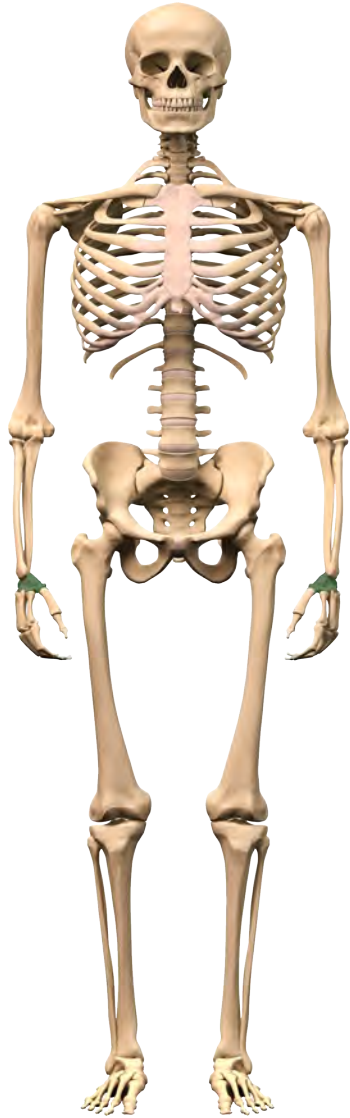

carpal bone

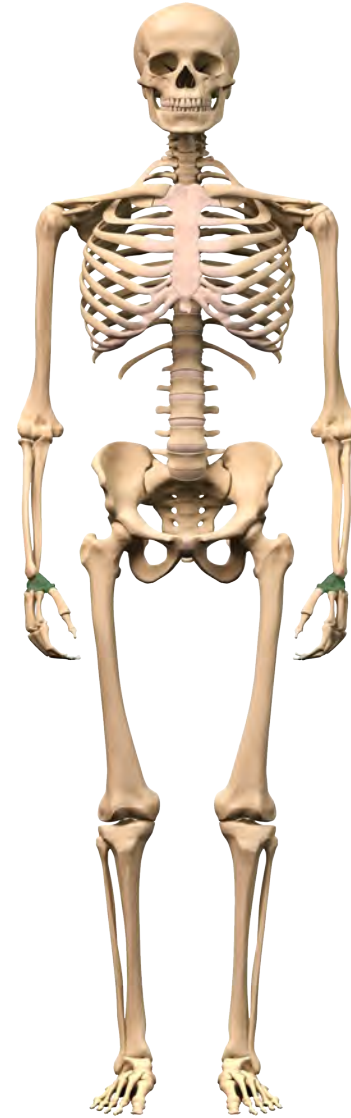

carpal bone

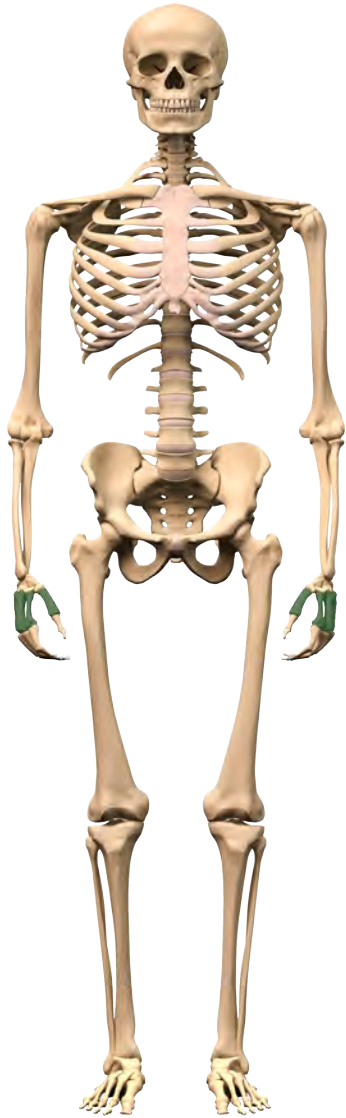

metacarpals



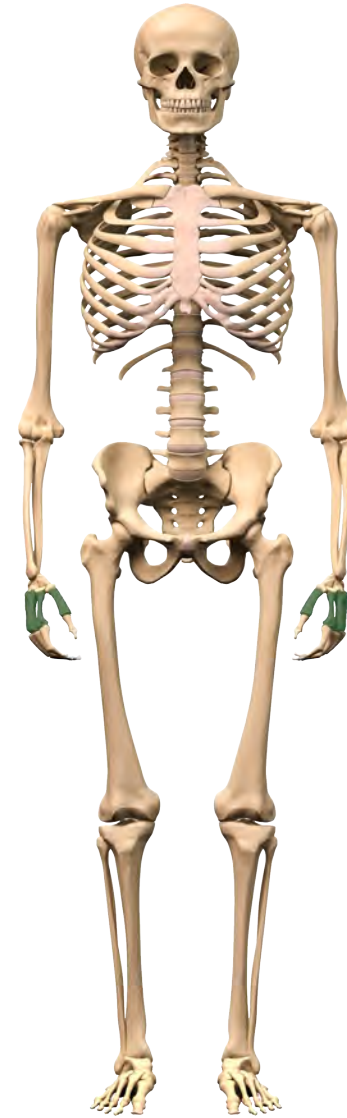

metacarpals



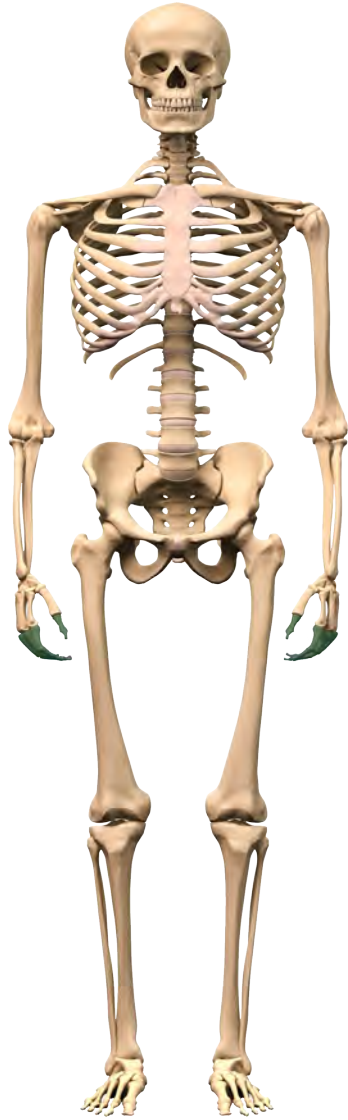

phalanges of the hand



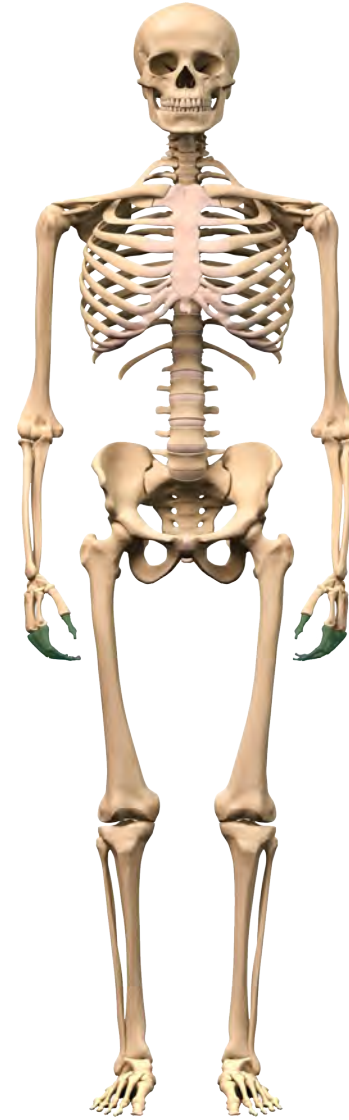

phalanges of the hand



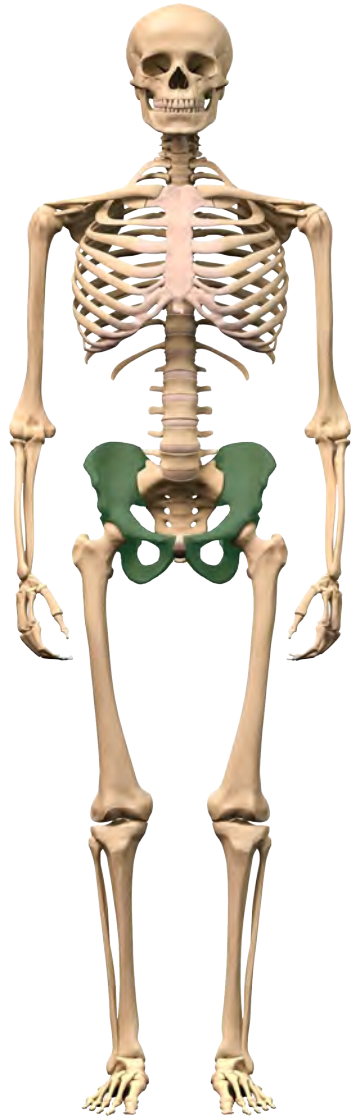

pelvis



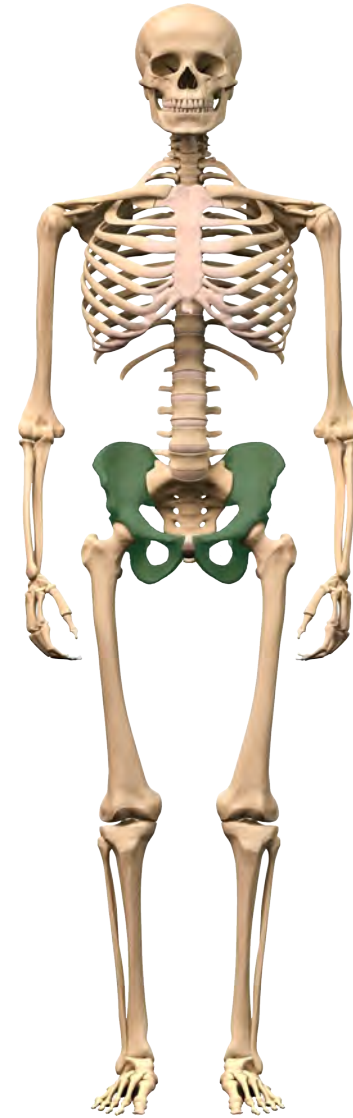

pelvis



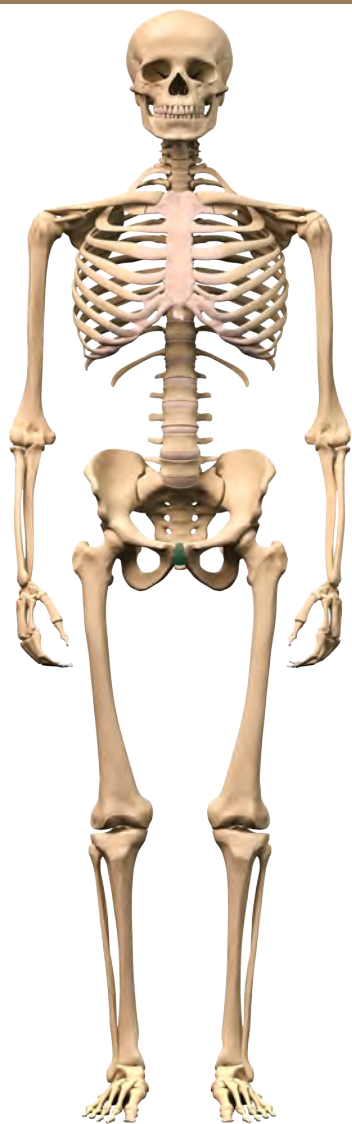

pubic symphysis



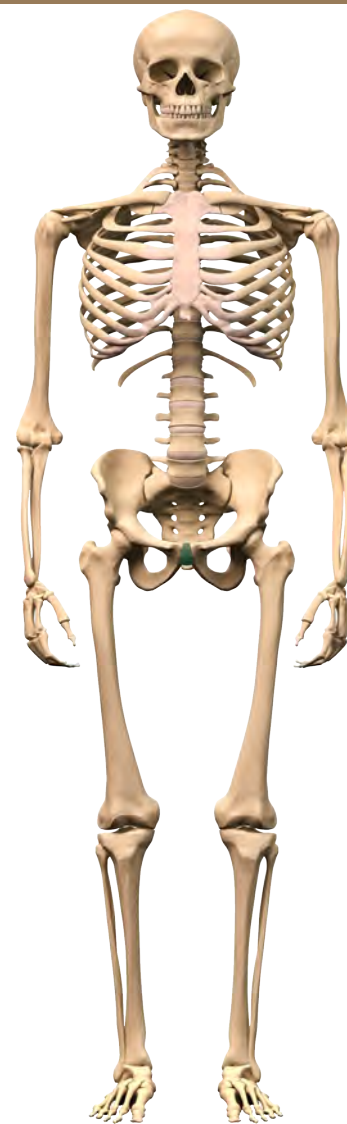

pubic symphysis



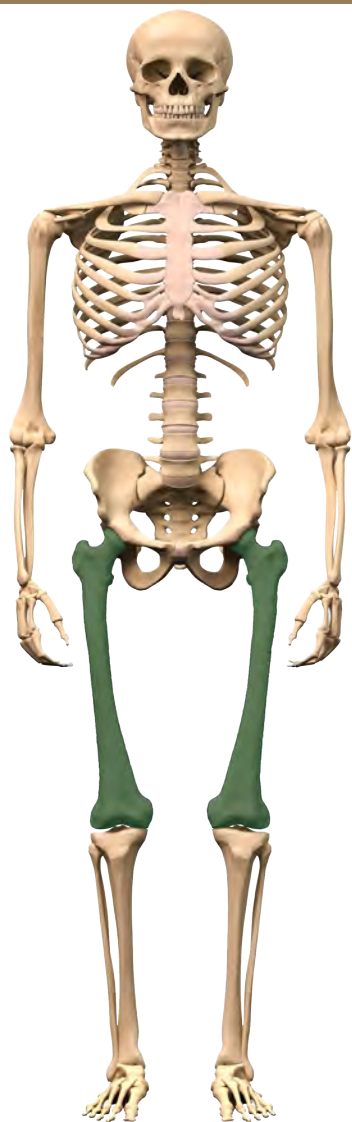

femur



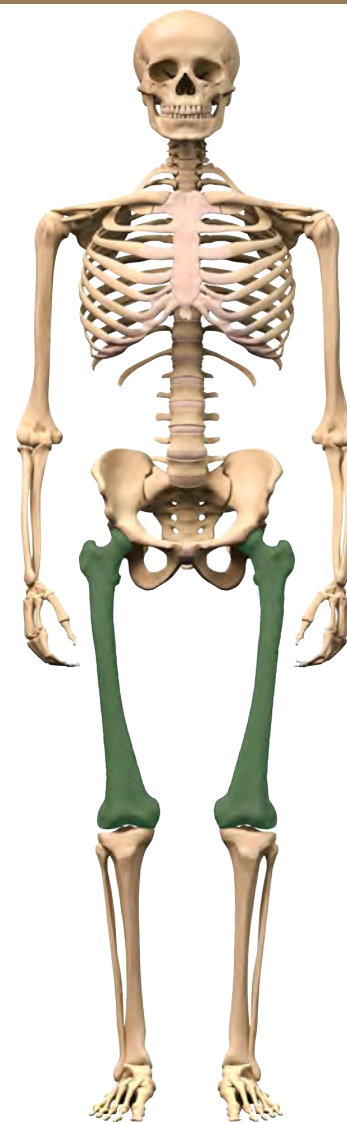

femur



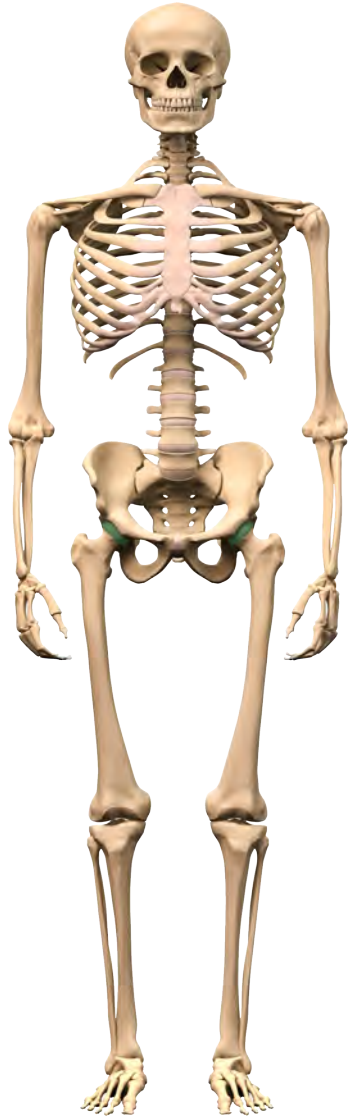

femoral head



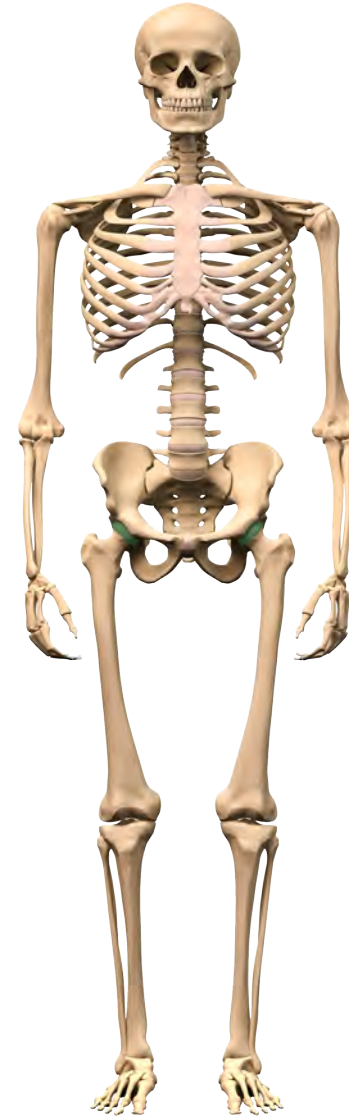

femoral head



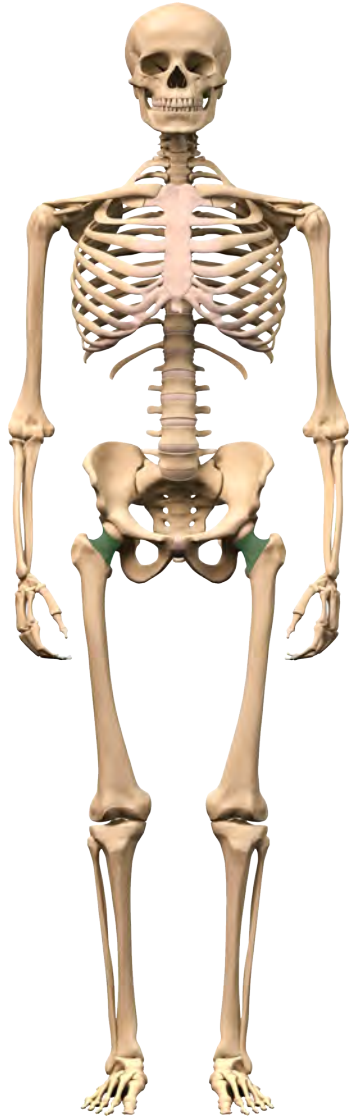

femoral neck



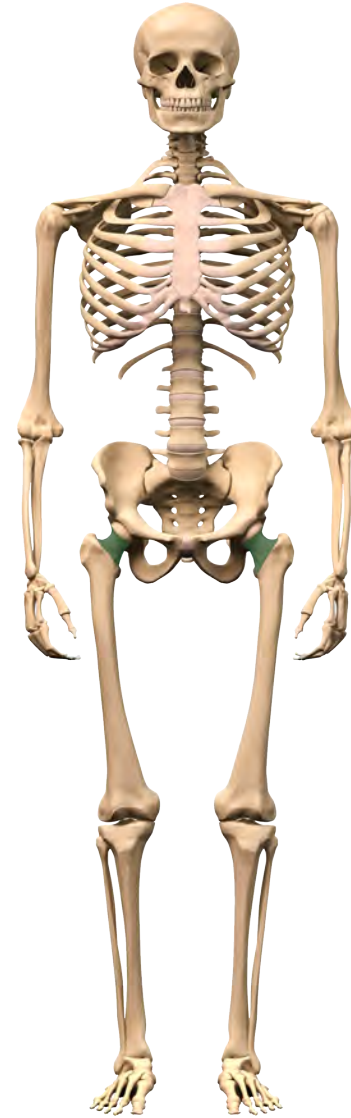

femoral neck

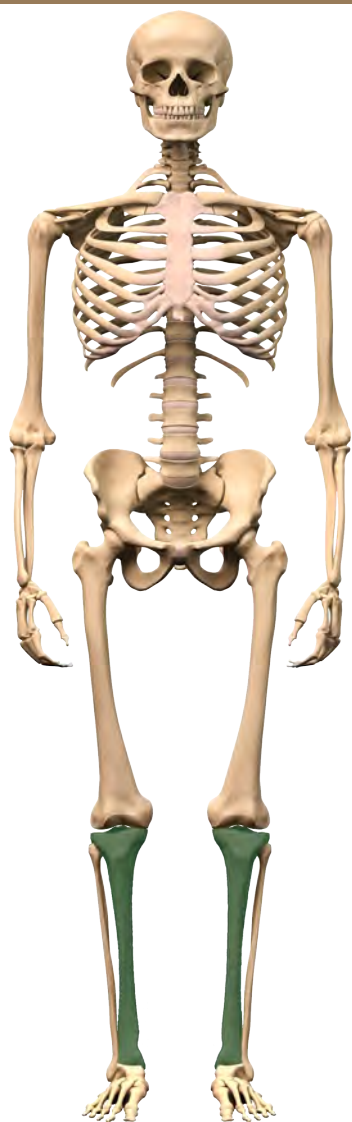

tibia



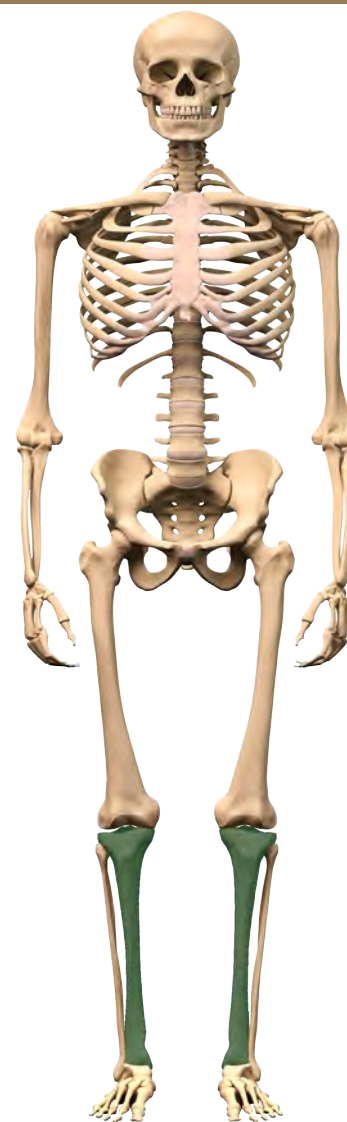

tibia

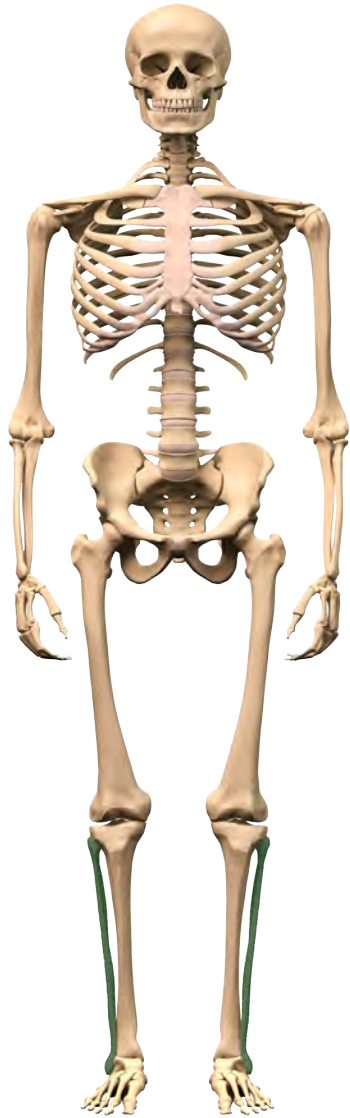

fibula



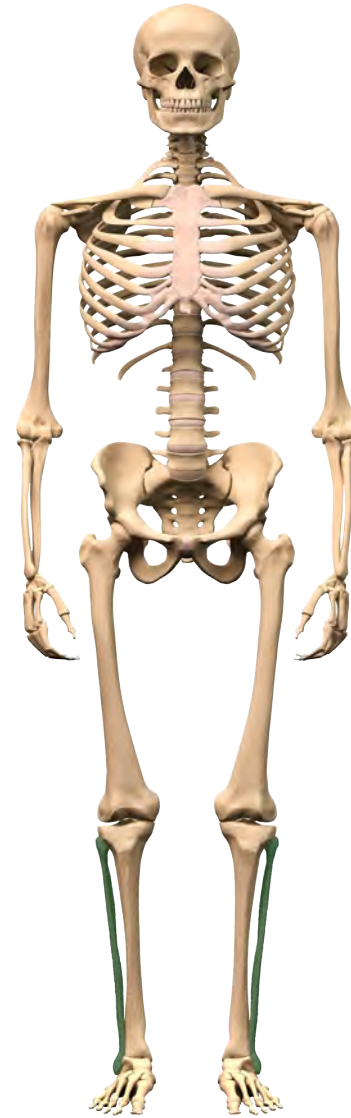

fibula



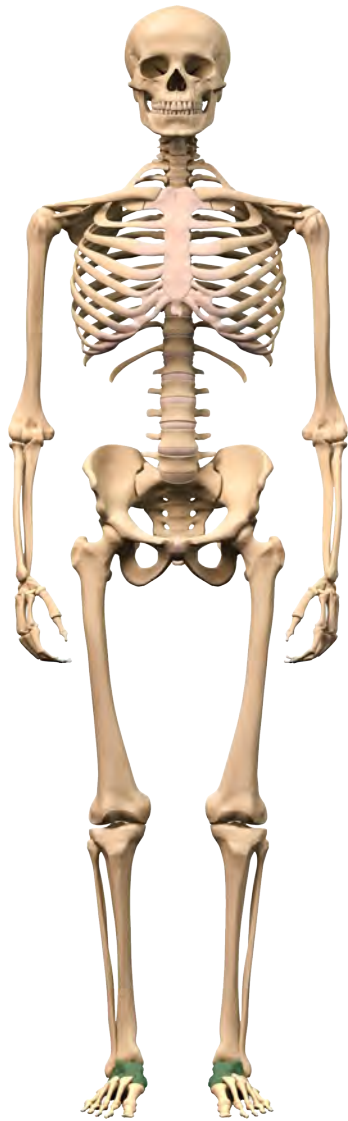

tarsus



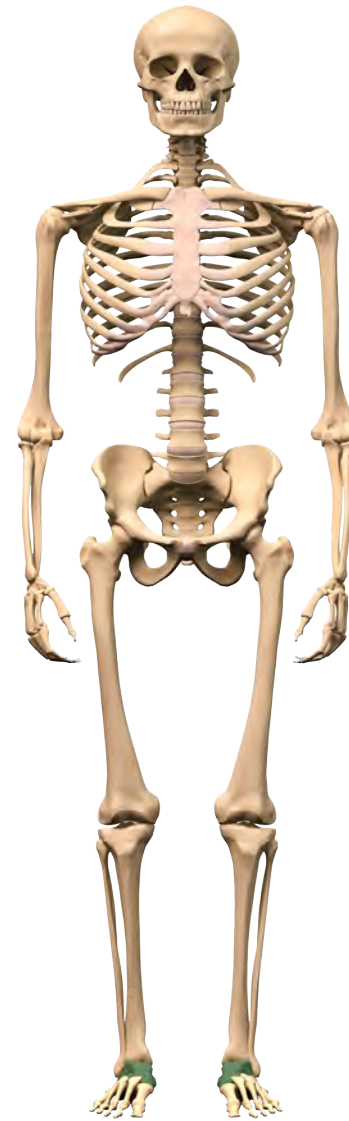

tarsus



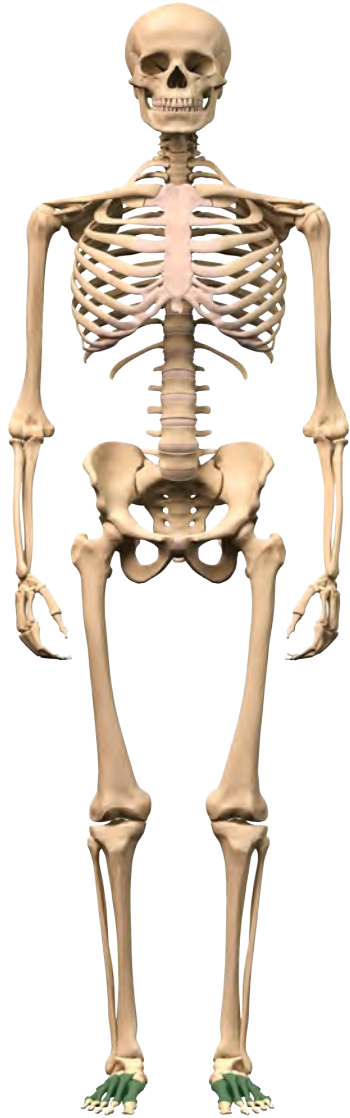

metatarsal bones



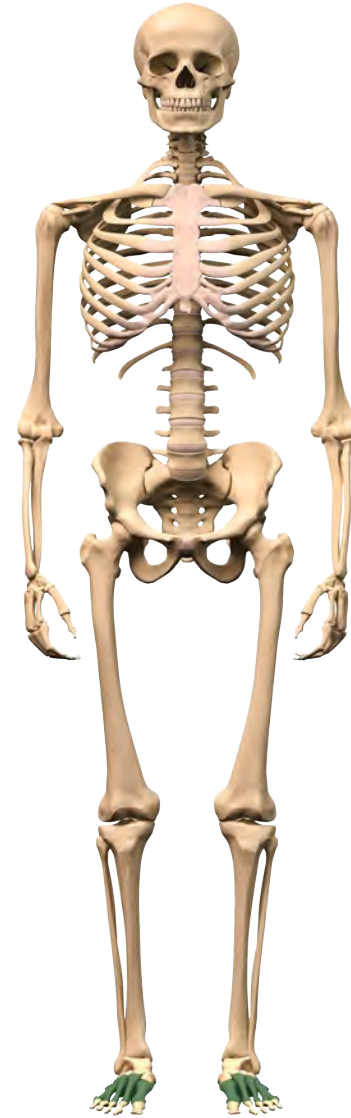

metatarsal bones



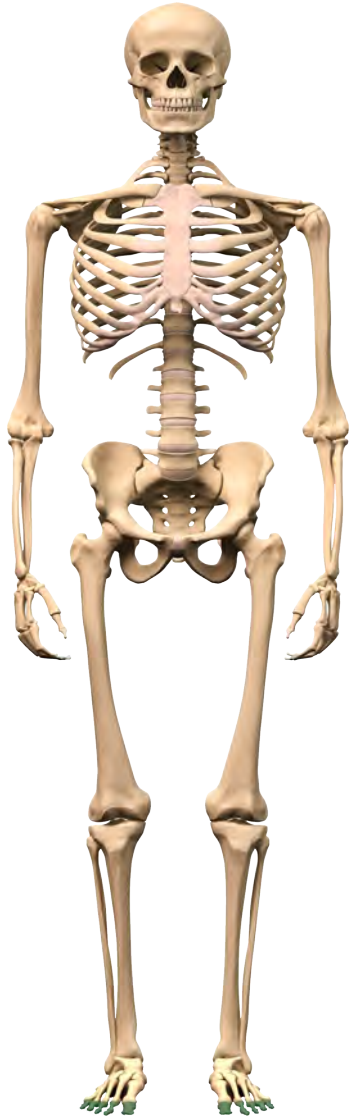

phalanges of foot



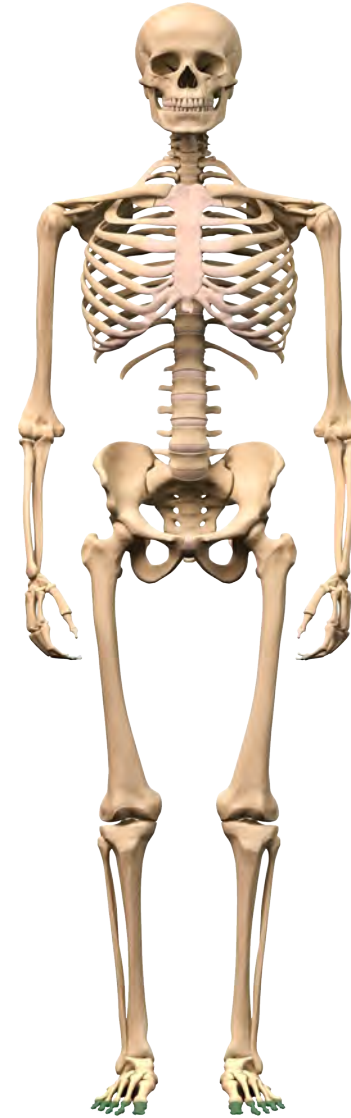

phalanges of foot