skeleton



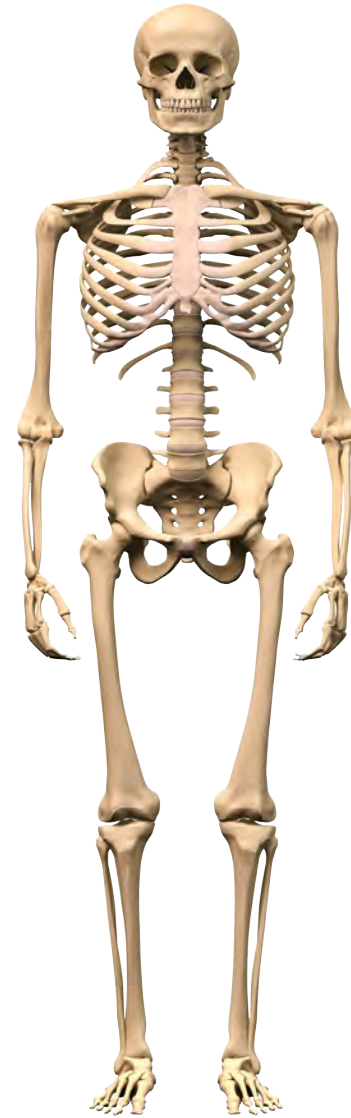

skeleton



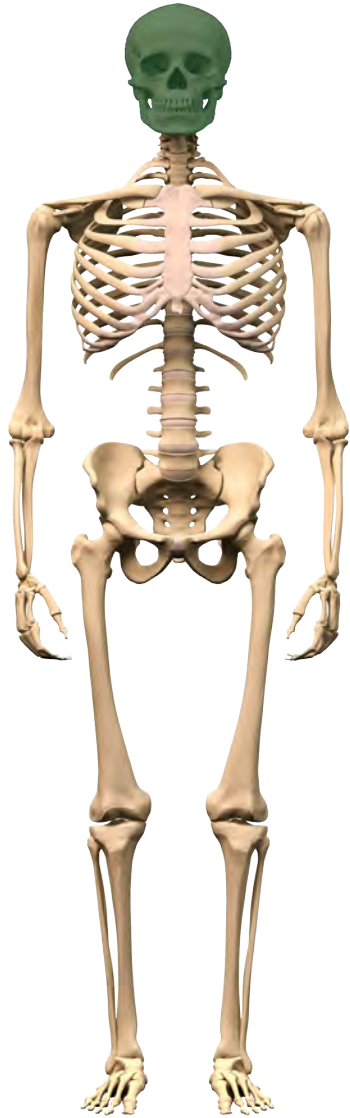

skull



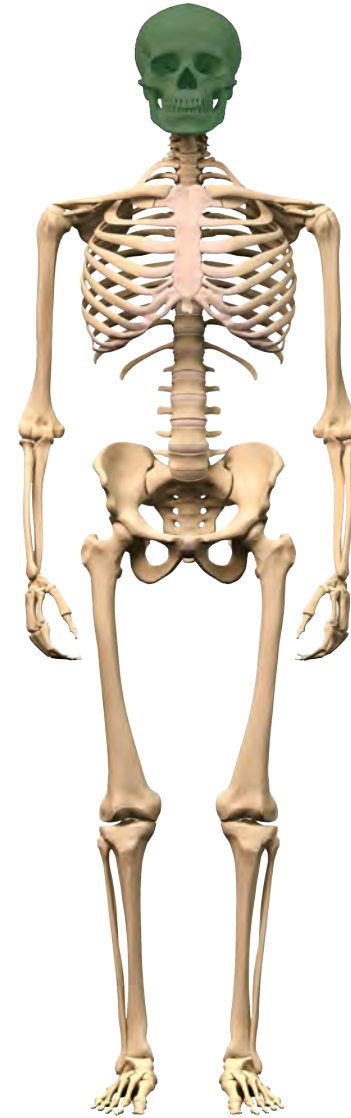

skull



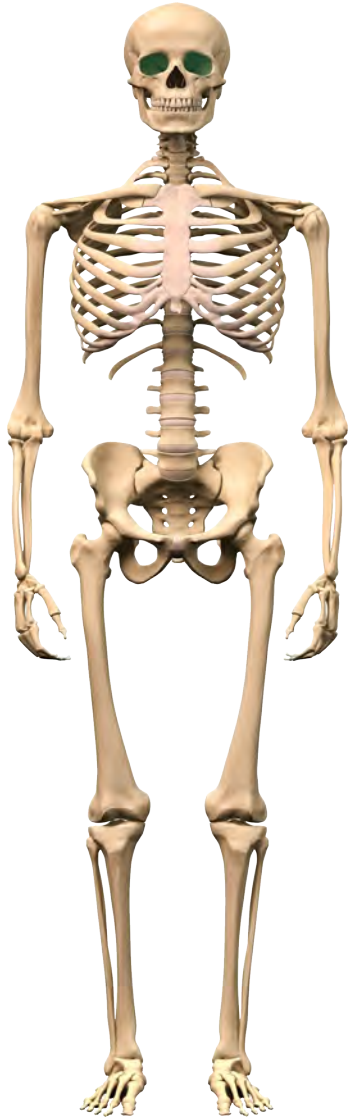

eye sockets



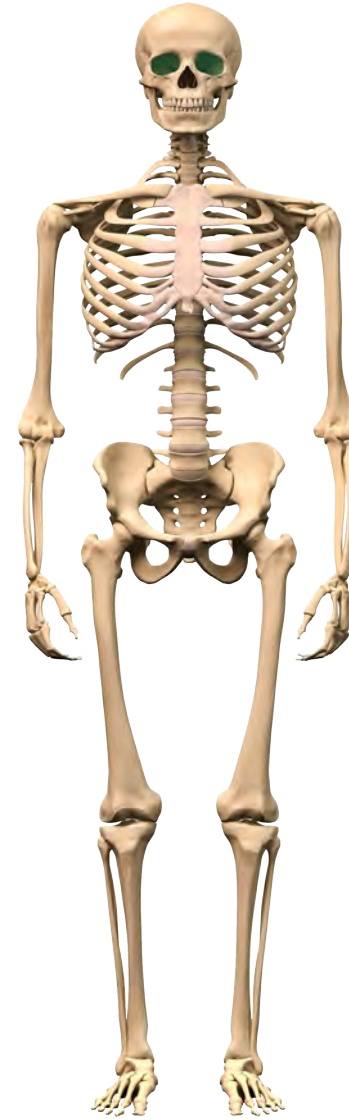

eye sockets



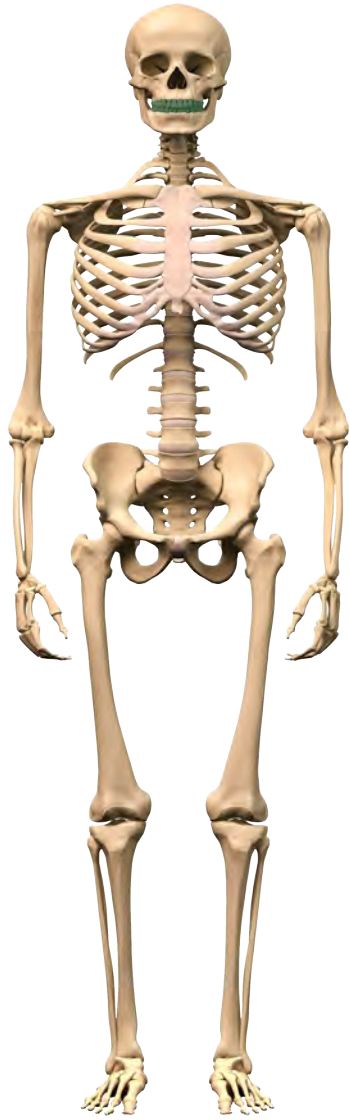

teeth



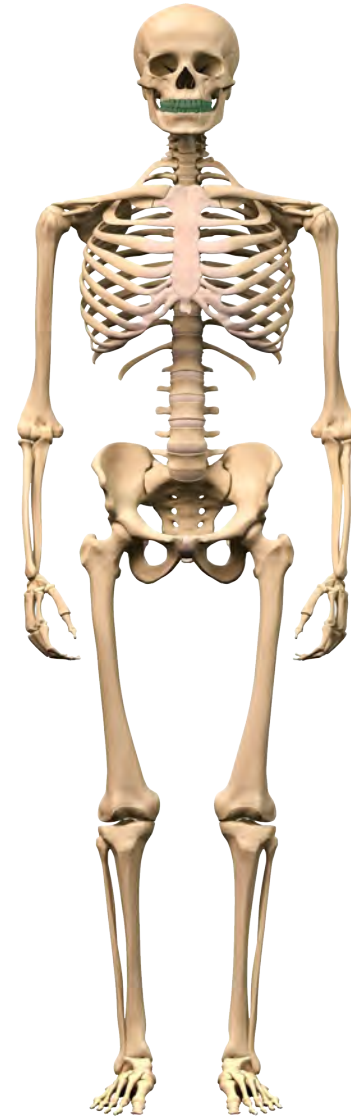

teeth



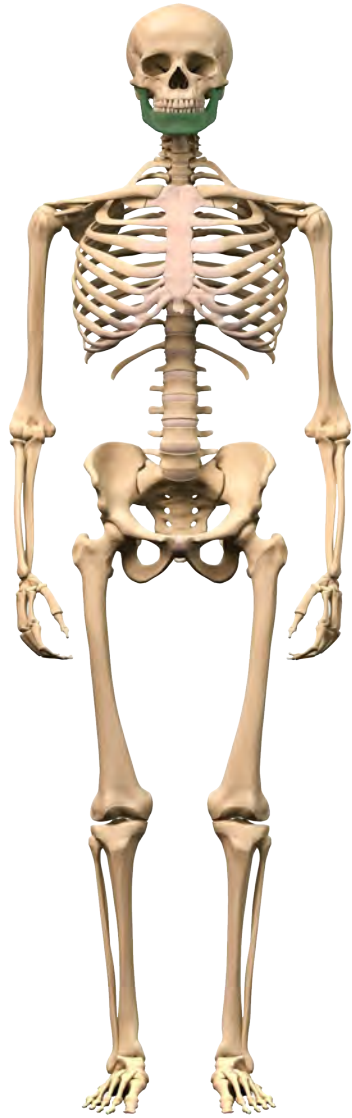

lower jaw



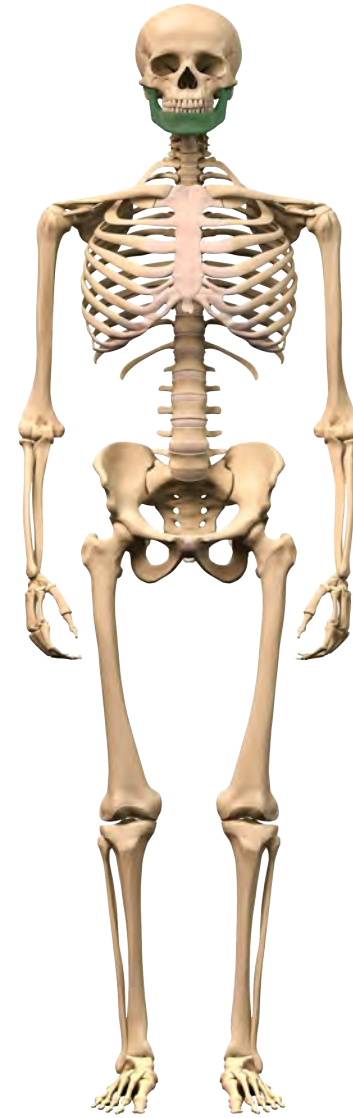

lower jaw



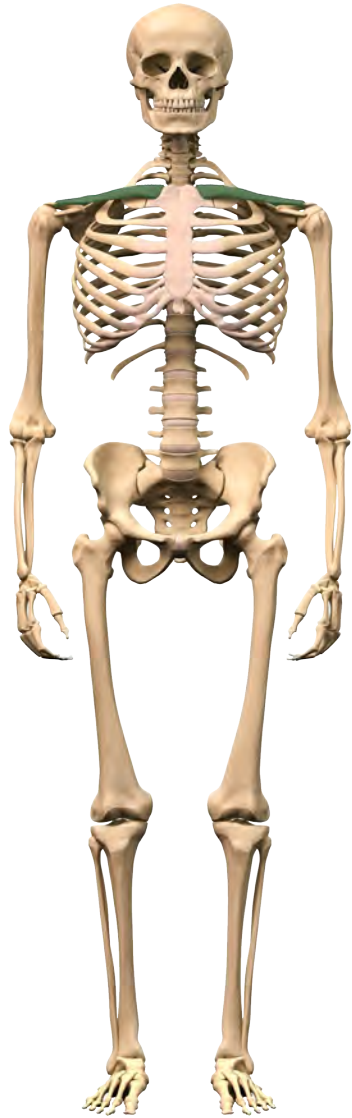

collar bone



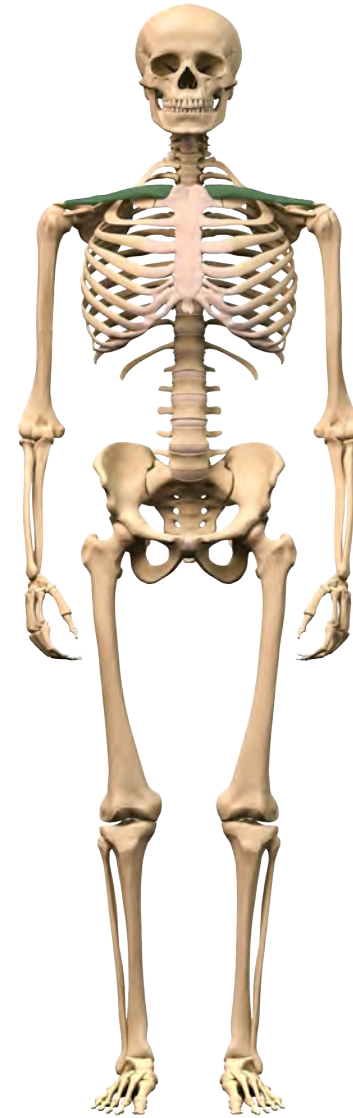

collar bone



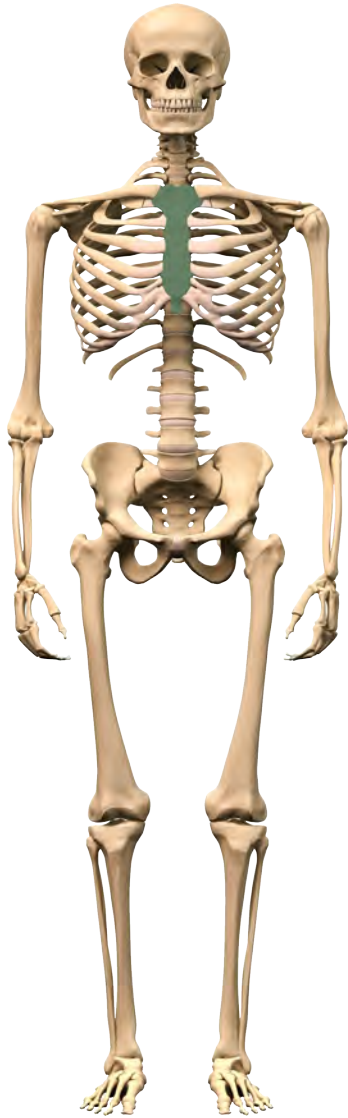

breast bone



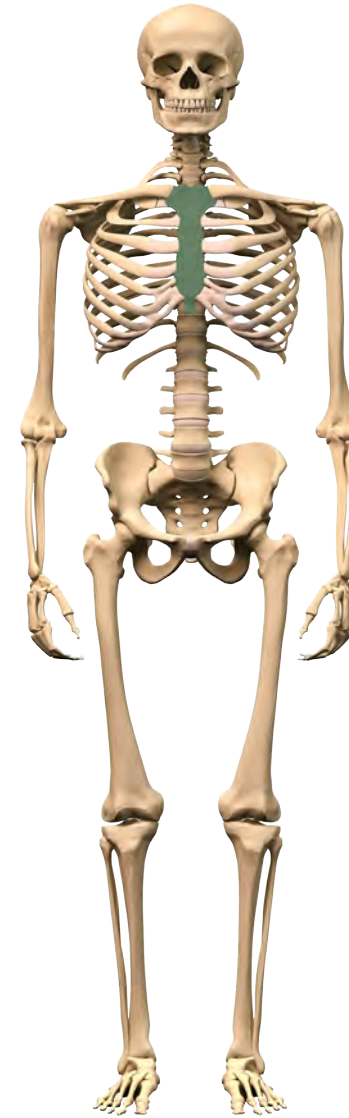

breast bone

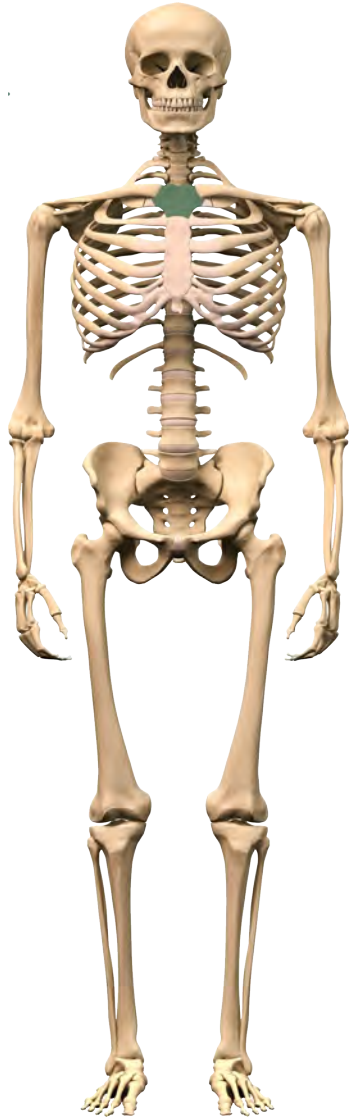

manubrium sterni



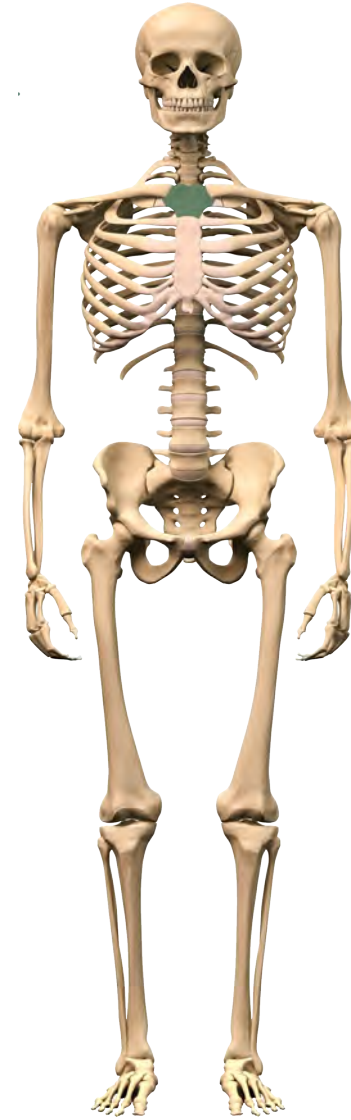

manubrium sterni

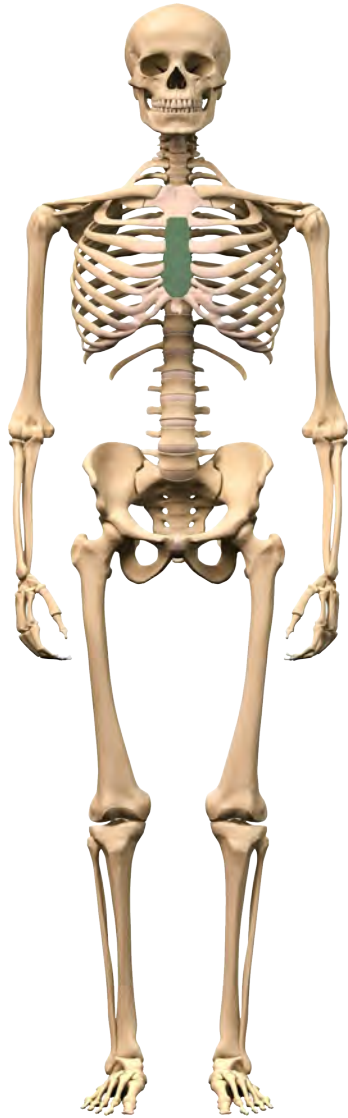

corpus sterni



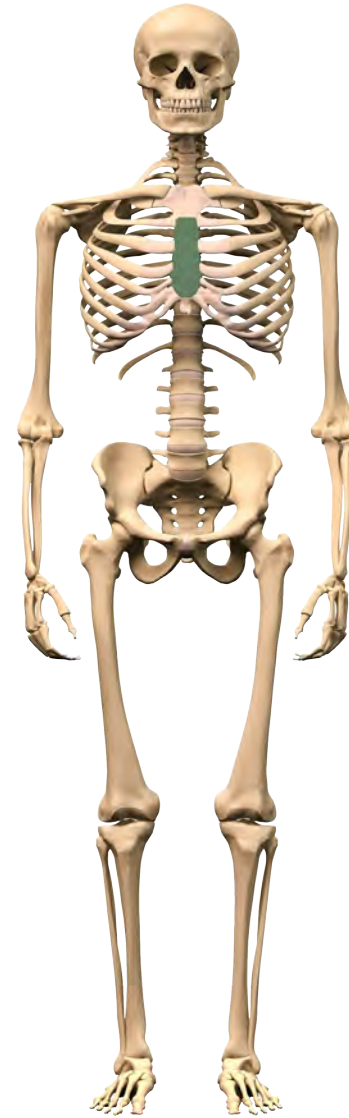

corpus sterni



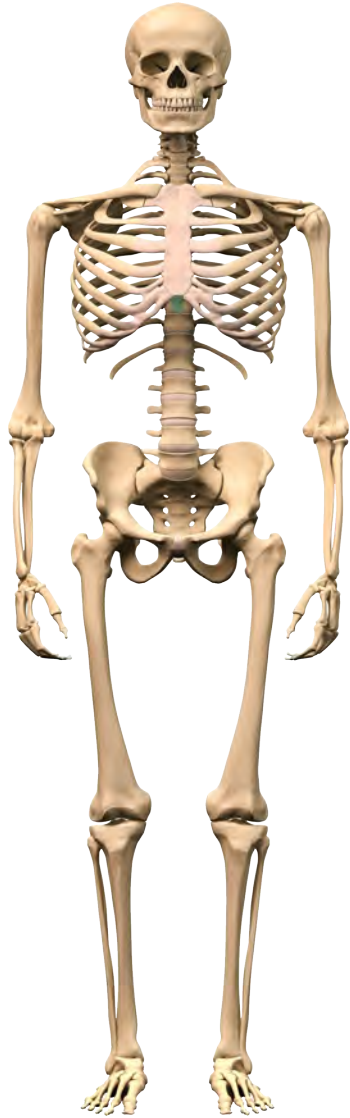

xiphisternum



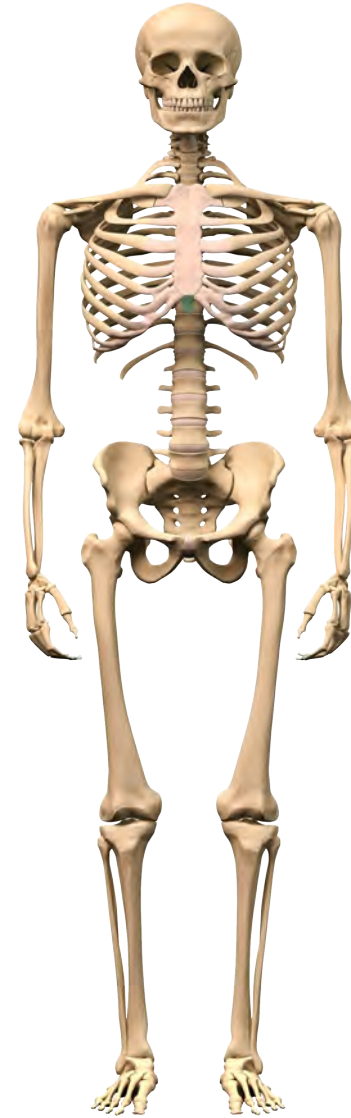

xiphisternum



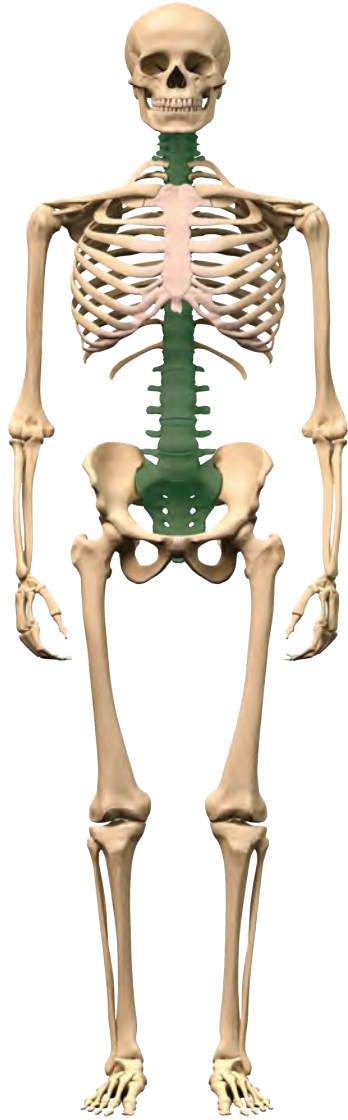

spine



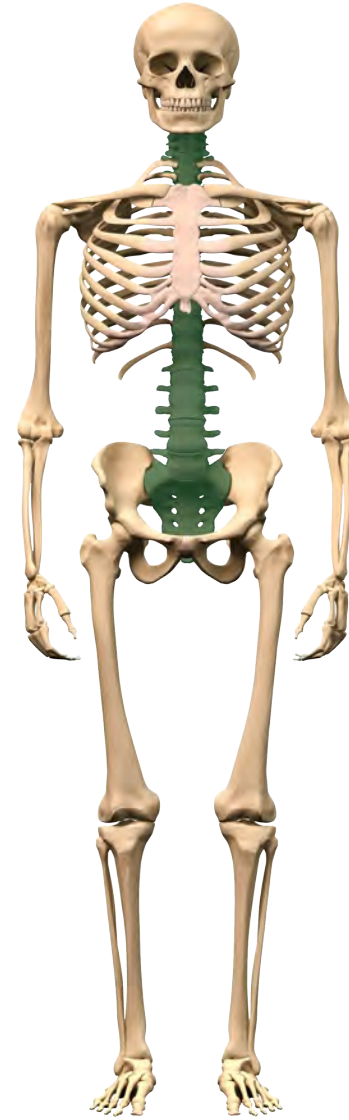

spine



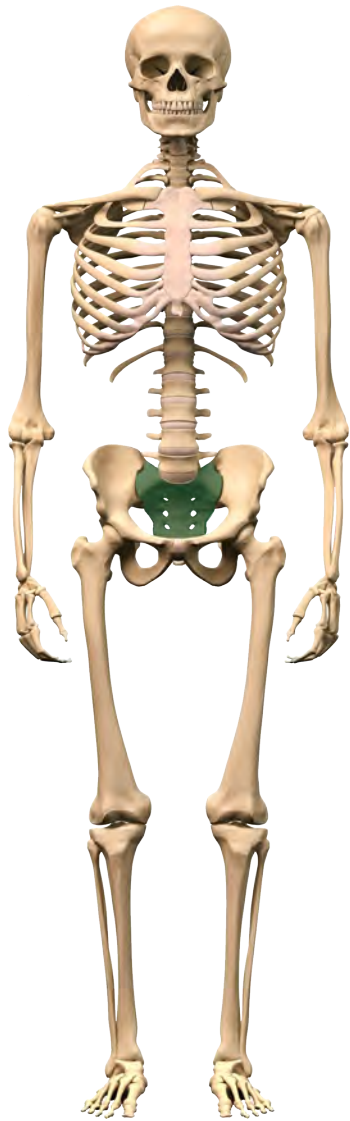

sacrum



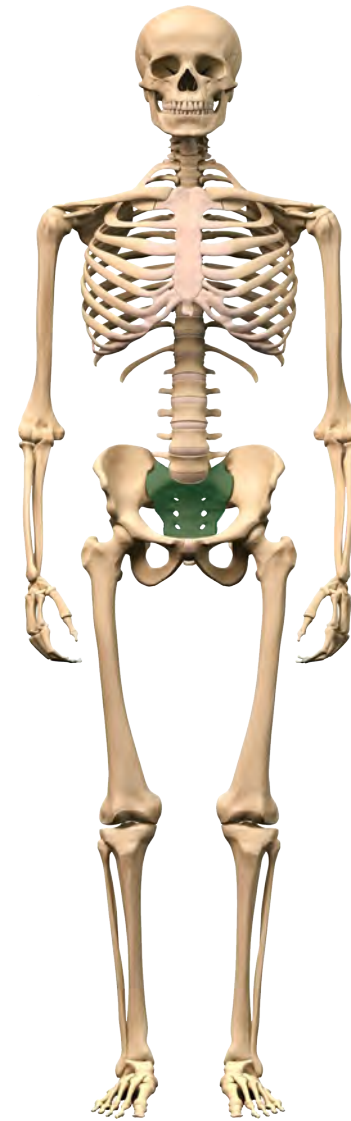

sacrum



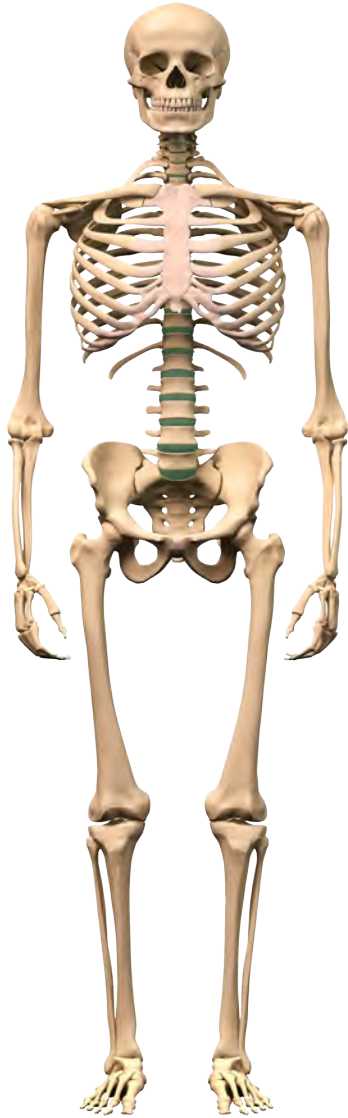

intervertebral discs



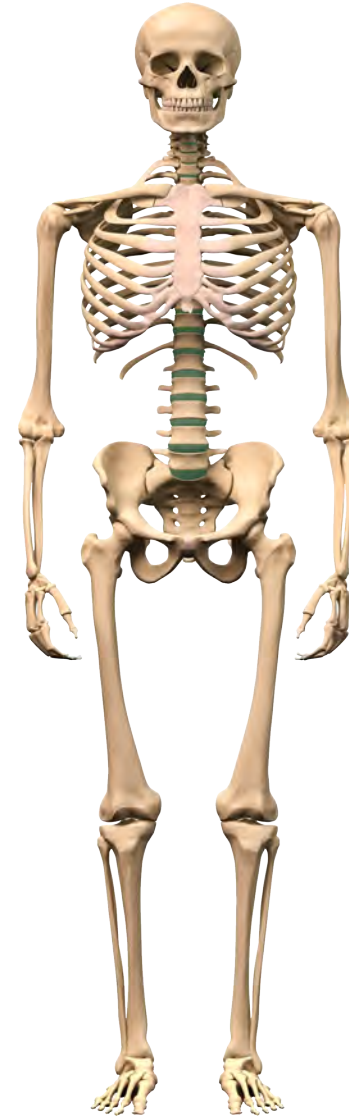

intervertebral discs



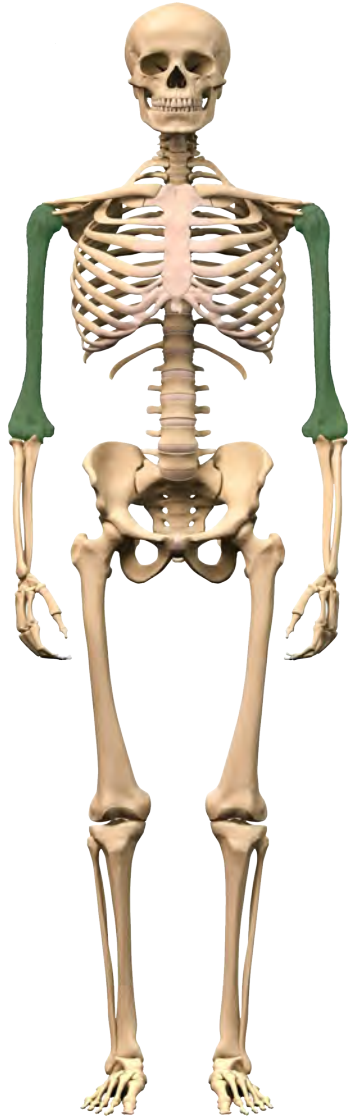

upper arm bone



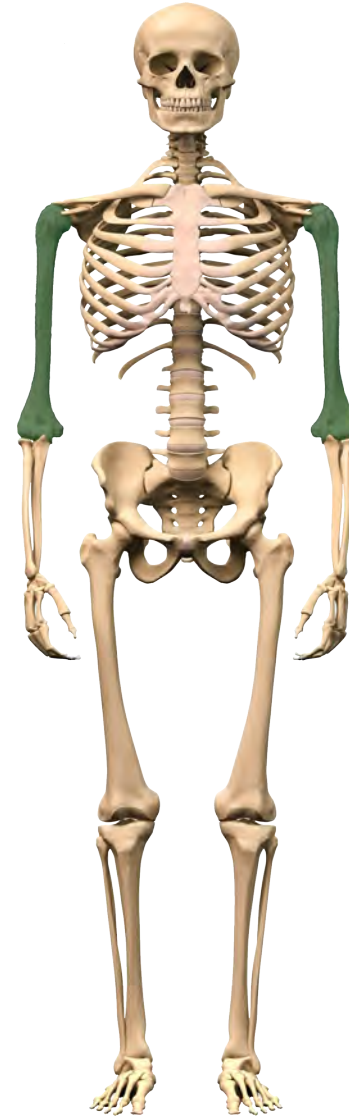

upper arm bone



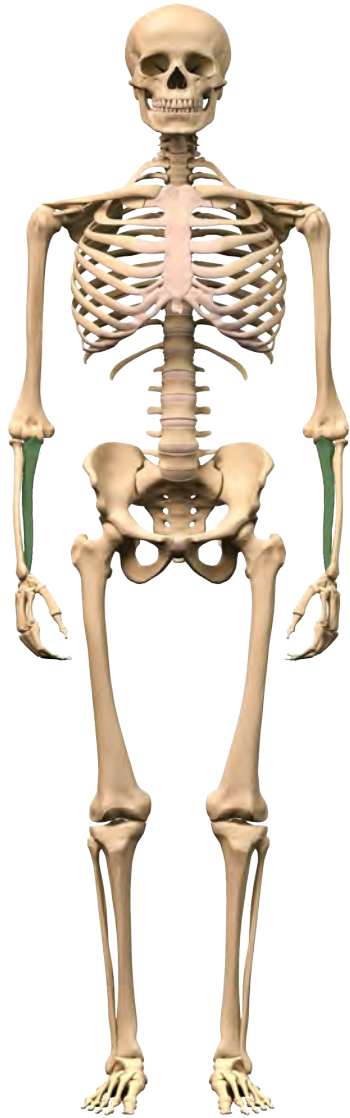

ulna



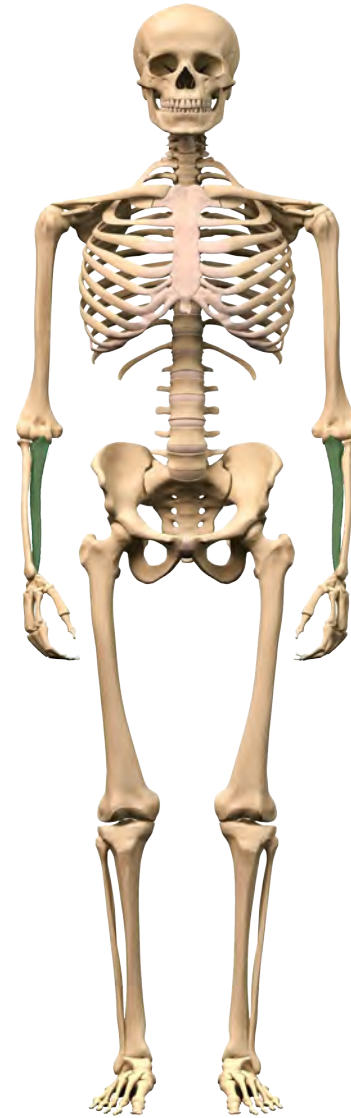

ulna

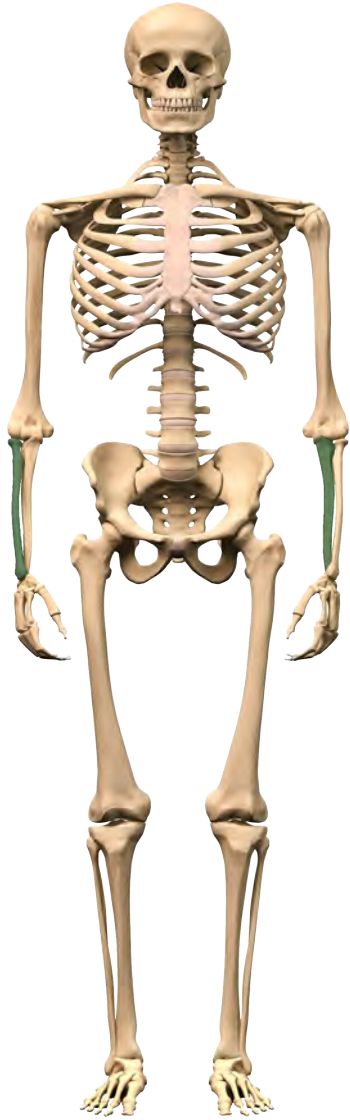

radius



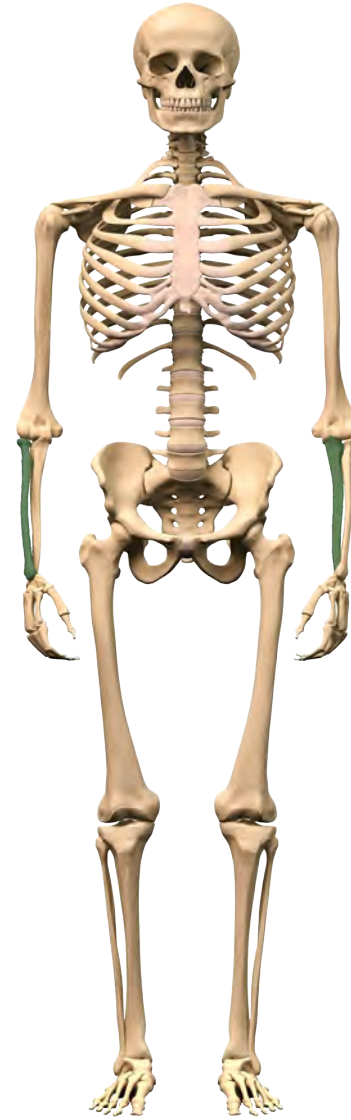

radius

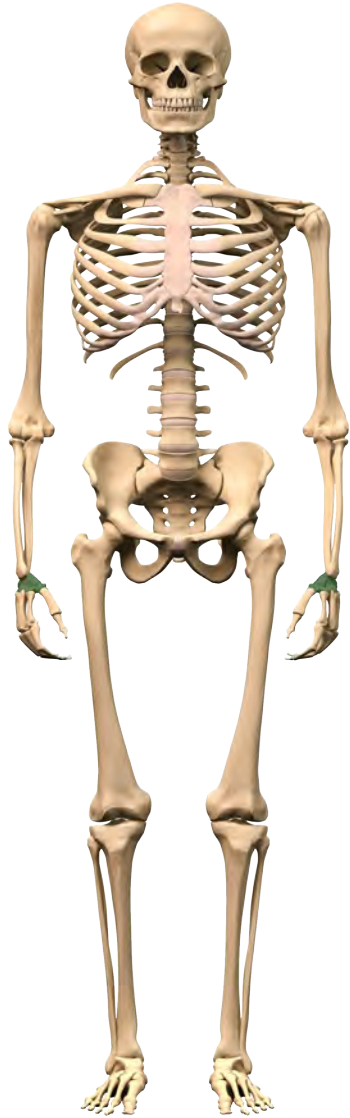

carpal bones



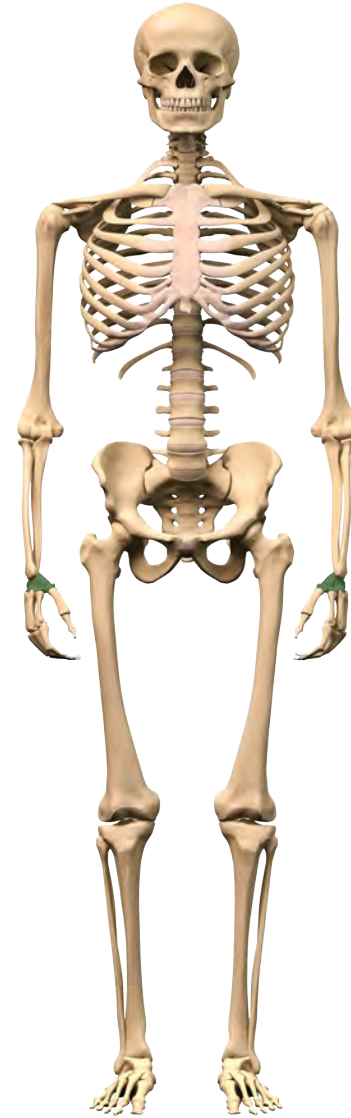

carpal bones



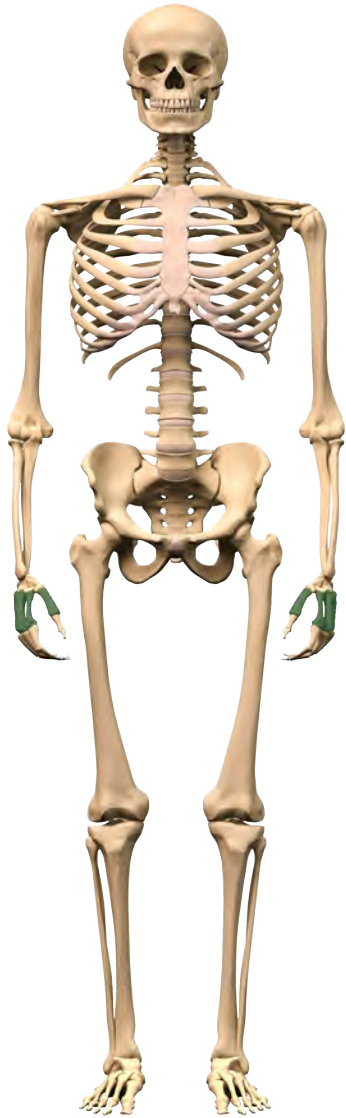

middle hand bones



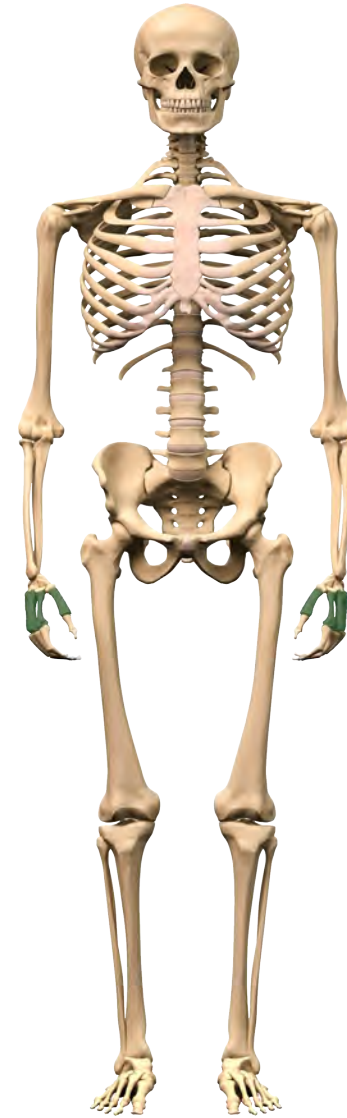

middle hand bones



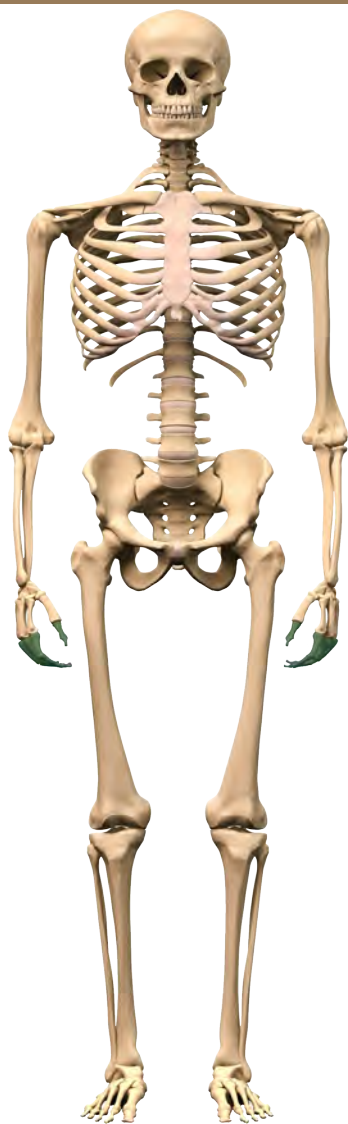

finger bones



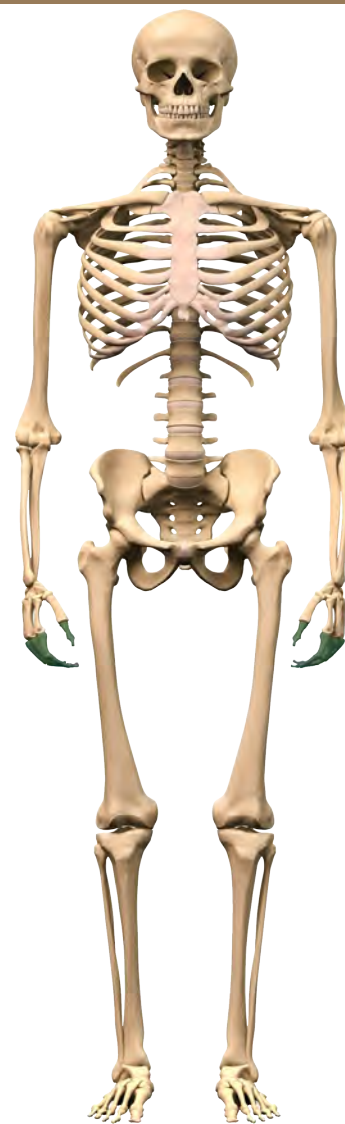

finger bones



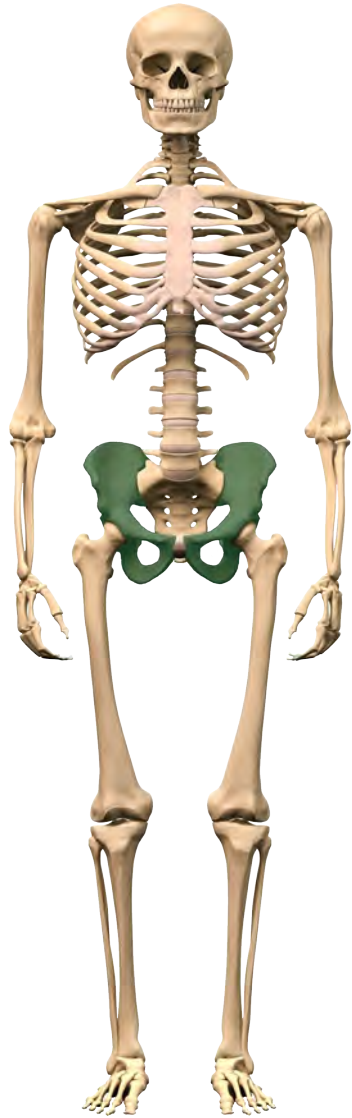

pelvis



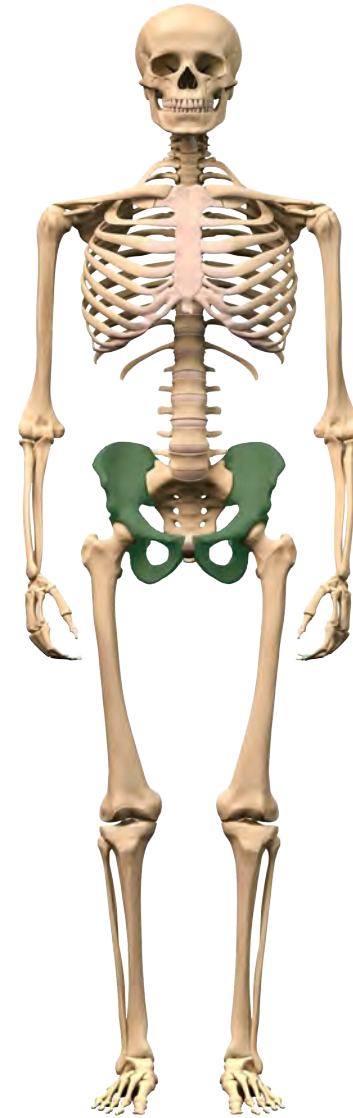

pelvis



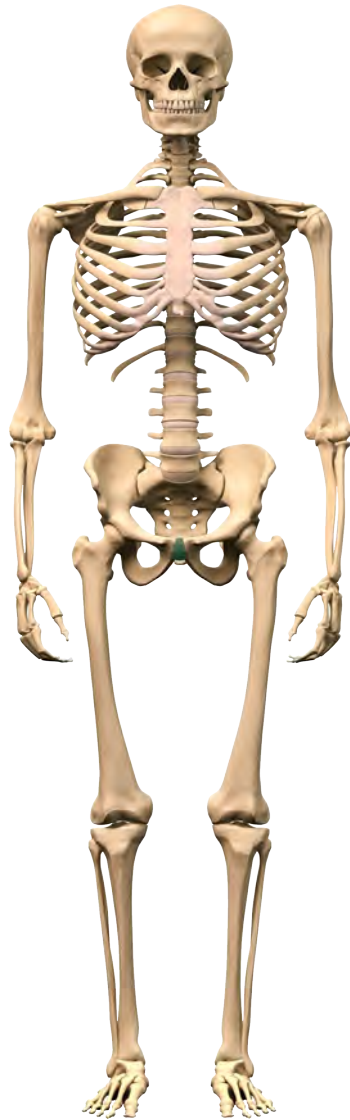

pubic symphysis



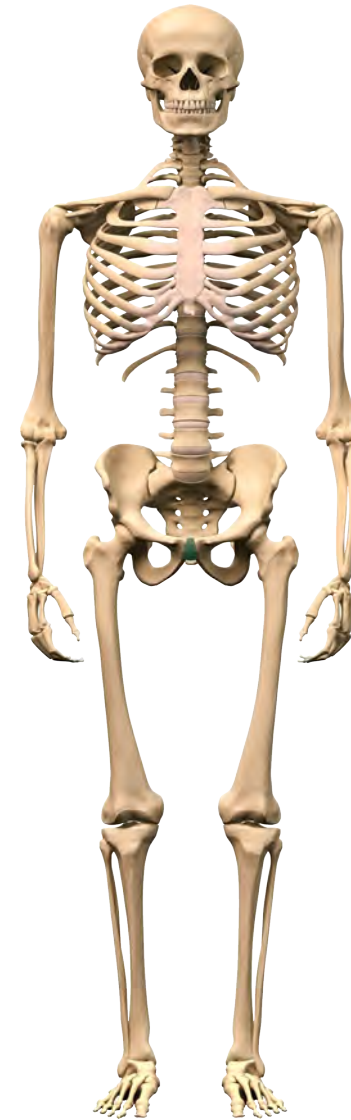

pubic symphysis



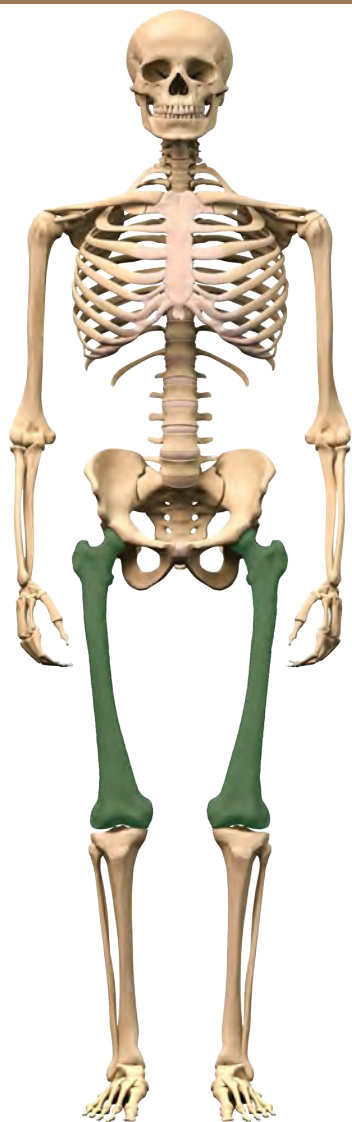

thigh bone



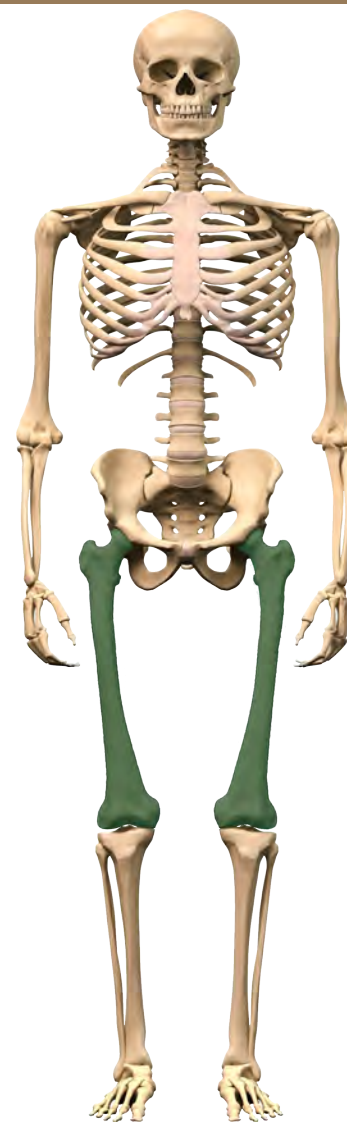

thigh bone



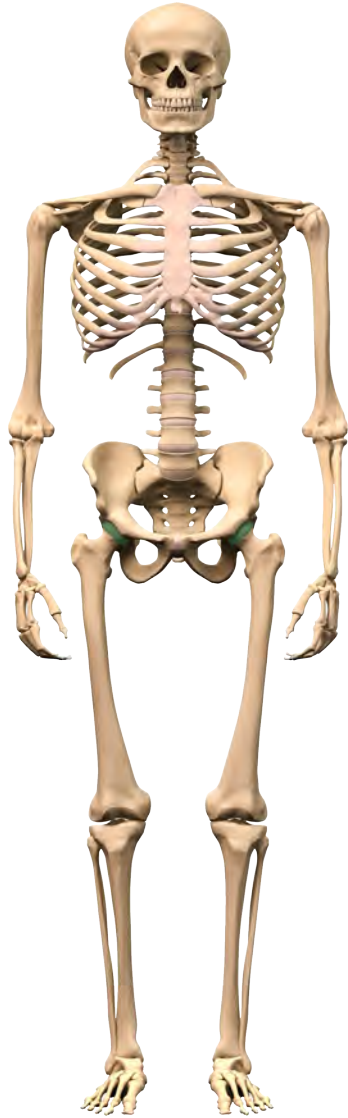

femoral head



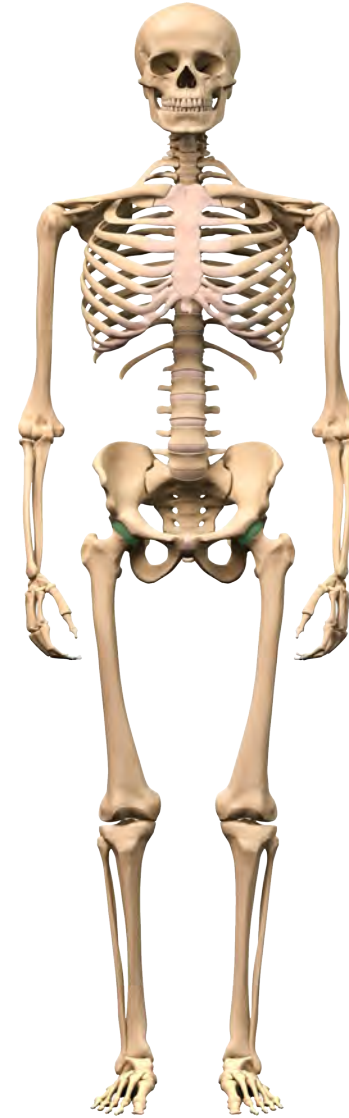

femoral head

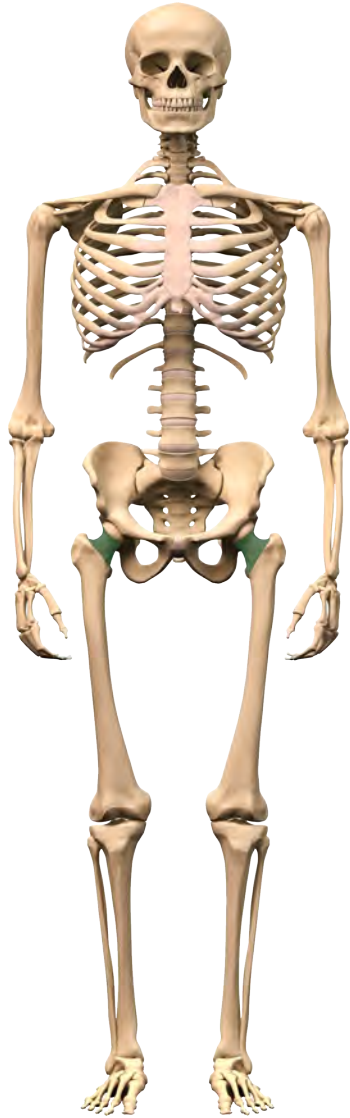

femoral neck



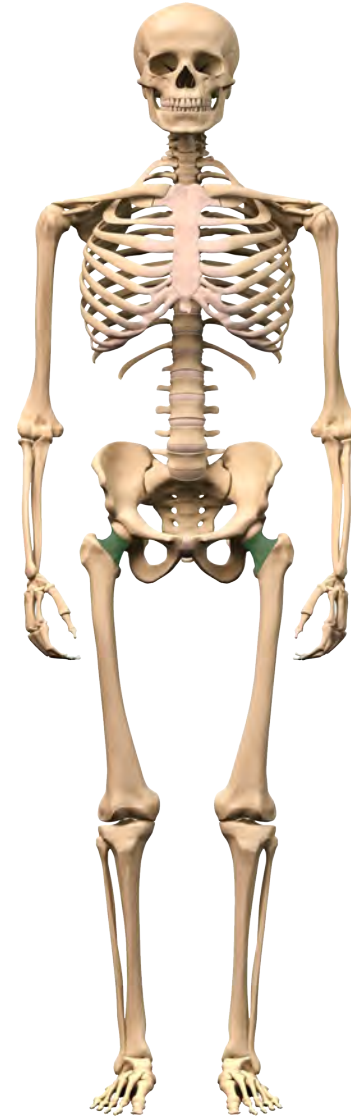

femoral neck

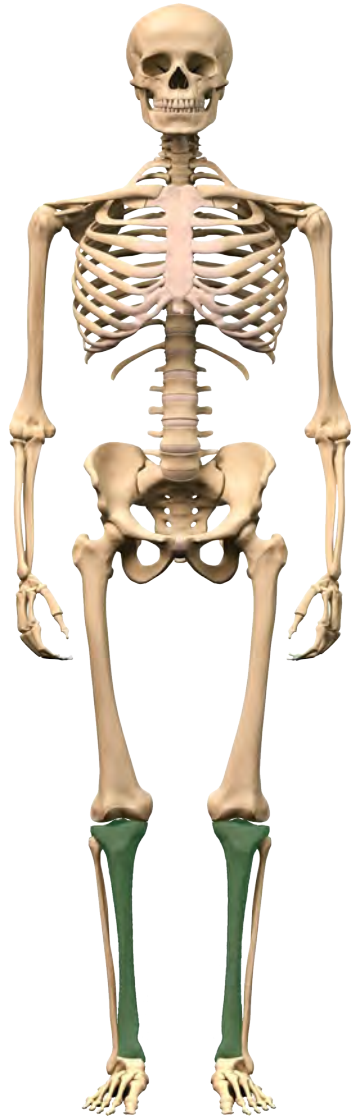

shin bone



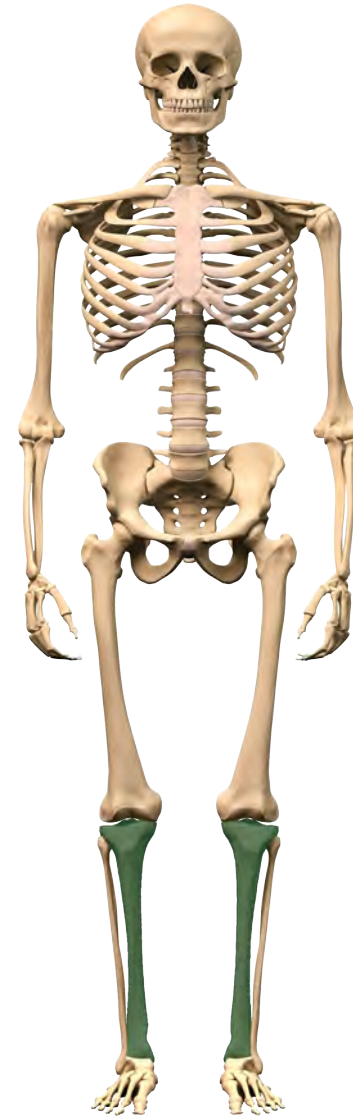

shin bone



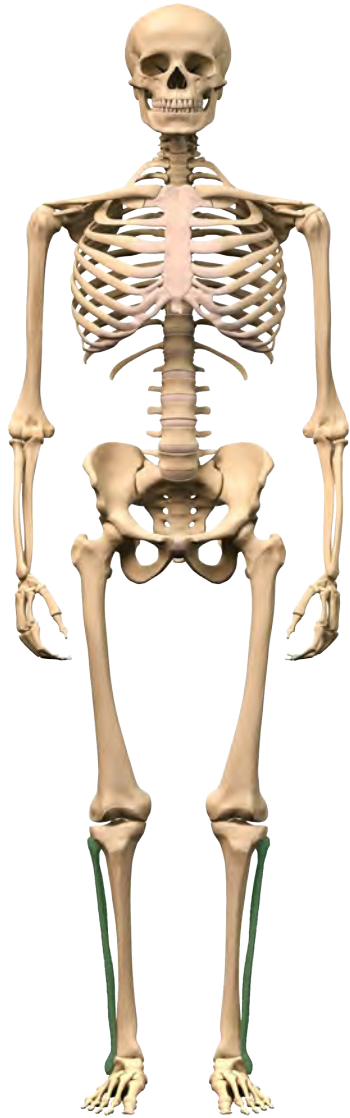

fibula



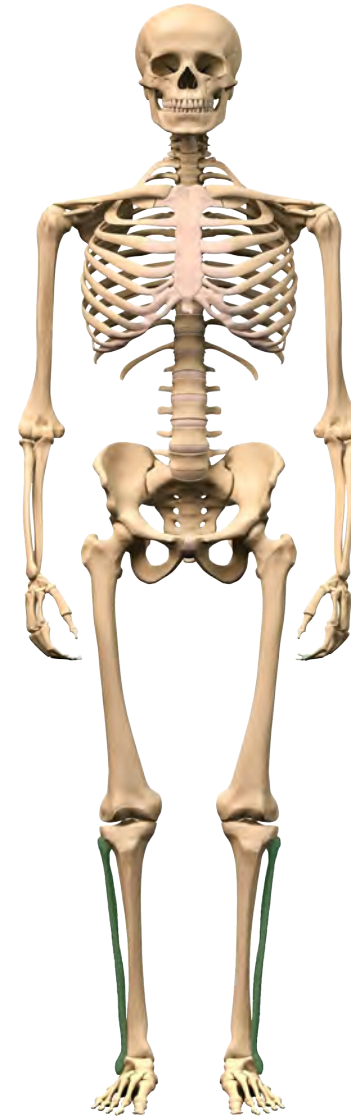

fibula



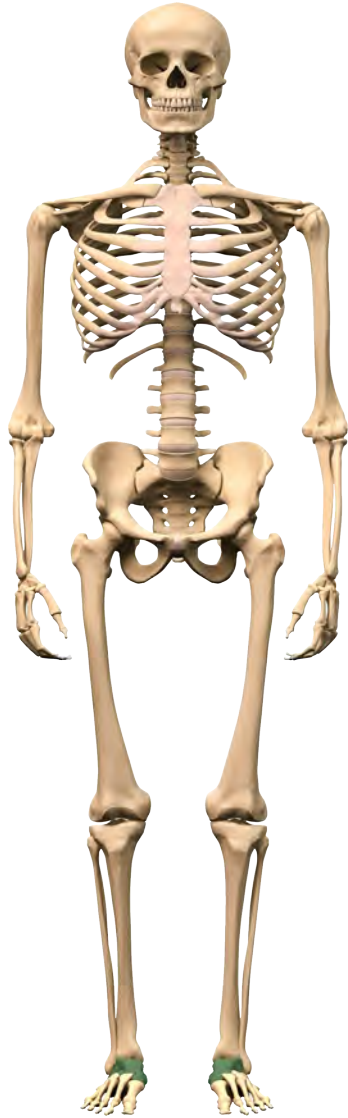

ankle bones /  
heel bones



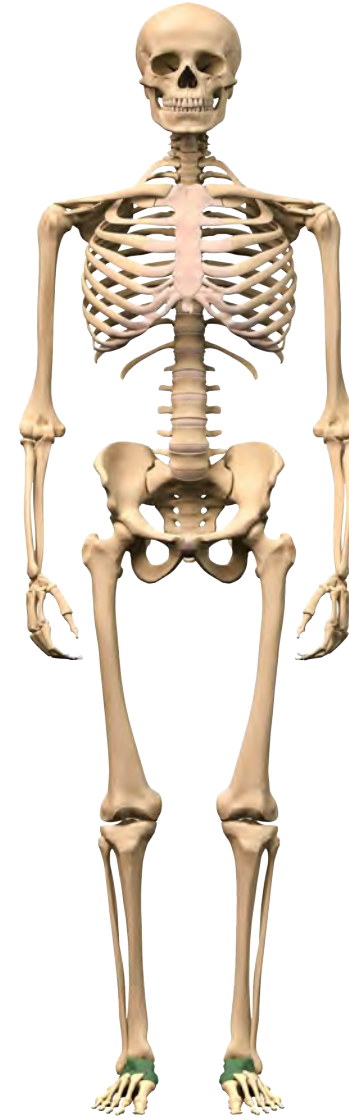

ankle bones /  
heel bones



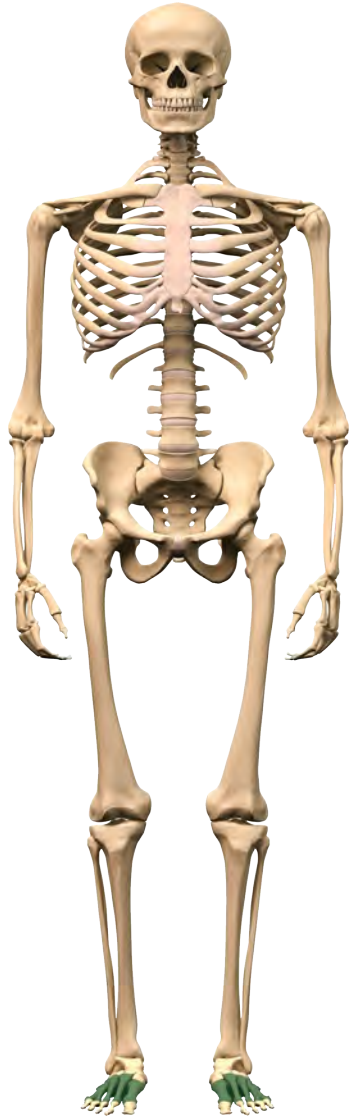

middle foot bones



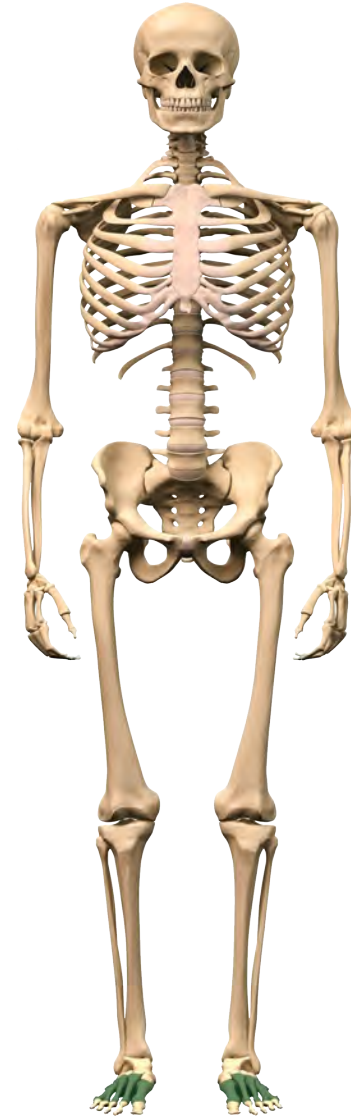

middle foot bones



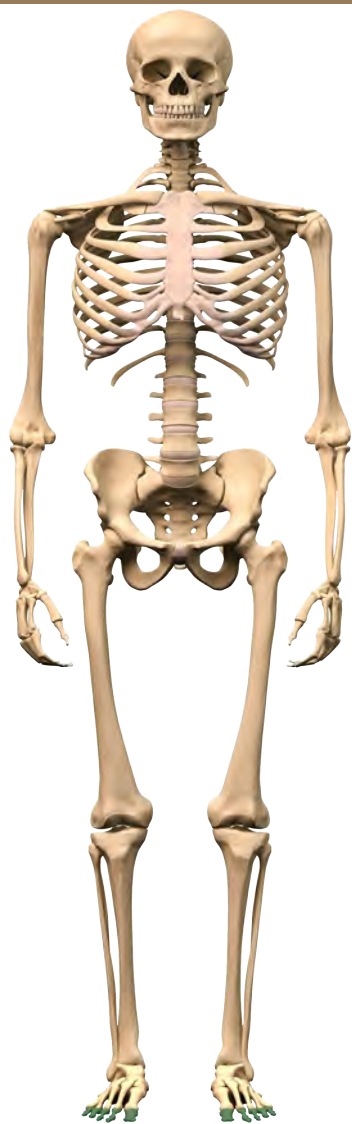

toe bones



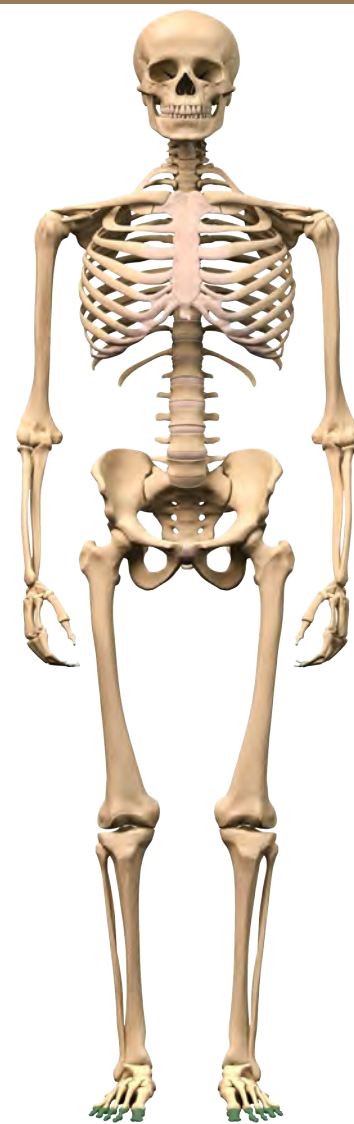

toe bones