heart



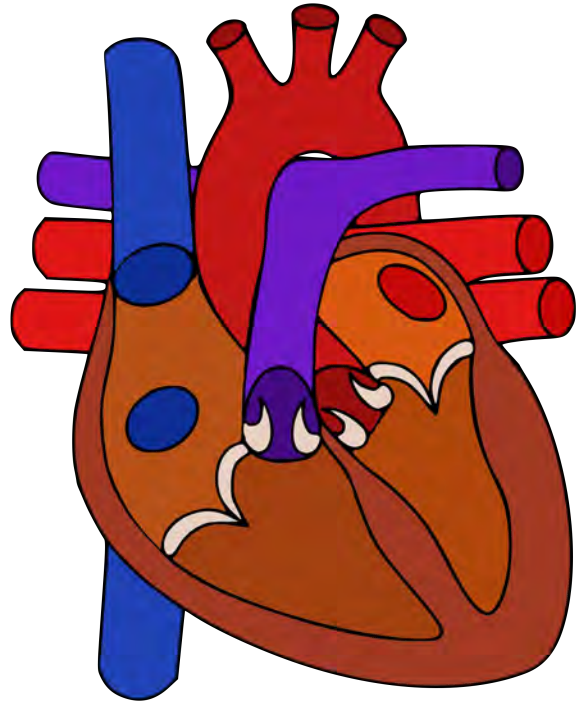

heart



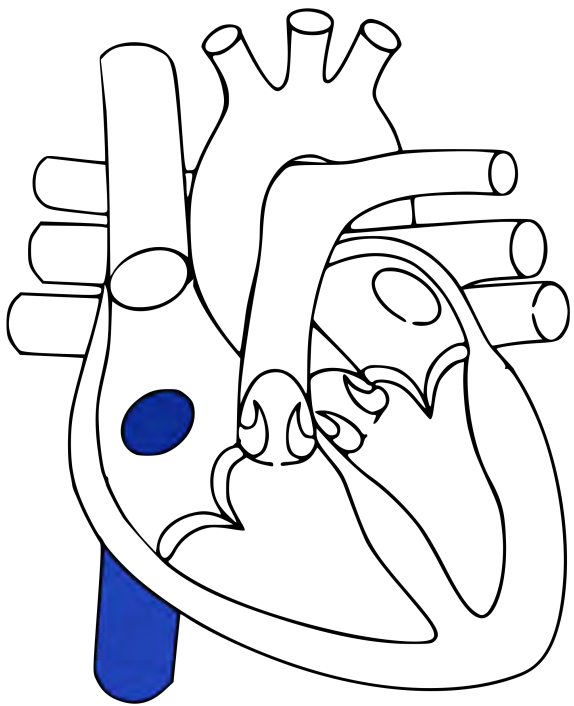

inferior vena cava



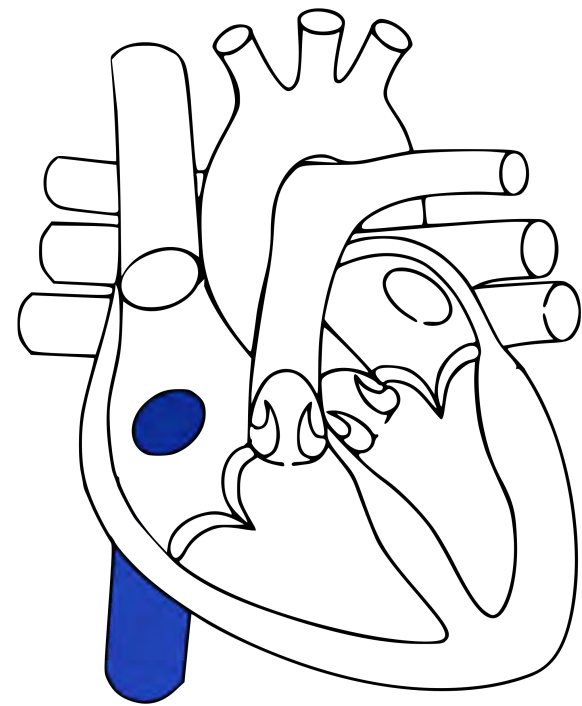

inferior vena cava



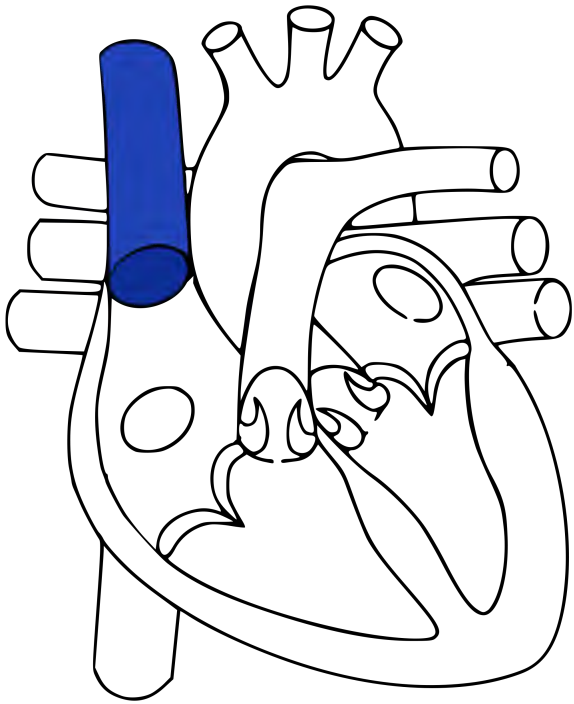

superior vena cava



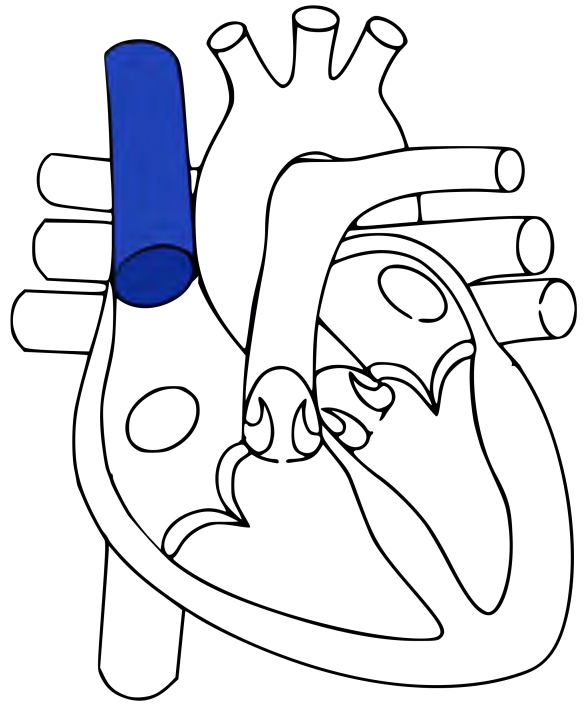

superior vena cava



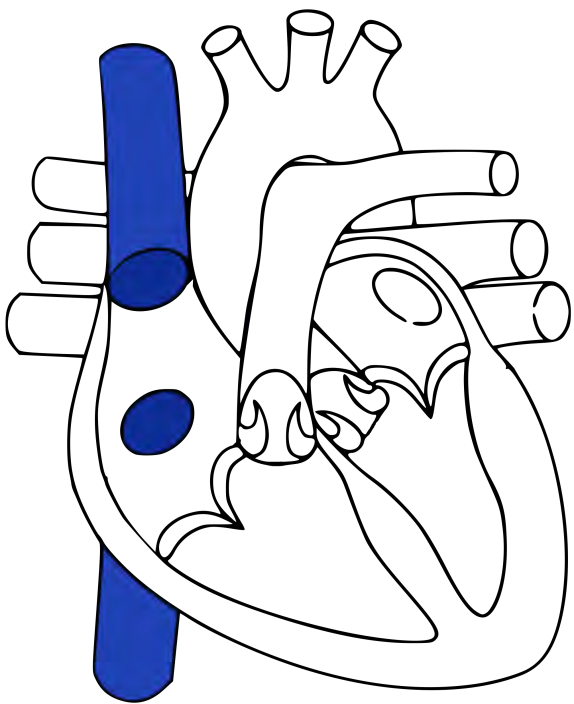

vena cavae



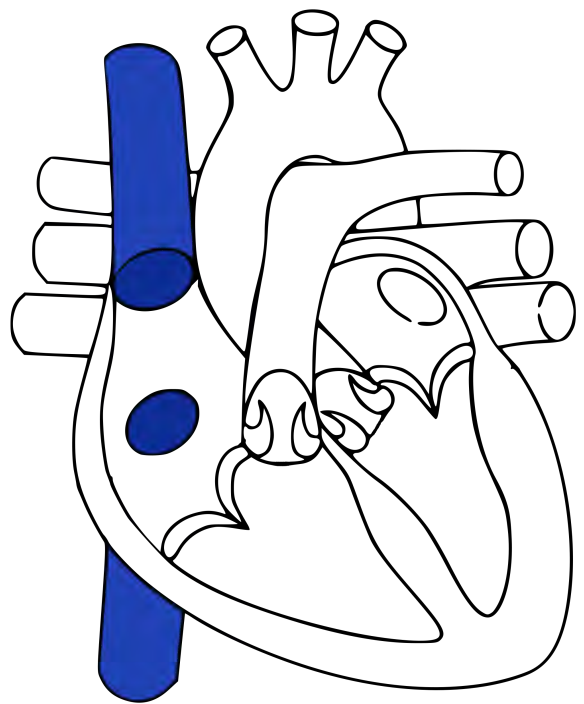

vena cavae



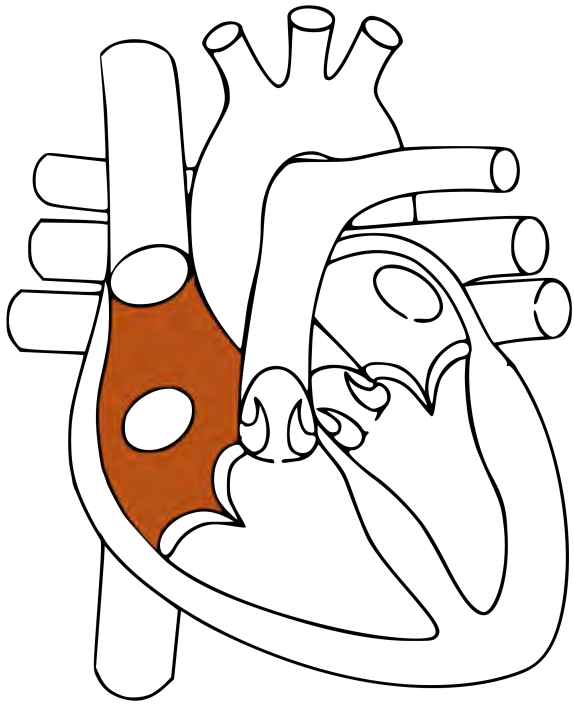

right atrium



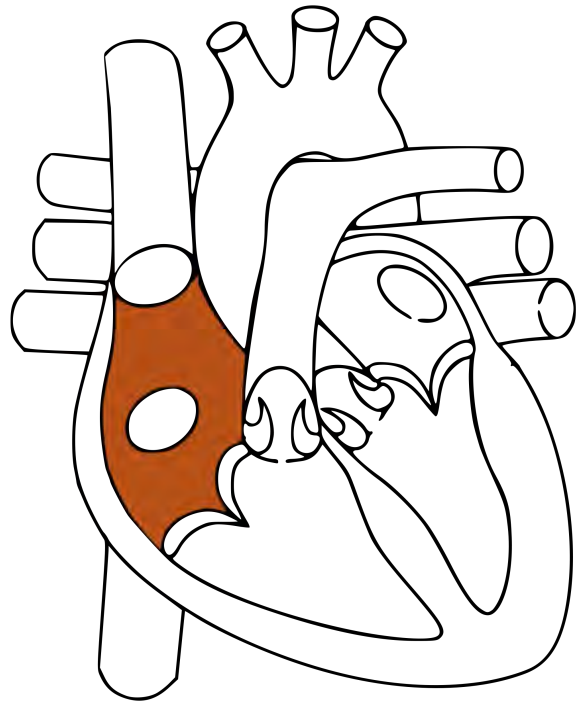

right atrium



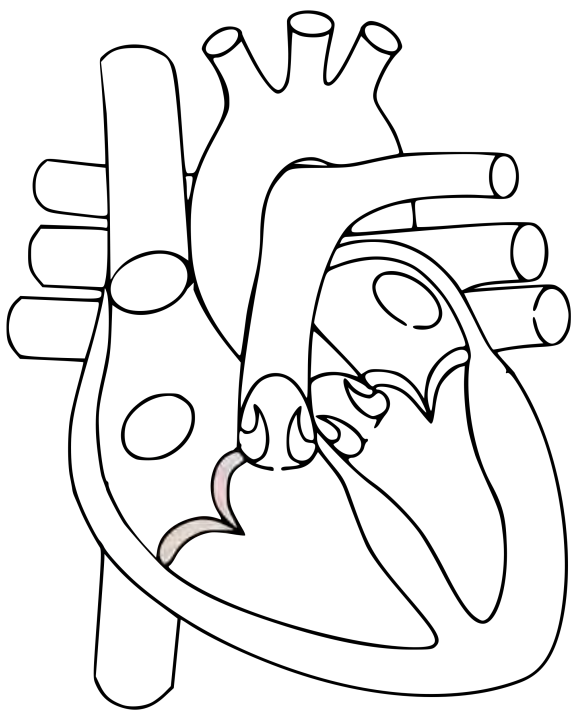

tricuspid valve



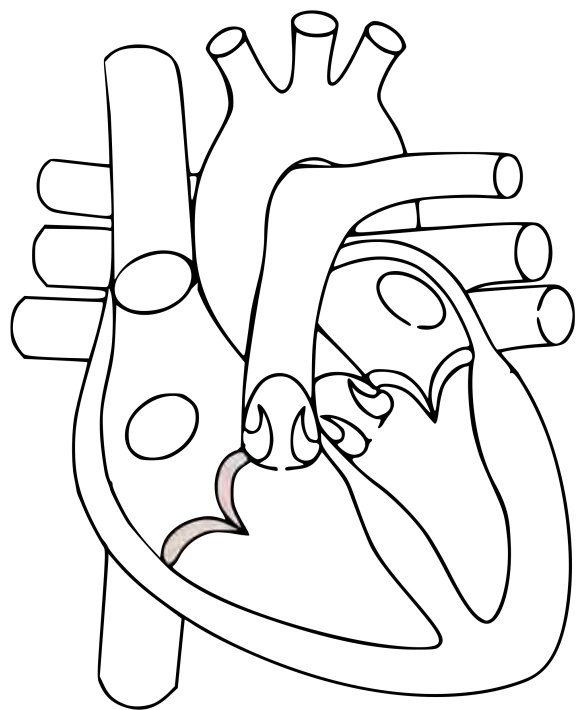

tricuspid valve



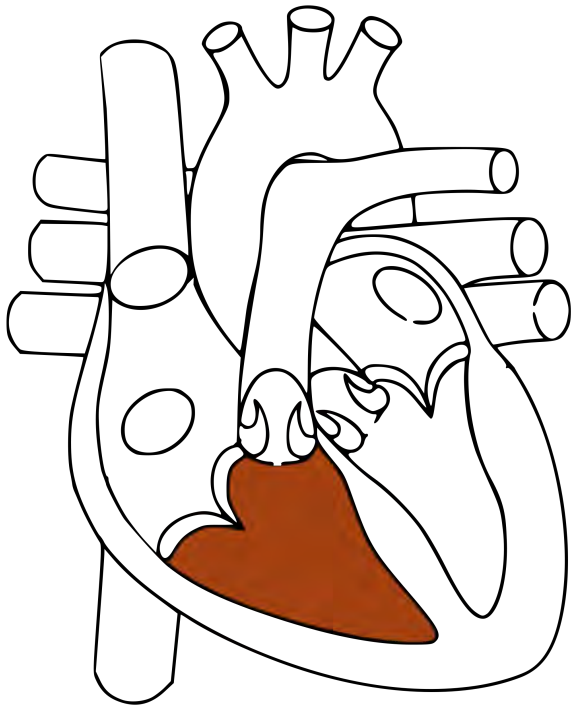

right ventricle



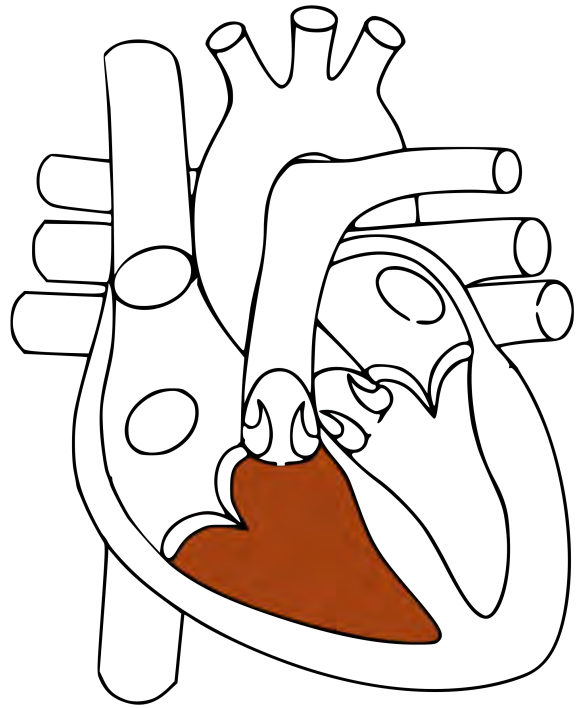

right ventricle



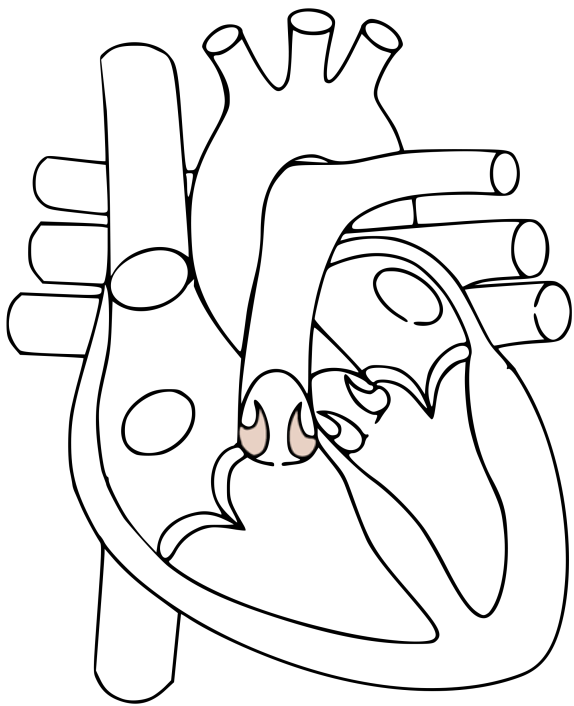

pulmonary valve



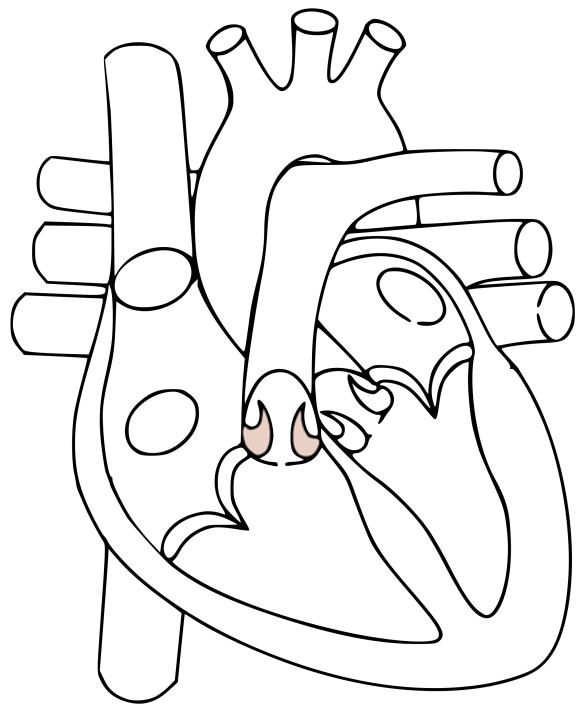

pulmonary valve



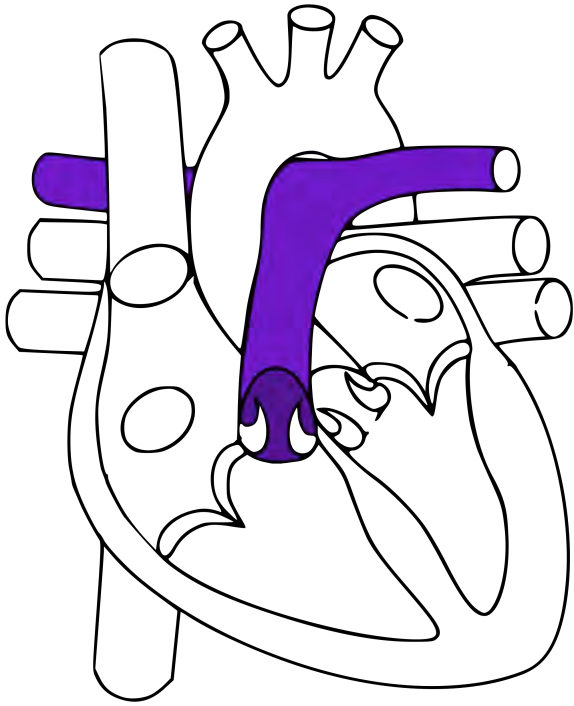

pulmonary artery



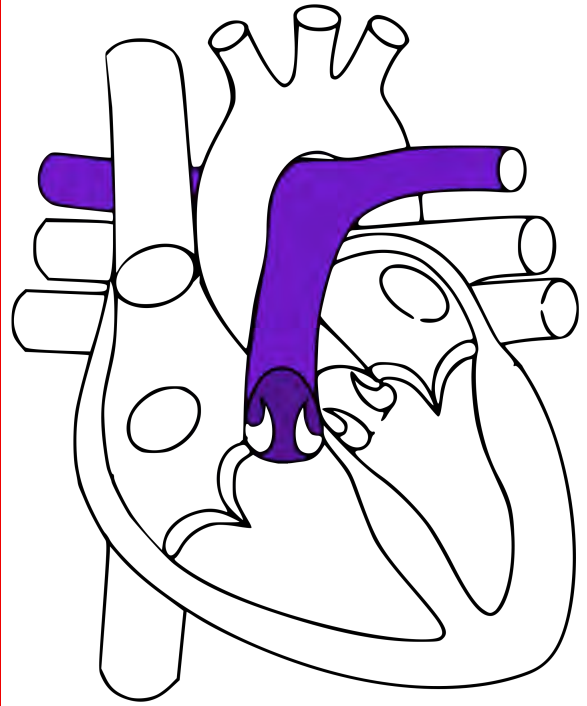

pulmonary artery



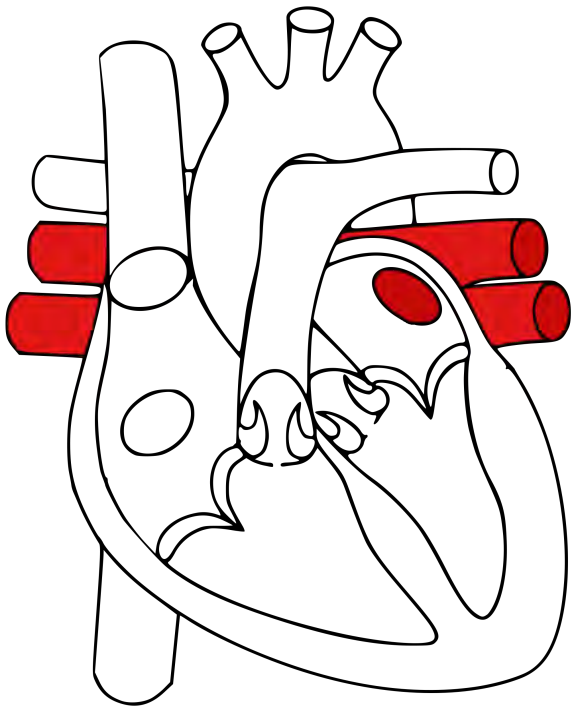

pulmonary vein



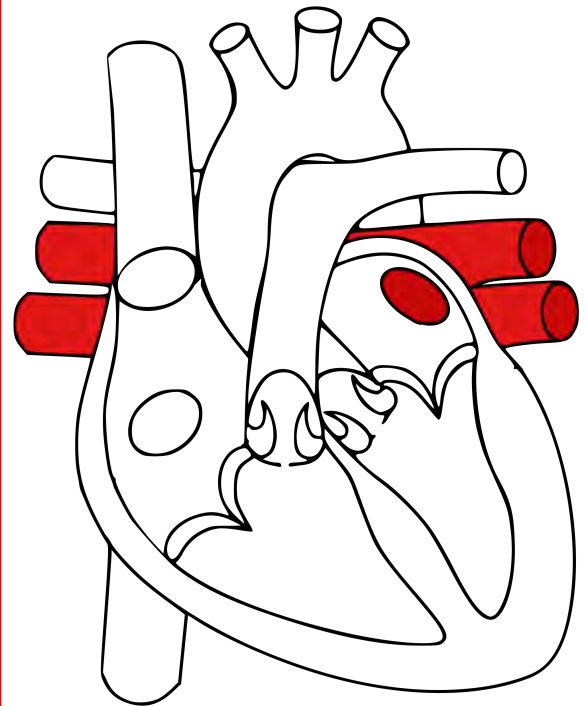

pulmonary vein



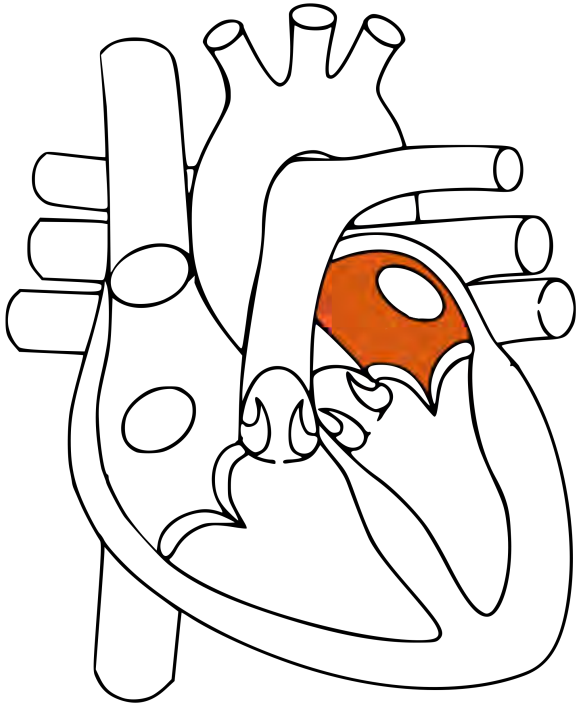

left atrium



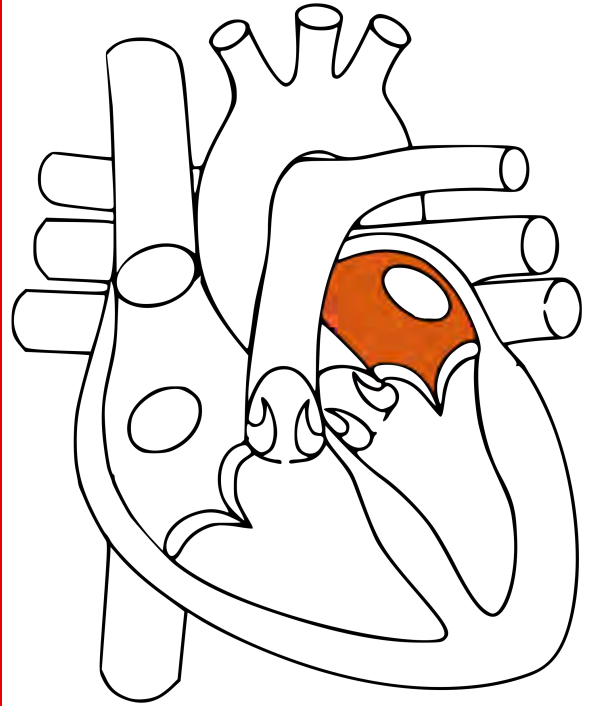

left atrium



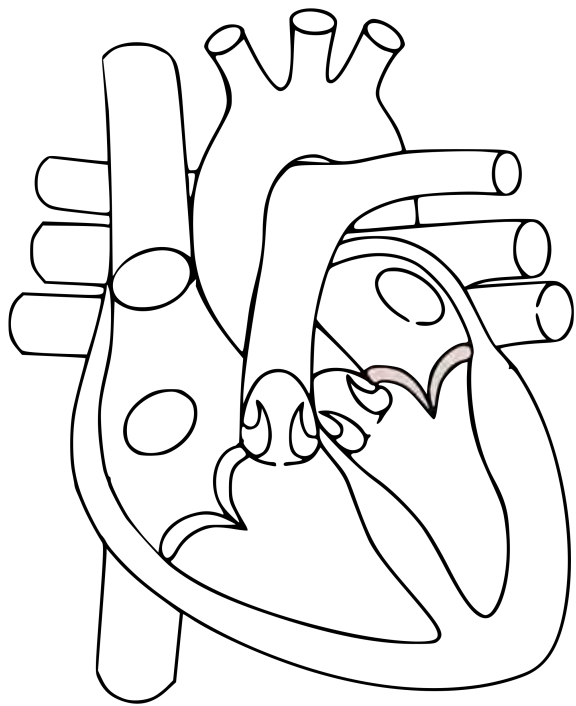

mitral valve



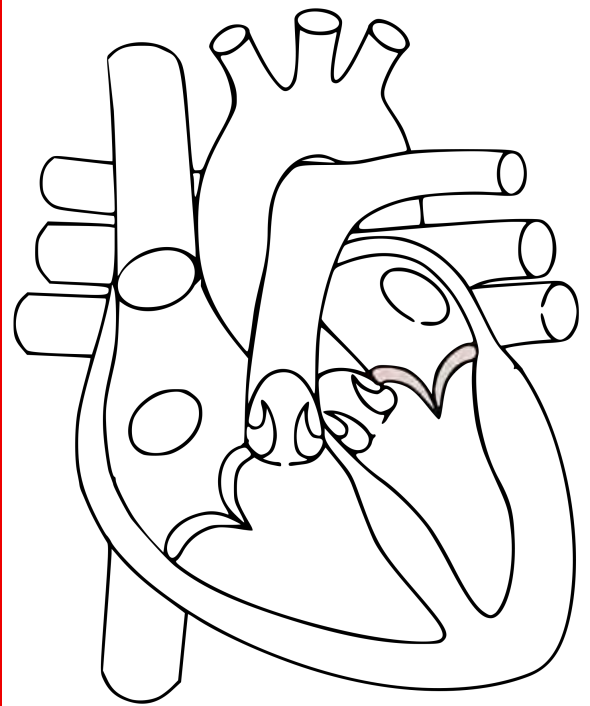

mitral valve



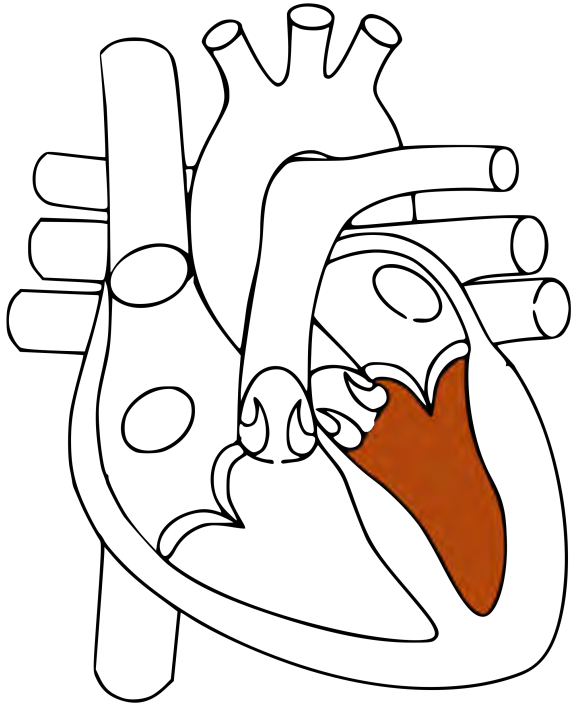

right ventricle



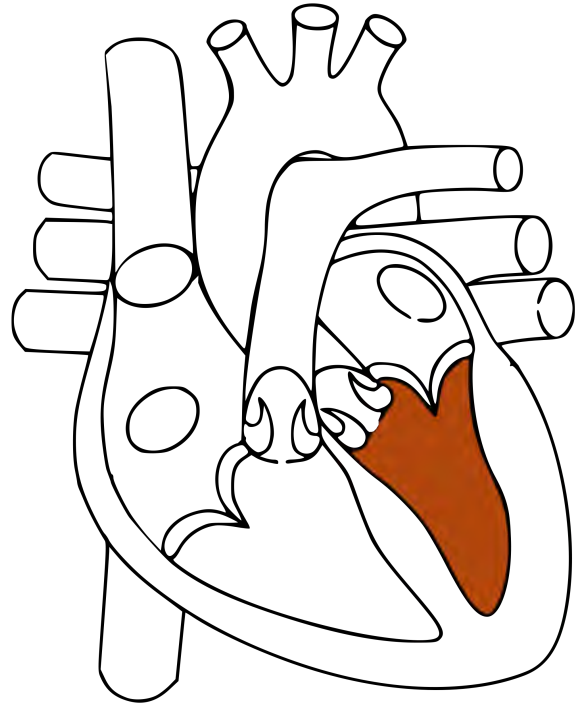

right ventricle



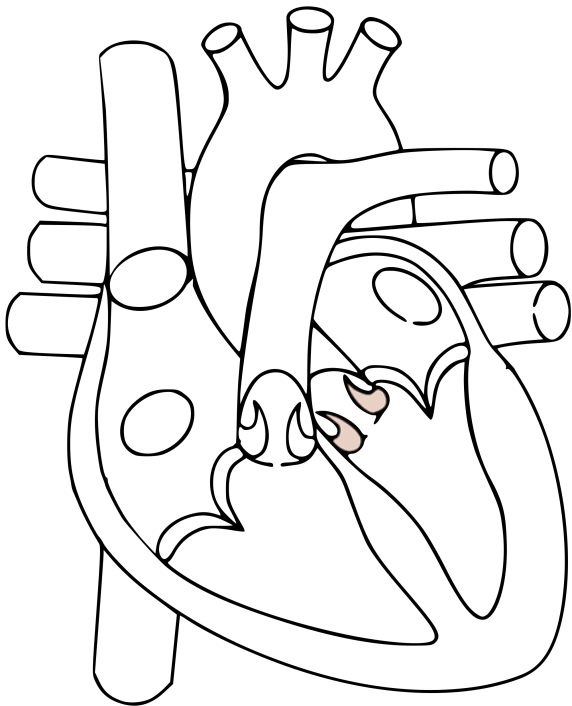

aortic valve



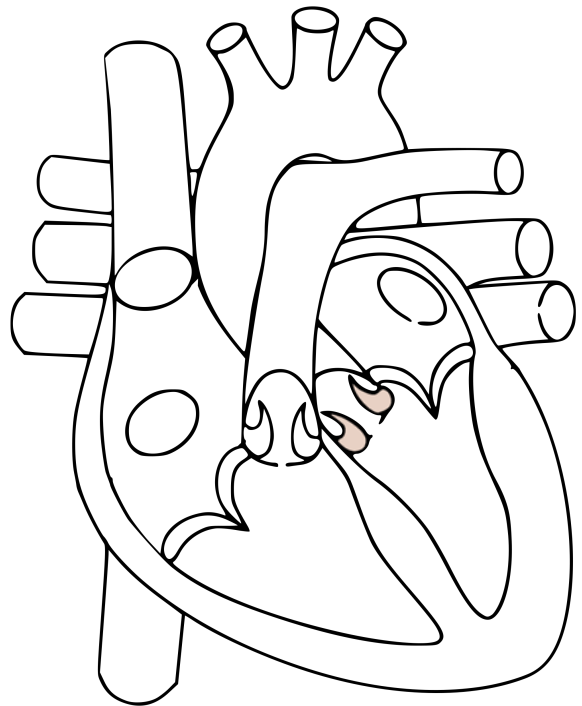

aortic valve



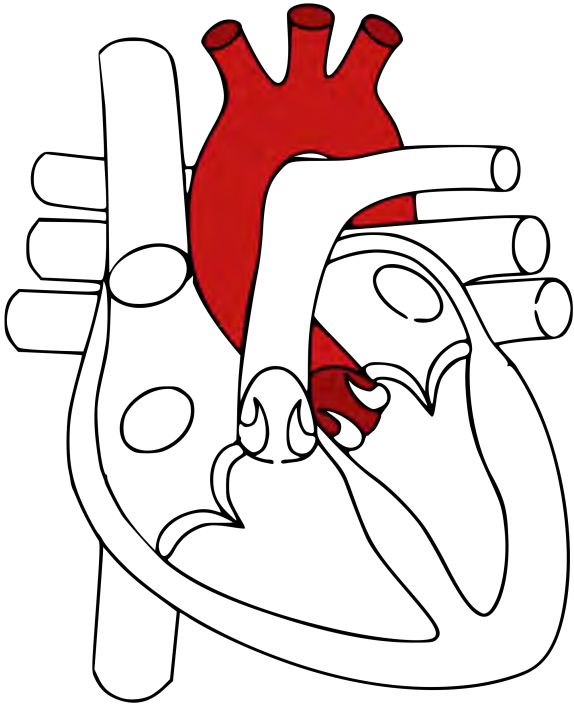

aorta



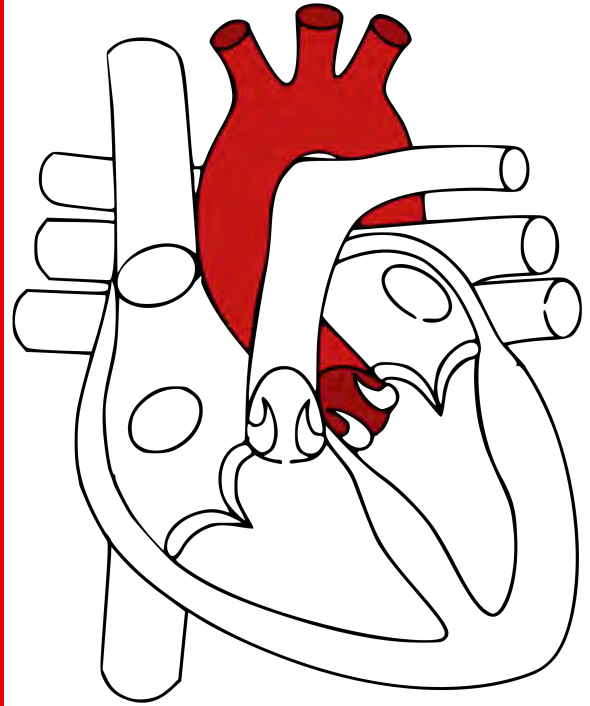

aorta



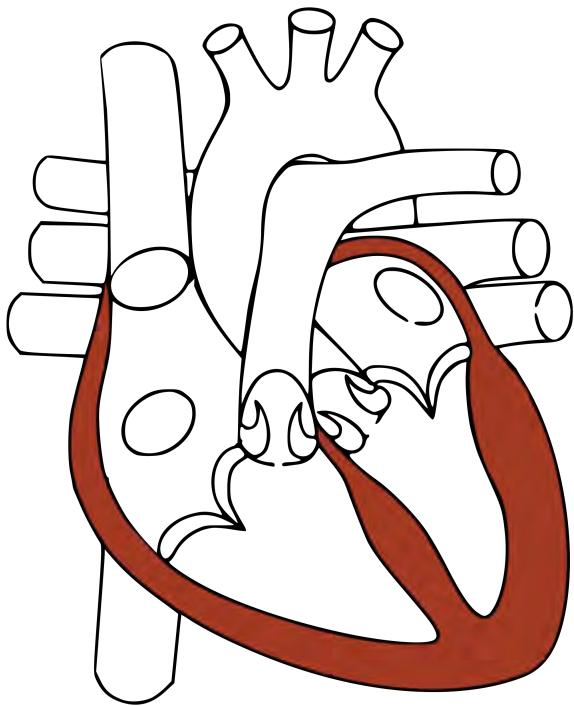

heart muscle



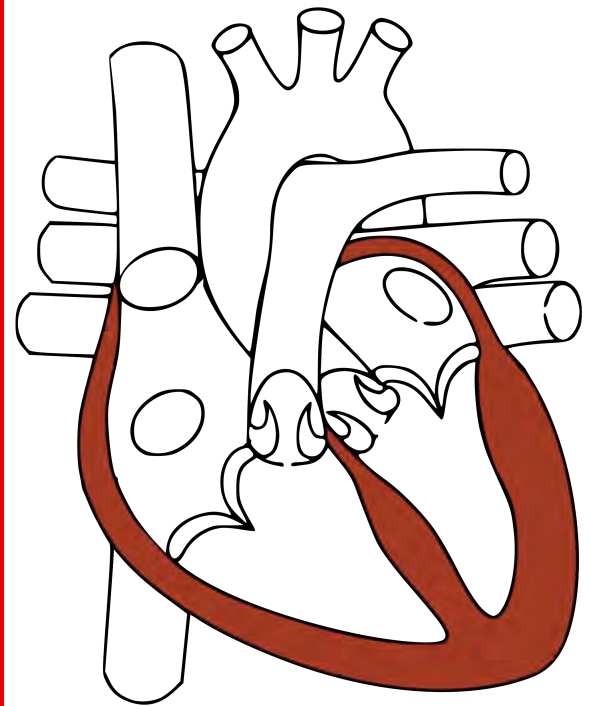

heart muscle