das Skelett



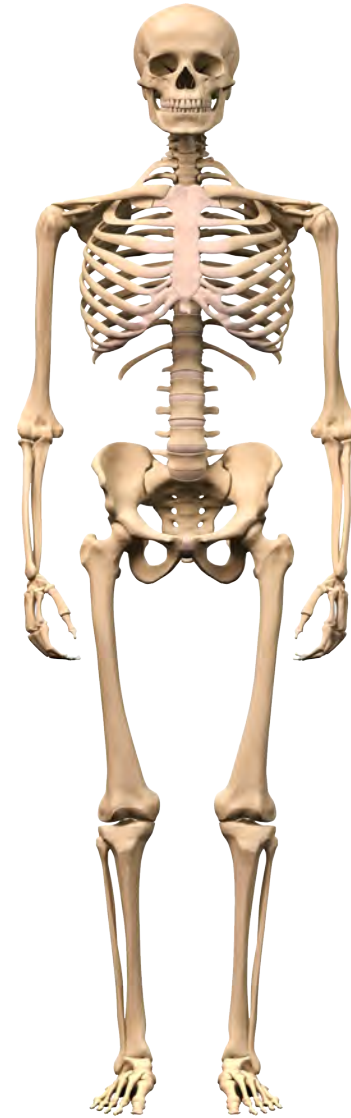

das Skelett



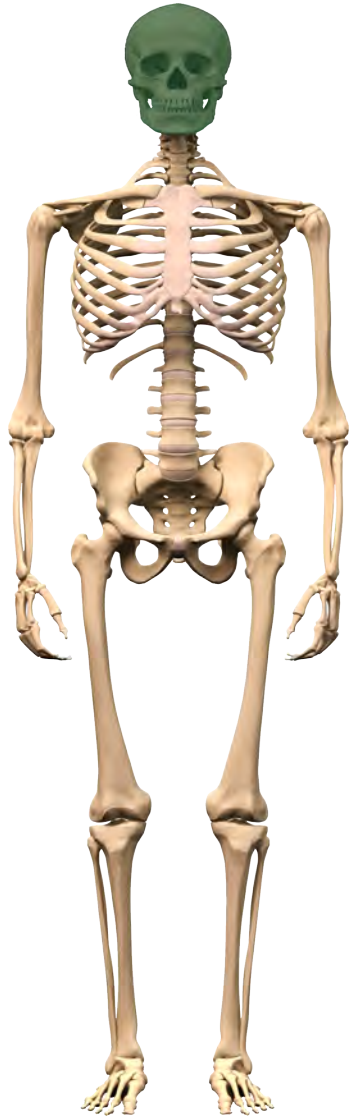

der Schädel



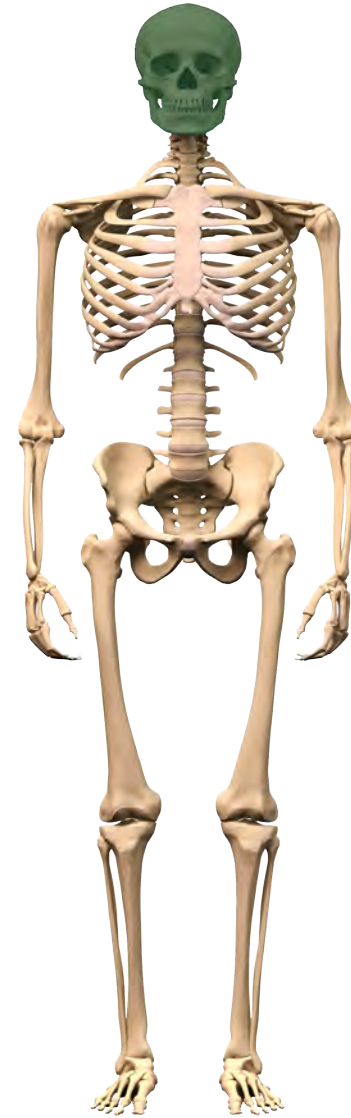

der Schädel



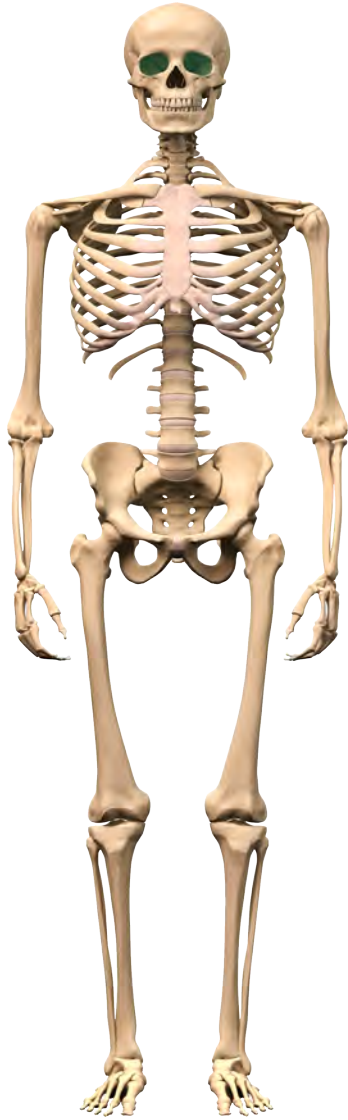

die Augenhöhlen



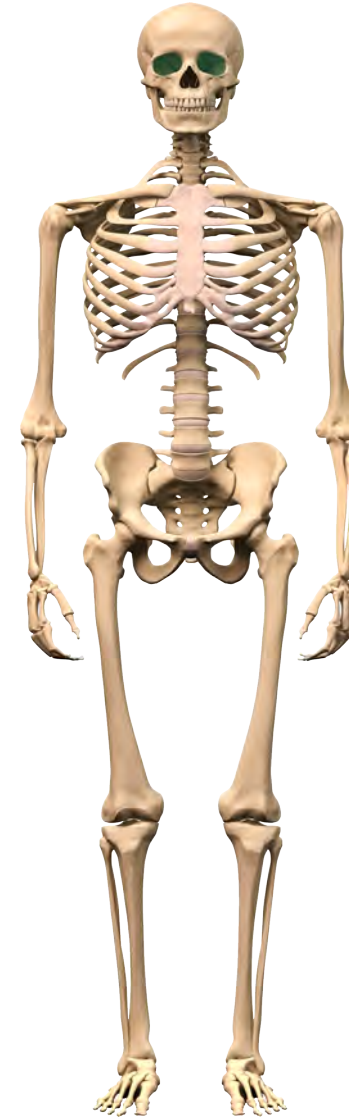

die Augenhöhlen



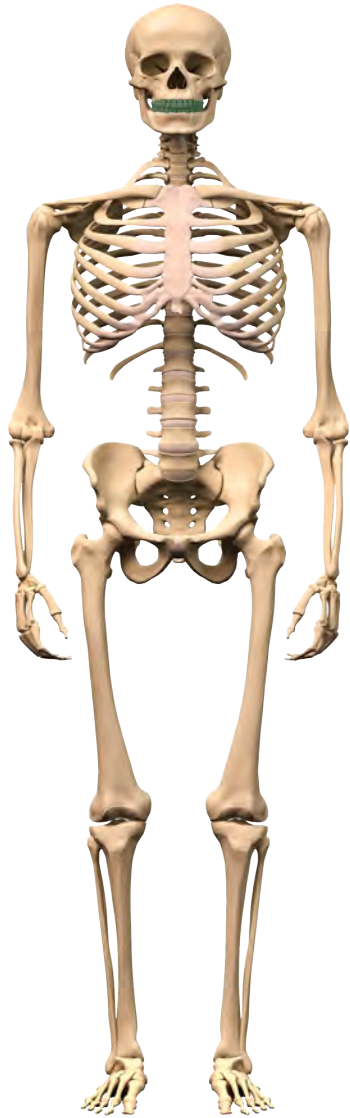

die Zähne



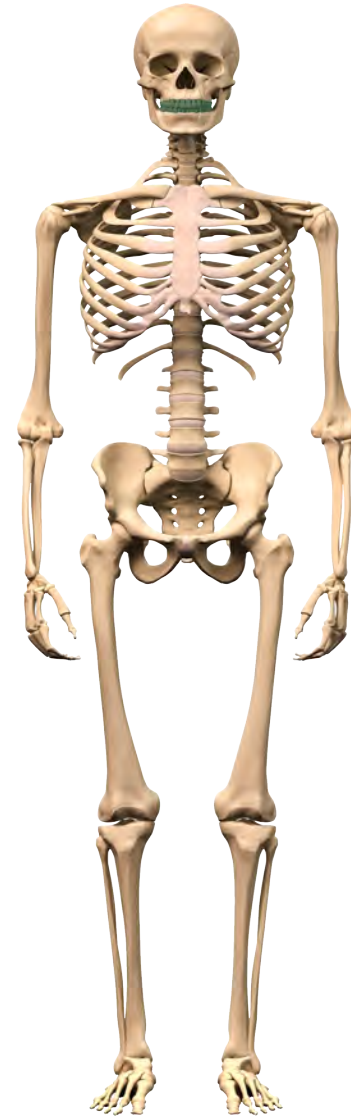

die Zähne



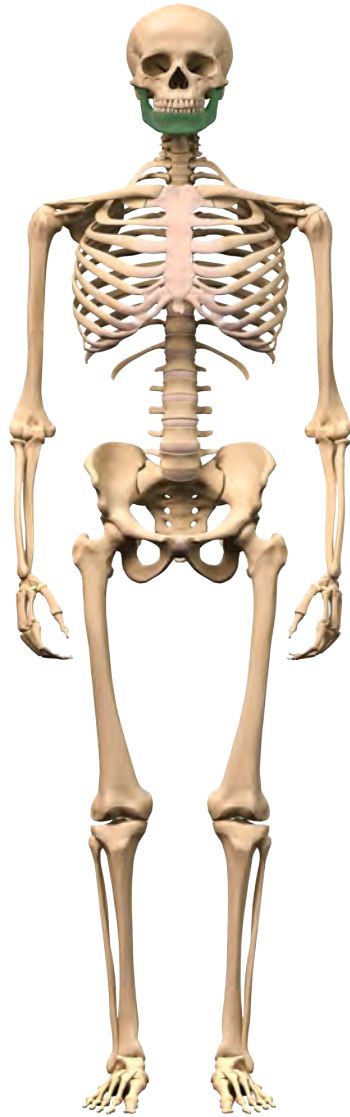

der Unterkiefer



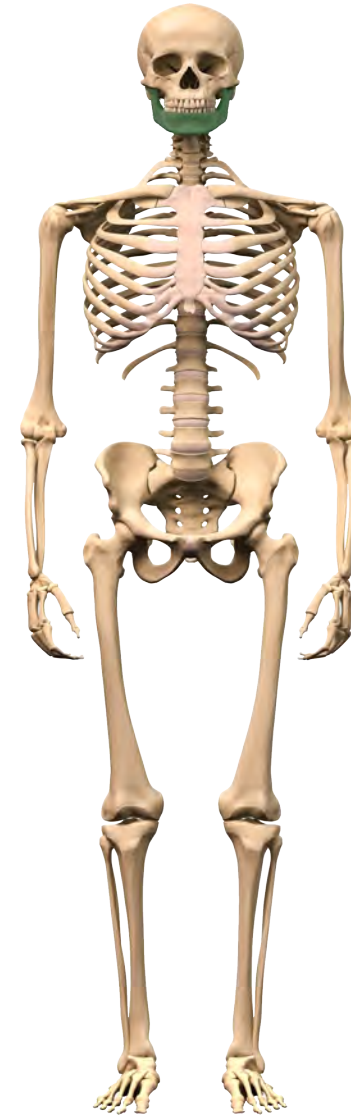

der Unterkiefer



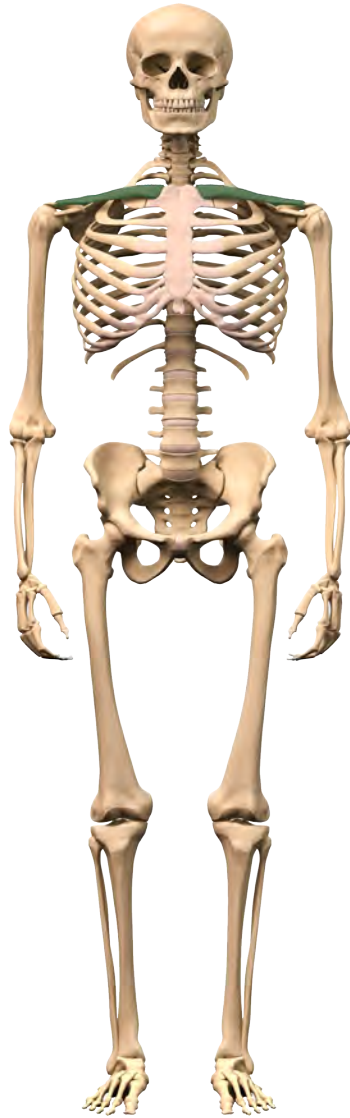

das Schlüsselbein



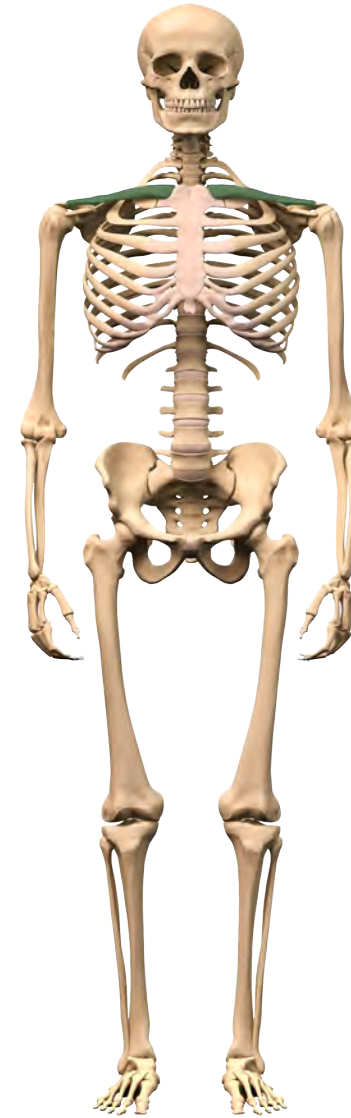

das Schlüsselbein



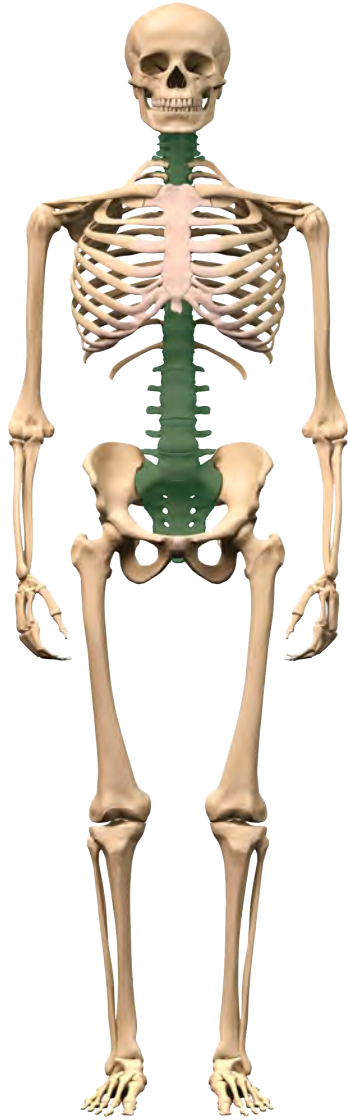

die Wirbelsäule



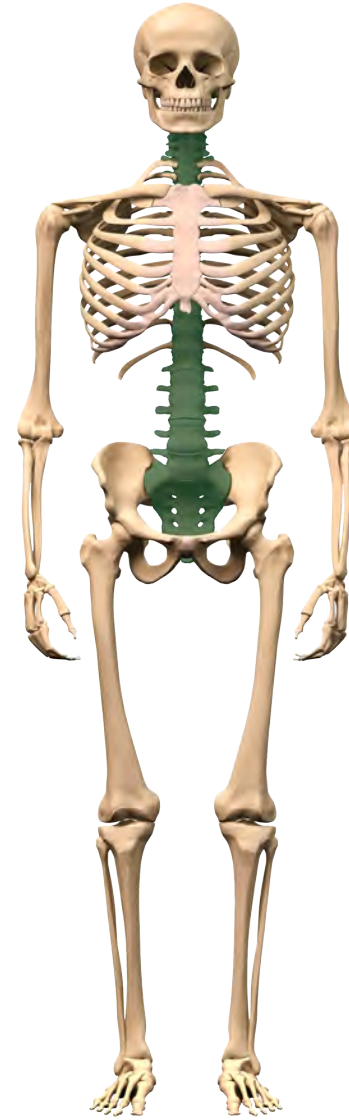

die Wirbelsäule

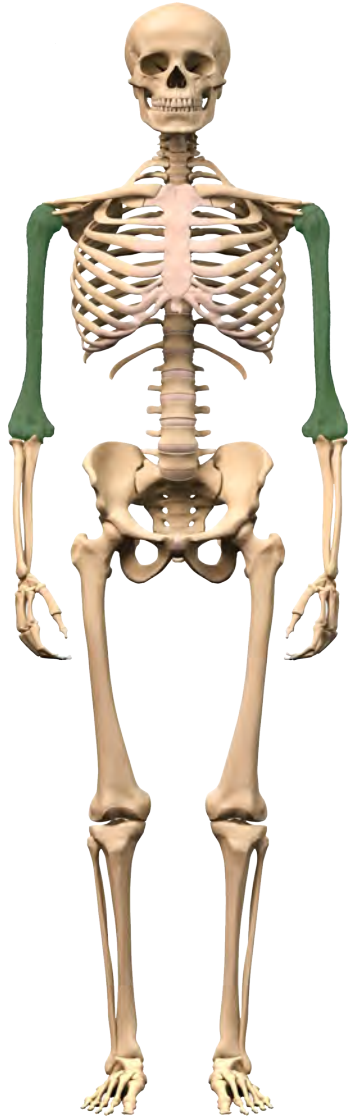

der Oberarmknochen

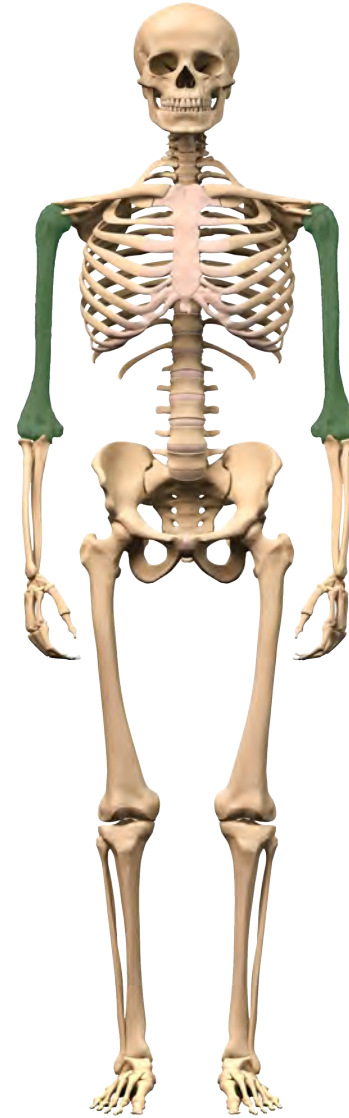

der Oberarmknochen

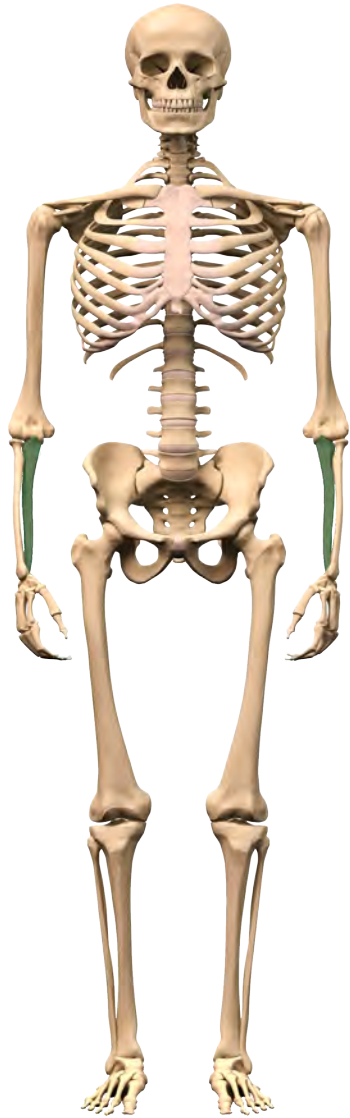

die Elle



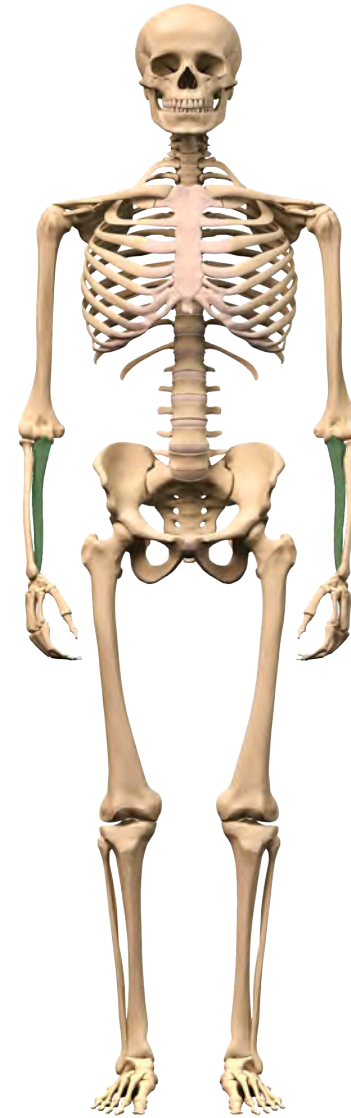

die Elle



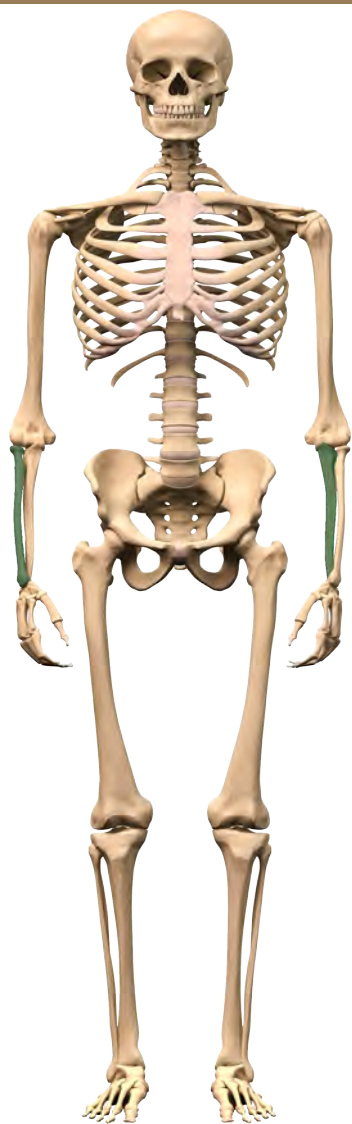

die Speiche



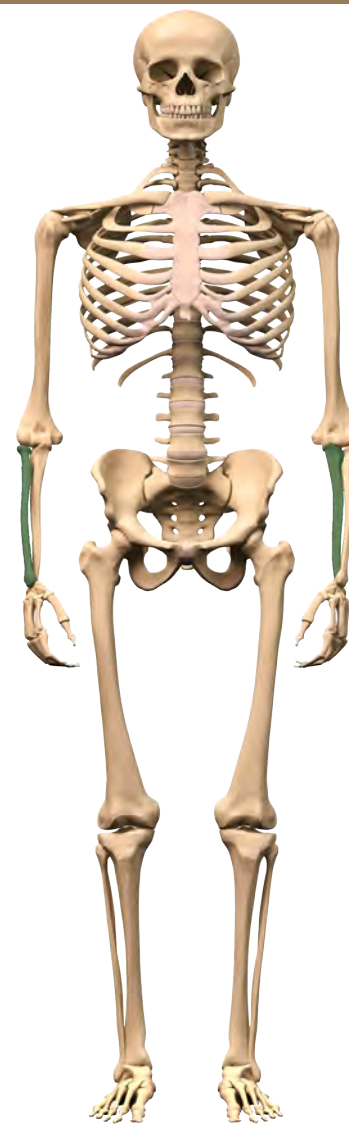

die Speiche



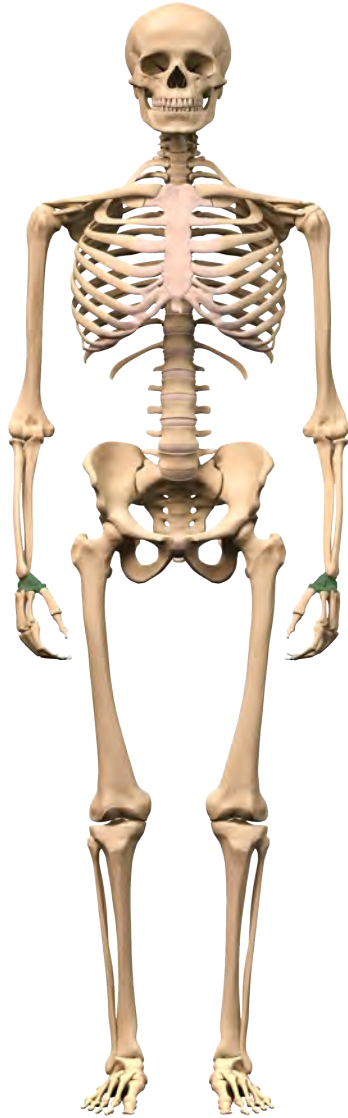

die Handwurzelknochen



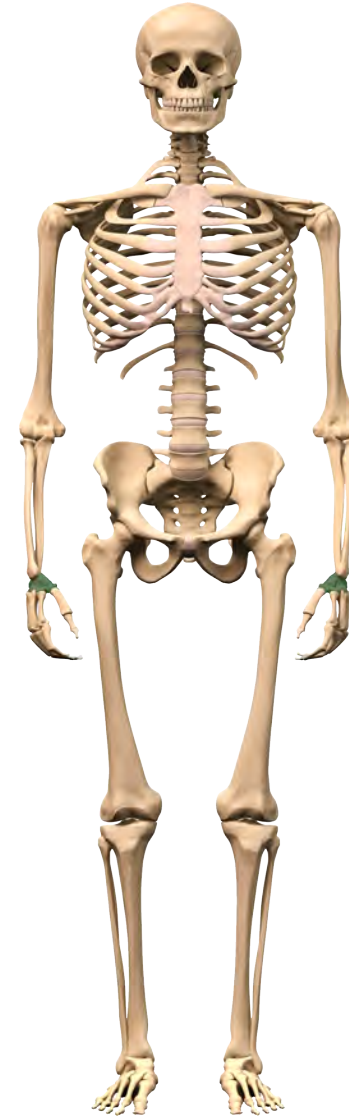

die Handwurzelknochen



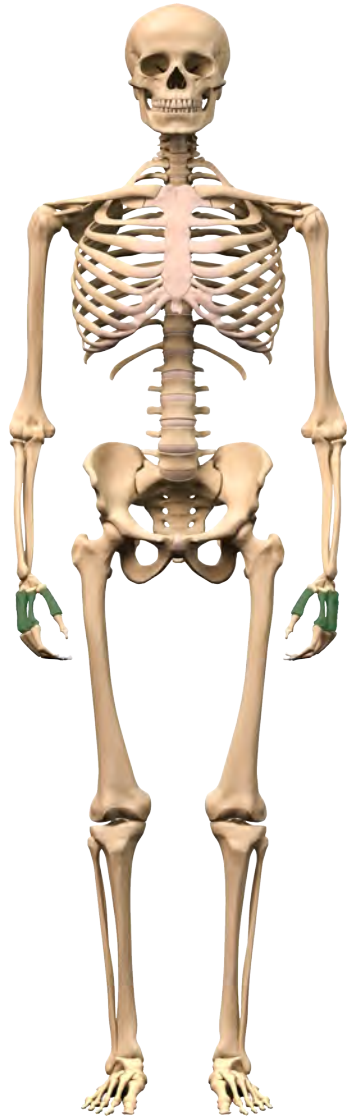

die Mittelhandknochen



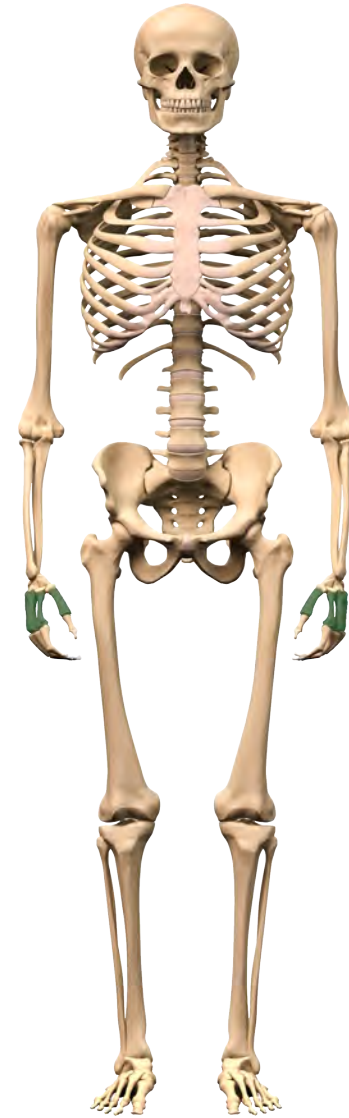

die Mittelhandknochen



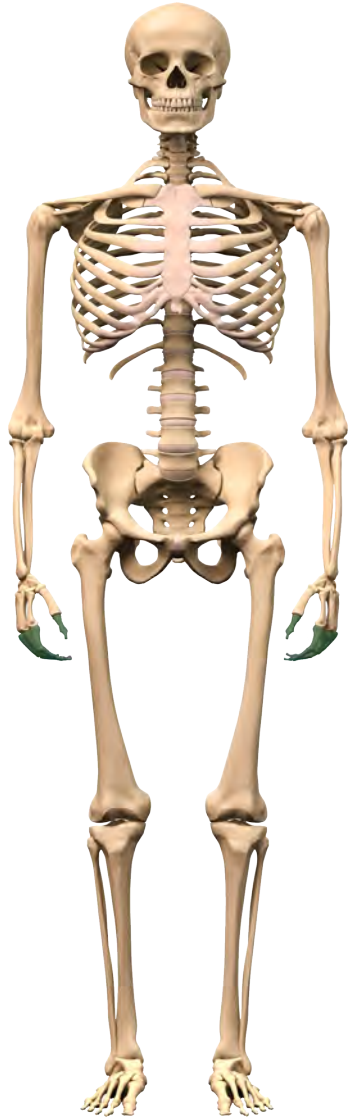

die Fingerknochen



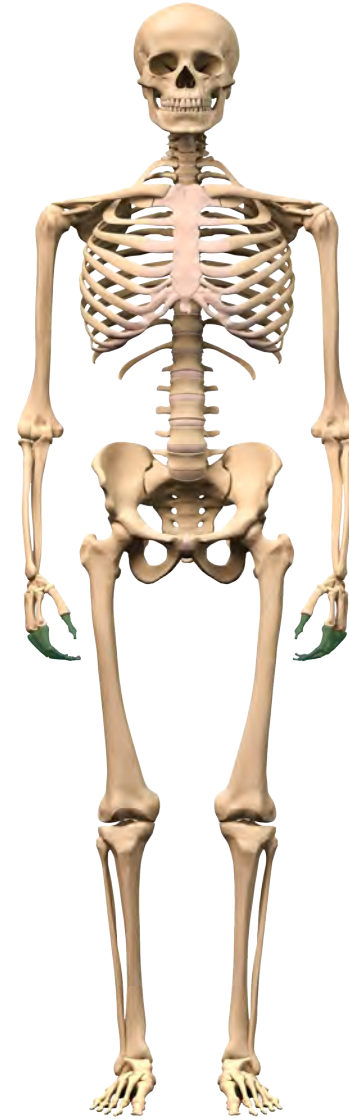

die Fingerknochen



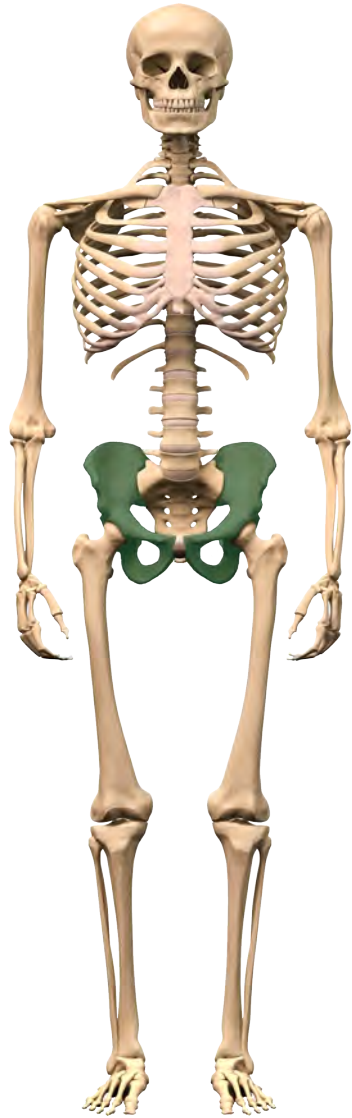

das Becken



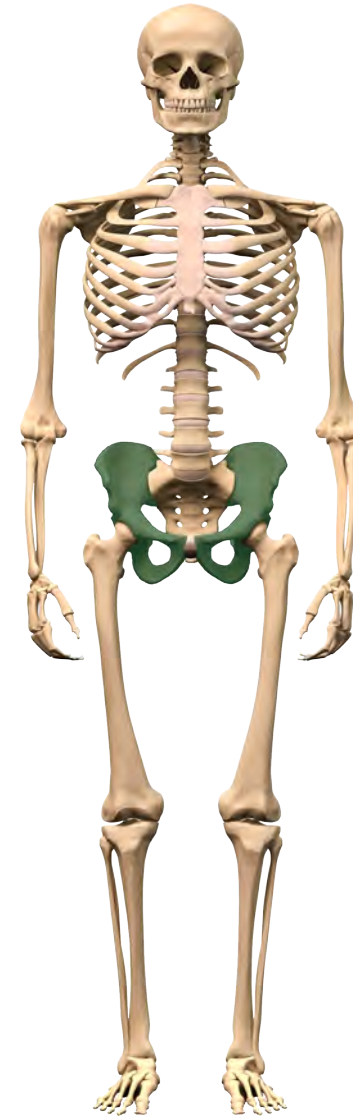

das Becken



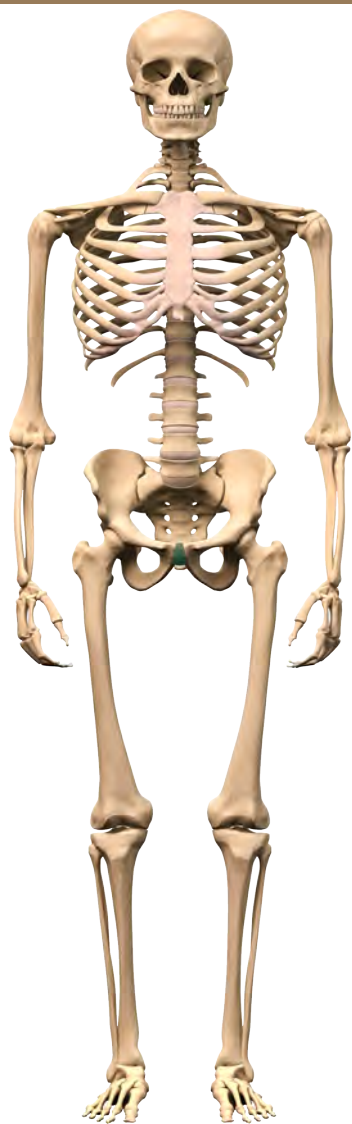

die Schambeinfuge



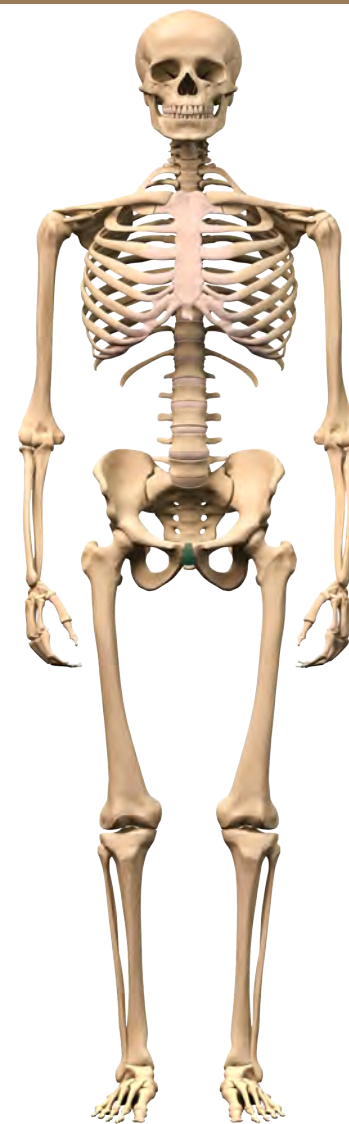

die Schambeinfuge

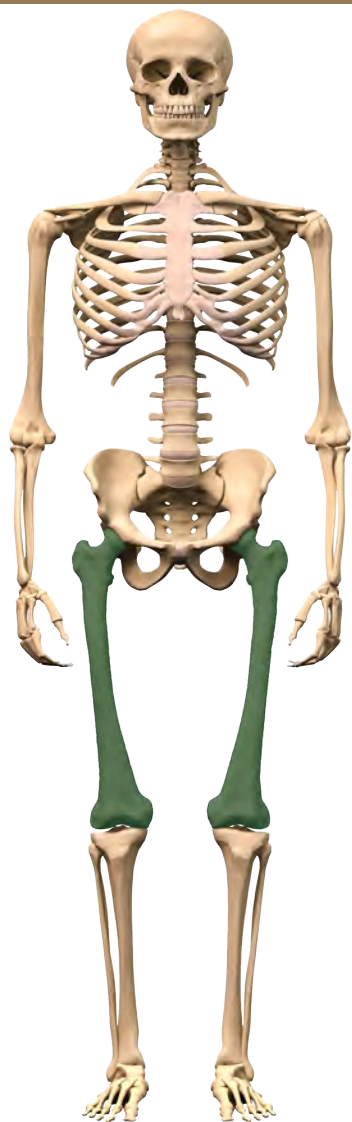

die Oberschenkelknochen



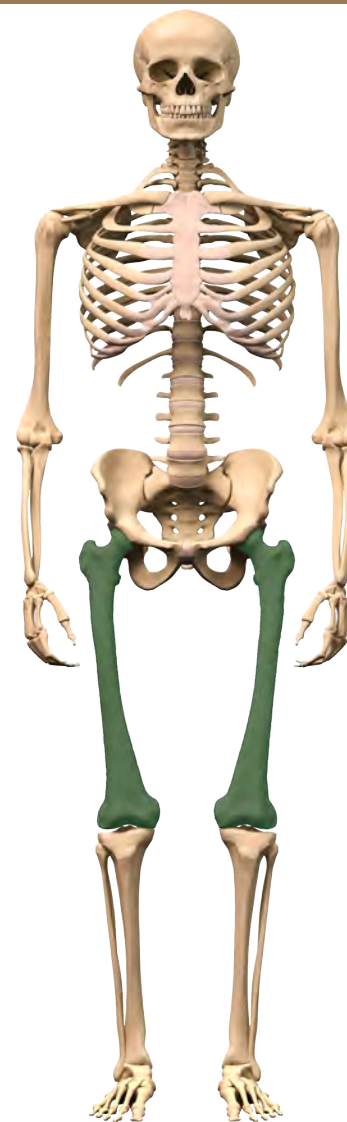

die Oberschenkelknochen

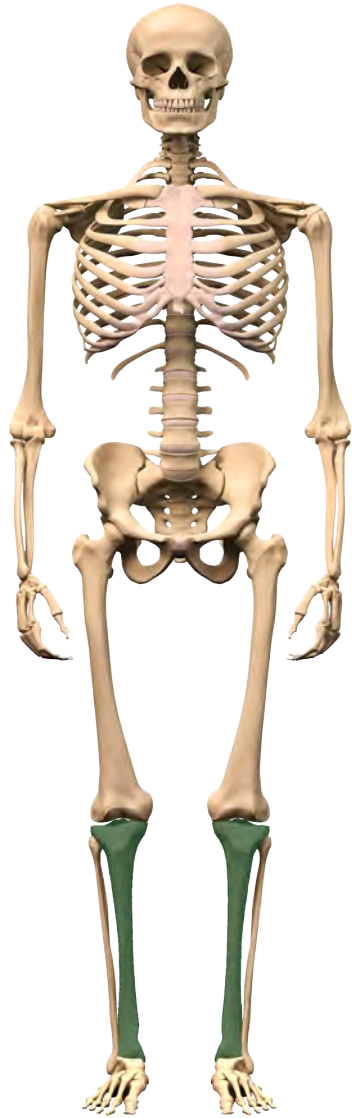

das Schienbein



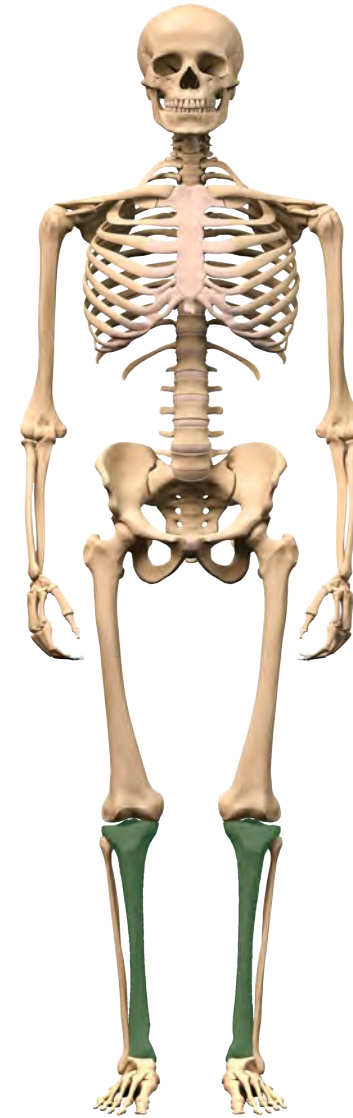

das Schienbein



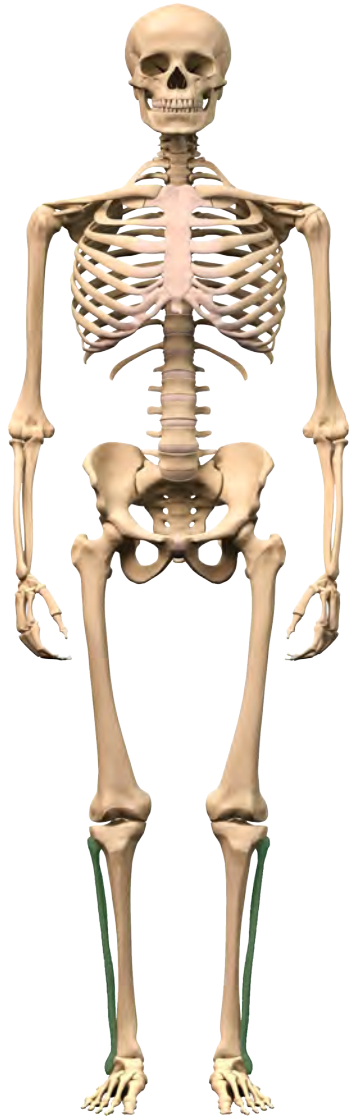

das Wadenbein



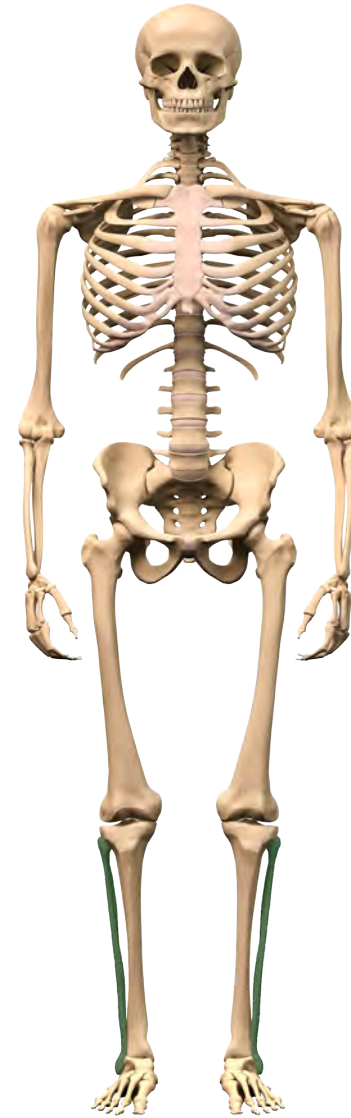

das Wadenbein



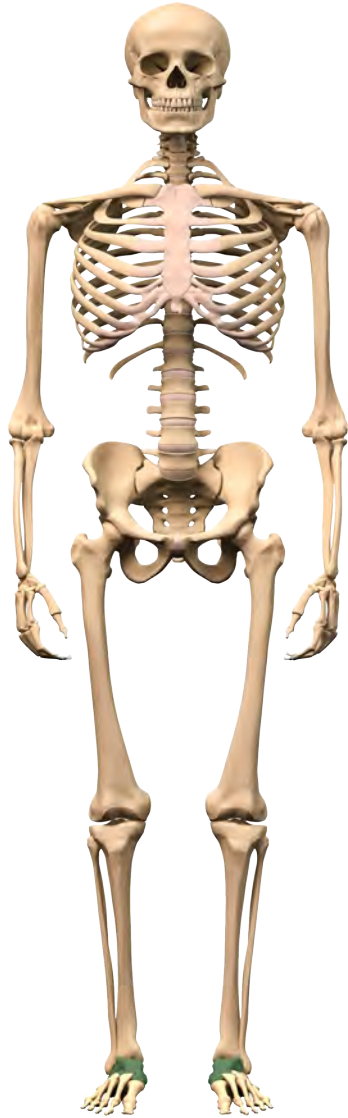

die Fußwurzelknochen



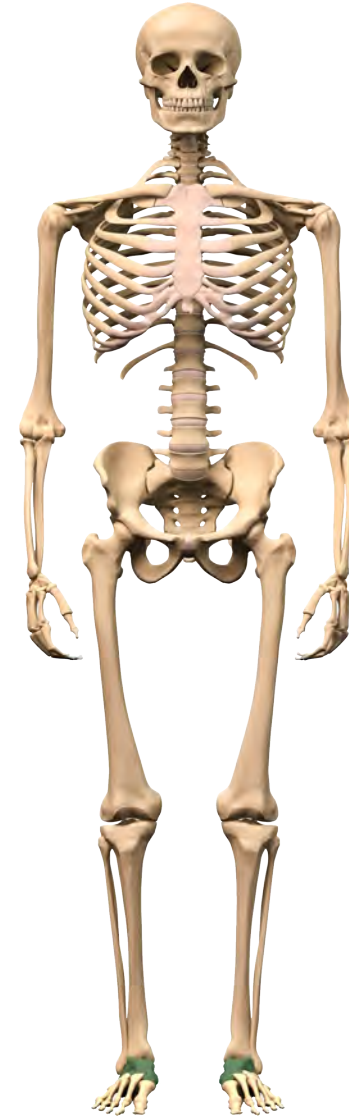

die Fußwurzelknochen



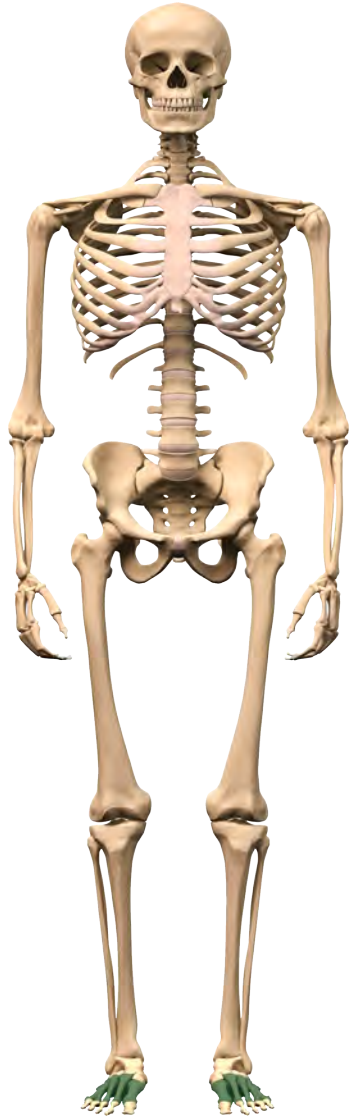

die Mittelfußknochen



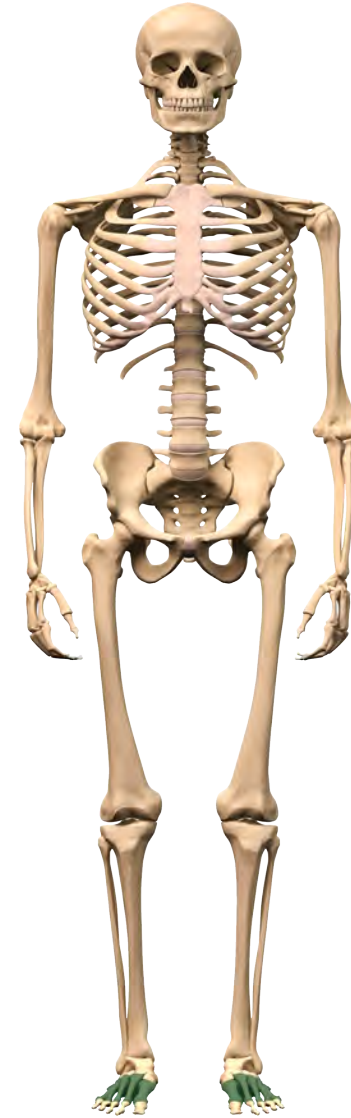

die Mittelfußknochen



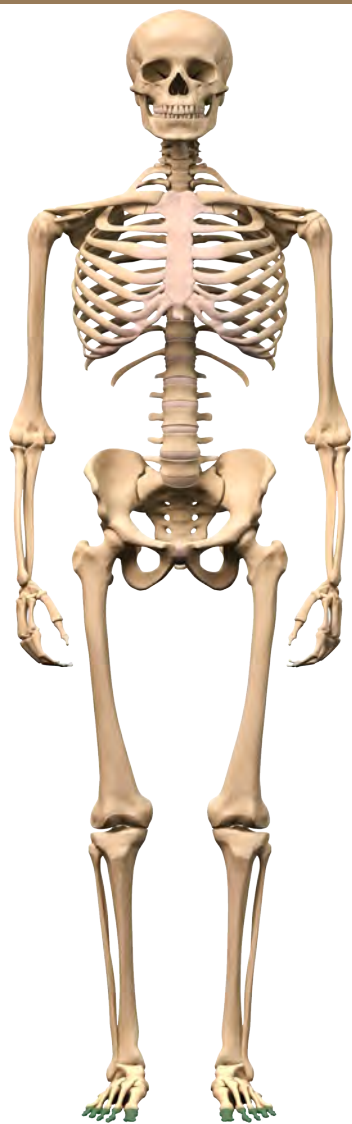

die Zehenknochen



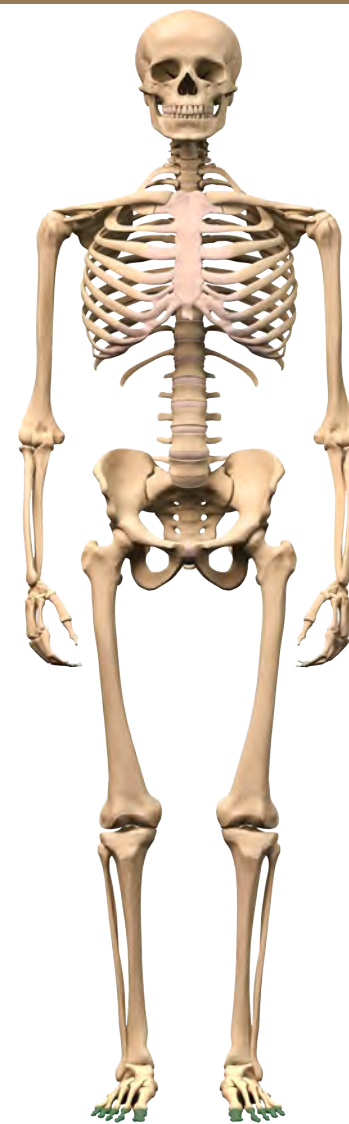

die Zehenknochen