huesos de la mano



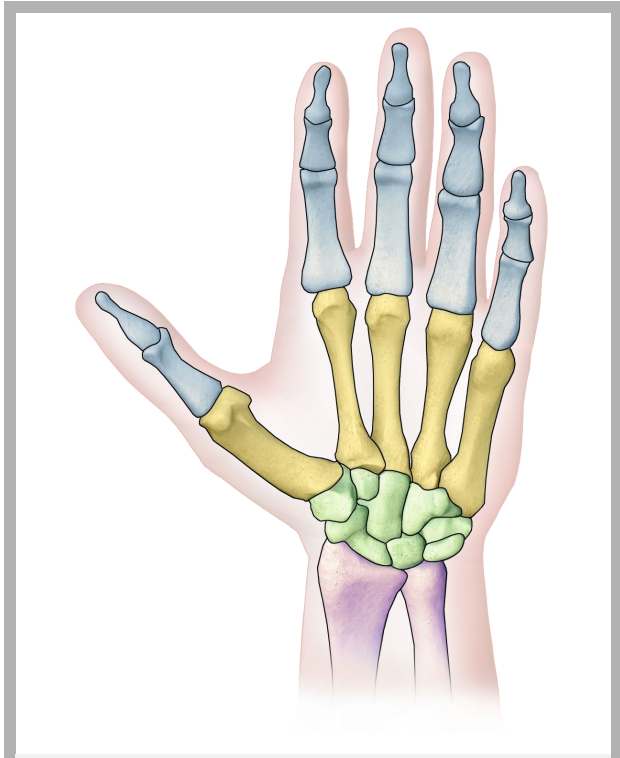

huesos de la mano



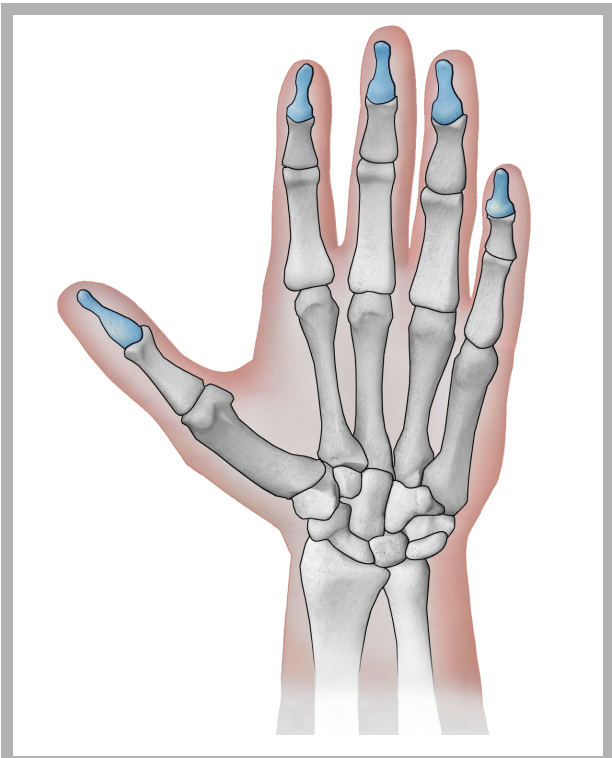

falanges distales



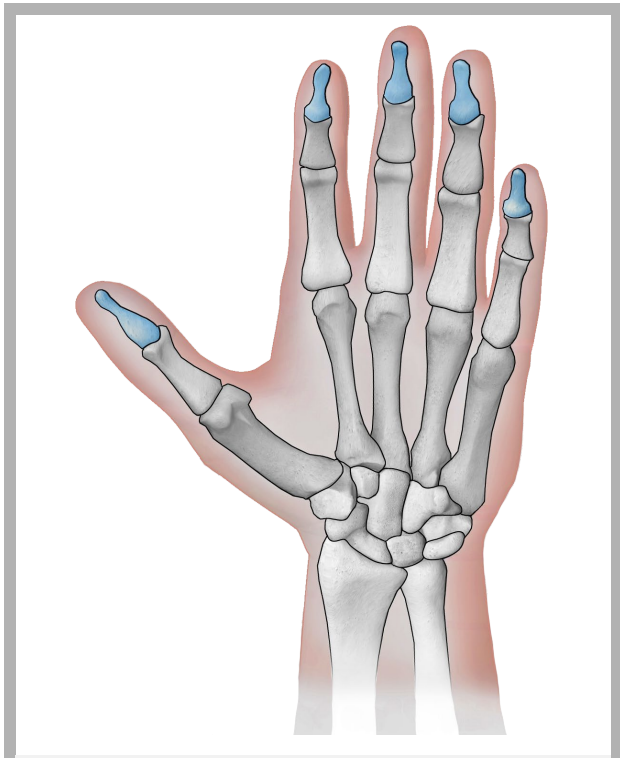

falanges distales



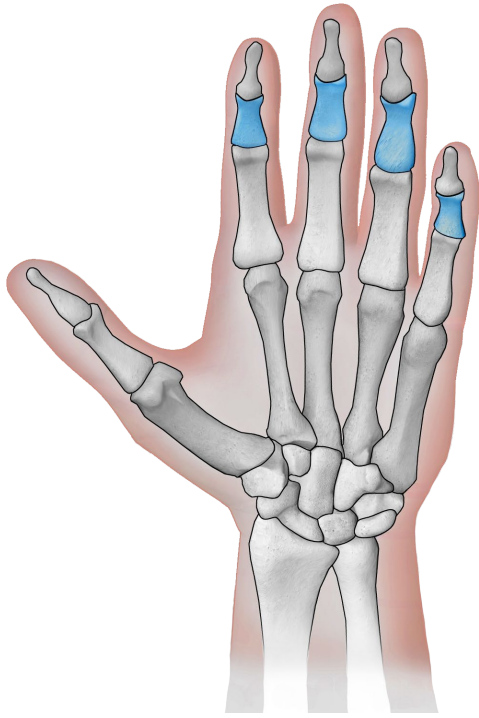

falanges medias



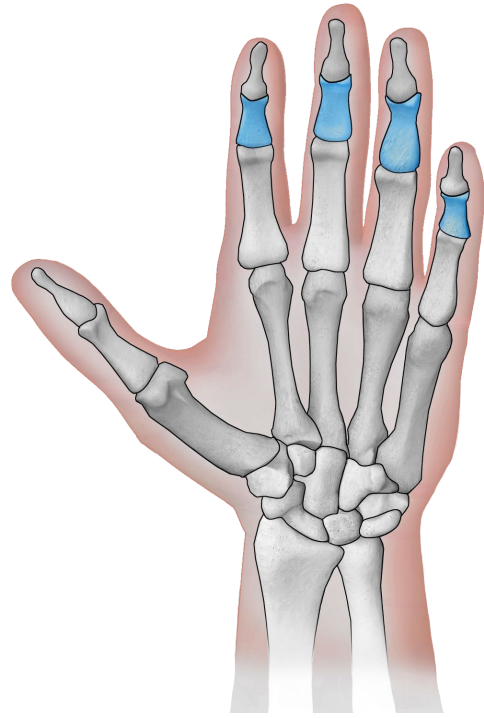

falanges medias



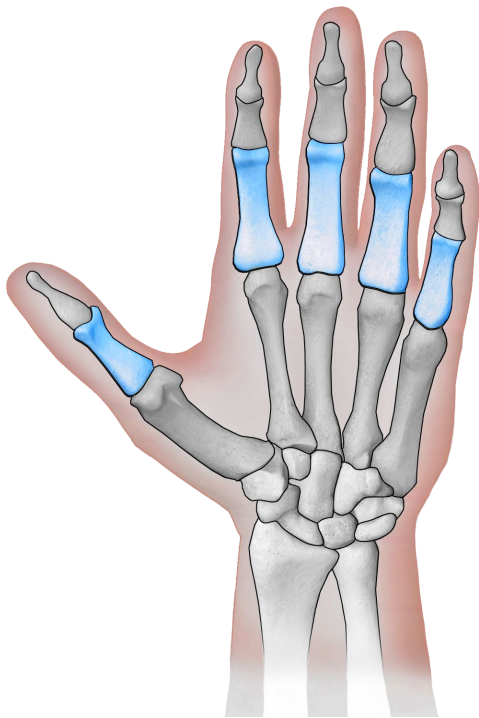

falanges proximales



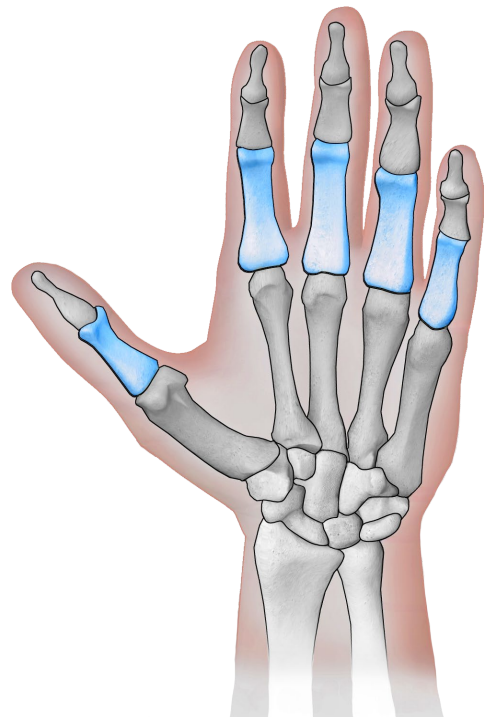

falanges proximales



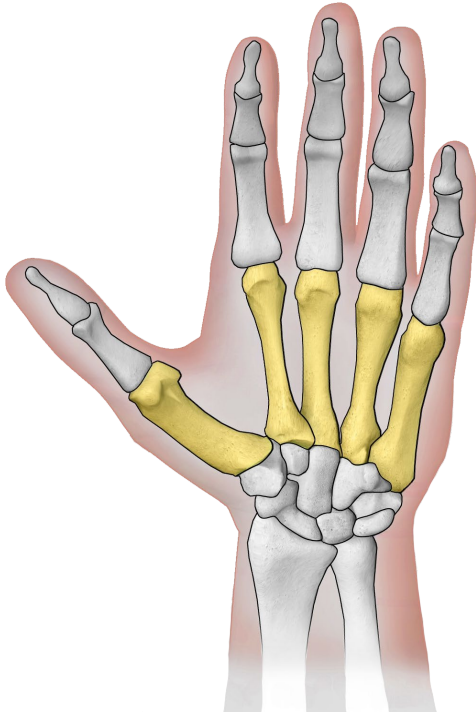

metacarpianos



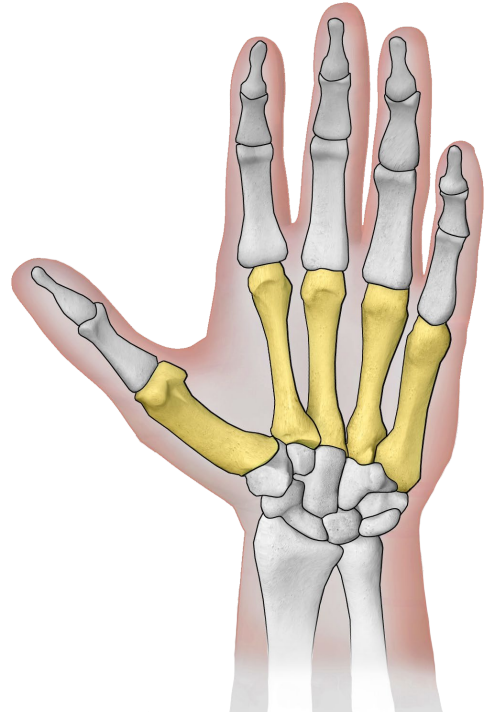

metacarpianos



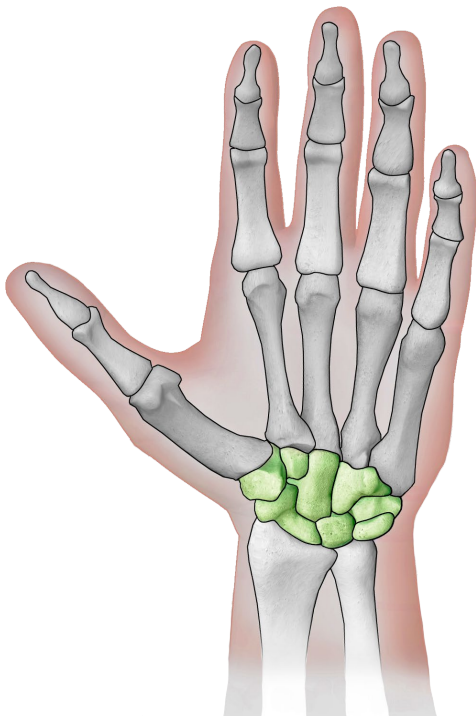

carpianos



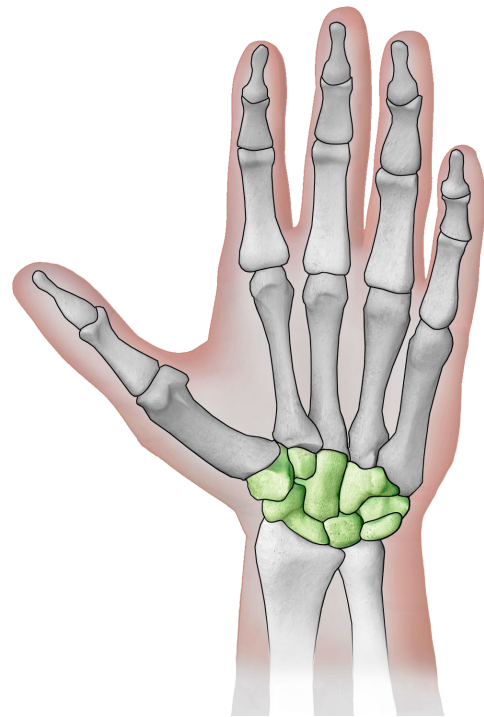

carpianos



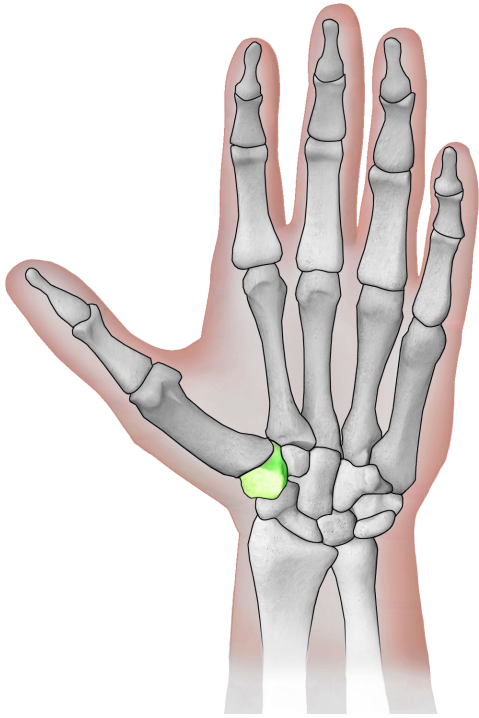

hueso trapezio



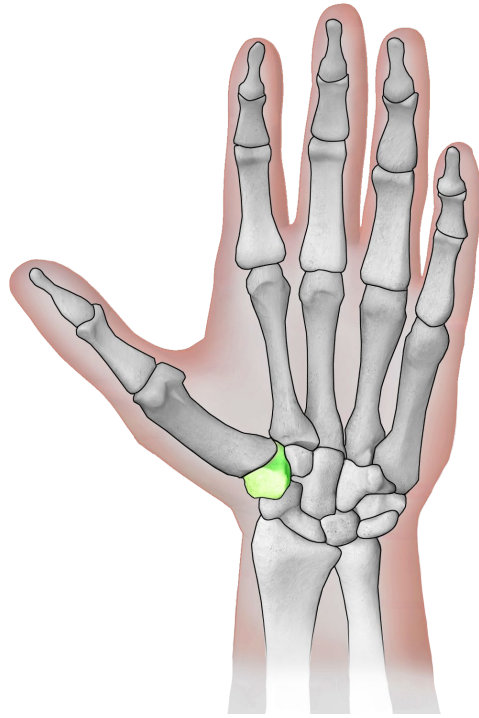

hueso trapezio



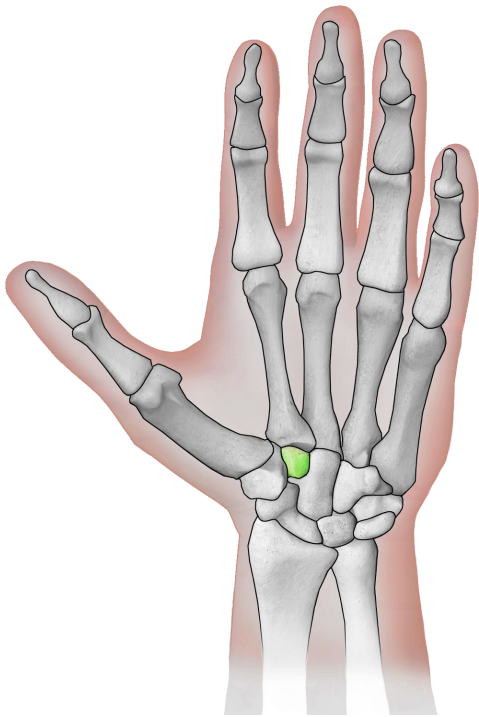

hueso trapezoide



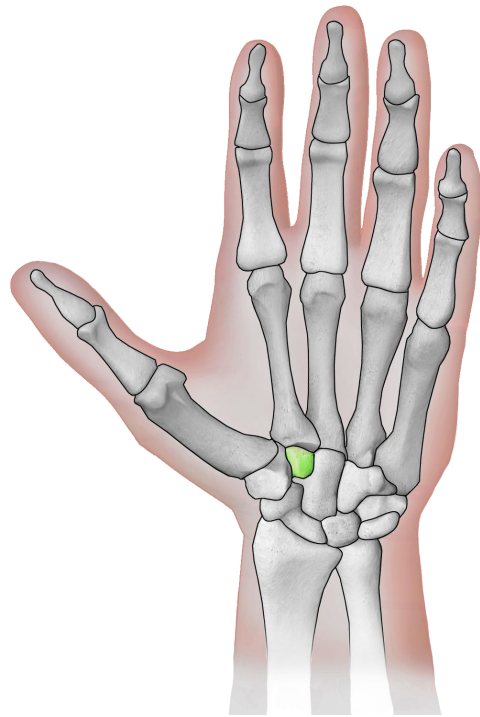

hueso trapezoide



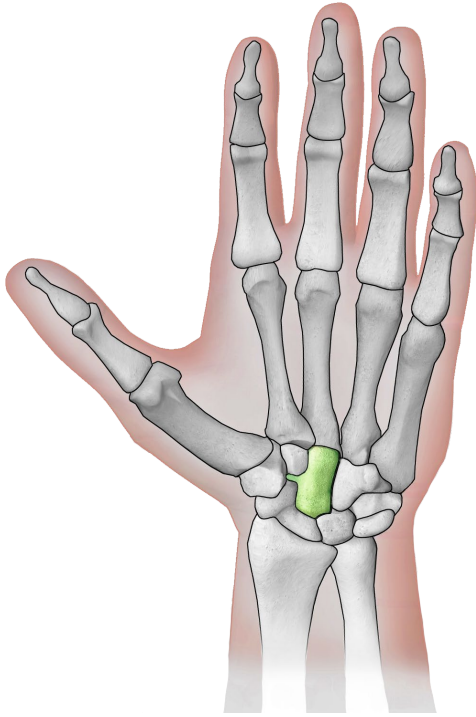

hueso grande



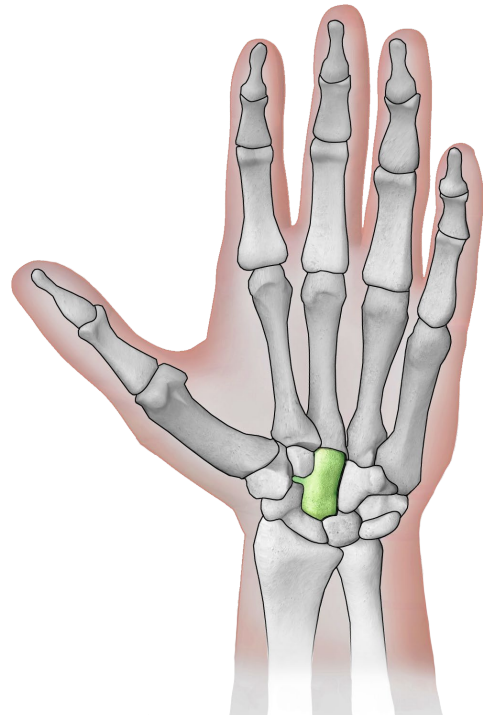

hueso grande



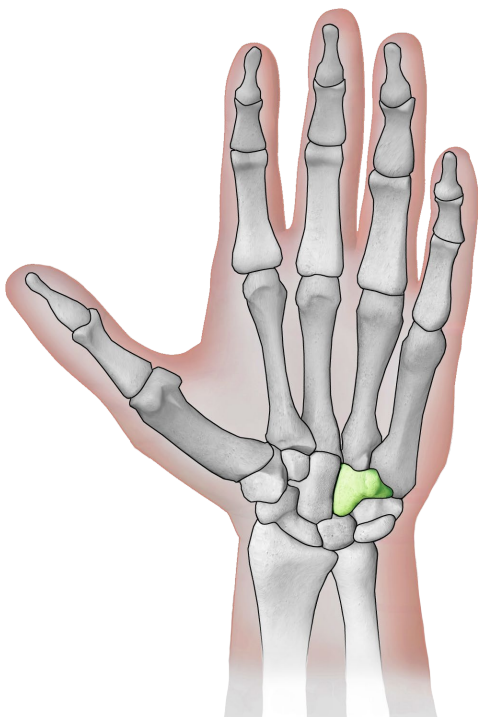

hueso ganchoso



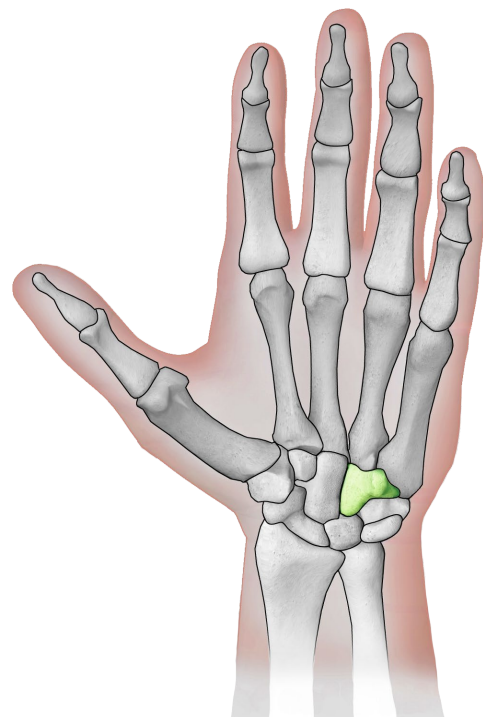

hueso ganchoso



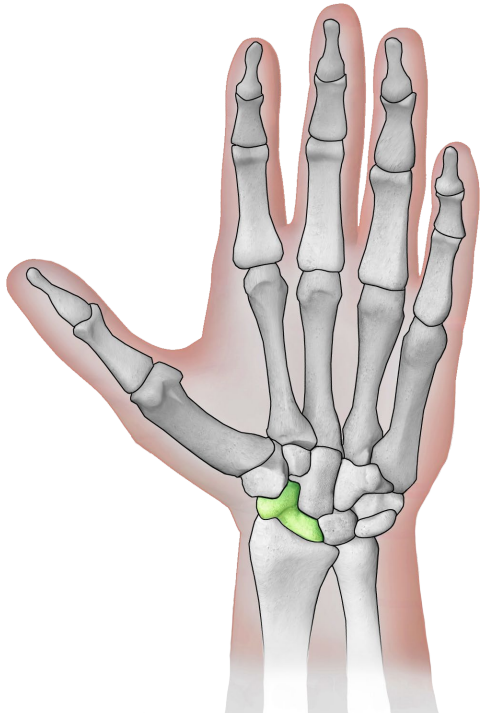

hueso escafoides



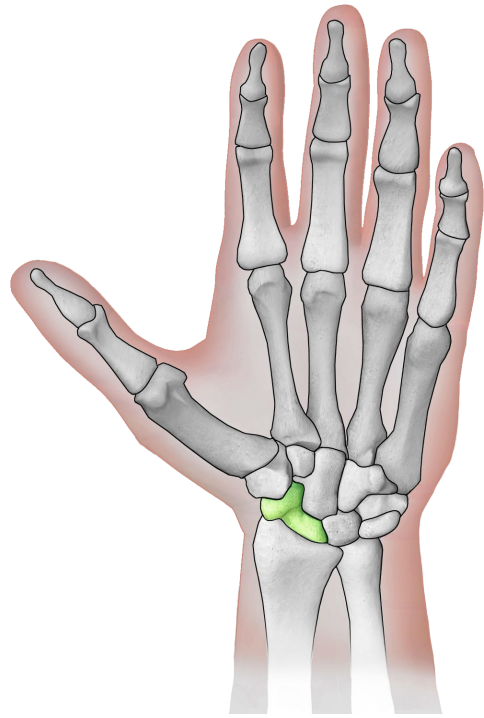

hueso escafoides



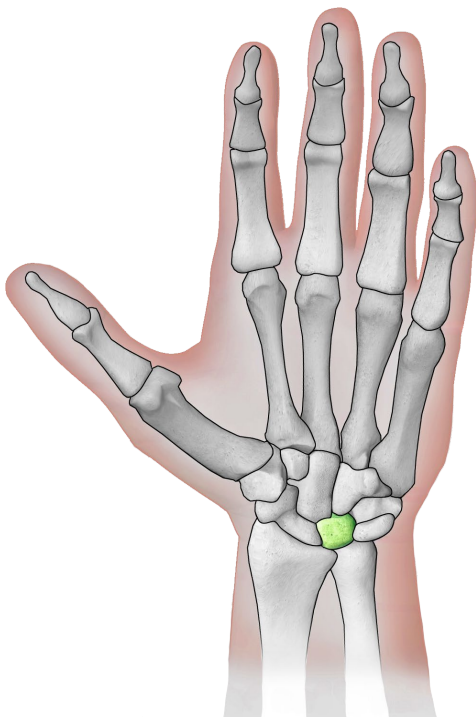

hueso semilunar



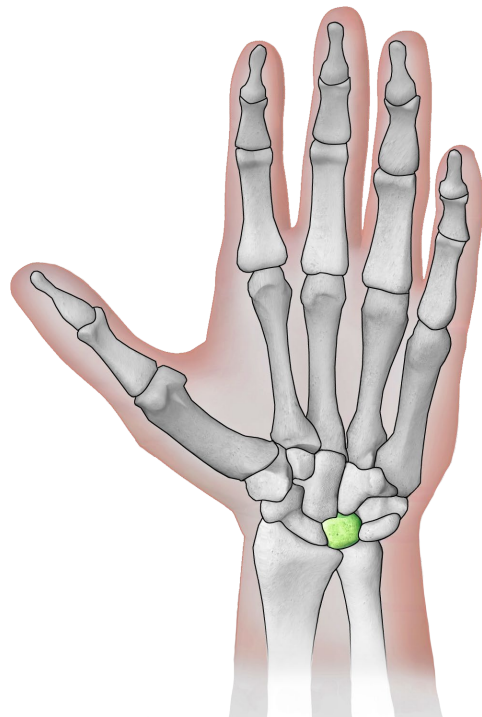

hueso semilunar



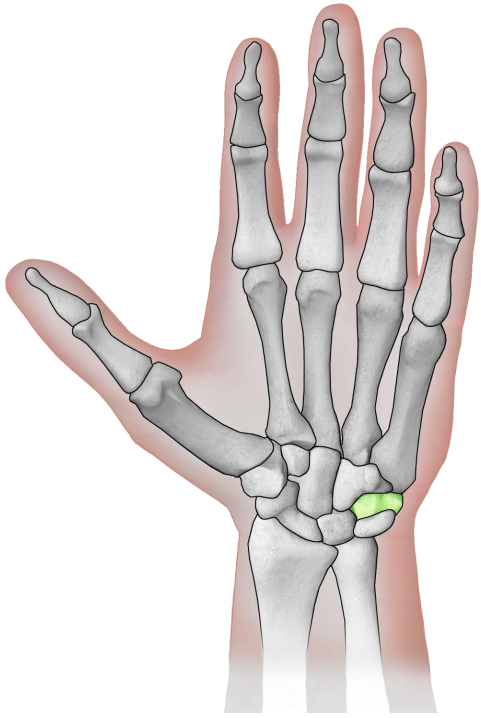

hueso pisiforme



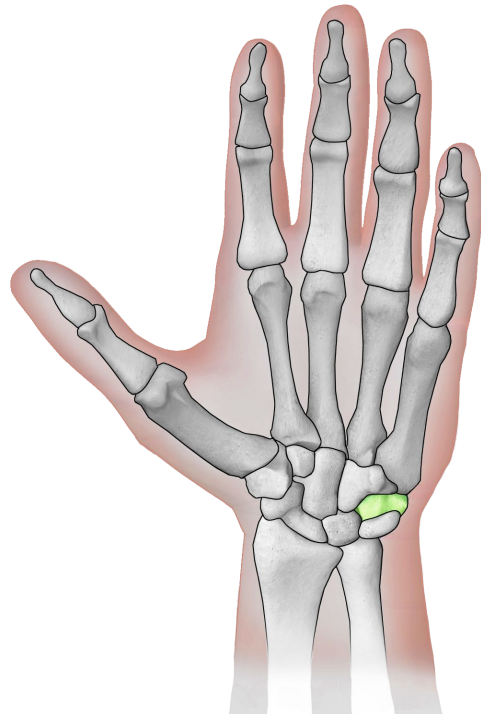

hueso pisiforme



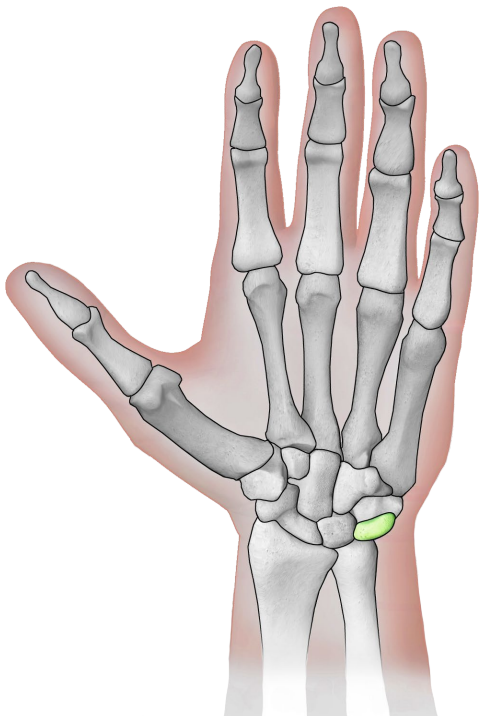

hueso piramidal



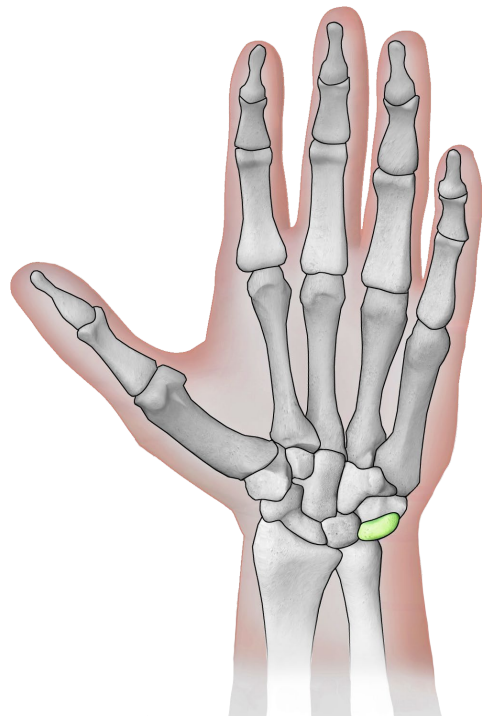

hueso piramidal



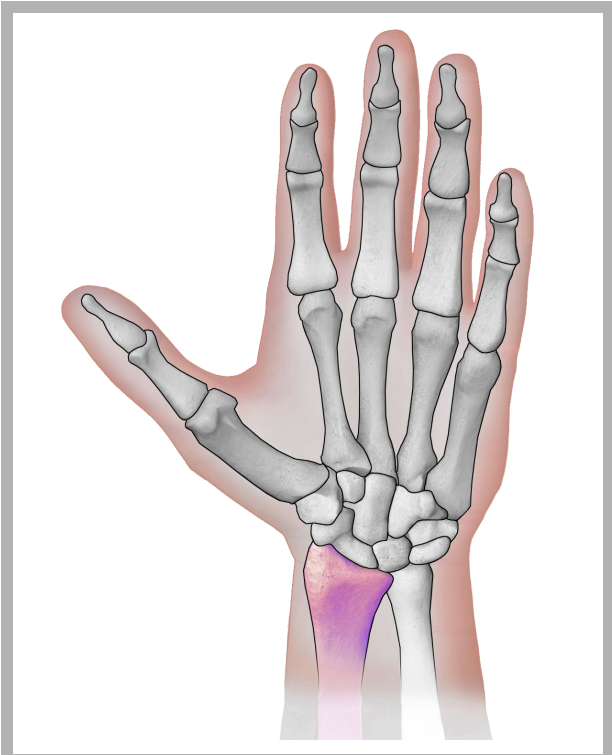

radio



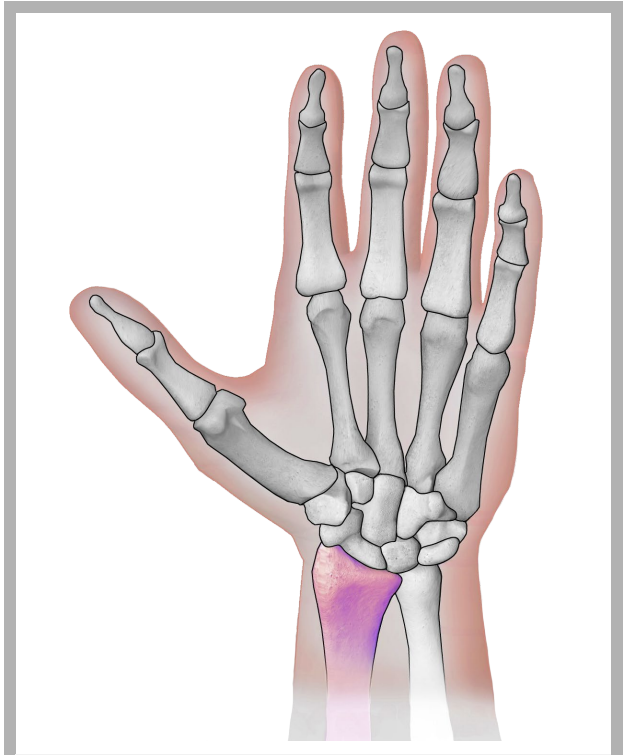

radio



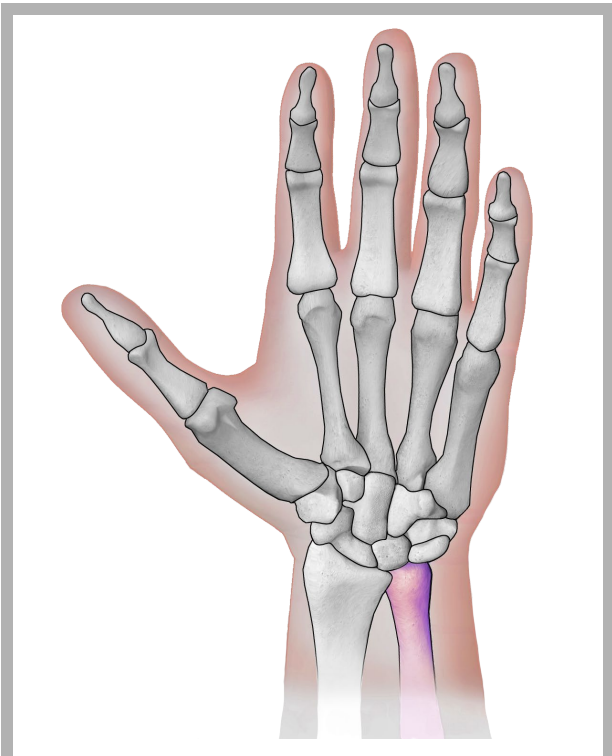

cúbito



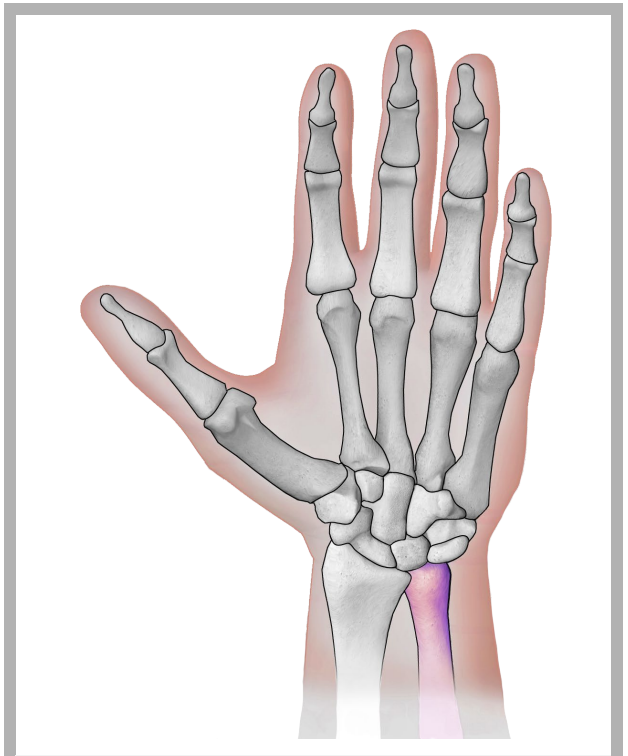

cúbito



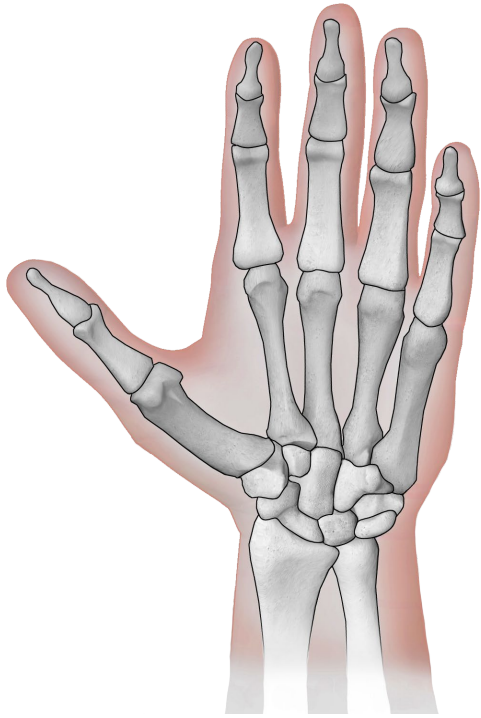

mano con hueso
(blanco/negro)



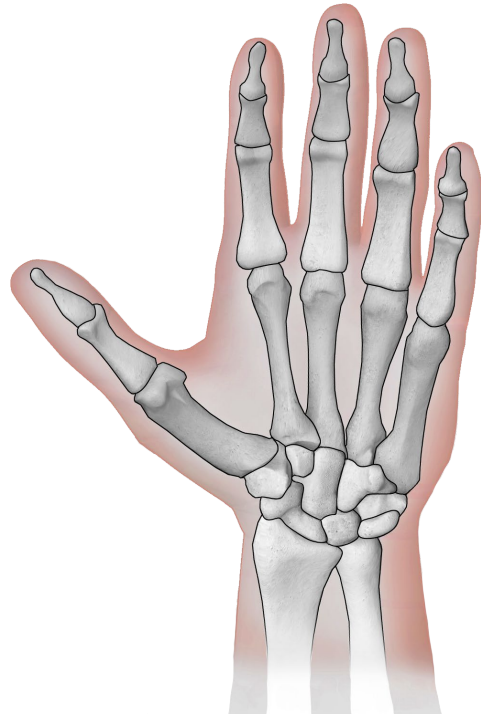

mano con hueso
(blanco/negro)



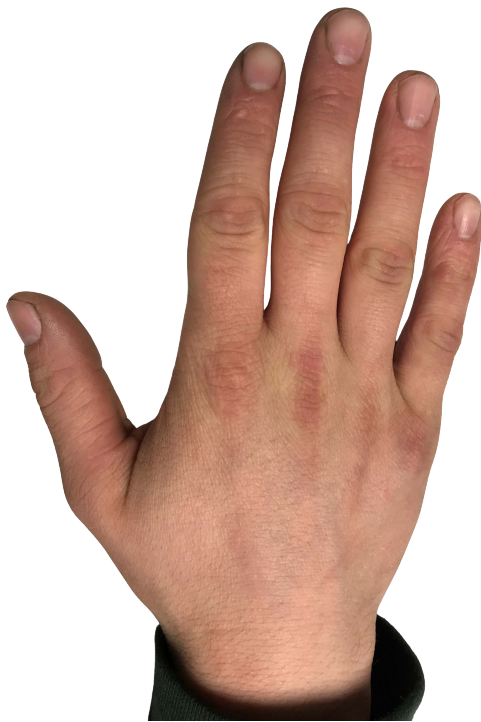

mano de un
adolescente



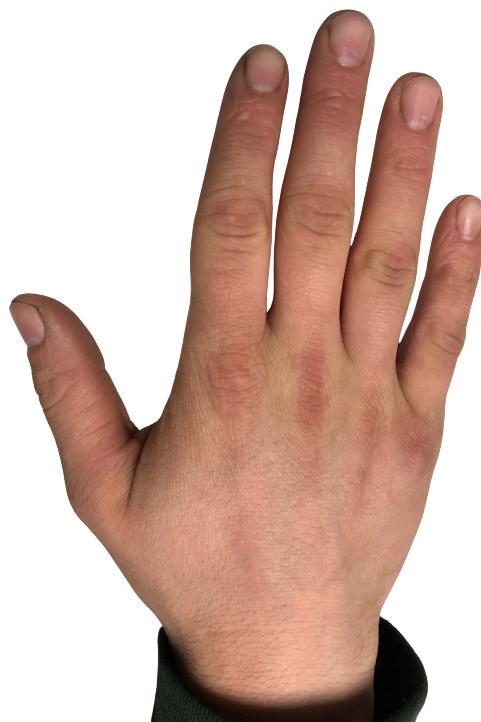

mano de un
adolescente

Quellen

[BruceBlaus](#). When using this image in external sources it can be cited as:
Blausen.com staff (2014). "[Medical gallery of Blausen Medical 2014](#)". WikiJournal of
Medicine 1 (2). DOI:[10.15347/wjm/2014.010](#). ISSN [2002-4436](#)., [Blausen 0440](#)
[HandBones](#), Hand schwarz/weiß eingefärbt, einzelne anatomische Teile farbig drauf
gelegt., [CC BY 3.0](#)

[Eyefive45](#), [Hand of a Teenage Boy](#), Bild gedreht und Hintergrund entfernt, [CC BY-SA 4.0](#)