ear



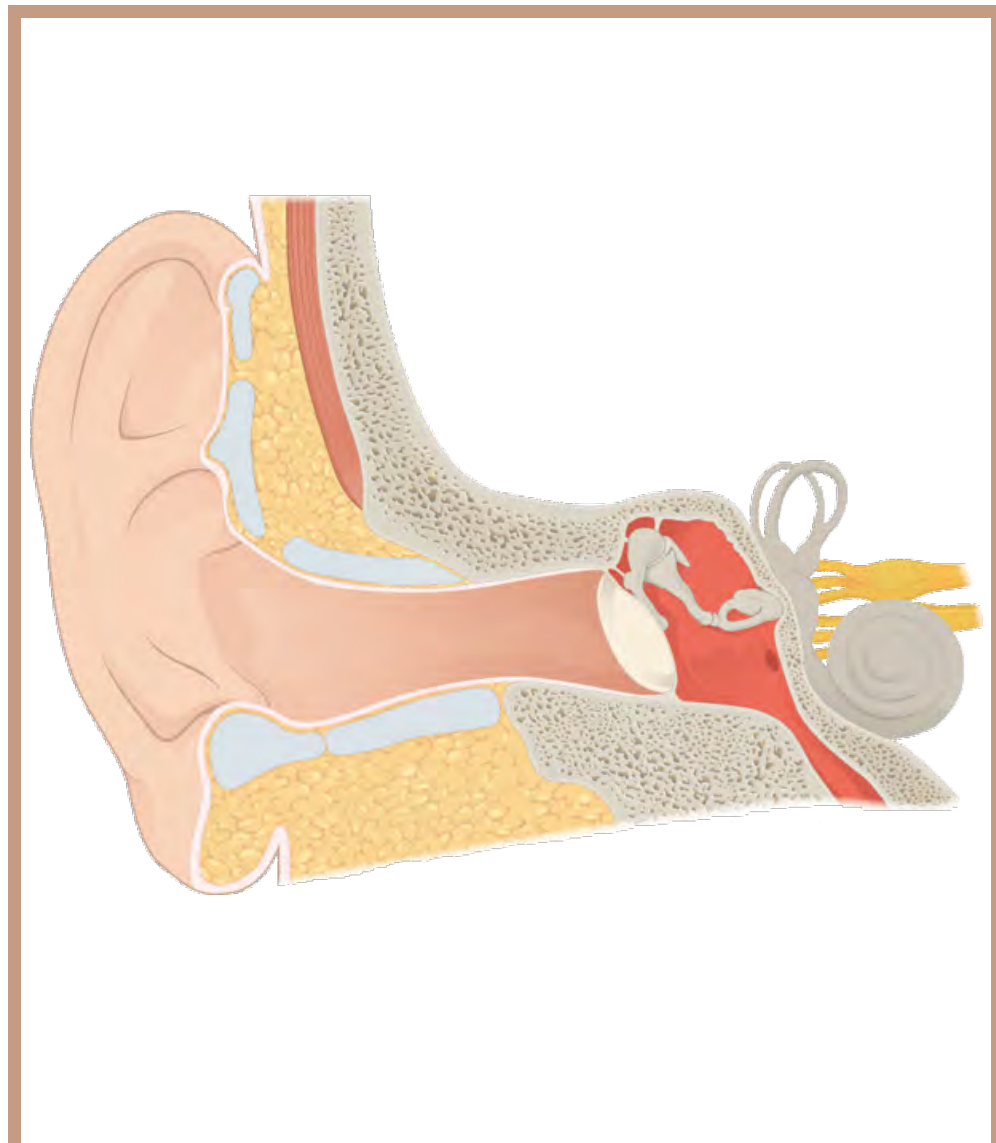

ear



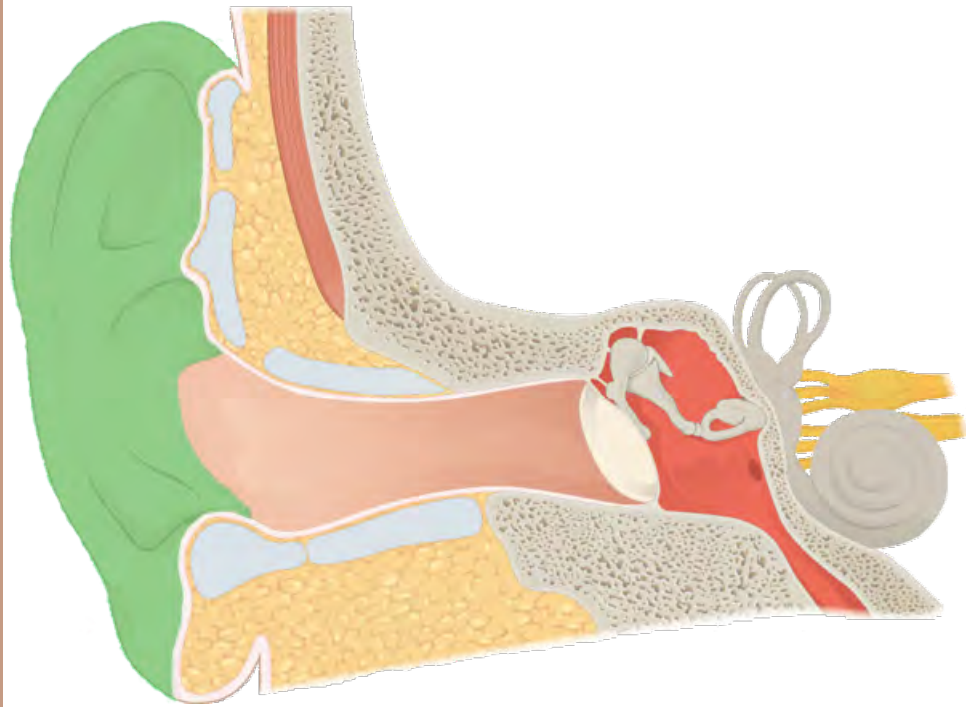

auricle



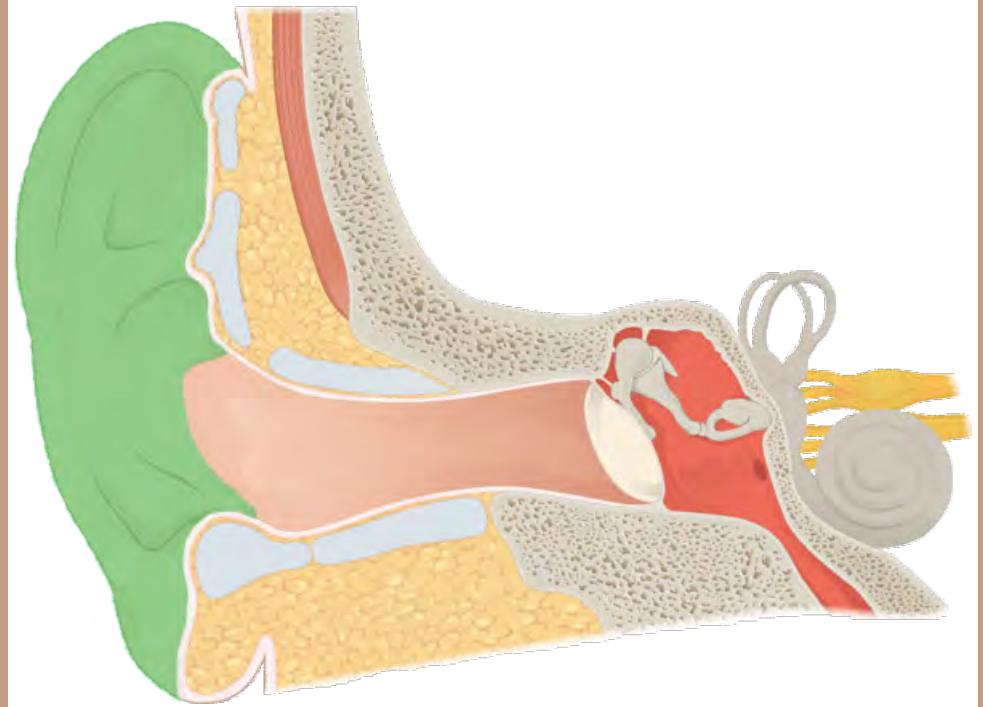

auricle



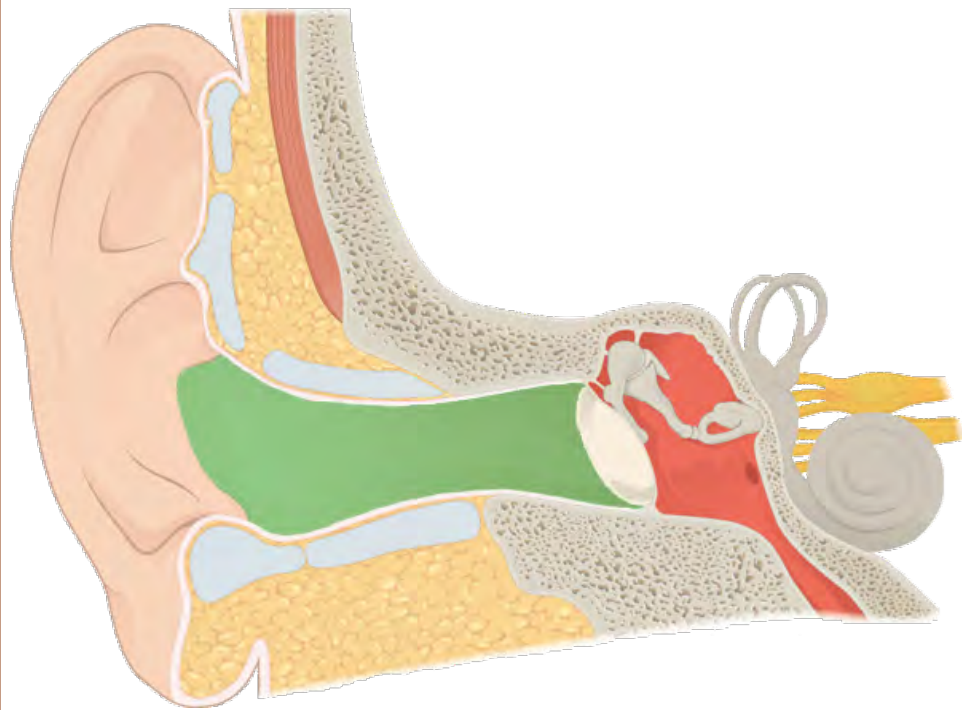

external auditory canal



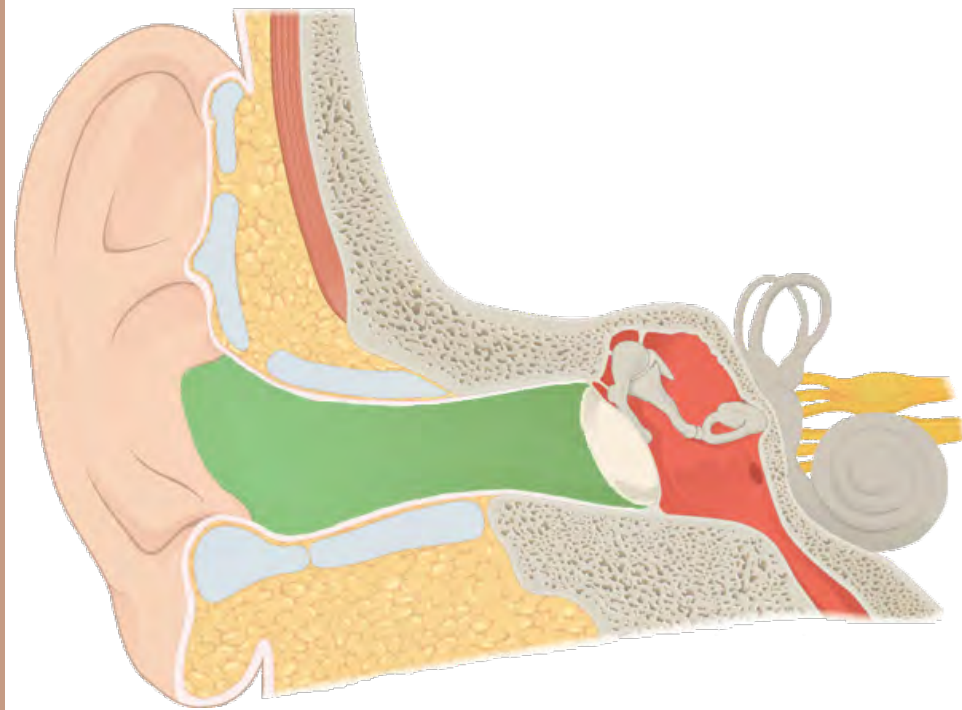

external auditory canal



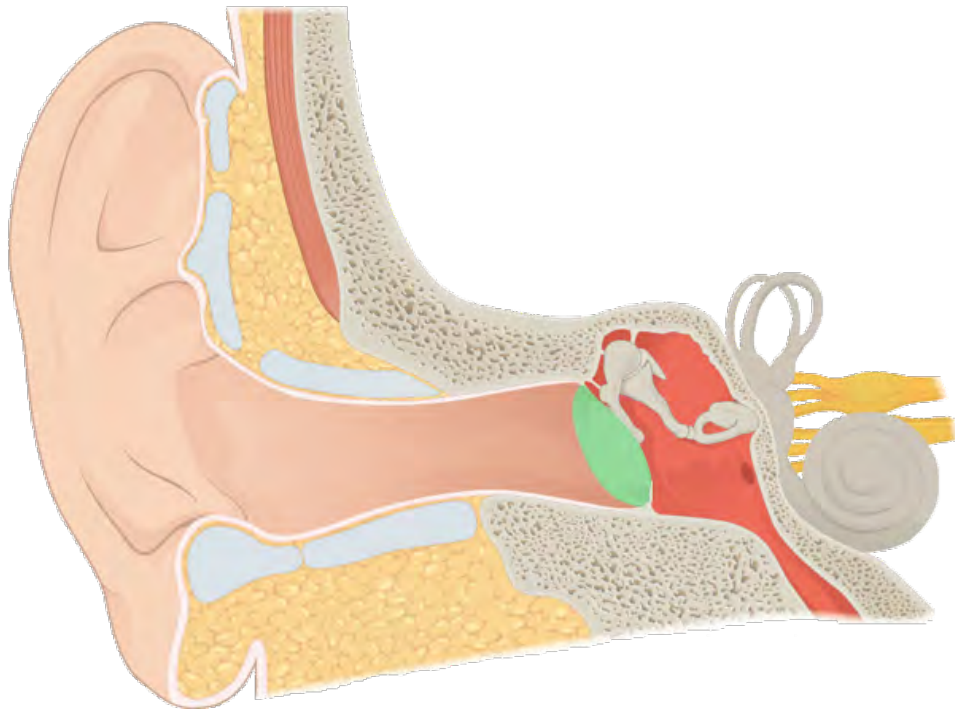

eardrum



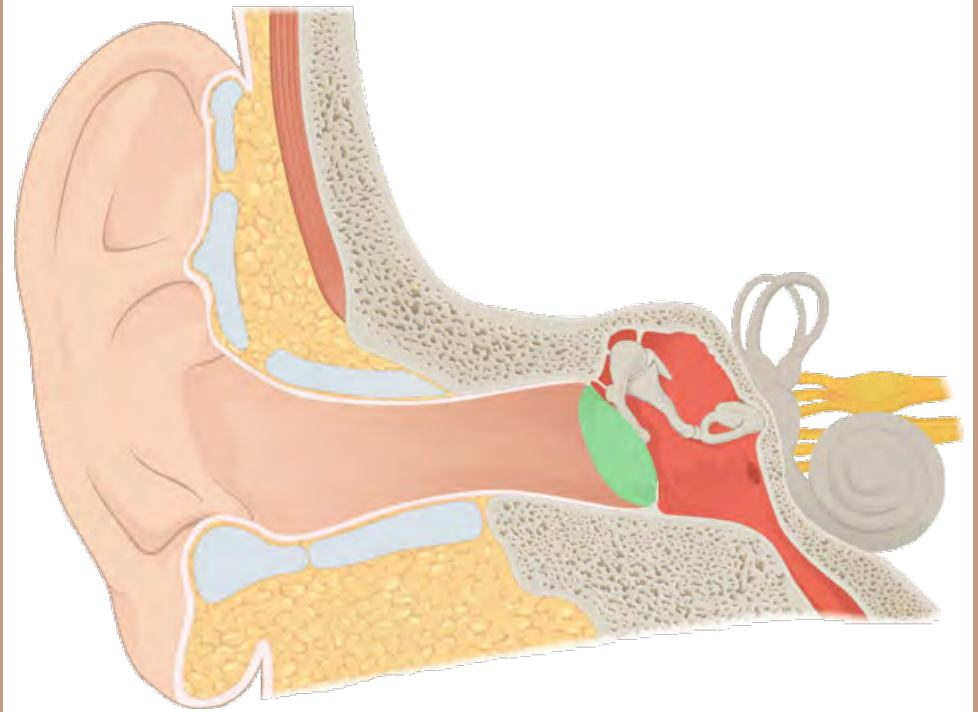

eardrum



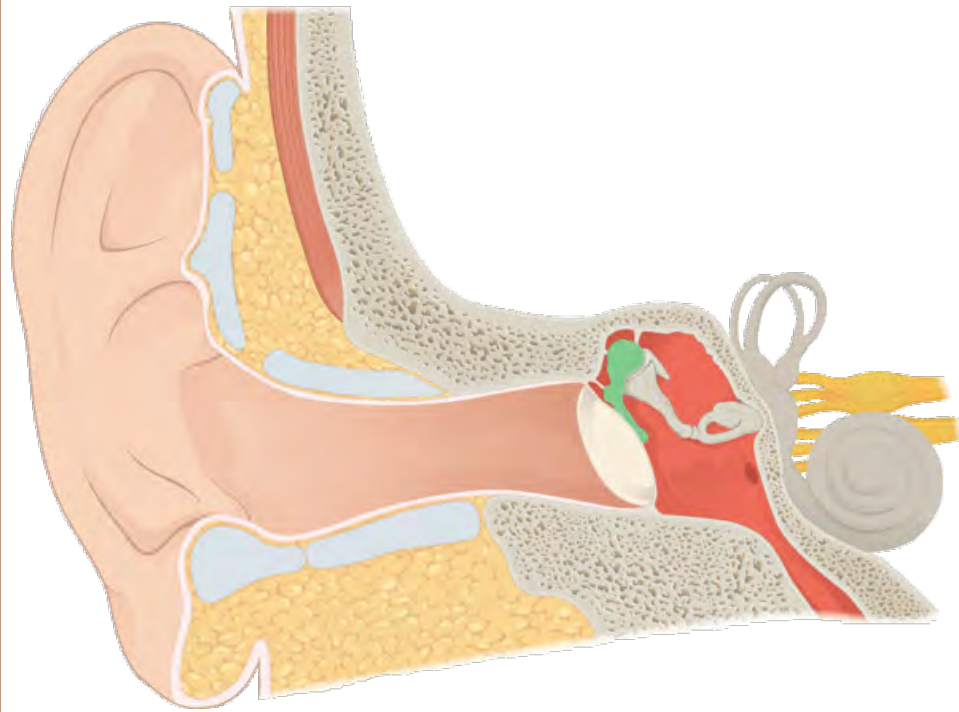

malleus



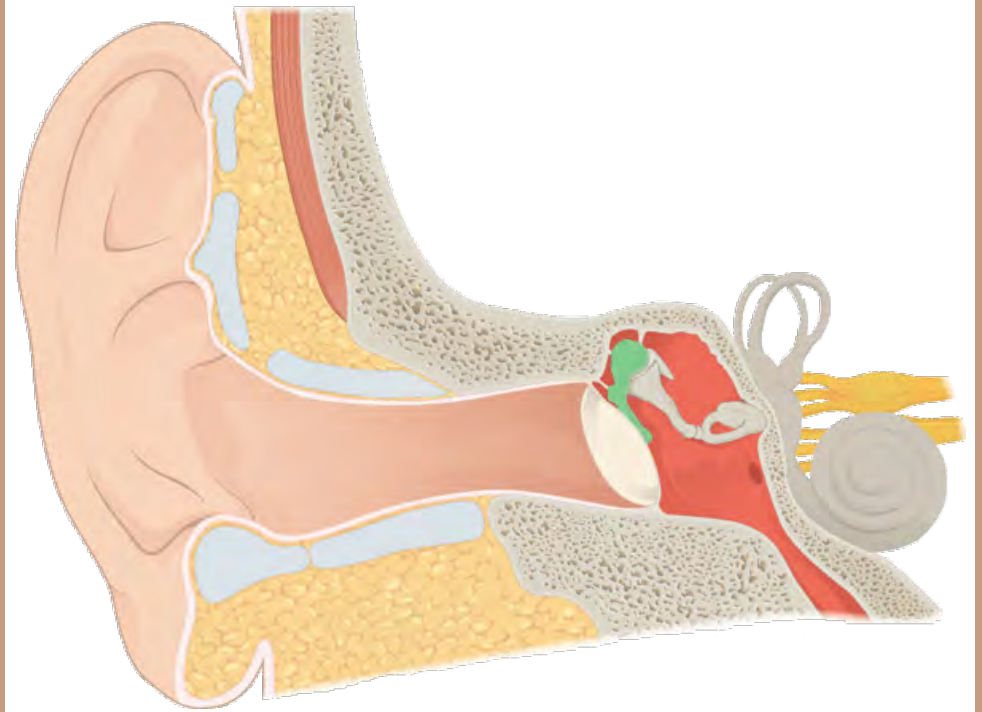

malleus



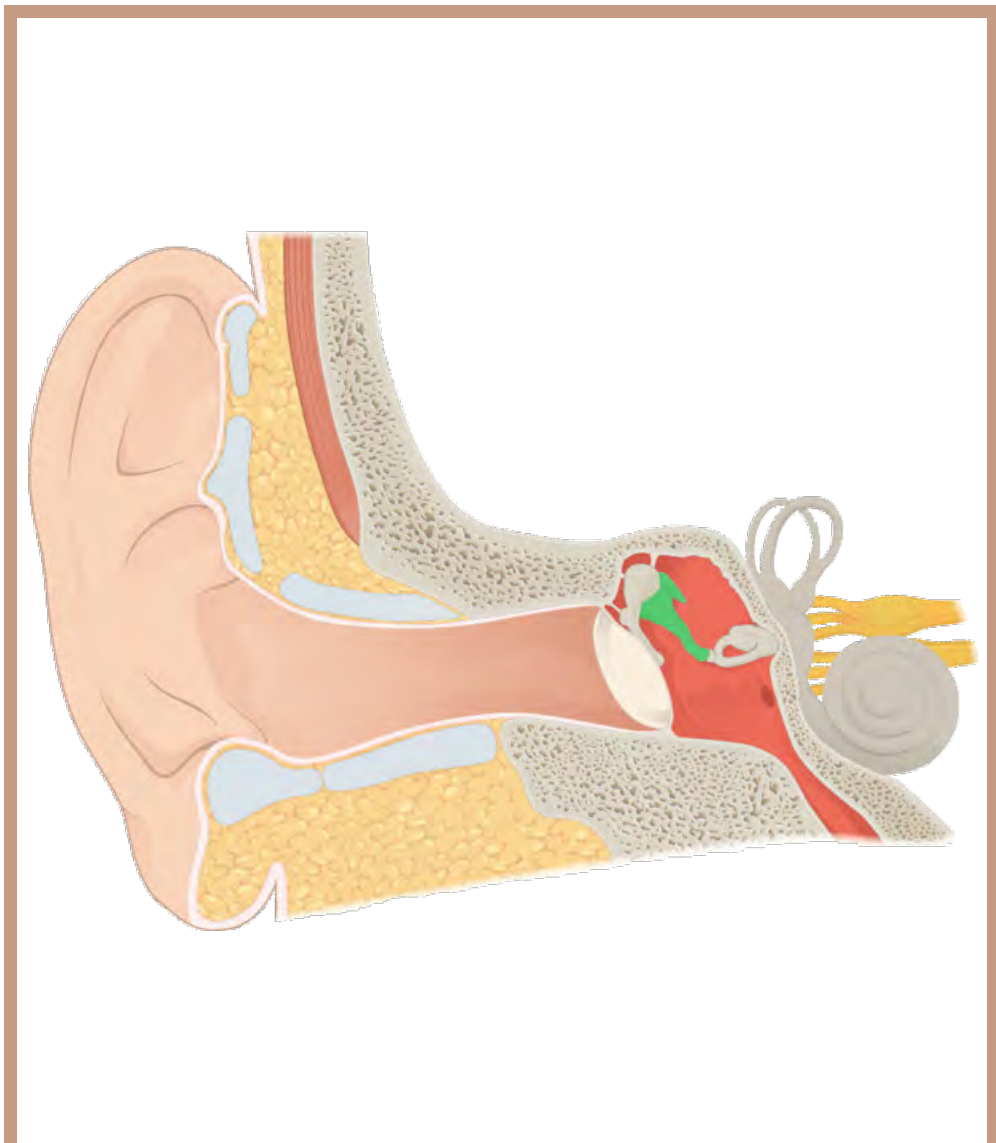

incus



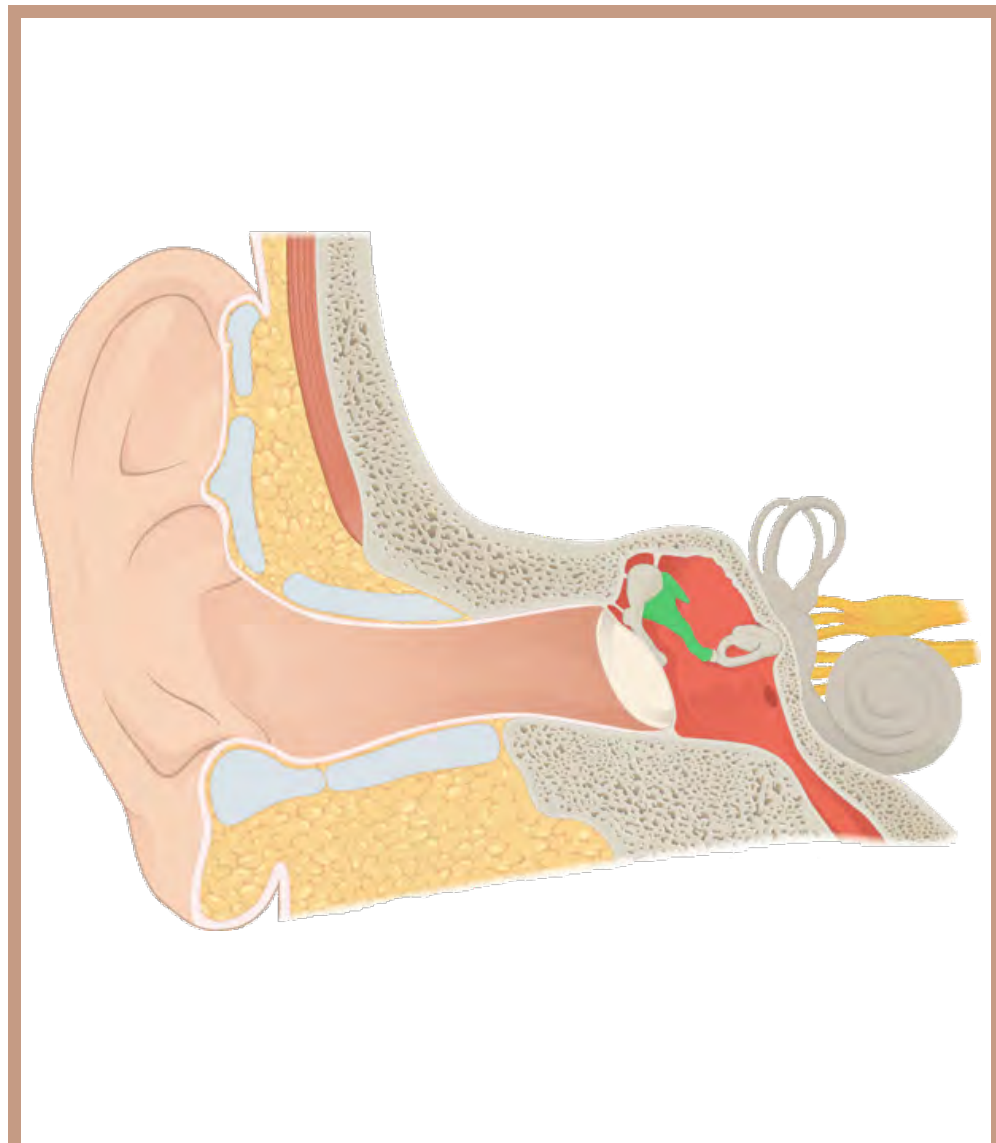

incus



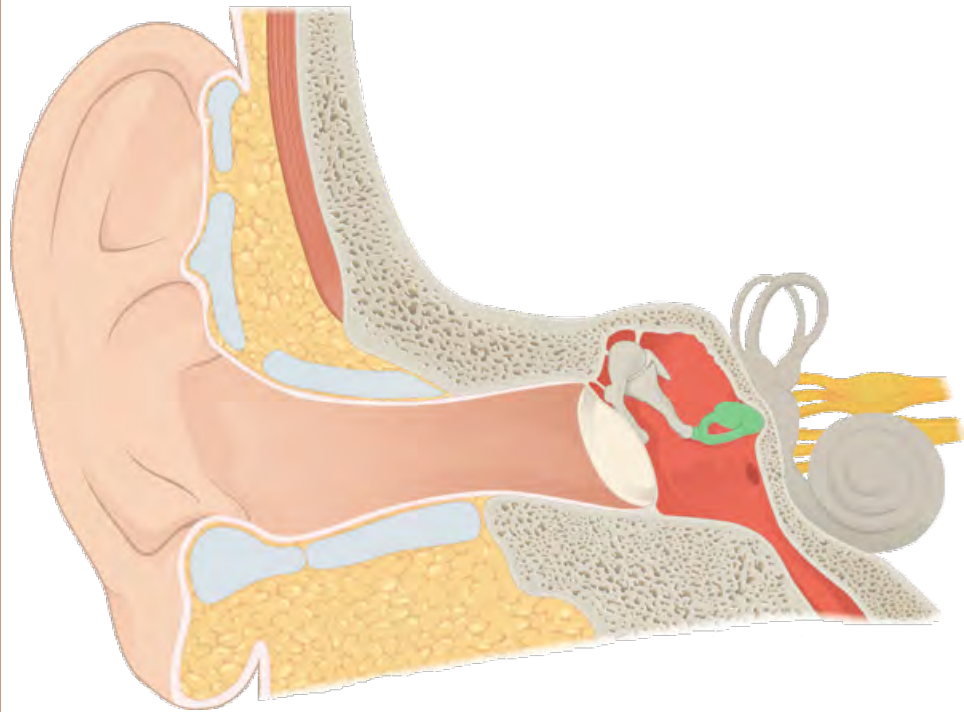

stapes



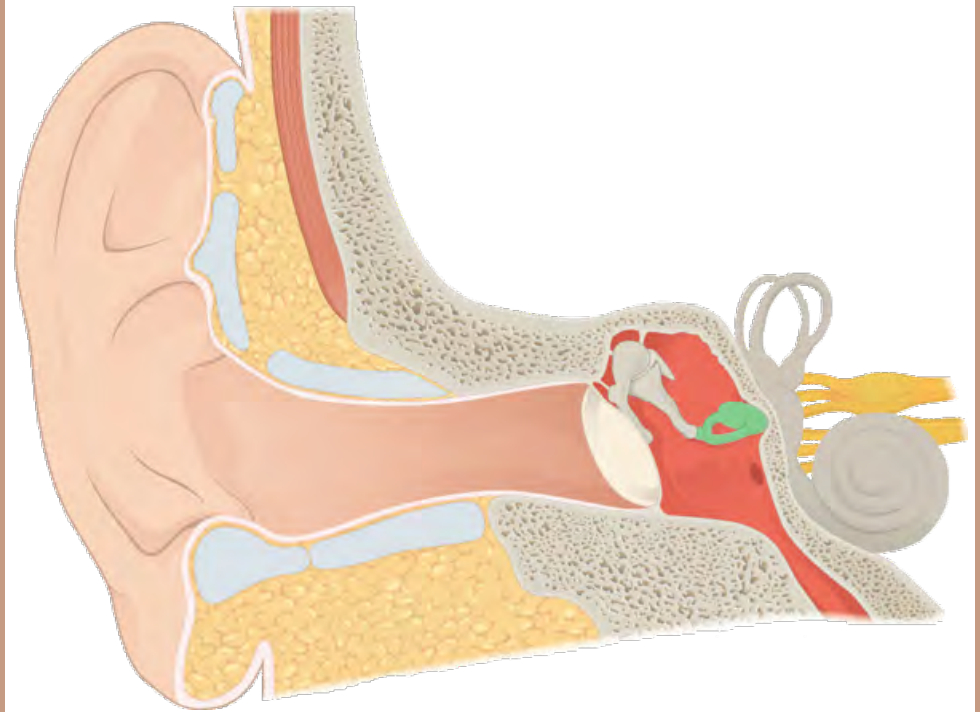

stapes

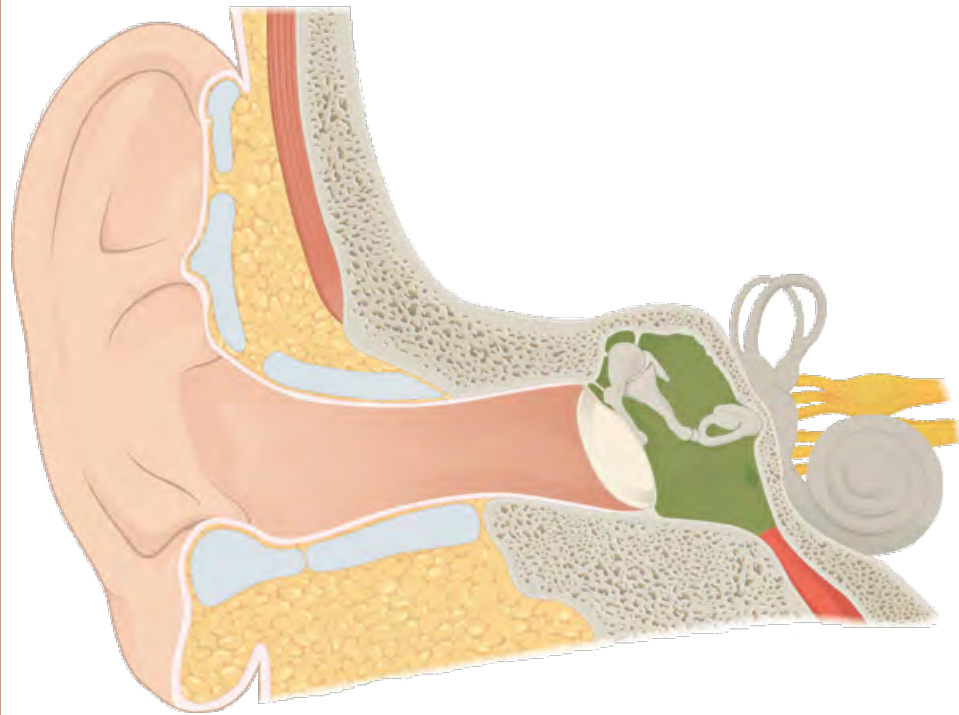

tympanic cavity

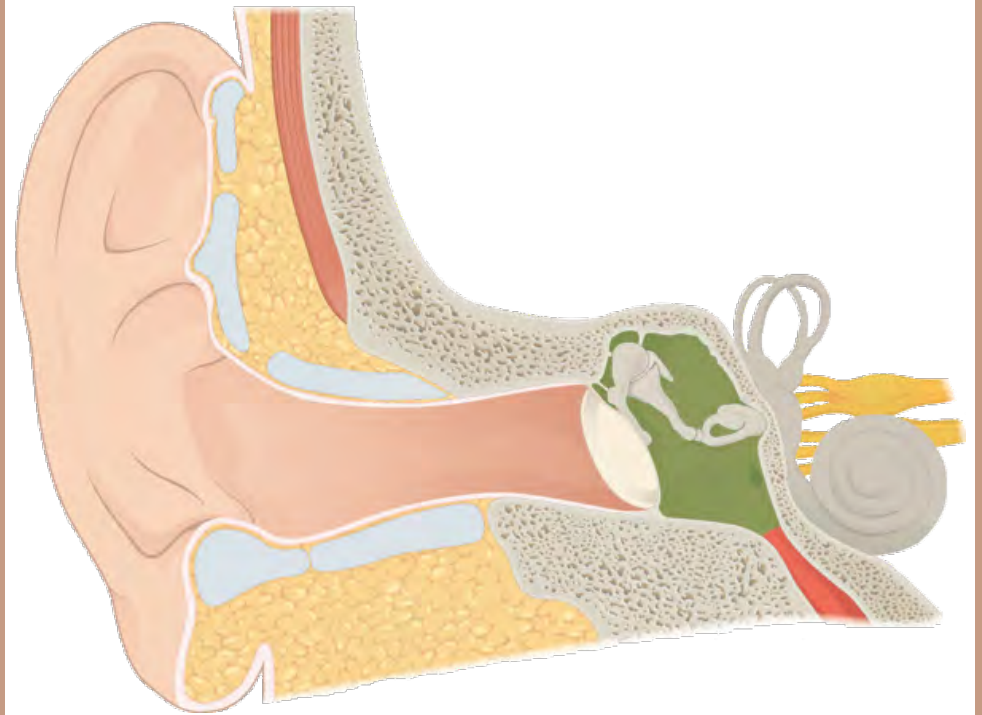

tympanic cavity

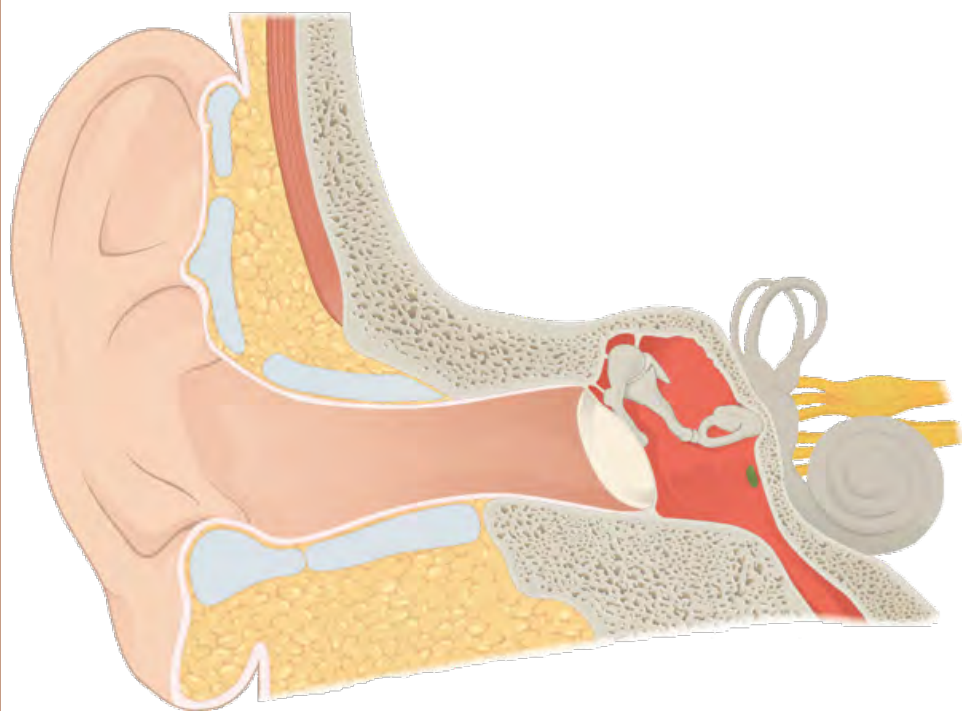

round window



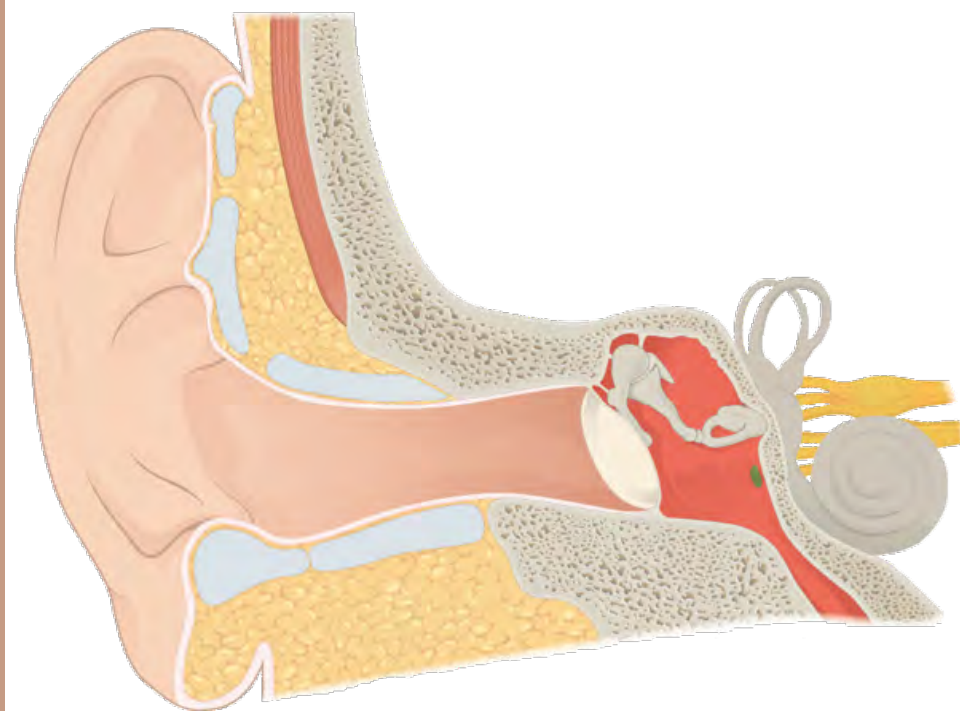

round window



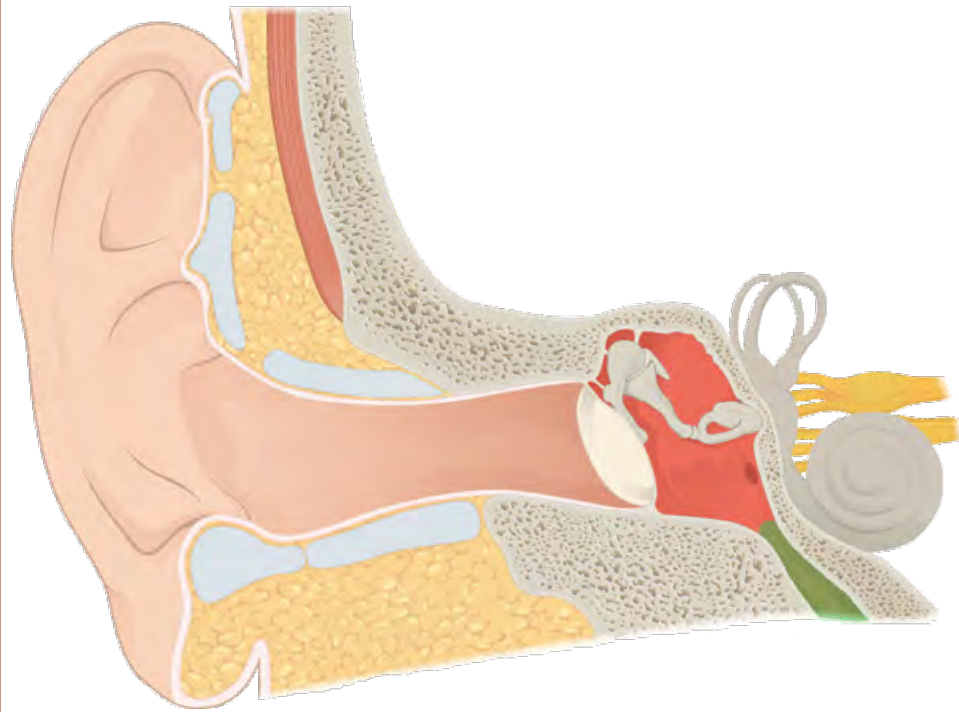

eustachian tube



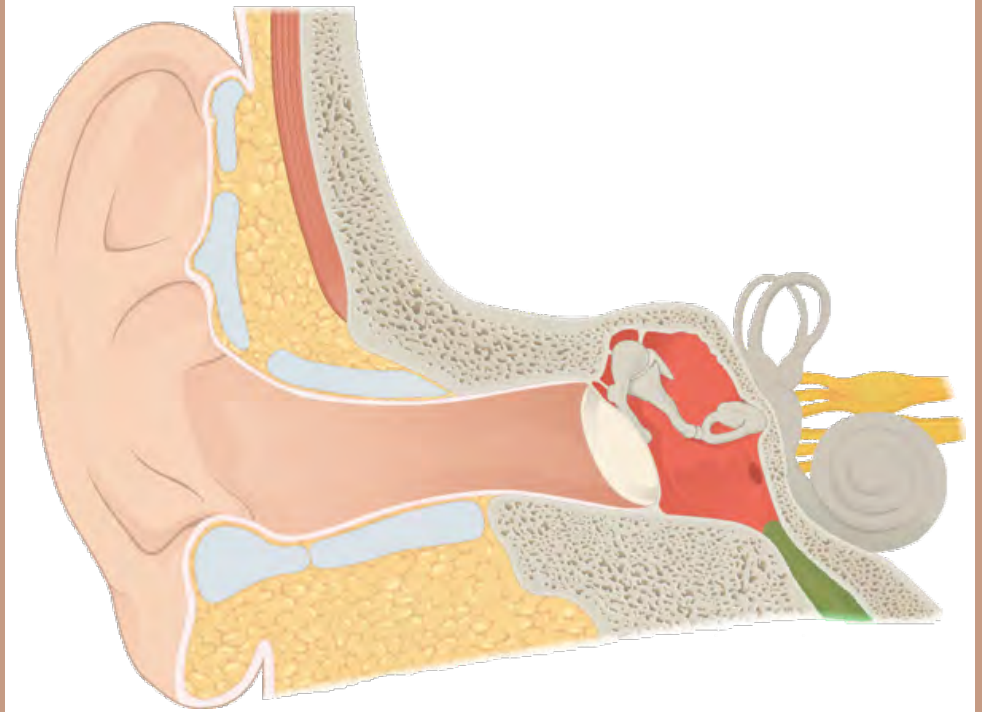

eustachian tube



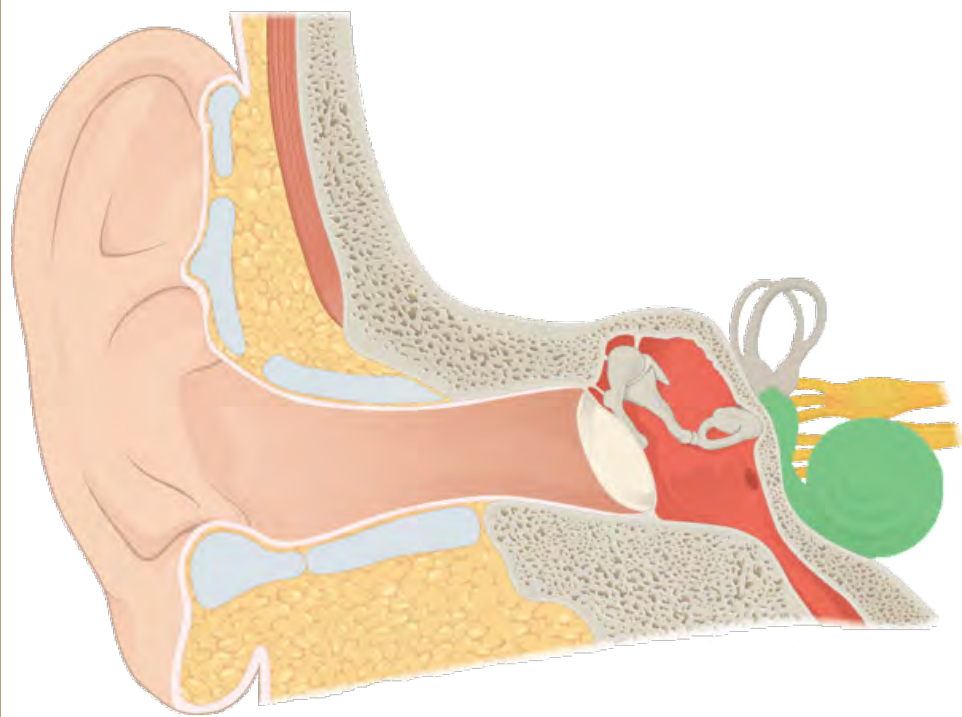

cochlea



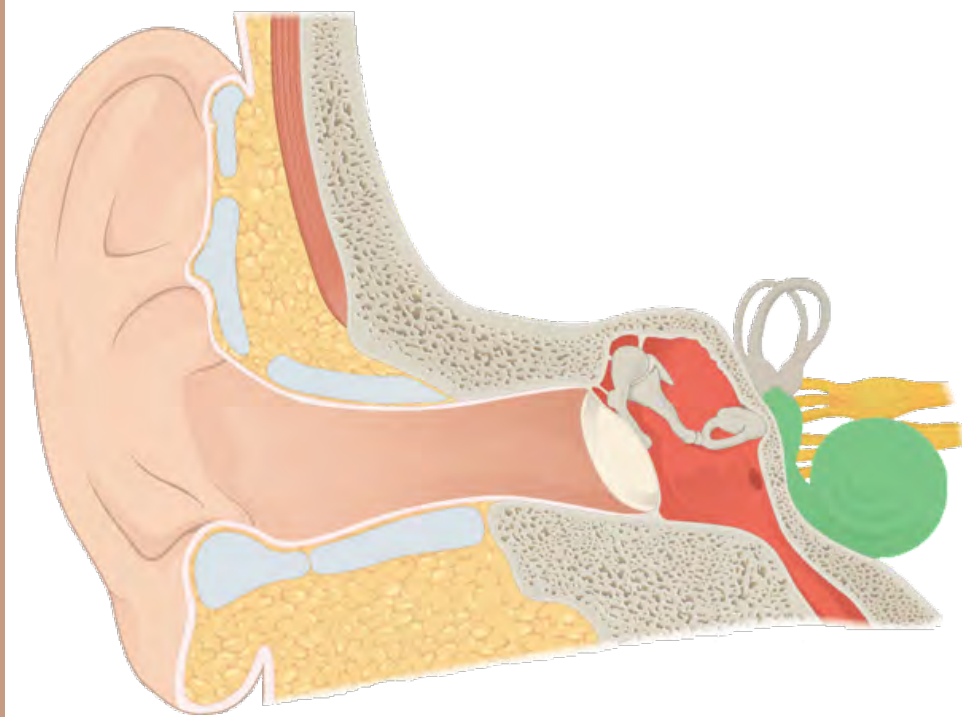

cochlea



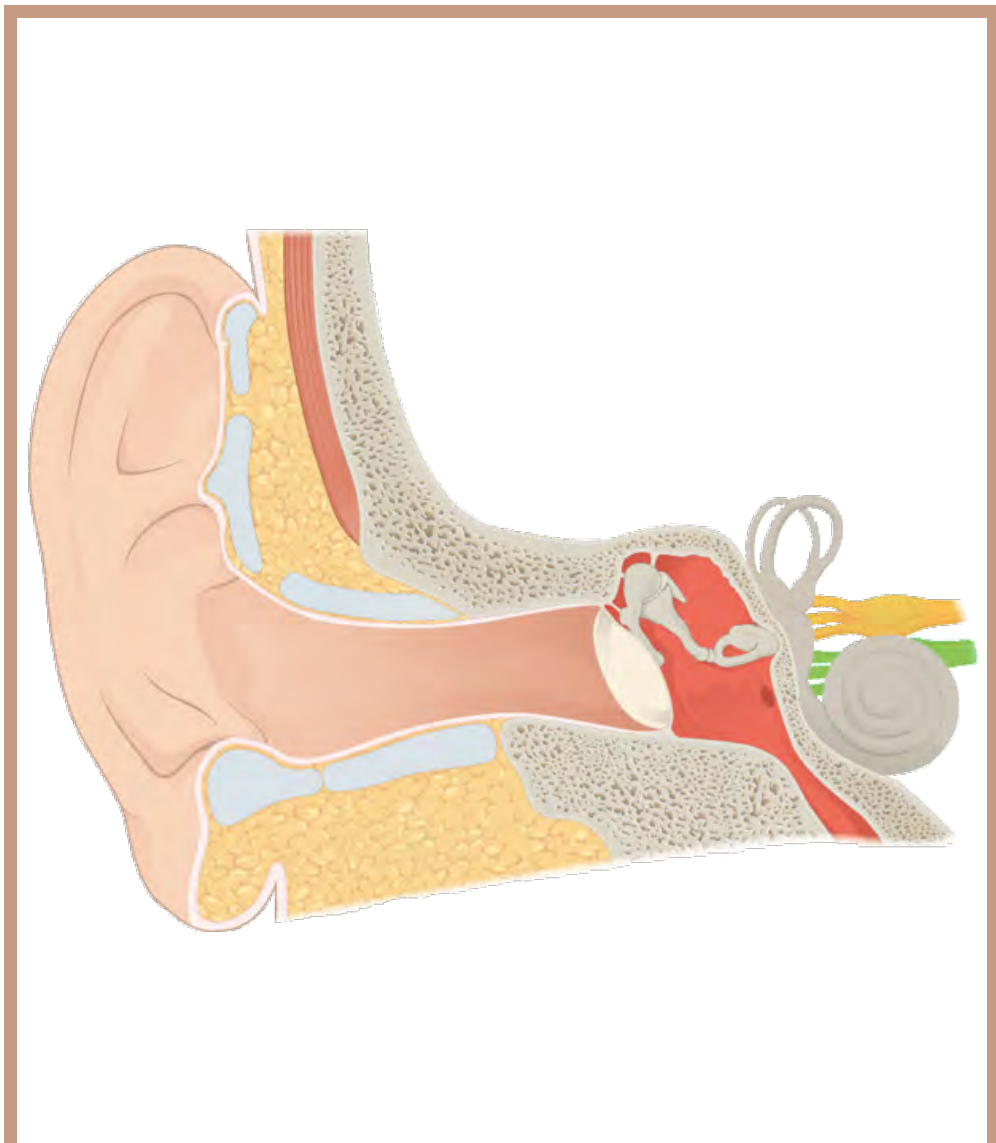

cochlear nerve



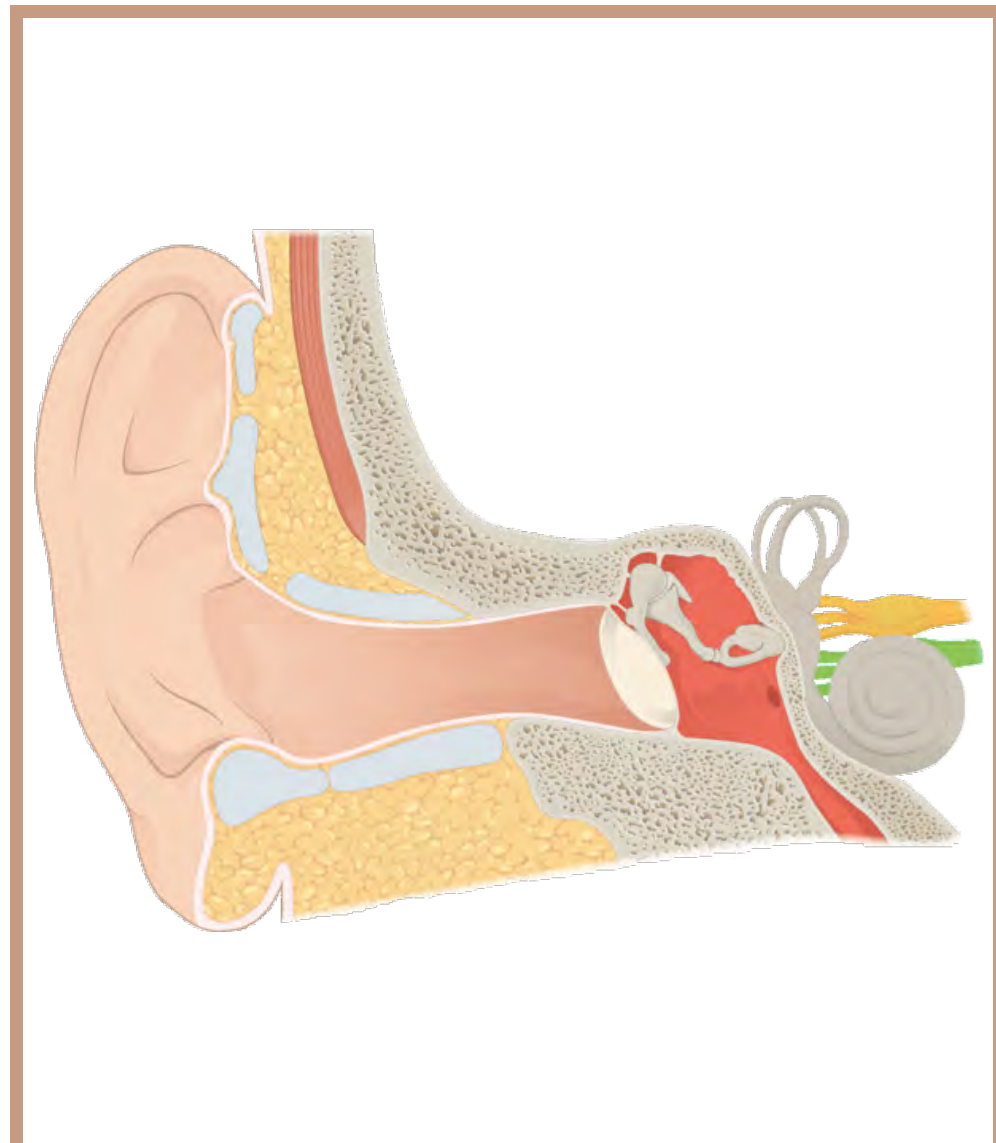

cochlear nerve



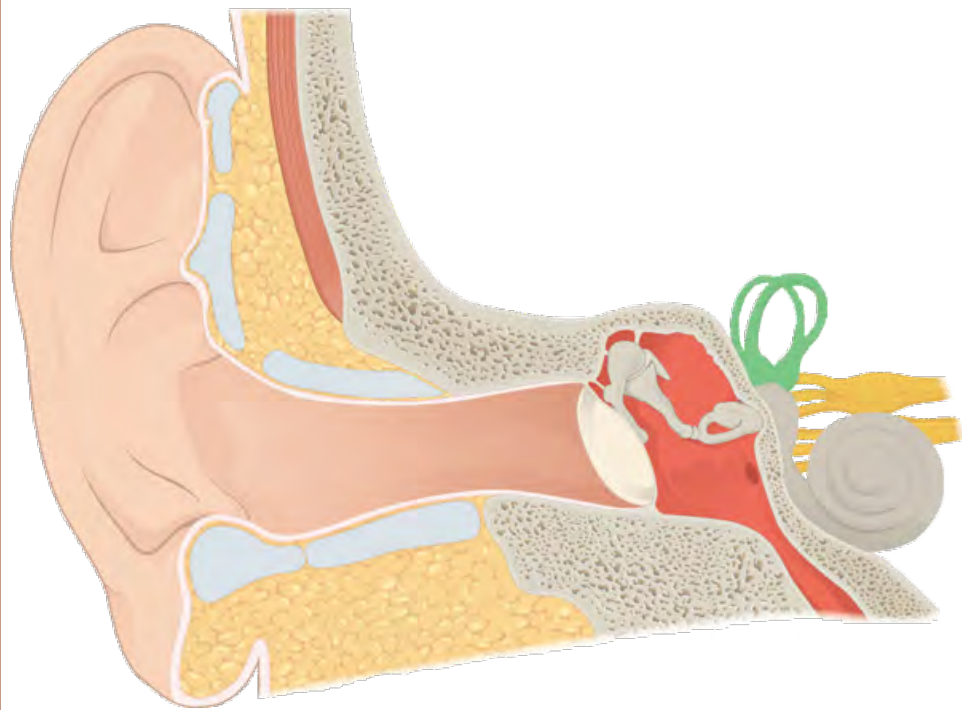

semicircular canals



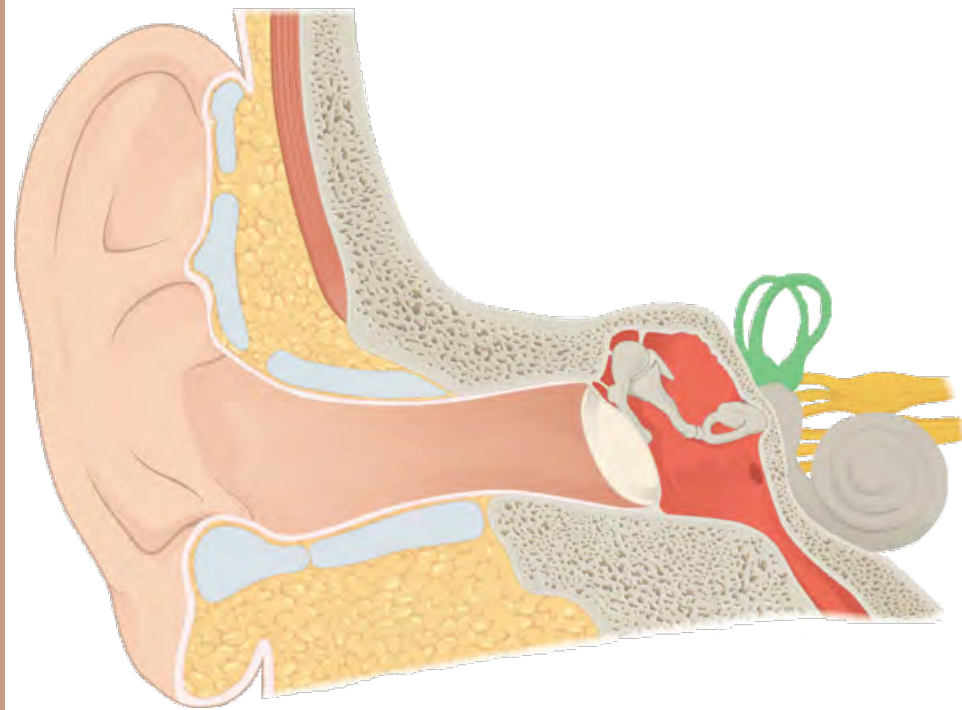

semicircular canals



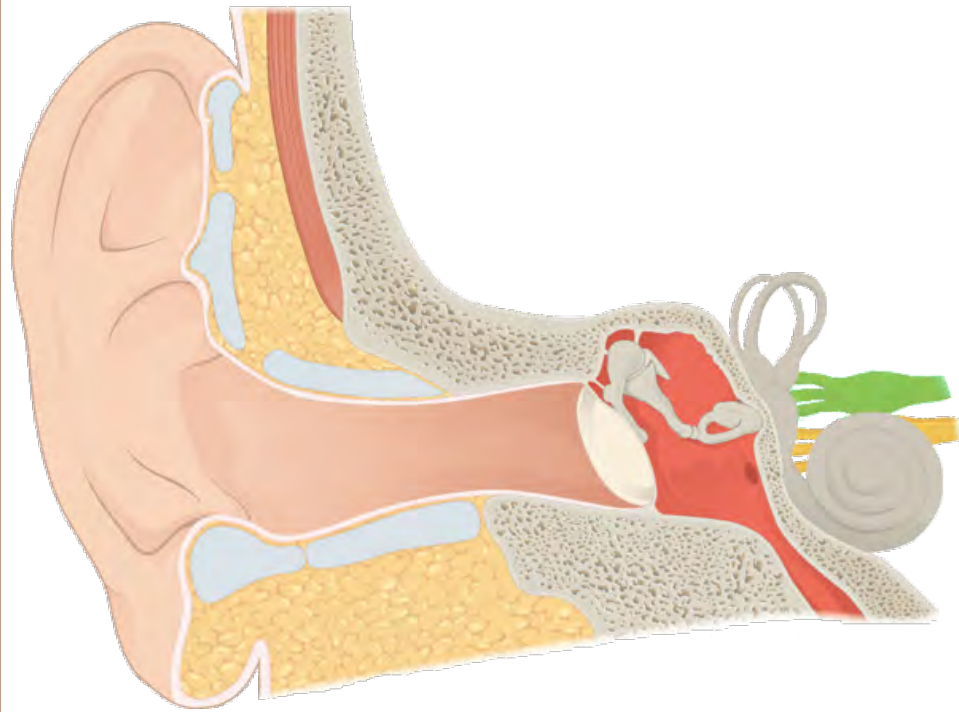

vestibular nerve



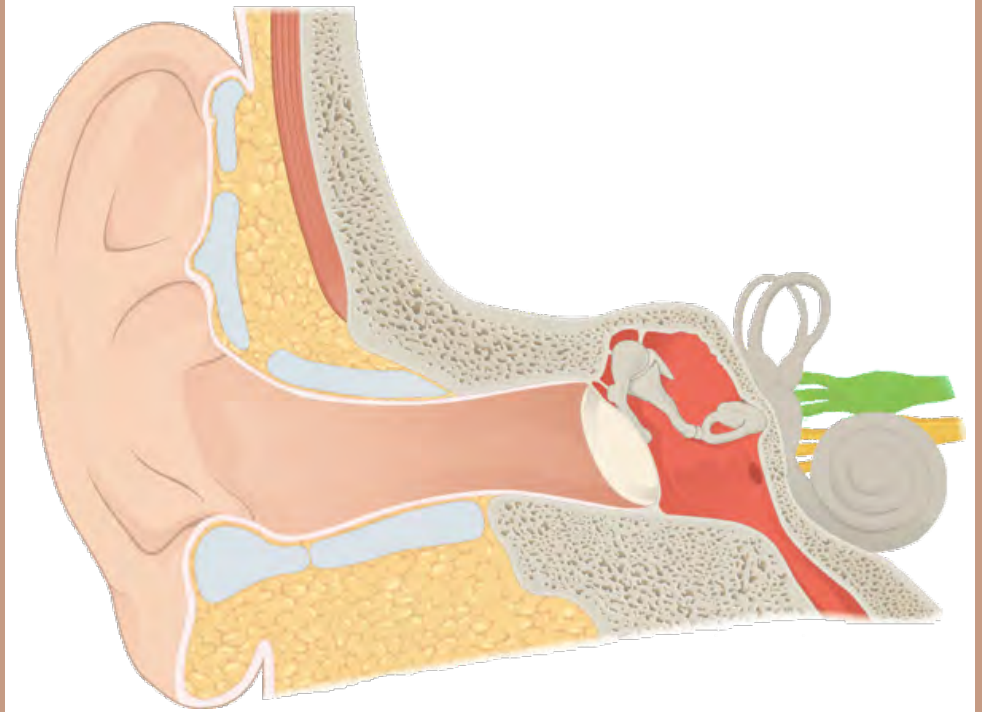

vestibular nerve



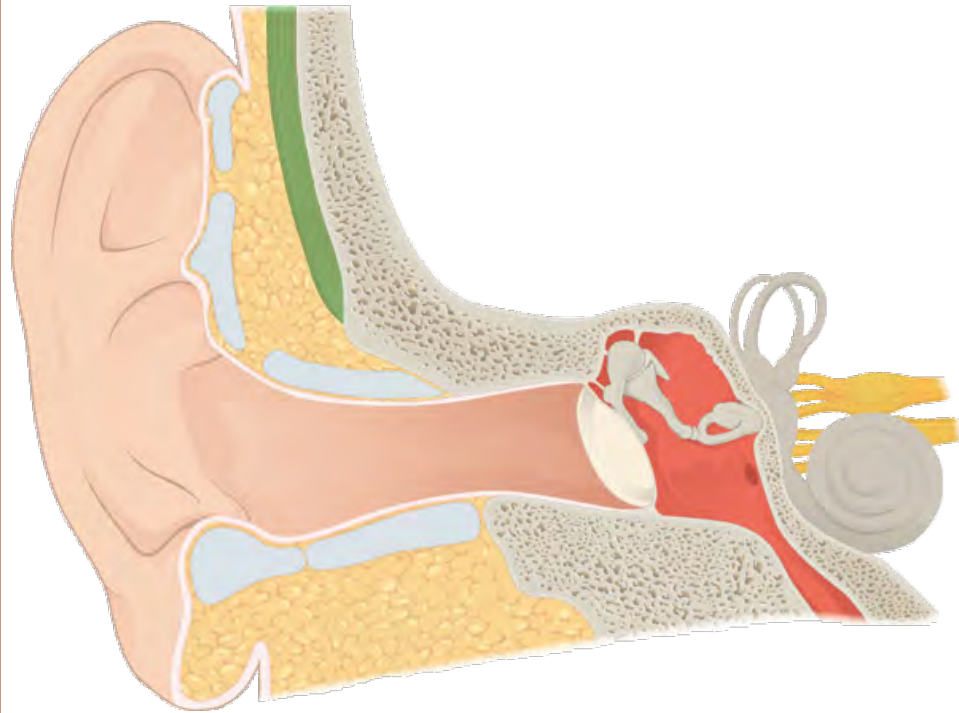

temporal muscle



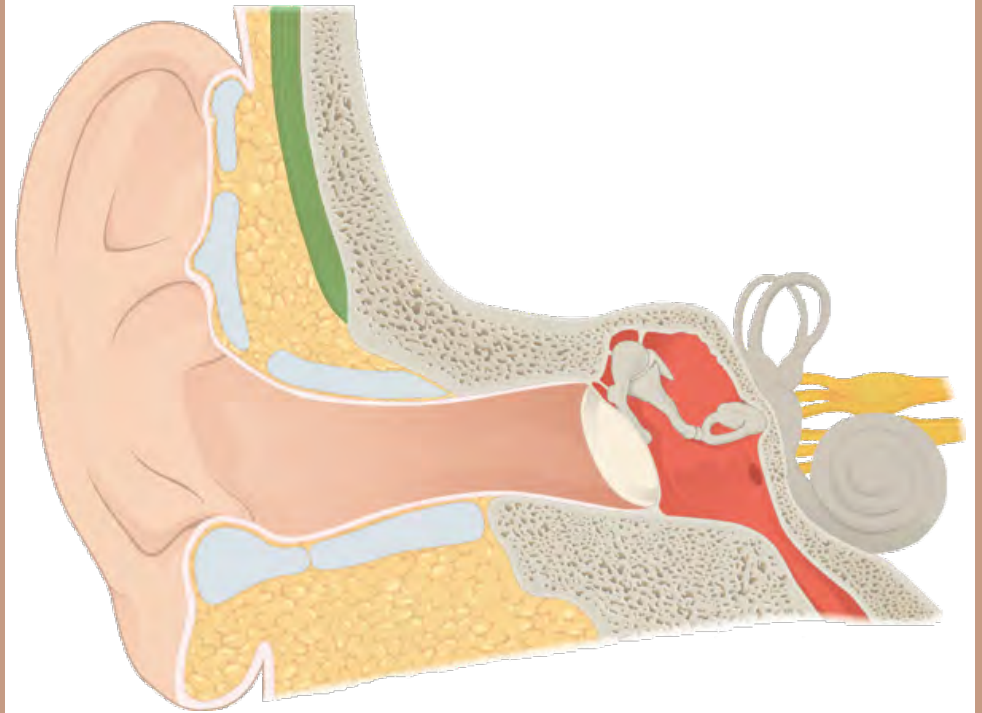

temporal muscle



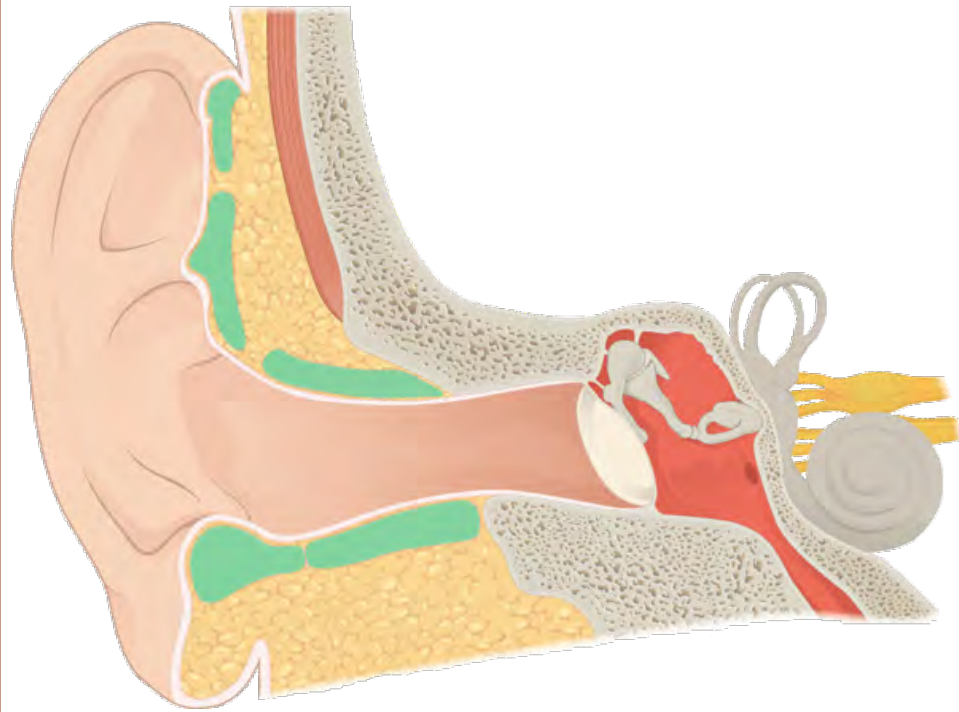

elastic cartilage



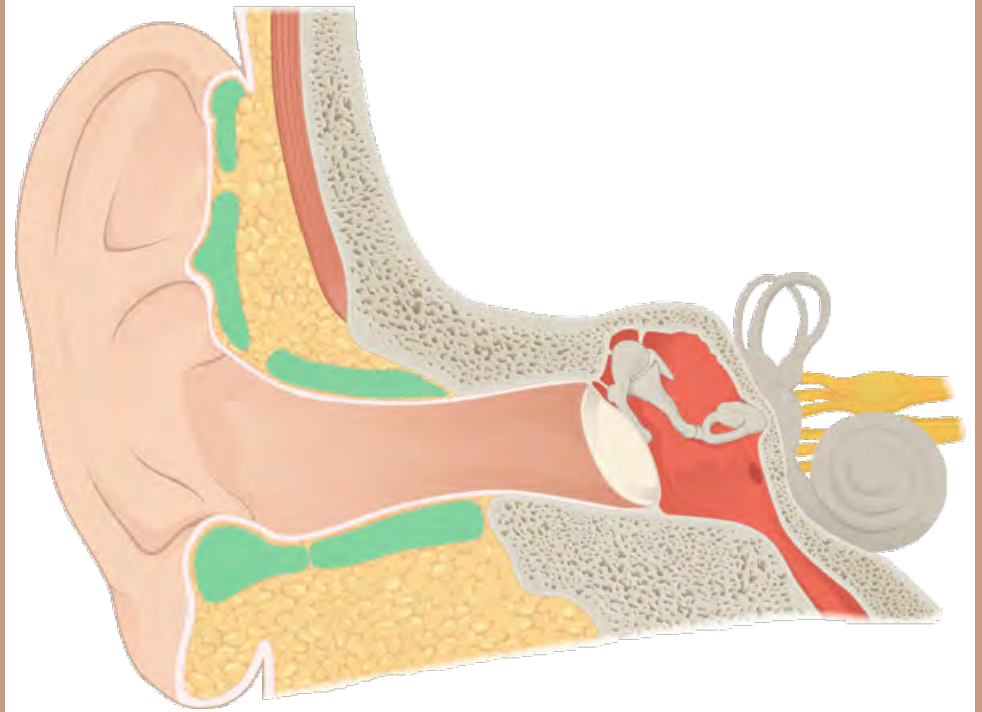

elastic cartilage



picture: [https://commons.wikimedia.org/wiki/Main\\_Page](https://commons.wikimedia.org/wiki/Main_Page)

font: KG Primary Penmanship

edited with: Adobe Photoshop