männliche
Geschlechtsorgane



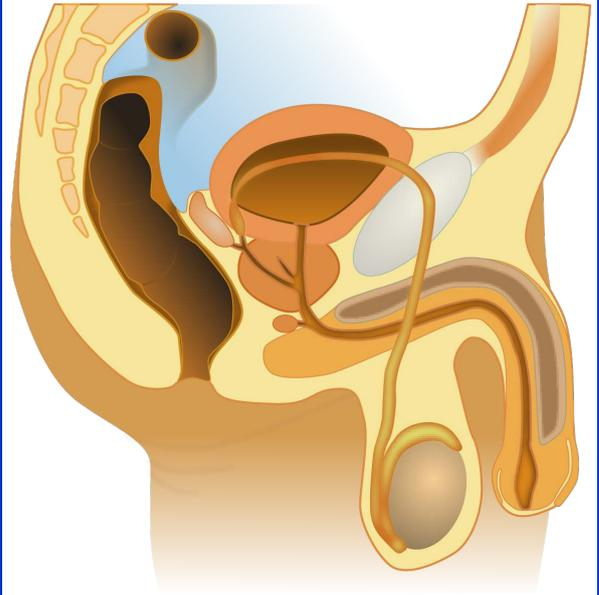

männliche
Geschlechtsorgane



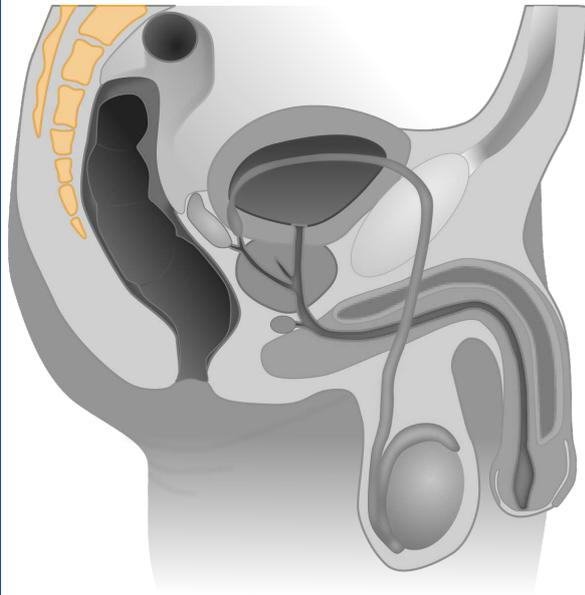

Wirbelsäule



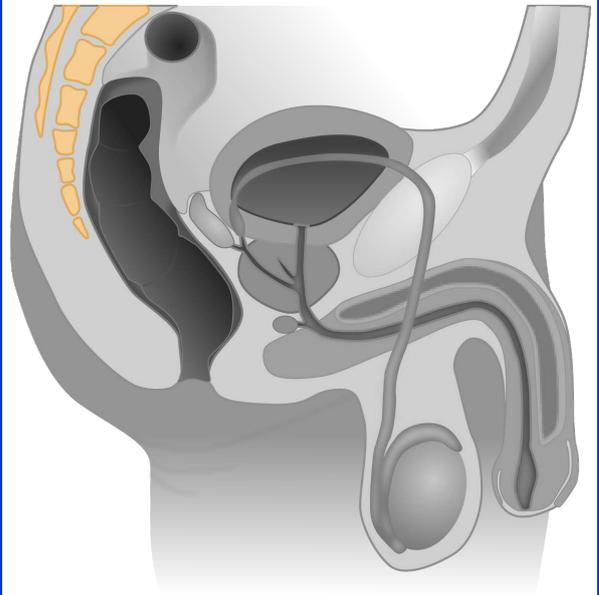

Wirbelsäule



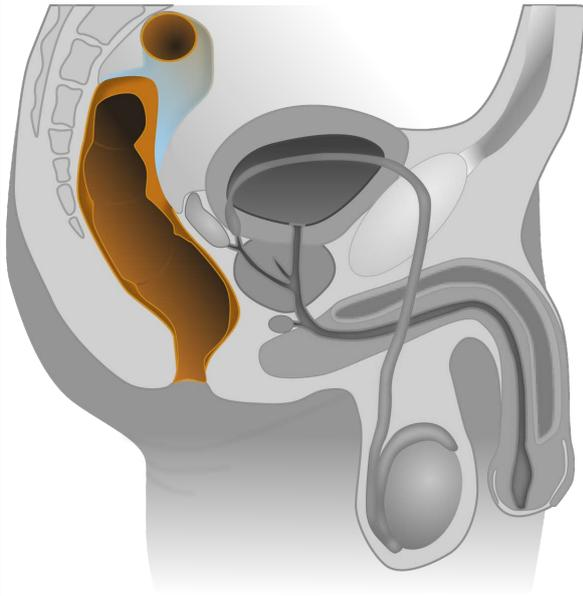

Dickdarm



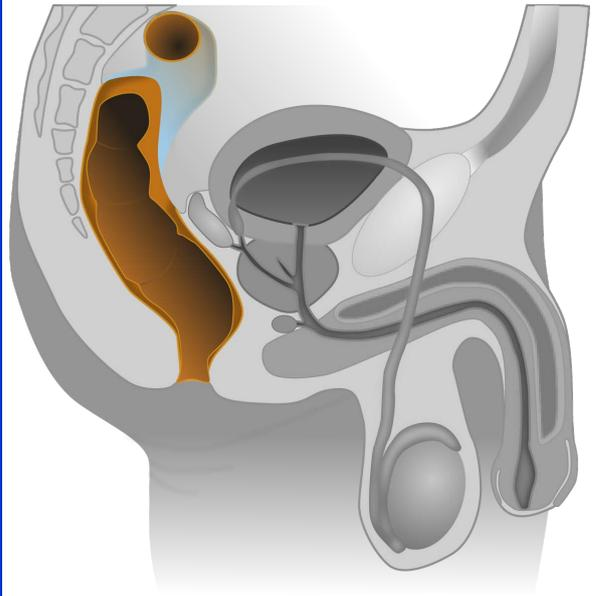

Dickdarm



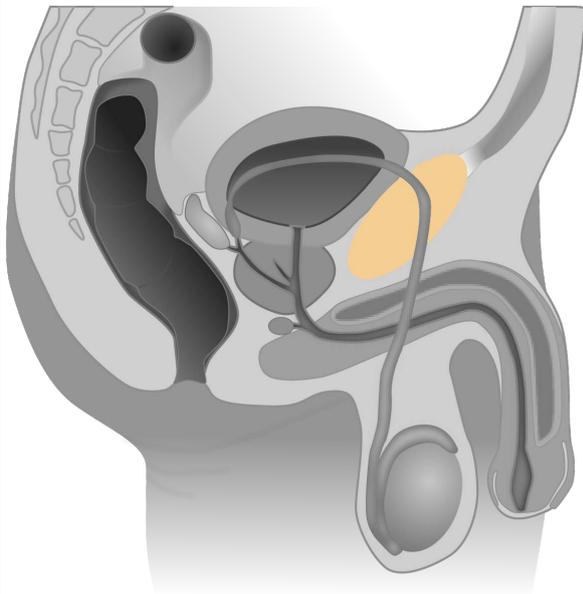

Schambein



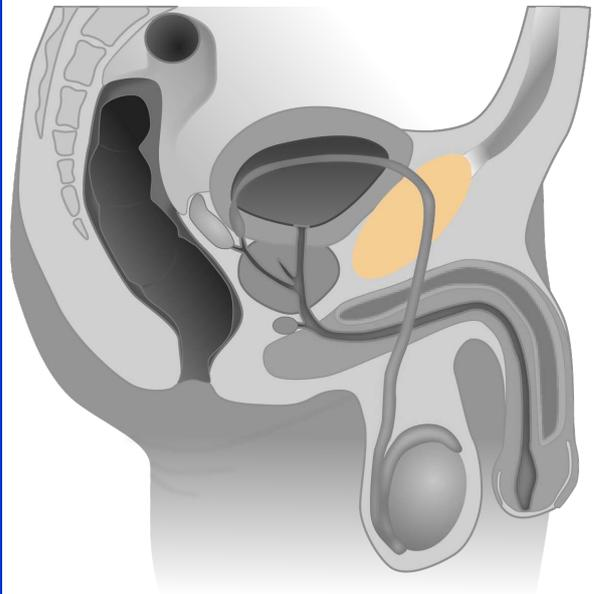

Schambein



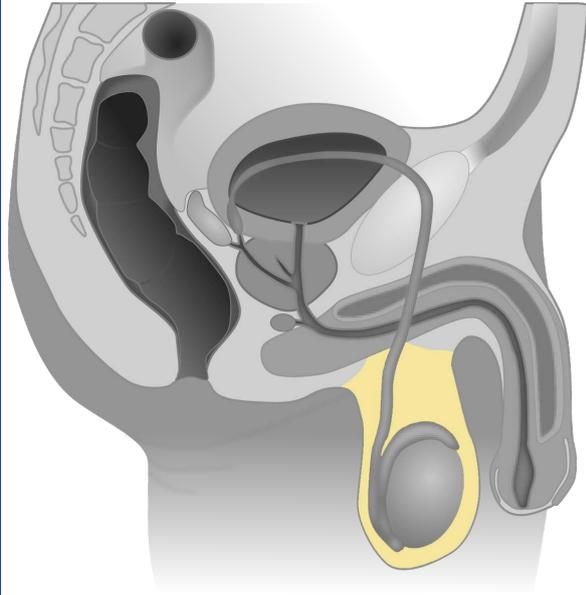

Hodensack



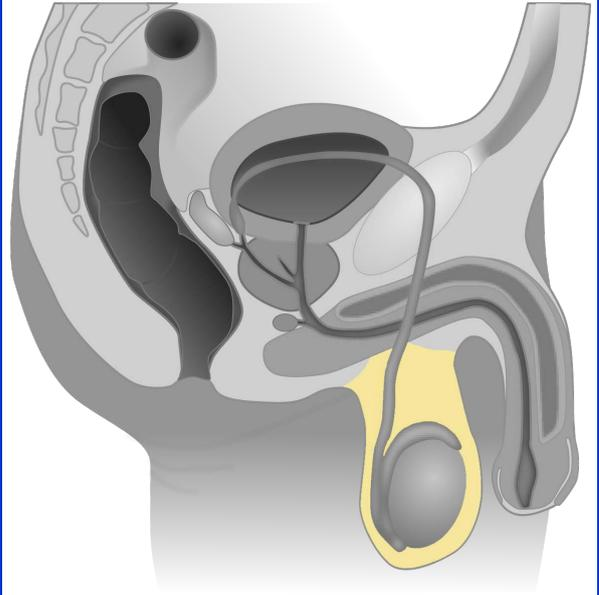

Hodensack



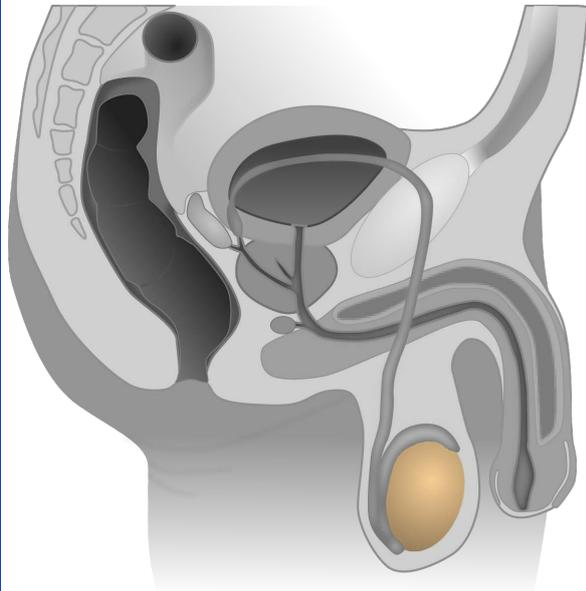

Hoden



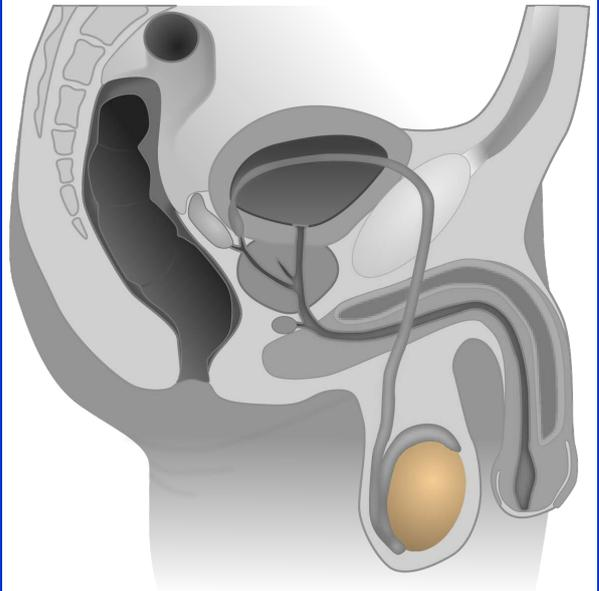

Hoden



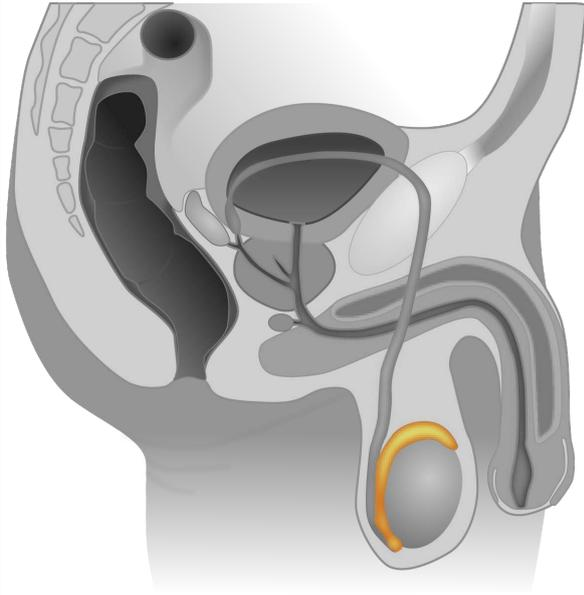

Nebenhoden



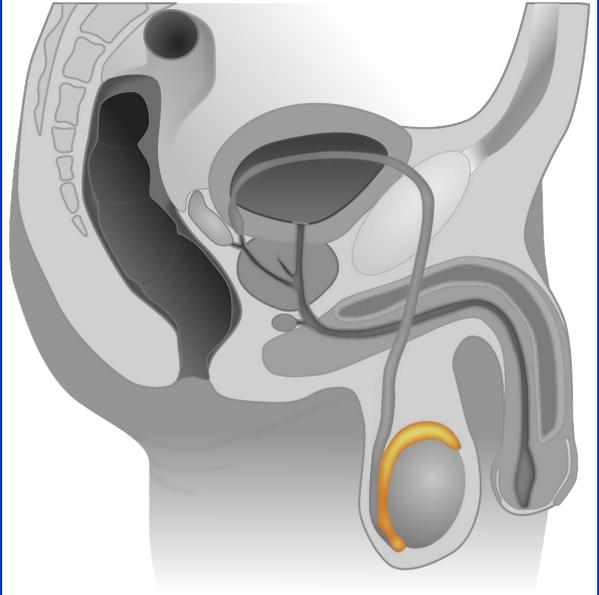

Nebenhoden



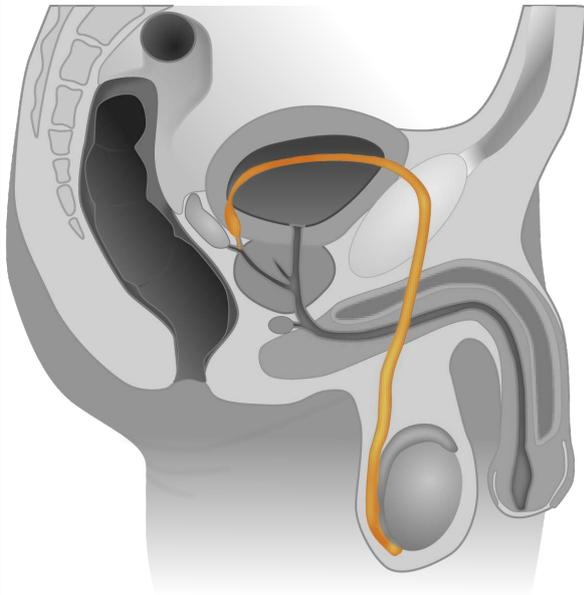

Samenleiter



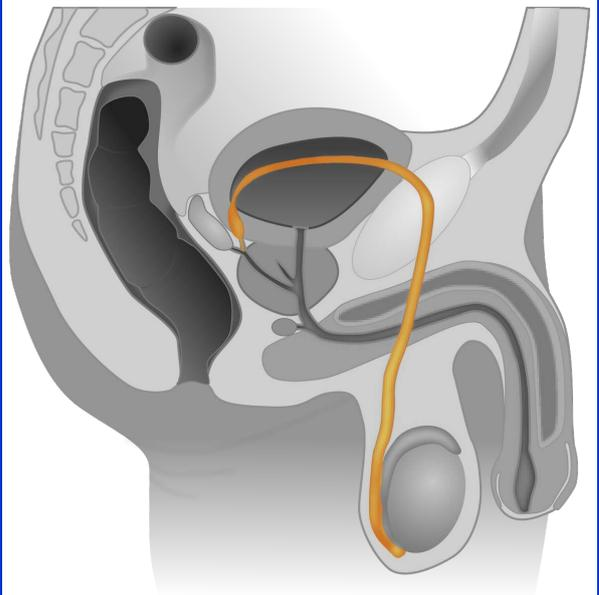

Samenleiter



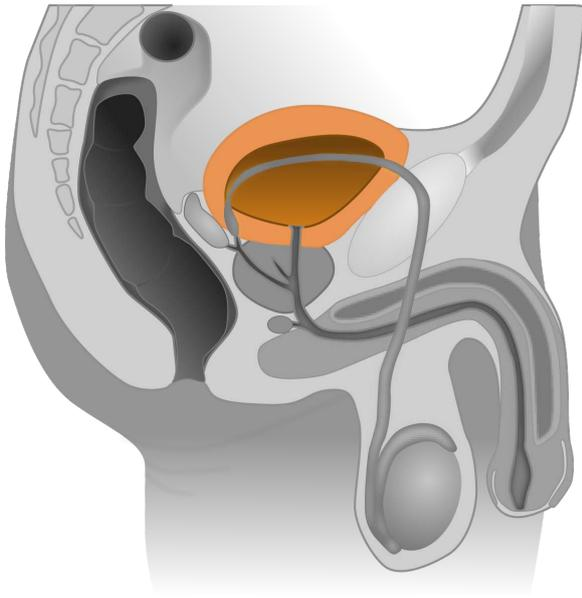

Harnblase



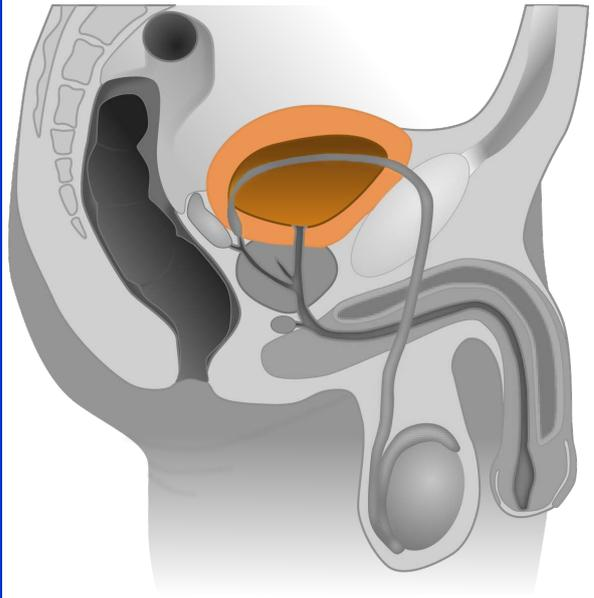

Harnblase



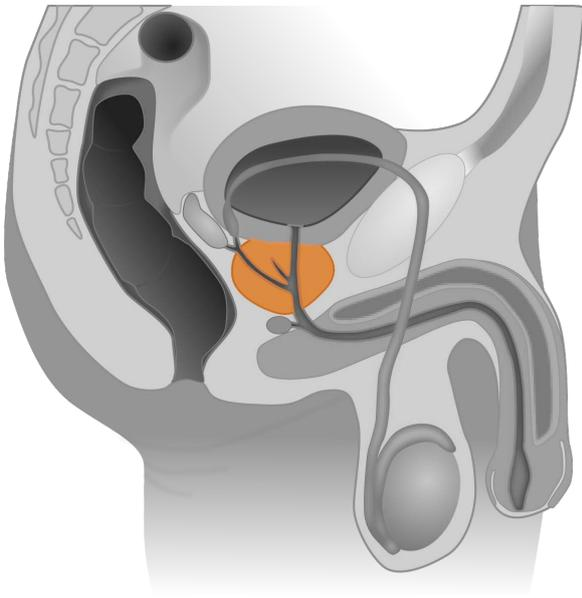

Prostata



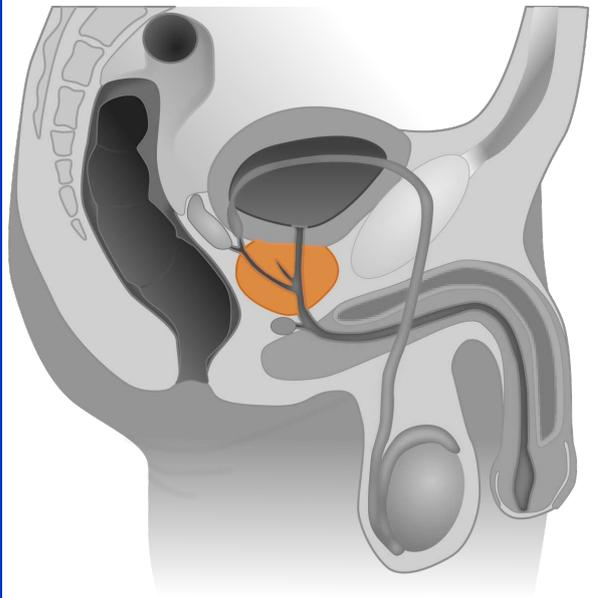

Prostata



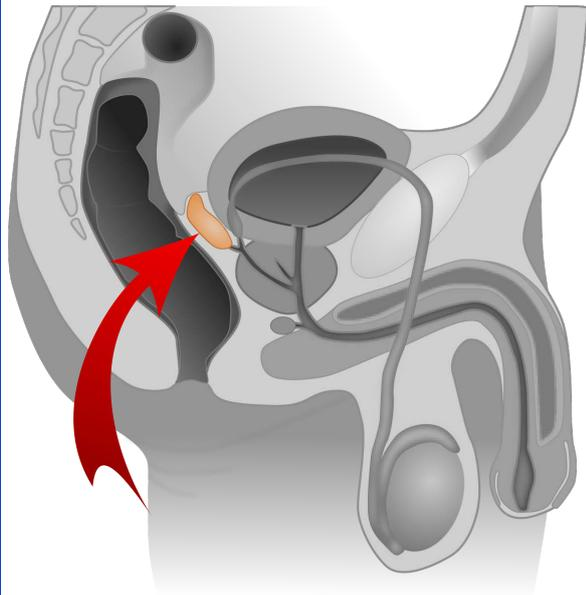

Bläschendrüse



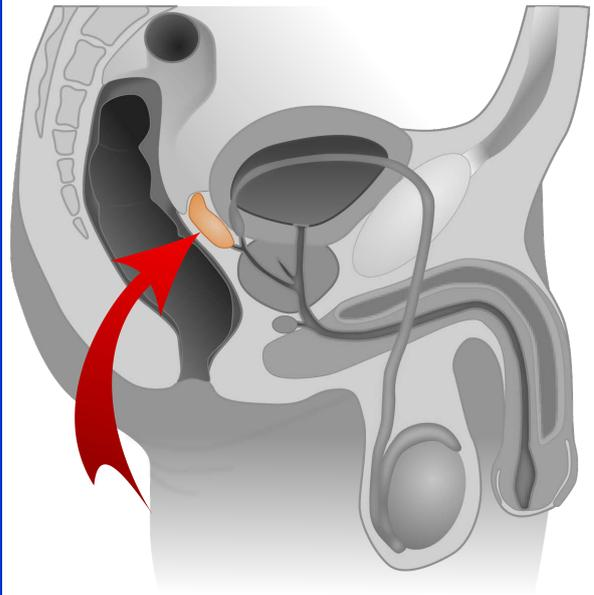

Bläschendrüse



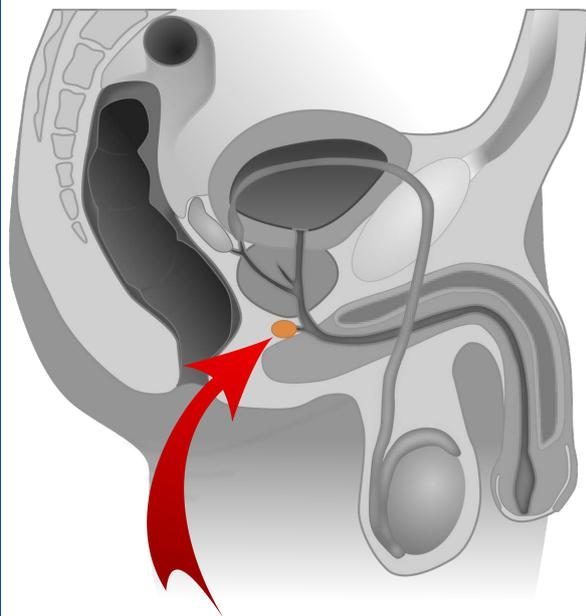

Bulbourethraldrüse



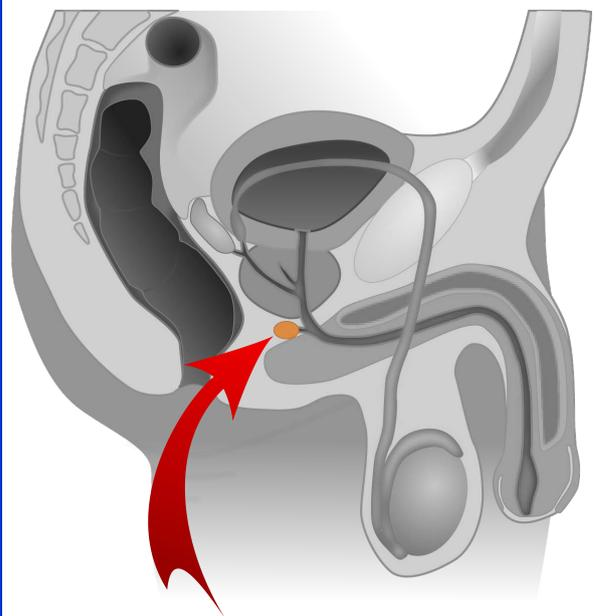

Bulbourethraldrüse



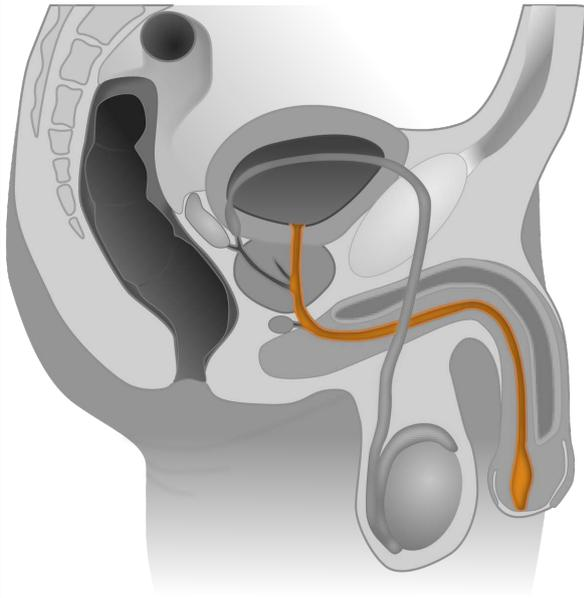

Harnröhre



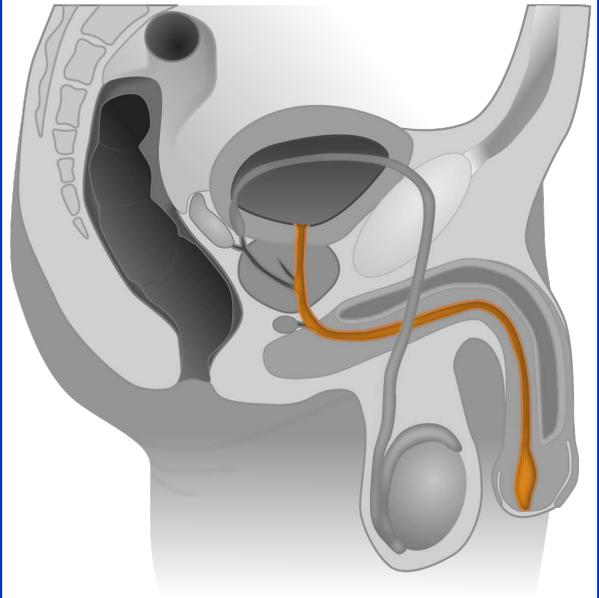

Harnröhre



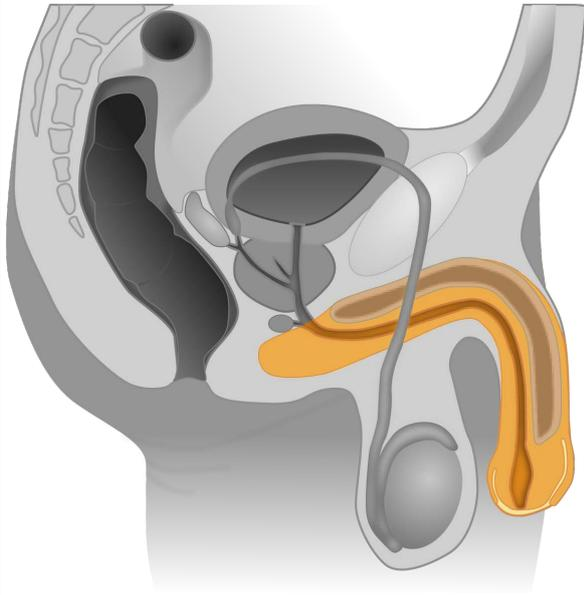

Penis



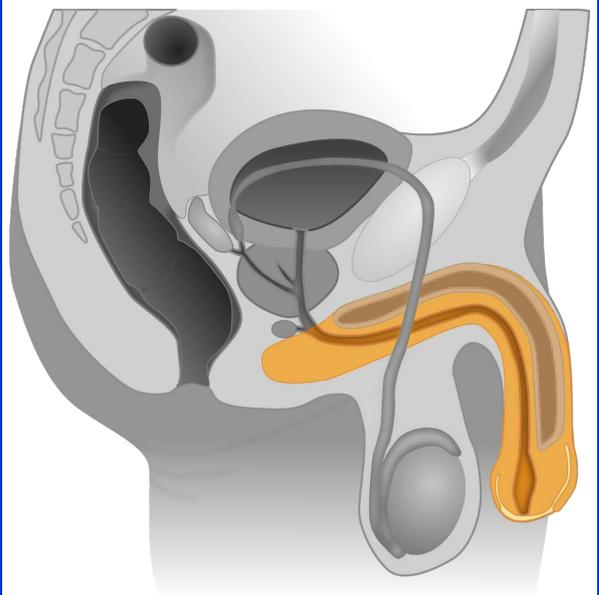

Penis



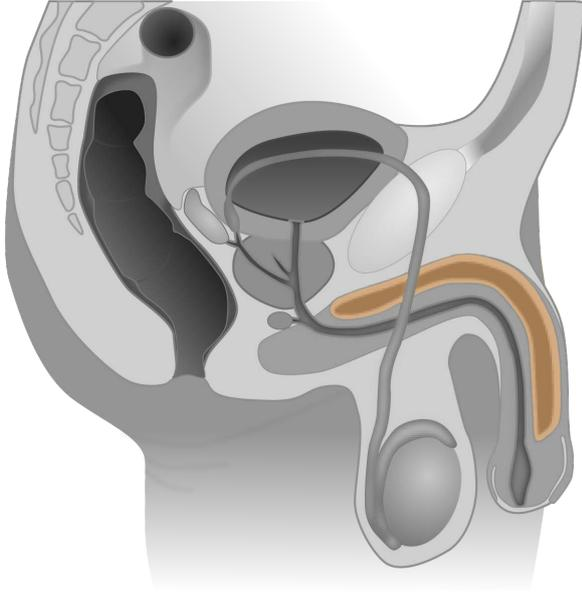

Schwellkörper



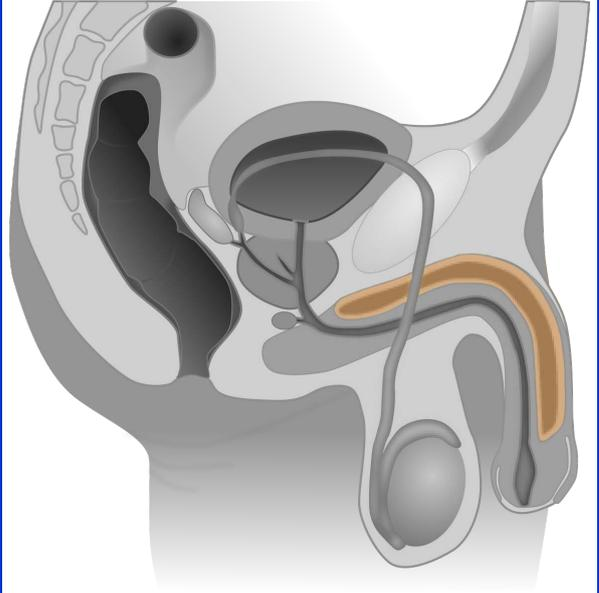

Schwellkörper



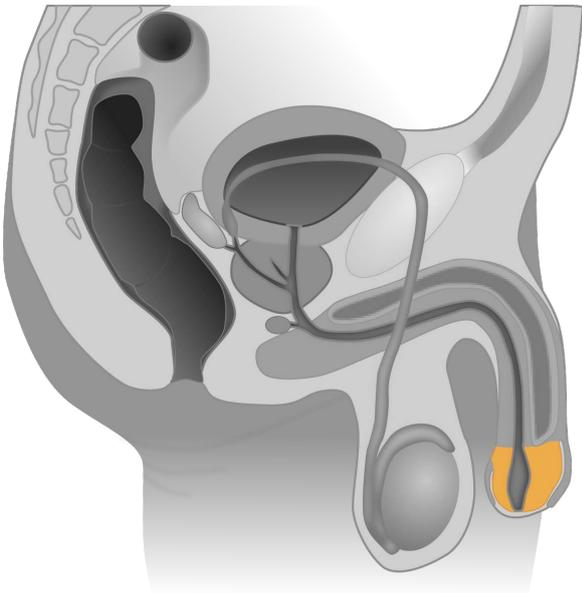

Eichel



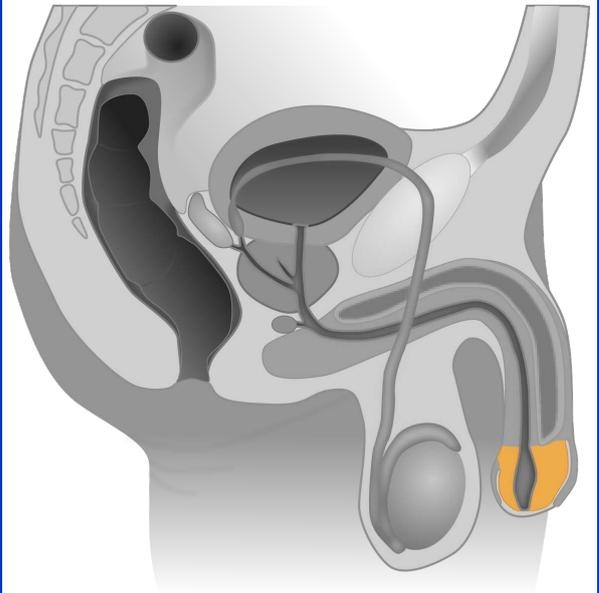

Eichel



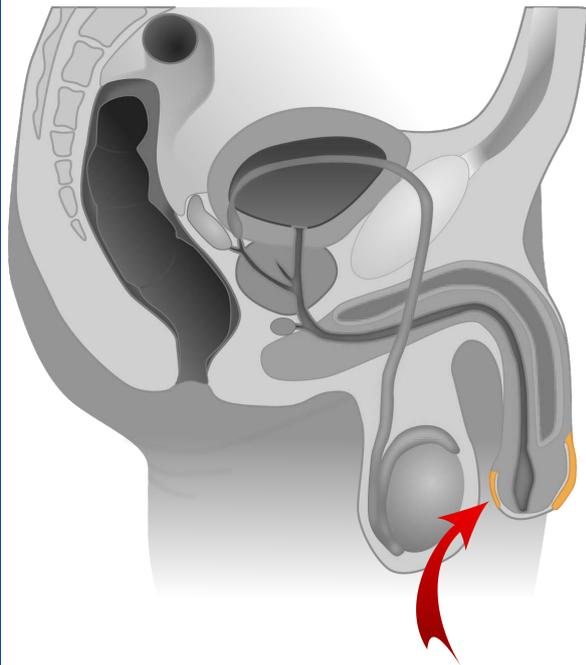

Vorhaut



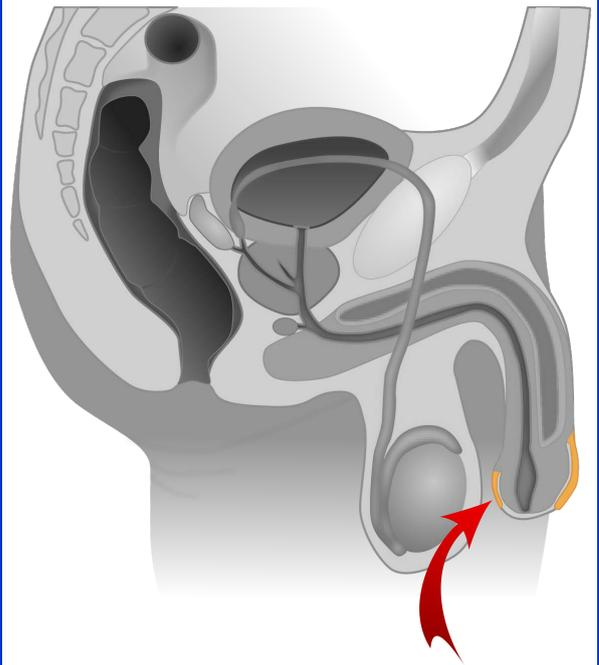

Vorhaut



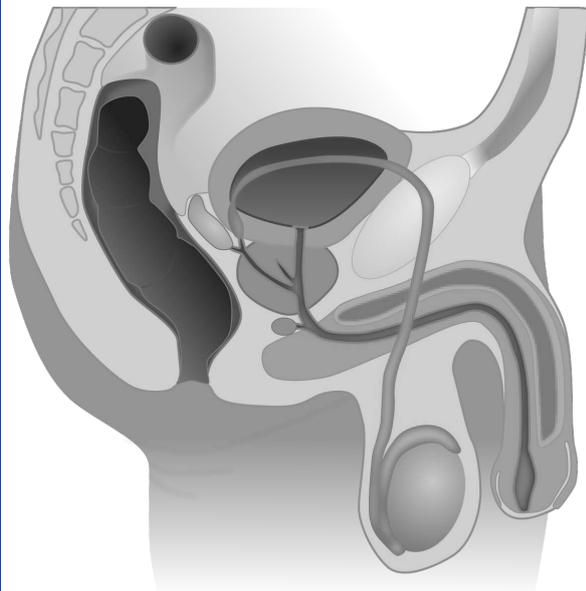

männliche Geschlechtsorgane, schwarz/weiß



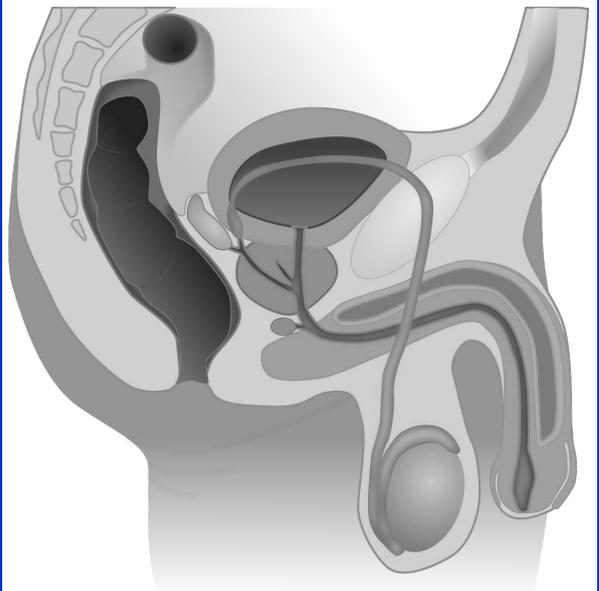

männliche Geschlechtsorgane, schwarz/weiß

Quellen

[Tsaitgaist, Male anatomy blank](#), Bild gedreht, schwarz/weiß eingefärbt und einzelne farbige Anatomieteile draufgelegt , [CC BY-SA 3.0](#)

[Arrow Red Up - Free vector graphic on Pixabay](#)