sistema riproduttivo
maschile



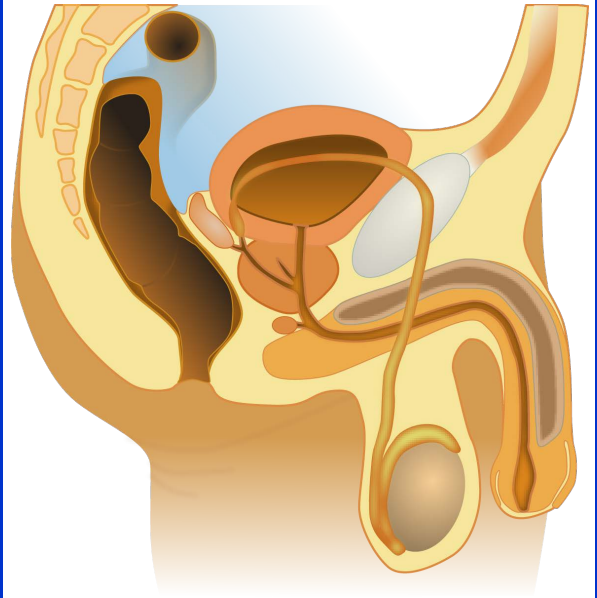

sistema riproduttivo
maschile



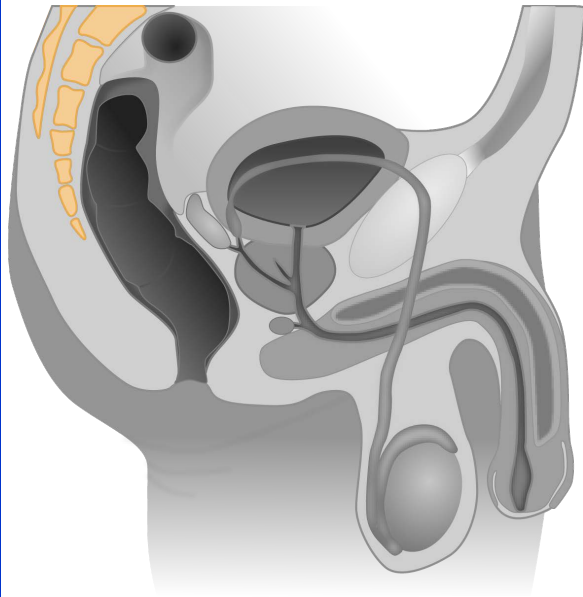

colonna vertebrale



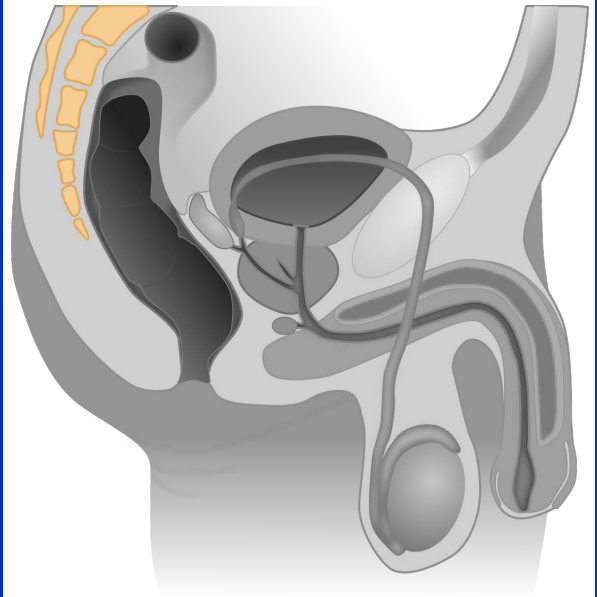

colonna vertebrale



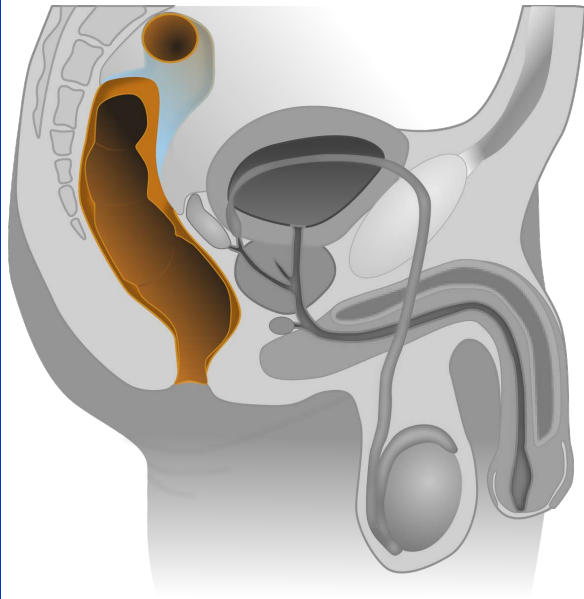

intestino crasso



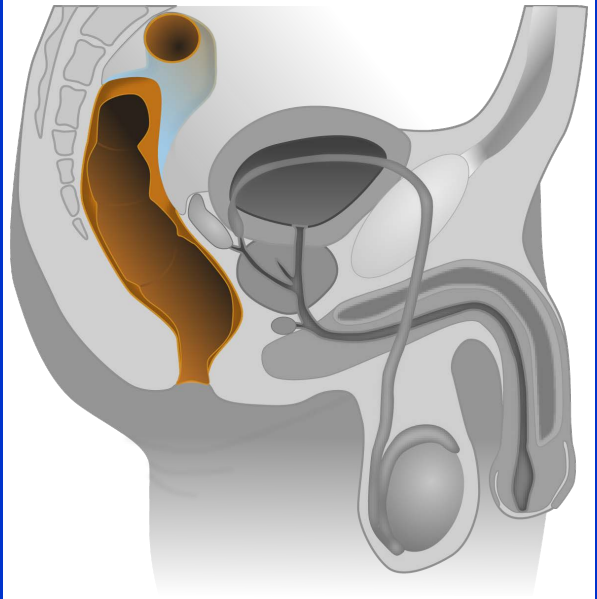

intestino crasso



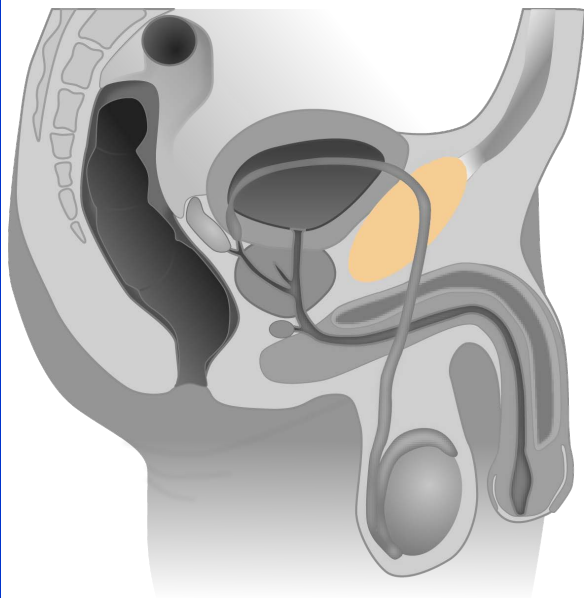

osso pubico



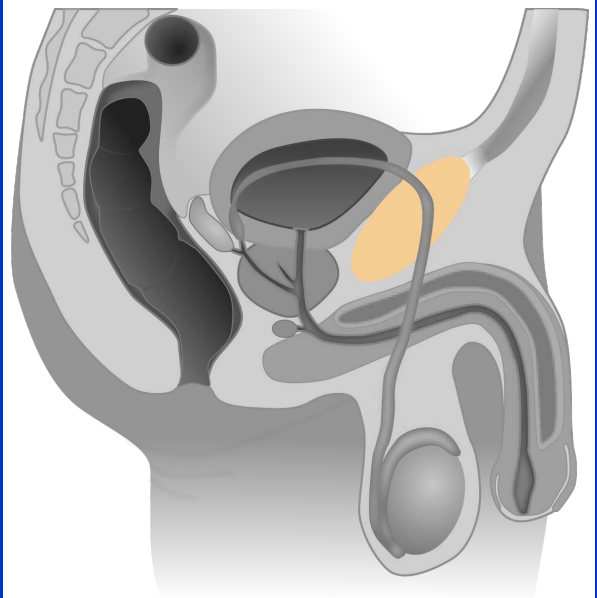

osso pubico



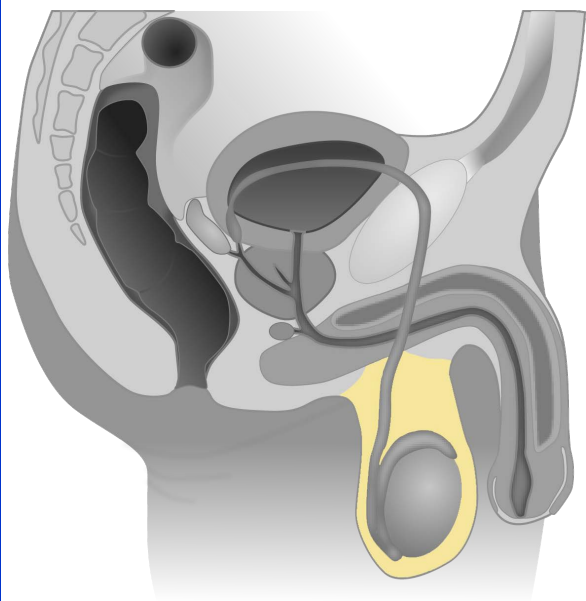

scroto



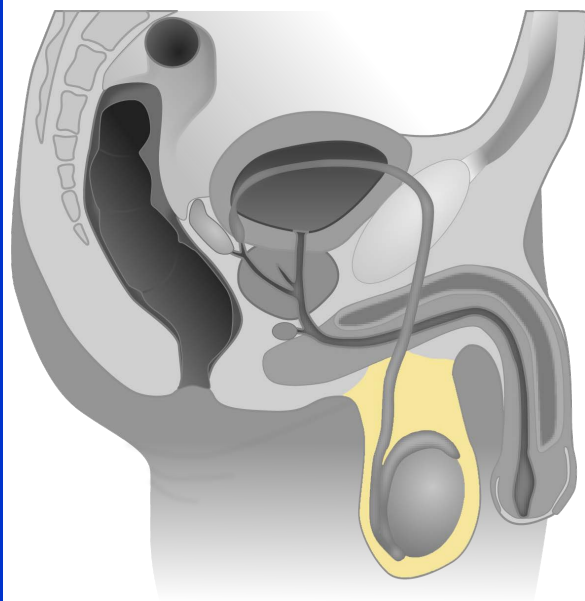

scroto



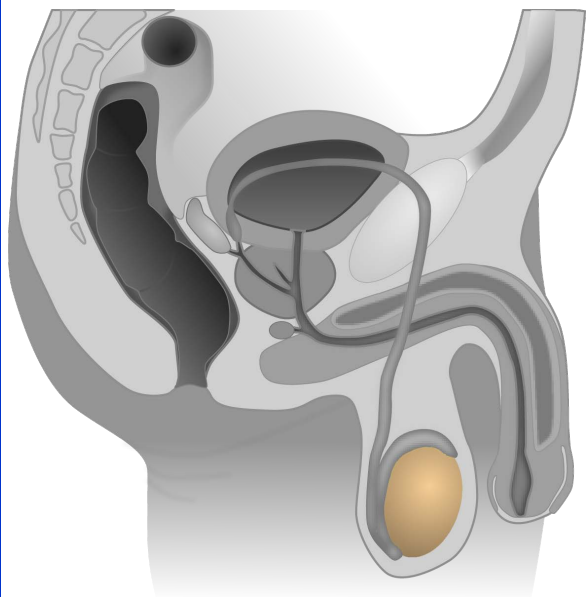

testicolo



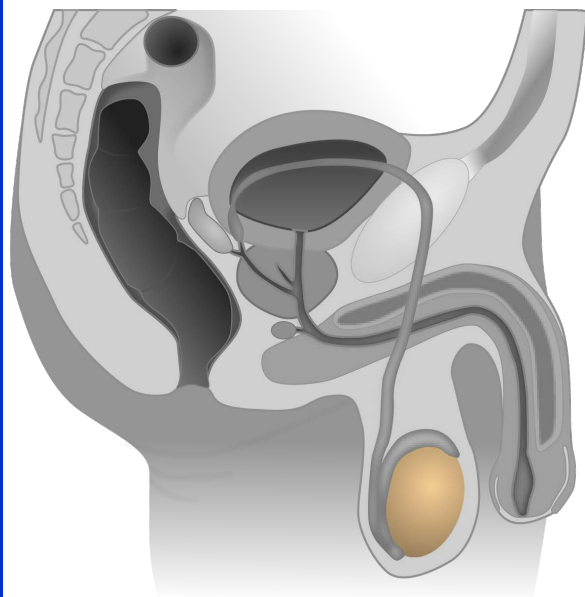

testicolo



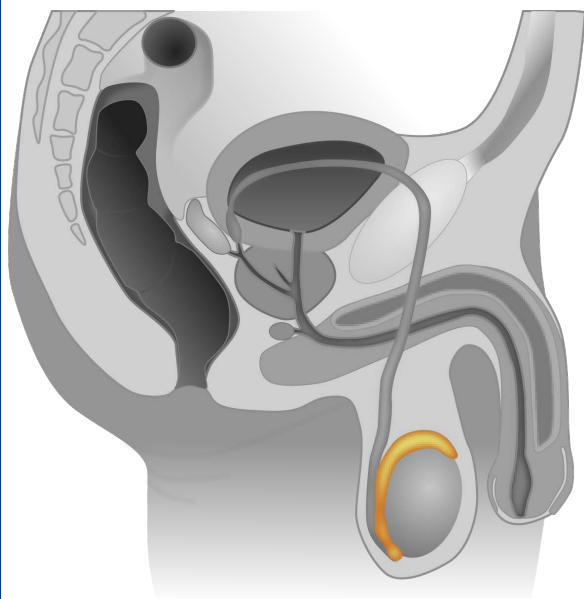

epididimo



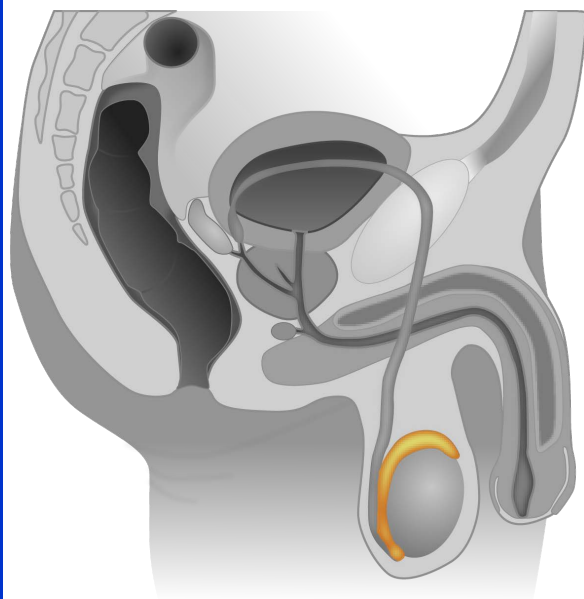

epididimo



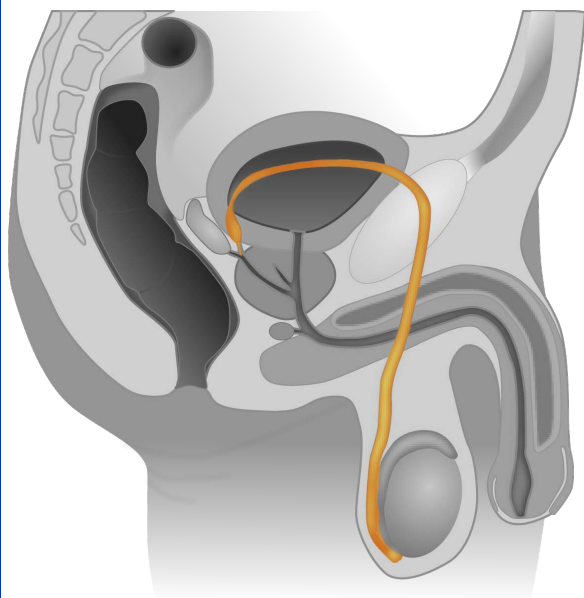

dotto deferente



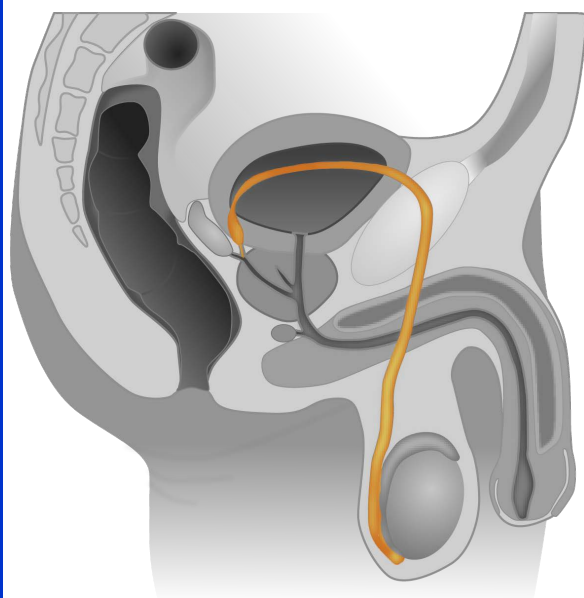

dotto deferente



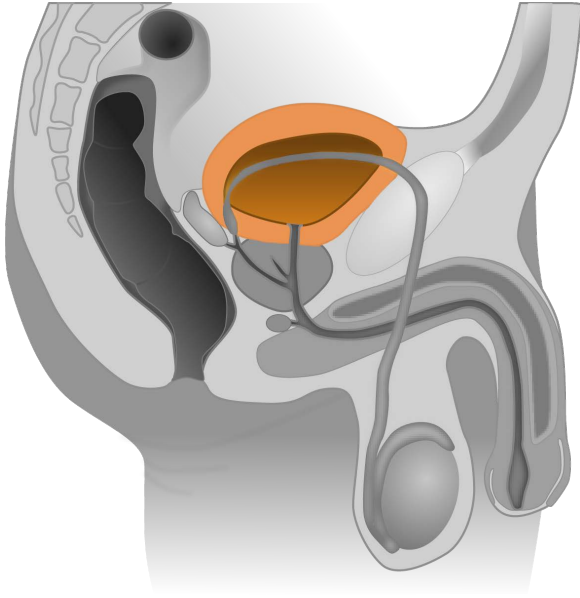

vescica urinaria



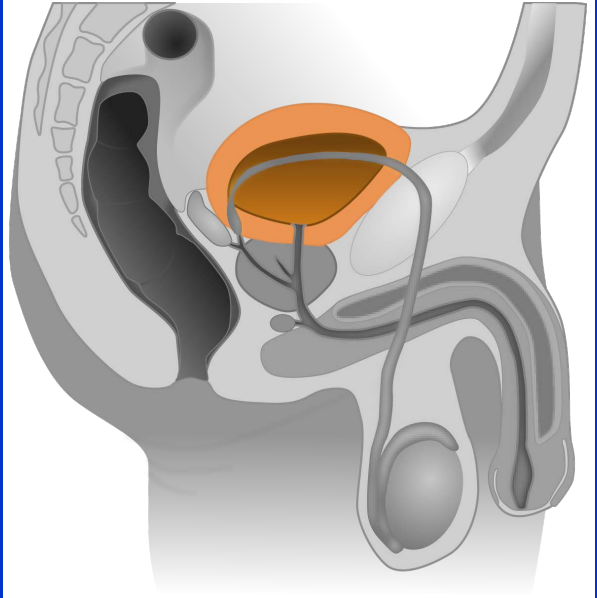

vescica urinaria



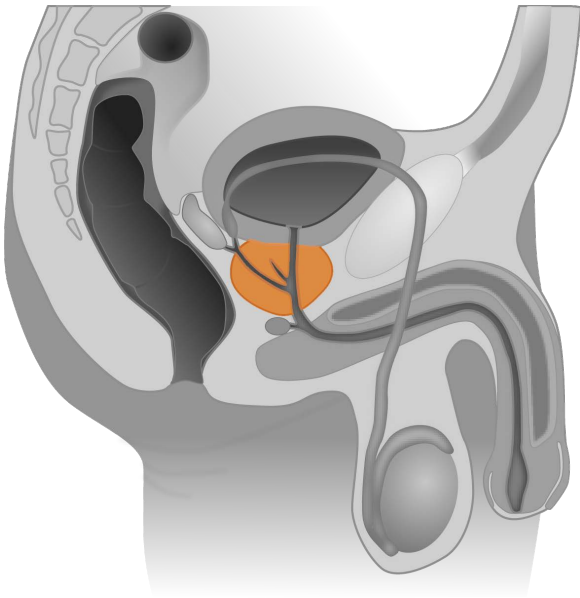

prostata



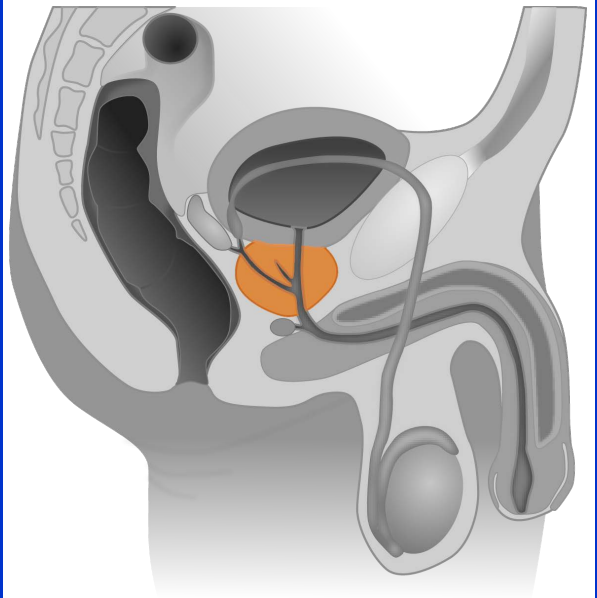

prostata



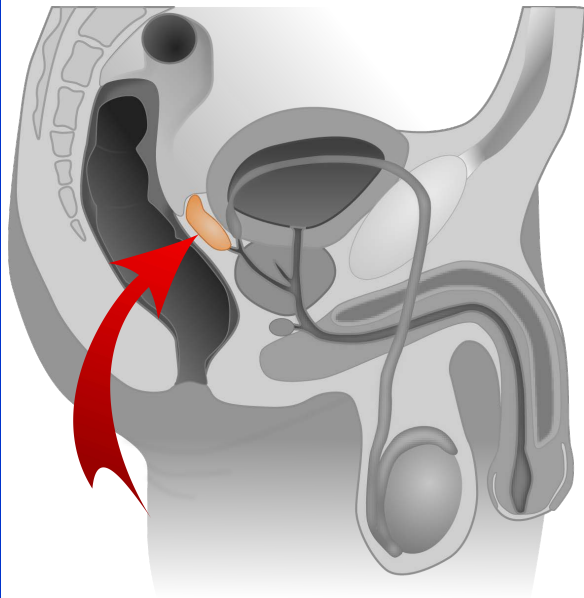

vescicole seminali



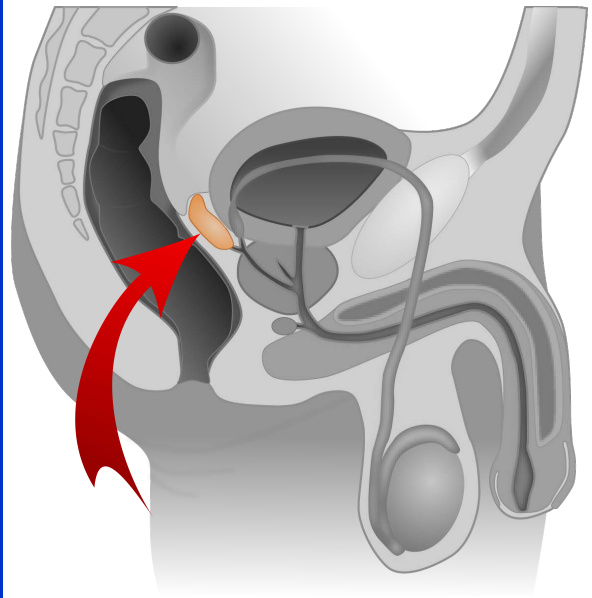

vescicole seminali



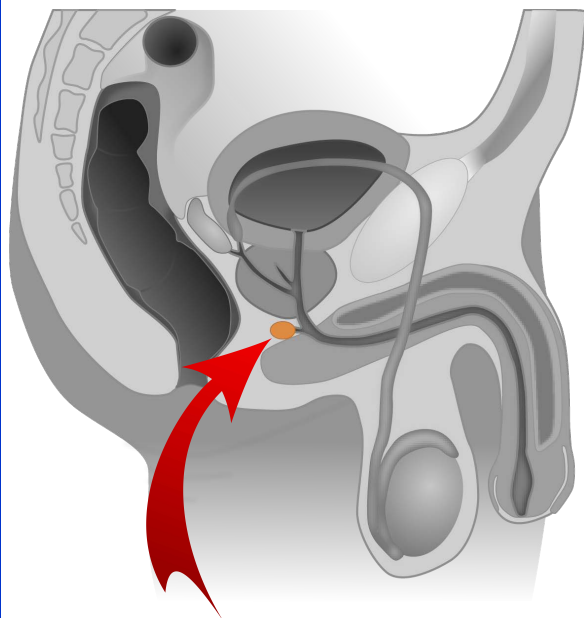

ghiandole diaframmatiche
bulbouretrali



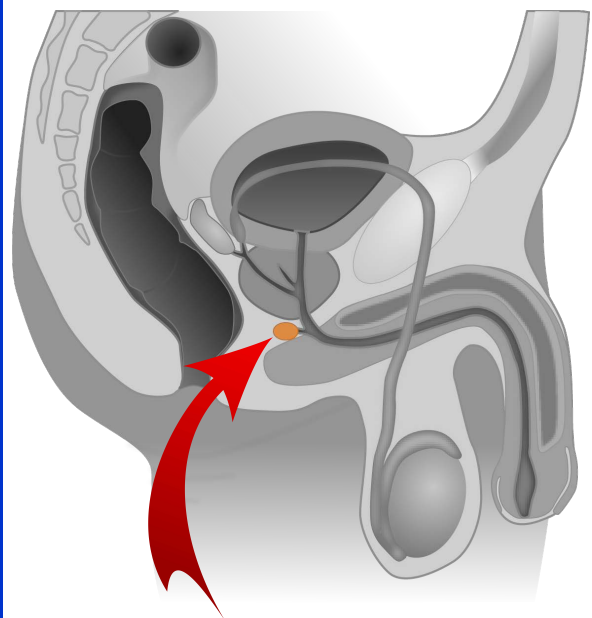

ghiandole diaframmatiche
bulbouretrali



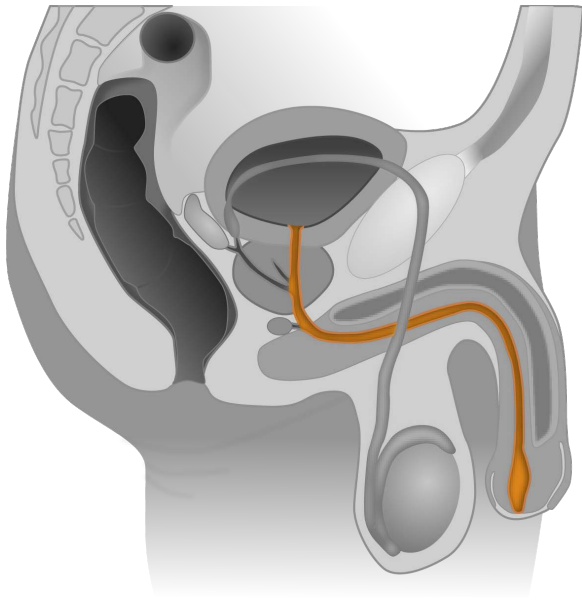

uretra



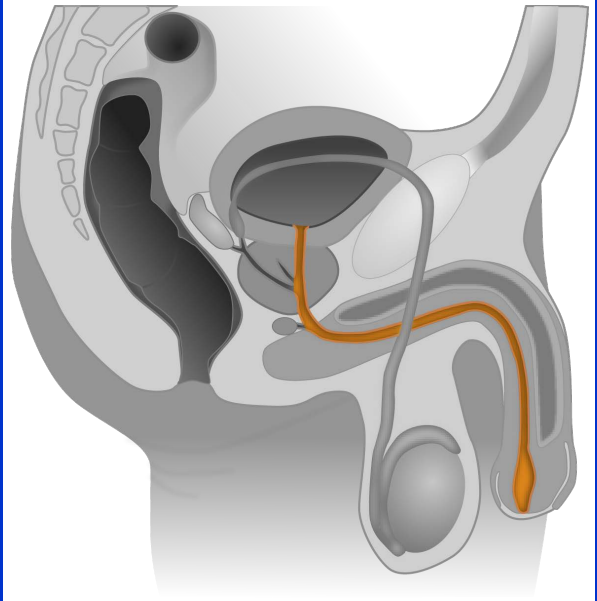

uretra



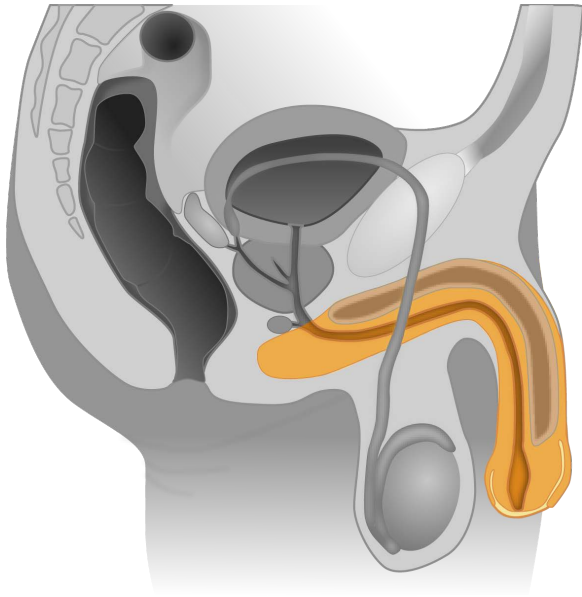

pene



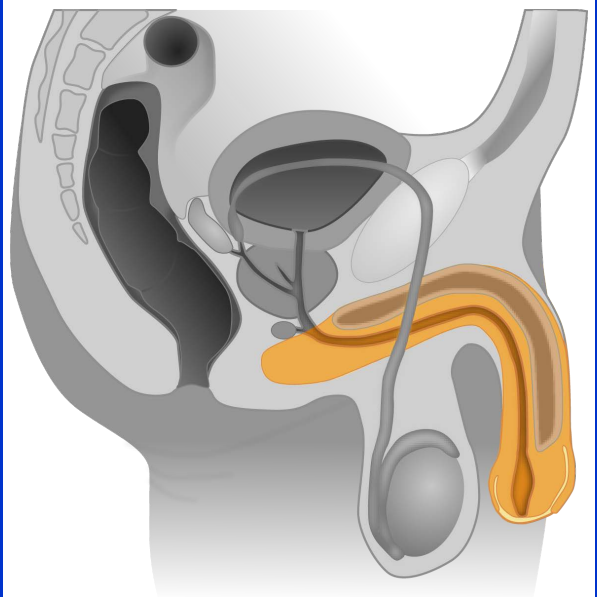

pene



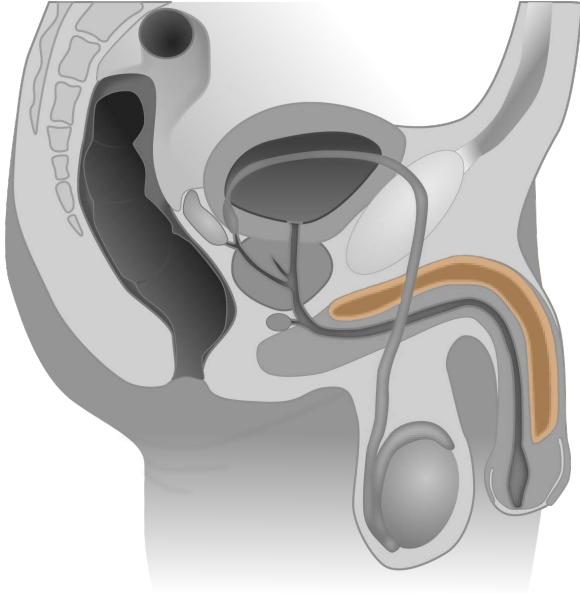

corpo cavernoso



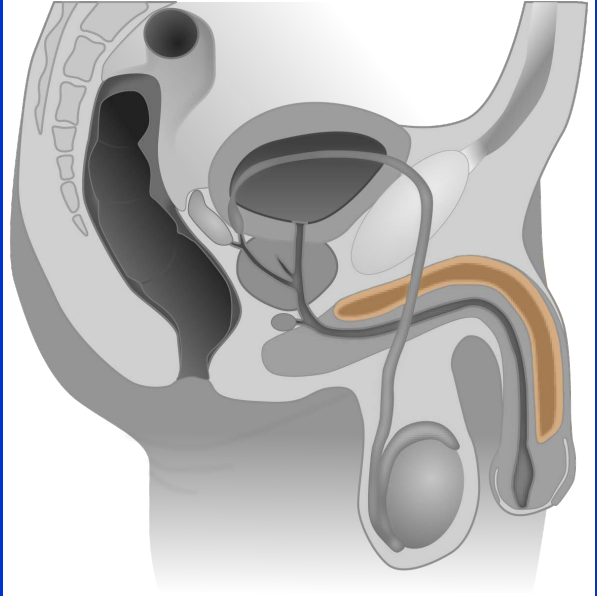

corpo cavernoso



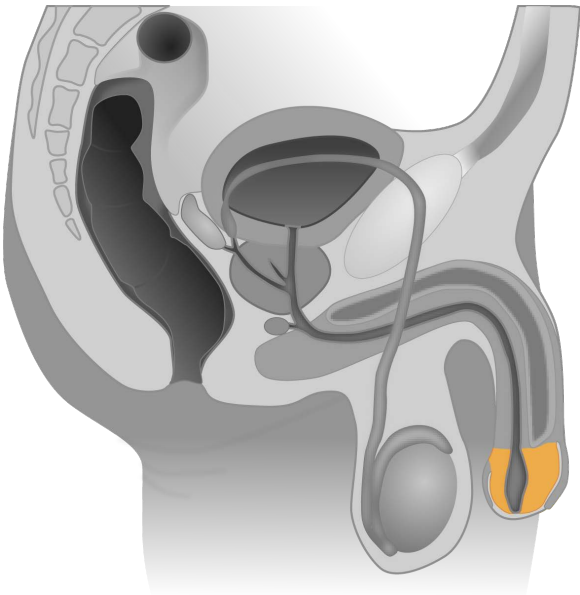

glande



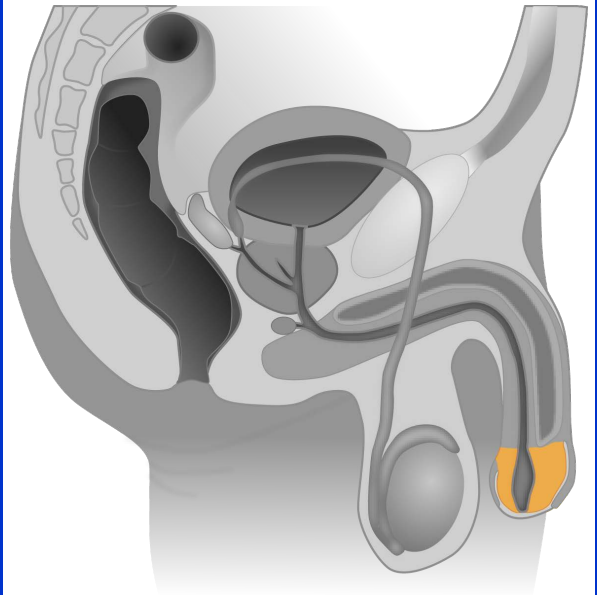

glande



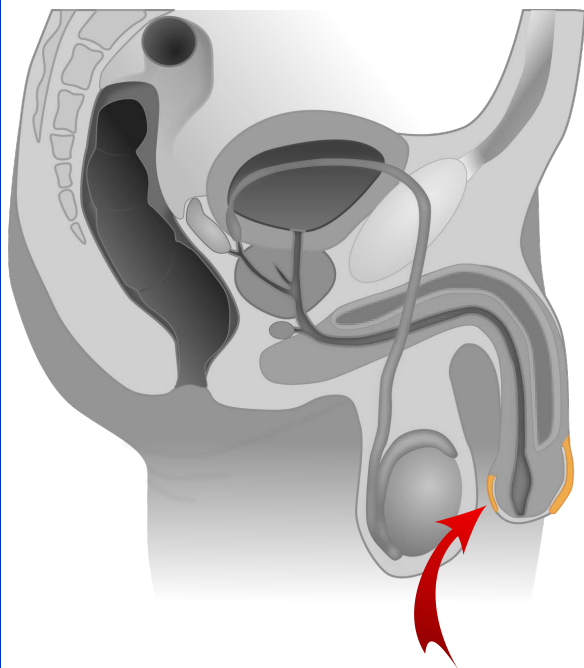

prepuzio



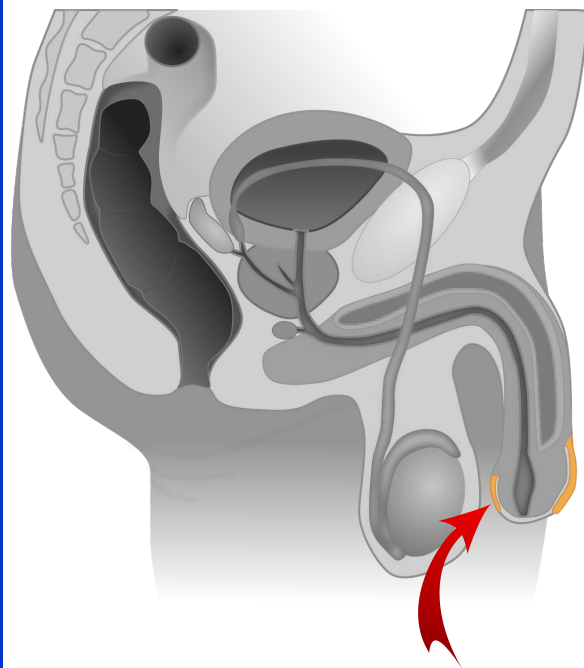

prepuzio



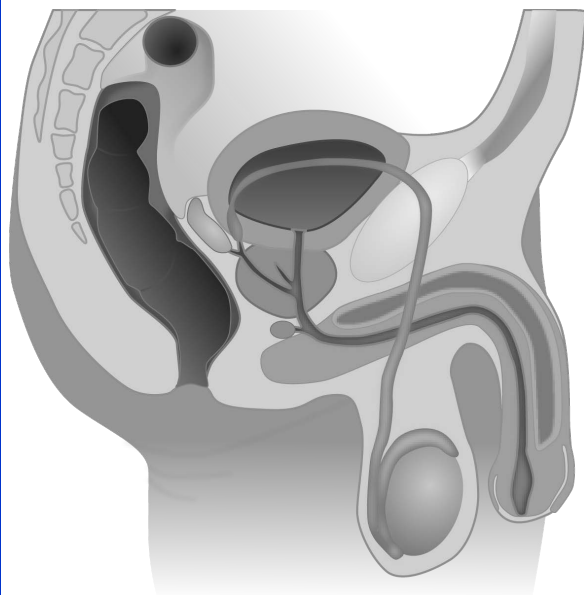

sistema riproduttivo
maschile, bianco e nero



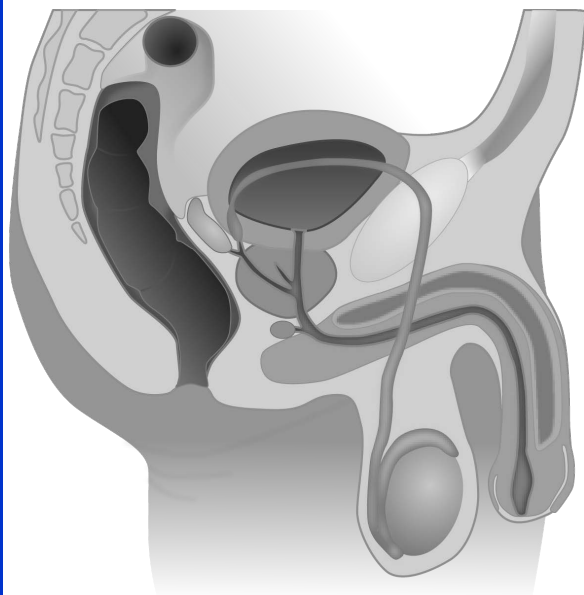

sistema riproduttivo
maschile, bianco e nero

Quellen

[Tsaitgaist, Male anatomy blank](#), Bild gedreht, schwarz/weiß eingefärbt und einzelne farbige Anatomieteile draufgelegt , [CC BY-SA 3.0](#)

[Arrow Red Up - Free vector graphic on Pixabay](#)