cranio umano



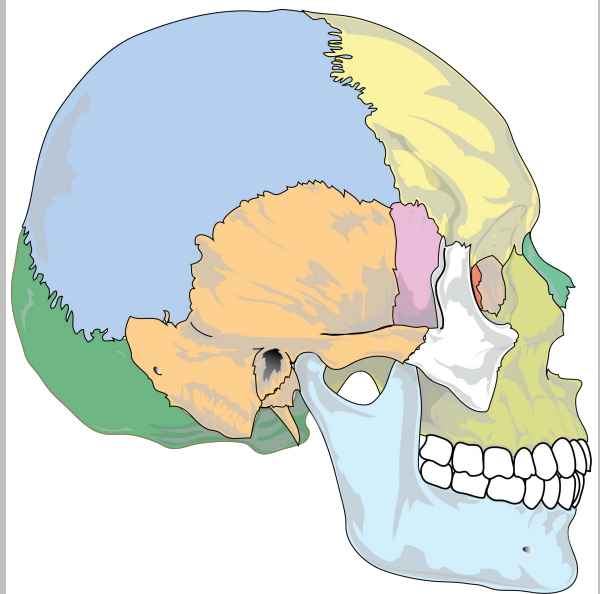

cranio umano



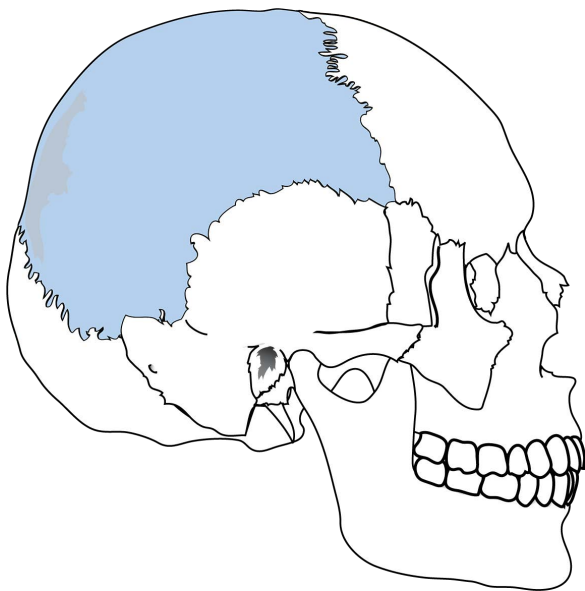

osso parietale



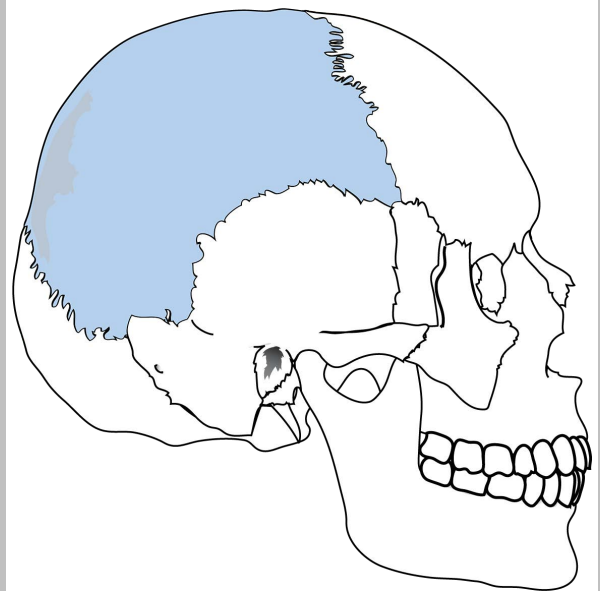

osso parietale



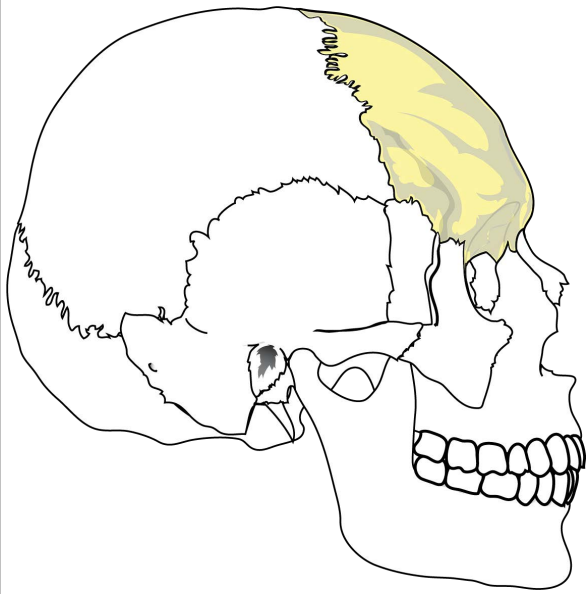

osso frontale



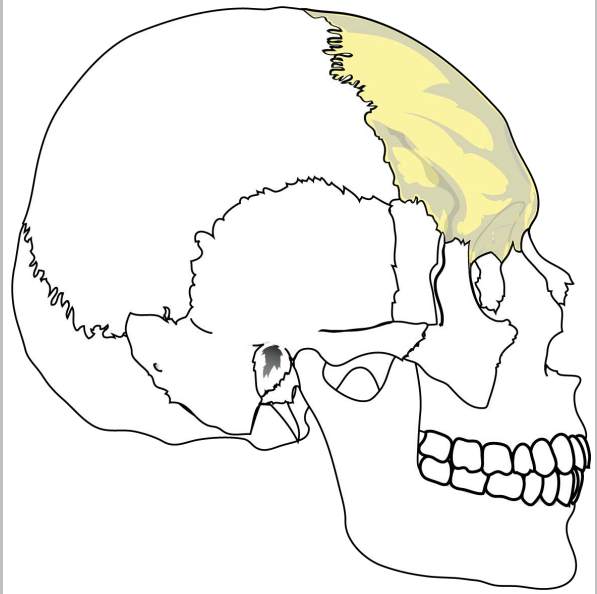

osso frontale



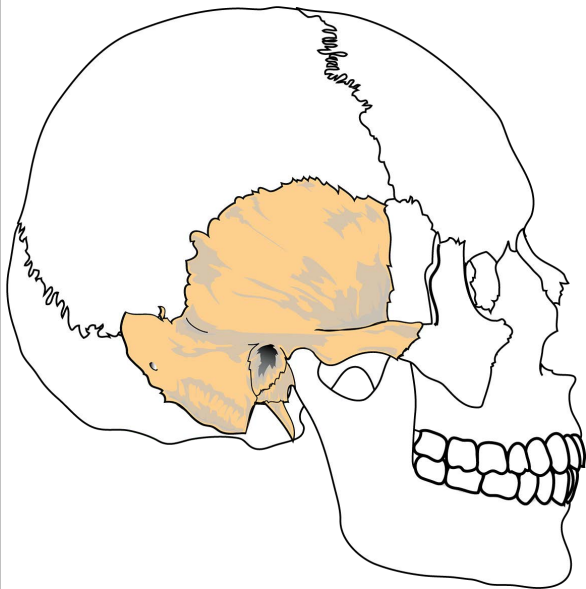

osso temporale



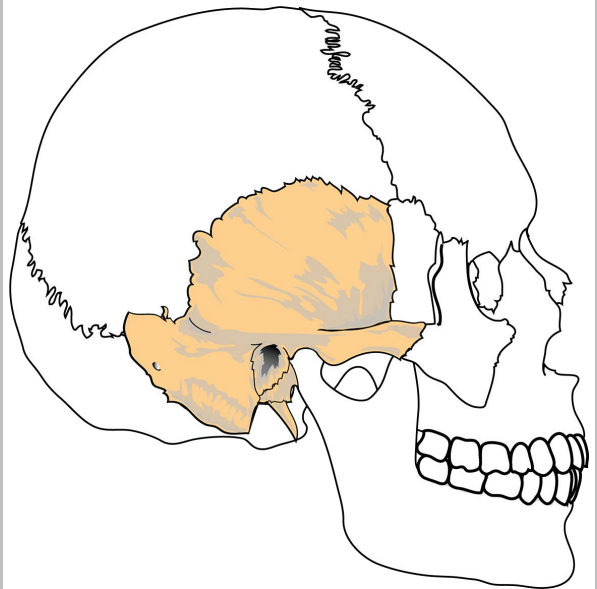

osso temporale



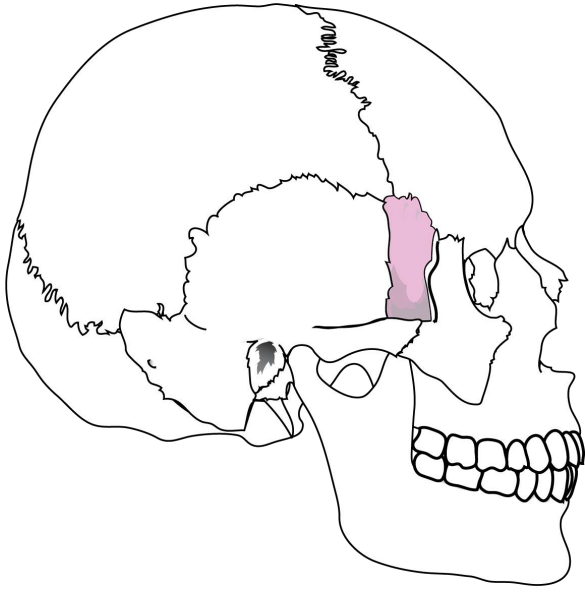

osso sfenoide



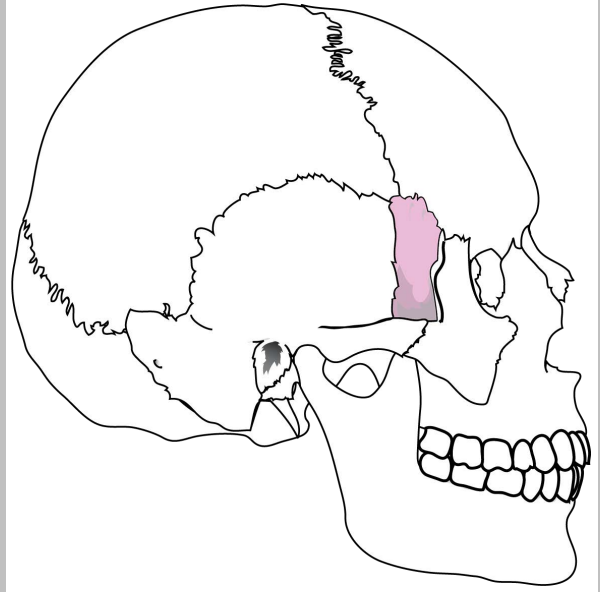

osso sfenoide



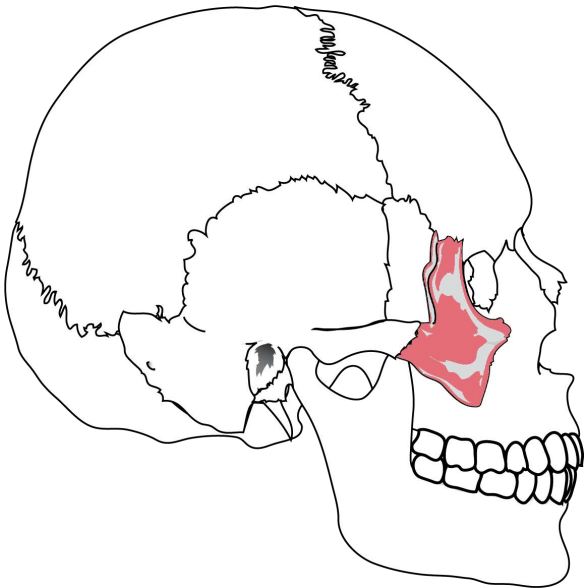

osso zigomatico



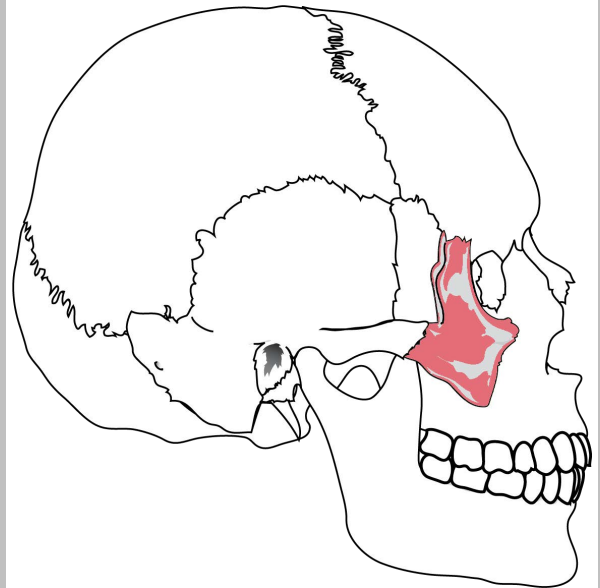

osso zigomatico



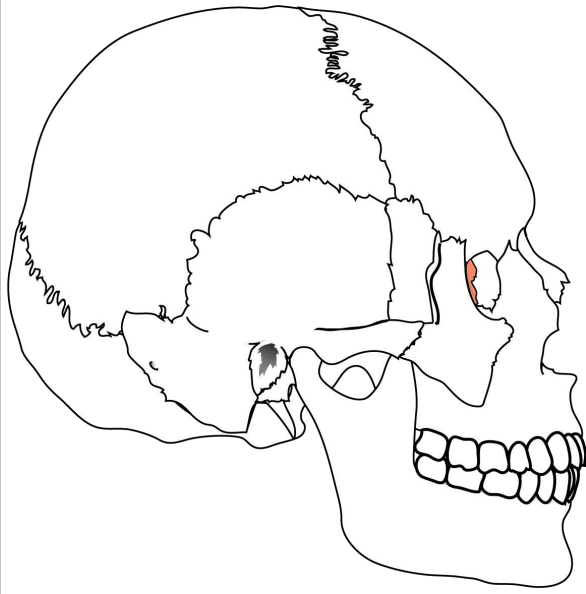

osso etmoide



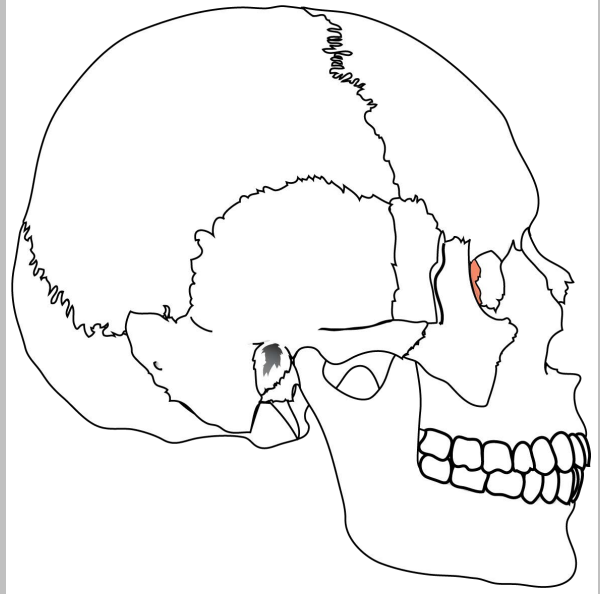

osso etmoide



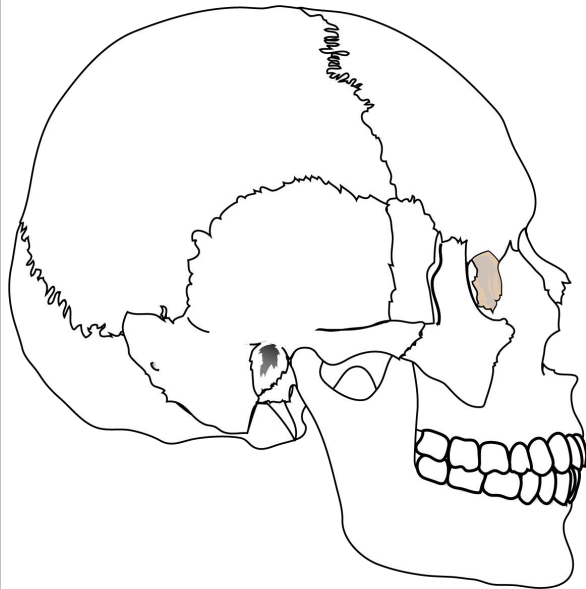

osso lacrimale



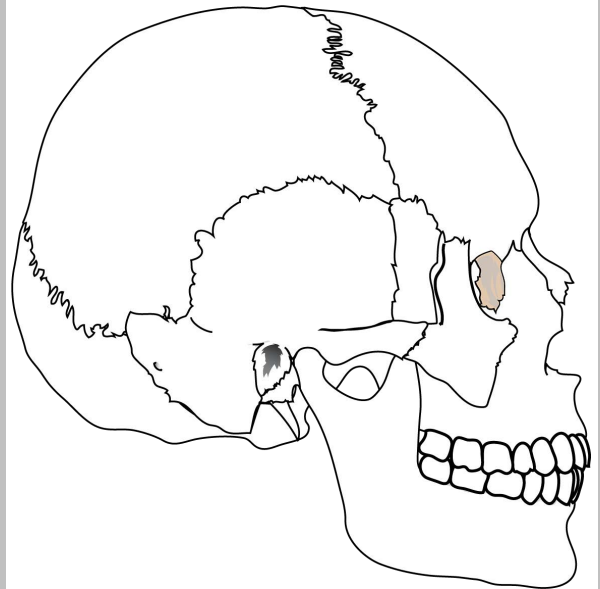

osso lacrimale



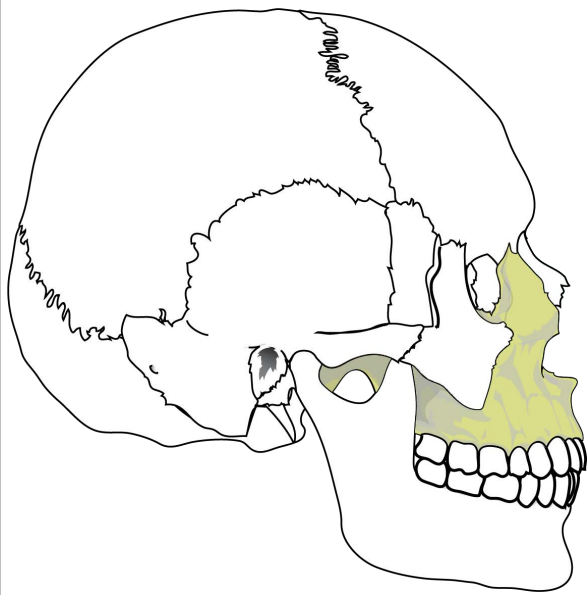

osso mascellare



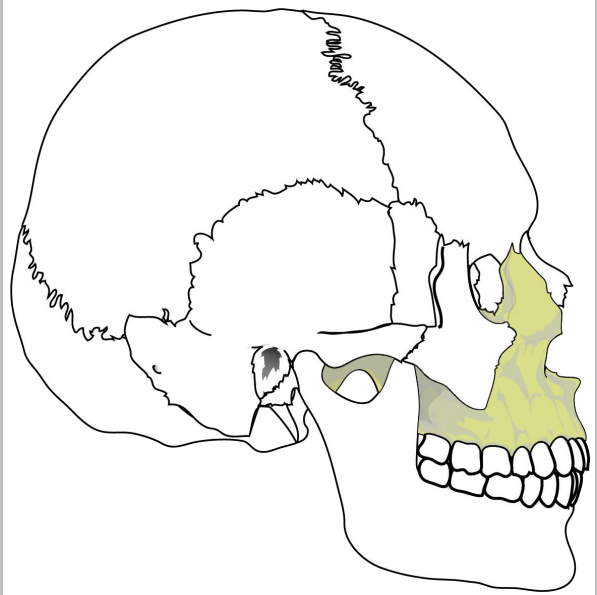

osso mascellare



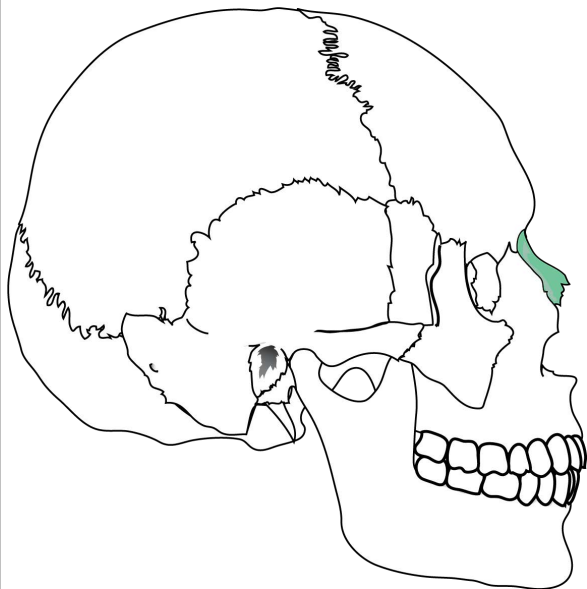

osso nasale



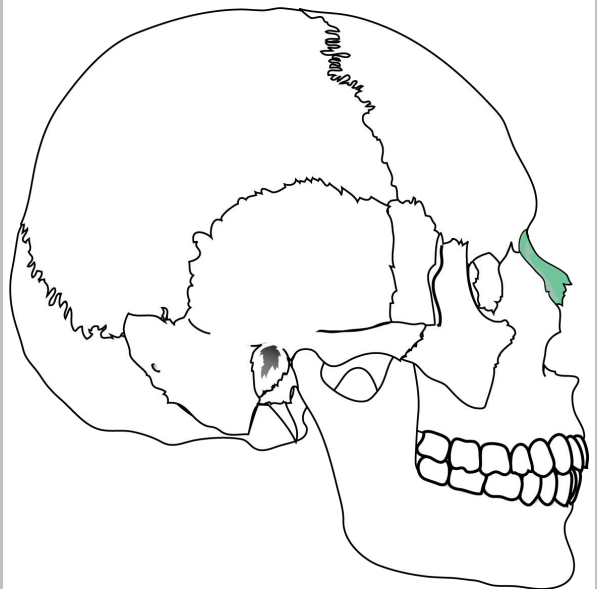

osso nasale



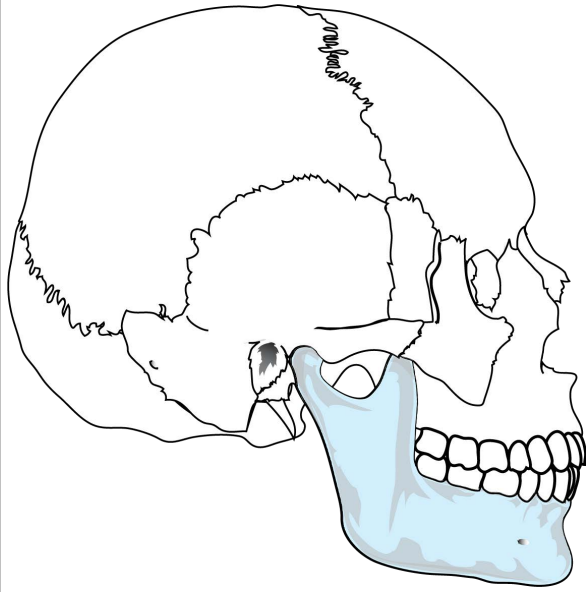

mandibola



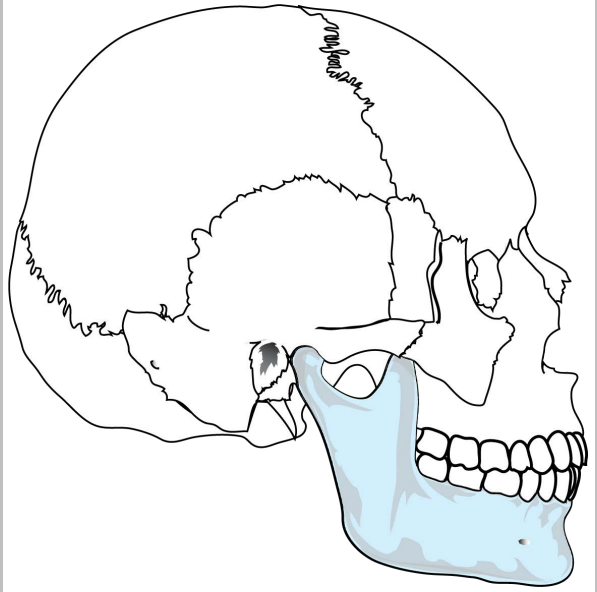

mandibola



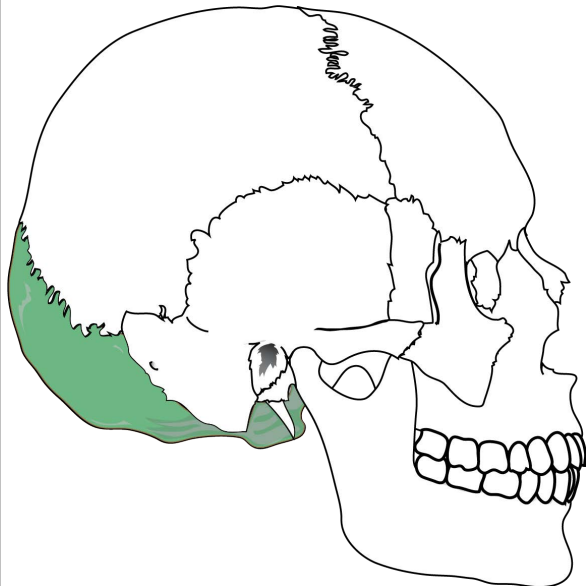

osso occipitale



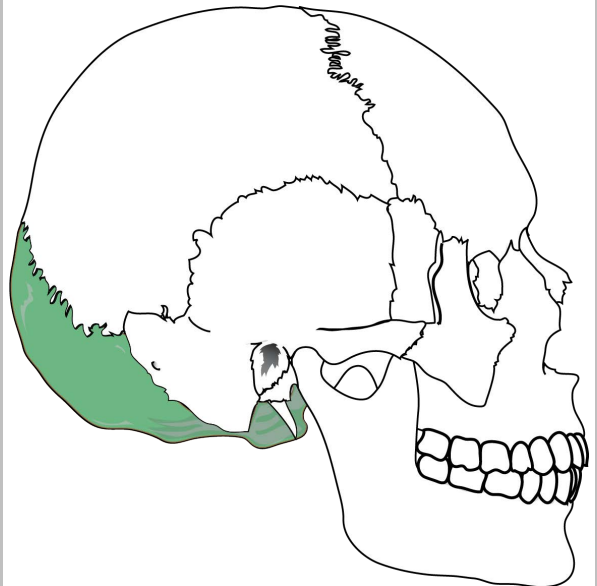

osso occipitale



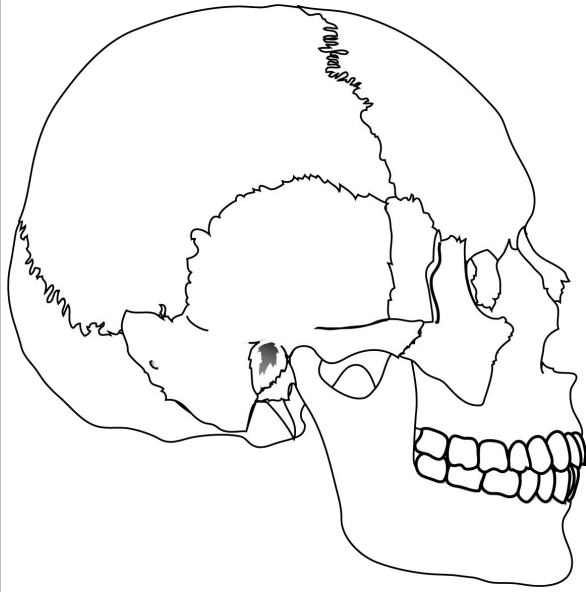

cranio umano
bianco



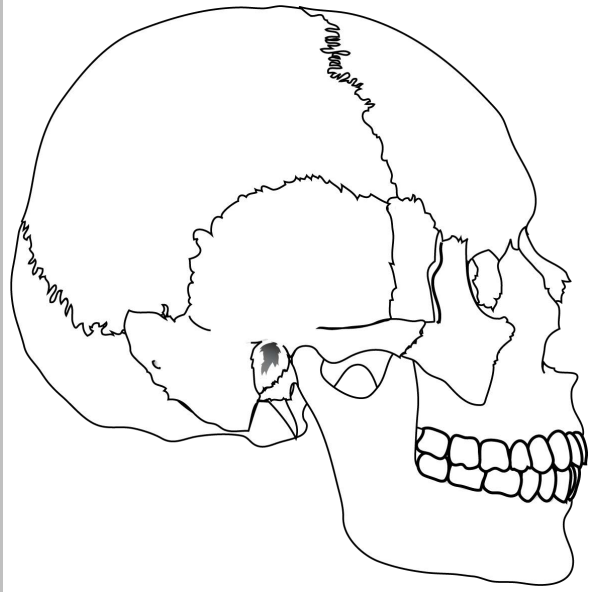

cranio umano
bianco

Quellen

[File:Crâne nolables.svg - Wikimedia Commons](#)

[Crâne 2.svg](#): LadyofHats [Jcwf](#), [Crâne nolables](#), Farben entfernt, rote Linien entfernt, [CC0 1.0](#)

[Paola it](#), [Human skull nocolors](#), Schädel gedreht., [CC BY-SA 4.0](#)