

menschliche Hand



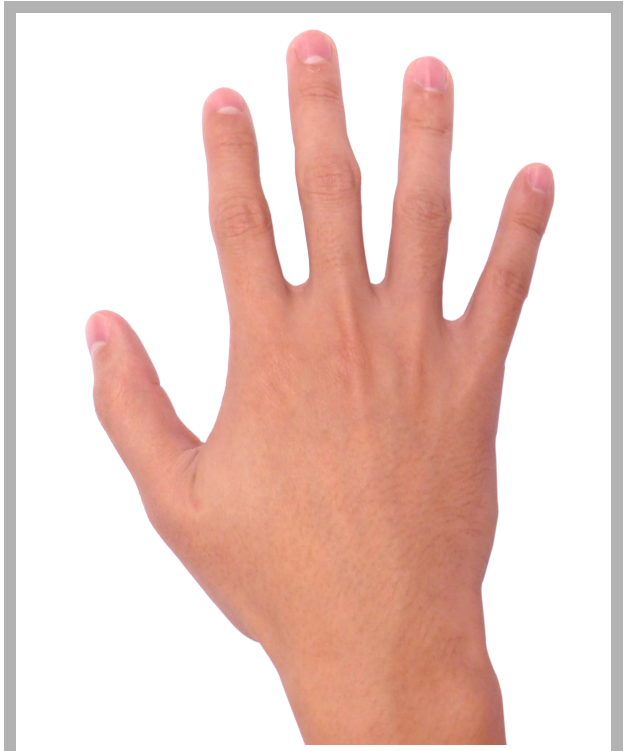

menschliche Hand



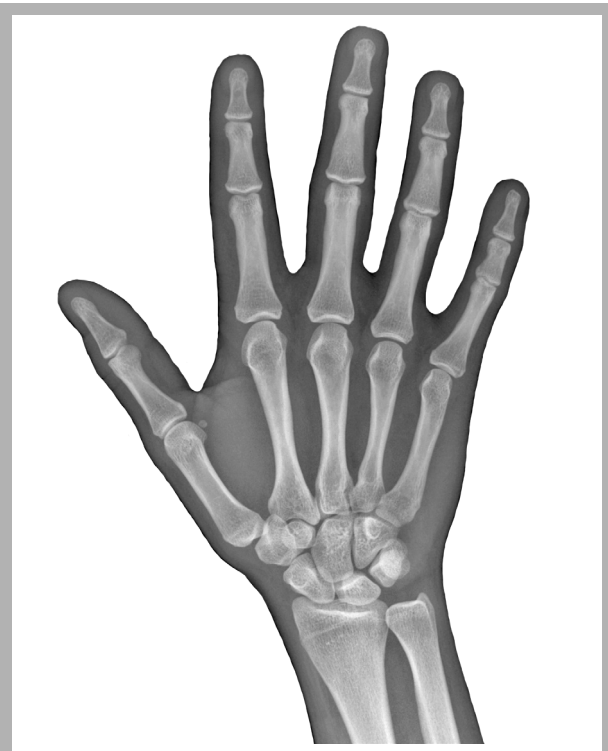

Röntgenbild einer
rechten Hand



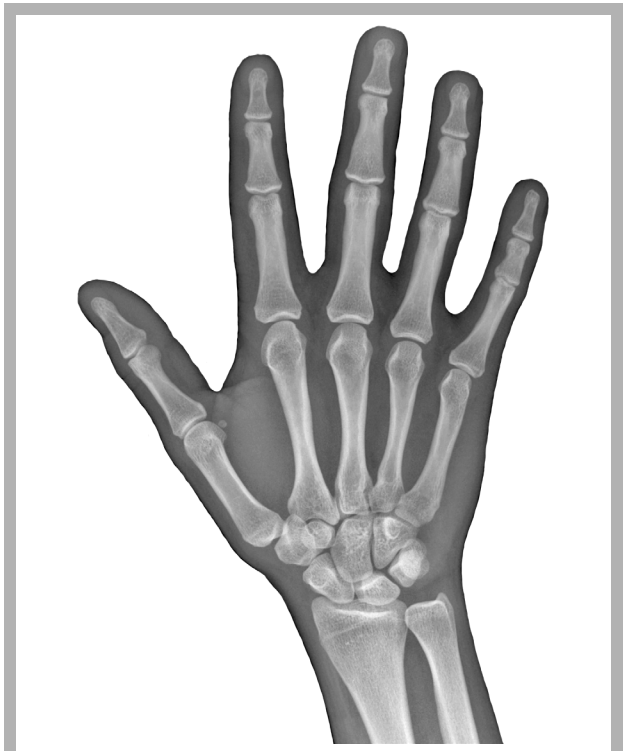

Röntgenbild einer
rechten Hand



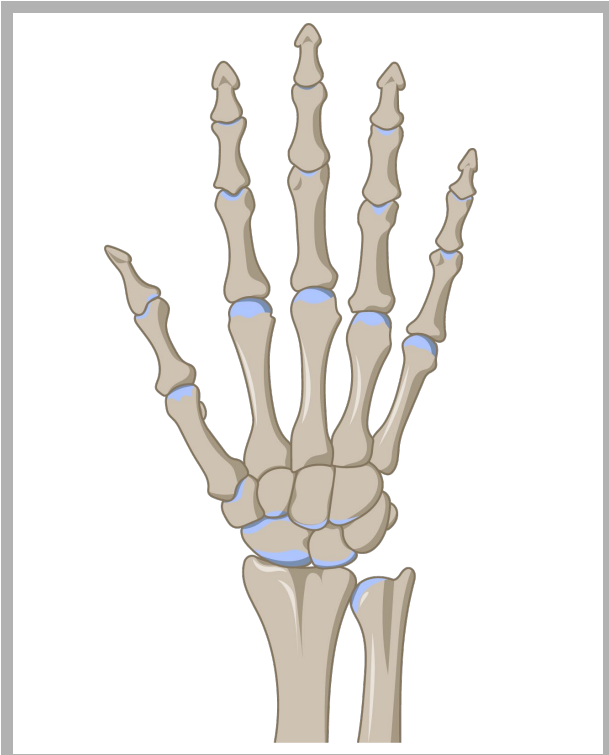

Handknochen



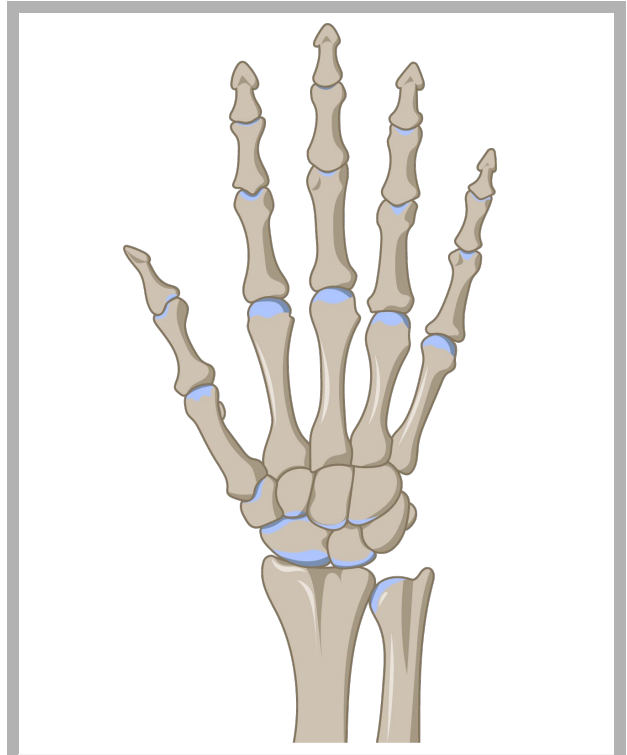

Handknochen



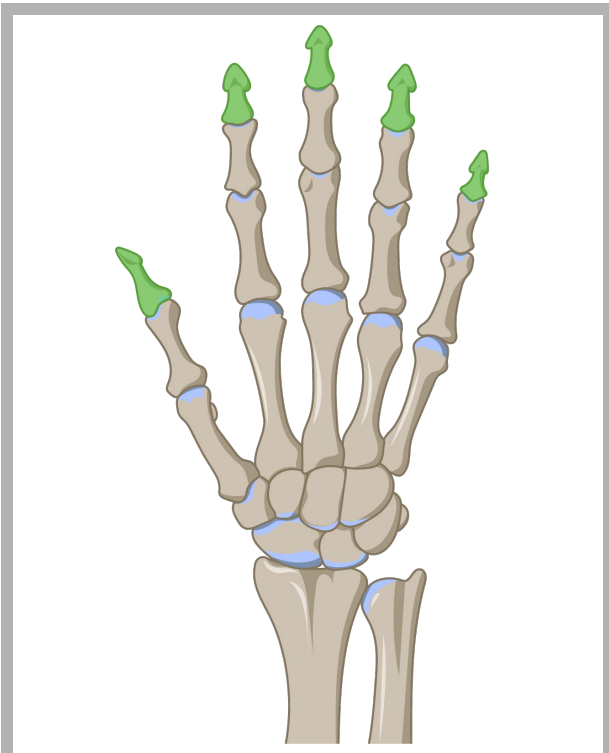

Finger Endglieder



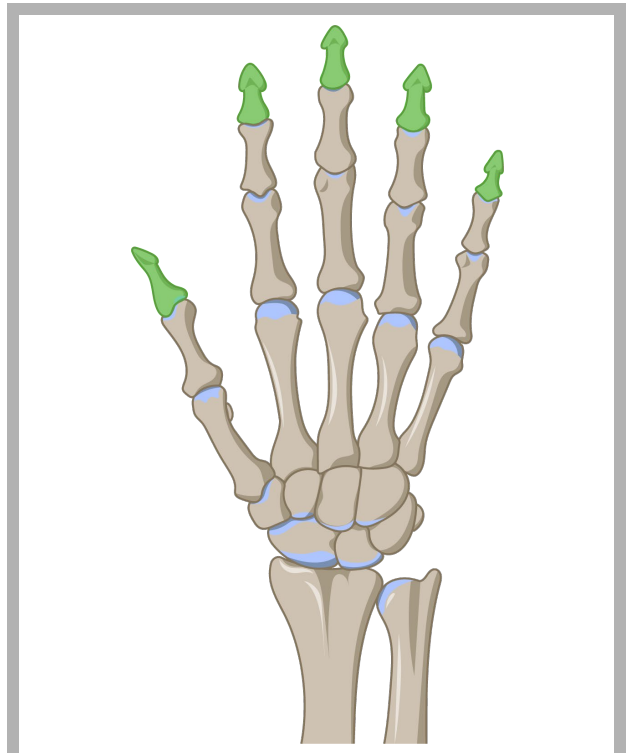

Finger Endglieder



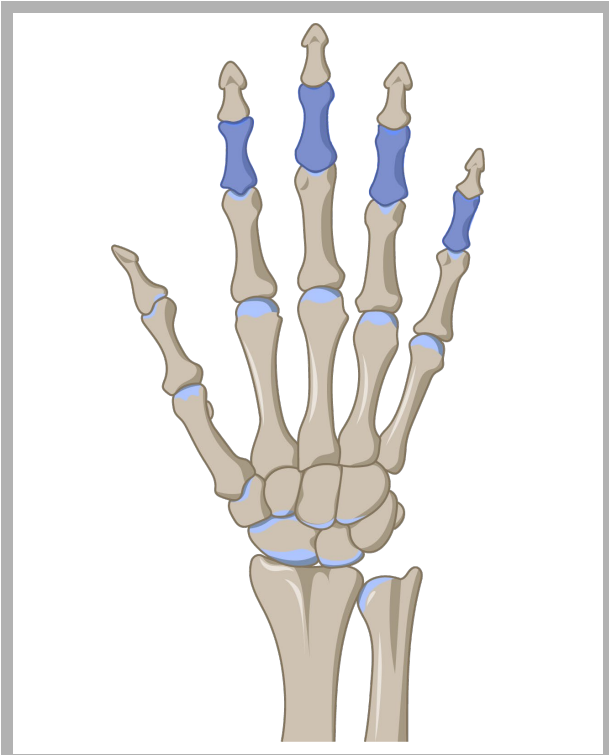

Finger Mittelglieder



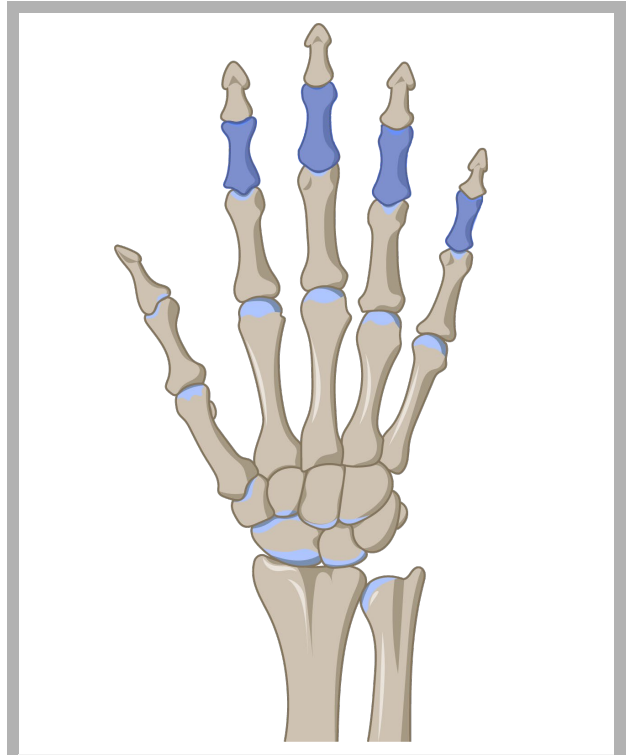

Finger Mittelglieder



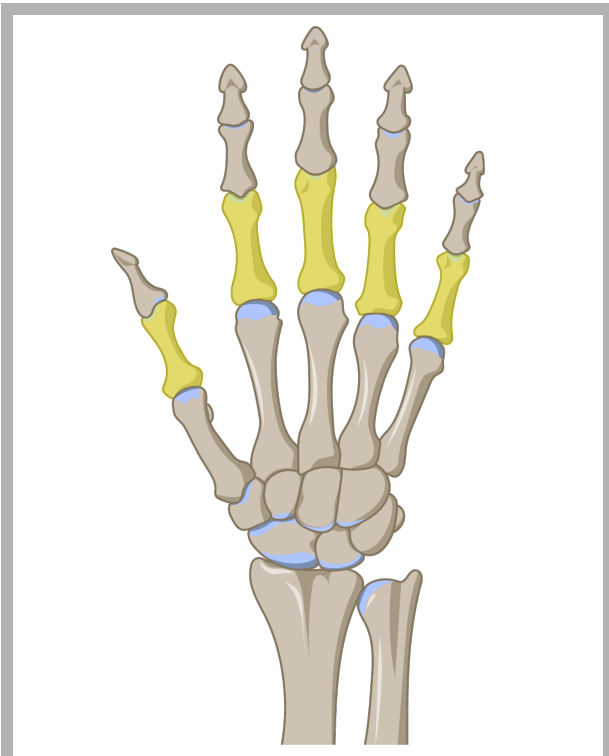

Finger Grundglieder



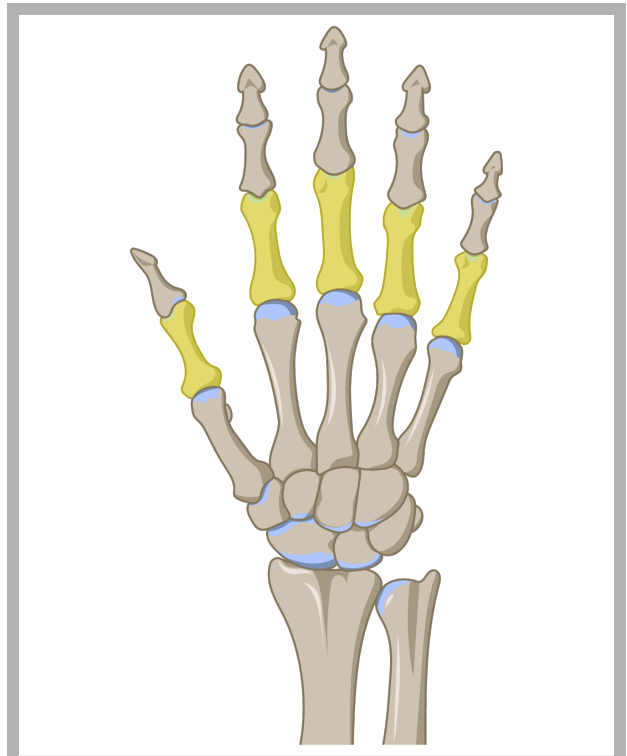

Finger Grundglieder



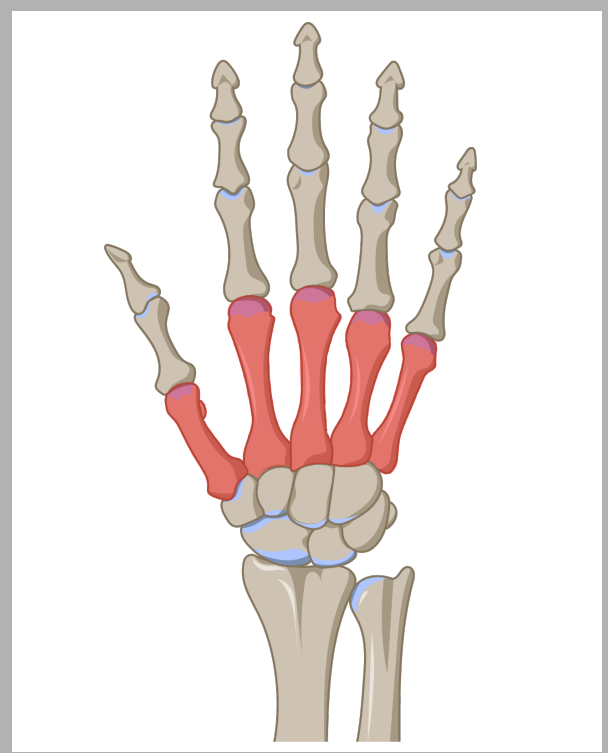

Mittelhandknochen



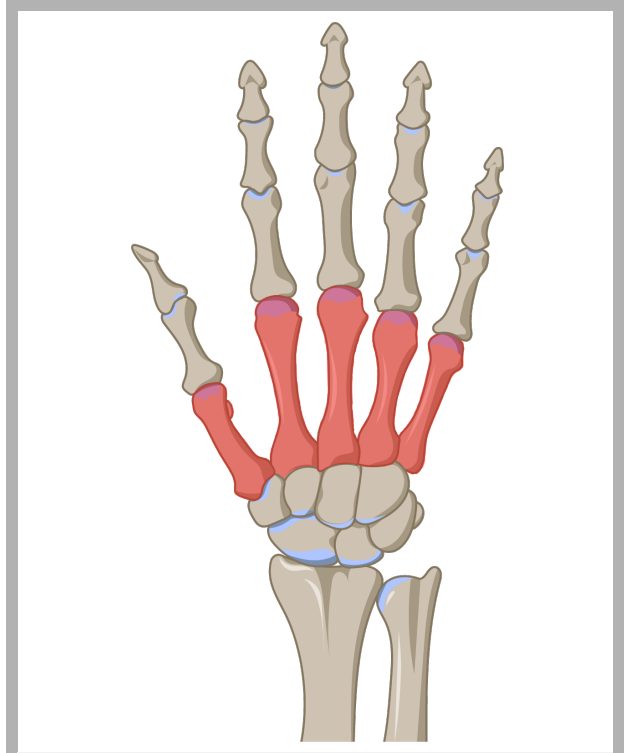

Mittelhandknochen



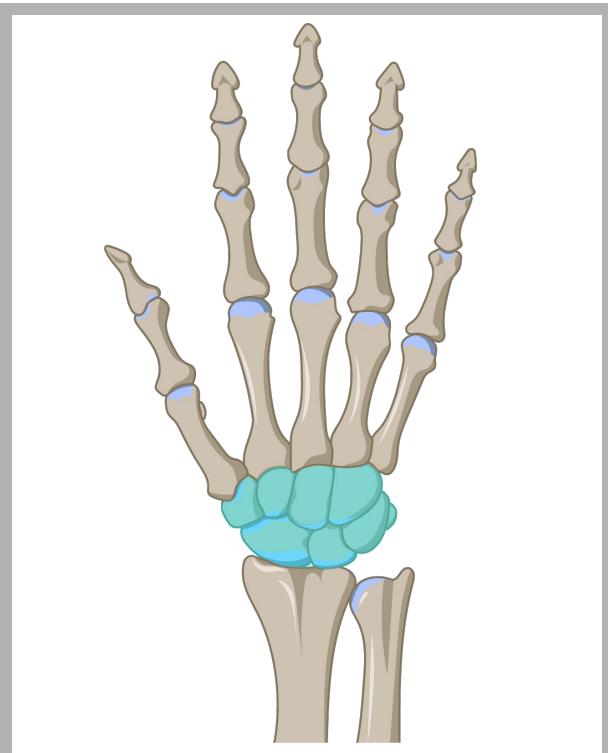

Handwurzelknochen



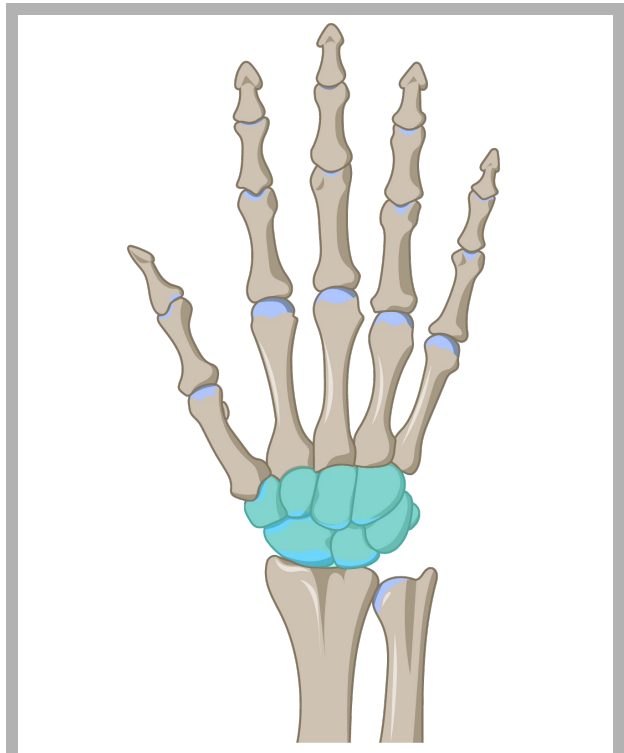

Handwurzelknochen



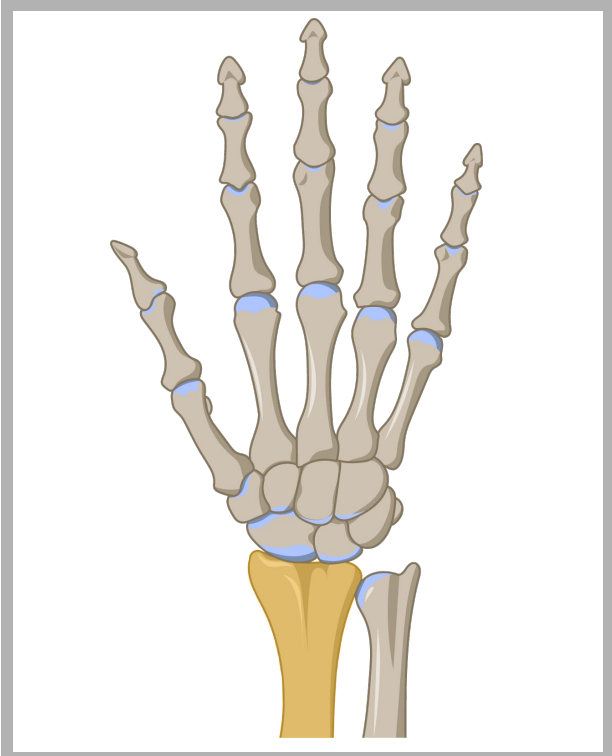

Speiche



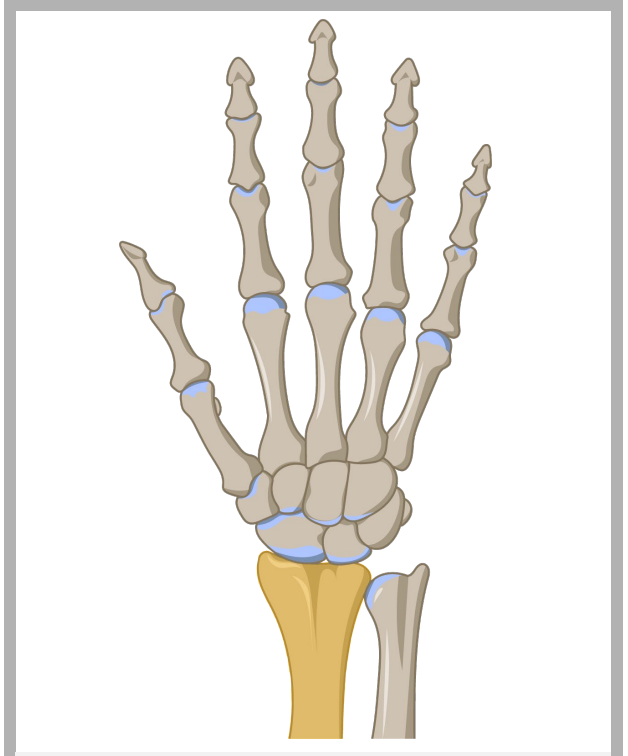

Speiche



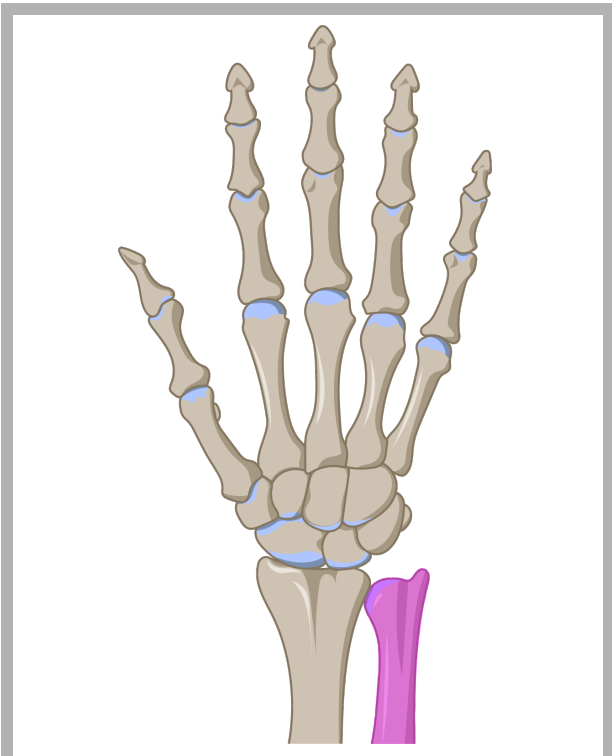

Elle



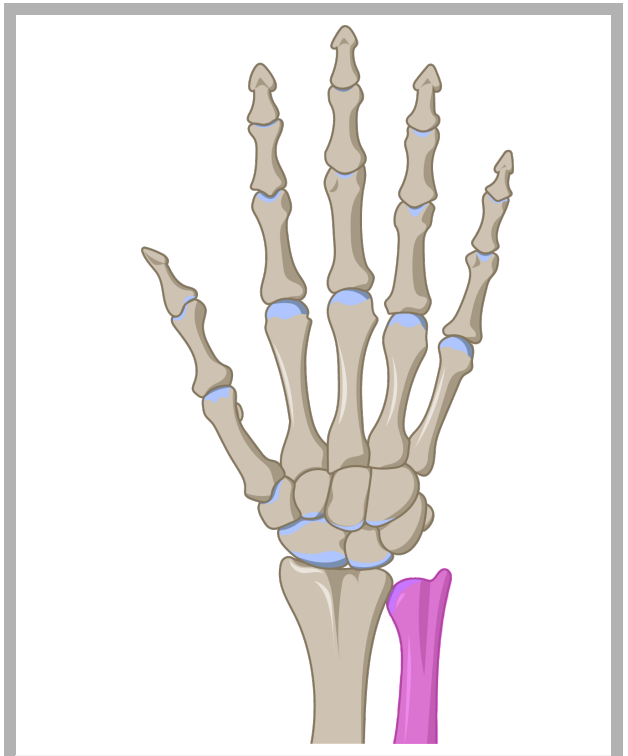

Elle

Quellen

[Hand on flat surface Kostenloser Foto-Download | FreImages](#)

© Nevit Dilmen, [Medical X-Ray imaging EGA04 nevit](#), Hand freigestellt, [CC BY-SA 3.0](#)

DataBase Center for Life Science (DBCLS), [202110 Posterior view of bones of right hand](#), Einzelne anatomische Elemente farbig angemalt, [CC BY 4.0](#)