aparato reproductor
masculino



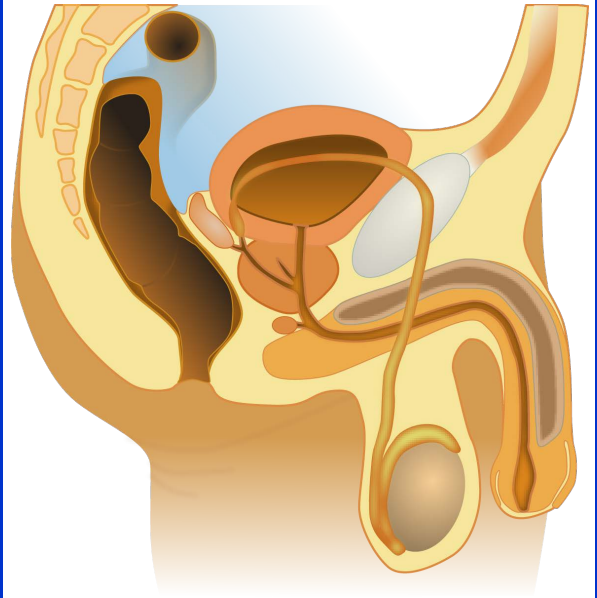

aparato reproductor
masculino



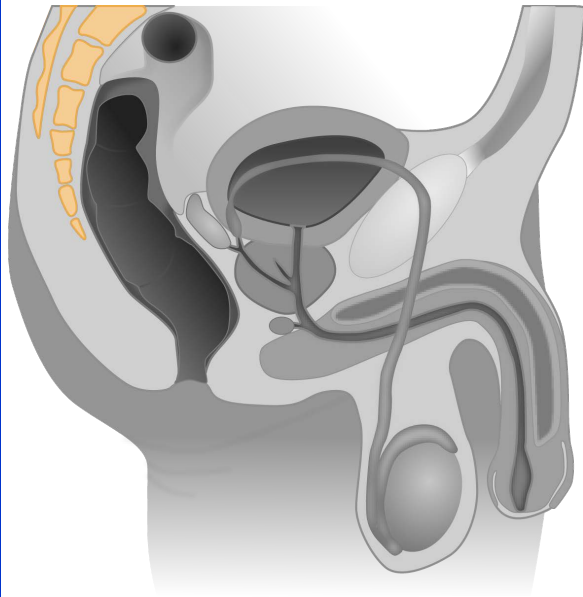

columna vertebral



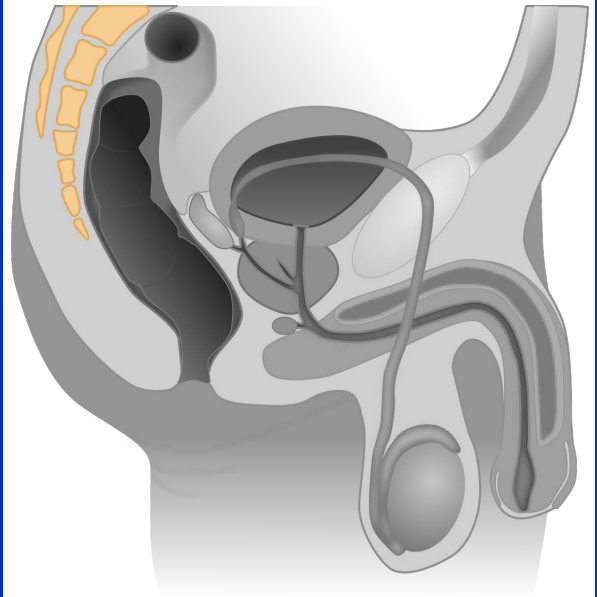

columna vertebral



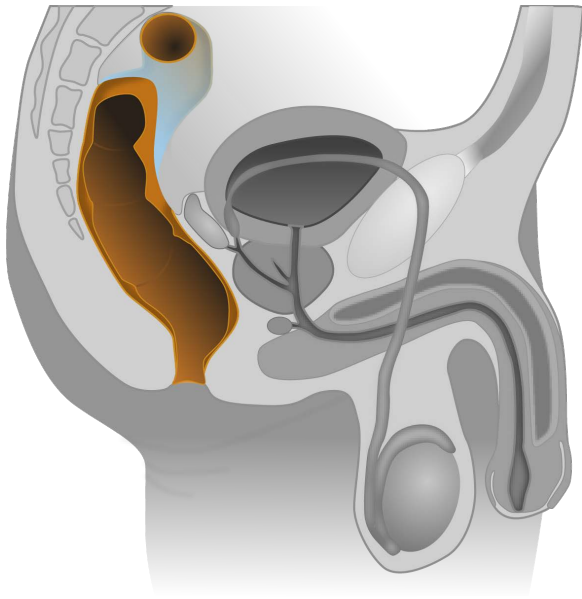

colon



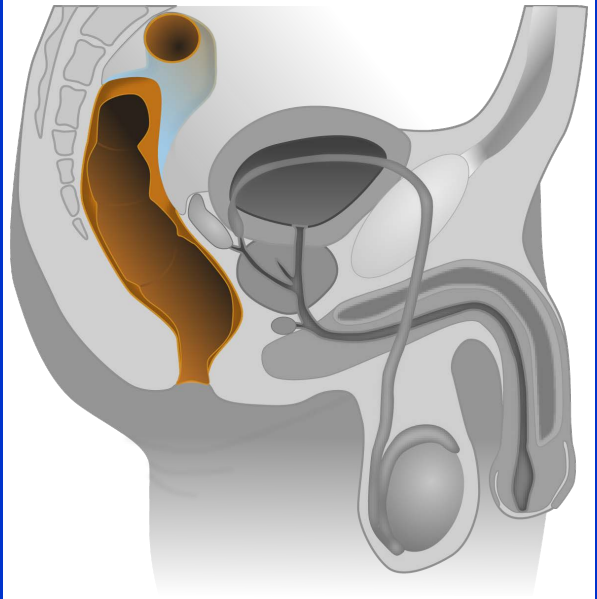

colon



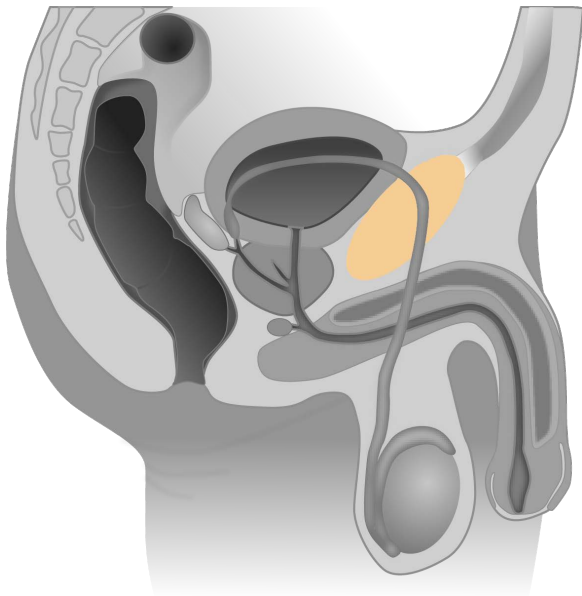

hueso pubis



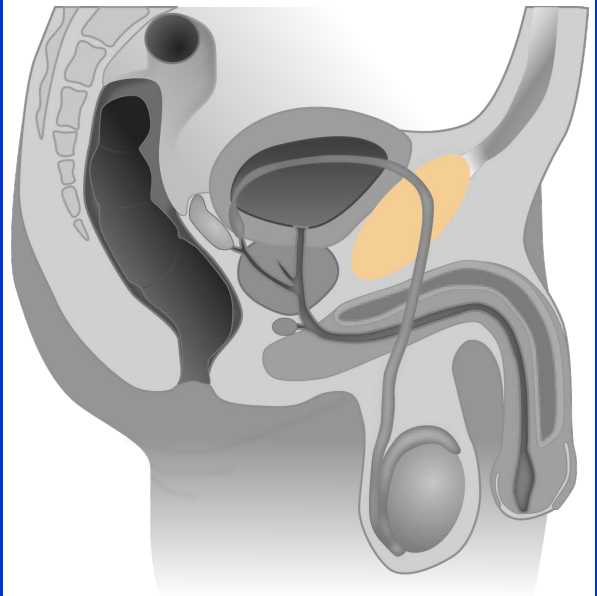

hueso pubis



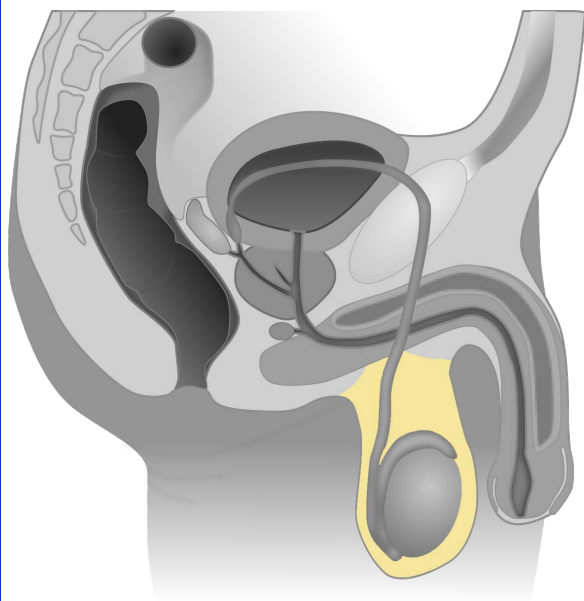

escroto



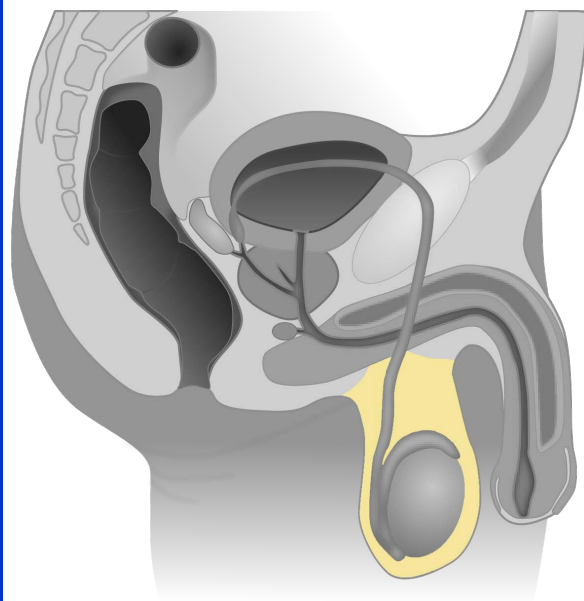

escroto



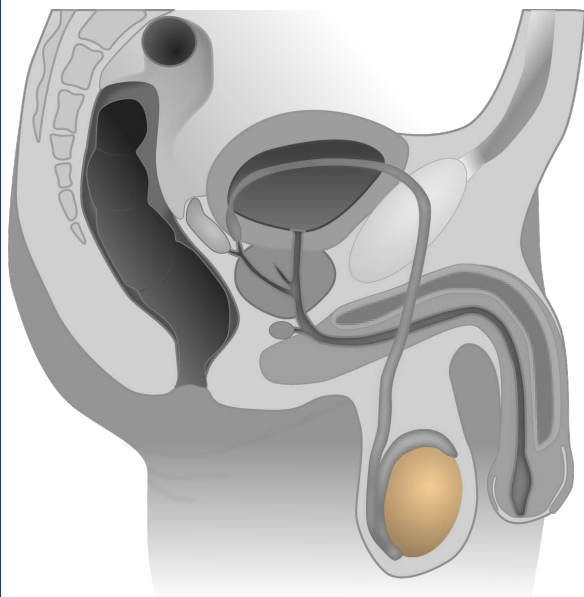

testículo



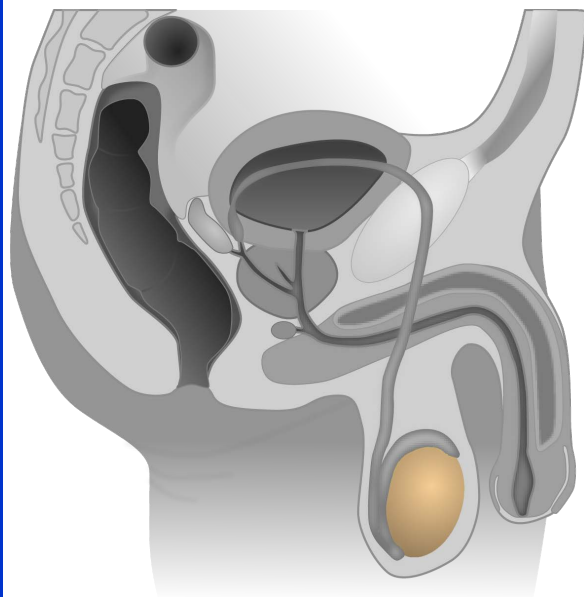

testículo



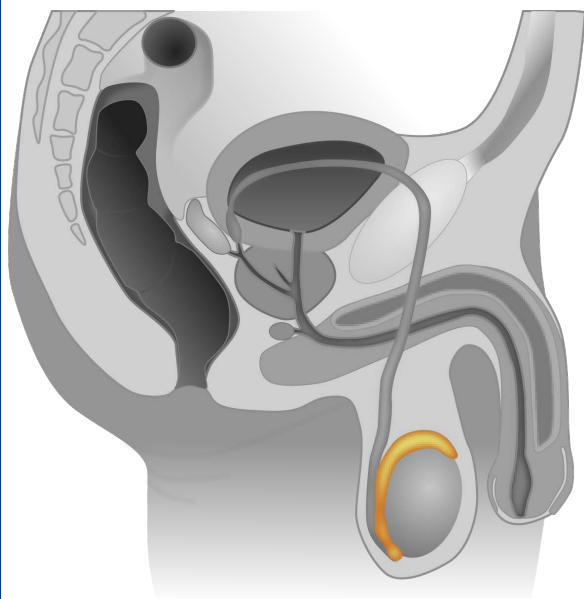

epidídimo



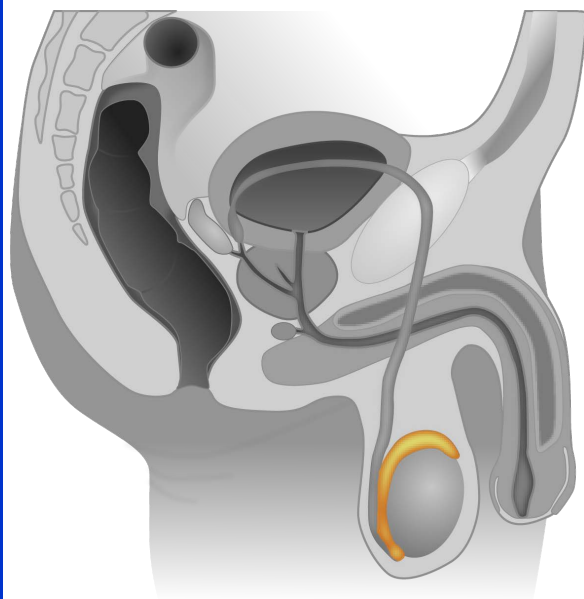

epidídimo



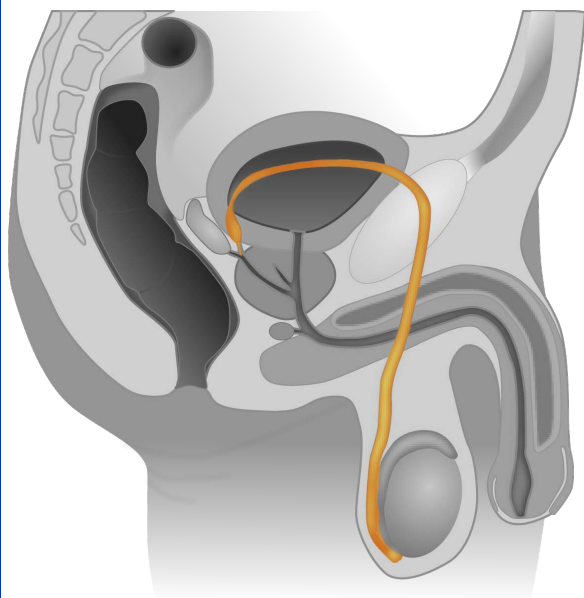

conducto deferente



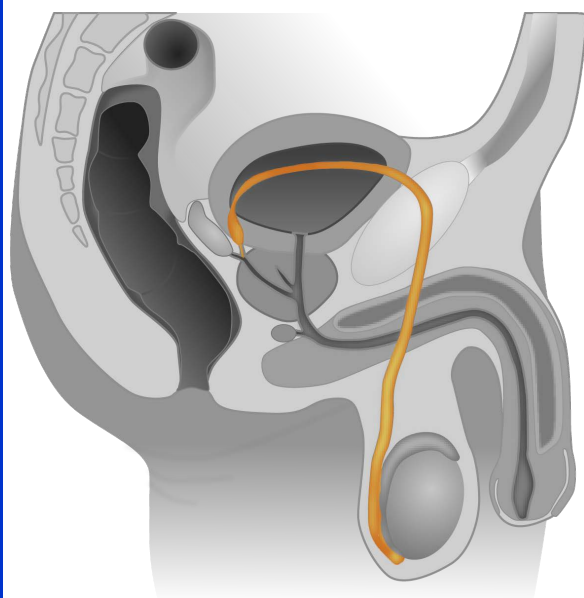

conducto deferente



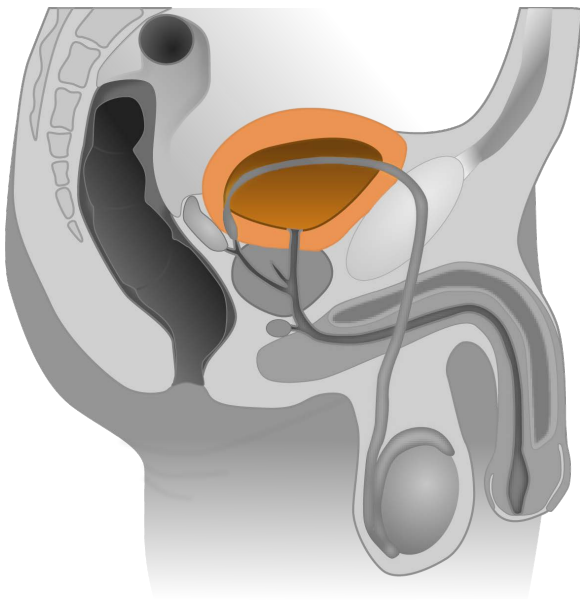

vejiga urinaria



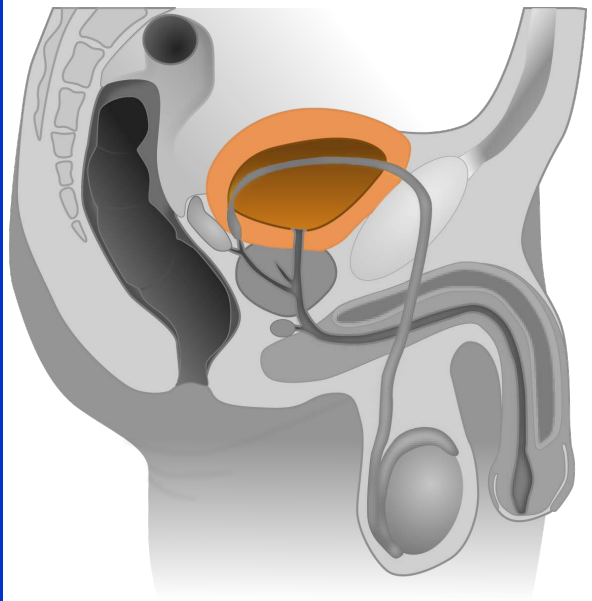

vejiga urinaria



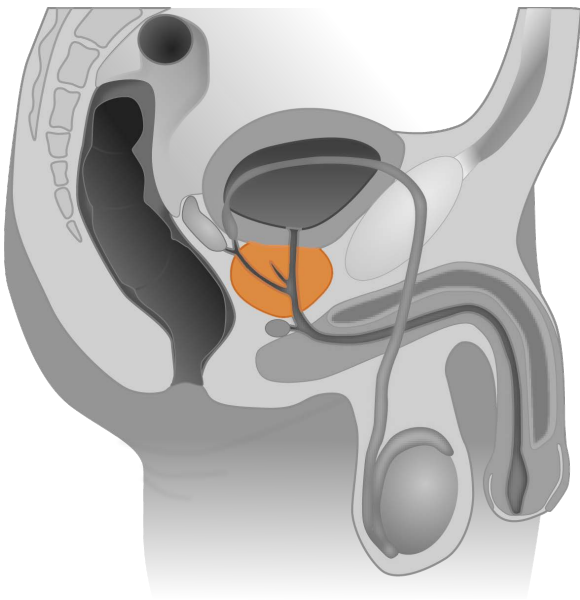

próstata



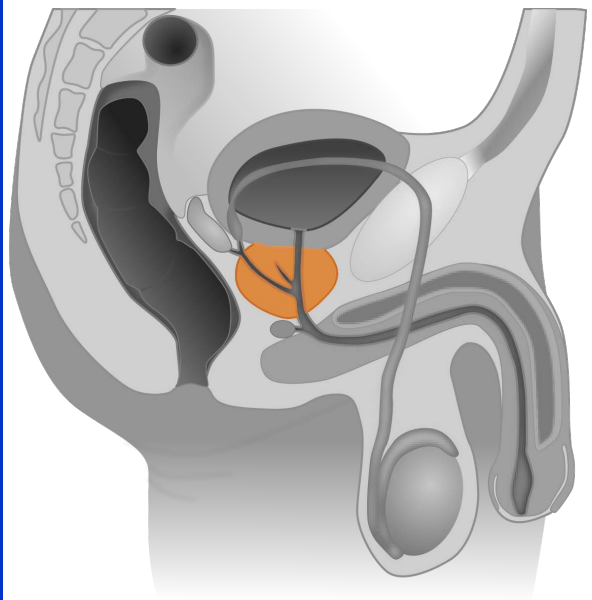

próstata



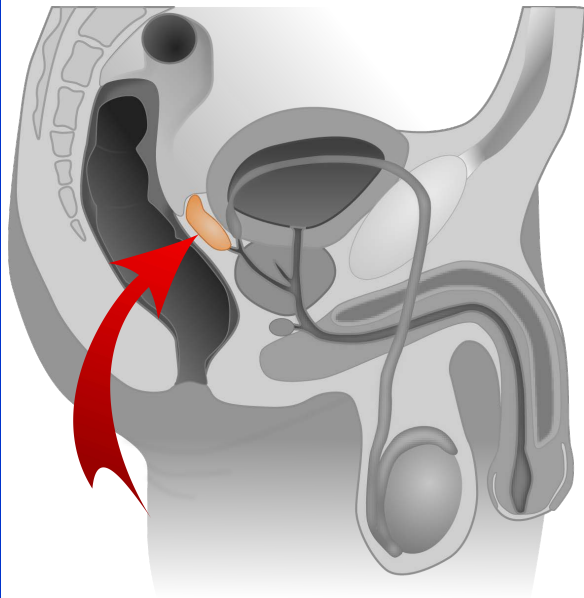

vesícula seminal



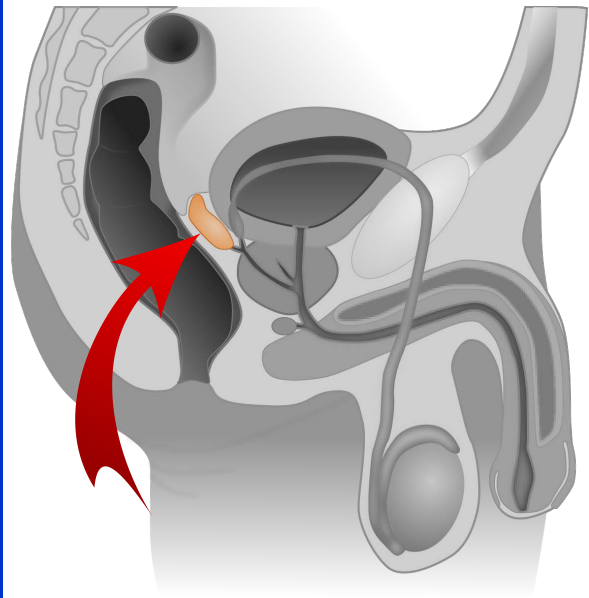

vesícula seminal



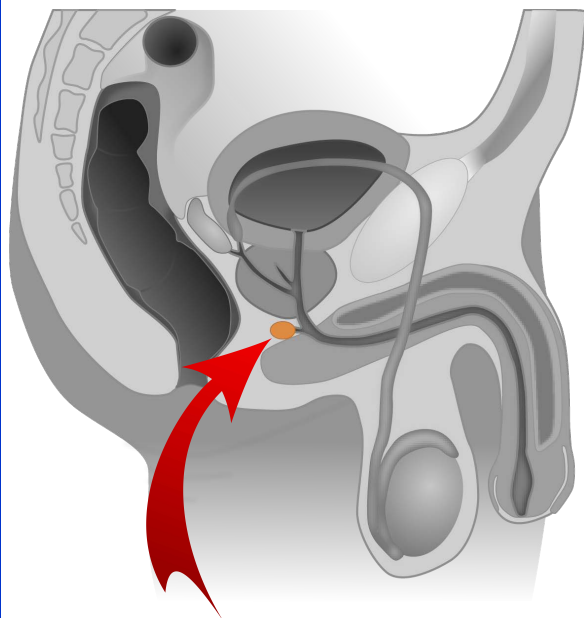

glándula bulbouretral



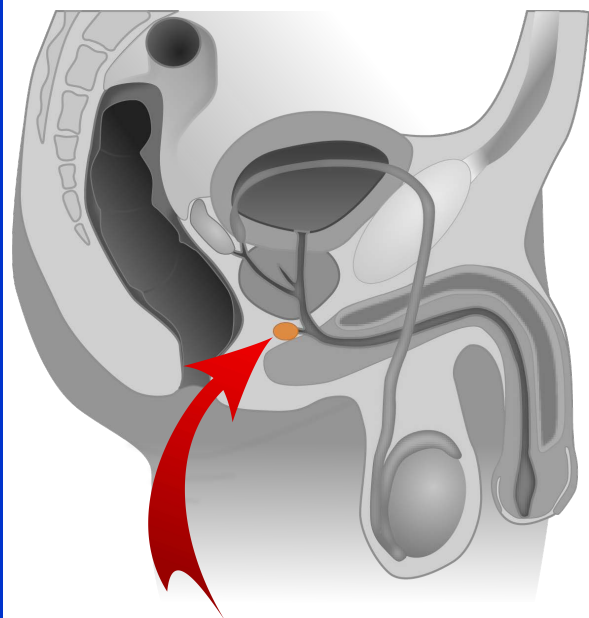

glándula bulbouretral



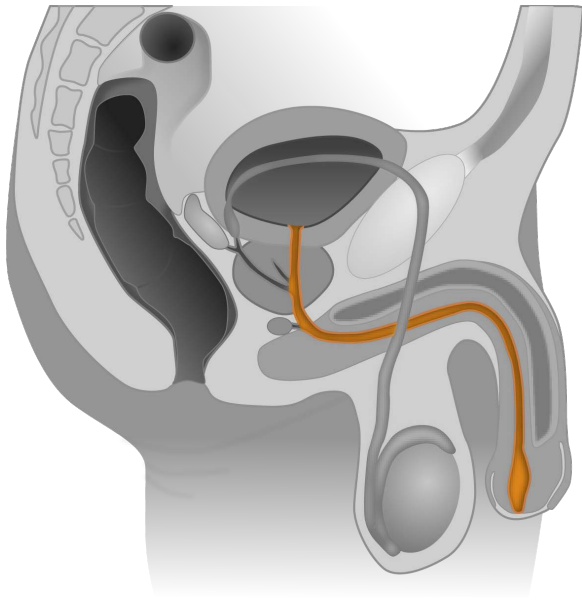

uretra



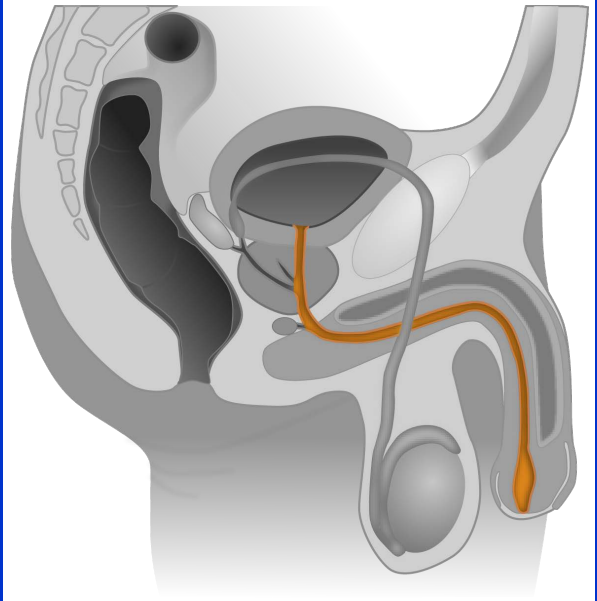

uretra



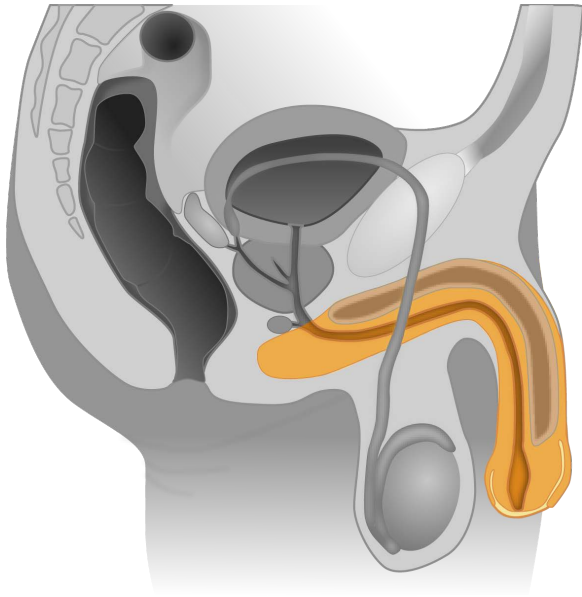

pene



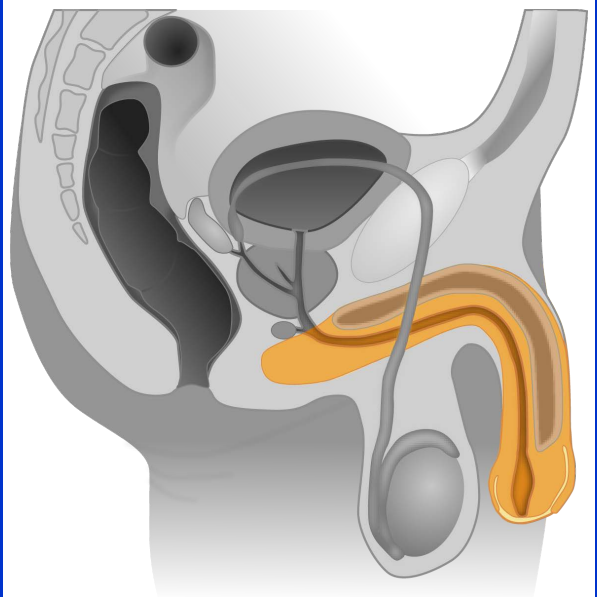

pene



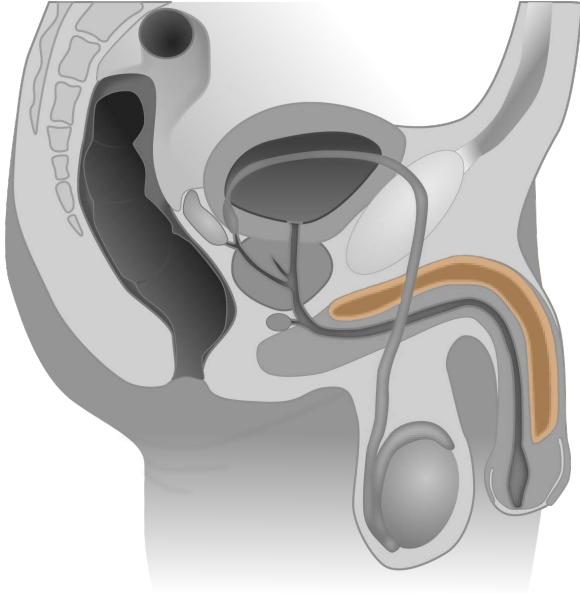

cuerpo cavernoso



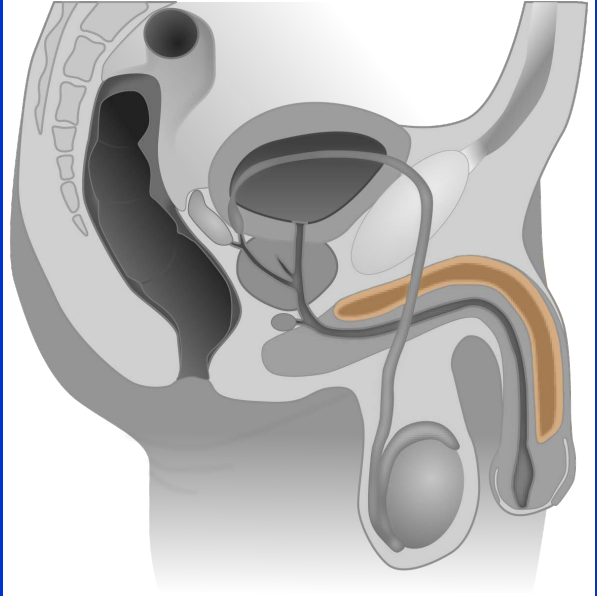

cuerpo cavernoso



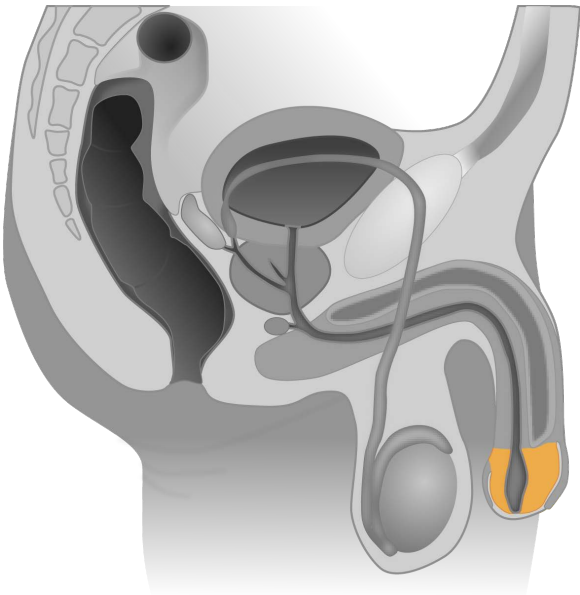

glande



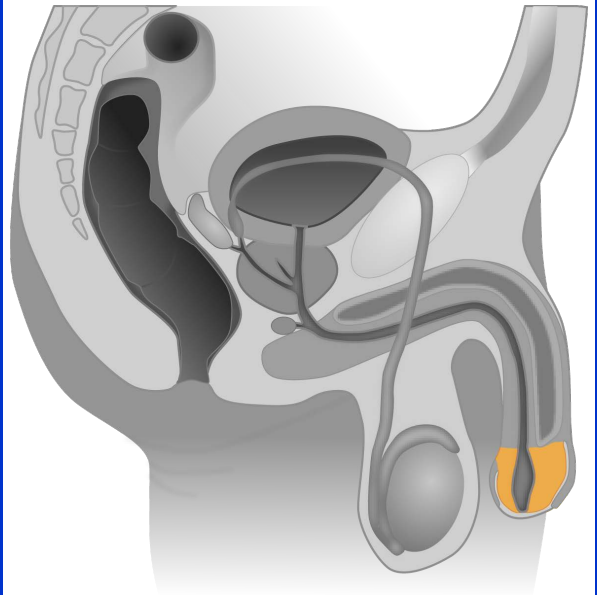

glande



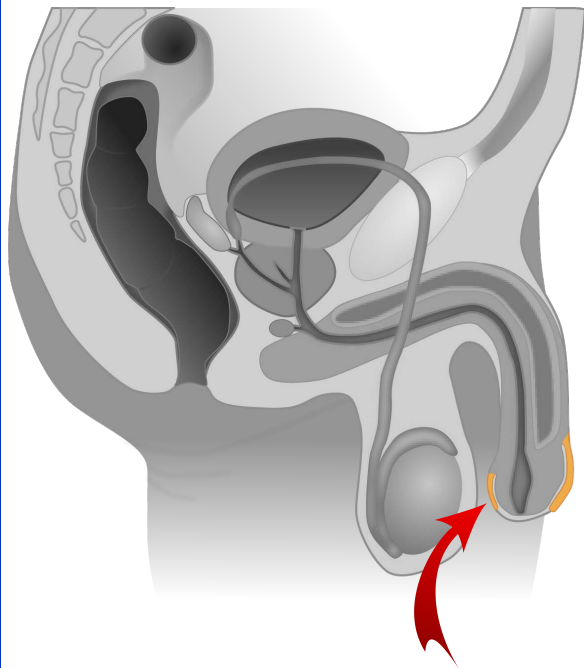

prepucio



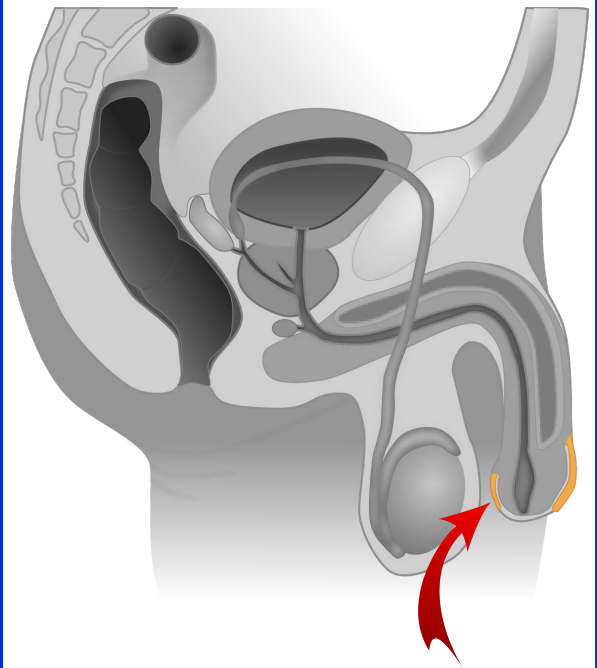

prepucio



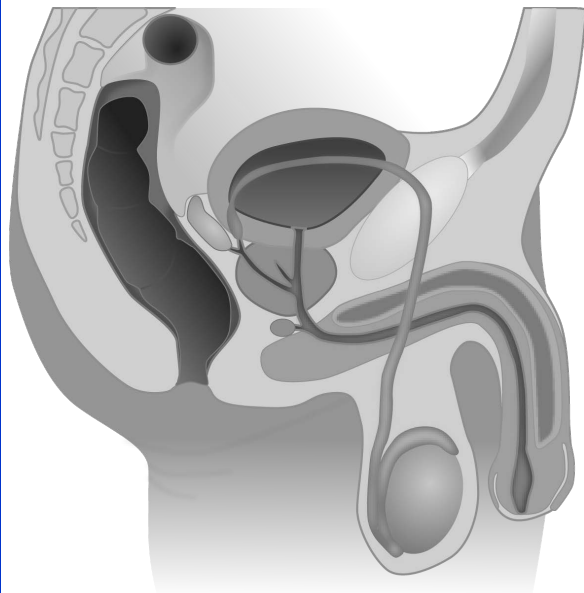

aparato reproductor
masculino, blanco y negro



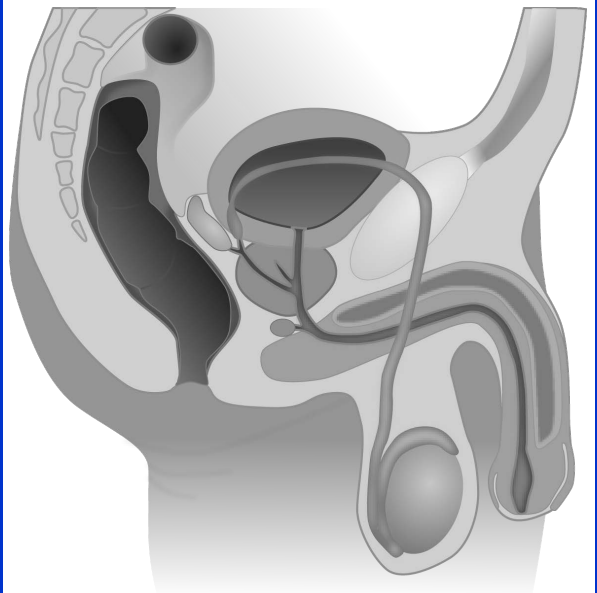

aparato reproductor
masculino, blanco y negro

Quellen

[Tsaitgaist, Male anatomy blank](#), Bild gedreht, schwarz/weiß eingefärbt und einzelne farbige Anatomieteile draufgelegt , [CC BY-SA 3.0](#)

[Arrow Red Up - Free vector graphic on Pixabay](#)