sistema urinario



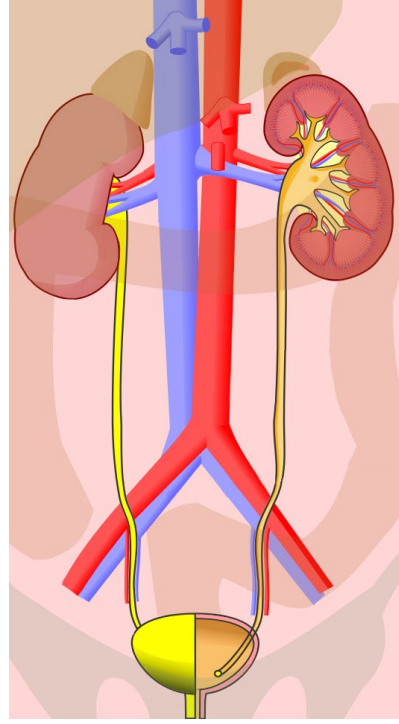

sistema urinario



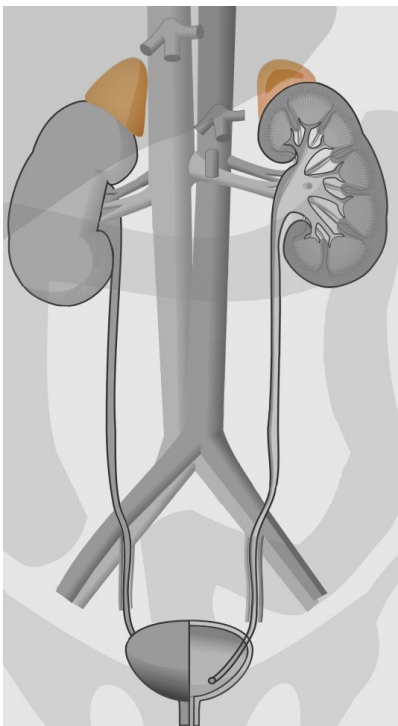

glándulas
suprarrenales



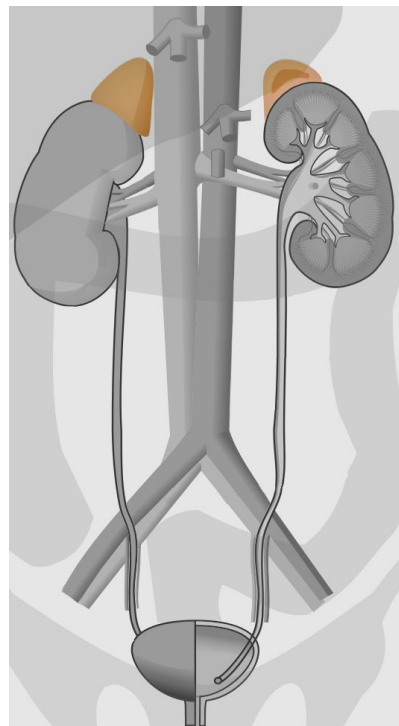

glándulas
suprarrenales



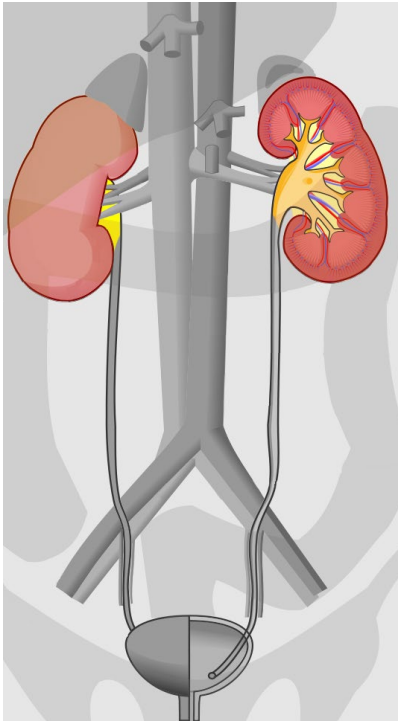

riñones



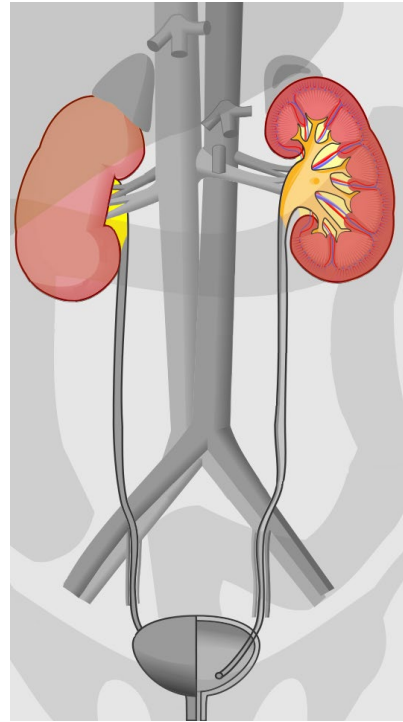

riñones



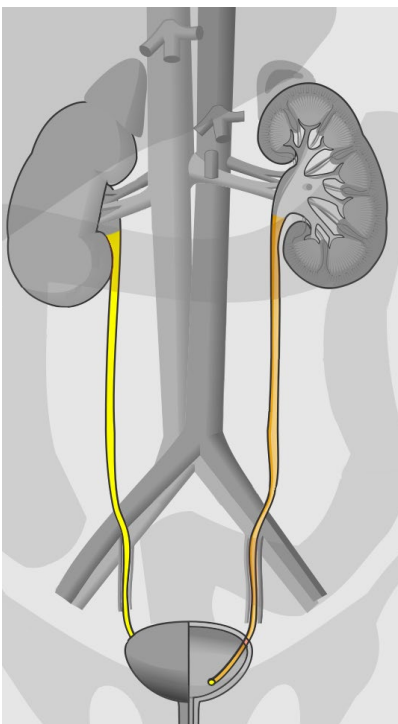

uréteres



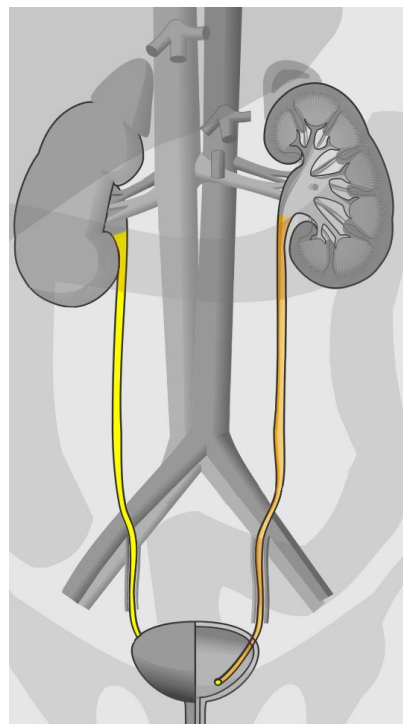

uréteres



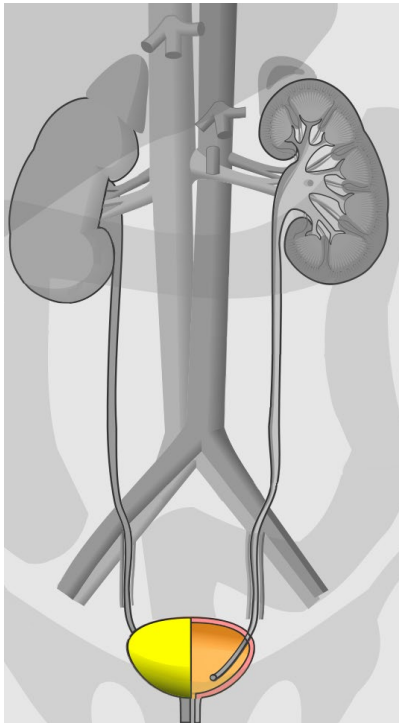

vejiga urinaria



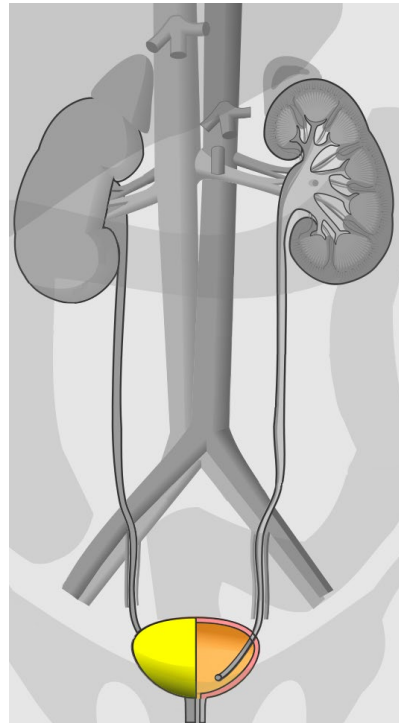

vejiga urinaria



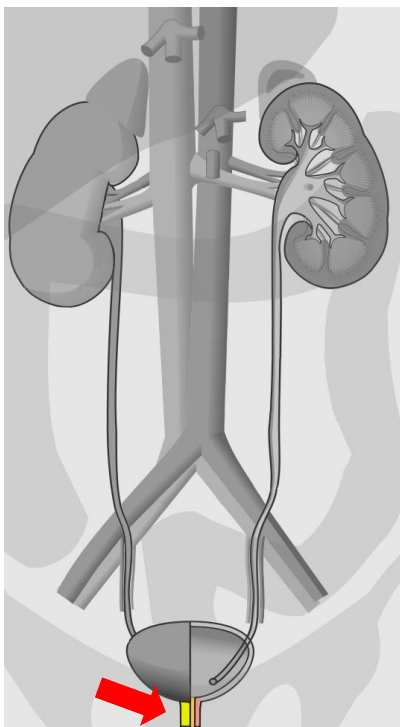

uretra



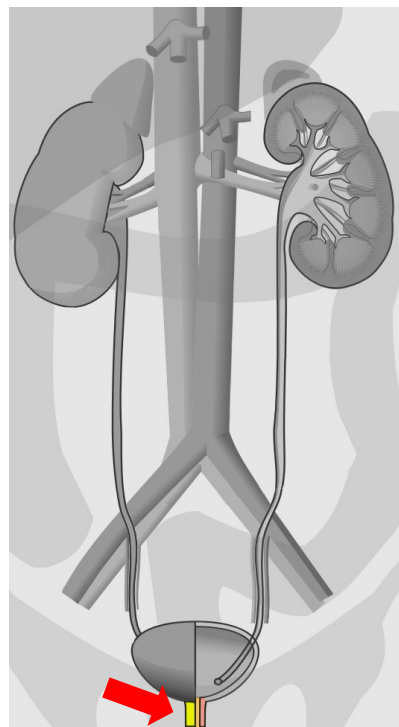

uretra



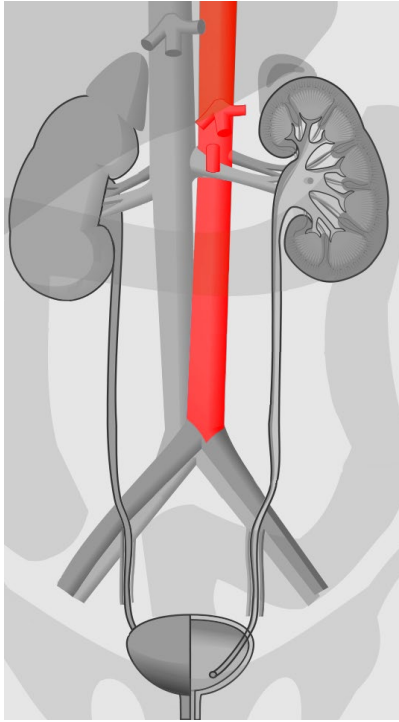

aorta abdominal



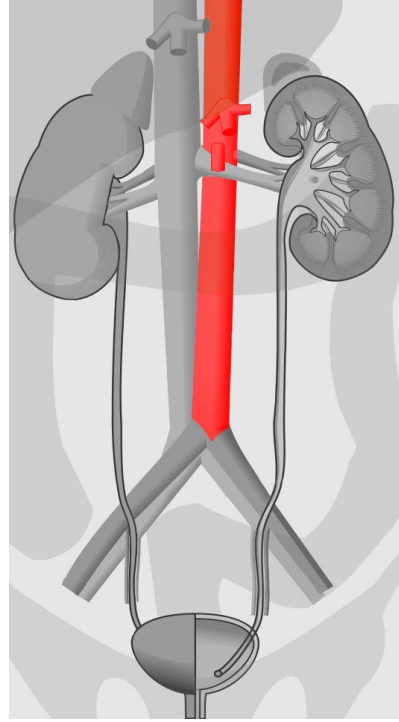

aorta abdominal



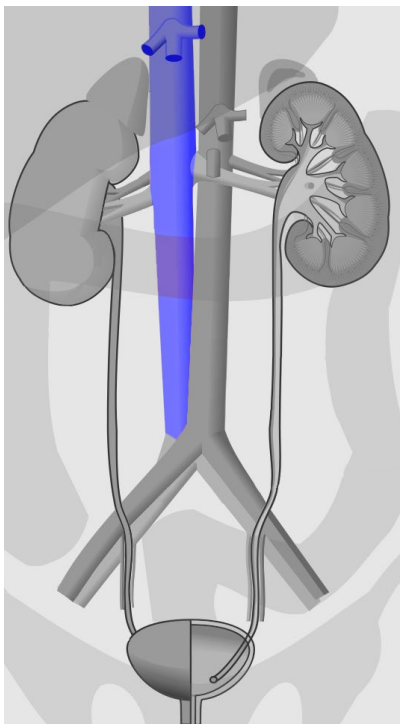

vena cava inferior



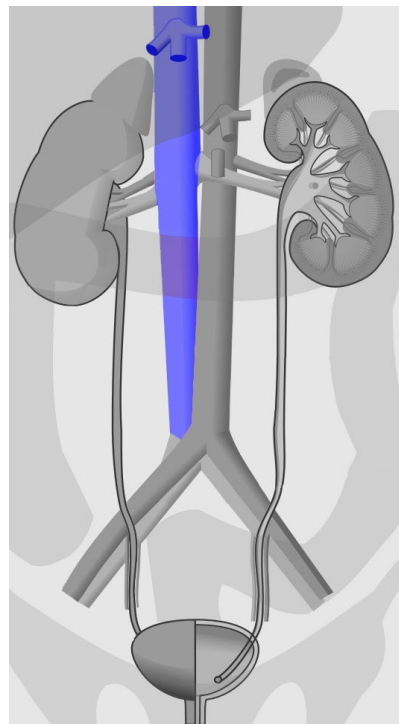

vena cava inferior



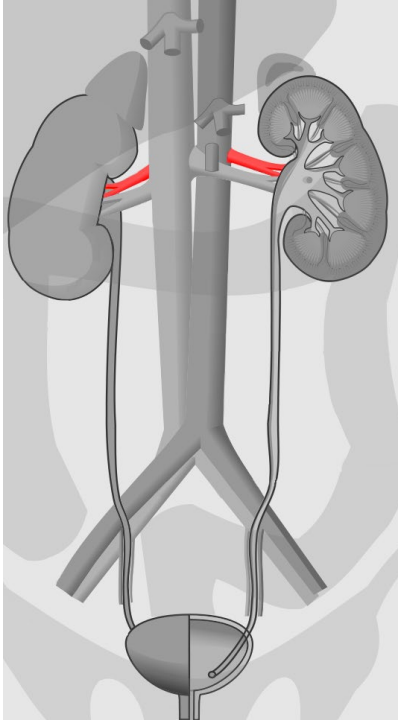

arterias renales



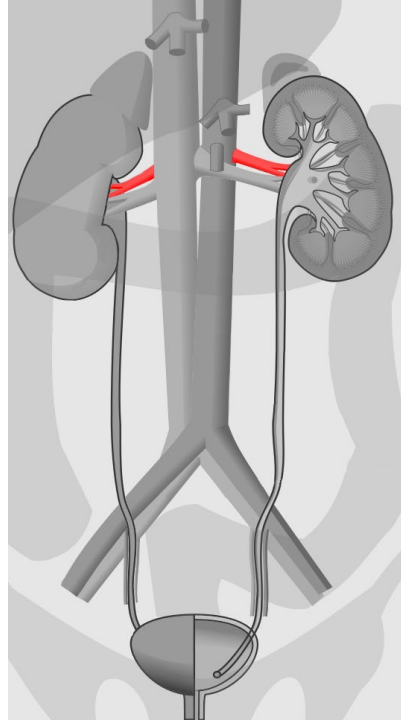

arterias renales



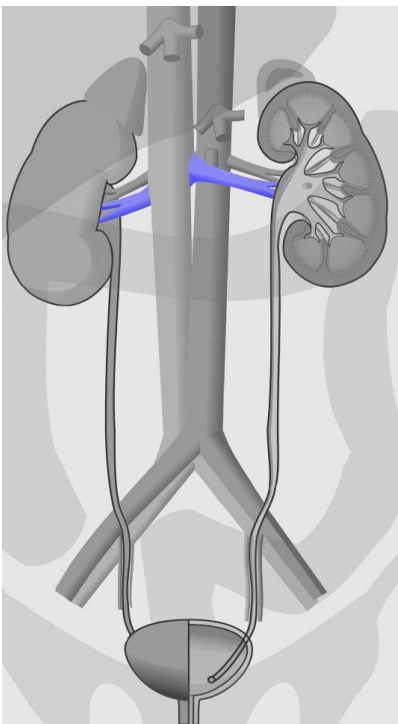

venas renales



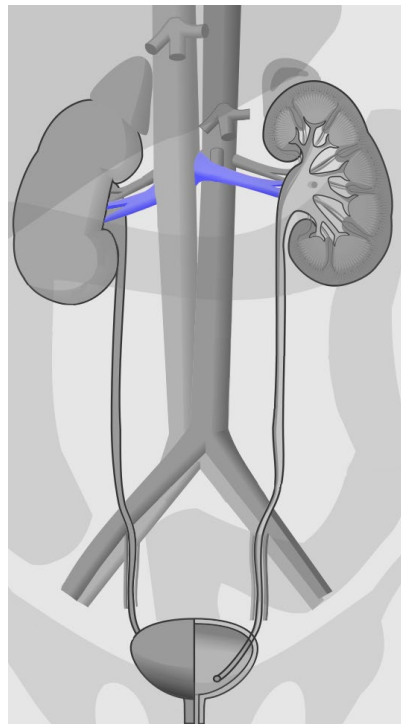

venas renales



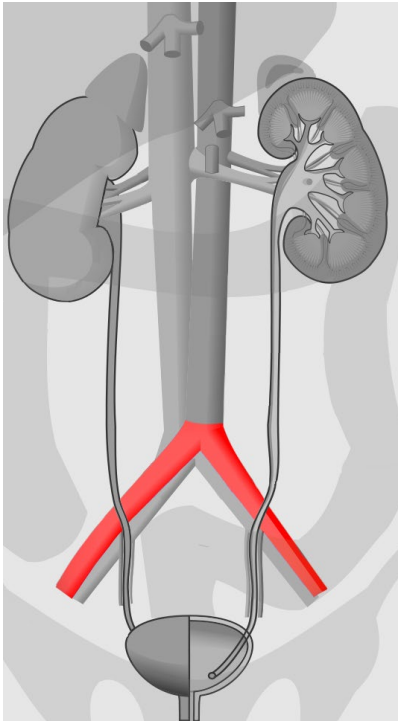

arterias ilíacas



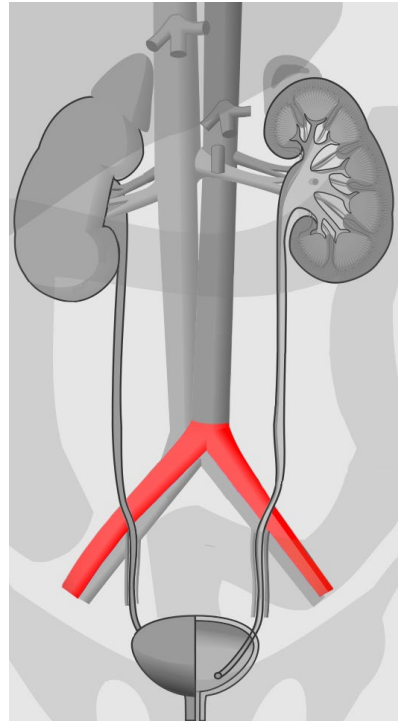

arterias ilíacas



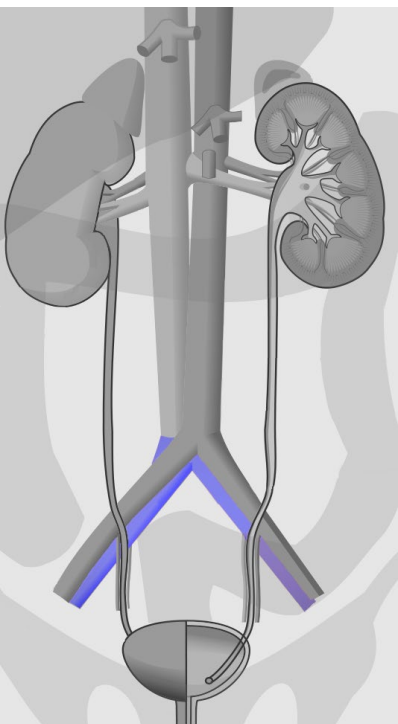

venas ilíacas



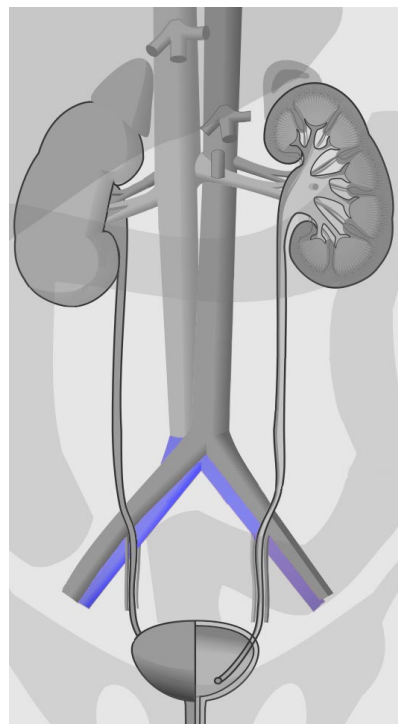

venas ilíacas



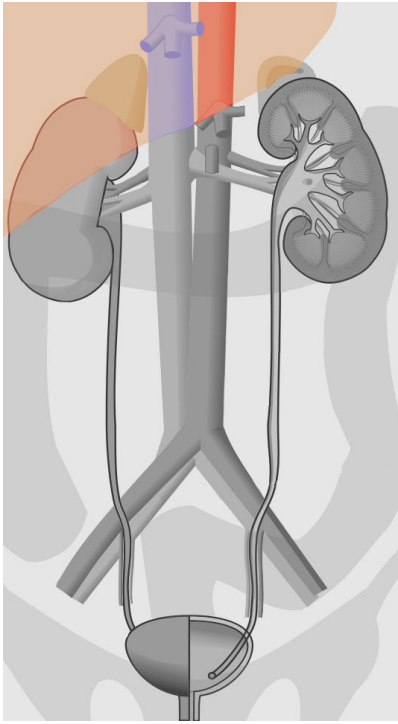

hígado



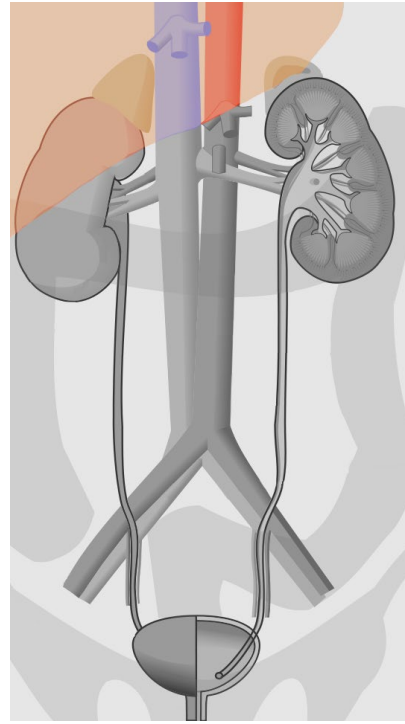

hígado



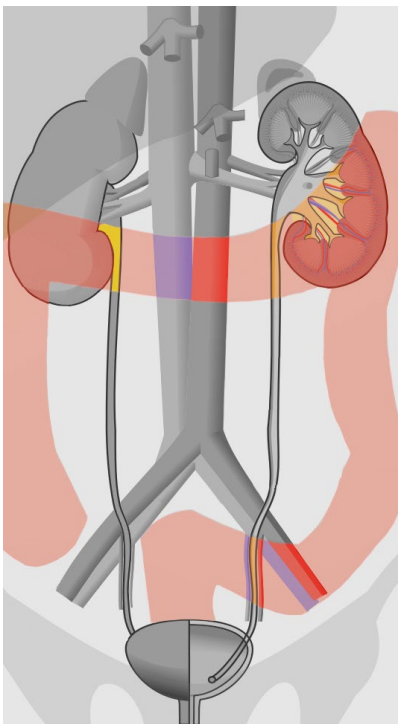

intestino grueso



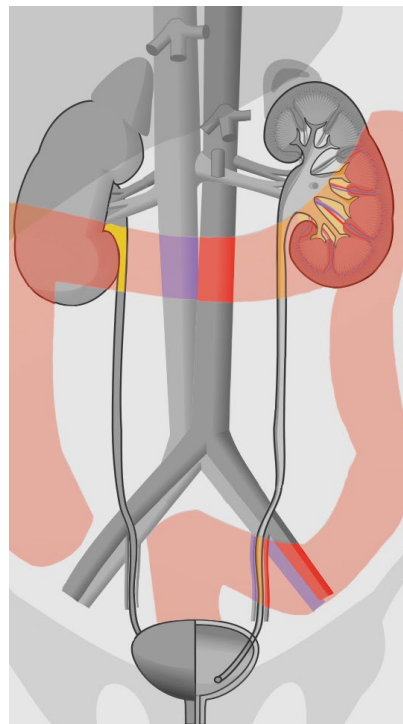

intestino grueso



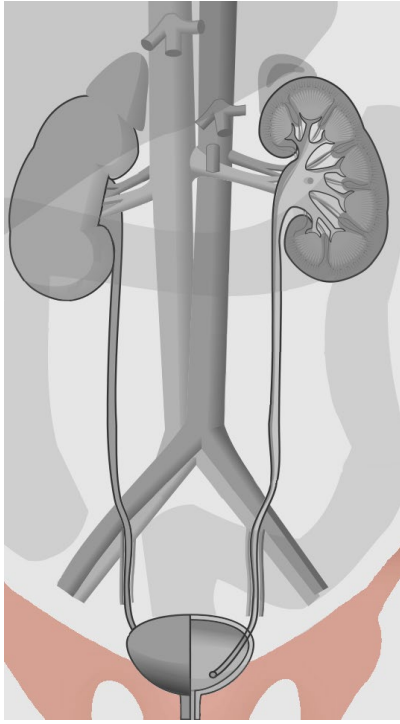

pelvis



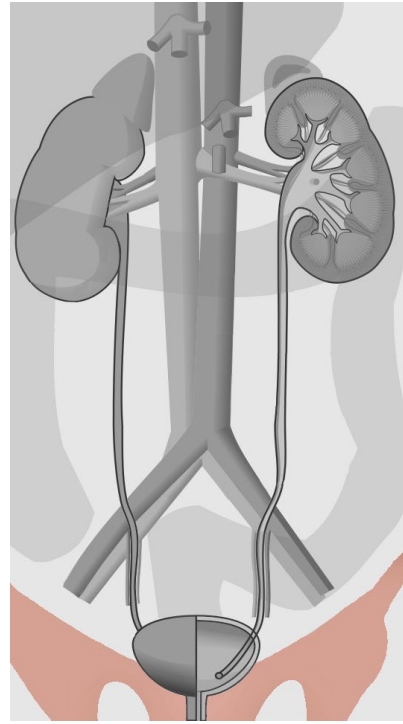

pelvis



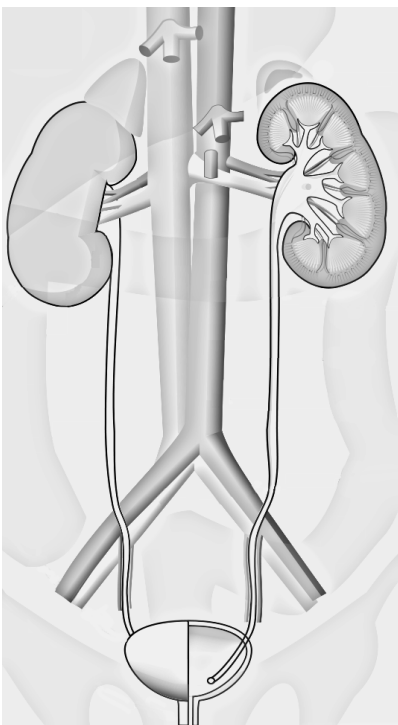

sistema urinario
blanco/negro



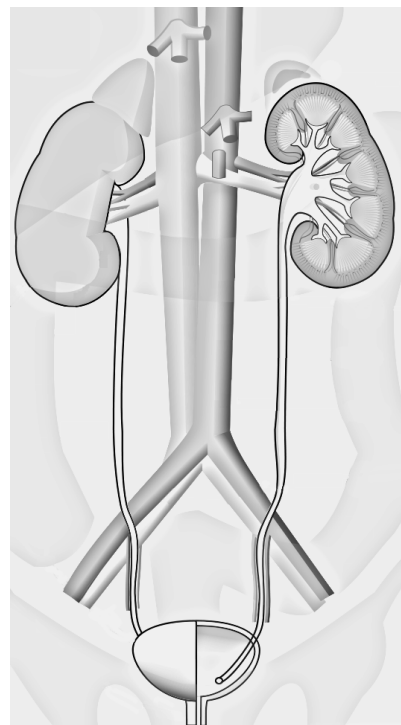

sistema urinario
blanco/negro

Quellen

[Andrewmeyerson, Urinary System Large Unlabeled](#), schwarz/weiß eingefärbt und einzelne anatomische Teile farbig draufgelegt, [CC BY-SA 3.0](#)