ear



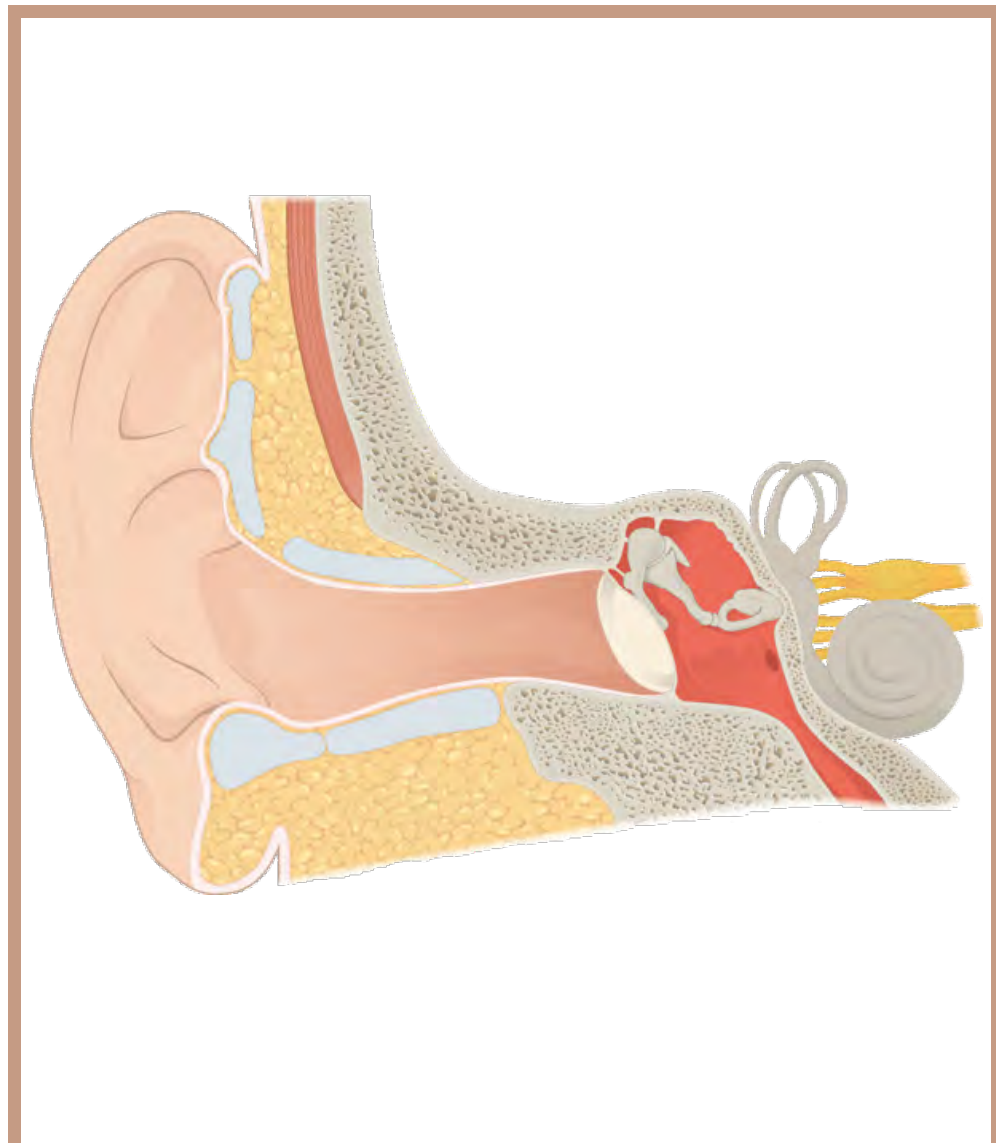

ear



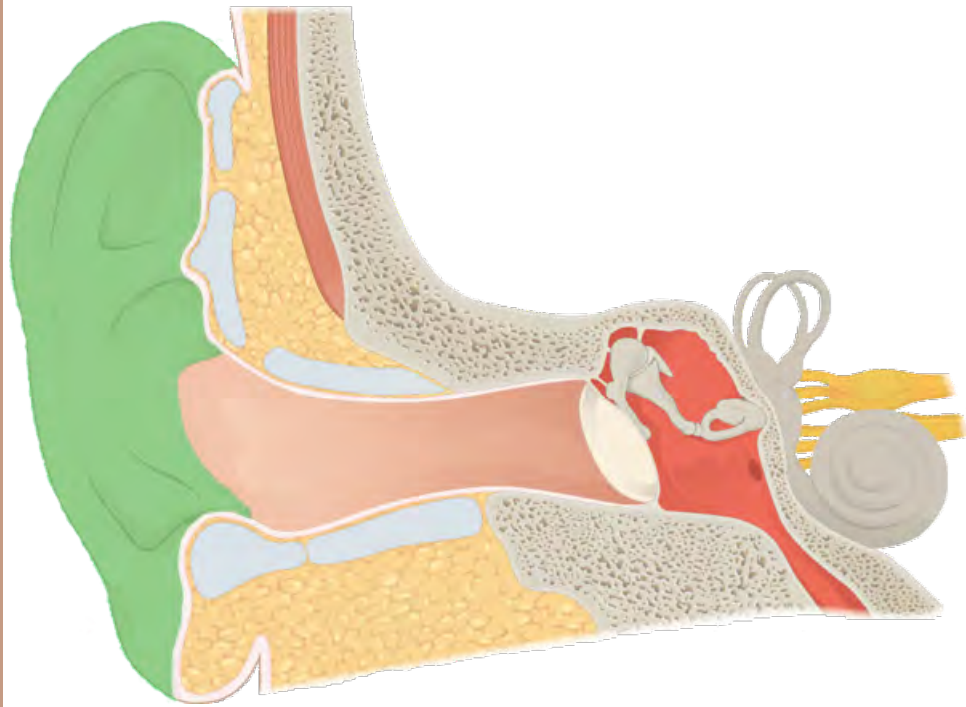

outer ear



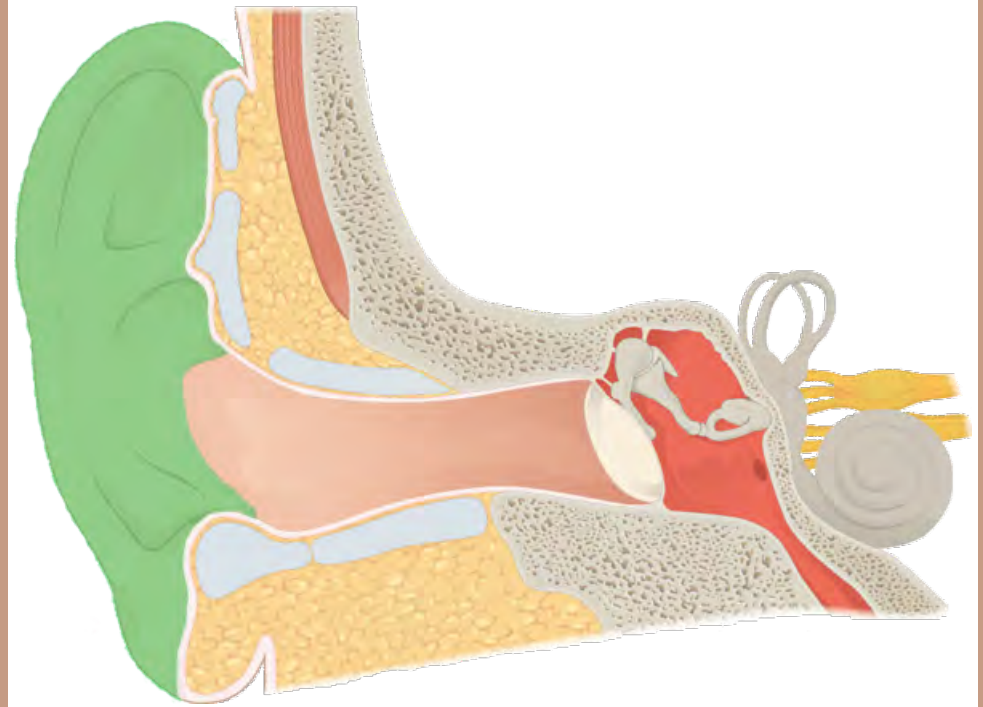

outer ear



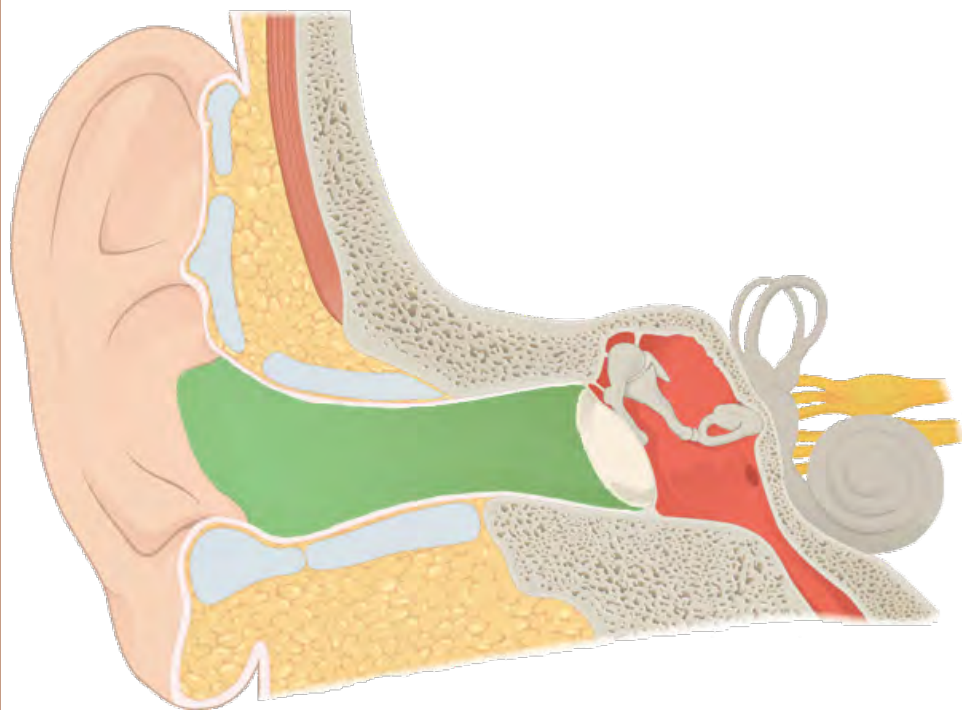

ear canal



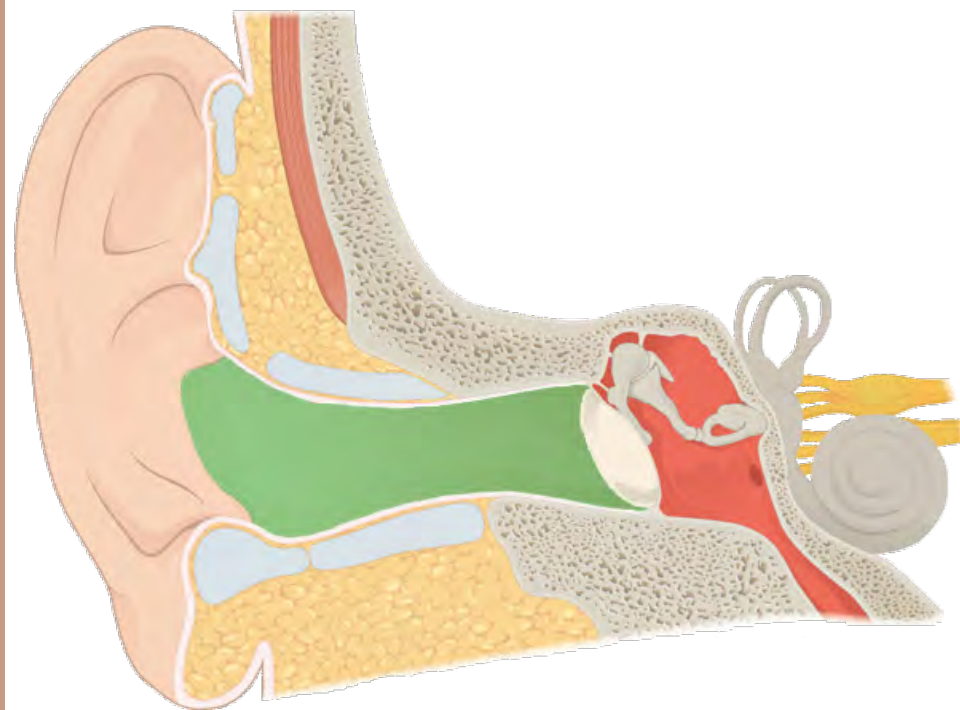

ear canal



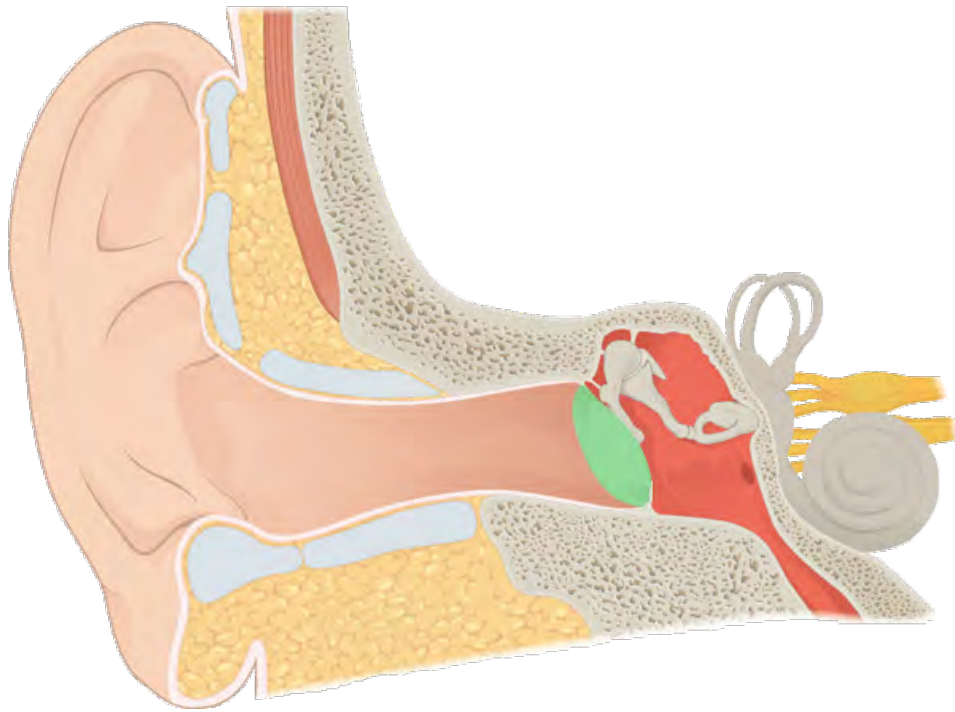

eardrum



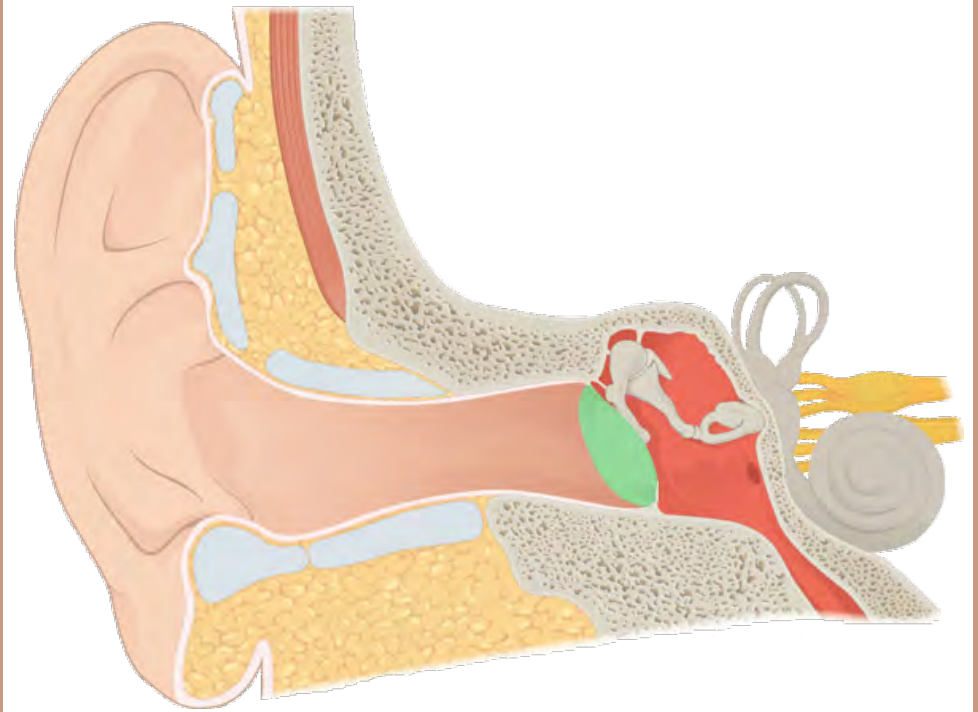

eardrum



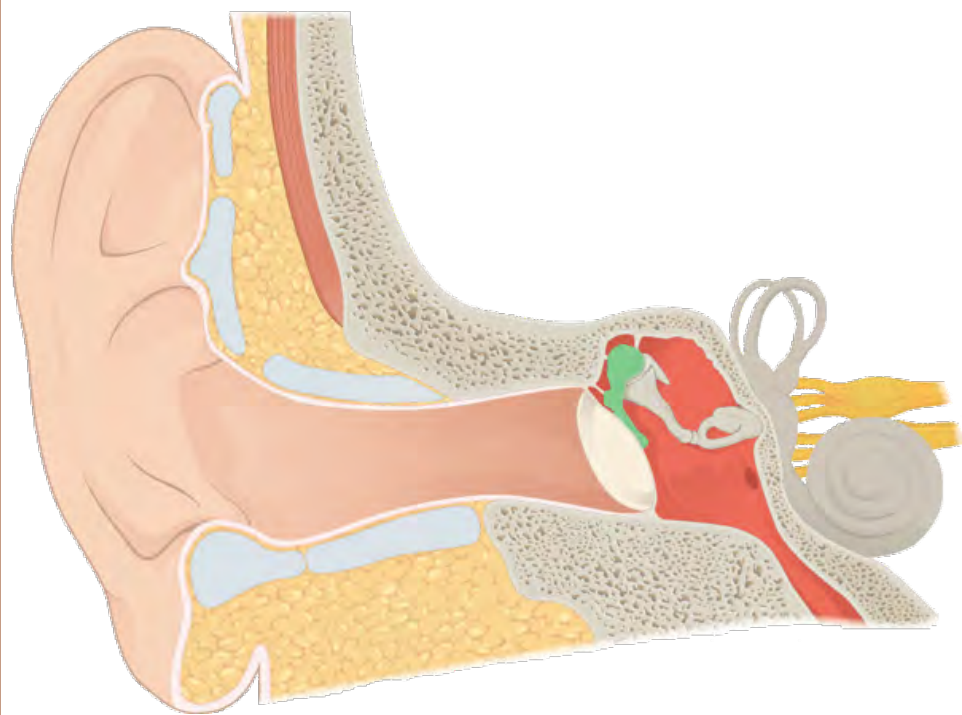

hammer



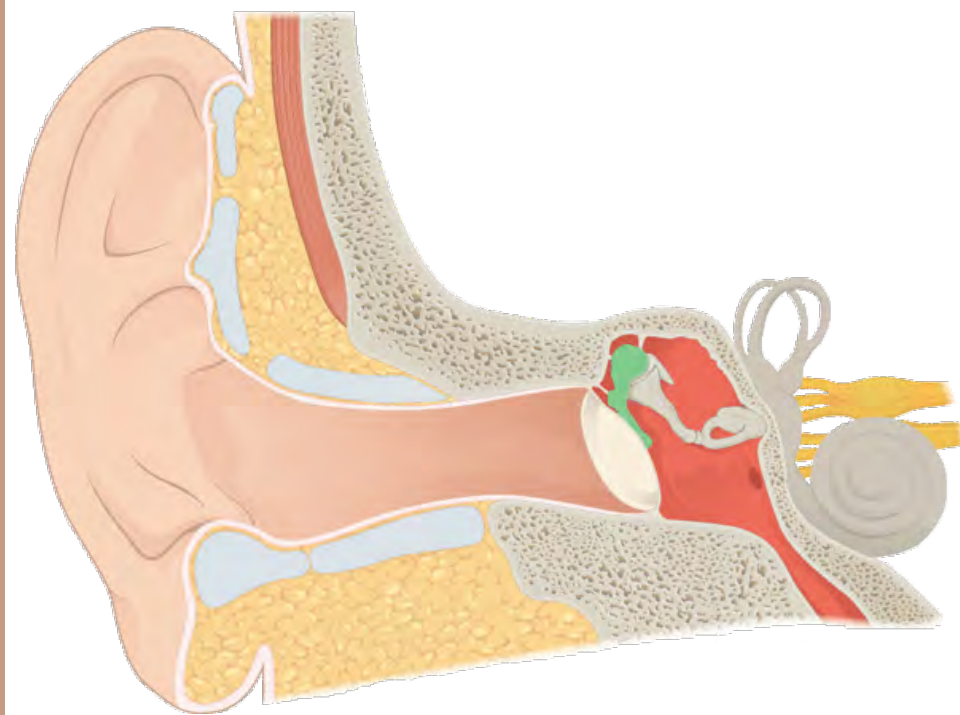

hammer



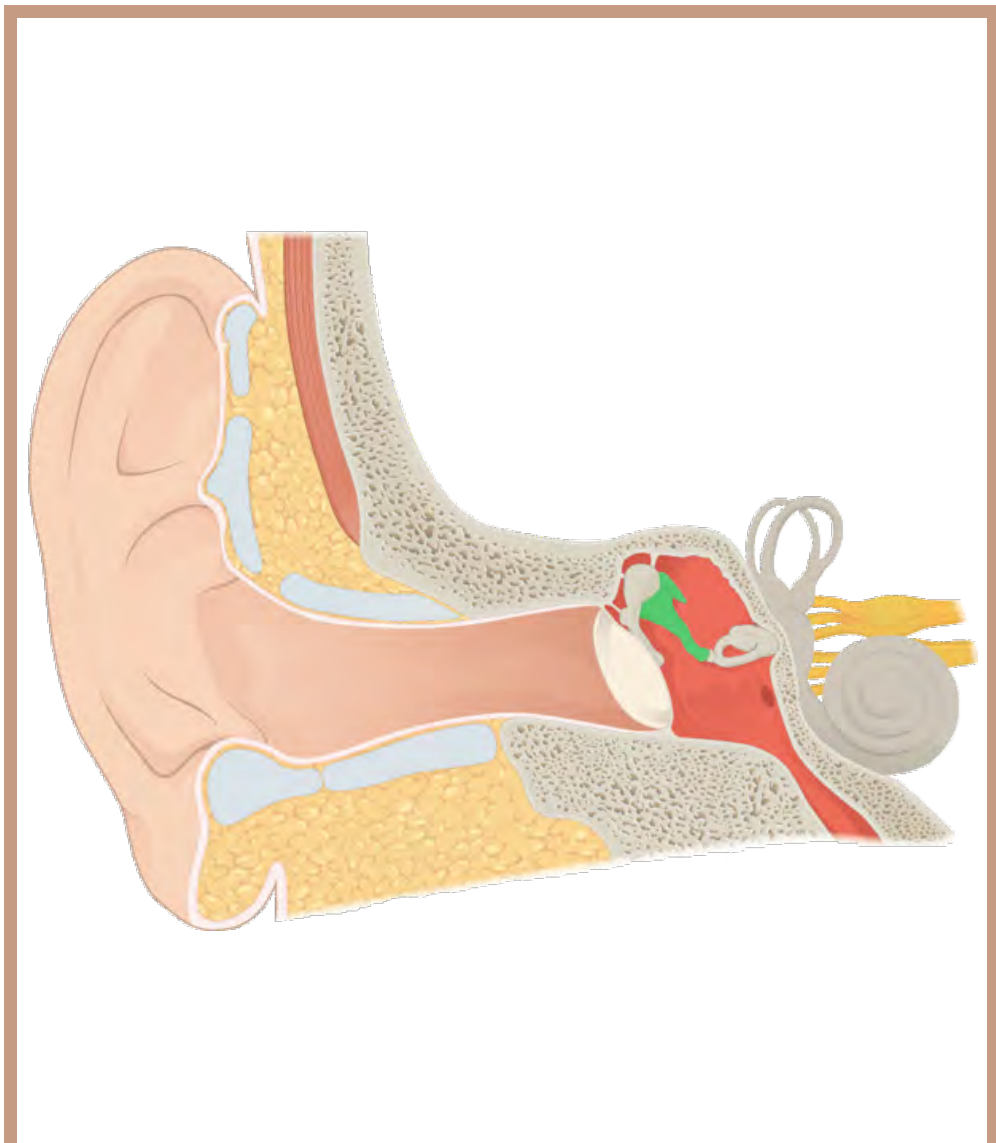

anvil



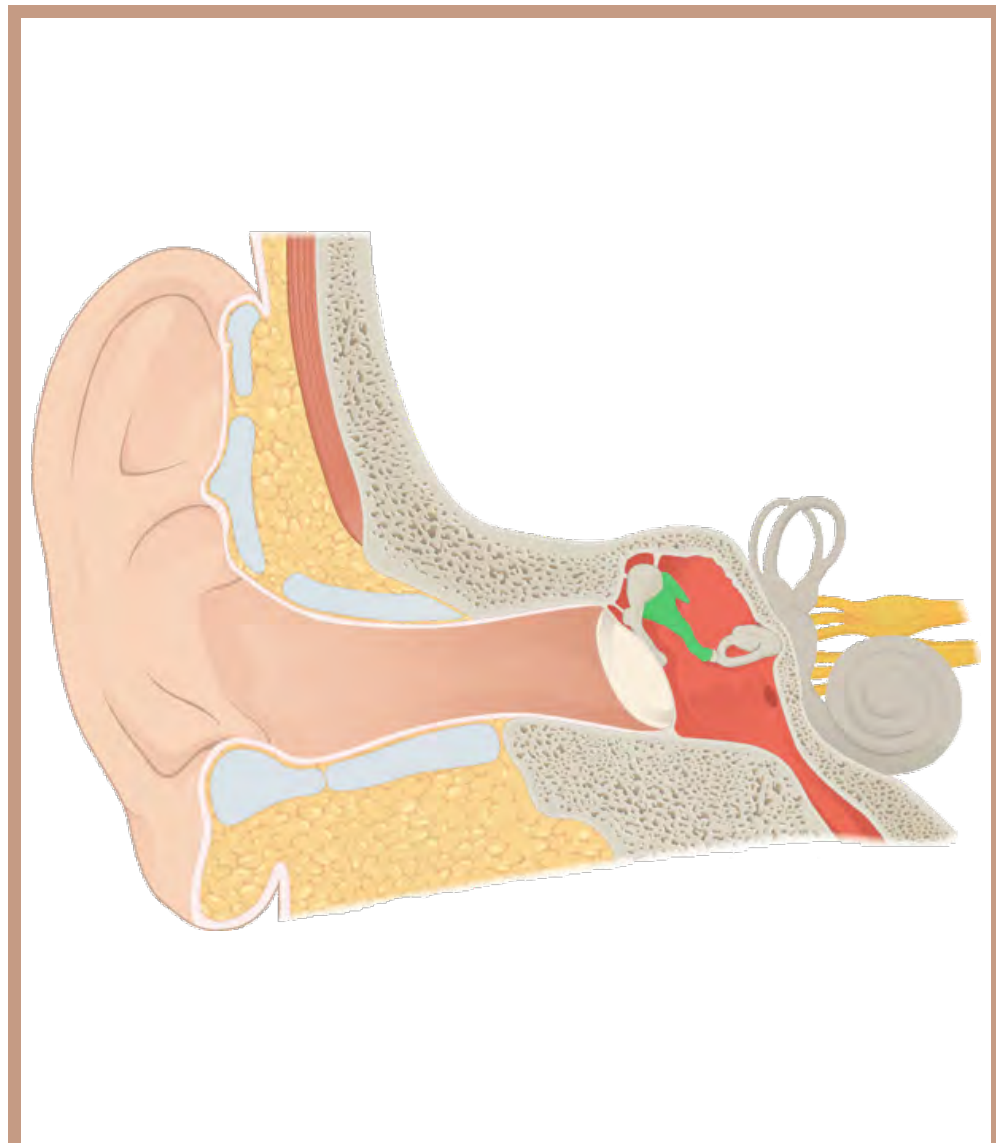

anvil

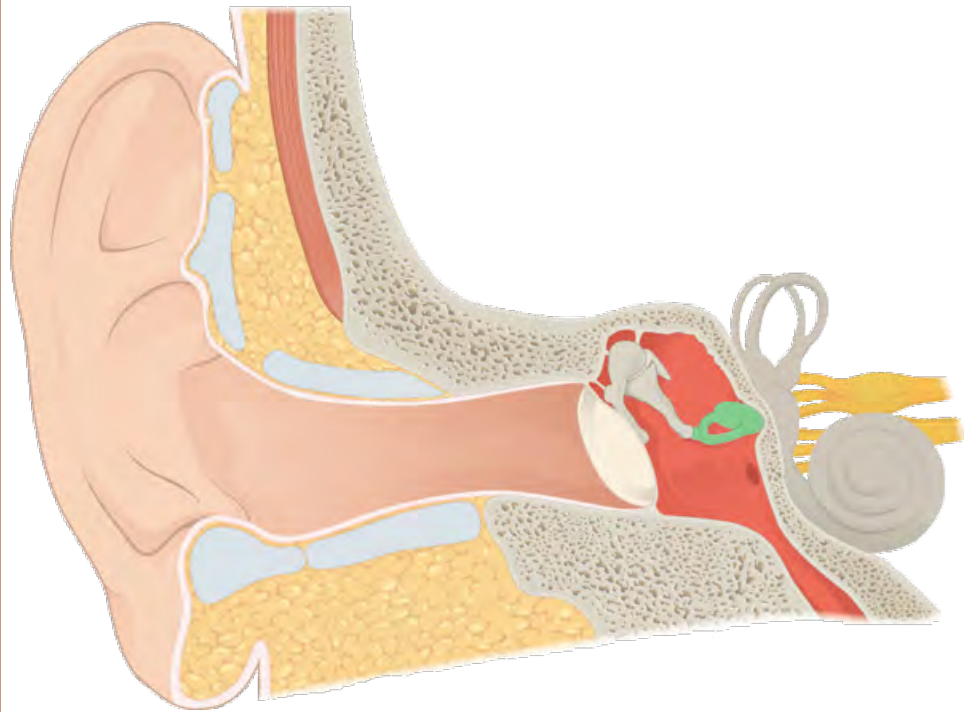

stirrup

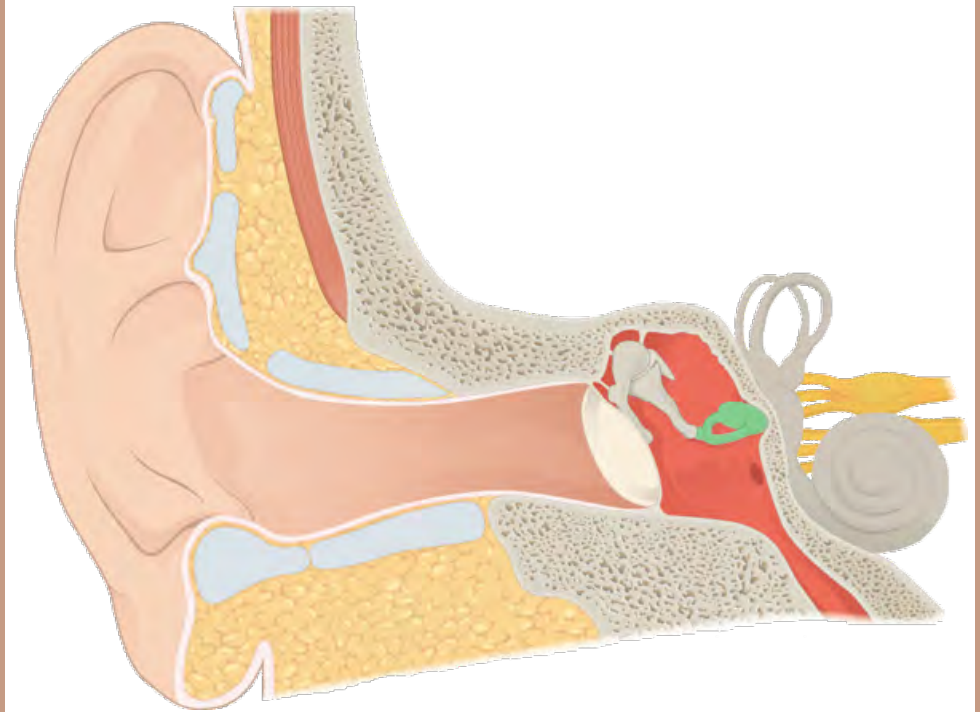

stirrup



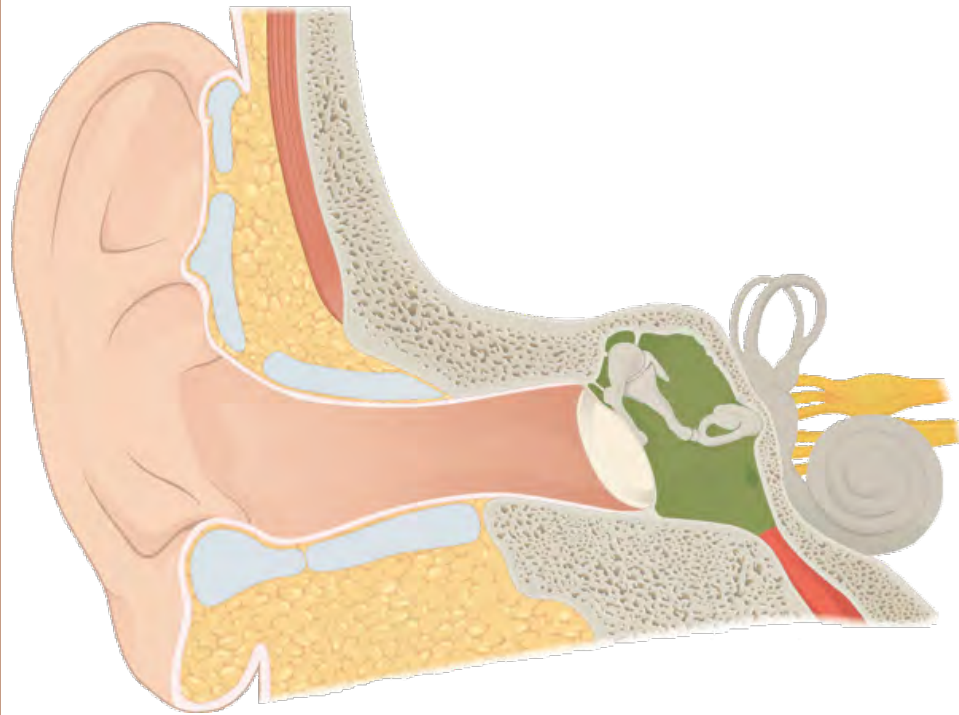

tympanic cavity

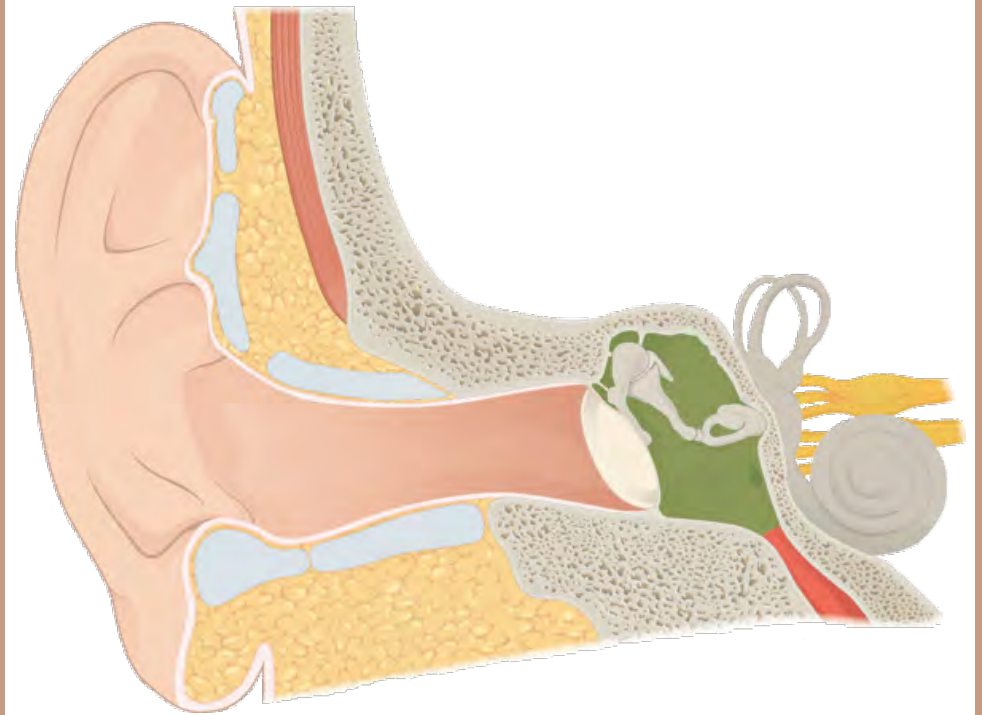

tympanic cavity

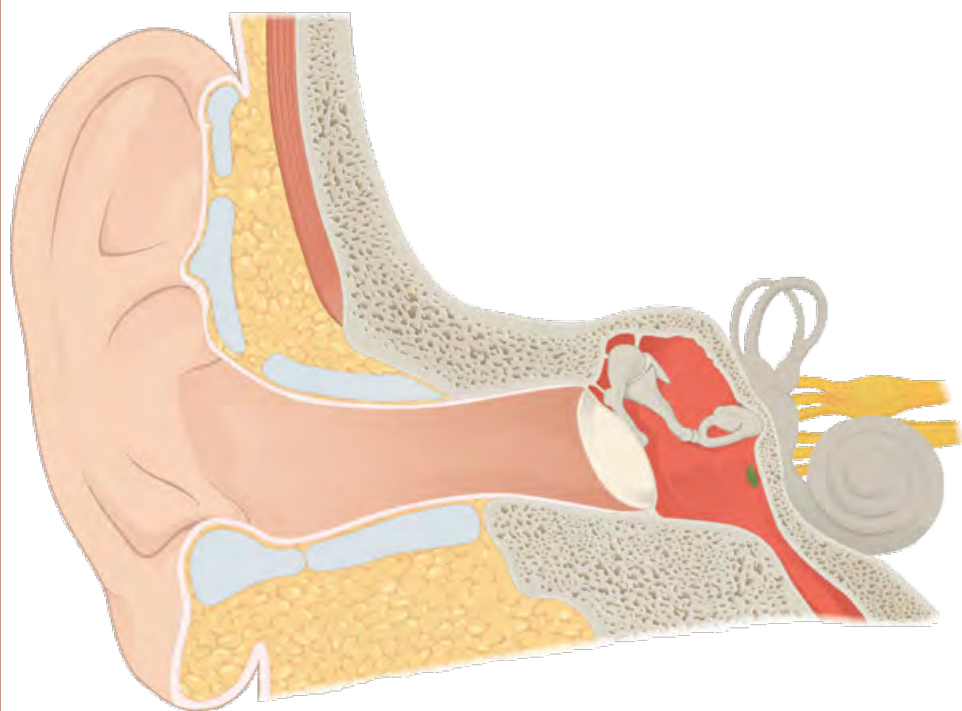

round window

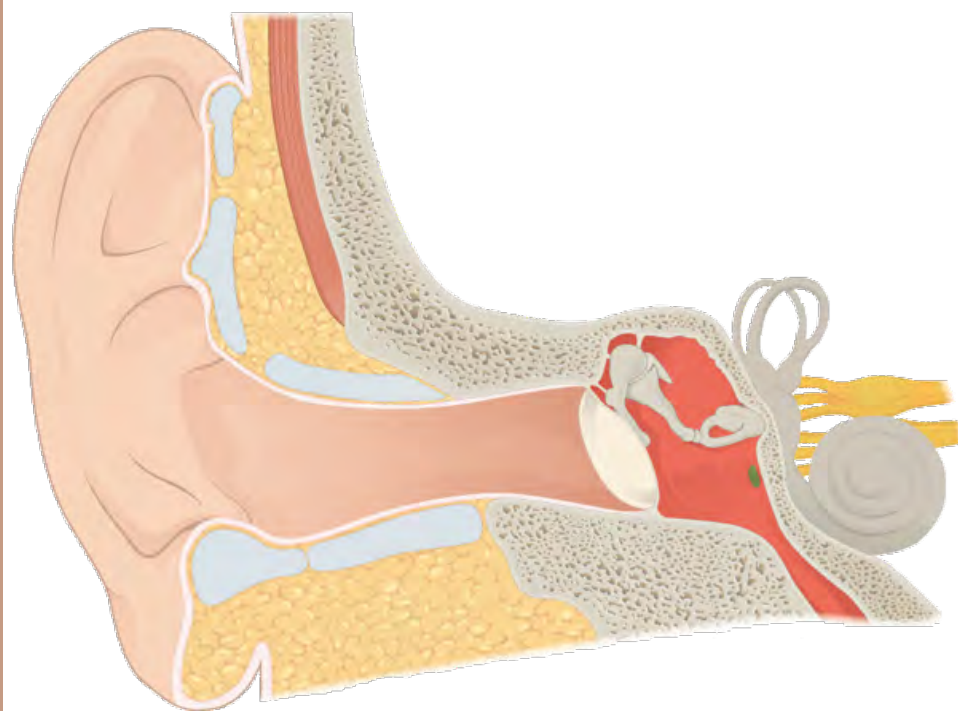

round window

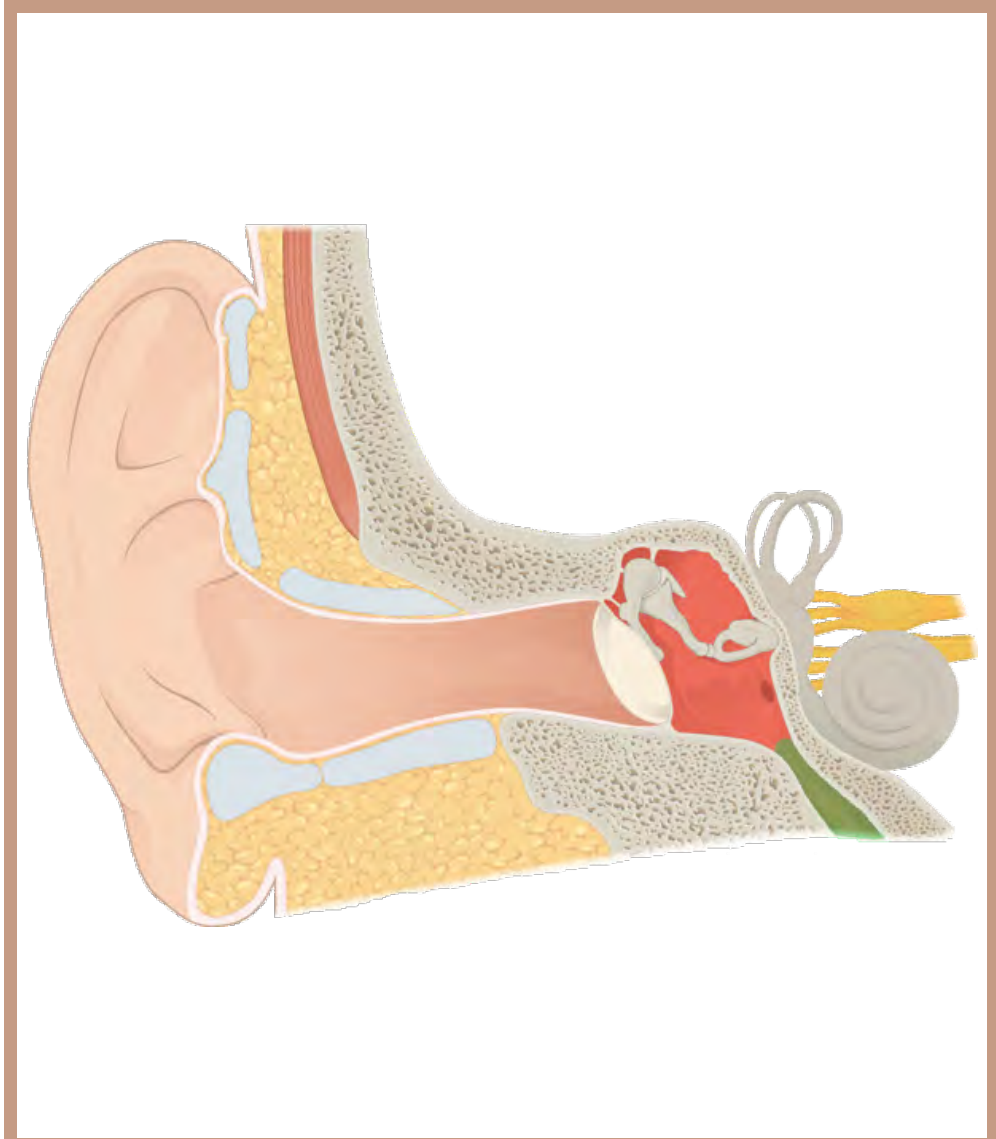

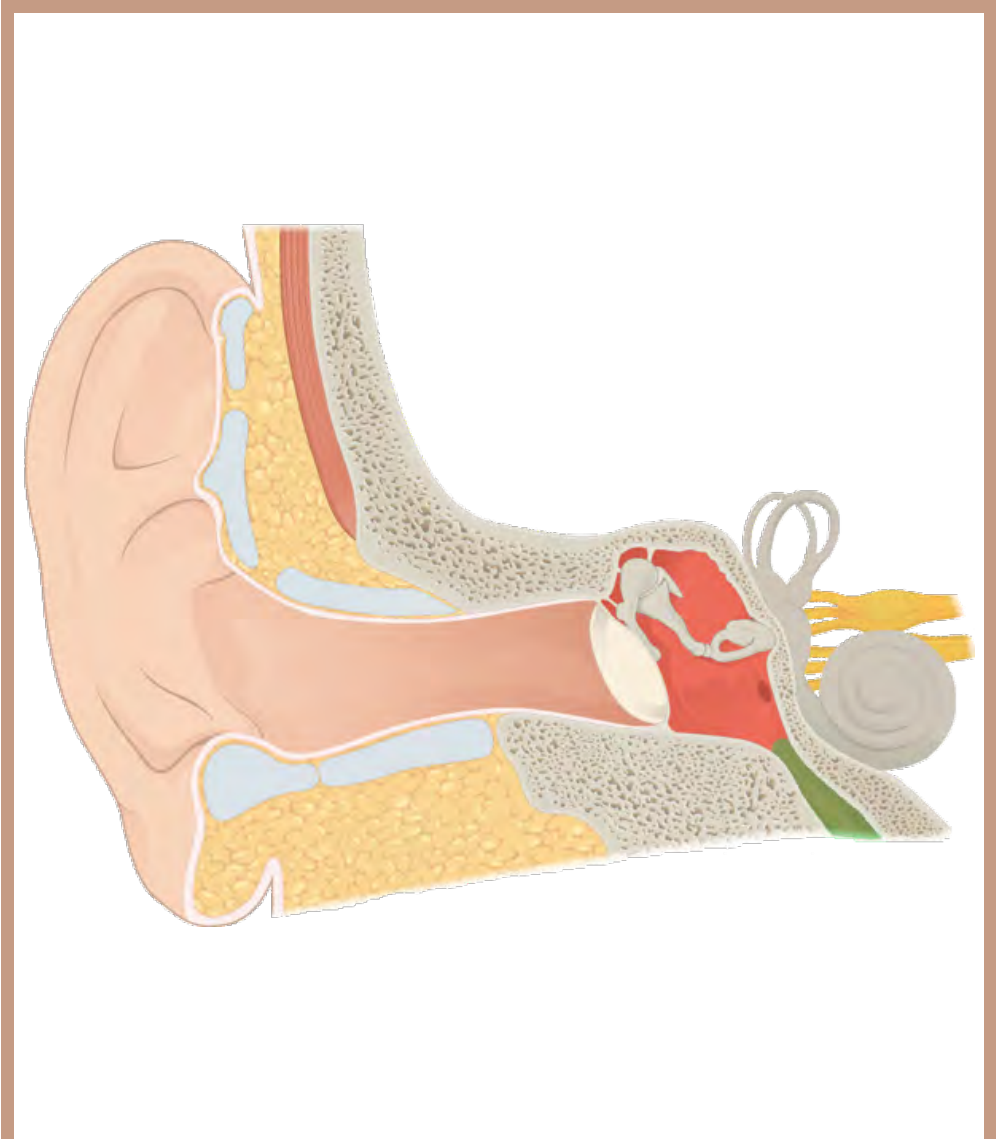

eustachian Tube

eustachian Tube



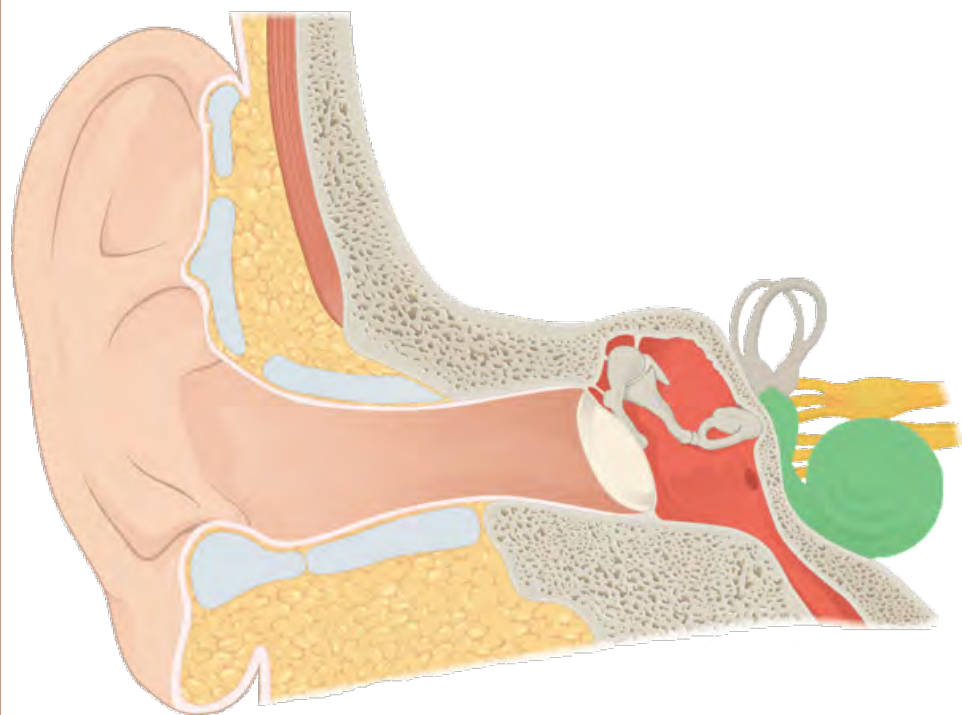

cochlea



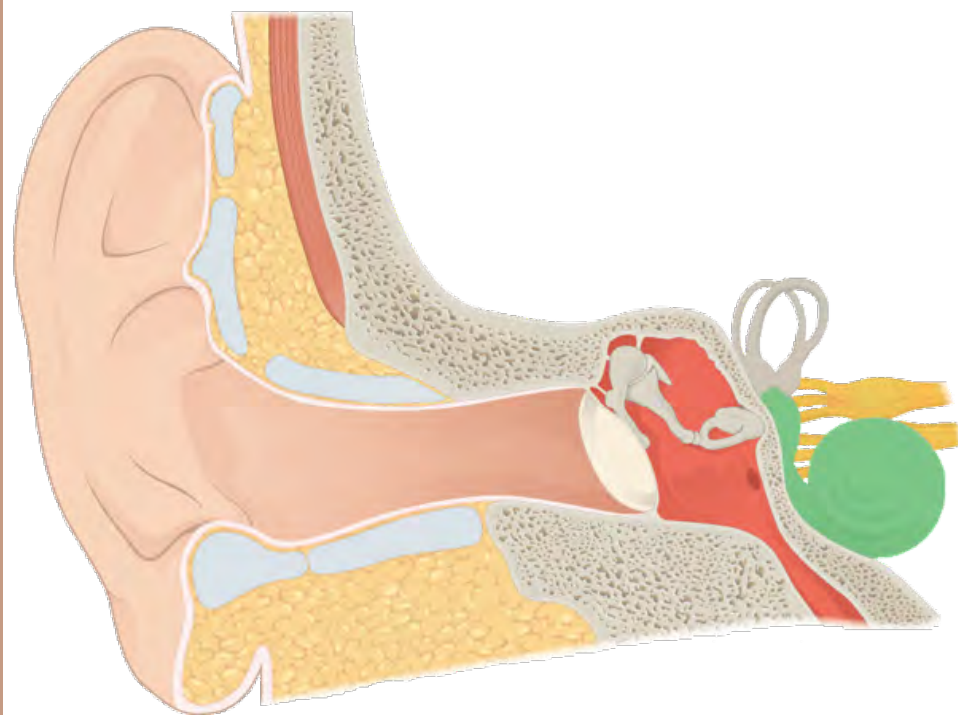

cochlea



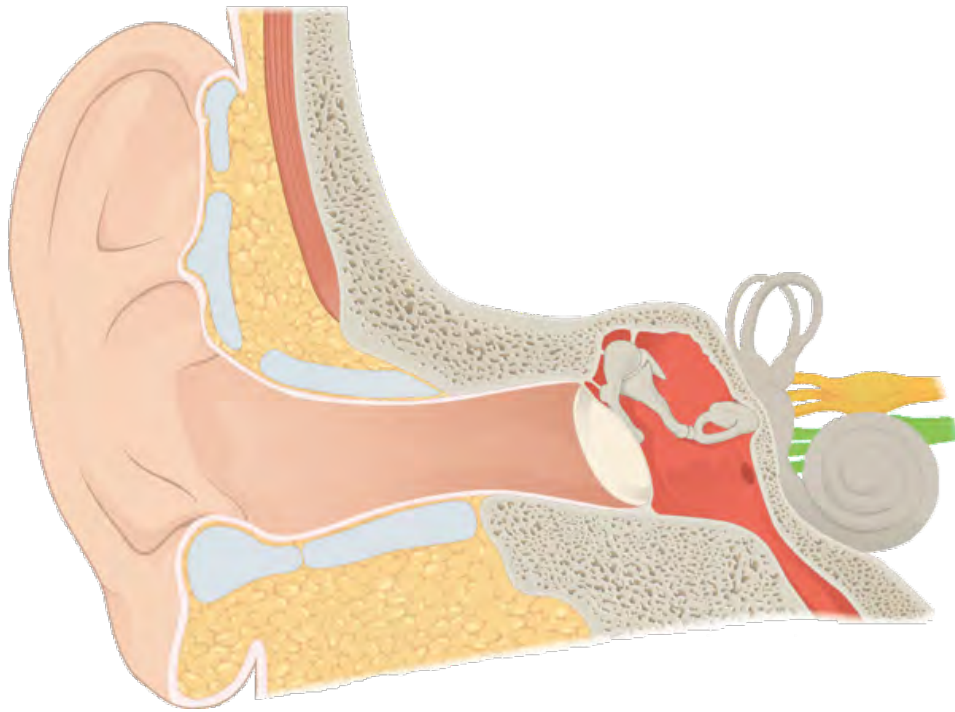

auditory nerve



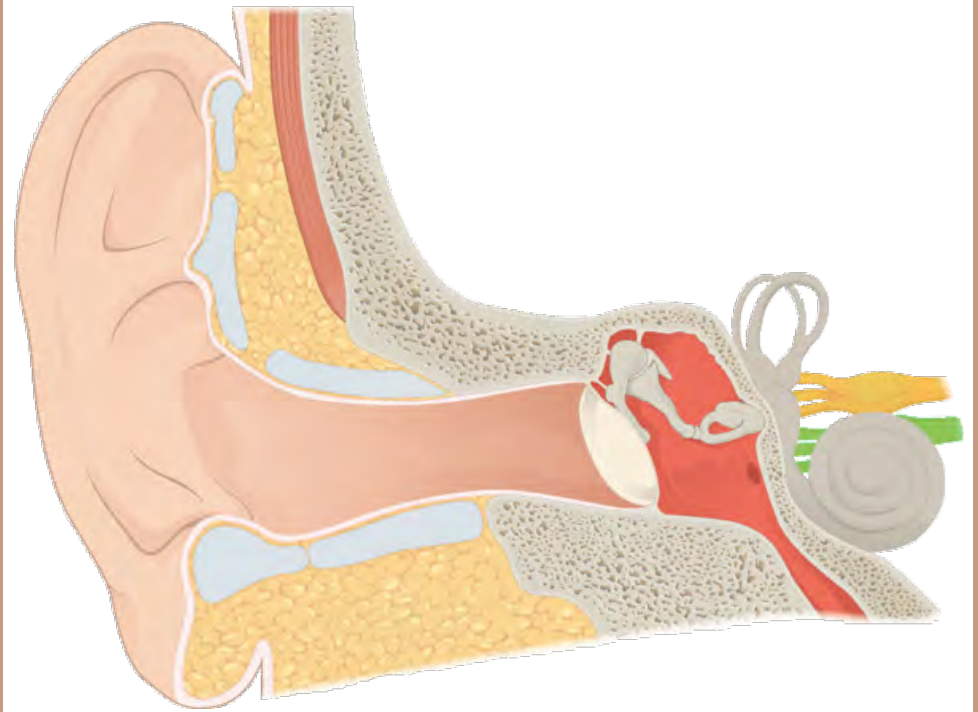

auditory nerve



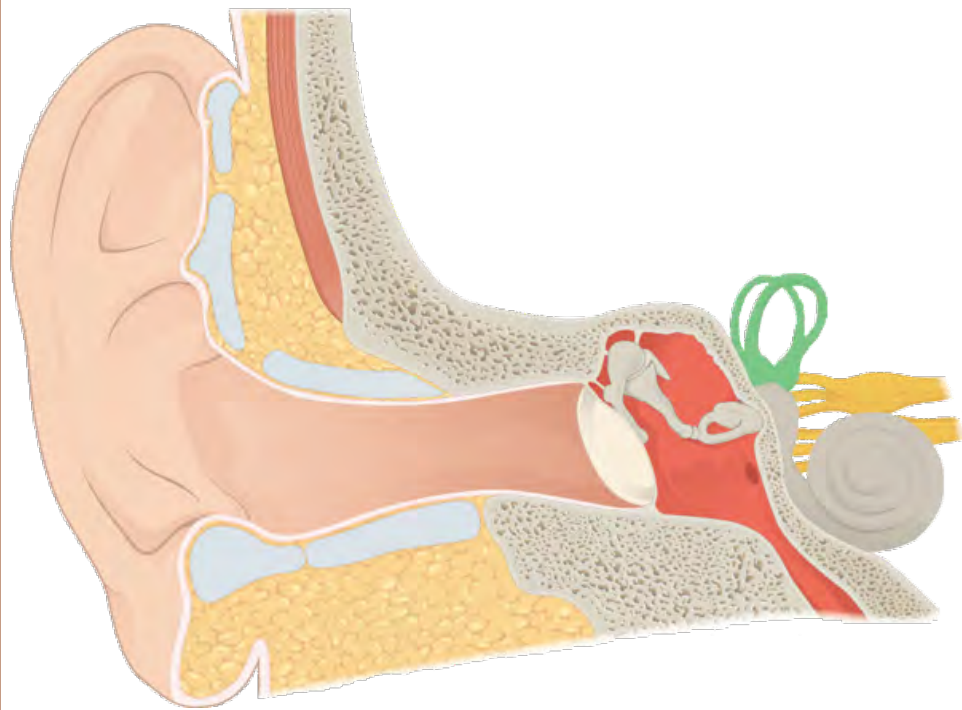

semicircular canals



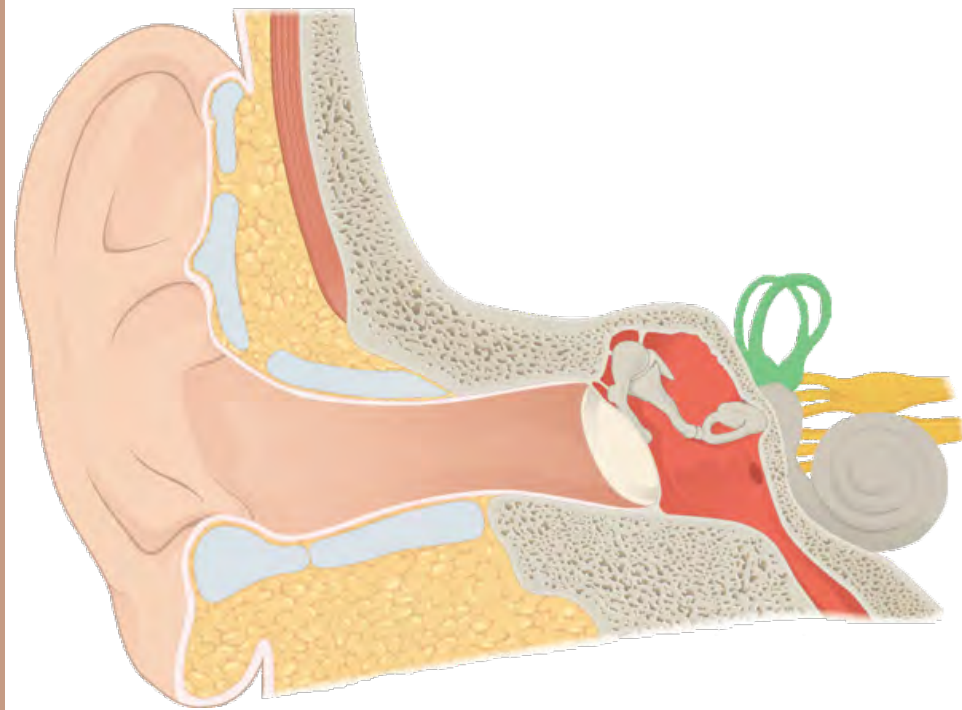

semicircular canals



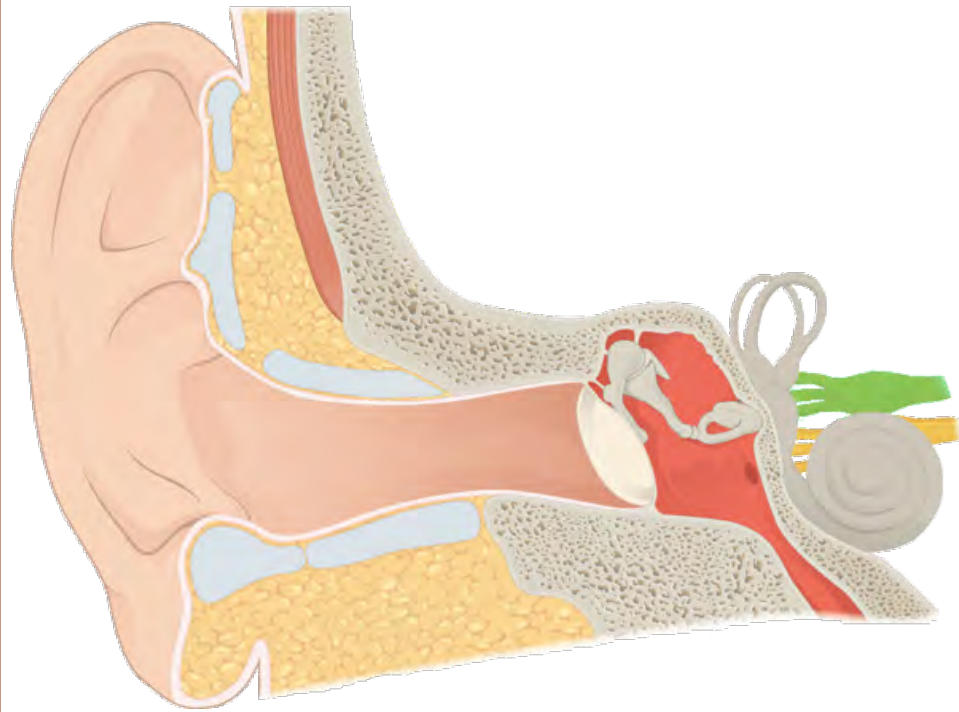

vestibular nerve



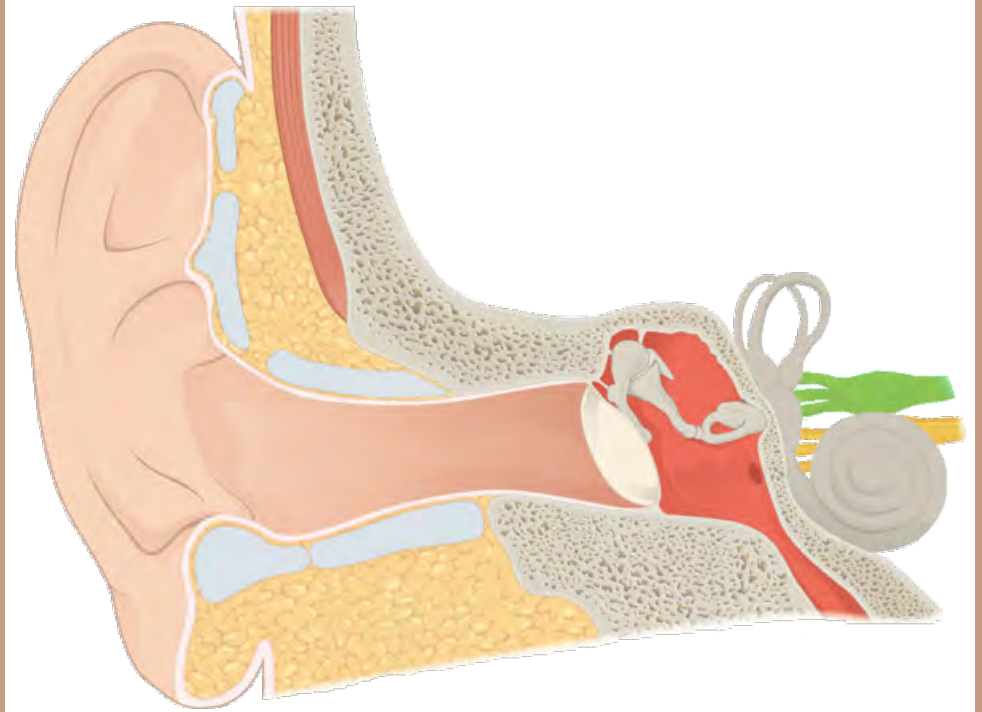

vestibular nerve

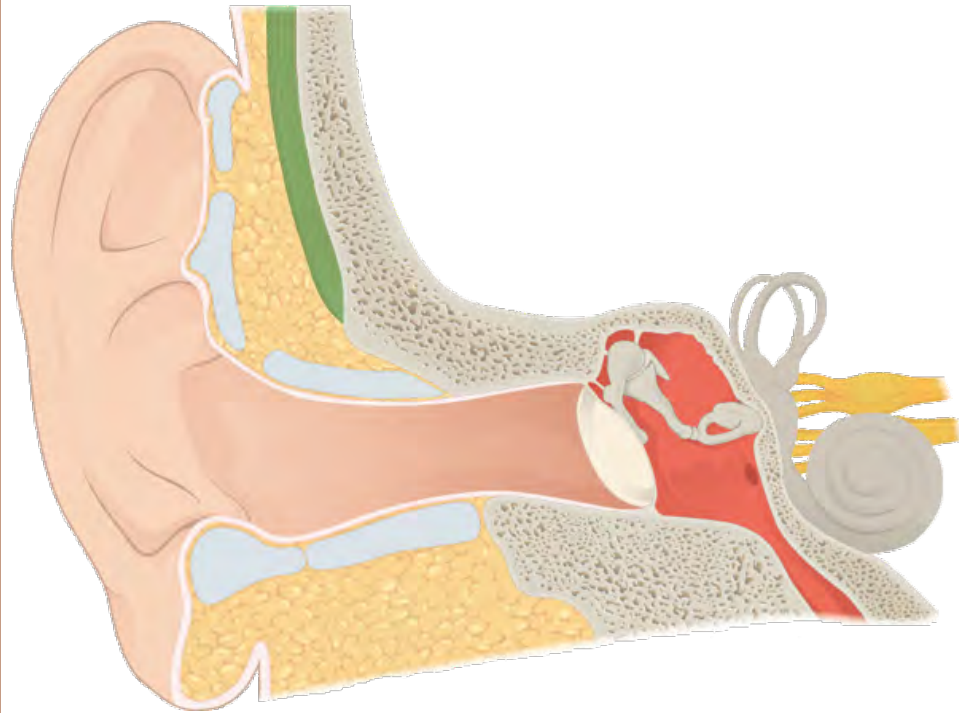

temporal muscle

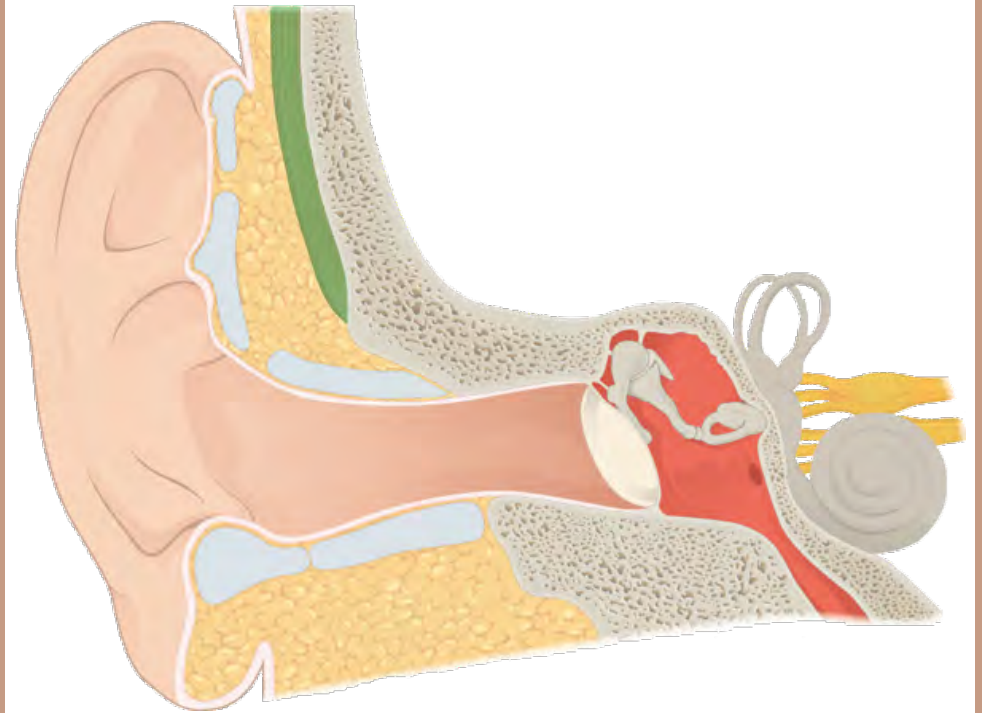

temporal muscle





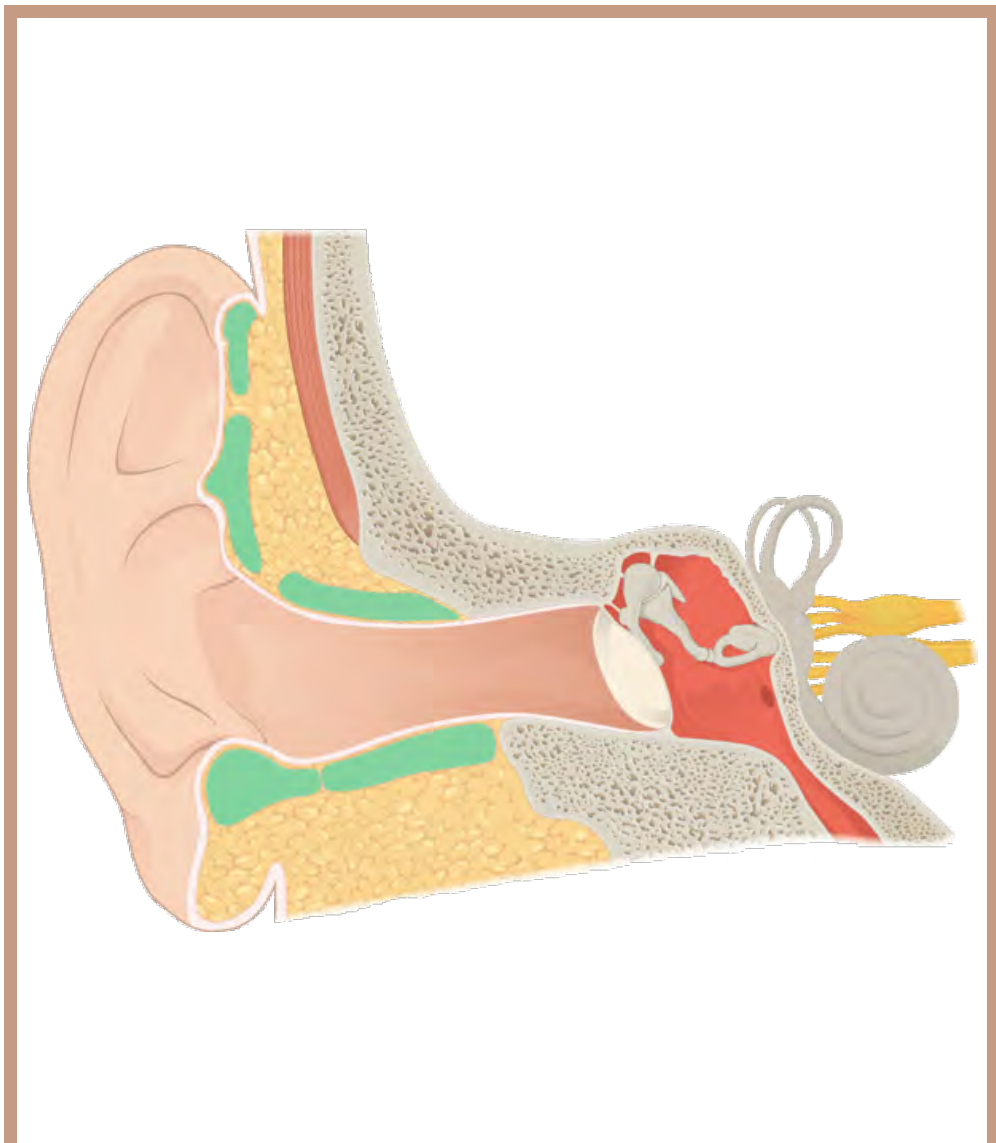

elastic cartilage



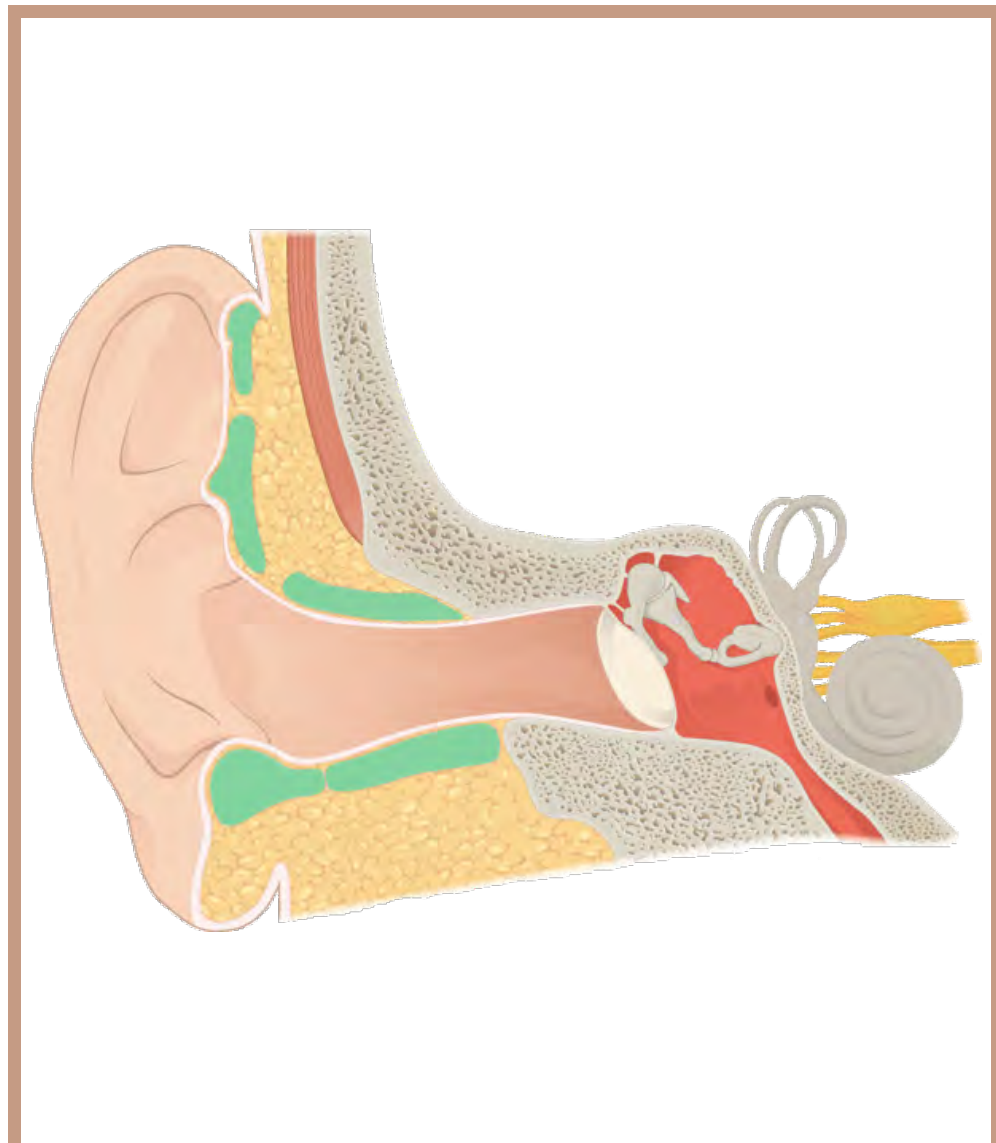

elastic cartilage

picture: [https://commons.wikimedia.org/wiki/File:1404\\_The\\_Structures\\_of\\_the\\_Ear.jpg](https://commons.wikimedia.org/wiki/File:1404_The_Structures_of_the_Ear.jpg)

font: KG Primary Penmanship 2

edited with: Adobe Photoshop