cuore



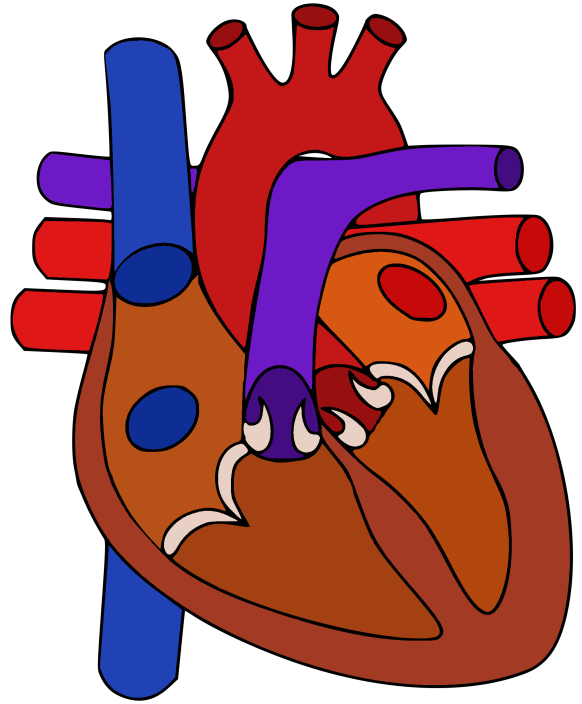

cuore



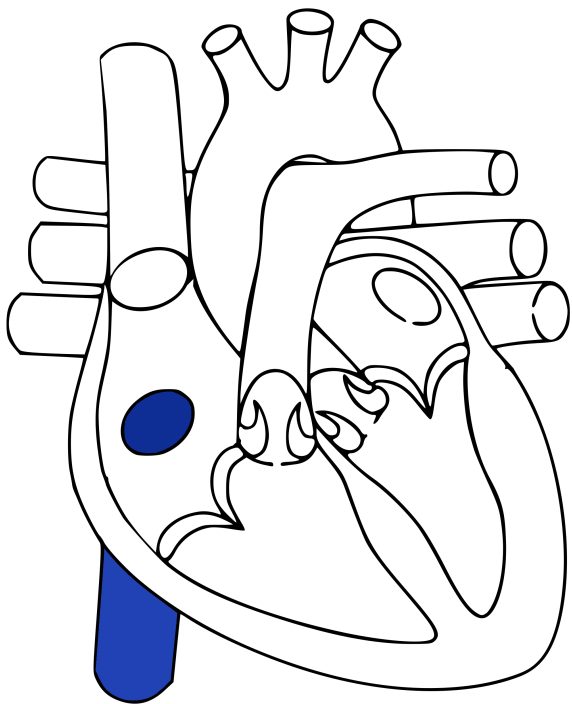

vena cava inferiore



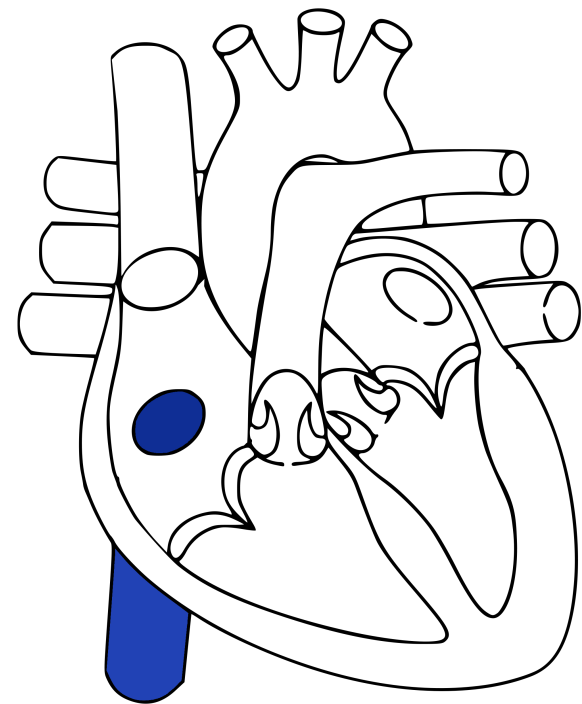

vena cava inferiore



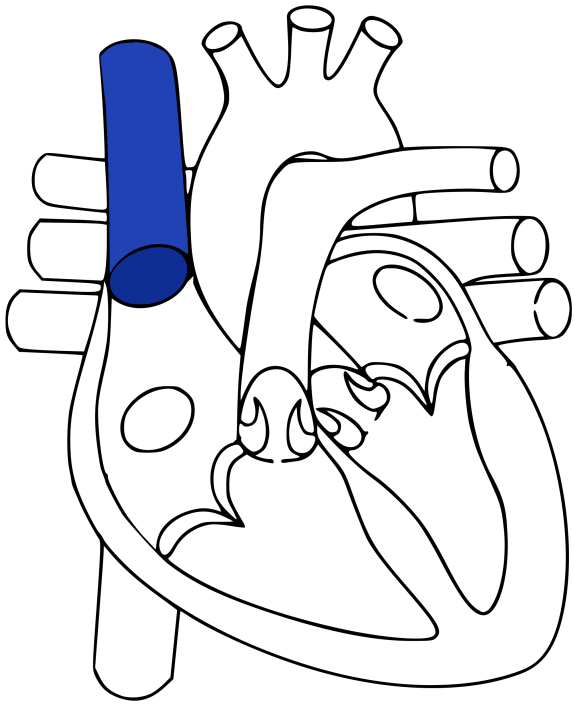

vena cava superiore



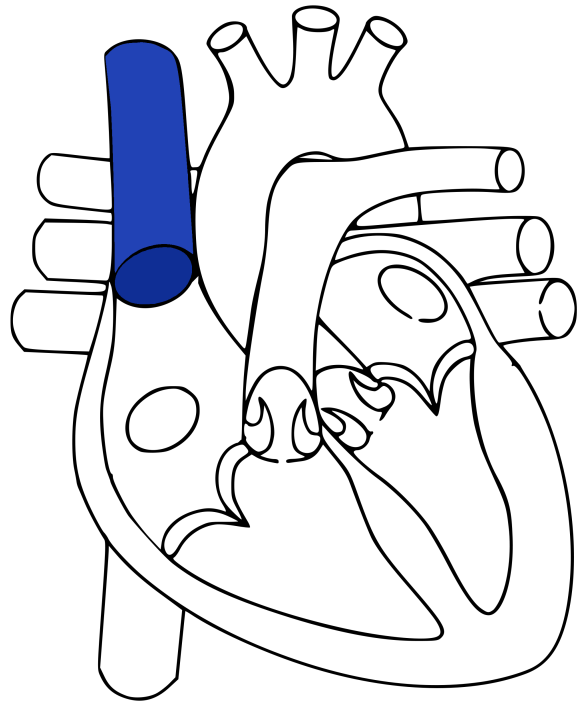

vena cava superiore



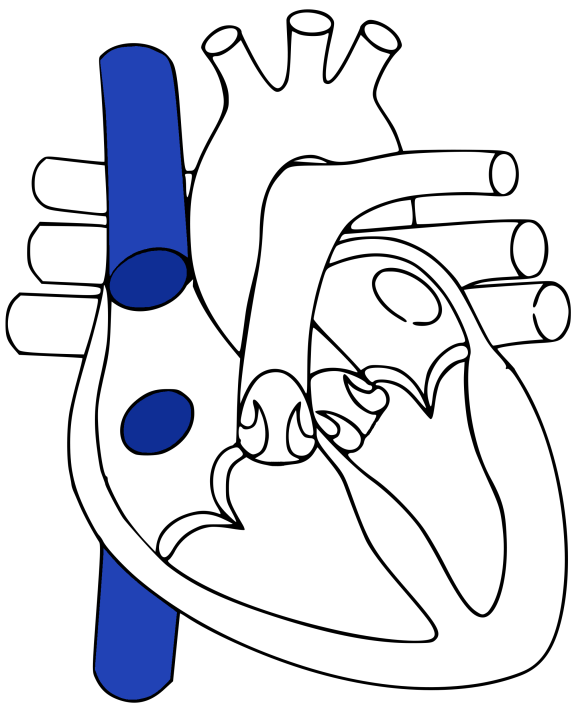

vena cava



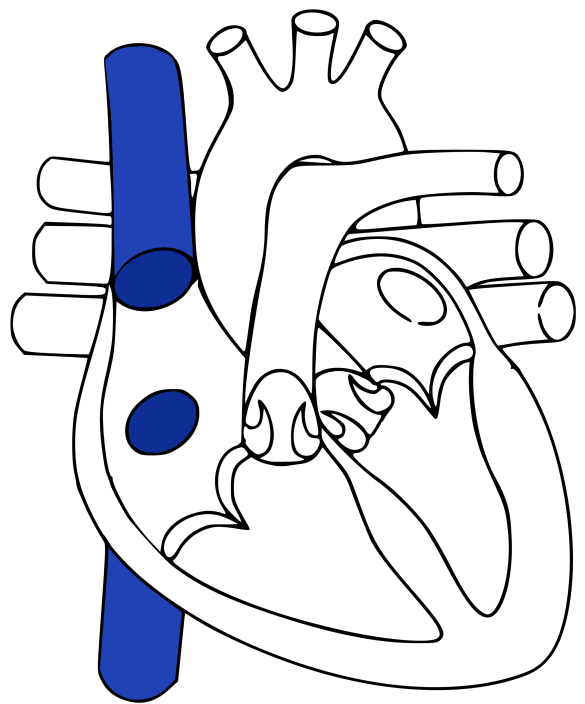

vena cava



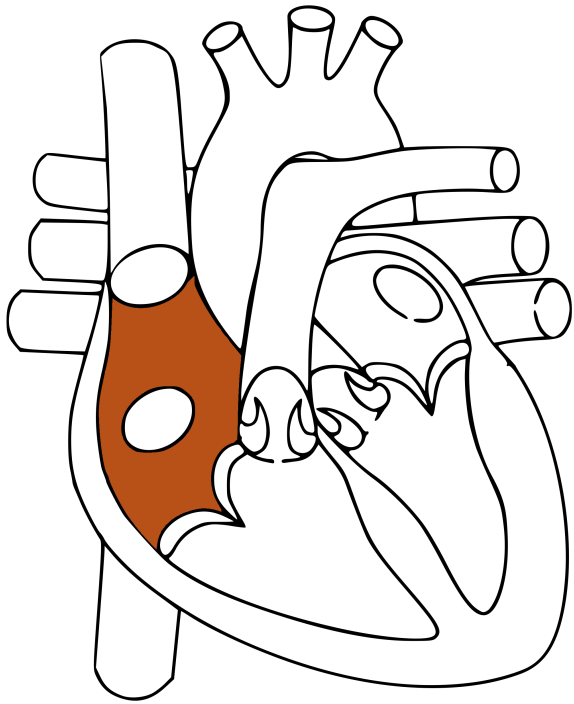

atrio destro



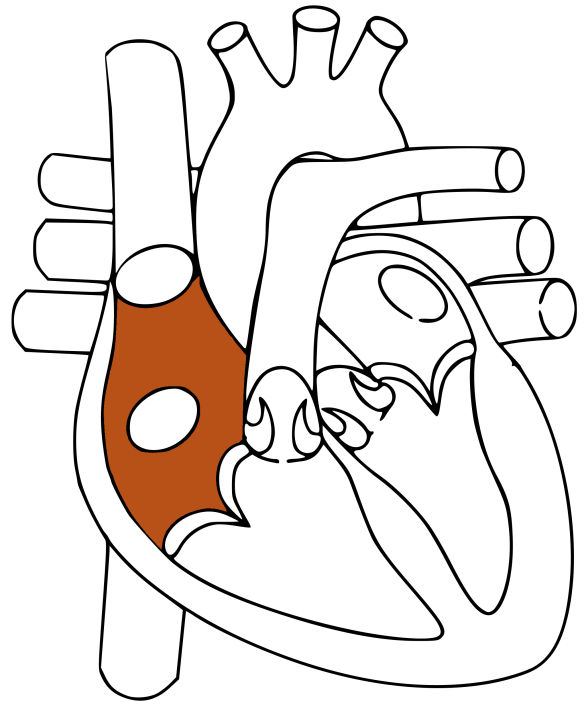

atrio destro



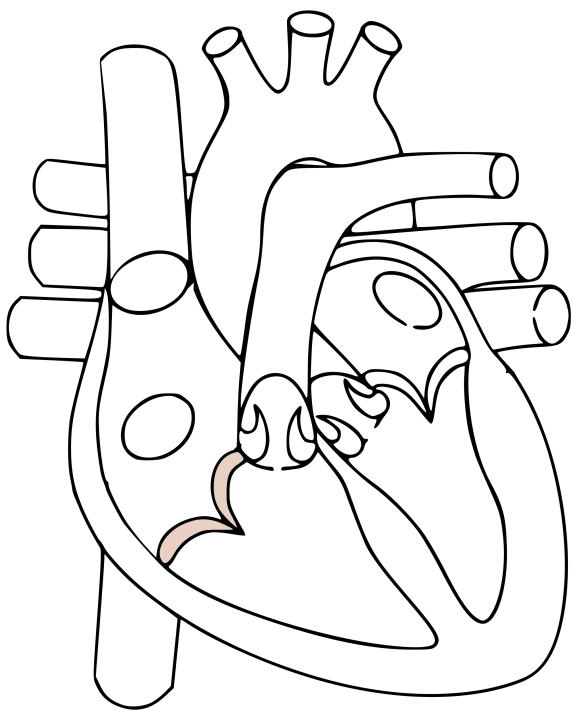

valvola tricuspide



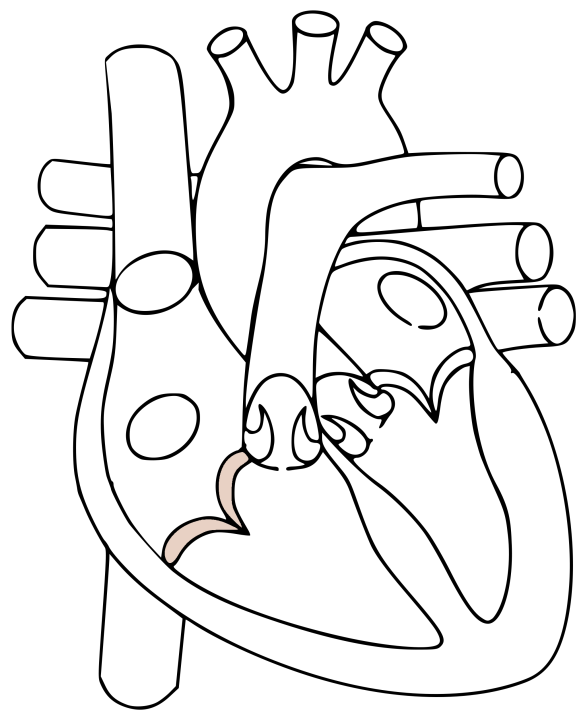

valvola tricuspide



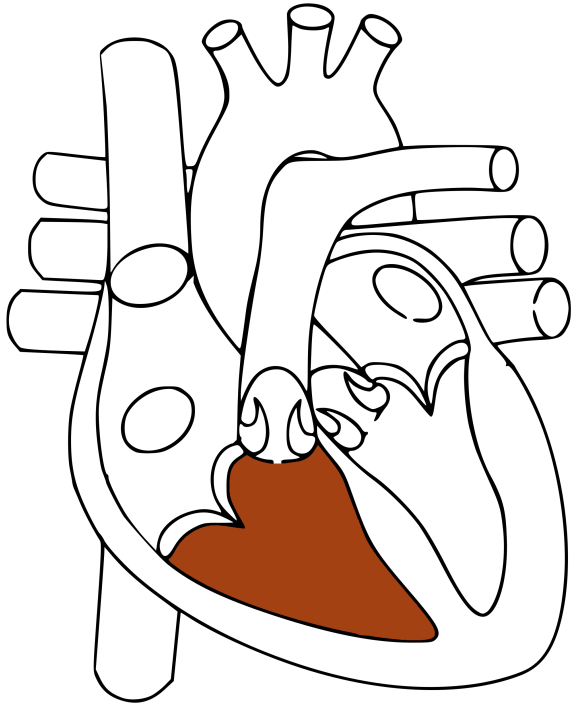

ventricolo destro



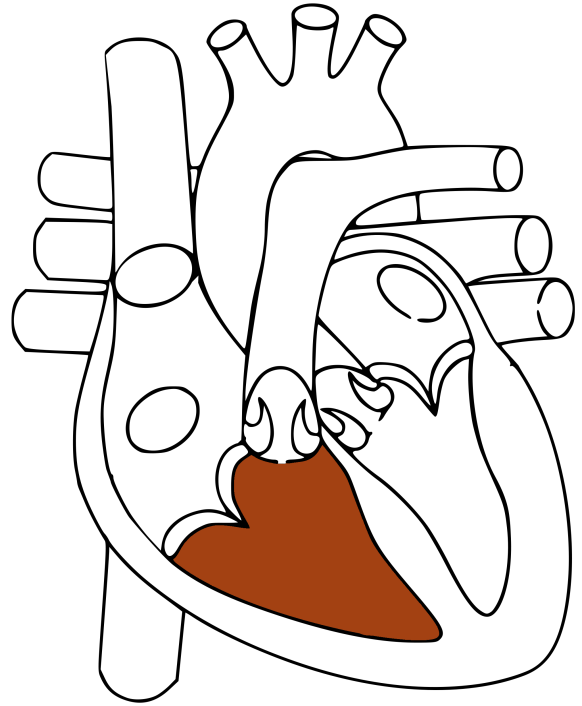

ventricolo destro



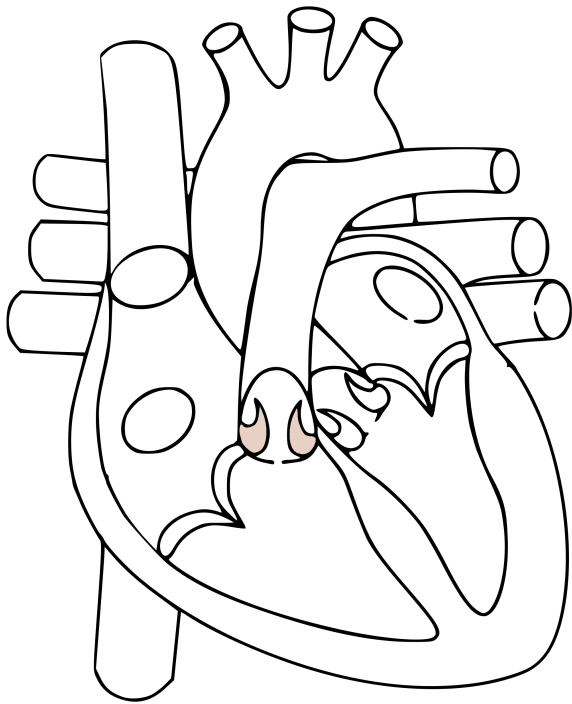

valvola polmonare



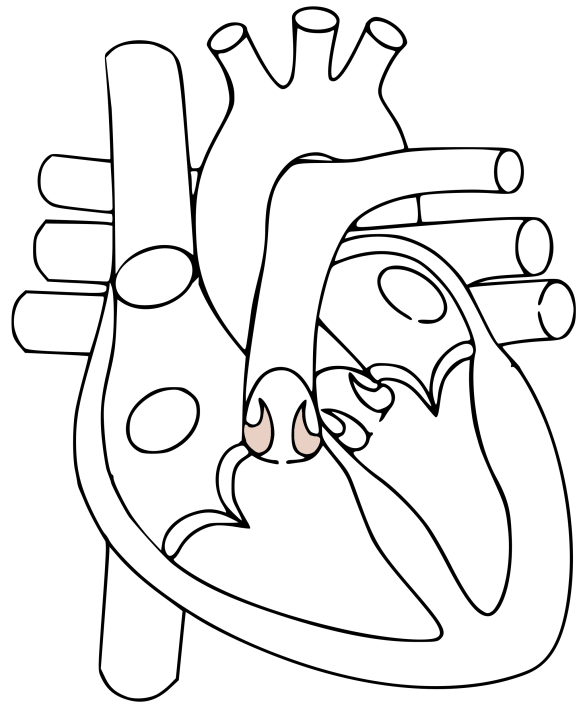

valvola polmonare



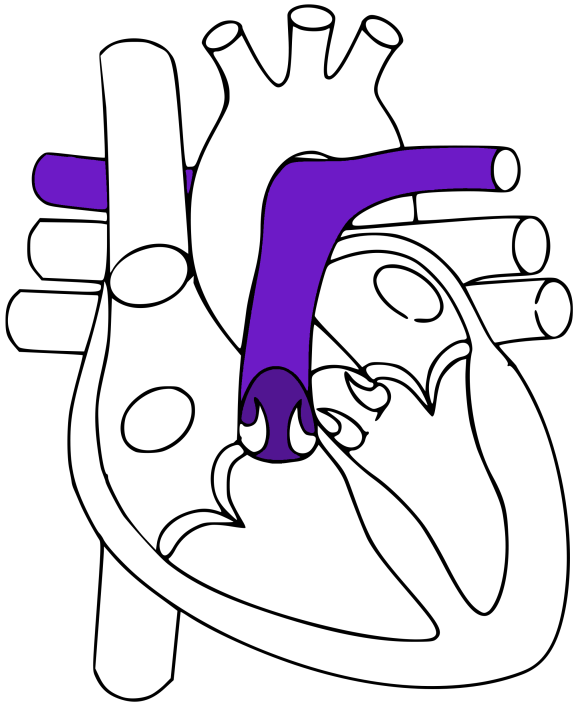

arteria polmonare



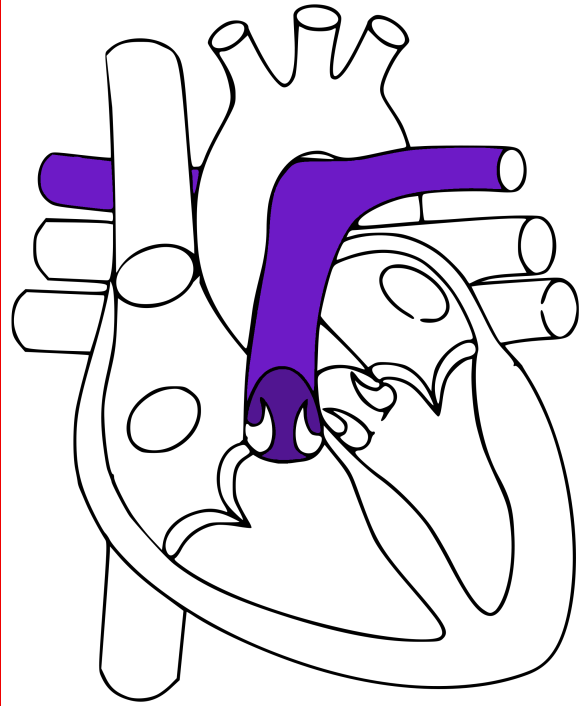

arteria polmonare



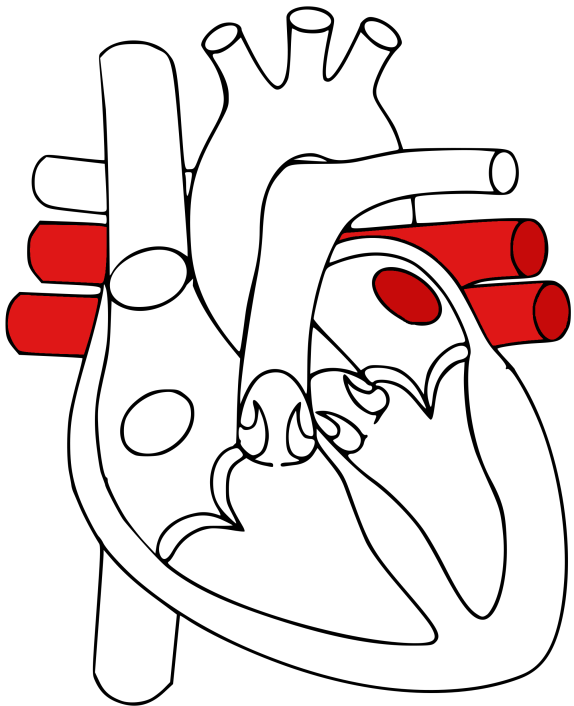

vene polmonari



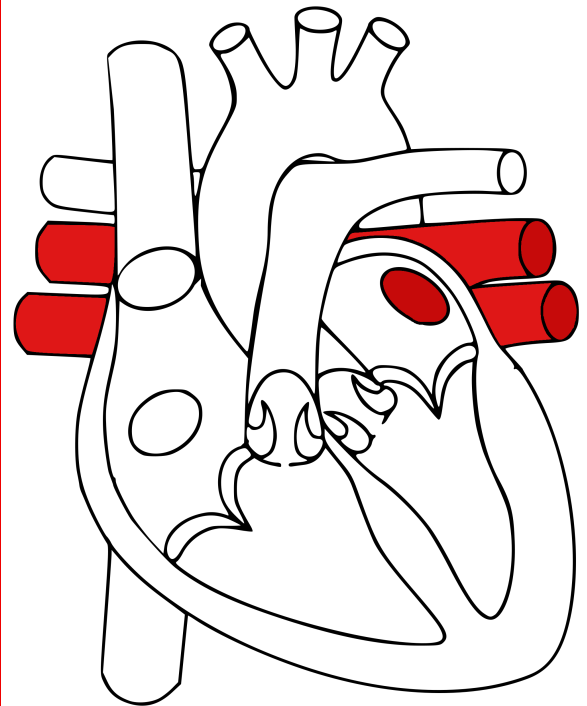

vene polmonari



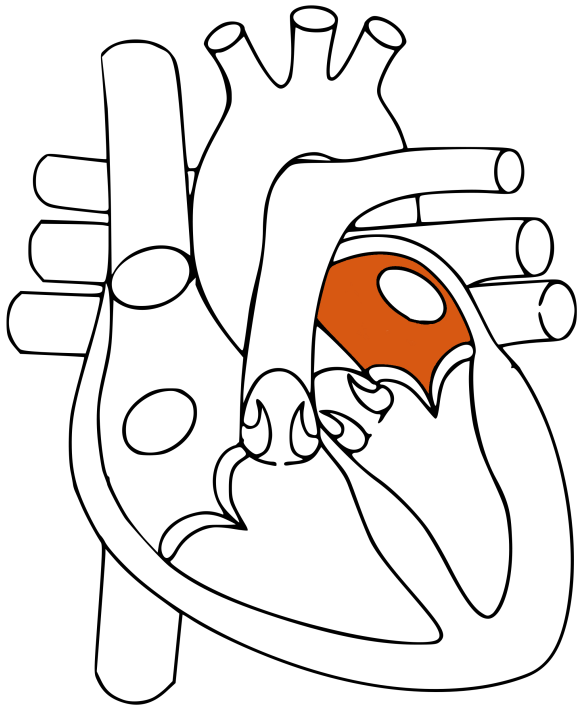

atrio sinistro



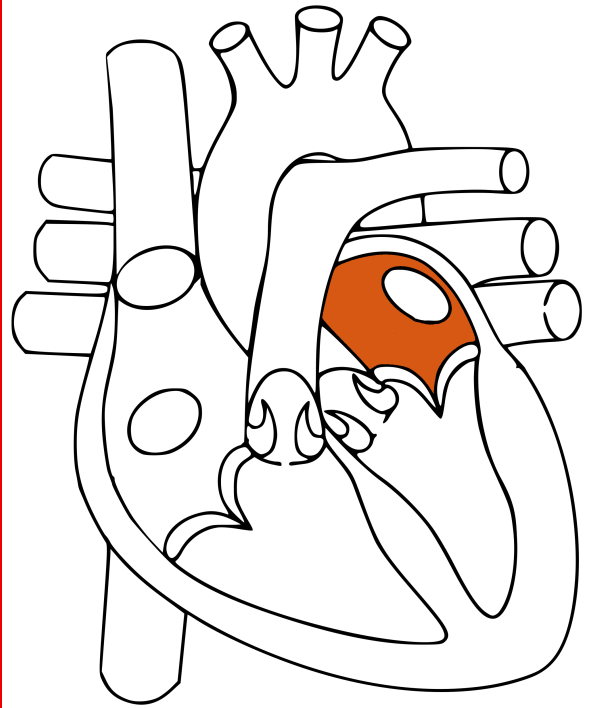

atrio sinistro



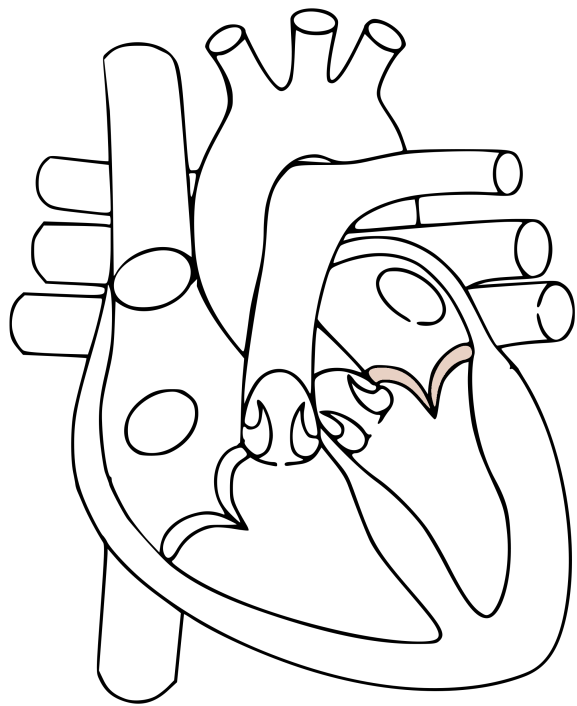

valvola mitrale



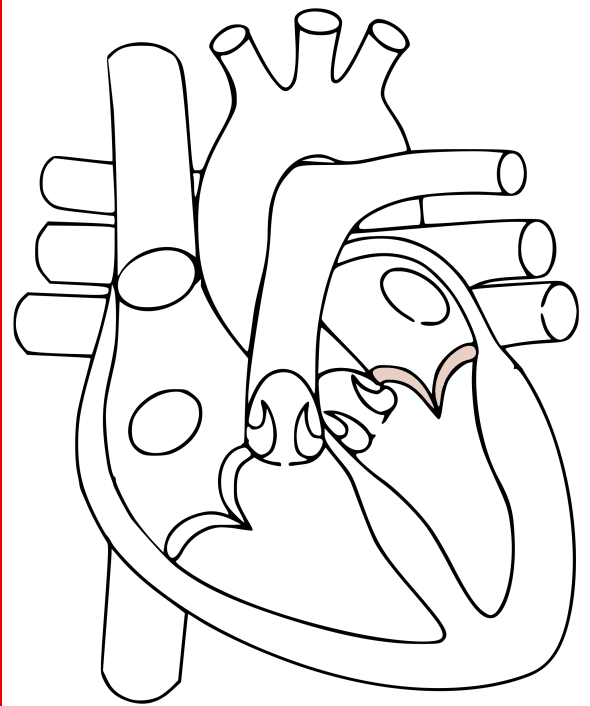

valvola mitrale



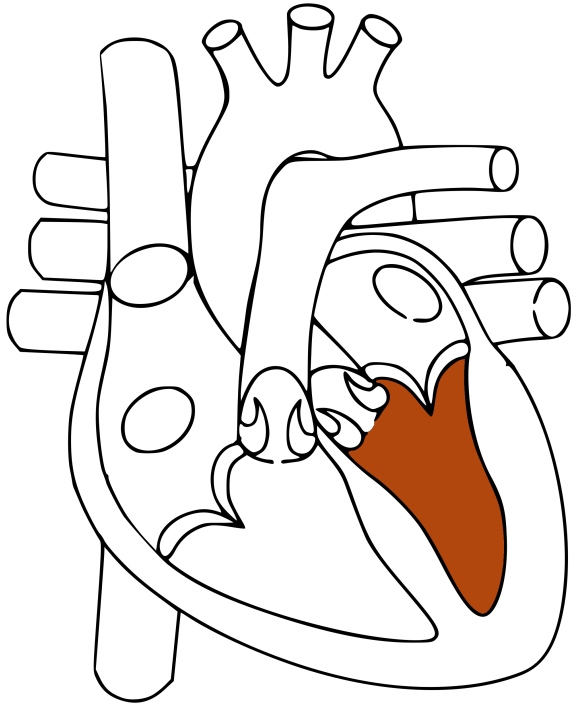

ventricolo sinistro



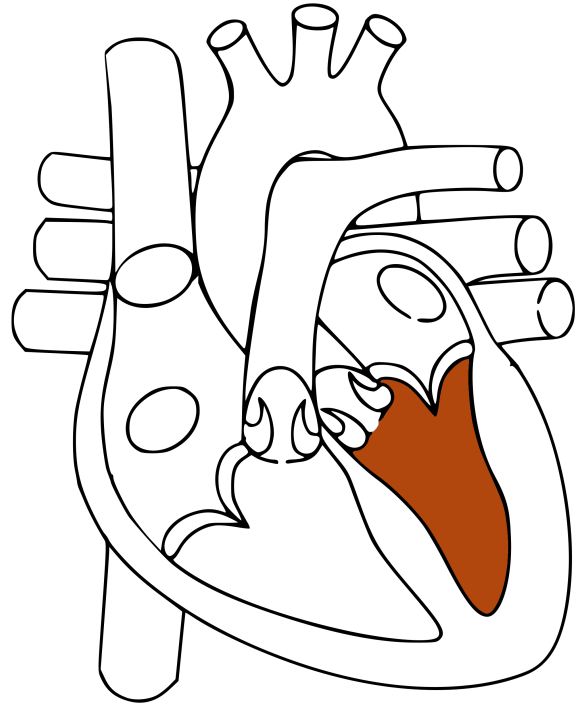

ventricolo sinistro



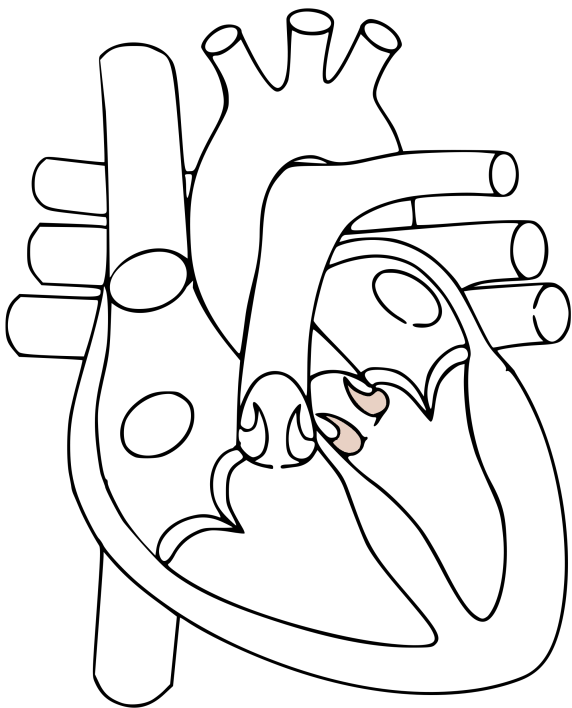

valvola aortica



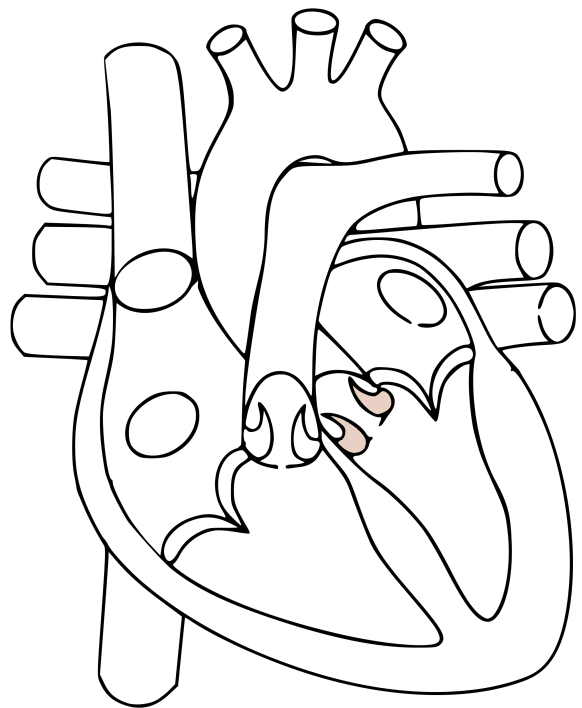

valvola aortica



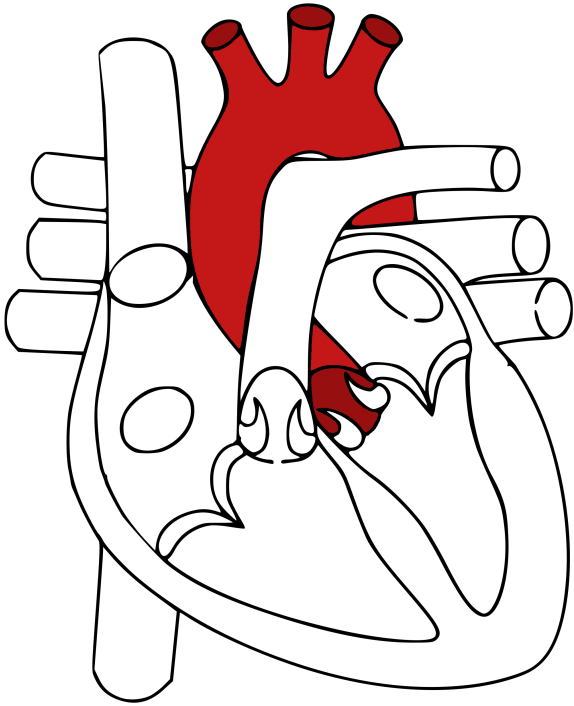

aorta



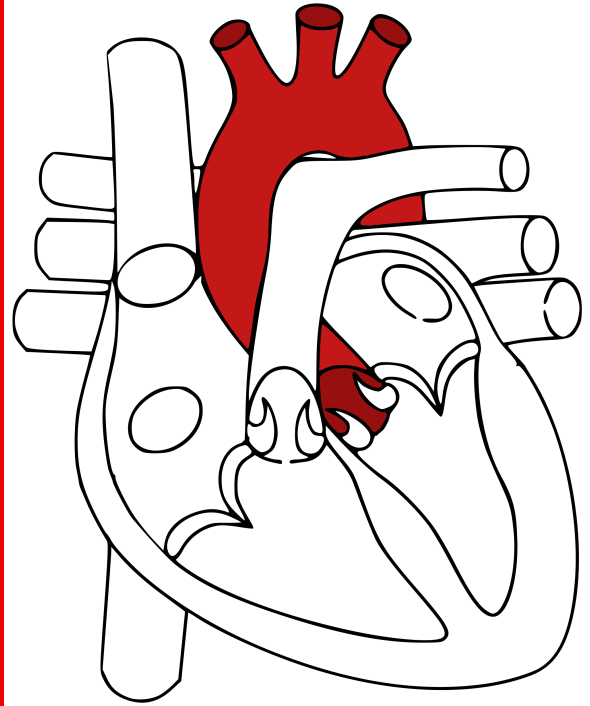

aorta



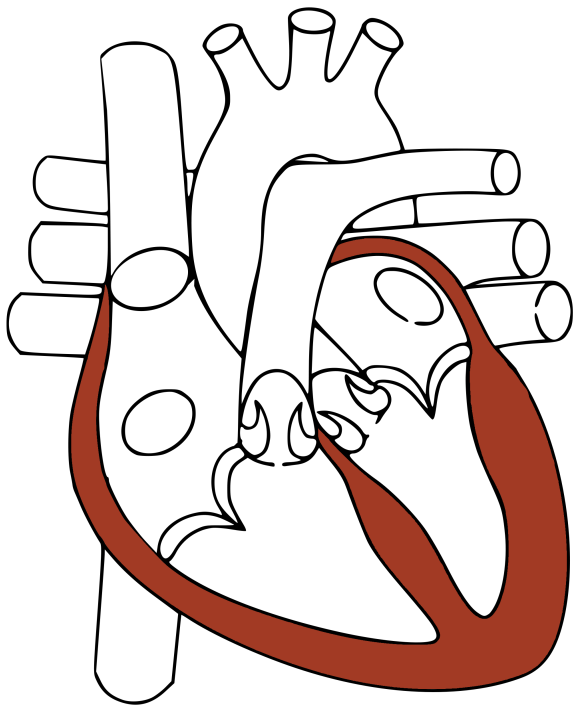

muscolo cardiaco



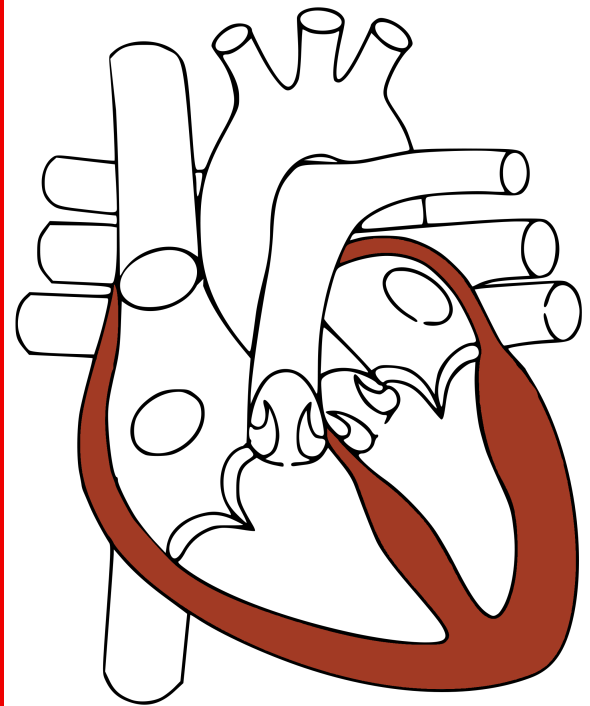

muscolo cardiaco



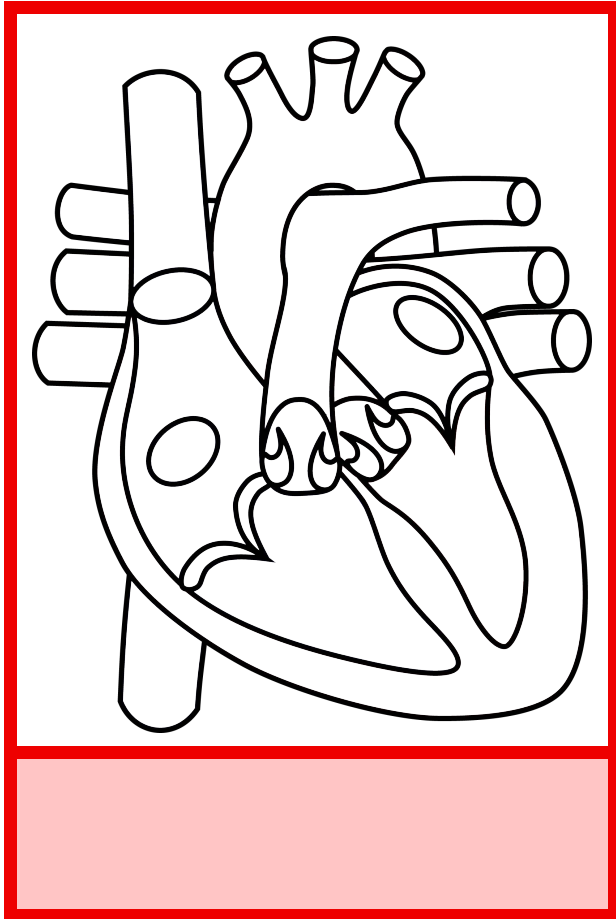

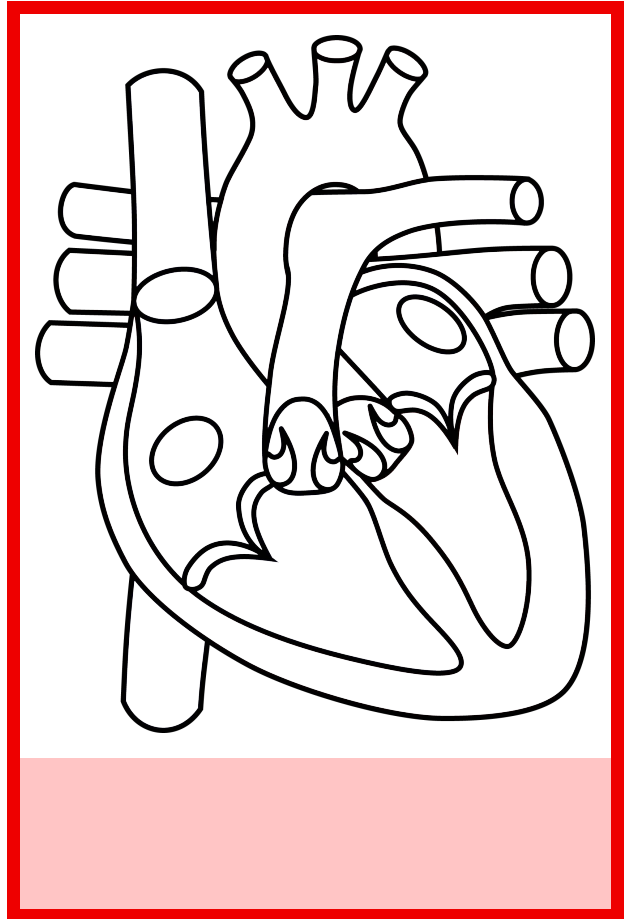

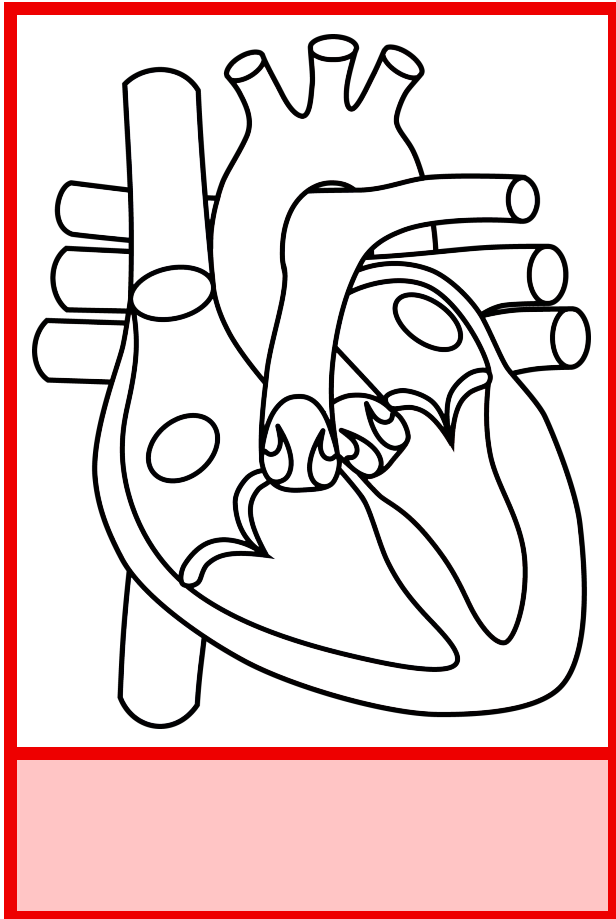

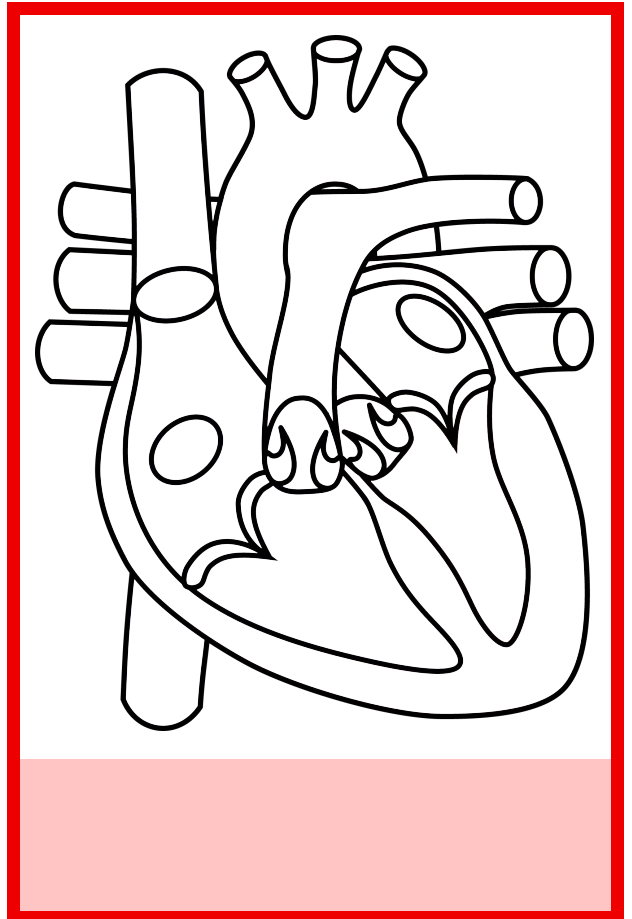

Quellen

Wapcaplet, [Heart normal](#), Bild entfärbt und einzelne anatomische Teile neu eingefärbt, [CC BY-SA 2.5](#)