aparato reproductor  
femenino



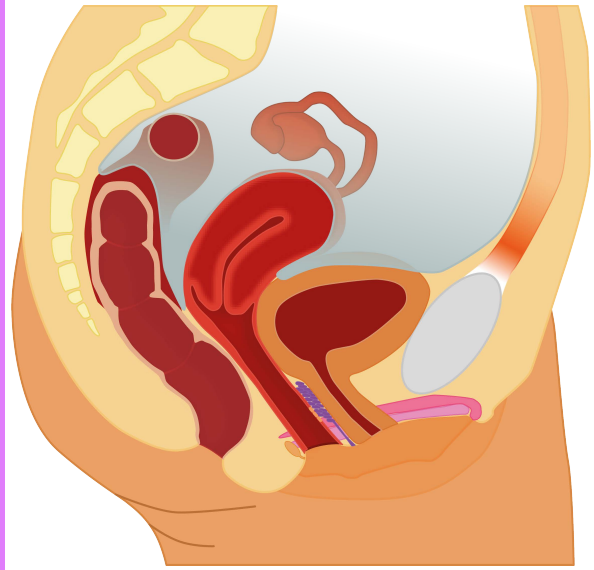

aparato reproductor  
femenino



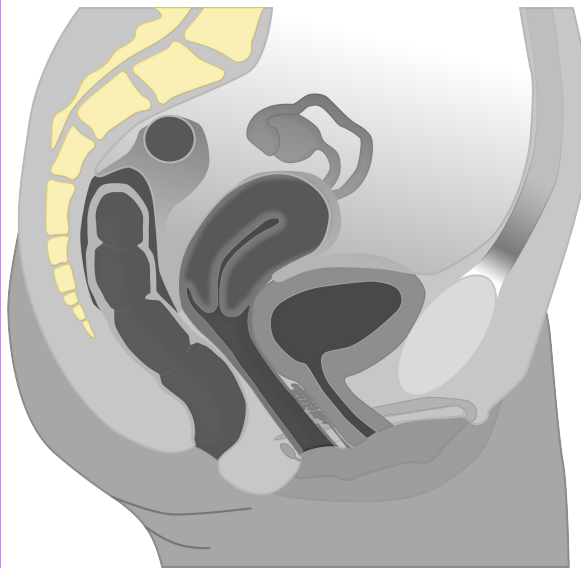

columna vertebral



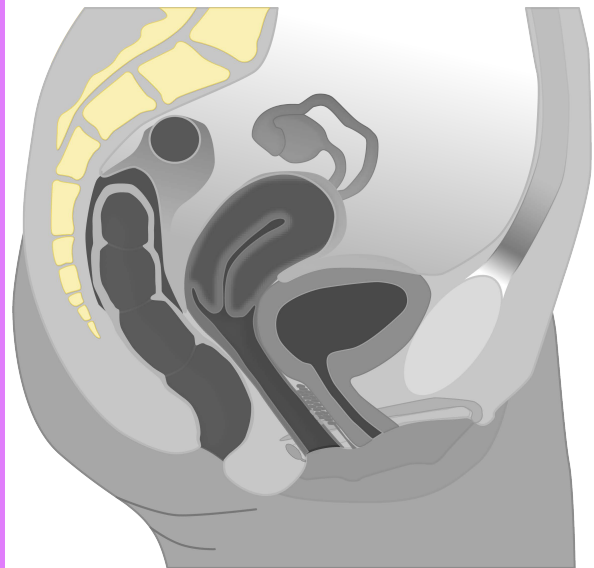

columna vertebral



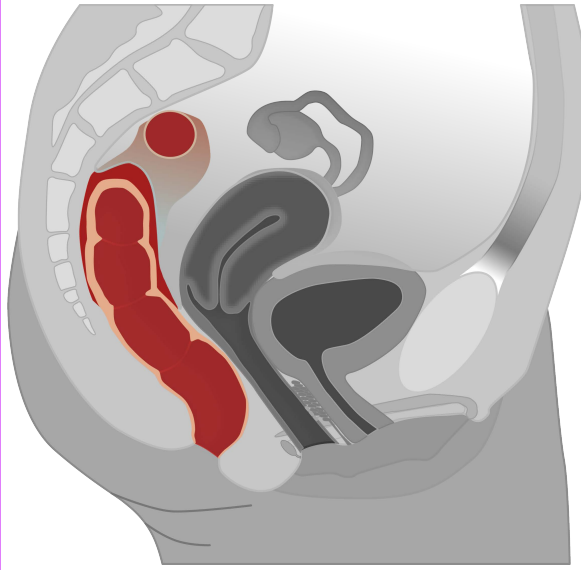

colon



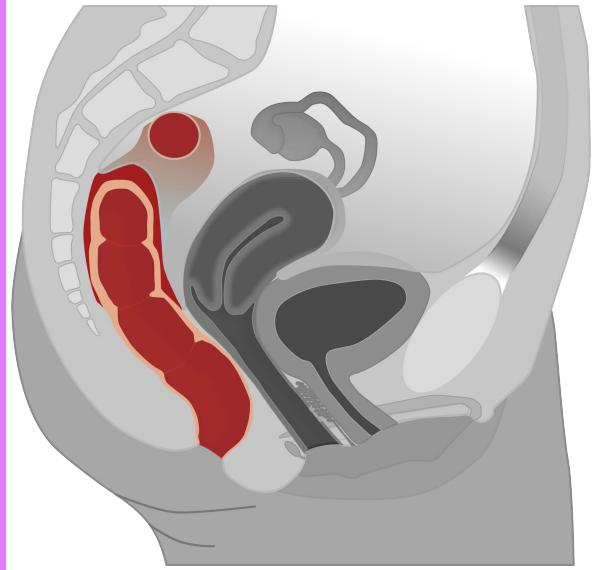

colon



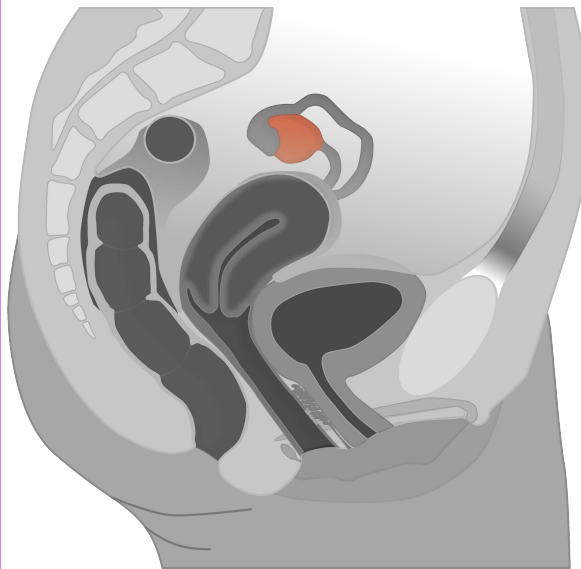

ovario



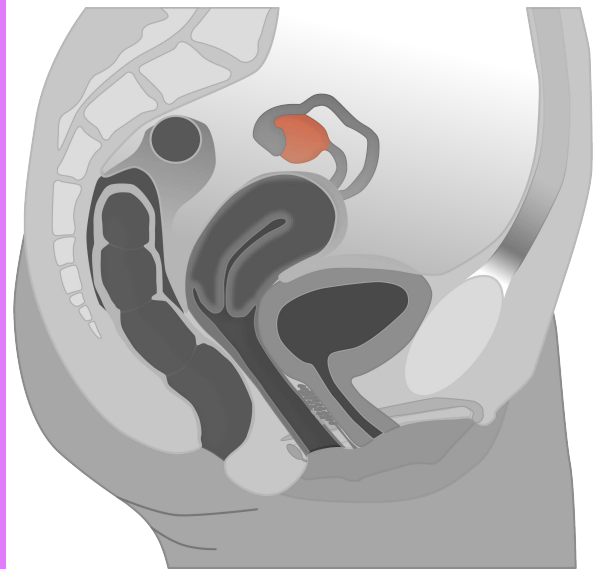

ovario



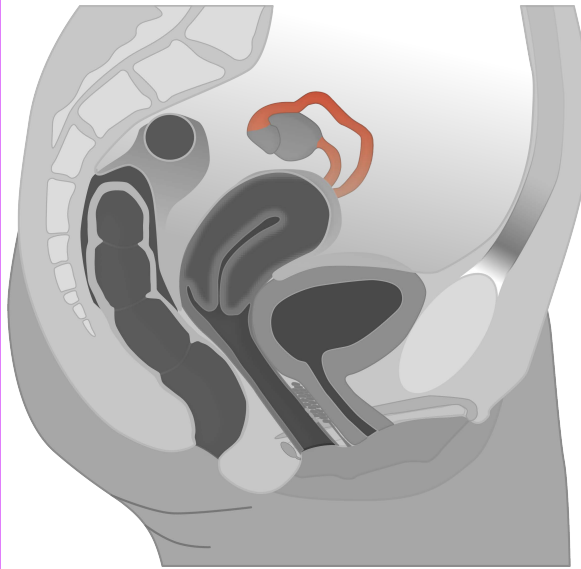

trompa de Falopio



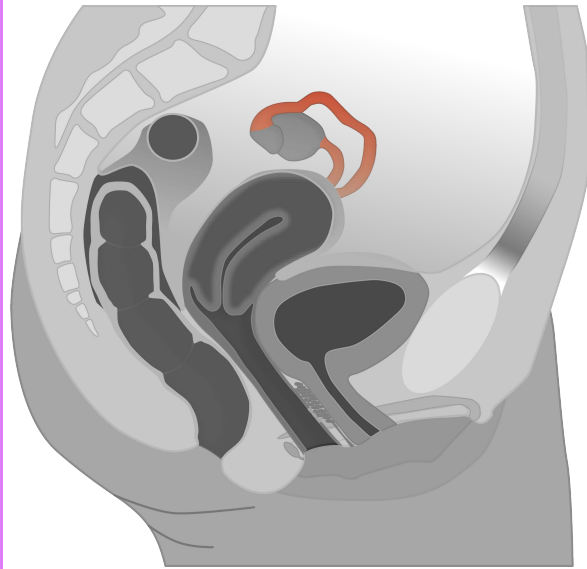

trompa de Falopio



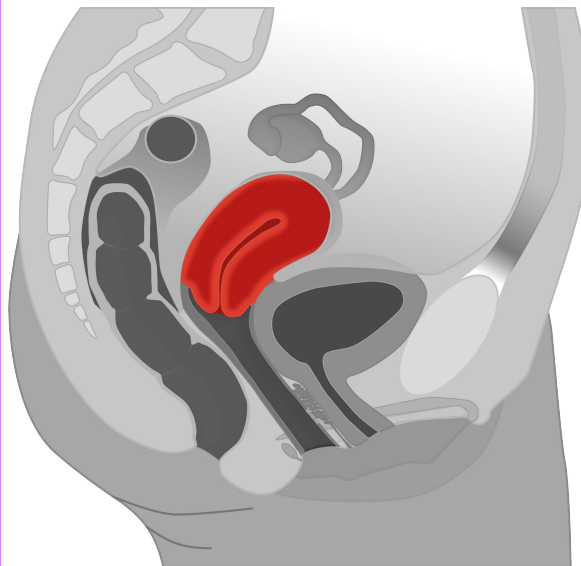

útero



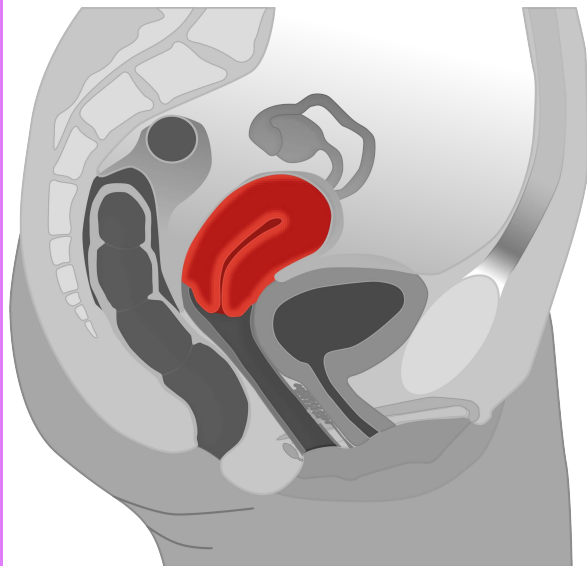

útero



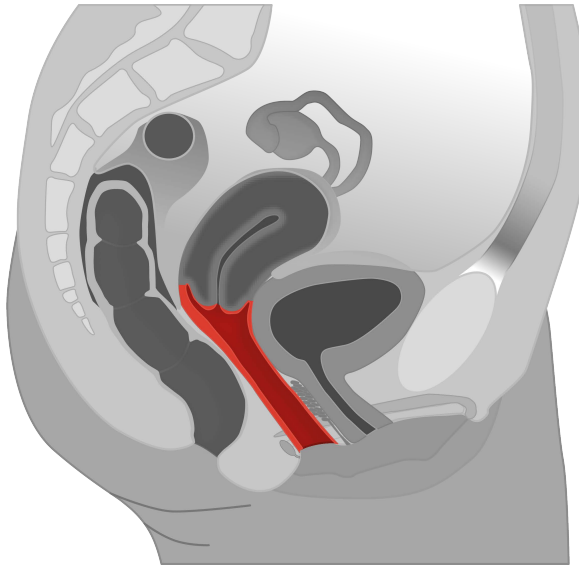

vagina



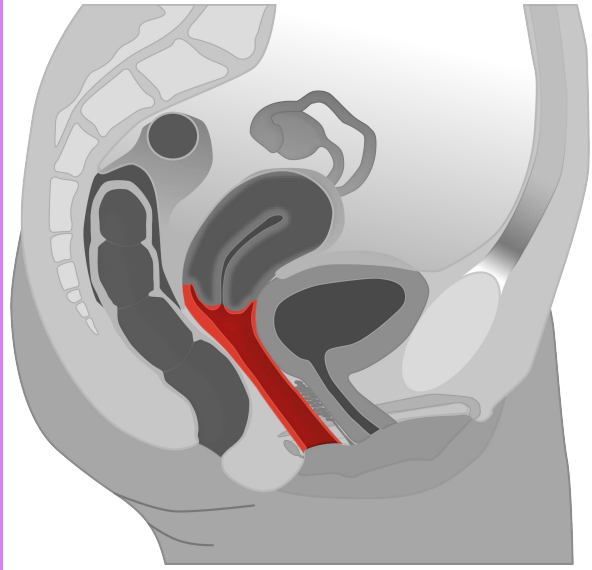

vagina



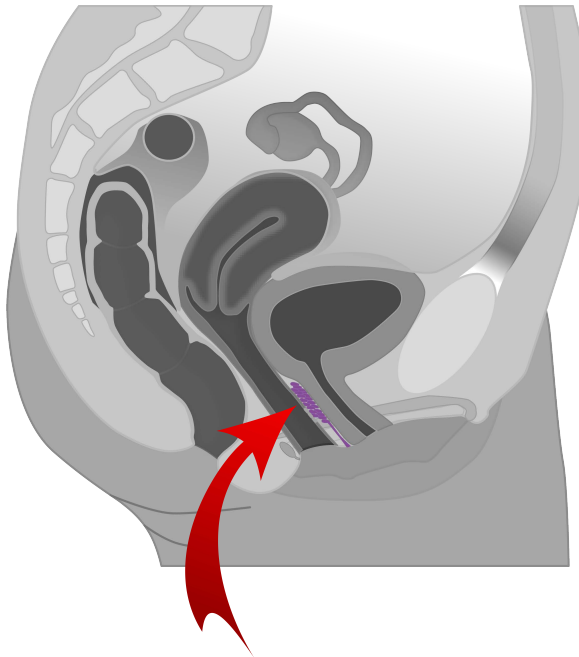

glándulas de Skene



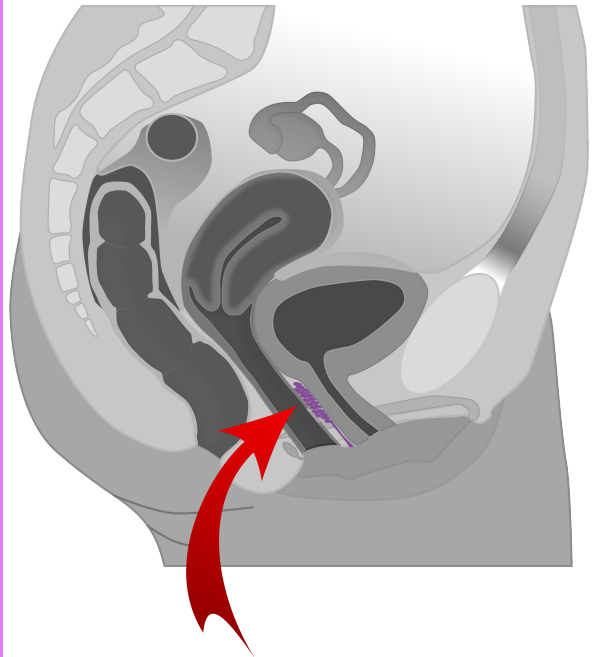

glándulas de Skene



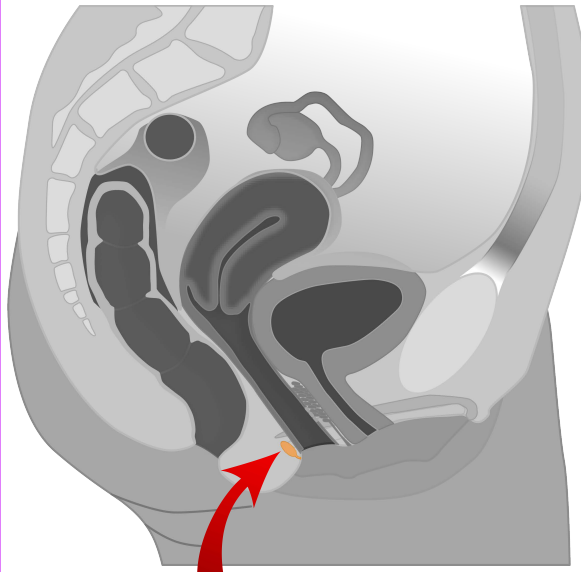

glándula de  
Bartolino



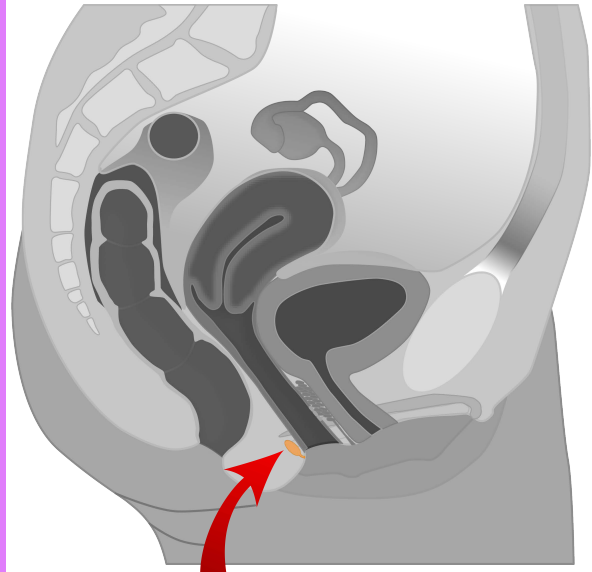

glándula de  
Bartolino



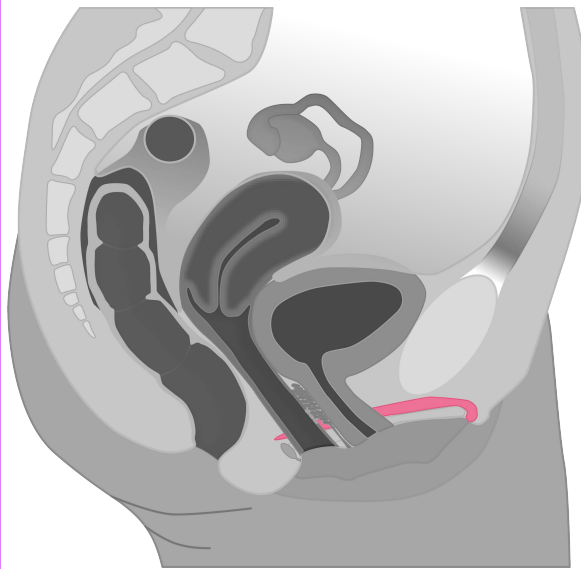

clítoris



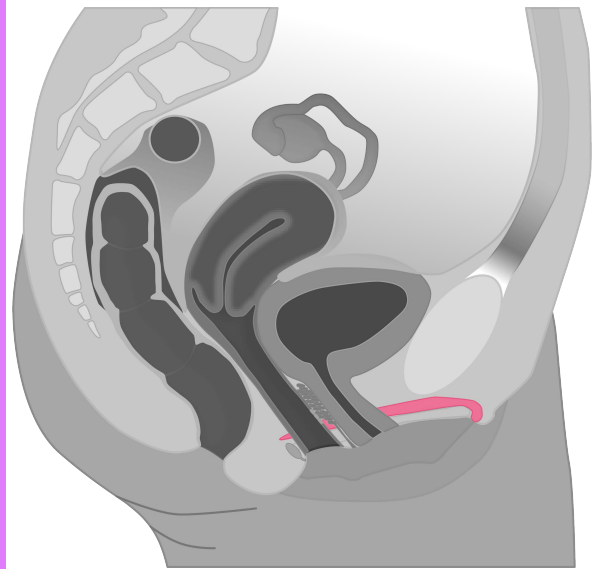

clítoris



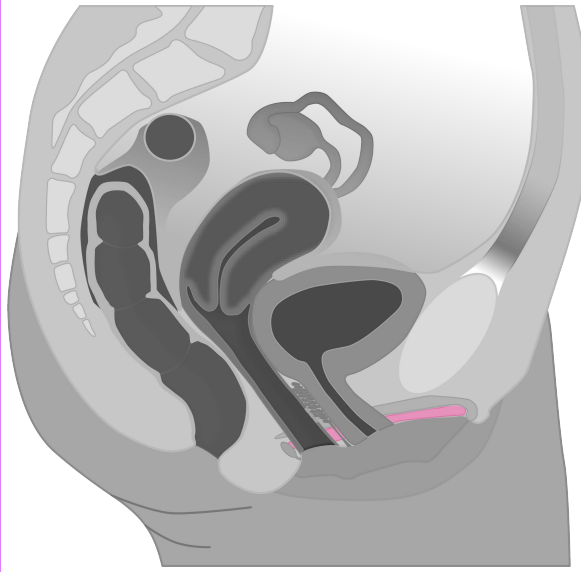

bulbo del vestíbulo



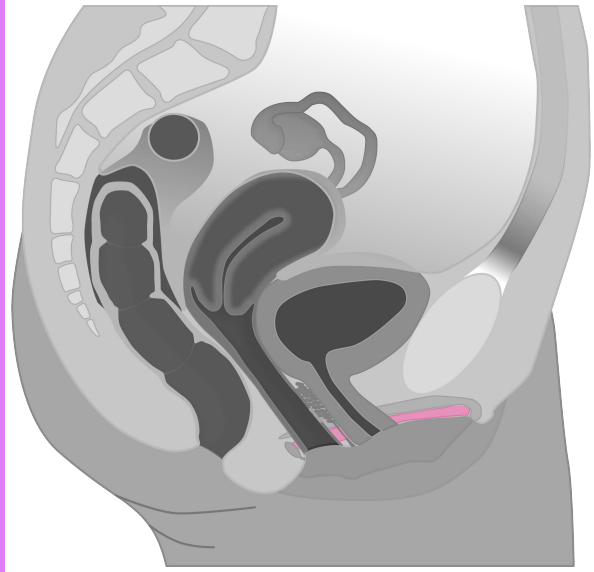

bulbo del vestíbulo



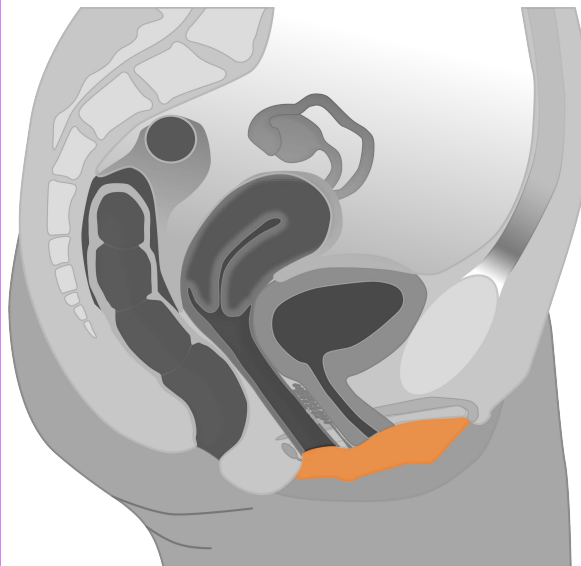

labios menores



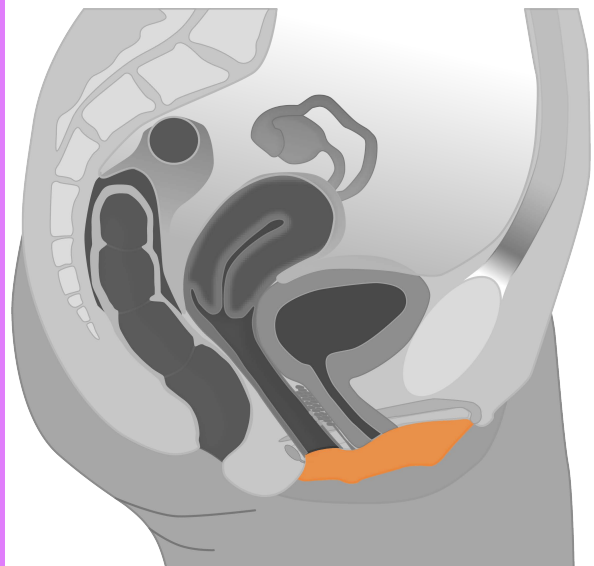

labios menores



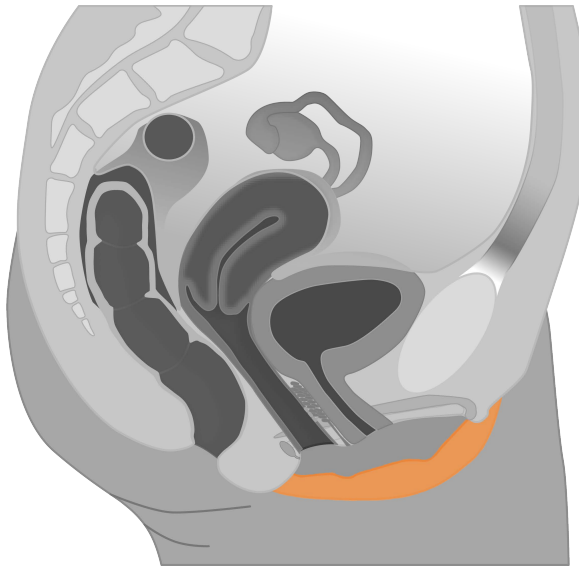

labios mayores



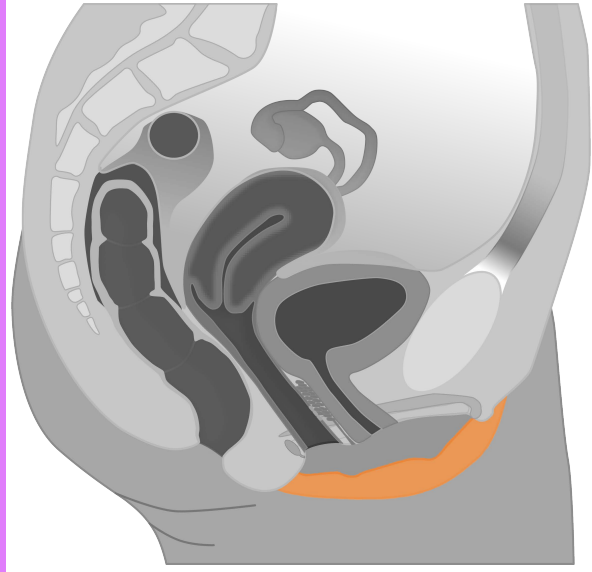

labios mayores



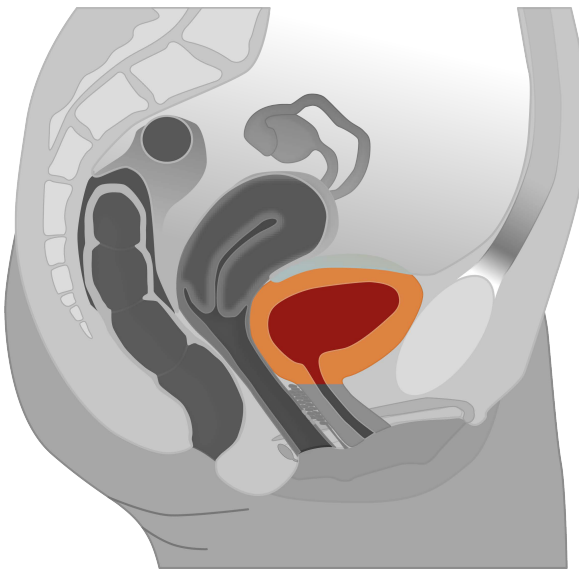

vejiga



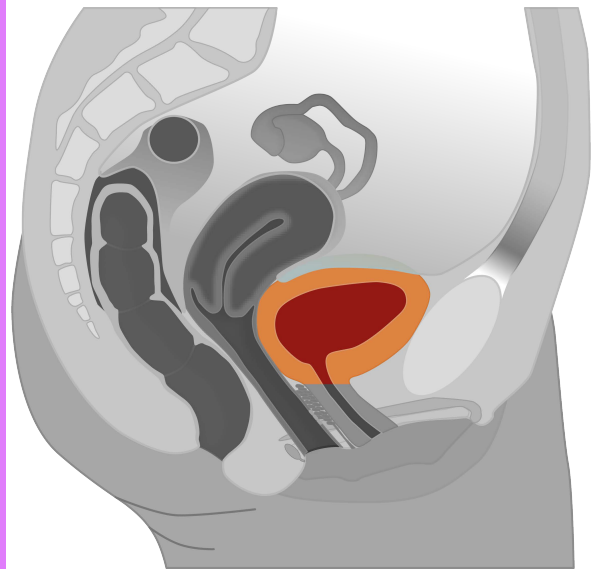

vejiga



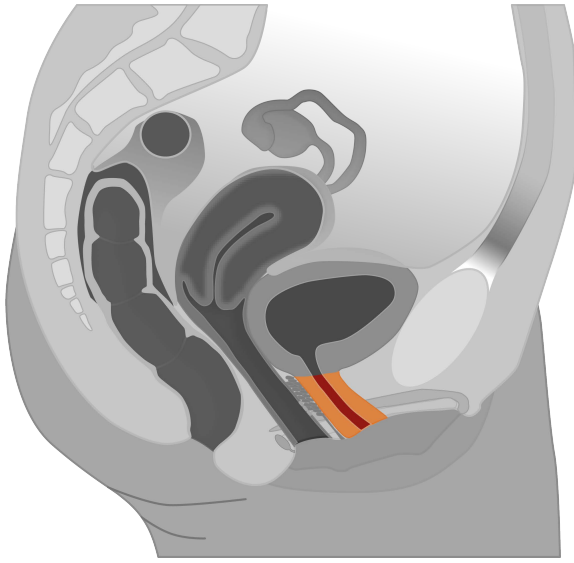

vagina



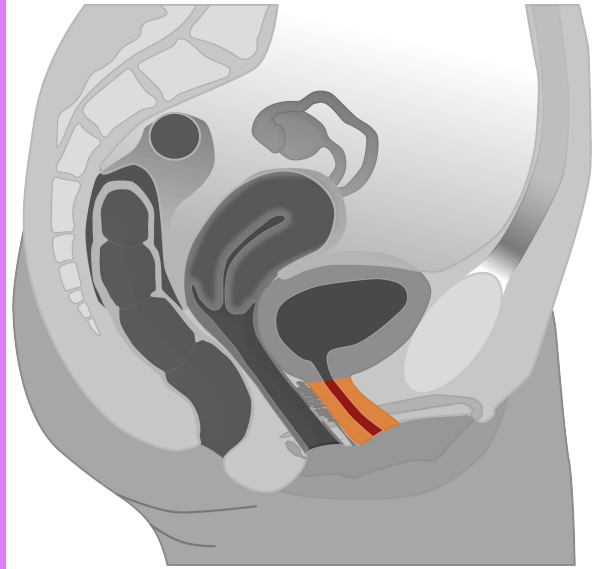

vagina

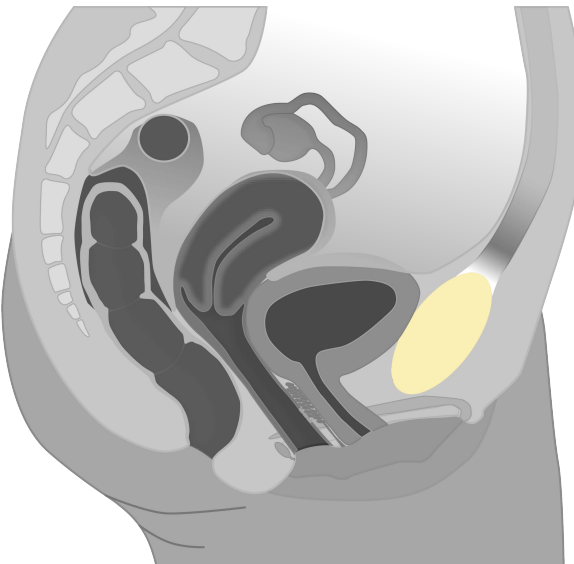

hueso púbico

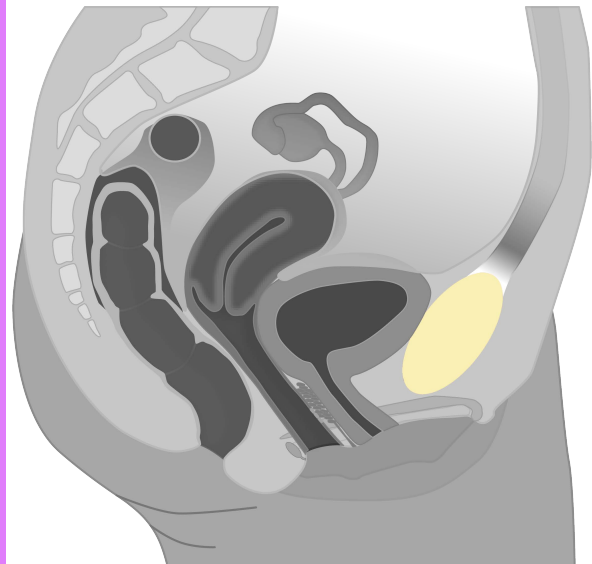

hueso púbico





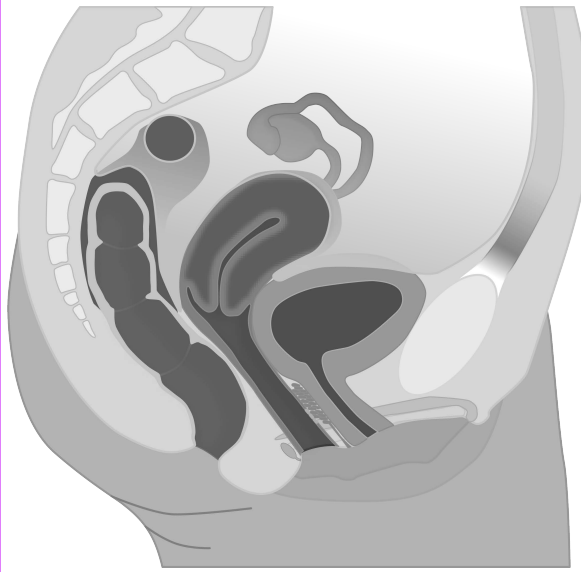

aparato reproductivo  
femenino, blanco y negro



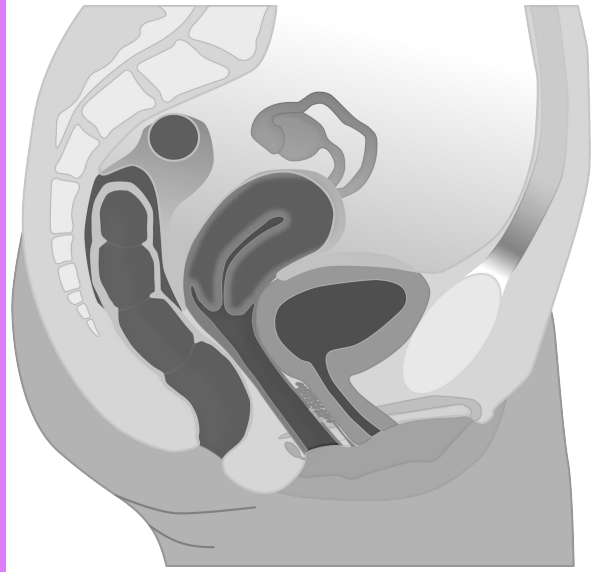

aparato reproductivo  
femenino, blanco y negro

## Quellen

[Tsaitgaist, Female anatomy with g-spot-nb](#), Bild gedreht, schwarz/weiß eingefärbt, farbige anatomische Teile darauf gelegt, [CC BY-SA 3.0](#)

[Arrow Red Up - Free vector graphic on Pixabay](#)